

ARTICLE

Expression of Toll-like Receptor 2 (TLR2), TLR4, and CD14 in Biopsy Samples of Patients With Inflammatory Bowel Diseases: Upregulated Expression of TLR2 in Terminal Ileum of Patients With Ulcerative Colitis

Lenka Frolova, Pavel Drastich, Pavel Rossmann, Klara Klimesova, and Helena Tlaskalova-Hogenova

Department of Immunology and Gnotobiology, Institute of Microbiology, Academy of Sciences of the Czech Republic, Prague, Czech Republic (LF,PR,KK,HT-H), and Institute of Clinical and Experimental Medicine, Prague, Czech Republic (PD)

SUMMARY Dysregulation of innate and adaptive intestinal immune responses to bacterial microbiota is supposed to be involved in pathogenetic mechanisms of inflammatory bowel diseases (IBDs). We investigated expression of Toll-like receptor 2 (TLR2), TLR4, and their transmembrane coreceptor CD14 in biopsy samples from patients with IBD and in non-inflamed gut mucosa from controls. Small intestine and colon samples were obtained by colonoscopy from patients with Crohn's disease (CD), ulcerative colitis (UC), and controls. Immunohistochemical analysis of cryostat sections using polyclonal and monoclonal antibodies specific for TLR2, TLR4, and CD14 showed a significant increase in TLR2 expression in the terminal ileum of patients with inactive and active UC against controls. Significant upregulation of TLR4 expression relative to controls was found in the terminal ileum and rectum of UC patients in remission and in the terminal ileum of CD patients with active disease. CD14 expression was upregulated in the terminal ileum of CD patients in remission and with active disease, in the cecum of UC patients in remission and with active disease, and in rectum of UC patients with active disease. Hence, dysregulation of TLR2, TLR4, and CD14 expression in different parts of the intestinal mucosa may be crucial in IBD pathogenesis. (*J Histochem Cytochem* 56:267–274, 2008)

KEY WORDS

toll-like receptors
gut mucosa
intestinal inflammation
CD14
gut
Crohn's disease
mucosal immunity

INFLAMMATORY BOWEL DISEASES (IBD), Crohn's disease (CD), and ulcerative colitis (UC) are severe chronic disorders affecting ~0.2% of humans. IBD occurs worldwide, although it is more common in northern Europe and North America. The major incidence of IBD usually occurs between 15 and 30 years of age, but both younger and older individuals may be affected (Brandtzaeg 2001). In recent years it has been described that increased incidence of IBD is also connected with the "westernization" process (Fellermann et al. 2003; Danese et al. 2004; Hanauer 2006). This finding is in agreement with the "hygiene hypothesis" for allergic and autoimmune diseases and explains the worldwide dissemination of IBD. Despite the long-standing interest

of investigators, etiology and pathogenesis of IBD remain unclear. IBDs seem to involve interactions among immune, environmental, and genetic factors, with the combination of these factors resulting in induction of inflammation, subsequent mucosal lesions, and their repair (Tlaskalova-Hogenova et al. 2005).

Dysregulation of the intestinal immune response to bacterial flora is suggested to play a crucial role in the development of IBD with loss of normal physiological regulatory mechanisms of the local immune system. Perhaps a breakdown of oral tolerance to environmental antigens/commensal gut bacteria may be involved in the pathogenic mechanisms (Duchmann et al. 1995; Tlaskalova-Hogenova et al. 2004; Swidsinski et al. 2005). Animals serving as models of human IBD reared under germ-free conditions did not develop the disease and confirmed the important role of normal microbiota (Hudcovic et al. 2001; Elson et al. 2005).

Characteristic, highly conserved bacterial components, e.g., lipopolysaccharides (LPS), are recognized by

Correspondence to: Prof. Helena Tlaskalova-Hogenova, Department of Immunology and Gnotobiology, Institute of Microbiology, Academy of Sciences of the Czech Republic, Videnska 1083, 142 20 Prague 4, Czech Republic. E-mail: tlaskalo@biomed.cas.cz

Received for publication July 4, 2007; accepted November 8, 2007 [DOI: 10.1369/jhc.7A7303.2007].

innate immunity cells through pattern recognition receptors (PRRs) (TLRs, NODs, NaLPs, etc.). Toll-like receptors (TLRs) are molecules identifying selective bacterial patterns. The TLR family comprises human homologs of the *Drosophila* Toll protein, which play an essential role in the immune response to microbial infection. TLR2 has been shown to signal the presence of bacterial lipoproteins, lipoteichoic acids, peptidoglycan, and zymosan. Moreover, evidence suggested that human TLR2 interacts with CD14 and forms a LPS receptor complex. TLR4 is the predominant receptor for LPS from gram-negative organisms. MD2 protein has been shown to form a complex with TLR4 and is required for surface expression and LPS-regulated activation of TLR4. LPS is opsonized by lipopolysaccharide-binding protein (LBP) and recognized by CD14 on the macrophage. CD14 is a glycosylphosphatidyl inositol (GPI)-anchored receptor, which is not capable of generating a transmembrane signal. Nascent LPS-LBP-CD14 complex activates TLR4, which signals through adaptor protein MyD88 and serine kinase IL-1R-associated kinase 4 (IRAK4) and another adaptor protein TNF receptor-associated factor 6 (TRAF6). This finally results in activation of NF- κ B and MAP kinases and triggers cytokine production (Aderem and Ulevitch 2000; Akira and Hemmi 2003; Kawai and Akira 2006).

There are few papers mentioning the expression levels of TLR2 and TLR4 in terminal ileum of patients with IBD (Cario and Podolsky 2000; Hausmann et al. 2002; Toiyama et al. 2006). In previous studies, only samples of colon were examined. Furthermore, data regarding expression levels of TLR2 and TLR4 by colonic intestinal epithelial cells have been controversial. Expression levels of mRNA purified from tissues of healthy persons have been shown to be the highest for TLR3, 4, 5, and 7 (Fusunyan et al. 2001; Zarembek and Godowski 2002). Expression of TLR2, which recognizes molecular patterns in gram-positive organisms, has been reported at the level of mRNA isolated from intestinal epithelial cell (IEC) lines. However, TLR2 protein expression has not been confirmed in colonic epithelial cells (Cario and Podolsky 2000; Cario et al. 2002; Hausmann et al. 2002; Melmed et al. 2003). Our material involves the terminal ileum of patients with CD and UC. Thus, the present study is aimed at characterizing the expression of TLR2, TLR4, and their transmembrane coreceptor CD14 in the intestinal mucosa obtained from different parts of the intestine, including the terminal ileum from patients with UC and CD, and comparing it with controls.

Materials and Methods

Patients and Tissue Samples

A total of 155 intestinal tissue samples from 59 different patients undergoing colonoscopy were obtained

for our study at the Institute of Clinical and Experimental Medicine (IKEM), Prague, Czech Republic (Table 1). Informed consent was obtained from all patients, and the protocol was approved by the Human Studies Committee of the IKEM. Each patient had a confirmed diagnosis by standard endoscopic and histological criteria, and disease activity was graded according to the Harvey-Bradshaw index (HBI) or Mayo score (Best 2006). Control samples were taken from patients who underwent colonoscopy because of colon cancer screening examination or polypectomy; all had normal endoscopic findings without macroscopic and microscopic evidence of inflammatory or neoplastic disease. Biopsies were collected from patients with active IBD and patients who were in remission and had no signs of active disease at the time of sampling. Grading of mucosal inflammation (remission or active disease) was performed by an expert gastroenterologist, who specializes in IBD, according the following criteria: CD and UC remission (HBI <3, Mayo score <4, respectively), CD and UC active (HBI >8, Mayo score >6, respectively). All specimens were taken from areas of rectum, cecum, and terminal ileum.

Immunohistochemistry

Fresh tissue samples were frozen in liquid nitrogen and stored at -80°C until further processing. Cryostat sections (6 μm) were extracted with ice-cold acetone for 5 min and eluted with PBS with Tween. TLR2 and TLR4 expression was detected using rabbit polyclonal IgG and goat polyclonal IgG antibodies (Abs) [diluted 1:10 in human serum albumin (HSA); Santa Cruz Biotechnology, Heidelberg, Germany] for 1 hr at room temperature. Specificity of these Abs was confirmed by Medvedev et al. (2002) and Wang et al. (2002). Non-specific binding of antibodies was blocked for 20 min

Table 1 Study population and tissue samples

Characteristic non-IBD	Control	CD	UC	Total
No. of patients	20	19	20	59
No. of samples	51	51	53	155
Clinical disease activity (# patients)				
Active (HBI >8 or Mayo score >6)		13	11	24
Inactive (HBI <3 or Mayo score <4)		6	9	15
Tissue distribution (no. of samples)				
Terminal ileum	14	17	17	48
Cecum	18	16	19	53
Rectum	19	18	19	56
Distribution of UC (no. of patients)				
Left side			6	
Pancolitis			14	
Distribution of CD (no. of patients)				
Ileal		7		
Colonic		2		
Ileocolonic		10		

IBD, inflammatory bowel disease; CD, Crohn's disease; UC, ulcerative colitis; HBI, Harvey-Bradshaw index.

at room temperature with normal swine or rabbit serum (Gibco, KRD Ltd.; Prague, Czech Republic) diluted 1:50 in PBS or horse serum (Vector Laboratories; Burlingame, CA) according to the manufacturer's instructions. In negative controls, primary Abs were substituted with 20% HSA (diluted 1:50; Sevapharma, Prague, Czech Republic) in PBS or preimmune goat or rabbit serum (Gibco). Biotinylated swine anti-rabbit (SwaR) or rabbit anti-goat (RAG) IgG Abs (Dako; Brno, Czech Republic) were used as the second step (1:50 in PBS; 1 hr at room temperature). CD14 and CD68 expression was detected using mouse monoclonal IgG Abs (Exbio; Prague, Czech Republic; Dako) (1:50 in HSA) for 1 hr at room temperature. Mouse immunoglobulin (MIgG) (1:50 in PBS) was used in negative controls. Biotinylated horse anti-mouse (HaM) IgG (Vector Laboratories) was used according to the manufacturer's instructions as a second-step antibody. Avidin/biotin peroxidase complex (ABC Elite; Vector Laboratories) was applied for 30 min. Horseradish peroxidase activity was visualized by treatment with 3,3'-diaminobenzidine-H₂O₂ reagent for 4–7 min. Finally, sections were lightly counterstained with Harris' hematoxylin. In the first experiments, blocking of endogenous peroxidase (Epx) was performed with 0.5% H₂O₂ in methanol (10 min at room temperature). However, this treatment highly suppressed expression of tested epitopes, chiefly membranous antigens CD14 and CD68. The final assessment was therefore based on comparison of the results obtained using specific antibody and control samples treated by HSA and MIgG. Sections were analyzed under an Olympus BX 40 microscope equipped with an Olympus DP 70 camera (Olympus; Tokyo, Japan).

For fluorescence microscopy, FITC-labeled CD14 mouse anti-human MAb (Dako) was applied. CD68 epitope was detected by two-step immunofluorescence with the TR-labeled goat anti-mouse IgG (Jackson ImmunoResearch Laboratories; West Grove, PA). Confocal microscope was used for detection (SPE; Leica, Wetzlar, Germany). Digitized images were then revised using Adobe Photoshop 6 (Adobe Systems; Mountain View, CA). Pathologists regularly analyzed at least two sections per sample. Degree of expression of TLR2, TLR4, and CD14 in the specimens was blindly evaluated by a pathologist, independently confirmed by a second examiner, and graded microscopically as follows: for TLR2 and TLR4: 0, the same as background; 0.5, close to background; 1, well-marked positivity; 1.5, focally enhanced; 2, strong positivity; 2.5, very strong positivity; for CD14: 0, no cells presented; 0.5, sporadic single cells; 1, scattered single cells; 1.5, scattered cells with discrete clusters; 2, large groups or clusters of cells; 2.5, dense dissemination.

Data are expressed as mean \pm SD of the total of about gained values (Table 2). Statistical analyses were

performed using Kruskal–Wallis and Mann–Whitney tests. Differences were considered significant when $p < 0.05$.

Results

TLR 2 Expression

Control samples of normal mucosa were only weakly positive for TLR2 except cecum, where the presence of positive epithelial cells was comparable with that in IBD patients. In the specimens obtained from patients with inflamed mucosa, TLR2-positive epithelial cells were accumulated on the mucosal surface rather than in the crypts (Figure 1A). The lamina propria (LP) remained negative or rarely displayed sporadic single cells. Both macroscopically inflamed and non-inflamed areas of mucosa from the cecum and rectum as well as terminal ileum showed cells positive for TLR2. It is noteworthy that statistically significant upregulation of TLR2 protein expression was observed in the ileal epithelium from UC patients with inactive ($p = 0.0256$) and active disease ($p = 0.0078$) as compared with the normal intestine (Table 2; Figures 1A–1C).

TLR4 Expression

Epithelial TLR4 cell expression was usually stronger than TLR2 expression. It was abundantly positive in colonic epithelium of all UC and CD patients (often but not always stronger on the surface than in the depth of crypts), whereas in the terminal ileum the expression was less evident. In both TLR2 and TLR4, expression was more apparent in the surface epithelium, mainly in samples with weaker positivity. In a case with strong positivity, crypts were equally or more involved. TLR4-positive epithelial cells were also detected in non-IBD

Table 2 Expression of TLR2, TLR4, and CD14 in patients with active and inactive UC and CD compared with controls

		TLR2	TLR4	CD14
CD patients (active) (n=13)	Ileum	0.77 \pm 0.26	1.05 \pm 0.60*	1.64 \pm 0.74**
	Cecum	0.91 \pm 0.44	1.14 \pm 0.40	1.40 \pm 0.70
	Rectum	0.67 \pm 0.49	1.29 \pm 0.54	1.45 \pm 0.57
CD patients (inactive) (n=6)	Ileum	1.00 \pm 0.71	0.50 \pm 0.50	1.50 \pm 0.35*
	Cecum	1.00 \pm 0.35	0.60 \pm 0.55	1.30 \pm 0.45
	Rectum	0.58 \pm 0.58	0.70 \pm 0.84	1.50 \pm 0.63
UC patients (active) (n=11)	Ileum	0.94 \pm 0.30*	0.50 \pm 0.35	1.50 \pm 0.60
	Cecum	0.86 \pm 0.39	1.05 \pm 0.37	1.95 \pm 0.42**
	Rectum	0.80 \pm 0.42	1.19 \pm 0.59	1.85 \pm 0.58**
UC patients (inactive) (n=9)	Ileum	0.88 \pm 0.35*	1.06 \pm 0.68*	1.21 \pm 0.57
	Cecum	0.75 \pm 0.27	1.25 \pm 0.65	1.63 \pm 0.44*
	Rectum	0.94 \pm 0.63	1.75 \pm 0.60*	1.38 \pm 0.58
Controls (n=24)	Ileum	0.41 \pm 0.46	0.38 \pm 0.43	1.04 \pm 0.37
	Cecum	0.81 \pm 0.64	1.19 \pm 0.69	1.11 \pm 0.40
	Rectum	0.47 \pm 0.44	0.94 \pm 0.63	1.08 \pm 0.56

* $p < 0.05$; ** $p < 0.005$.

The degree of expression TLR2, TLR4, and CD14 (see Materials and Methods). Data are shown as mean \pm SD of the total of about gained values.

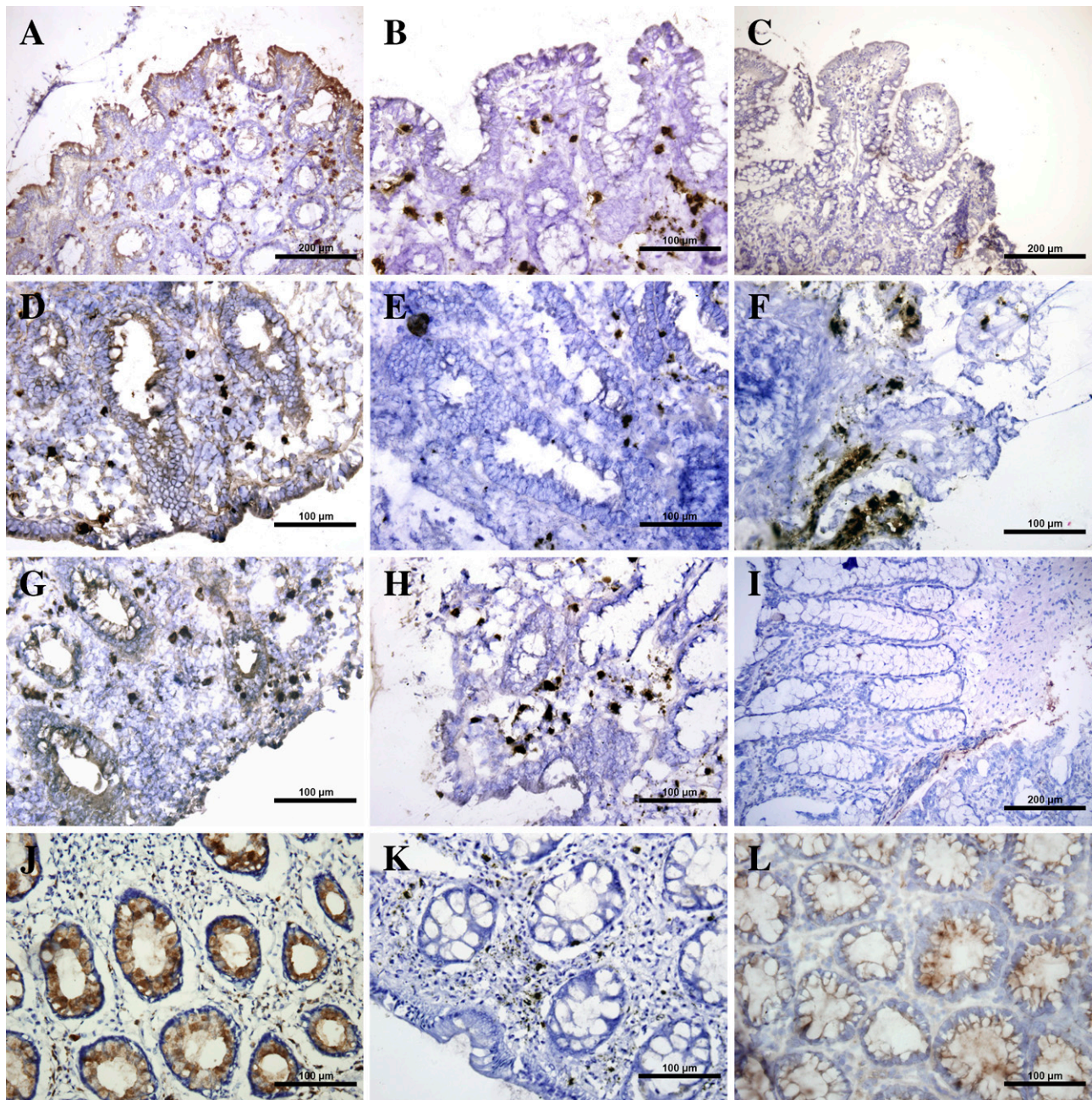

Figure 1 (A–L) Expression of TLR2 and TLR4 in inflammatory bowel disease (IBD) and in normal gut. (A) Strong expression of TLR2 in the superficial epithelial layer of ileal villi and weaker positivity in the epithelium of crypts in a patient with ulcerative colitis (UC) (grade 2). Scattered mononuclear cells in the lamina propria (LP) express endogenous peroxidase (Epx). (B) Negativity of epithelium in the control test; Epx in the LP as in A. (C) Negative reaction of epithelium in a control patient (grade 0). (D) Strong positivity of TLR4 in both surface and cryptic epithelium in a patient with CD (grade 2). Rare single cells with Epx in the LP. Absence of villi. (E) Negativity of epithelia in the control test; Epx in the LP as in D. (F) Negative epithelia in a control patient (grade 0). (G) Medium positivity of TLR4 in ileal crypts in a patient with UC (grade 1.5). Scattered Epx cells in the LP. (H) Negativity of crypts in the control test; similar scatter of Epx. (I) Negative result of TLR4 in a healthy control. (J) Strong expression of TLR4 in the crypts of rectal mucosa in a patient with UC (grade 2.5). (K) Negative crypts in the control test; single Epx cells are seen in the LP. (L) Faint reaction of TLR4 in the rectal crypts in a control patient (grade 0.5).

colonic mucosa (Figure 1L), whereas minimally positive cells were found in the terminal ilea of controls. LP was close to negative as in TLR2. Differences were processed and reached statistical significance in the

terminal ileum ($p=0.0228$) and rectum ($p=0.0087$) of UC patients in remission (Table 2; Figures 1G–1J) and in the terminal ileum ($p=0.0106$) of CD patients with active disease (Table 2; Figure 1D).

CD14 Expression

Many mononuclear cells in the LP displayed strong membranous expression of CD14 in both UC and CD patients, whereas epithelial cells remained negative. The membranous positivity was highly different from the coarse granular product of endogenous peroxidase; this latter was also evident in control sections. Positivity of a lesser degree was noticed in non-IBD controls (Figures 1C, 1F, and 1I). Scattered positive cells were also seen in the mucosal muscular layer. Significant upregulation of CD14 expression was identified in the terminal ileum of CD patients in remission ($p=0.0170$) and also those with active disease ($p=0.0056$) (Figure 1A). Moreover, significant upregulation was found in the cecum of UC patients in remission ($p=0.0129$) and with active disease ($p=0.0001$) and in the rectum of UC patients with active disease ($p=0.0039$) as compared with non-IBD tissues (Table 2; Figures 1D and 1G). To confirm the exclusive or highly preferential expression of CD14 epitope on macrophages, we used an antibody specific for the typical macrophage marker CD68. The latter antibody matched the results yielded by CD14 (Figures 2J–2L). In fluorescence microscopy, about one half of the fluorescence cells showed coexpression of CD14 and CD68 (Figure 2M).

Interestingly, in our study the extent of colitis in UC and the distribution of inflammation in CD have no influence on expression of TLRs and CD14. Only two cases from IBD did not match the mean expression. Infiltration of CD14-positive macrophages in the LP was significantly more intense in the ileal samples of active CD, which differed from the higher density in the cecum and rectum of UC.

Discussion

In the present study we describe an unexpected finding of a significant increase of TLR2 expression present in the non-impaired (by inflammation) part of the gut, in the terminal ileum of patients with UC, as compared with controls. Statistically significant upregulation of TLR4 expression was observed in the terminal ileum and rectum of UC patients and in the terminal ileum of CD patients as compared with healthy controls. CD14 expression was upregulated in the terminal ileum of CD patients and in the cecum and rectum of UC patients when compared with controls. Cario et al. affirm that IECs of normal non-diseased mucosa constitutively express TLR3 and TLR5. On the other hand, in their study TLR2 and TLR4 were described to be present with low intensity. We focused our interest on three different parts of the bowel, which can play different roles in the development of disease and expression of TLRs. We have demonstrated low levels of TLR2 protein expression in the non-diseased sections of terminal ileum and rectum of controls. However, TLR2-

positive cells were found in samples of healthy cecum in numbers comparable to those from the cecum of IBD patients. We may explain this discrepancy by the fact that healthy cecum is a part of the human bowel containing a high density of bacteria combined with low motility (peristalsis) (Savage 1999; Tlaskalova-Hogenova et al. 2004). The mucosal barrier is therefore attacked here by potentially pathogenic bacteria and their cell wall components, which are recognized by TLRs. In the present study, significant increase in TLR2 expression was observed in the terminal ileum in patients with UC as compared with controls, even if macroscopic inflammation or backwash ileitis was lacking.

Interestingly, TLR2- and TLR4-positive IECs were found in the terminal ileum in the area of the gut not usually affected by inflammation in these patients. Moreover, TLR2 expression is significantly increased, regardless of whether assessed in active or inactive disease of UC patients, and TLR4 expression is detected in UC patients in remission. A possible explanation of this unexpected finding could be that this upregulation reflects the activation of innate immunity cells by bacterial components, until now unknown, present also in the proximal part of the gut of UC patients. Another explanation is that immunosuppression may influence bacterial colonization or bowel peristalsis in the terminal ileum. Thus, it seems that the terminal ileum can sensitively react to "potentially pathogenic" but still undiscovered components of microbiota by immunological mechanisms impairing homeostasis in the distant part of the gut, i.e., colonic tissues.

Moreover, we found statistically significant upregulation of TLR4 expression in biopsy samples from the ileum and rectum of UC patients in remission and in the terminal ileum of CD patients with active disease. Recent studies (Cario and Podolsky 2000; Abreu et al. 2002; Hausmann et al. 2002) have described low TLR4 expression by IECs in healthy human biopsies and significantly increased expression of TLR4 in patients with IBD. These results corroborated our data because we found high TLR4 expression in samples of inflamed IBD tissues (terminal ileum of CD patients and ileum and rectum of UC patients). Large quantities of luminal LPS are usually well tolerated within the healthy intestine. In mouse model, it was also shown that downregulation of TLR4 expression is responsible for LPS tolerance. Some authors supposed that other mechanisms along with it could be involved in this process (Nomura et al. 2000). However, increased TLR4 expression in IBD patients may be the consequence of impaired host tolerance toward luminal LPS antigens (Duchmann et al. 1995; Lange et al. 1996). Immunohistochemical findings have been confirmed by studies measuring TLR expression on mRNA level (Abreu et al. 2002; Hausmann et al. 2002; Melmed et al. 2003; Furrie et al. 2005). Our own experiments in this

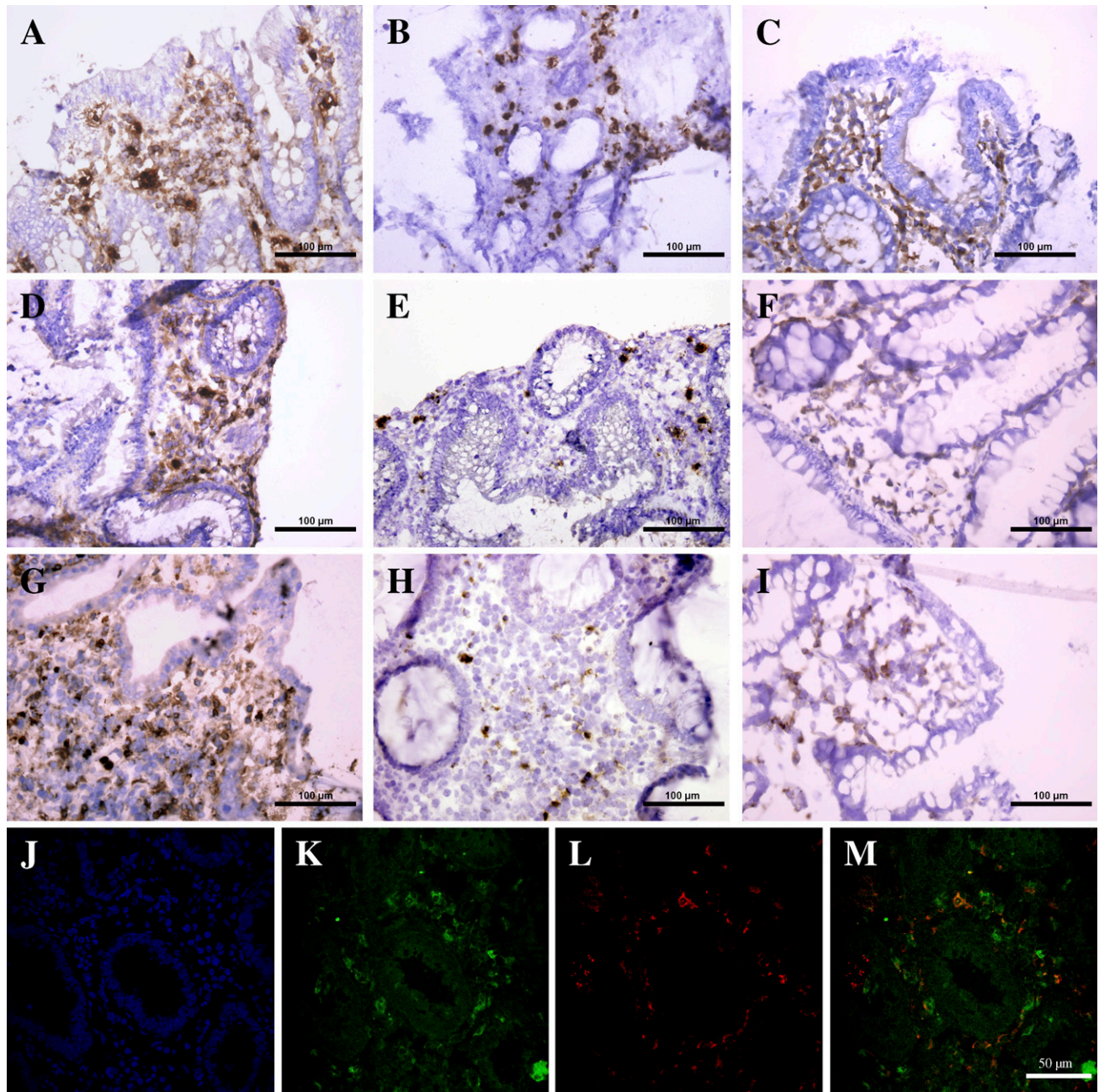

Figure 2 (A–M) Expression of CD14 in IBD and in normal gut; fluorescence detection of CD14 and CD68 in the cecum of a CD patient. (A) Infiltration of LP of an ileal villus by CD14-positive cells (membranous expression, grade 2.5) in a CD patient. Coarse brown-black cytoplasmic product in several elements represents Epx. (B) Absence of membranous expression in the control test; Epx comparable to A. (C) Scarce CD14-positive cells in ileal villus of a control patient (grade 1). Coarse dark masses of Epx are seen in scattered cells. (D) Multiple CD14-positive cells in the LP of cecum in a patient with UC (grade 2.5). Single cells express coarse cytoplasmic product of Epx. (E) Epx are displayed only in the control sections. (F) Rare single elements and minute clusters of cells expressing CD14 in control patients (grade 1). (G) Well-pronounced scatter of both CD14-positive cells with membranous positivity and Epx elements in the LP of rectum in a patient with UC (grade 2.5). (H) Persistence of Epx cells; no cell-membrane expression in the control reaction. (I) Discrete scatter of CD14-positive cells in the rectal LP of a control patient (grade 1). Rare single cells expressing cytoplasmic Epx. (J) Nuclei counterstained with DAPI. (K) Scattered CD14-positive cells in the LP. (L) Similar though less intensive scatter of cells expressing CD68. (M) Merged staining in about one half of the elements. Cells with green fluorescence (CD14) are more numerous.

direction are in progress and are the subject of another publication (Zanvit et al., unpublished data).

Monocytes recruited to normal intestinal mucosa are characterized by downregulation of the proinflammatory phenotype and functional profile. On the other hand, monocytes recruited to the inflamed mucosa do not undergo such stringent downregulation and retain their proinflammatory potential (Smith et al. 2005). Other authors showed that nearly a third of LP macrophages in the inflamed mucosa of patients with IBD express CD14 (Rugtveit et al. 1994; Grimm et al. 1995; Rogler et al. 1997). In our study, cells possessing CD68 (macrophage marker) exhibited strong expression of CD14 in the LP in both UC and CD patients in comparison with controls. Significant upregulation of CD14 expression on macrophages was identified in areas affected by IBD (terminal ileum of active CD patients and CD patients in remission, cecum of UC patients in active and remission stage, and rectum of UC patients active disease) as compared with non-IBD (control) samples. However, positivity of a lesser degree was also noticed in non-IBD controls. We did not observe CD14 in intestinal epithelial cells. Recent studies showed that human enterocytes *in vivo* do not express membrane CD14 at a level detectable by immunohistochemistry (Pugin et al. 1993; Schumann et al. 1994; Grimm et al. 1995).

In conclusion, there is increasing evidence that intestinal microflora play a crucial role in induction and maintenance of inflammation in patients with IBD. IECs form the first line of contact between the host and the normal microbiota and provide a connection with the immune system via cells in the LP. Moreover, the intestinal epithelium is an active participant in the mucosal immune response through its expression of proinflammatory genes, secretion of inflammatory cytokines, and recruitment of inflammatory cells operative against pathogenic bacteria and their products (Autschbach et al. 2002; Tlaskalova-Hogenova et al. 2002). PRRs, which are situated also on epithelial cells and other innate immunity cells, participate in recognition of various characteristic bacterial components. Correct recognition and adequate response against commensal bacteria are essential for healthy function and maintenance of the mucosal barrier.

IBD is the result of concerted actions of innate immune signals such as the binding of LPS to TLR4, as well as adaptive immune signals such as INF- γ produced by Th1 cells. There are numerous data demonstrating the presence of T cells directed to bacterial components of microflora, suggesting loss of tolerance to gut microflora (Duchmann et al. 1995, 1999). T regulatory (Treg) cells are effective in the prevention and downregulation of IBD animal models (Singh et al. 2001). CD4⁺CD25^{high} and FOXP3⁺ Treg cells are increased during remission of IBD but decreased during

active disease (Maul et al. 2005). Participation of both innate and adaptive immunity is necessary in the induction of IBD. In the present study our attention was concentrated on innate immunity and its role in the pathogenesis of IBD. It was found that CD is associated with increased expression of CD14 in the terminal ileum and that UC is characterized by upregulation of CD14 in cecum and rectum (areas of disease localization). Furthermore, CD displays upregulation of TLR4 in the terminal ileum. In UC, upregulation of TLR4 is localized in rectum and TLR2 in the terminal ileum irrespective of the localization and activity of the disease. Based on the results of our study, we can suggest that epithelial cells are the predominant site of TLR2 and TLR4 expression in intestinal mucosa. Interestingly, in the case of UC marker of increased immune activity (upregulation of TLR2), this is distributed not only in the inflamed parts of the intestine but also in the non-inflamed part (terminal ileum). It seems that the expression of TLR2, TLR4, and CD14 reflects the consequences of the interaction of intestinal epithelial cells with intestinal microbiota and may be involved in pathogenetic mechanisms of UC. Further studies are required to reach a more defined elucidation of the mechanisms involved in these complex processes.

Acknowledgments

This work was supported by the Czech Science Foundation (projects no. #310/03/H147 and #303060974); Grant Agency of Academy of Sciences (project #S500200572); Ministry of Education, Youth and Sports of the Czech Republic (project #2B06155); and Institute of Microbiology (project #AV0Z50200510).

Literature Cited

- Abreu MT, Arnold ET, Thomas LS, Gonsky R, Zhou Y, Hu B, Arditi M (2002) TLR4 and MD-2 expression is regulated by immune-mediated signals in human intestinal epithelial cells. *J Biol Chem* 277:20431–20437
- Aderem A, Ulevitch RJ (2000) Toll-like receptors in the induction of the innate immune response. *Nature* 406:782–787
- Akira S, Hemmi H (2003) Recognition of pathogen-associated molecular patterns by TLR family. *Immunol Lett* 85:85–95
- Autschbach F, Giese T, Gassler N, Sido B, Heuschen G, Heuschen U, Zuna I, et al. (2002) Cytokine/chemokine messenger-RNA expression profiles in ulcerative colitis and Crohn's disease. *Virchows Arch* 441:500–513
- Best WR (2006) Predicting the Crohn's disease activity index from the Harvey-Bradshaw Index. *Inflamm Bowel Dis* 12:304–310
- Brandtzaeg P (2001) Inflammatory bowel disease: clinics and pathology. Do inflammatory bowel disease and periodontal disease have similar immunopathogeneses? *Acta Odontol Scand* 59:235–243
- Cario E, Brown D, McKee M, Lynch-Devaney K, Gerken G, Podolsky DK (2002) Commensal-associated molecular patterns induce selective Toll-like receptor-trafficking from apical membrane to cytoplasmic compartments in polarized intestinal epithelium. *Am J Pathol* 160:165–173
- Cario E, Podolsky D (2000) Differential alteration in intestinal epithelial cell expression of toll-like receptor 3 (TLR3) and TLR4 in inflammatory bowel disease. *Infect Immun* 68:7010–7017

- Danese S, Sans M, Fiocchi C (2004) Inflammatory bowel disease: the role of environmental factors. *Autoimmun Rev* 3:394–400
- Duchmann R, Kaiser I, Hermann E, Mayet W, Ewe K, Meyer zum Buschenfelde KH (1995) Tolerance exists towards resident intestinal flora but is broken in active inflammatory bowel disease (IBD). *Clin Exp Immunol* 102:448–455
- Duchmann R, May E, Heike M, Knolle P, Neurath M, Meyer zum Buschenfelde KH (1999) T cell specificity and cross reactivity towards enterobacteria, bacteroides, bifidobacterium, and antigens from resident intestinal flora in humans. *Gut* 44:812–818
- Elson CO, Cong Y, McCracken VJ, Dimmitt RA, Lorenz RG, Weaver CT (2005) Experimental models of inflammatory bowel disease reveal innate, adaptive, and regulatory mechanisms of host dialogue with the microbiota. *Immunol Rev* 206:260–276
- Fellermann K, Wehkamp J, Herrlinger KR, Stange EF (2003) Crohn's disease: a defensin deficiency syndrome? *Eur J Gastroenterol Hepatol* 15:627–634
- Furrie E, Macfarlane S, Thomson G, Macfarlane GT; Microbiology & Gut Biology Group; Tayside Tissue & Tumour Bank (2005) Toll-like receptors-2, -3 and -4 expression patterns on human colon and their regulation by mucosal-associated bacteria. *Immunology* 115:565–574
- Fusunyan RD, Nanthakumar NN, Baldeon ME, Walker WA (2001) Evidence for an innate immune response in the immature human intestine: toll-like receptors on fetal enterocytes. *Pediatr Res* 49:589–593
- Grimm MC, Pavli P, Van de Pol E, Doe WF (1995) Evidence for a CD14+ population of monocytes in inflammatory bowel disease mucosa—implications for pathogenesis. *Clin Exp Immunol* 100:291–297
- Hanauer SB (2006) Inflammatory bowel disease: epidemiology, pathogenesis, and therapeutic opportunities. *Inflamm Bowel Dis* 12(suppl 1):S3–9
- Hausmann M, Kiessling S, Mestermann S, Webb G, Spottl T, Andus T, Scholmerich J (2002) Toll-like receptors 2 and 4 are upregulated during intestinal inflammation. *Gastroenterology* 122:1987–2000
- Hudcovic T, Stepankova R, Cebra J, Tlaskalova-Hogenova H (2001) The role of microflora in the development of intestinal inflammation: acute and chronic colitis induced by dextran sulfate in germ-free and conventionally reared immunocompetent and immunodeficient mice. *Folia Microbiol (Praha)* 46:565–572
- Kawai T, Akira S (2006) TLR signaling. *Cell Death Differ* 13:816–825
- Lange S, Delbro DS, Jennische E, Mattsby-Baltzer I (1996) The role of Lps gene in experimental ulcerative colitis in mice. *APMIS* 104:823–833
- Maul J, Loddenkemper C, Mundt P, Berg E, Giese T, Stallmach A, Zeitz M, et al. (2005) Peripheral and intestinal regulatory CD4+ CD25^{high} T cells in inflammatory bowel disease. *Gastroenterology* 128:1868–1878
- Medvedev AE, Lentschat A, Wahl LM, Golenbock DT, Vogel SN (2002) Dysregulation of LPS-induced Toll-like receptor 4-MyD88 complex formation and IL-1 receptor-associated kinase 1 activation in endotoxin-tolerant cells. *J Immunol* 169:5209–5216
- Melmed G, Thomas LS, Lee N, Tesfay SY, Lukasek K, Michelsen KS, Zhou Y, et al. (2003) Human intestinal epithelial cells are broadly unresponsive to Toll-like receptor 2-dependent bacterial ligands: implications for host-microbial interactions in the gut. *J Immunol* 170:1406–1415
- Nomura F, Akashi S, Sakao Y, Sato S, Kawai T, Matsumoto M, Nakanishi K, et al. (2000) Cutting edge: endotoxin tolerance in mouse peritoneal macrophages correlates with downregulation of surface toll-like receptor 4 expression. *J Immunol* 164:3476–3479
- Pugin J, Schurer-Maly CC, Leturcq D, Moriarty A, Ulevitch RJ, Tobias PS (1993) Lipopolysaccharide activation of human endothelial and epithelial cells is mediated by lipopolysaccharide-binding protein and soluble CD14. *Proc Natl Acad Sci USA* 90:2744–2748
- Rogler G, Andus T, Aschenbrenner E, Vogl D, Falk W, Scholmerich J, Gross V (1997) Alterations of the phenotype of colonic macrophages in inflammatory bowel disease. *Eur J Gastroenterol Hepatol* 9:893–899
- Rugtveit J, Brandtzaeg P, Halstensen TS, Fausa O, Scott H (1994) Increased macrophage subset in inflammatory bowel disease: apparent recruitment from peripheral blood monocytes. *Gut* 35:669–674
- Savage DC (1999) Mucosal microbiota. In Ogra PL, Mestecky J, Lamm ME, Strober W, Bienenstock J, McGhee J, eds. *Mucosal Immunology*. New York, Academic Press, 19–30
- Schumann RR, Rietschel ET, Loppnow H (1994) The role of CD14 and lipopolysaccharide-binding protein (LBP) in the activation of different cell types by endotoxin. *Med Microbiol Immunol (Berl)* 183:279–297
- Singh B, Read S, Asseman C, Malmstrom V, Mottet C, Stephens LA, Stepankova R, et al. (2001) Control of intestinal inflammation by regulatory T cells. *Immunol Rev* 182:190–200
- Smith PD, Ochsenbauer-Jambor C, Smythies LE (2005) Intestinal macrophages: unique effector cells of the innate immune system. *Immunol Rev* 206:149–159
- Swidsinski A, Weber J, Loening-Baucke V, Hale LP, Lochs H (2005) Spatial organization and composition of the mucosal flora in patients with inflammatory bowel disease. *J Clin Microbiol* 43:3380–3389
- Tlaskalova-Hogenova H, Stepankova R, Hudcovic T, Tuckova L, Cukrowska B, Lodinova-Zadnikova R, Kozakova H, et al. (2004) Commensal bacteria (normal microflora), mucosal immunity and chronic inflammatory and autoimmune diseases. *Immunol Lett* 93:97–108
- Tlaskalova-Hogenova H, Tuckova L, Lodinova-Zadnikova R, Stepankova R, Cukrowska B, Funda DP, Striz I, et al. (2002) Mucosal immunity: its role in defense and allergy. *Int Arch Allergy Immunol* 128:77–89
- Tlaskalova-Hogenova H, Tuckova L, Stepankova R, Hudcovic T, Palova-Jelinkova L, Kozakova H, Rossmann P, et al. (2005) Involvement of innate immunity in the development of inflammatory and autoimmune diseases. *Ann NY Acad Sci* 1051:787–798
- Toiyama Y, Akari T, Yoshiyama S, Hiro J, Miki C, Kusunoki M (2006) The expression patterns of Toll-like receptors in the ileal pouch mucosa of postoperative ulcerative colitis patients. *Surg Today* 36:287–290
- Wang JH, Doyle M, Manning BJ, Di Wu Q, Blankson S, Redmond HP (2002) Induction of bacterial lipoprotein tolerance is associated with suppression of toll-like receptor 2 expression. *J Biol Chem* 277:36068–36075
- Zarembek KA, Godowski PJ (2002) Tissue expression of human Toll-like receptors and differential regulation of Toll-like receptor mRNAs in leukocytes in response to microbes, their products, and cytokines. *J Immunol* 168:554–561