

LUNG CANCER

Surveillance for the detection of early lung cancer in patients with bronchial dysplasia

Philip Jeremy George, Anindo K Banerjee, Catherine A Read, Caoihme O'Sullivan, Mary Falzon, Francesco Pezzella, Andrew G Nicholson, Penny Shaw, Geoff Laurent, Pamela H Rabbitts

Thorax 2007;62:43–50. doi: 10.1136/thx.2005.052191

See end of article for authors' affiliations

Correspondence to: Dr P J George, Department of Thoracic Medicine, University College London Hospitals, Grafton Way, London WC1E 6AU, UK; jeremy.george@uclh.org

Received 31 August 2005
Accepted 27 June 2006
Published Online First
23 August 2006

Background: The natural history of bronchial preinvasive lesions and the risk of developing lung cancer in patients with these lesions are not clear. Previous studies have treated severe dysplasia and carcinoma in situ (CIS) on the assumption that most will progress to invasive carcinoma.

Aims: To define the natural history of preinvasive lesions and assess lung cancer risk in patients with these lesions.

Hypothesis: Most preinvasive lesions will not progress to invasive carcinoma but patients with these lesions will be at high risk.

Methods: A cohort of patients with preinvasive lesions underwent fluorescence bronchoscopy every 4–12 months and computed tomography of the chest annually. The main end point was the development of invasive carcinoma.

Results: 22 patients with 53 lesions were followed up for 12–85 months. 11 cancers were diagnosed in 9 patients. Of the 36 high-grade lesions (severe dysplasia and CIS), 6 progressed to invasive cancers. 5 separate cancers developed at remote sites in patients with high-grade lesions. All cancers were N0M0 and curative treatment was given to 8 of the 9 patients. The cumulative risk of developing lung cancer in a patient with a high-grade lesion was 33% and 54% at 1 and 2 years, respectively. Of the 17 low-grade lesions, none progressed to invasive carcinoma.

Conclusions: Although the risk of malignant progression of individual preinvasive lesions is relatively small, patients with high-grade lesions are at high risk of lung cancer. Surveillance facilitated early detection and treatment with curative intent in most patients.

Lung cancer continues to carry a poor prognosis.¹ Although 5-year survival prospects are relatively good for early-stage disease,² most patients are diagnosed with advanced disease when curative treatment is not feasible.³ This has prompted the development and refinement of several sensitive diagnostic tests that will facilitate detection and treatment at earlier stages.

Fluorescence bronchoscopy has been developed to enhance the detection of preinvasive lesions involving the large airways.^{4–5} Preinvasive lesions, such as severe dysplasia and carcinoma in situ (CIS), are believed to be precursors of squamous cell carcinoma. However, understanding of their natural history is incomplete because of the previous difficulties of detection using conventional white light bronchoscopy. With the development of fluorescence bronchoscopy, it is now possible to locate these lesions, and this has created a dilemma as to how they should be managed.⁶

Several studies have recently been undertaken using fluorescence bronchoscopy,^{7–10} but all have treated the most severe lesions (severe dysplasia and/or CIS) and this has complicated the interpretation of their natural history. Evidence from postmortem studies conducted by Auerbach *et al*¹¹ 40 years ago, however, suggests that most CIS lesions may not progress to invasive carcinoma. Serial sections obtained from the airways showed CIS in as many as 75% of individuals with heavy smoking histories.¹¹ As CIS is implicated only in the development of squamous cell carcinoma and as only 10% of heavy smokers are likely to develop lung cancer, Auerbach *et al*¹¹ argued that most lesions were unlikely to progress to clinically relevant lung cancers. However, patients with preinvasive lesions may still be at high risk, as they have been reported to develop cancers at other sites within their lungs.¹²

We have undertaken a longitudinal study of patients with bronchial dysplasia and CIS, in which we have maintained combined surveillance with fluorescence bronchoscopy and computed tomography of the chest. Treatment was given as soon as a diagnosis of invasive carcinoma was made. The main aims were to define the natural history of preinvasive lesions and assess the risk of developing lung cancer in patients with these lesions. Our hypothesis was that most lesions would not progress to invasive carcinoma but that patients bearing these lesions would be at high risk of lung cancer. Preliminary findings from this study have already been reported.¹³

METHODS

Figure 1 summarises the study protocol that was approved by the University College London Hospitals medical ethics committees.

Patient selection

A total of 84 patients received fluorescence bronchoscopy, of whom 22 met the study entry criteria. Table 1 lists the patients, most of whom were referred from other hospitals, and their condition for assessment. All patients with preinvasive lesions underwent spiral computed tomography of the chest with the intention of excluding tumour adjacent to the preinvasive lesion and at remote sites within the lung. Only patients without such evidence of invasive disease entered the study.

The relevance of preinvasive lesions and treatment options were discussed, and informed consent was obtained at study entry. Patients were ineligible for the study if they had any disorder affecting their short-term prognosis or ability to tolerate bronchoscopy or biopsy.

Abbreviations: CIS, carcinoma in situ; PET, positron emission tomography

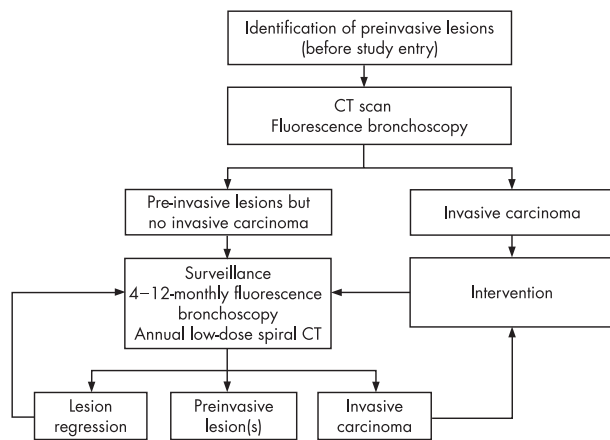

Figure 1 Surveillance protocol for patients with preinvasive lesions involving the bronchial epithelium. Fluorescence bronchoscopies were performed at 4–12-monthly intervals depending on the grade of the preinvasive lesion: patients with high-grade lesions (severe dysplasia and carcinoma in situ) underwent bronchoscopy at 4–6-monthly intervals, whereas those with low-grade lesions (mild to moderate dysplasia) had bronchoscopies at 6–12-monthly intervals. CT, computed tomography.

Fluorescence bronchoscopy

The initial fluorescence bronchoscopy was performed under general anaesthesia by passing the bronchoscope (D-Light autofluorescence bronchoscope; Karl Storz GmbH, Tuttlinger, Germany) inside a rigid bronchoscope. The bronchial tree was first inspected under white light and then under blue light. All areas that appeared abnormal were initially documented and sampled when the bronchoscopy examination was completed. Samples for cytology were obtained using a bronchial brush and saline washings. Bronchial biopsies for histology were then obtained using flexible disposable forceps, a minimum of five specimens were taken from each site to minimise the risk of overlooking foci of invasive disease. Control biopsy specimens were obtained from areas negative for both modalities. Separate forceps were used for each site to eliminate the risk of cross-contamination. Although rigid bronchoscopy has the potential to miss lesions within the subglottic trachea, this technique enables biopsy specimens to be obtained from multiple sites without additional patient discomfort.

Subsequent bronchoscopies were performed under sedation with intravenous midazolam and topical lignocaine. Bronchial biopsy specimens, brush specimens and washings were obtained from sites that appeared abnormal and from sites of previously documented preinvasive lesions. Additional sites were recorded as distinct lesions when separated by normal mucosa. The same operator (PJG) performed all surveillance bronchoscopies and biopsies to facilitate consistency of sampling throughout the study.

Patients with mild to moderate dysplasia underwent bronchoscopy every 6–12 months as reported previously^{8–10} (fig 1). In patients with CIS and severe dysplasia, bronchoscopic surveillance was performed every 4–6 months on the assumption that these intervals would be sufficient to identify progression to invasive carcinoma without compromising the possibility of curative treatment.

Imaging

Annual low-dose non-enhanced spiral computed tomography scan of the thorax was performed to check for the development of incidental cancers within the lung parenchyma. Patients were scanned with a Siemens' Sensation 4 Channel detector multislice scanner (Siemens', Bracknell, UK). The dose was

reduced by decreasing the tube current to 50–70 mA. Solitary pulmonary nodules of ≤ 1 cm diameter were investigated by repeat computed tomography after an interval of 3–4 months to check for a change in shape or size that might suggest a malignant aetiology. Lesions ≥ 1 cm in diameter were imaged by positron emission tomography (PET).

End points

The main end point of the study was the development of invasive carcinoma. Although this was based primarily on histological evidence, clinical suspicion was also accepted. In patients with lesions involving the large airways, histological evidence was obtained. However, clinical diagnoses were made in patients with peripheral lesions who were not fit to undergo tissue biopsies and were based on interval computed tomography scans showing an increase in lung nodule size in association with abnormal uptake on PET. Patients who developed lung cancer were treated promptly after discussion in a multidisciplinary lung cancer clinic and remained under surveillance if their treatment was given with curative intent. Surveillance was discontinued if they developed evidence of recurrent invasive disease.

Histology

Multiple sections from all biopsy specimens were examined by two histopathologists (FP or MF) and verified by a reference pathologist (AGN) who reviewed the same slides. The diagnosis of the reference pathologist was accepted in cases of disagreement. The histological appearances were classified according to the World Health Organization criteria.¹⁴ Biopsy specimens from sites of previous lesions that showed no abnormality or a lesser grade of dysplasia on at least two consecutive occasions were considered to indicate regression of the lesion.

Analysis

Preinvasive lesions were subdivided into high-grade (CIS and severe dysplasia) and low-grade (mild and moderate dysplasia) lesions. Data were censored when follow-up ceased or when a patient received treatment that might affect the natural history of that lesion. The probability of a patient developing an invasive carcinoma was estimated with the Kaplan–Meier analysis. Some patients developed >1 invasive carcinoma during surveillance but the analysis was confined to the time the first tumour was detected.

RESULTS

Patients, lung cancer risk factors and clinical presentations

Twenty two patients (mean age 64 years; 19 men) entered the study and were followed up for 12–85 months (median 23 months). All but one gave significant smoking histories. Table 1 summarises the demographics, clinical presentations and circumstances leading to the discovery of preinvasive lesions in patients. Six patients had low-grade lesions only, whereas the remaining 16 had both high-grade and low-grade lesions. Nine patients had been successfully treated for a previous lung cancer, whereas 13 had no such history; there were no marked differences between these groups, except that patients with only low-grade lesions at study entry were most often in the “no previous lung cancer” category (fig 2).

In all, 36 high-grade lesions (7 of severe dysplasia and 29 of CIS) were identified in 16 patients: 23 were detected with fluorescence bronchoscopy at study entry, whereas 11 new lesions developed during surveillance in sites that had previously been judged to be normal. Another two high-grade lesions were detected in two patients at conventional bronchoscopy before study entry, and subsequently verified

Table 1 Patient characteristics (patient demographics, lung cancer risk factors and the circumstances leading to the detection of preinvasive lesions are listed for each patient enrolled in the surveillance study)

Patient number (code)	Age (years)	Sex	Smoking (pack-years)	Additional risk factors	Previous malignancy	Reasons for referral
1 (001)	75	M	90	COPD	None	Haemoptysis
2 (002)	73	F	40	None	CIS of breast excised 1 year previously	Haemoptysis
3 (003)	69	M	40	COPD	None	Persistent cough
4 (004)	62	M	106	COPD	None	Haemoptysis
5 (005)	54	M	38	None	None	Persistent cough
6 (006)	61	M	141	None	None	Pneumonia
7 (007)	67	M	104	Asbestos exposure, COPD	None	Persistent cough
8 (008)	62	M	96	COPD	None	Haemoptysis
9 (009)	66	M	88	COPD	SCLC, chemotherapy or radiotherapy 8 years previously	Persistent cough
10 (010)	74	M	60	Asbestos exposure, COPD	NSCLC, pneumonectomy 2 years previously	Persistent cough, abnormal sputum cytology
11 (011)	75	M	80	COPD	NSCLC, lobectomy 2 years previously	Haemoptysis
12 (012)	61	M	60	None	NSCLC, lobectomy 3 years previously	Haemoptysis
13 (013)	53	F	96	None	NSCLC, lobectomy 6 months previously	CIS at resection margin
14 (014)	74	M	62	Asbestos exposure, COPD	NSCLC, lobectomy 6 months previously	CIS at resection margin
15 (015)	57	F	22	None	NSCLC, lobectomy 6 months previously	SD at the resection margin
16 (016)	60	M	40	COPD	NSCLC, lobectomy 6 months previously	Persistent cough
17 (017)	67	M	47	Asbestos exposure, COPD	SCLC, chemotherapy or radiotherapy 6 months previously	CIS at resection margin
18 (018)	62	M	48	COPD	NSCLC, lobectomy 6 months previously	Pneumonia
19 (019)	70	M	120	COPD	None	Persistent cough
20 (020)	54	M	45	None	None	Persistent cough
21 (021)	49	M	62	Asbestos exposure	None	Haemoptysis
22 (022)	60	M	0	Asbestos exposure	None	Persistent cough, abnormal sputum cytology

CIS, carcinoma in situ; COPD, chronic obstructive pulmonary disease; F, female; M, male; NSCLC, non-small-cell lung cancer; SCLC, small-cell lung cancer; SD, severe dysplasia. Patients are numbered from 1 to 22.

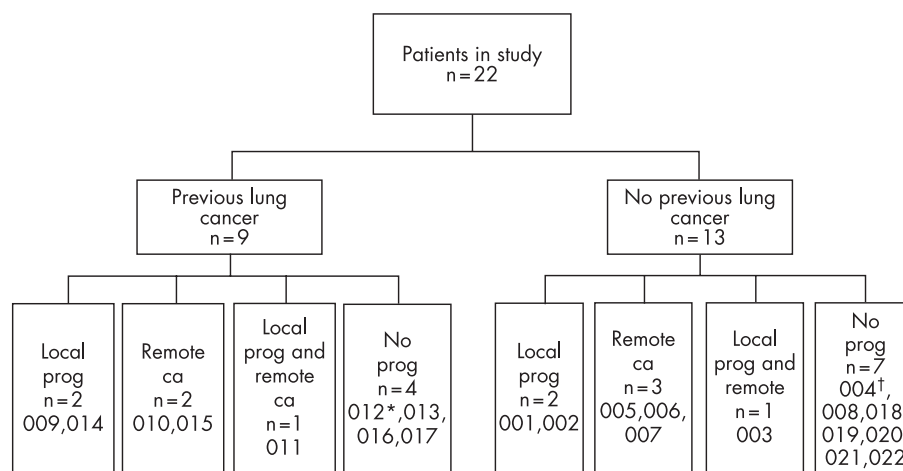

Figure 2 Distribution of histological outcomes. Of the 22 patients, 9 had previous lung cancer and 13 had no previous cancer. Each group is divided into (1) patients who showed local progression from a preinvasive lesion to carcinoma (local prog), (2) patients who developed a carcinoma at a site remote from the detectable preinvasive disease (remote ca), (3) patients with both local progression (local prog) and a remote carcinoma (remote ca) and (4) patients with no progression of their preinvasive disease. The numbers of each are shown in the lowest tier of boxes together with the patients' code numbers. Tables 1 and 2 give these cross-references with the study numbers. Those in *italics* are patients with low-grade lesions at study entry. As this study was closed, patient 012 (designated*) developed local progression to carcinoma; patient 004 (designated†) developed carcinoma at a remote site.

by independent histological review of their biopsy specimens, but regressed by the time of the initial fluorescence bronchoscopy.

Of the 36 high-grade lesions, six progressed to invasive squamous cell carcinoma at intervals ranging from 4 to 17 months, whereas seven lesions, including two lesions detected before study entry, appeared to regress to normal or to a lesser grade of dysplasia (fig 3). The remaining 23 lesions persisted with unchanged histology for 6–50 months, although follow-up ceased in 18 lesions when patients received treatments that might have affected their behaviour (table 3).

Seventeen low-grade lesions were detected in nine patients (fig 3). Three patients had synchronous high-grade lesions and the remaining six patients had only low-grade lesions. Twelve low-grade lesions were detected at study entry and five developed during surveillance at sites that had previously appeared normal. None progressed to invasive carcinoma, whereas 14 spontaneously regressed to normal. The remaining three lesions (all in the same patient) remained indolent, although follow-up ceased after 12 months as a result of deteriorating lung function.

Incidental lung cancers detected during surveillance

Five patients (all with high-grade lesions) developed incidental lung cancers at remote sites and were detected by computed tomography (fig 2, table 2). Three patients underwent surgery and were found to have squamous cell carcinomas. The remaining two patients developed mass lesions that were judged to be primary lung cancers on the basis of their appearance on computed tomography and PET, but a biopsy specimen could not be examined or removed surgically, and so a histological diagnosis was not obtained. None of the six patients with only low-grade lesions developed incidental cancers during surveillance.

Clinical outcomes in patients with invasive lung cancers

Eleven lung cancers were detected in nine patients, all of whom were known to have high-grade lesions (table 2). Although the risk of developing a lung cancer was negligible in patients with only low-grade lesions, it was estimated to be 33% at 1 year and 54% at 2 years in patients with high-grade lesions (fig 4).

All tumours were N0M0 at the time of diagnosis, and all were stage 1a with the exception of a patient with a primary tracheal tumour, which was stage 111b (patient 001 in table 2). It was possible to offer potentially curative treatment to all patients, with the exception of one who had previously undergone a pneumonectomy and who developed a second primary cancer in the periphery of the remaining lung (patient 010 in table 2). This patient received supportive care but has since died. Of the remaining 10 lung cancers in eight patients, four have recurred in four patients of whom three are dead. There is no evidence of recurrent disease in the remaining four patients after 14–60 months.

DISCUSSION

Our study supports the hypothesis that most of the high-grade preinvasive lesions do not progress to invasive carcinoma, but patients bearing these lesions are at extremely high risk of developing lung cancer (fig 4). Our findings also show the potential of surveillance with fluorescence bronchoscopy and computed tomography of the chest to detect lung cancers in such high-risk patients at early stages when treatment with curative intent is feasible.

Previous studies on preinvasive lesions have treated severe dysplasia and CIS because of concerns that a large proportion would progress to invasive carcinoma.^{7–10 15} In our study, treatment was withheld until there was histological or radiological evidence of progression to invasive carcinoma in order to evaluate their malignant potential as precisely as possible. Although the outcome of high-grade lesions was variable, only a minority progressed to invasive carcinoma in the first 2 years (fig 3). A similar proportion of high-grade lesions regressed to normal, whereas the remainder persisted with unchanged histology for long periods of time (fig 3). In addition, new lesions appeared during the course of surveillance, and it has not been possible to predict which lesion is destined to progress to invasive carcinoma from the initial histology.

These findings differ from those of Venmans *et al* and Breuer *et al*¹⁰ who reported that all CIS lesions progressed to squamous cell carcinoma. However, comparison between studies may be complicated by the classification of preinvasive

Table 2 Treatment and patient outcomes. Details of 11 lung cancers diagnosed in nine patients during the surveillance study

Patient code	Time to diagnosis (months)	Tumour site	Histology	How diagnosed	Stage	Treatment	Outcome after treatment
001	3 11	Trachea RUL	sq cell ca sq cell ca	FB: progressed from known CIS FB: progressed from new CIS	(C) T4N0M0 (C) T1N0M0	PDT Radical RT	Eradicated: no evidence of recurrence Progressive disease
002	15	LLL	sq cell ca	Clinical suspicion: progressed from known CIS	(S) T1N0M0	Surgery	Alive: no evidence of recurrent disease after 5 years
003	5	RML	sq cell ca	FB: progressed from known CIS	(C) T1N0M0	Radical RT (PDT unsuccessful)	Progressive disease
005	8	RUL	Not known	CT surveillance followed by PET:CT scan	(C) T1N0M0	Radical RT	Alive: no evidence of recurrence after 3 years
006	19	LLL	sq cell ca	CT surveillance, followed by PET scan	(S) T1N0M0	Surgery	Alive: no evidence of recurrence after 1 year
007	6	RUL	sq cell ca	CT surveillance, followed by PET scan	(S) T1N0M0	Surgery	Progressive disease Alive after 1 year
009	4	LUL	sq cell ca	FB: progressed from known CIS	(C) T1N0M0	PDT: refused surgery and ineligible for radical RT	Progressive disease
010	17	LLL	Not known	CT surveillance	(C) T1N0M0	Symptomatic: unfit for surgery/RT due to previous pneumonectomy	Progressive disease
011	14 14	LL lobectomy stump RLL	sq cell ca sq cell ca	FB: progressed from known CIS CT surveillance, followed by PET:CT scan	(C) T1N0M0 (S) T1N0M0	Radical brachytherapy Surgery	Eradicated: no recurrence after 1 year No evidence of recurrence after 1 year

(C), clinical staging and (S), surgical staging; CIS, carcinoma in situ; CT, computed tomography; FB, fluorescence bronchoscopy; LLL, left lower lobe; LUL, left upper lobe; PDT, photodynamic therapy; PET, positron emission tomography; RLL, right lower lobe; RML, right middle lobe; RT, radiotherapy; RUL, right upper lobe; sq cell ca, squamous cell carcinoma; TNM, tumour-node-metastasis. Staging is according to the international staging system.²

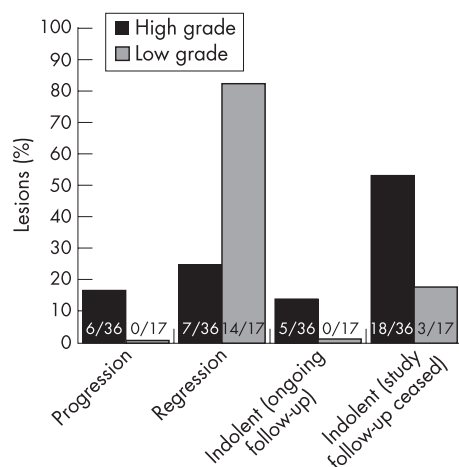

Figure 3 Outcomes of surveillance in 36 high-grade (black bars) and 17 low-grade (grey bars) preinvasive lesions. A large number of lesions persisted with unchanged histology during surveillance, although follow-up ceased in some of these patients when treatments were given to adjacent carcinomas that may have influenced their behaviour.

lesions. We have found that sequential biopsy specimens from the same site may be scored as severe dysplasia or CIS (unpublished observations). In addition to intraobservational and interobservational variation, there may also be morphological heterogeneity within lesions. Further, we found no difference in the outcomes of lesions classified as severe dysplasia or CIS at initial presentation.¹⁶ We therefore find it appropriate to group these two grades together.

In our study, no low-grade lesions progressed to carcinoma (fig 3) or to a higher grade (results not shown) unlike those

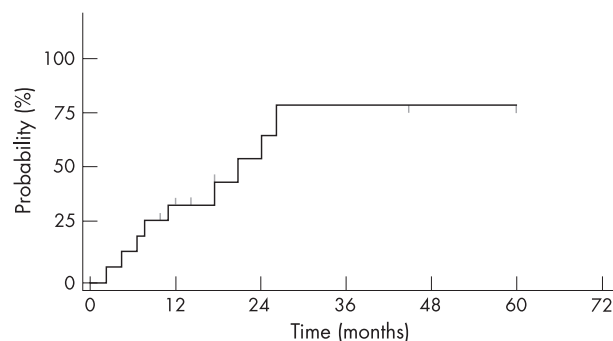

Figure 4 Kaplan-Meier plot indicating the estimated probability of invasive lung cancer developing at any site in the lungs of patients with high-grade lesions.

observed in the study by Breuer *et al*¹⁰ who described a 9% (6/64) progression rate for mild-moderate dysplasia followed up for a median of 21 months. The reasons for these discrepancies are unknown but could be elucidated in a large multicentre study with a longer follow-up.

Our study has two important limitations. Firstly, it has been assumed that preinvasive lesions in patients with previous histories of lung cancer behave similarly to those in patients with no such histories. Although there is no apparent difference between these two groups (fig 2), a larger study with a longer follow-up is needed to establish whether this assumption is correct. Secondly, it is assumed that biopsy specimens taken from preinvasive lesions do not influence the outcome of that lesion. However, it has been suggested that bronchial biopsies may completely remove some lesions.⁷ Although this possibility cannot be discounted, this is unlikely as most lesions appeared considerably larger than the area sampled by biopsy. This could

Table 3 Circumstances leading to the censorship of high-grade preinvasive lesions during surveillance

Patient identity code	Reasons for censorship	Preinvasive lesions affected (n)	Duration of surveillance (months)
007	Upper lobectomy for synchronous carcinoma in the same lobe	1	19
005	Radical external radiotherapy to synchronous carcinoma in the same lung	2	8
003	PDT to synchronous carcinoma in the same lung	3	6
003	Chemotherapy for recurrent cancer in the contralateral lung	1	10
002	Lower lobectomy for synchronous carcinoma in the same lung, with sleeve resection and reimplantation of the upper lobe after removing proximal preinvasive lesions	4	19
001	PDT to the adjacent synchronous carcinoma	1	4
014	Surgery to correct postoperative bronchial stricture with removal of lesion	1	11
010	Radical external radiotherapy to synchronous carcinoma in the same lung	4	22
011	Radical endobronchial radiotherapy to synchronous carcinoma in the same lung	1	20

PDT, photodynamic therapy.

Surveillance was discontinued in 18 high-grade preinvasive lesions when patients received treatment that might influence the outcome of the lesion. The duration of follow-up and the reasons for censorship are given for each patient.

be considered in a future study by using non-invasive techniques, such as endobronchial ultrasound and optical coherence tomography. It is likely, however, that treatment given to invasive carcinomas will have affected the behaviour of preinvasive lesions adjacent to these carcinomas. Follow-up data from these lesions were therefore censored at the time of treatment (table 3). Although a large proportion of data were discarded, our assessments of the behaviour of preinvasive lesions are consistent with the conclusions made by Auerbach *et al.*¹¹

Despite this relatively low rate of malignant progression of individual lesions (fig 3), we found that patients with high-grade lesions are at extremely high risk of developing invasive carcinoma (fig 4). This high risk is because of the multifocal distribution of lesions and the development of incidental cancers at remote sites within the lung. These findings are consistent with the "field cancerisation" concept, in which the entire bronchial epithelium is exposed to the carcinogenic effects of tobacco smoke and is therefore at risk of progressing to invasive carcinoma.¹⁷

The observation of multifocal disease and the large proportion of patients developing incidental cancers at remote sites within their lungs raises important questions as to how high-grade lesions and patients should be managed clinically. Treatment options presently include surgery and a variety of endobronchial treatments. Surgery undoubtedly provides the most effective method of eradicating lesions, but is associated with considerable morbidity and mortality, which is difficult to justify for a condition that may not necessarily progress to malignancy. Further, there is a risk that it may render the patient unfit for curative treatment if an invasive carcinoma subsequently develops within the remaining lung.

Endobronchial treatments have the advantage of conserving lung tissue and are used more widely. However, their efficacy is difficult to evaluate, given the unpredictable nature of high-grade lesions and the observation that patients with these lesions are just as likely to develop incidental cancers at remote sites within their lungs. Ultimately, systemic treatments aimed at preventing the progression to invasive carcinoma may be more appropriate for such a field-change disease.

Maintaining combined surveillance with computed tomography and bronchoscopy ensures that definitive treatment has been directed to the most appropriate site within the patient's airway and that incidental lung cancers have been diagnosed and treated early. Nevertheless, four of the eight patients developed metastatic disease despite receiving treatment with curative intent. Three cancers progressed from known preinvasive lesions (table 2), and it could be argued that preemptive treatment would have prevented this. However, three studies have reported high rates of tumour progression, ranging from 17% to 67%, despite endobronchial treatment,^{7 9 15} and underline the importance of conducting randomised controlled clinical trials to evaluate different treatment strategies.

The evidence of variable outcomes in preinvasive lesions also highlights the need to identify reliable markers of tumour progression. We have established an archive of blood, sputum and bronchoscopic specimens so that it is now possible to conduct molecular biological studies on histologically identical lesions with different clinical outcomes.¹⁸ In addition to identifying markers of disease progression, this study also provides new insights into the biology of the invasion process.

Although our main aim was to study the natural history of preinvasive lesions, the finding of such a high risk of lung cancer in patients with severe dysplasia and CIS suggests that the lesions have potential as disease biomarkers. The clinical value of fluorescence bronchoscopy may therefore lie in its

ability to identify patients at especially high risk of developing lung cancer by detecting these lesions. Although bronchoscopy is too invasive and time consuming to be developed as a screening tool, evidence suggests that patients with preinvasive lesions may be identified non-invasively with sputum cytometry.¹⁹ Screening with sputum cytometry, combined with surveillance, may therefore facilitate the diagnosis of lung cancers at earlier stages when curative treatment is feasible in high-risk groups.

ACKNOWLEDGEMENTS

We acknowledge the helpful comments of Professor S Spiro and Dr Allan Hackshaw during the preparation of this manuscript.

Authors' affiliations

Philip Jeremy George, Anindo K Banerjee, Geoff Laurent, Centre for Respiratory Research, Department of Medicine, University College London, London, UK

Catherine A Read, Department of Thoracic Medicine, University College London Hospitals, London, UK

Caoimhe O'Sullivan, University College London Hospitals, London, UK

Mary Falzon, Department of Histopathology, University College London Hospitals, London, UK

Francesco Pezzella, Nuffield Department of Clinical Laboratory Science, John Radcliffe Hospital, Oxford, UK

Andrew G Nicholson, Department of Histopathology, Royal Brompton Hospital, London, UK

Penny Shaw, Department of Radiology, University College London Hospitals, London, UK

Pamela H Rabbitts, Leeds Institute for Molecular Medicine, University of Leeds, St James's University Hospital, Leeds, UK

Funding: The work was supported by the University College London Hospitals Charitable Foundation. Karl Storz GmbH, Germany, supported the project with the unconditional loan and maintenance of the fluorescence bronchoscope. AKB was supported by a grant from the Ellermann Foundation. PHR was supported by MRC Programme grant number G9703123. FP was supported by Cancer Research UK.

Competing interests: None.

REFERENCES

- 1 Toms JR, ed. *CancerStats Monograph 2004*. London: Cancer Research UK, 2004.
- 2 Mountain CF. Revisions in the international system for staging lung cancer. *Chest* 1997;**111**:1710-17.
- 3 Bulzebruck H, Bopp R, Drings P, *et al*. New aspects in the staging of lung cancer: prospective validation of the international union against cancer TNM classification. *Cancer* 1992;**70**:1102-10.
- 4 Lam S, Kennedy T, Unger M, *et al*. Localization of bronchial intraepithelial neoplastic lesions by fluorescence bronchoscopy. *Chest* 1998;**113**:696-700.
- 5 Kennedy TC, Lam S, Hirsch F. Review of recent advances in fluorescent bronchoscopy in early localisation of central airway lung cancer. *Oncologist* 2001;**6**:257-62.
- 6 Banerjee AK, Rabbitts PH, George PJ. Are all high-grade preinvasive lesions premalignant, and should they all be treated? *Am J Respir Crit Care Med* 2002;**165**:1452-3.
- 7 Venmans BJ, van Boxem TJ, Smit EF, *et al*. Outcome of bronchial carcinoma in situ. *Chest* 2000;**117**:1572-6.
- 8 Bota S, Auliac JB, Paris C, *et al*. Follow-up of bronchial precancerous lesions and carcinoma in situ using fluorescence endoscopy. *Am J Respir Crit Care Med* 2001;**164**:1688-93.
- 9 Moro-Sibilot D, Fievet F, Jeanmart M, *et al*. Clinical prognostic indicators of high-grade pre-invasive bronchial lesions. *Eur Respir J* 2004;**24**:24-9.
- 10 Breuer RH, Pasic A, Smit EF, *et al*. The natural course of pre neoplastic lesions in bronchial epithelium. *Clin Cancer Res* 2005;**11**:537-43.
- 11 Auerbach O, Stout AP, Hammond EC, *et al*. Changes in bronchial epithelium in relation to cigarette smoking and in relation to lung cancer. *N Engl J Med* 1961;**265**:255-67.
- 12 Poirer PC, Williams DE, Bergstralh EJ, *et al*. Postsurgical stage I bronchogenic carcinoma: morbid implications of recurrent disease *Ann Thorac Surg* 1984;**38**:331-38.
- 13 Banerjee AK, Rabbitts PH, George J. Pre-invasive bronchial lesions: surveillance or intervention. *Chest* 2004;**125**:S95-6.
- 14 Travis WD, Colby TV, Corrin B, *et al*. *World Health Organization international histological classification of tumours. Histological typing of lung and pleural tumours*, 3rd edn. London: Springer, 1999.

- 15 **Deygas N**, Froudarakis M, Ozenne G, *et al*. Cryotherapy in early superficial bronchogenic carcinoma. *Chest* 2001;**120**:26–31.
- 16 **McCaughan F**, Banerjee AK, Nicholson AG, *et al*. Does the grade of pre-invasive bronchial lesion predict outcome? *Proc Am Thorac Soc* 2005;**2**:A118.
- 17 **Vauthey JN**, Walsh GL, Vlastos G, *et al*. Importance of field cancerisation in clinical oncology. *Lancet Oncol* 2000;**1**:15–16.
- 18 **Foster NA**, Banerjee AK, Xian J, *et al*. Somatic genetic changes accompanying lung tumour development. *Genes Chromosomes Cancer* 2005;**44**:65–75.
- 19 **Xing S**, Khanavkar B, Nakhosteen JA, *et al*. Predictive value of image cytometry for diagnosis of lung cancer in heavy smokers. *Eur Respir J* 2005;**25**:956–63.

LUNG ALERT

Increased systemic absorption of inhaled corticosteroids in asthmatics with better lung function

▲ Mortimer KJ, Harrison TW, Tang Y, *et al*. Plasma concentrations of inhaled corticosteroids in relation to airflow obstruction in asthma. *Br J Clin Pharmacol* 2006;**62**:412–19.

This study compared the pharmacokinetic profiles of four different inhaled corticosteroids in 30 subjects with asthma who had an FEV₁ ranging 36–138% predicted. Each subject inhaled doses of beclometasone, budesonide, fluticasone and mometasone in random order. Plasma concentrations of the drugs were monitored for 8 h. The primary endpoint was the relationship between the area under the plasma concentration–time curve (AUC) and percentage predicted FEV₁ (FEV₁%).

Budesonide had the shortest terminal half-life (2.6 h) and fluticasone the longest (5.7 h). The study showed significant relationships between FEV₁ percentage and AUC: the higher the FEV₁ percentage of the patient the higher the AUC for all four drugs. Correlation coefficients (r) for these relationships were beclometasone 0.37 (p = 0.05), budesonide 0.33 (p = 0.08), fluticasone 0.25 (p = 0.20) and mometasone 0.52 (p = 0.004). The absorption of the drugs were 1.3, 1.3, 1.4 and 2.2 times higher, respectively, at 100% predicted compared to 50% predicted FEV₁. Similar correlations were seen when AUC was compared with the percentage predicted peak expiratory flow. The relationships between FEV₁% and AUC were stronger when adjusted for age but weaker when adjusted for gender.

This study highlights the importance of reviewing doses of inhaled corticosteroids in those with improved lung function in order to prevent undesirable systemic effects.

A Saxena

Senior House Officer, Royal Free Hospital, London, UK; aks@doctors.org.uk