

THE AUTORADIOGRAPHIC LOCALIZATION OF PARAQUAT IN THE LUNG

D. B. WEBB

From the K.R.U.F. Institute of Renal Disease, Royal Infirmary, Cardiff

Received for publication December 13, 1979

Summary.—Paraquat poisoning in mammals results in a characteristic lung lesion manifested principally as progressive pulmonary fibrosis. Paraquat is actively concentrated into the lung but the site of uptake remains undefined. A method is described for the autoradiographic localization of paraquat. Preliminary evidence for the site of uptake implicates the bronchiolar epithelium.

PARAQUAT (1,1'-dimethyl,4,4'-dipyridium) is a major cause of mortality in human self-poisonings. Death either occurs acutely from multi-organ failure or may be delayed for days and follow progressive pulmonary fibrosis. Preceding the fibrosis there is loss of alveolar epithelium (Vijayaratnam and Corrin, 1971) and an associated loss of surfactant (Manktelow, 1967). Paraquat is actively taken up into the lung (Rose, Smith and Wyatt, 1974) and this may predispose to pulmonary damage. The early damage to epithelial tissue and the existence of an active uptake mechanism has implicated the alveolar membrane as the site of uptake. Active uptake has also been shown in isolated pulmonary cell cultures (Schmitt and Autor, 1978) but the *in vivo* site of uptake remains uncertain. Although autoradiographic investigation should answer this problem, efforts so far have been unsuccessful. This paper describes a simple technique for autoradiography of the lung with ^{14}C -paraquat.

MATERIALS AND METHODS

Rats.—Adult female specific-pathogen-free Fisher inbred rats weighing 200–250 g were donated by the M.R.C. Pneumoconiosis Unit, Llandough Hospital, Penarth.

Paraquat.—(Methyl ^{14}C) paraquat, sp. act. 100 $\mu\text{C}/\text{mg}$ (Radiochemicals, Amersham), was dissolved in 0.9% saline to give a dose of 1 $\mu\text{C}/\text{gm}$ live weight in 2 ml. ^{12}C -paraquat

dichloride (Imperial Chemical Industries, Central Toxicology Laboratory, Alderley Park) was likewise dissolved in 0.9% saline to the same concentration in 2 ml.

Injections and anaesthesia.—The rats were anaesthetized with i.p. chloral hydrate (36 mg/100 g live weight) for nephrectomy. Paraquat was injected i.p. No inhalation anaesthesia was used.

Autoradiographic development.—Sections were mounted on A.R. 10 stripping emulsion (Kodak Ltd, Hemel Hempstead) and developed in individual light tight containers at -70° for 14 weeks.

Experimental design.—Paraquat is rapidly excreted by the mammalian kidney unless renal failure secondary to paraquat intoxication supervenes (Davies, Hawksworth and Bennett, 1977). Accordingly when attempting autoradiography it is essential to induce renal failure or the small amount of isotopic paraquat will be rapidly excreted.

Renal failure was achieved by bilateral nephrectomy. Twenty-four h later ^{14}C -(methyl) paraquat was administered to one animal (250 μC total) and the same dose/g ^{12}C -paraquat to a second rat as a control. After a further 24 h the rats were killed by stunning, their chests opened at once and 3mm cubes of lung removed and snap-frozen in isopentane cooled in liquid N_2 .

Autoradiographs were then prepared according to the technique of Appleton (1964) except that emulsion for preparing coated coverslips was floated out on fresh distilled water containing sucrose 20 g/l and KBr 0.01 g/l (Kodak Data Booklet).

RESULTS

The autoradiographs obtained are shown in Figs 1–4.

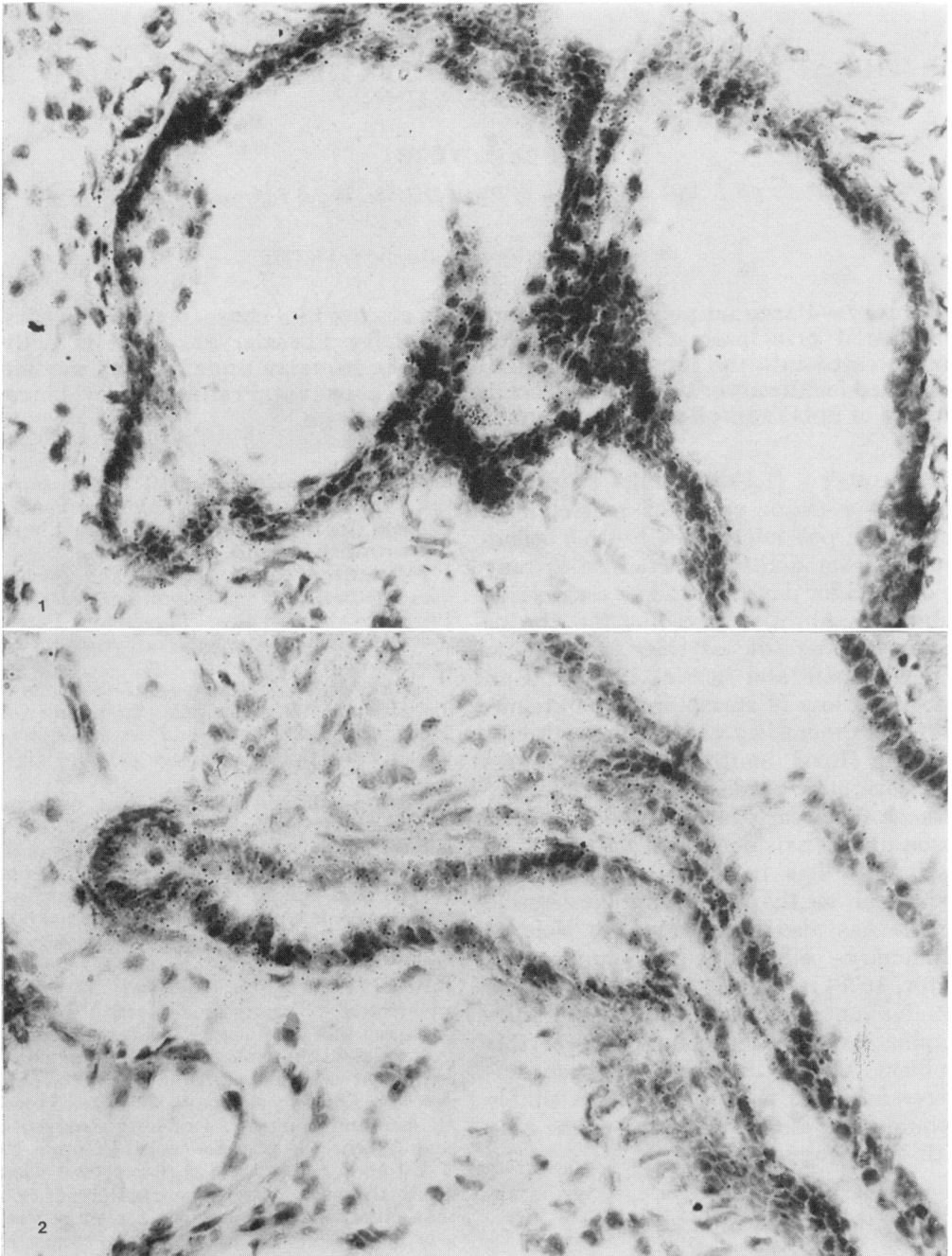

FIG. 1.—Autoradiographic development overlies the bronchiolar mucosa and is absent from surrounding tissue. $\times 80$.

FIG. 2.—Autoradiographic development is most intense over the bronchiolar mucosa. Some uptake is visible in adjacent tissue but not in alveoli (cf. Fig. 4). $\times 80$.

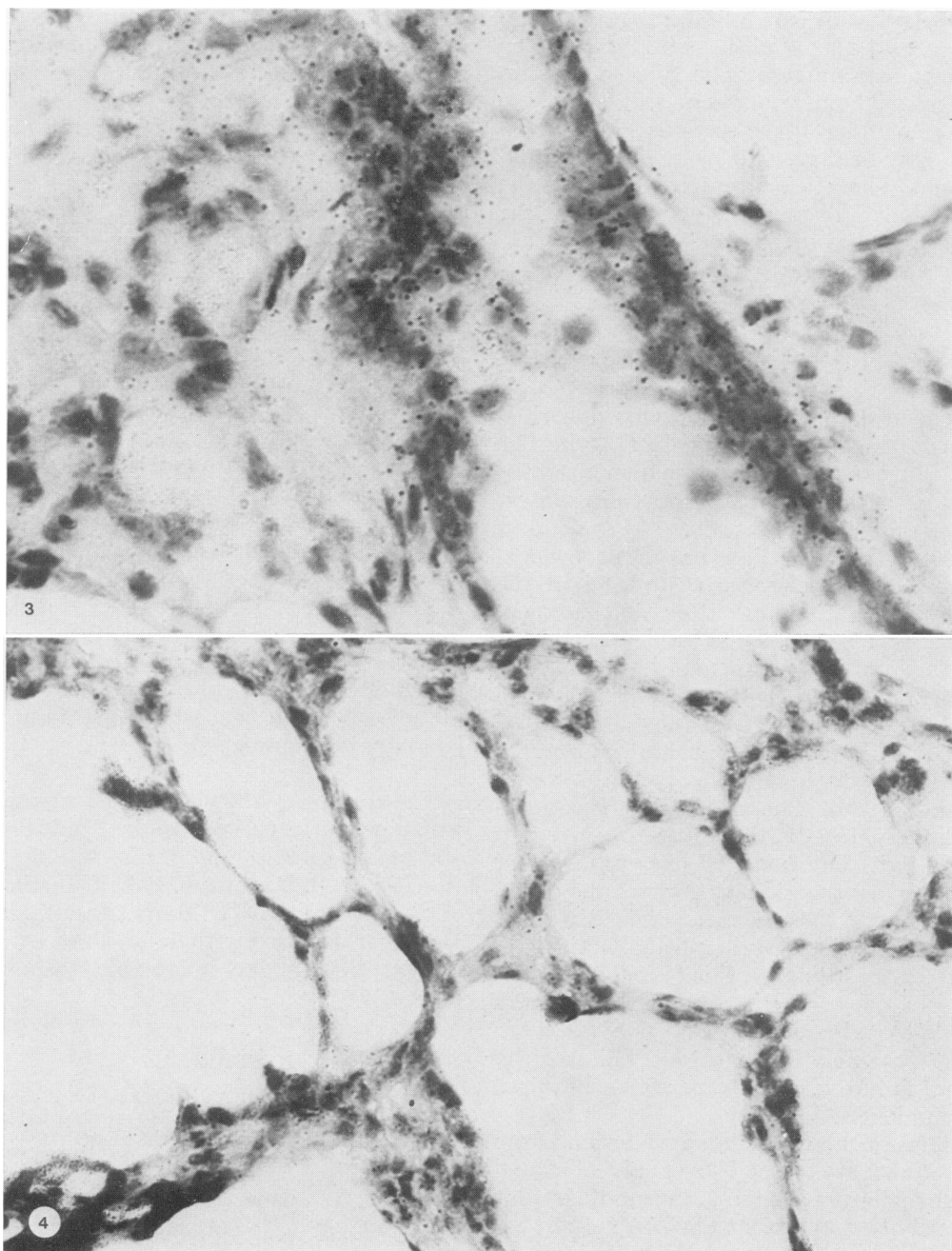

FIG. 3.—Higher magnification shows that autoradiographic development is principally related to the bronchiolar mucosa. $\times 128$.

FIG. 4.—Autoradiograph: stippling is absent over the alveolar walls. $\times 80$.

Distribution of autoradiographic development is almost confined to the bronchiolar mucosa. This is seen both in tangential and transverse sections. Over the remainder of the sections silver grains are very scanty. The control autoradiographs show no development of the emulsion. The presence or absence of the early changes of paraquat poisoning cannot be determined from these sections prepared from snap-frozen tissue.

DISCUSSION

The distribution demonstrated here is at the single time interval of 24 h. The relevance of the distribution demonstrated to that occurring in fatal poisonings must be examined.

Although attention has been concentrated on the changes that occur in the alveolar epithelium after intoxication, changes also occur in the bronchiolar epithelium (Vijayaratham and Corrin, 1971; Smith and Heath, 1974a,b; Etherton and Gresham, 1979). In the rat the LD₅₀ of paraquat *via* the i.p. route is 19 mg/kg body wt (Clark, McElligott and Werbenblurst, 1966). The dose from the autoradiographic label amounts to 10 mg/kg body wt. Paraquat is excreted almost entirely *via* the kidneys (Daniel and Gage, 1966) and in these nephrectomized animals the circulating level will be artificially high. Accordingly this model mimics closely the clinical situation that usually leads to pulmonary disease (Davies *et al.*, 1977), namely intoxication followed by renal failure leading to persistently raised serum levels.

Thus, although pulmonary lesions from paraquat are spread over alveolar and bronchiolar epithelium, autoradiographic distribution appears to be confined to the bronchioles. This may relate to the increased mass of bronchiolar epithelium when compared to the flattened alveolar epithelium, thus permitting a greater mass of radioactive material to be apposed to the emulsion.

Pulmonary epithelium damaged by

paraquat rapidly shows ultrastructural changes suggesting failure of metabolic function (Sykes, Purchase and Smith, 1977). If the alveolar epithelium rapidly takes up paraquat and is killed, the label will diffuse away. However, lung slices continue to take up paraquat at a time when such changes are evident (Rose and Smith, 1977) and, although patchiness of the lesions may permit this paradox, uptake and secretion by the bronchiolar mucosa into the bronchiole explains both this apparent contradiction and the autoradiographic distribution. Concentration of paraquat within the bronchiole will permit a rise in lung concentrations without a marked rise in intracellular concentration and destruction of the concentrating cells. Subsequently the epithelium around the bronchiole and alveolus will be damaged.

Further work is required to elucidate the time course of events and study ultrastructural changes simultaneously with autoradiographic localization. This technique provides a tool whereby this problem may be approached.

The author acknowledges the financial assistance of Imperial Chemical Industries and wishes to thank Professor A. W. Asscher, Hon. Director K.R.U.F. Institute of Renal Disease, Dr B. H. Davies and Dr M. D. Smith for their assistance and Mr D. Bryant for invaluable technical help.

REFERENCES

- APPLETON, T. C. (1964) Autoradiography of soluble labelled compounds. *J. Roy. Microsc. Soc.*, **83**, 277.
- CLARK, D. G., McELLIOTT, T. F. & WERBENBLURST, E. (1966) The Toxicity of Paraquat. *Br. J. Indust. Med.*, **23**, 126.
- DANIEL, J. W. & GAGE, J. C. (1966) Absorption and Excretion of Diquat and Paraquat in Rats. *Br. J. Indust. Med.*, **23**, 126.
- DAVIES, D. S., HAWKSWORTH, G. M. & BENNETT, P. N. (1977) Paraquat Poisoning. *Proc. Eur. Soc. Toxicol.*, **18**, 21.
- ETHERTON, J. E. & GRESHAM, G. A. (1979) Early Bronchiolar Damage following Paraquat Poisoning in Mice. *J. Path.*, **128**, 21.
- KODAK DATA BOOKLET, S.C.10. Pub. Kodak Ltd., Hemel Hempstead, Herts.
- MANKTELOW, B. W. (1967) The Loss of Pulmonary

- Surfactant in Paraquat Poisoning: A Model for the Study of the Respiratory Distress Syndrome. *Br. J. exp. Path.*, **48**, 366.
- ROSE, M. S. & SMITH, L. L. (1977) *Biochemical Mechanisms of Paraquat Toxicity*. London & New York: Academic Press. p. 71.
- ROSE, M. S., SMITH, L. L. & WYATT, I. (1974) Evidence for Energy dependent Accumulation of Paraquat into Rat Lung. *Nature*, **252**, 314.
- SCHMITT, S. L. & AUTAR, A. P. (1978) The Accumulation of Paraquat and Diquat by Isolated Lung Cells. *Pharmacology*, **20**, Abstract 272.
- SMITH, P. & HEATH, D. (1974a) The Pathogenesis and Structure of Paraquat induced Pulmonary Fibrosis in Rats. *J. Path.*, **114**, 57.
- SMITH, P. & HEATH, D. (1974b) The Ultrastructure and Time Sequence of the Early Stages of Paraquat Lung in Rats. *J. Path.*, **114**, 177.
- SYKES, B. I., PURCHASE, I. F. H. & SMITH, L. L. (1977) Pulmonary Ultrastructure after Oral and Intravenous Dosage of Paraquat to Rats. *J. Path.* **121**, 233.
- VIJAYARATNAM, G. S. & CORRIN, B. (1971) Experimental Paraquat Poisoning: A Histological and Electron-optical Study of the Changes in the Lung. *J. Path.*, **103**, 123.