

Authors' affiliations

Bruno Scheller, Michael Böhm, Klinik für Innere Medizin III, Universitätsklinikum des Saarlandes, Homburg/Saar, Germany
Ulrich Speck, Abt. für Radiologie, Charité Mitte, Berlin, Germany

Conflict of interest: Dr Speck and Dr Scheller report being co-inventors on a patent application for various methods of inhibiting restenosis, which was submitted by Charité University Hospital in Berlin. Dr Speck reports serving as consultants to Schering AG, Berlin

REFERENCES

- 1 **Lincoff AM**, Topol EJ, Ellis SG. Local drug delivery for the prevention of restenosis. Fact, fancy and future. *Circulation* 1994;**90**:2070–82.
- 2 **Kuntz RE**, Baim DS. Prevention of coronary restenosis: the evolving evidence base for radiation therapy. *Circulation* 2000;**101**:2130–3.
- 3 **Waksman R**. Late thrombosis after radiation. Sitting on a time bomb. *Circulation* 1999;**100**:780–2.
- 4 **Morice MC**, Serruys PW, Sousa JE, *et al*. A randomized comparison of a sirolimus-eluting stent with a standard stent for coronary revascularization. *N Engl J Med* 2002;**346**:1773–80.
- 5 **Heldman AW**, Cheng L, Jenkins GM, *et al*. Paclitaxel stent coating inhibits neointimal hyperplasia at 4 weeks in a porcine model of coronary restenosis. *Circulation* 2001;**103**:2289–95.
- 6 **Fattori R**, Tommaso P. Drug-eluting stents in vascular intervention. *Lancet* 2003;**361**:247–49.
- 7 **Iakovou I**, Schmidt T, Bonizzoni E, *et al*. Incidence, predictors, and outcome of thrombosis after successful implantation of drug-eluting stents. *JAMA* 2005;**293**:2126–30.
- 8 **Pfisterer M**, Brunner-La Rocca HP, Buser PT, BASKET-LATE Investigators, *et al*. Late clinical events after clopidogrel discontinuation may limit the benefit of drug-eluting stents: an observational study of drug-eluting versus bare-metal stents. *J Am Coll Cardiol* 2006;**48**:2584–91.
- 9 **Bavry AA**, Kumbhani DJ, Helton TJ, *et al*. Late thrombosis of drug-eluting stents: a meta-analysis of randomized clinical trials. *Am J Med* 2006;**119**:1056–61.
- 10 **Nordmann AJ**, Briel M, Bucher HC. Mortality in randomized controlled trials comparing drug-eluting vs. bare metal stents in coronary artery disease: a meta-analysis. *Eur Heart J* 2006;**27**:2784–814.
- 11 **Hwang CW**, Wu D, Edelman ER. Physiological transport forces govern drug distribution for stent-based delivery. *Circulation* 2001;**104**:600–5.
- 12 **Axel DJ**, Kunert W, Goggelmann C, *et al*. Paclitaxel inhibits arterial smooth muscle cell proliferation and migration in vitro and in vivo using local drug delivery. *Circulation* 1997;**96**:636–45.
- 13 **Iofina E**, Langenberg R, Blindt R, *et al*. Polymer-based paclitaxel-eluting stents are superior to nonpolymer-based paclitaxel-eluting stents in the treatment of de novo coronary lesions. *Am J Cardiol* 2006;**98**:1022–7.
- 14 **Joner M**, Finn AV, Farb A, *et al*. Pathology of drug-eluting stents in humans: delayed healing and late thrombotic risk. *J Am Coll Cardiol* 2006;**48**:193–202.
- 15 **van der Giessen WJ**, Lincoff AM, Schwartz RS, *et al*. Marked inflammatory sequelae to implantation of biodegradable and nonbiodegradable polymers in porcine coronary arteries. *Circulation* 1996;**94**:1690–7.
- 16 **Virmani R**, Guagliumi G, Farb A, *et al*. Localized hypersensitivity and late coronary thrombosis secondary to a sirolimus-eluting stent: should we be cautious? *Circulation* 2004;**109**:701–5.
- 17 **Moses JW**, Leon MB, Popma JJ, *et al*. Sirolimus-eluting stents versus standard stents in patients with stenosis in a native coronary artery. *N Engl J Med* 2003;**349**:1315–23.
- 18 **Herdeg C**, Oberhoff M, Baumbach A, *et al*. Local paclitaxel delivery for the prevention of restenosis: biological effects and efficacy in vivo. *J Am Coll Cardiol* 2000;**35**:1969–96.
- 19 **Hou D**, Rogers PJ, Toleikis PM, *et al*. Intrapericardial paclitaxel delivery inhibits neointimal proliferation and promotes arterial enlargement after porcine coronary overstretch. *Circulation* 2000;**102**:1575–81.
- 20 **Mori T**, Kinoshita Y, Watanabe A, *et al*. Retention of paclitaxel in cancer cells for 1 week in vivo and in vitro. *Cancer Chemother Pharmacol* 2006;**58**:665–72.
- 21 **Scheller B**, Speck U, Romeike B, *et al*. Contrast media as a carrier for local drug delivery: successful inhibition of neointimal proliferation in the porcine coronary stent model. *Eur Heart J* 2003;**24**:1462–7.
- 22 **Scheller B**, Speck U, Schmitt A, *et al*. Addition of paclitaxel to contrast media prevents restenosis after coronary stent implantation. *J Am Coll Cardiol* 2003;**42**:1415–20.
- 23 **Scheller B**, Speck U, Abramjuk C, *et al*. Paclitaxel balloon coating – a novel method for prevention and therapy of restenosis. *Circulation* 2004;**110**:810–4.
- 24 **Speck U**, Scheller B, Abramjuk C, *et al*. Restenosis inhibition by non-stent-based local drug delivery: comparison of efficacy to a drug eluting stent in the porcine coronary overstretch model. *Radiology* 2006;**240**:411–8.
- 25 **Kipshidze N**, Dangas G, Tsapenko M, *et al*. Role of endothelium in modulating neointimal formation. Vasculoprotective approaches to attenuate restenosis after percutaneous coronary interventions. *J Am Coll Cardiol* 2004;**44**:733–9.
- 26 **Friedrich EB**, Walenta K, Scharlau J, *et al*. CD34-/CD133+/VEGFR-2+ endothelial progenitor cell subpopulation with potent vasoregenerative capacities. *Circ Res* 2006;**98**:e20–5.
- 27 **Scheller B**, Hehrlein C, Bocksch W, *et al*. Treatment of in-stent restenosis with a paclitaxel-coated balloon catheter. *New Engl J Med* 2006;**355**:2113–24.
- 28 **Kastrati A**, Mehilli J, von Beckerath N, ISAR-DESIRE Study Investigators, *et al*. Sirolimus-eluting stent or paclitaxel-eluting stent vs balloon angioplasty for prevention of recurrences in patients with coronary in-stent restenosis: a randomized controlled trial. *JAMA* 2005;**293**:165–71.

IMAGES IN CARDIOLOGY

A case of surgical treatment of severe high blood pressure in an adult

A 24-year-old man, asymptomatic, was referred for a diagnosis of high blood pressure (190/100 mm Hg). Pulses in the femoral arteries were weak, and the blood pressure was astonishingly low in the inferior limbs (80/40 mm Hg).

Transthoracic echocardiography confirmed the findings of the electrocardiogram. There was left ventricular hypertrophy, but also an aspect of coarctation with very high velocities in the aortic isthmus (>2.5 m/s). This was confirmed by transoesophageal echography and by computed tomographic angiography, with three-dimensional reconstruction showing complete interruption at the aortic isthmus with aortic arch hypoplasia and a large number of developed collateral arteries (panel A).

A surgical treatment was performed for severe high blood pressure despite pharmacological treatments in a young adult.

A median sternotomy was performed, associated with a left thoracotomy in the fourth intercostal space to expose the descending thoracic aorta. Firstly, to preserve the intercostal arteries (>0.6 cm diameter), the distal end of the Dacron graft was sewn laterally on the descending aorta. Under deep hypothermia and circulatory arrest, we then patched the arch hypoplasia with the proximal end of



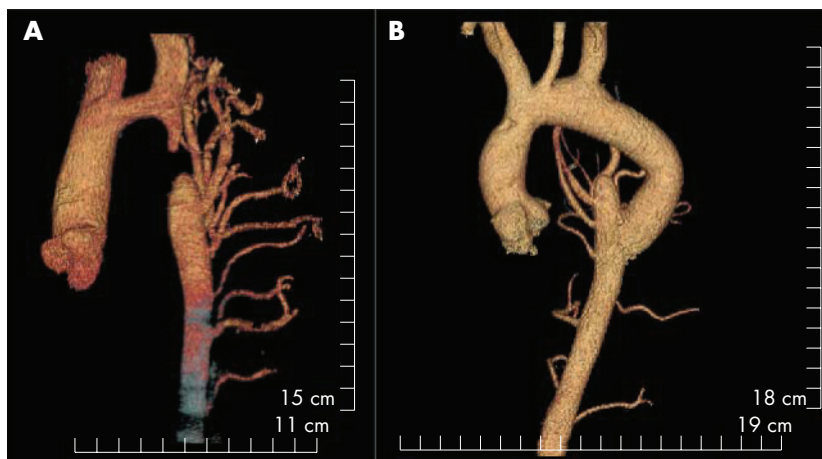

Angiographic computed scan was performed 10 days after and showed a good permeability of the aortic graft and preserved collateral arteries.

One month later, the patient is doing well and the blood pressure has stabilised at around 110/60 mm Hg. The only treatment is aspirin 75 mg/day and bisoprolol 10 mg/day.

R Gervais, E Donal, F E L Ouardi, J-P Verhoye
 erwan.donal@chu-rennes.fr
 doi: 10.1136/hrt.2006.093005