

The role of rubella in the etiology of supravulvular aortic stenosis

DENNIS J. VINCE, M.D., F.R.C.P.[C], Vancouver, B.C.

Summary: *The possibility of an etiological relationship between rubella embryopathy and sporadic forms of supravulvular aortic stenosis is considered. A case is presented of a patient with rubella embryopathy and supravulvular aortic stenosis associated with pulmonary valvular and peripheral pulmonary artery stenosis, bicuspid aortic valve, aortic valve stenosis and subendothelial myocardial fibrosis. A review of the literature revealed many clinical and pathological features common to both syndromes. The hypothesis that rubella virus produced germ-cell mutation and subsequent persistence of rubella in the zygote produced further fetal damage is presented to explain these observations.*

Williams, Barratt-Boyes and Lowe¹ were the first to describe the association of supravulvular aortic stenosis, mental deficiency and peculiar facies. On the other hand, supravulvular aortic stenosis may be associated with normal facies and intelligence and may occur in sporadic or familial forms.²⁻⁸

There is an overlapping of the clinical features of some patients in these two groups. Patients with supravulvular aortic stenosis may have normal intelligence and characteristic facial and somatic features of the syndrome.⁹ Furthermore, such patients may have several siblings similarly affected.¹⁰

Beuren *et al.*¹¹ observed multiple peripheral pulmonary artery stenoses in their patients. These lesions were subsequently described in the familial form of supravulvular aortic stenosis associated with

normal intelligence and normal appearance.¹² Peripheral pulmonary artery stenosis is therefore a feature in common of the two major but overlapping groups of patients with supravulvular aortic stenosis.

Garcia *et al.*¹³ observed the association of infantile hypercalcemia and the supravulvular aortic stenosis syndrome. This is not present in all cases and the relationship has not been established as causal.

Varghese, Izukawa and Rowe¹⁴ reported a patient with rubella embryopathy, patent ductus arterio-

sus, peripheral pulmonary artery stenosis and supravulvular aortic stenosis. The present report describes a patient with rubella embryopathy syndrome and supravulvular aortic stenosis associated with pulmonary valvular and peripheral pulmonary artery stenosis, bicuspid aortic valve, aortic valvular stenosis and subendothelial myocardial fibrosis (Fig. 1).

Case report

This infant girl was the first child of normal, healthy young parents. The father's brother had tetralogy of Fallot. The mother developed the typical rash and illness of rubella four days before her last normal menstrual period. The child was born at term. The birth weight was 2400 g. A cardiac murmur, bilateral microphthalmos and congenital cataracts were observed in the neonatal period. The infant failed to thrive and was given digoxin.

At 8 months of age the child weighed 6050 g. (25th percentile*). The facial appearance was normal

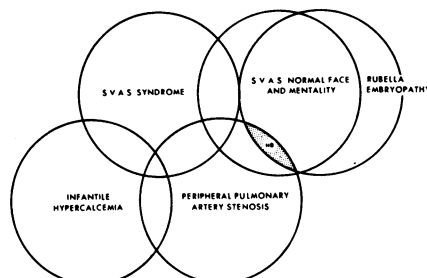

FIG. 1—Diagram illustrating the relationship of supravulvular aortic stenosis (S.V.A.S.) syndrome, peripheral pulmonary artery stenosis, infantile hypercalcemia, rubella embryopathy and familial supravulvular aortic stenosis to the patient H.B.

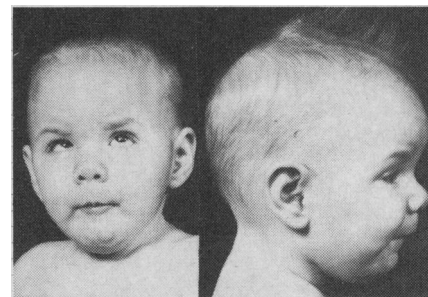

FIG. 2—Patient H.B., aged 8 months. The facial appearance is normal apart from bilateral microphthalmos and cataracts.

*The Children's Medical Center, Boston. Anthropometric chart.

Presented at the Annual Meeting of the Canadian Cardiovascular Society, Montreal, October 24, 1970.

DENNIS J. VINCE, M.D., F.R.C.P.[C], Department of Paediatrics, University of British Columbia, Vancouver, British Columbia. Reprint requests to: Dr. Dennis J. Vince, Department of Paediatrics, University of British Columbia, 715 West 12th Avenue, Vancouver 9, B.C.

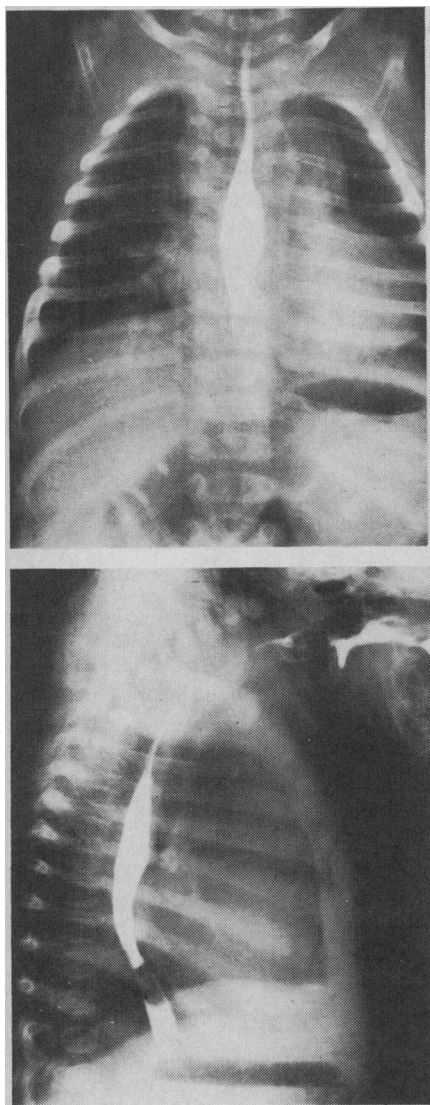

FIG. 3—Chest roentgenogram of H.B. at 8 months of age. (a) Anteroposterior and (b) lateral views with barium swallow.

apart from bilateral microphthalmos and cataracts (Fig. 2). The eye le-

H.B. Age: 1 year
50 Speed Full Standard

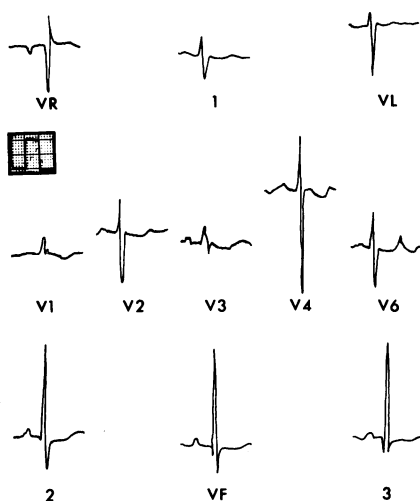

FIG. 4—Electrocardiogram of H.B. at 1 year of age (50 speed, full standard). For interpretation see text.

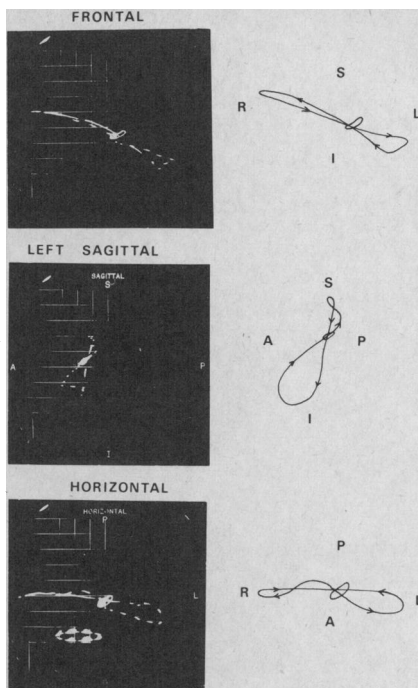

FIG. 5—Frank vectorcardiogram of H.B. at 8 months of age. For interpretation see text.

sions were characteristic of those found in rubella embryopathy syndrome. There was no cyanosis; a systolic thrill was palpable over the precordium and there was a heaving apex beat; the pulmonary component of the second heart sound was moderately accentuated, and the two components of the second heart sound were well split in all phases of respiration. The aortic component of the second heart sound was softened. A harsh, delayed ejection systolic murmur was audible at the base. A faint, early diastolic murmur was audible down the left sternal border. The femoral arterial pulses were palpable and the blood pressure was 80 mm. Hg systolic in both arms and the left leg. The liver edge was palpable 2 cm. below the right costal margin in the anterior axillary line.

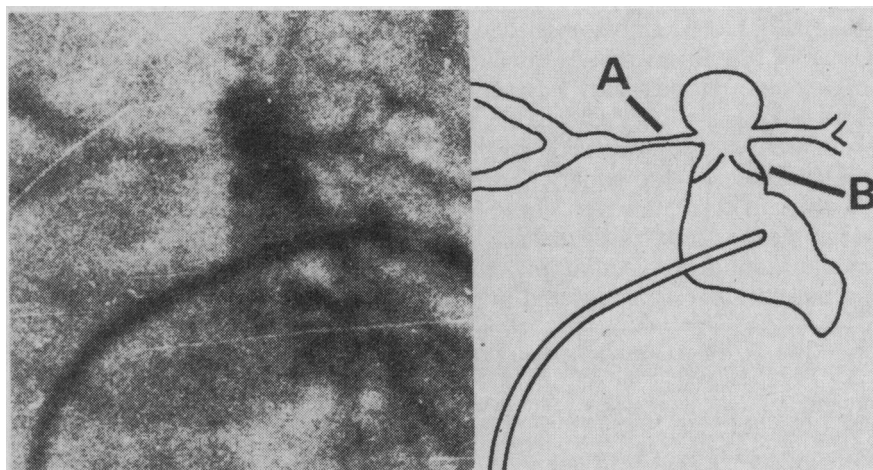

FIG. 6—Single frame cine angiogram anteroposterior view demonstrating (a) stenosis of the pulmonary arteries and (b) pulmonary valvular stenosis.

The chest roentgenogram with barium in the esophagus showed evidence of right ventricular prominence, a left aortic arch and lung vascular markings which were at the upper limit of normal (Fig. 3). The electrocardiogram demonstrated a combined right and left ventricular hypertrophy pattern, with S-T segment and T-wave changes (Fig. 4). The Frank lead vectorcardiogram suggested combined right and left ventricular hypertrophy with discordant T-wave loops (Fig. 5).

The urinalysis was normal, hemoglobin 12.3 g., serum calcium 10.5 mg., and serum phosphate 4.3 mg. per 100 ml. Rubella antibodies (H.I.) at age 8 months: in the patient 1:512, in the mother 1:2048. Viral cultures of lens material from the right eye and stool showed no growth.

Chromosome studies were not done. Dermatoglyphic patterns of the patient's hands showed bilateral distal displaced axial triradii, bilateral ulnar loops in hypothenar areas of the palms and a simian crease in the left palm.

Cardiac catheterization studies performed at 8 months of age demonstrated pulmonary valvular stenosis and stenosis of the right and left pulmonary arteries distal to the bifurcation associated with post-stenotic dilatation (Fig. 6). In addition there was a bicuspid aortic valve and aortic valvular and supravalvular stenosis (Fig. 7). The withdrawal tracings from left ventricle to ascending aorta demonstrated significant hemodynamic gradients at both valvular and supravalvular levels (Fig. 8).

The patient died rather suddenly after a brief illness at 22 months of age. Necropsy confirmed the cardiovascular diagnosis and, in addition, demonstrated evidence of chronic pulmonary congestion and histological changes in the myocardium, par-

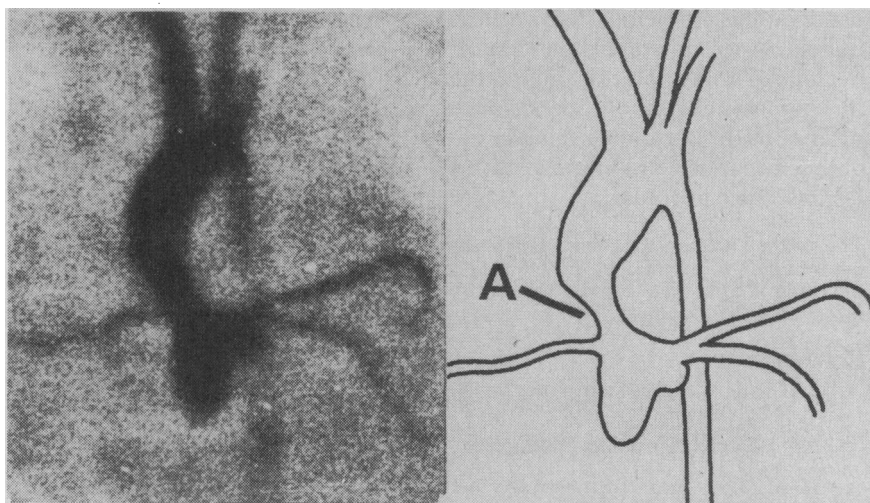

FIG. 7—Single frame cine angiogram anteroposterior view demonstrating aortic valve stenosis, bicuspid aortic valve and supravalvular aortic stenosis (A).

ticularly in the left ventricular myocardium. Marked thickening of the endothelium with histological evidence of recent and healed lamellar subendocardial myocardial infarctions was demonstrated (Fig. 9). This myocardial damage was not present in the subpericardial layers of myocardium. Fibrosis was concentrated in the inner one-third of the myocardium (Fig. 10).

Discussion

This patient demonstrated the clinical and pathological features of rubella embryopathy and of supravalvular aortic stenosis. Subendocardial fibrosis and endothelial thickening have not been observed previously in association with either rubella embryopathy or supravalvular aortic stenosis. In the presence of moderate aortic valvular and supravalvular stenosis the degree of fibrosis is rather severe and raises the possibility of there being an additional, unidentified contributing factor.

A review of the literature discloses a remarkable overlapping of the clinical and cardiovascular

findings in the cases with supravalvular aortic stenosis and rubella embryopathy. The low birth weight for gestational age and failure to thrive, so commonly observed in infants with rubella embryopathy, have also been described in supravalvular aortic stenosis.^{11, 15-17} Peripheral pulmonary artery stenoses are frequently observed in both groups.^{11, 12, 18, 19} Myocardial fibrosis has been observed in several patients with supravalvular aortic stenosis,^{3, 20} and myocardial damage from viral myocarditis in rubella syndrome has also been documented.^{21, 22} Multiple segmental arterial vascular lesions affecting the aorta, renal arteries and coronary arteries are known to occur with rubella embryopathy syndrome.²³ Similar lesions also occur in association with supravalvular aortic stenosis.^{17, 24, 25} Moreover, there is a remarkable histological similarity in the arterial lesions.^{14, 26} Associated congenital heart malformations such as patent ductus arteriosus,²⁷ coarctation of the aorta,²⁷ ventricular sep-

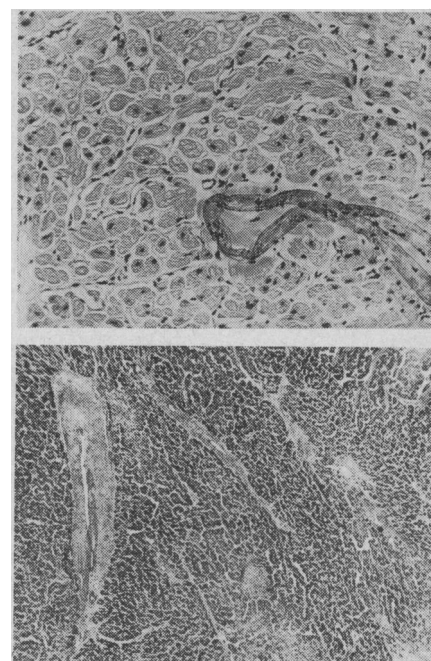

FIG. 10—(a) High power and (b) low power photomicrographs, Masson's trichrome stain. Inner third of left ventricular myocardium demonstrating extensive fibrosis.

tal defect,^{5, 27} aortic stenosis,^{27, 29} pulmonary valve stenosis²⁴ and mitral valve thickening^{30, 31} have been observed in association with both rubella embryopathy and supravalvular aortic stenosis.^{30, 32}

It is possible that the patient we observed developed both supravalvular aortic stenosis and rubella embryopathy as a matter of chance. However, the overlapping of the clinical and pathological findings in these two syndromes as described in the literature suggests that there may be a causal relationship between the two, common to both syndromes.

Another explanation is that rubella alone produced all the lesions. If this were the case, then rubella must be capable of producing all the lesions evident in the familial form of supravalvular aortic stenosis, and this would be rather difficult to accept.

It is generally accepted that the familial form of supravalvular aortic stenosis is the result of genetic abnormalities showing an autosomal dominant mode of inheritance with reduced penetrance and variable manifestations.³³ On the other hand, the etiology of sporadic cases is unknown. It is possible that a germ cell mutation could result in a chromosomal aberration and an individual with the phenotype of the familial

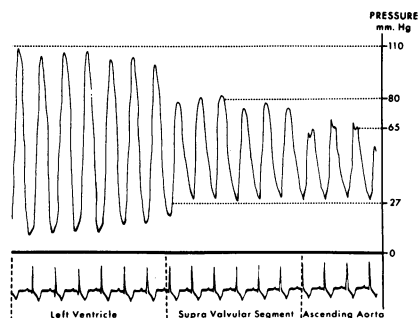

FIG. 8—Withdrawal pressure tracing from left ventricle to ascending aorta demonstrating hemodynamic gradients at aortic valvular and supravalvular levels.

FIG. 9—Photomicrograph (H. and E. stain) of left ventricular myocardium demonstrating thickening of the endothelium and lamellar subendocardial myocardial infarctions both recent and healed.

form of supravascular aortic stenosis.

This hypothesis is attractive in accounting for our case, since the mother contracted rubella before conception and rubella is known to be capable of producing chromosomal defects.^{34, 35} Furthermore, the abnormal dermatoglyphic findings suggest a disturbance in genetic control.²⁸

If we do postulate that rubella produced a germ cell mutation and that genetic factors were subsequently responsible for the development of the supravascular aortic stenosis, then we must also postulate that rubella virus persisted in the zygote and produced the other manifestations of rubella embryopathy demonstrated in our patient. This hypothesis would be supported if it could be shown that during rubella epidemics there was an increased incidence of children born with supravascular aortic stenosis. If this hypothesis can be proved, the search for viruses which are capable of producing human malformations must be conducted in both parents and cover the interval before conception.

Résumé

Le rôle étiologique éventuel de la rubéole dans la sténose aortique supravalaire

L'auteur envisage la possibilité d'une relation étiologique entre une embryopathie rubéoleuse et les formes sporadiques de la sténose aortique supravalaire. Il présente le cas d'un malade démontrant cette dualité pathologique accompagnée de sténose de la valvule pulmonaire et de l'artère pulmonaire périphérique, de la valvule aortique bicuspidée, de sténose de la valvule aortique et de fibrose subendothéliale du myocarde. Une revue de la littérature pertinente a permis de mettre en évidence que plusieurs de ces caractéristiques cliniques et pathologiques sont communes aux deux syndromes. Pour tenter d'expliquer ces

observations, il émet l'hypothèse que le virus rubéoleux peut avoir déclenché une mutation génétique du gamète et que la persistance ultérieure de la rubéole dans le zygote peut avoir provoqué d'autres lésions chez le fœtus.

The author wishes to acknowledge the contribution of Dr. G. B. Elliott in his interpretation of the myocardial histology.

References

1. WILLIAMS, J. C., BARRATT-BOYES, B. G. AND LOWE, J. B.: *Circulation*, 24: 1311, 1961.
2. CHEU, S., FIESE, M. J. AND HATAYAMA, E.: *Amer. J. Clin. Path.*, 28: 293, 1957.
3. DENIE, J. J. AND VERHEUGT, A. A.: *Circulation*, 18: 902, 1958.
4. SISSMAN, N. J. et al.: *Ibid.*, 19: 458, 1959.
5. MORROW, A. G. et al.: *Ibid.*, 20: 1003, 1959.
6. WOOLEY, C. F. et al.: *Amer. J. Med.*, 31: 717, 1961.
7. EISENBERG, R. et al.: *Amer. J. Dis. Child.*, 108: 341, 1964.
8. LOGAN, W. F. et al.: *Brit. Heart J.*, 27: 547, 1965.
9. RASTELLI, G. C. et al.: *J. Thorac. Cardiovasc. Surg.*, 51: 873, 1966.
10. LEWIS, A. J. et al.: *Dis. Chest*, 55: 372, 1969.
11. BEUREN, A. J., et al.: *Amer. J. Cardiol.*, 13: 471, 1964.
12. OTTESEN, O. E., ANTIA, A. U. AND ROWE, R. D.: *Radiology*, 86: 430, 1966.
13. GARCIA, R. E. et al.: *New Eng. J. Med.*, 271: 117, 1964.
14. VARGHESE, P. J., IZUKAWA, T. AND ROWE, R. D.: *Brit. Heart J.*, 31: 59, 1969.
15. FARREHI, C., DOTTER, C. T. AND GRISWOLD, H. E.: *Amer. J. Dis. Child.*, 108: 335, 1964.
16. WILLIAMSON, D. A.: *Proc. Roy. Soc. Med.*, 57: 118, 1964.
17. FAY, J. E., LYNN, R. B. AND PARTINGTON, M. W.: *Canad. Med. Ass. J.*, 94: 295, 1966.
18. FRANCH, R. H. AND GAY, B. B.: *Amer. J. Med.*, 35: 512, 1963.
19. ROWE, R. D.: *Pediatrics*, 32: 180, 1963.
20. BOURASSA, M. G. AND CAMPEAU, L.: *Circulation*, 28: 572, 1963.
21. AINGER, L. E., LAWYER, N. G. AND FITCH, C. W.: *Brit. Heart J.*, 28: 691, 1966.
22. KORONES, S. B. et al.: *Amer. J. Dis. Child.*, 110: 434, 1965.
23. CAMPBELL, P. E.: *Brit. Heart J.*, 27: 134, 1965.
24. CHANTLER, C., DAVIES, D. H. AND JOSEPH, M. C.: *Guy Hosp. Rep.*, 115: 221, 1966.
25. ANTIA, A. U. et al.: *Circulation*, 31 (Suppl. 2): 44, 1965 (abstract).
26. SCHMIDT, R. E. et al.: *J. Pediatr.*, 74: 576, 1969.
27. MYERS, A. R. AND WILLIS, P. W.: *Arch. Intern. Med. (Chicago)*, 118: 553, 1966.
28. ACHS, R., HARPER, R. G. AND SIEGEL, M.: *New Eng. J. Med.*, 274: 148, 1966.
29. SHUMACKER, H. B. AND MANDELBAUM, I.: *Ibid.*, 31 (Suppl. 1): 36, 1965.
30. WAY, R. C.: *Canad. Med. Ass. J.*, 97: 1329, 1967.
31. PEROU, M. L.: *Arch. Path. (Chicago)*, 71: 453, 1961.
32. CAMPBELL, M.: *Brit. Med. J.*, 1: 691, 1961.
33. JØRGENSEN, G. AND BEUREN, A. J.: *Humangenetik*, 1: 497, 1965.
34. NUSBACHER, J., HIRSCHHORN, K. AND COOPER, L. Z.: *New Eng. J. Med.*, 276: 1409, 1967.
35. KUROKI, Y. et al.: *Jap. J. Hum. Genet.*, 11: 17, 1966.

Cephaloridine BDH

DESCRIPTION: Cephaloridine B.D.H. is a semi-synthetic antibiotic substance obtained from the parent antibiotic cephalosporin C, presented as a water soluble crystalline powder.

INDICATIONS: Infections by the following gram-positive bacteria: *Staphylococcus aureus*, *Streptococcus pyogenes*, *Streptococcus viridans*, *C. diphtheriae* and *D. pneumococcus*. An in vitro concentration of 1 µg/ml. or less inhibits most strains. An in vitro concentration of 8 µg/ml. also inhibits most strains of *E. Coli*, *Proteus mirabilis*, *Klebsiella* spp., *H. influenzae*, *N. gonorrhoea*, *N. catarrhalis*. Infections where penicillin cannot be used, either because the organism is penicillin-resistant, the infection is likely to be mixed or the patient is penicillin sensitive.

ADMINISTRATION: Cephaloridine B.D.H. is administered parenterally either by injection or intravenous drip. Intramuscular or deep subcutaneous injection is the general route and is generally free from pain even with repeated injections. No phlebitis is reported from large doses by intravenous drip. The intravenous injection of a concentrated solution is not recommended. Peak serum levels after intramuscular injection are obtained in about 30 minutes and good levels maintained for 6 to 8 hours.

DOSAGE: A chart for the purpose of calculating dosage is included in the package. Cephaloridine dosage of 20 mg/Kg/day will kill gram-positive organisms and infections due to gram-negative organisms and mixed infections will usually respond to 40 mg/Kg/day. Higher dosages have been used and in severe infections of unknown aetiology, subacute bacterial endocarditis, septicaemia, post operative infections, osteomyelitis and peritonitis, as much as 100 mg/Kg/day have been given. As clinical experience with high dosage is limited, it is probably unwise to exceed 6 to 7 grams daily in adults, and the patient should be carefully watched for side effects.

PRECAUTIONS AND CONTRAINDICATIONS: Cephaloridine should not be used in pregnant women unless, in the judgment of the clinician, it is essential to the welfare of the patient. Renal function tests, coagulation studies, routine leucocyte and platelet counts should be made during therapy. Renal function and cephaloridine levels should be carefully watched when used in patients with renal impairment. Cephaloridine is inactive against protozoa, helminths, fungi including *Candida albicans*. Proteus species with the exception of *Proteus mirabilis*, *Brucella abortus* and *Ps. pyocyanea* are insensitive to cephaloridine and it has low activity against *M. tuberculosis*. Strains of *Streptococcus faecalis* and *Aerobacter aerogenes* vary in sensitivity. Generally, organisms which develop resistance to other antibiotics retain sensitivity to Cephaloridine B.D.H. so that penicillin-resistant staphylococci are usually sensitive to Cephaloridine B.D.H.

SIDE EFFECTS AND TOXICITY: Dosages of 6 Gm. of Cephaloridine B.D.H. daily may produce hyaline and granular casts in the urine less commonly accompanied by proteinuria without renal dysfunction. These are reversible with cessation of therapy. Rare reports have been received of a temporary neutropenia and agranulocytosis and of a transient rise in S.G.O.T. Skin rashes have occurred though patients hypersensitive to penicillin usually tolerate the drug well. Renal disturbances with high dosage or in patients with kidney dysfunction have occurred.

HOW SUPPLIED: Cephaloridine B.D.H. is issued in vials containing 250 mg., 500 mg., and 1 gram of Cephaloridine in boxes of 5.

CHANGE OF ADDRESS

Subscribers should notify The Canadian Medical Association of their change of address one month before the date on which it becomes effective, in order that they may receive the Journal without interruption. Address communications to: Subscription Department, The Canadian Medical Association, 1867 Alta Vista Drive, Ottawa 8, Canada.