

## RECENT ADVANCES

### Skin biopsy: a new tool for diagnosing peripheral neuropathy

Giuseppe Lauria, Raffaella Lombardi

Neuromuscular Diseases Unit,  
National Neurological Institute  
"Carlo Besta", 20133, Milan, Italy  
Correspondence to: G Lauria  
[glauria@istituto-besta.it](mailto:glauria@istituto-besta.it)

BMJ 2007;334:1159-62  
doi:10.1136/bmj.39192.488125.BE

The prevalence of peripheral neuropathy is about 2% in the general population, but it rises to 12% and 17% in people with one or two recognised risk factors.<sup>1</sup> Diabetes is one such risk factor and the most common cause of this disorder—about half of patients who have had diabetes for 25 years have peripheral neuropathy. The early symptoms of diabetic neuropathy and other peripheral neuropathies are due to degeneration of small somatic nerve fibres, which may remain the only nerves involved.<sup>2</sup> However, “small fibre neuropathy” may not be detected by traditional physical, neurophysiological, and neuropathological tests. In the past decade, skin biopsy has become a popular method for investigating small nerve fibres.<sup>3</sup> It allows general practitioners and non-specialist—such as diabetologists and specialists in orthopaedics—to diagnose neuropathy (thereby avoiding delayed or incorrect diagnosis), to investigate its aetiology, and to focus treatment, in particular for neuropathic pain.

#### Sources and selection criteria

We searched the Medline database using combinations of the terms “skin biopsy”, “cutaneous nerve fibres”, “intraepidermal nerve fibres”, “neuropathy”, “painful neuropathy”, and “pain”. We also included evidence provided by the recent guidelines of the European Federation of the Neurological Societies.<sup>3</sup>

#### What are the clinical features of small fibre neuropathy?

Small fibre neuropathy can be associated with common metabolic disorders (such as diabetes and hyperlipidaemia), immune mediated conditions (such as Sjögren's syndrome, sarcoidosis, and coeliac disease), drug toxicity (such as that caused by antineoplastic drugs and antiretroviral drugs), and viral infections (such as HIV). It can be a feature of hereditary diseases (such as familial amyloidosis and Fabry's disease), or it may be idiopathic.

In the absence of known systemic disease, the diagnosis of small fibre neuropathy may not be easy. Pain or burning (or both) in the feet are prominent symptoms, and may be worse at night. Some patients report that contact with warm or cold water elicits discomfort or pain (thermal allodynia). Others may complain of nocturnal pain, restless leg syndrome, cramps, and fatigue. These symptoms reflect the degeneration of somatic small nerves, namely unmyelinated C and

thinly myelinated Aδ fibres, which carry thermal and pain sensation from the skin to the spinal cord and eventually the brain. Pain induced by non-painful touch stimuli (dynamic mechanical allodynia) is due to large fibre dysfunction and thus is mild or absent in small fibre neuropathy.

Pinprick and thermal sensation may be reduced in the feet or soles, while light touch and vibratory sensation and deep tendon reflexes are retained, reflecting the preservation of large myelinated nerve fibres. In most patients the neurological examination is normal. Symptoms of autonomic impairment, such as altered sweating, flushing, and skin decolouration, may be reported in small fibre neuropathy.

#### What are the limitations of diagnostic tests for peripheral neuropathy?

Routine neurophysiological examinations do not provide diagnostic clues in small fibre neuropathy. Sensory nerve conduction studies—usually performed on the sural nerve when investigating polyneuropathy—evaluate large myelinated fibres, which are typically normal in small fibre neuropathy. Finally, in some regions of the body such as the trunk and the proximal limbs, sensory nerves are not superficial enough to be investigated by neurophysiological tests.

Quantitative sensory testing to detect thermal and pain thresholds has been used extensively to assess small fibre impairment. Studies have shown that an increased warm threshold correlates with skin denervation in small fibre neuropathy.<sup>3</sup> However, this test requires patients to collaborate, and results should not be used as the sole criteria for diagnosing neuropathy.<sup>4</sup> Laser evoked potentials and contact heat evoked potentials selectively excite C and Aδ fibres, and are theoretically useful for assessing their function, but need further evaluation and have limited clinical usefulness at present.

Sural nerve biopsy has long been used for the histopathological diagnosis of most peripheral neuropathies but this too has its limitations. It is an invasive procedure performed in the operating room, and it carries potential risks such as pain and permanent sensory loss distal to the biopsy site. Quantitative analysis of unmyelinated fibres is possible in the biopsy specimen but requires the use of an electron microscope,



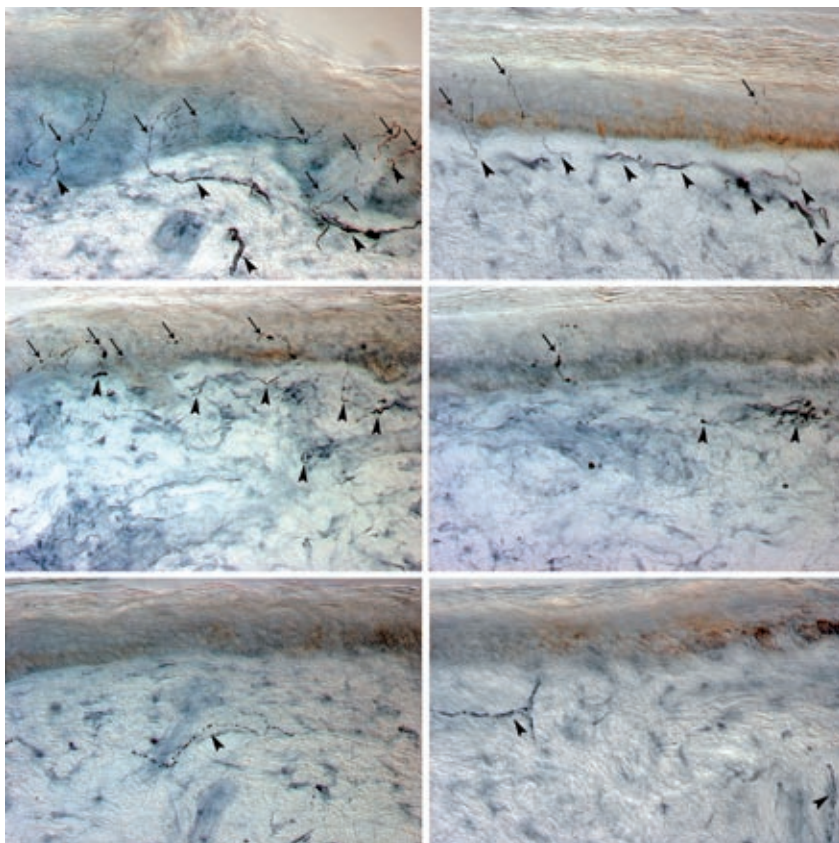

**Fig 1** | Pattern of cutaneous innervation in the lower limb in a healthy subject (top row), in a patient with diabetic polyneuropathy (middle row), and in a patient with sensory neuronopathy (bottom row). Skin biopsies were taken from the proximal thigh (left) and distal leg (right) and immunostained with antibodies against protein gene product 9.5 for bright field microscopy. Arrows indicate intraepidermal nerve fibres; arrowheads indicate subpapillary nerve bundles (original magnification  $\times 40$ ). The healthy subject (top) shows the normal decreasing gradient of intraepidermal nerve fibre density from the proximal to distal leg. In the patient with diabetic polyneuropathy (middle), cutaneous nerves degenerate earlier in the distal leg, reflecting the length dependent degeneration process. Intraepidermal nerve fibres show large and diffuse swellings whereas dermal nerves are fragmented, indicating axonal degeneration. The patient with sensory neuronopathy (bottom) shows a complete loss of intraepidermal nerve fibres at both sites, reflecting the non-length dependent pattern of denervation caused by primary degeneration of sensory neurones of the dorsal root ganglion

making it a difficult and time consuming procedure. Furthermore, unmyelinated C and thinly myelinated A $\delta$  axons, which have either somatic or autonomic function, are enclosed in the bundles of the nerve and cannot be differentiated from one another, which limits the usefulness of this technique for diagnosing small fibre neuropathy. Finally, the biopsy cannot be repeated to monitor progress of the neuropathy except by using the opposite sural nerve.

#### What can skin biopsy show that other methods can't?

Skin biopsy is a safe, almost painless, and cheap technique for evaluating small nerve fibres. The density of these fibres can be measured easily using bright field microscopy in sections cut from the specimen and appropriately immunostained with antibodies against markers expressed by peripheral nerve fibres (such as protein gene product 9.5, microtubules, and neuropeptides). Skin biopsy can also be repeated within

the same nerve territory to evaluate the natural progression of the neuropathy and the effect of treatments, such as steroids or immunoglobulin. The positive predictive value of skin biopsy in diagnosing small fibre neuropathy is estimated at 93%; specificity is 97% and sensitivity ranges from 69% to 82%.<sup>3</sup> This technique has recently been shown to detect morphological and quantitative changes in skin innervation earlier than neurophysiological tests, and it can predict the progression of neuropathy.<sup>5,6</sup>

Skin biopsy allows small fibres with different functions to be investigated separately. This has important implications in clinical practice. Intraepidermal nerve fibres have an exclusively somatic function and express the capsaicin receptor, indicating that they are peripheral nociceptors.<sup>7</sup> Therefore, in painful neuropathy, skin biopsy can detect abnormalities of the target nerves, namely unmyelinated axons carrying pain sensation. Conversely, fibres innervating sweat glands, arrectors pilorum, and blood vessels have autonomic function, and their degeneration is indicative of an autonomic neuropathy, which can be subclinical in patients with peripheral neuropathy.<sup>8</sup>

Comparative studies have strengthened the role of skin biopsy in diagnosing small fibre neuropathy. An analysis of patients with small fibre neuropathy showed that the density of unmyelinated intraepidermal nerve fibres could be low despite normal morphometry of small nerve fibres from sural nerve samples on ultrastructural examination.<sup>2</sup> A further study found that skin biopsy and sural nerve biopsy provide concordant results in about 75% of patients, but that skin biopsy can detect small fibre neuropathy in 25% of patients with normal sural nerve morphometry.<sup>9</sup>

Once the diagnosis of small fibre neuropathy is established, further tests can be performed to define its aetiology. One study found that in 42% of patients diagnosed with small fibre neuropathy by skin biopsy, oral glucose tolerance testing revealed an unknown impaired glucose tolerance.<sup>10</sup> In diabetes, the extent of intraepidermal nerve fibre loss increases with the duration of disease and correlates with raised warm thresholds, suggesting that these two parameters may be the major indicators of small fibre neuropathy.<sup>11</sup>

The use of skin biopsy to measure the density of intraepidermal nerve fibres has enabled small fibre neuropathy to be diagnosed in other conditions, including HIV infection, neurotoxicity from antiretroviral and antineoplastic drugs, sarcoidosis, Sjögren's syndrome, and coeliac disease.<sup>2,6</sup>

#### What are the other clinical uses of skin biopsy?

Skin biopsy has shown unmyelinated axons can be involved in neuropathies previously thought to affect large nerve fibres only, such as chronic demyelinating inflammatory polyradiculoneuropathy and Guillain-Barré syndrome, in which the loss of skin nerves predicts autonomic failure and worse outcome. Interestingly, skin biopsy was also useful in the diagnostic work-up of demyelinating neuropathies. In patients





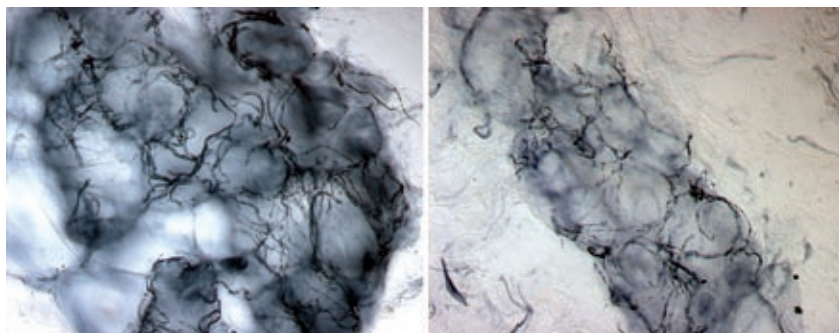

**Fig 2** | Normal innervation of a sweat gland at the distal leg in a healthy subject (left). Reduced innervation of a sweat gland in a patient with diabetes indicates autonomic neuropathy (right). Bright field immunohistochemical study with antibodies against protein gene product 9.5 (original magnification  $\times 40$ )



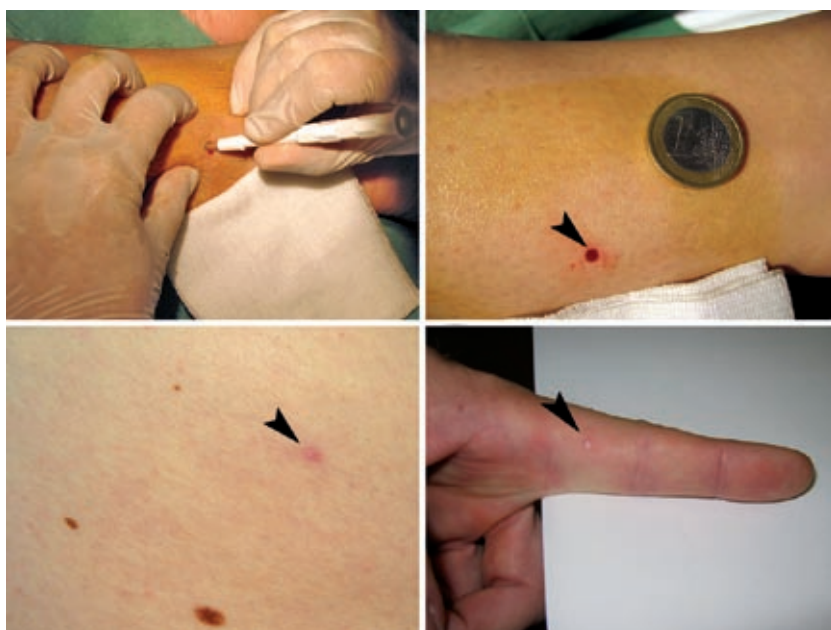

**Fig 3** | Skin biopsy performed using a 3 mm disposable punch (top left). Healed biopsy site (arrowhead; top right). Scar on hairy skin three months after biopsy (arrowhead; bottom left). Scar on glabrous skin eight weeks after biopsy (arrowhead; bottom right)

with immune mediated neuropathy caused by antibodies against myelin associated glycoprotein, specific deposits of IgM and complement have been detected in myelinated skin nerves. In vasculitic neuropathy, perivascular infiltrating cells can be demonstrated around dermal vessels.<sup>12</sup> In inherited neuropathies, such as Charcot-Marie-Tooth disease, examining large myelinated fibres in the skin can provide the same pathological and molecular biological information as that provided by sural nerve biopsy.<sup>13 14</sup>

The distribution of skin nerve density can be useful in localising the site of pathology (fig 1). In distal and symmetrical peripheral neuropathies, such as in diabetic polyneuropathy, skin nerves are lost mainly at the distal rather than the proximal regions of the lower limbs, as the longest sensory axons degenerate first. This is consistent with the length dependent pattern of sensory disturbances, which start from the feet

and progress proximally. Conversely, when sensory neurones of dorsal root ganglia are primarily affected, such as in paraneoplastic and immune mediated sensory neurone diseases, the loss of skin nerves may not differ between proximal and distal regions of the limbs, suggesting a process that does not depend on nerve length.<sup>15</sup>

#### Demonstrating subclinical peripheral neuropathy

In diabetic and HIV neuropathy, intraepidermal nerve fibres can show diffuse and large swellings that precede the degeneration of axons and predict the progression of symptoms to overt neuropathy.<sup>5 6</sup> Skin biopsy has shown that diabetes causes subclinical defects of nerve fibre functions. The rate of regeneration of epidermal nerves after topical application of capsaicin, which causes transient denervation of the skin, is slower in diabetics with no evidence of neuropathy than in healthy people.<sup>16</sup>

#### Demonstrating autonomic neuropathy

Skin biopsy can show the presence of autonomic neuropathy by providing a semiquantitative assessment of the denervation of sweat glands (fig 2).<sup>17</sup> This approach is more sensitive than functional examination of autonomic nerves using quantitative sudomotor axon testing.<sup>3</sup> This can be particularly useful when autonomic impairment is clinically silent, as is often the case in early diabetic neuropathy.

#### Monitoring neuropathy

Patients with neuropathy can be evaluated over time by measuring intraepidermal nerve fibre density. Follow-up biopsies can be taken adjacent to the previous biopsy site within the same nerve distribution. In patients with diabetes, HIV infection, and idiopathic disease, serial skin biopsies have shown that loss of intraepidermal nerve fibres correlates with the progression of neuropathy.<sup>3</sup> Collateral sprouting of intraepidermal nerve fibres from overlapping skin biopsies could be used to assess the efficacy of compounds in accelerating nerve regeneration.<sup>18</sup>

Regeneration of skin nerve fibres, which can occur spontaneously after nerve injury, is followed by recovery of heat-pain and pinprick sensations.<sup>19</sup> In experimental models of neuropathy, skin biopsy proved to be a reliable tool for monitoring the efficacy of

#### SUMMARY POINTS

Skin biopsy is easy to perform and almost painless. It provides pathological information on small nerve fibres, which cannot be examined by routine neurophysiological tests.

Skin biopsy is more sensitive than sensory nerve conduction studies and sural nerve biopsy in diagnosing small fibre neuropathy and can demonstrate subclinical impairment of nerve fibres in patients with diabetes.

Follow-up biopsies can be performed to monitor the progression of neuropathy and to assess the efficacy of treatment.

neuroprotective agents, such as erythropoietin and insulin-like growth factor-I.<sup>20-22</sup> These findings suggest that nerve fibre density in the skin could be a useful outcome measure in clinical studies of human neuropathies.

#### How is a skin biopsy carried out?

Skin biopsy can be performed at any site of the body using a disposable punch (usually 3 mm in diameter), under sterile technique, and after local anaesthesia with lidocaine skin (fig 3). For details of the procedure and the methods used for processing tissue and measuring the density of cutaneous nerve fibres see [bmj.com](http://bmj.com).

Hairy skin from the lower limbs is used for examining unmyelinated and thinly myelinated fibres, whereas glabrous skin from the fingers is best for large myelinated fibres. Biopsies are taken from the distal leg for diagnosis, but a further biopsy at the proximal thigh can help differentiate length dependent processes from nerve degeneration not dependent on length.<sup>15</sup>

#### What are the limitations of skin biopsy?

No study has specifically focused on cutaneous large fibres in vasculitic neuropathies, for which sural nerve biopsy is mandatory to demonstrate inflammatory infiltrating cells surrounding endoneurial and epineurial blood vessels. Further studies are needed to confirm the diagnostic usefulness of skin biopsy in immune mediated and inherited demyelinating neuropathies. Skin biopsy is available in a limited number of specialised centres and its use for diagnostic purposes must be preceded by training in an established laboratory.

#### Conclusion

Skin biopsy should be considered in the diagnostic work-up of patients with symptoms suggestive of small fibre neuropathy (such as burning, prickling, or deep and aching pains in the feet) but who have normal physical and neurophysiological test results, and in patients with autonomic neuropathy. Moreover, it can demonstrate subclinical neuropathy in patients at risk, such as those with diabetes. Skin biopsy can be used to diagnose sensory mononeuropathy when nerve conduction studies cannot be performed. Finally, follow-up skin biopsies allow the progression of neuropathy and the efficacy of treatments to be monitored.

#### ONGOING RESEARCH

- Collaborative international studies aim to standardise the techniques for processing skin biopsies and measuring nerve fibre density
- Studies in patients with painful neuropathies aim to compare the diagnostic efficacy of skin biopsy with clinical measures and non-conventional neurophysiological tests
- Studies focused on large myelinated fibres aim to confirm the usefulness of skin biopsy in the diagnosis of immune mediated and inherited demyelinating neuropathies
- Skin biopsy is being used to measure outcomes in clinical trials with neuroprotective agents

#### ADDITIONAL EDUCATIONAL RESOURCES

- Johns Hopkins University (<http://hiv.neuro.jhmi.edu/cutaneous/>)—Provides detailed information for patients, clinicians, and researchers interested in skin biopsy for peripheral neuropathies
- University of Minnesota Medical School (<http://kennedylab.med.umn.edu/kennedyweb/biopsy/>)—Provides information on methods to analyse skin biopsy and to quantify nerve fibres

Competing interests: None declared.

Provenance and peer review: Commissioned; peer reviewed.

- 1 Beghi E, Ponticelli ML, the Italian General Practitioner Study Group (IGPST). Chronic symmetric symptomatic polyneuropathy in the elderly: a field screening investigation of risk factors for polyneuropathy in two Italian communities. *J Clin Epidemiol* 1998;51:697-702.
- 2 Holland NR, Crawford TO, Hauer P, Comblath DR, Griffin JW, McArthur JC. Small-fiber sensory neuropathies: clinical and neuropathology of idiopathic cases. *Ann Neurol* 1998;44:47-59.
- 3 Lauria G, Comblath DR, Johansson O, McArthur JC, Mellgren SI, Nalano M, et al. EFNS guidelines on the use of skin biopsy in the diagnosis of peripheral neuropathy. *Eur J Neurol* 2005;12:1-12.
- 4 Shy ME, Frohman EM, So YT, Arezzo JC, Comblath DR, Giuliani MJ, et al. Quantitative sensory testing. Report of the therapeutics and technology assessment subcommittee of the American Academy of Neurology. *Neurology* 2003;60:898-904.
- 5 Lauria G, Morbin M, Lombardi R, Borgna M, Mazzoleni G, Sghirlanzoni A, et al. Axonal swellings predict the degeneration of epidermal nerve fibers in painful neuropathies. *Neurology* 2003;61:631-6.
- 6 Herrmann DN, McDermott MP, Henderson D, Chen L, Akowuah K, Schifitto G, The North East Aids Dementia (Nead) Consortium. Epidermal nerve fiber density, axonal swellings and QST as predictors of HIV distal sensory neuropathy. *Muscle Nerve* 2004;29:420-7.
- 7 Lauria G, Morbin M, Lombardi R, Capobianco R, Camozzi F, Pareyson D, et al. Expression of capsaicin receptor immunoreactivity in human peripheral nervous system and in painful neuropathies. *J Peripher Nerv Syst* 2006;11:262-71.
- 8 Perretti A, Nalano M, De Joanna G, Tugnoli V, Iannetti G, Previtera V, et al. Is Ross syndrome a dysautonomic disorder only? An electrophysiologic and histologic study. *Clin Neurophysiol* 2003;114:7-16.
- 9 Herrmann DN, Griffin JW, Hauer P, Comblath DR, McArthur JC. Epidermal nerve fiber density and sural nerve morphometry in peripheral neuropathies. *Neurology* 1999;53:1634-40.
- 10 Sumner CJ, Sheth S, Griffin JW, Comblath DR, Polydefkis M. The spectrum of neuropathy in diabetes and impaired glucose tolerance. *Neurology* 2003;60:108-11.
- 11 Shun CT, Chang YC, Wu HP, Hsieh SC, Lin WM, Lin YH, et al. Skin denervation in type 2 diabetes: correlations with diabetic duration and functional impairments. *Brain* 2004;127:1593-605.
- 12 Lee JE, Shun CT, Hsieh SC, Hsieh ST. Skin denervation in vasculitic neuropathy. *Arch Neurol* 2005;62:1570-3.
- 13 Li J, Bai Y, Ghandour K, Qin P, Grandis M, Trostinskaya A, et al. Skin biopsies in myelin-related neuropathies: bringing molecular pathology to the bedside. *Brain* 2005;128:1168-77.
- 14 Sabet A, Li J, Ghandour K, Pu Q, Wu X, Kamholz J, et al. Skin biopsies demonstrate MPZ splicing abnormalities in Charcot-Marie-Tooth neuropathy 1B. *Neurology* 2006;67:1141-6.
- 15 Sghirlanzoni A, Pareyson D, Lauria G. Sensory neuron diseases. *Lancet Neurol* 2005;4:349-61.
- 16 Polydefkis M, Hauer P, Sheth S, Sirdofsky M, Griffin JW, McArthur JC. The time course of epidermal nerve fibre regeneration: studies in normal controls and in people with diabetes, with and without neuropathy. *Brain* 2004;127:1606-15.
- 17 Sommer C, Lindenlaub T, Zillikens D, Toyka KV. Selective loss of cholinergic sudomotor fibers causes anhidrosis in Ross syndrome. *Ann Neurol* 2002;52:247-50.
- 18 Hahn K, Sirdofsky M, Brown A, Ebenezzer G, Hauer P, Miller C, et al. Collateral sprouting of human epidermal nerve fibers following intracutaneous axotomy. *J Peripher Nerv System* 2006;11:142-7.
- 19 Simone DA, Nalano M, Johnson T, Wendelschafer-Crabb G, Kennedy WR. Intradermal injection of capsaicin in human produces degeneration and subsequent reinnervation of epidermal nerve fibres: correlation with sensory function. *J Neurosci* 1998;18:8947-59.
- 20 Bianchi R, Buyukakilli B, Brines M, Savino C, Cavaletti G, Oggioni N, et al. Erythropoietin both protects from and reverses experimental diabetic neuropathy. *Proc Natl Acad Sci USA* 2004;101:823-8.
- 21 Bianchi R, Brines M, Lauria G, Savino C, Giardini A, Nicolini G, et al. Protective effect of erythropoietin and of its carbamylated derivative in experimental cisplatin peripheral neurotoxicity. *Clin Cancer Res* 2006;12:2607-12.
- 22 Toth C, Brussee V, Zochodne DW. Remote neurotrophic support of epidermal nerve fibres in experimental diabetes. *Diabetologia* 2006;49:1081-8.