

- 11 **Pozzoni P**, Pozzi M, Del Vecchio L, et al. Epidemiology and prevention of cardiovascular complication in chronic kidney disease patients. *Semin Nephrol* 2004;**24**:417–22.
- 12 **Parfrey PS**, Foley RN. The clinical epidemiology of cardiac disease in chronic renal failure. *J Am Soc Nephrol* 1999;**10**:1606–15.
- 13 **Block G**, Port FK. Calcium phosphate metabolism and cardiovascular disease in patients with chronic kidney disease. *Semin Dial* 2003;**16**:140–7.
- 14 **Ganesh SK**, Stack AG, Levin NW, et al. Association of elevated serum PO(4), Ca x PO(4) product, and parathyroid hormone with cardiac mortality risk in chronic hemodialysis patients. *J Am Soc Nephrol* 2001;**12**:2131–8.
- 15 **Giachelli CM**. Vascular calcification mechanisms. *J Am Soc Nephrol* 2004;**15**:2959–64.
- 16 **Chertow GM**, Burke SK, Raggi P. Sevelamer attenuates the progression of coronary and aortic calcification in hemodialysis patients. *Kidney Int* 2002;**62**:245–52.
- 17 **Isbel NM**, Haluska B, Johnson DW, et al. Increased targeting of cardiovascular risk factors in patients with chronic kidney disease does not improve atheroma burden or cardiovascular function. *Am Heart J* 2006;**151**:745–53.
- 18 **Cockcroft DW**, Gault MH. Prediction of creatinine clearance from serum creatinine. *Nephron* 1976;**16**:31–41.
- 19 **Zoccali C**, Benedetto FA, Mallamaci F, et al. Prognostic impact of the index of left ventricular mass in patients undergoing dialysis. *J Am Soc Nephrol* 2001;**12**:2768–74.
- 20 **McNeill AJ**, Fioretti PM, el Said SM, et al. Enhanced sensitivity for detection of coronary artery disease by addition of atropine to dobutamine stress echocardiography. *Am J Cardiol* 1992;**70**:41–6.
- 21 **Armstrong WF**, Pellikka PA, Ryan T, et al. Stress echocardiography: recommendations for performance and interpretation of stress echocardiography. Stress Echocardiography Task Force of the Nomenclature and Standards Committee of the American Society of Echocardiography. *J Am Soc Echocardiogr* 1998;**11**:97–104.
- 22 **Port FK**, Hulbert-Shearon TE, Wolfe RA, et al. Predialysis blood pressure and mortality risk in a national sample of maintenance hemodialysis patients. *Am J Kidney Dis* 1999;**33**:507–17.
- 23 **Brennan DC**, Vedala G, Miller SB, et al. Pretransplant dobutamine stress echocardiography is useful and cost-effective in renal transplant candidates. *Transplant Proc* 1997;**29**:233–4.
- 24 **West JC**, Napoliello DA, Costello JM, et al. Preoperative dobutamine stress echocardiography versus cardiac arteriography for risk assessment prior to renal transplantation. *Transpl Int* 2000;**13**(Suppl 1):S27–30.
- 25 **Herzog CA**. Is there something special about ischemic heart disease in patients undergoing dialysis? *Am Heart J* 2004;**147**:942–4.
- 26 **Marwick TH**, Case C, Sawada S, et al. Prediction of mortality using dobutamine echocardiography. *J Am Coll Cardiol* 2001;**37**:754–60.
- 27 **Poldermans D**, Arnesen M, Fioretti PM, et al. Sustained prognostic value of dobutamine stress echocardiography for late cardiac events after major noncardiac vascular surgery. *Circulation* 1997;**95**:53–8.
- 28 **Dakik HA**, Kleiman NS, Farmer JA, et al. Intensive medical therapy versus coronary angioplasty for suppression of myocardial ischemia in survivors of acute myocardial infarction: a prospective, randomized pilot study. *Circulation* 1998;**98**:2017–23.
- 29 **Longobardi G**, Ferrara N, Abete P, et al. Efficacy of transdermal nitroglycerin patches evaluated by dipyridamole-induced myocardial ischemia in patients with coronary artery disease: comparison between continuous and intermittent schedule. *Cardiovasc Drugs Ther* 2002;**16**:535–42.
- 30 **Fathi R**, Haluska B, Short L, et al. A randomized trial of aggressive lipid reduction for improvement of myocardial ischemia, symptom status, and vascular function in patients with coronary artery disease not amenable to intervention. *Am J Med* 2003;**114**:445–53.
- 31 **Hoffmann R**, Lethen H, Marwick T, et al. Analysis of interinstitutional observer agreement in interpretation of dobutamine stress echocardiograms. *J Am Coll Cardiol* 1996;**27**:330–6.
- 32 **Oberman A**, Fan PH, Nanda NC, et al. Reproducibility of two-dimensional exercise echocardiography. *J Am Coll Cardiol* 1989;**14**:923–8.
- 33 **Wanner C**, Krane V, Marz W, et al. Atorvastatin in patients with type 2 diabetes mellitus undergoing hemodialysis. *N Engl J Med* 2005;**353**:238–48.
- 34 **Wrone EM**, Hornberger JM, Zehnder JL, et al. Randomized trial of folic acid for prevention of cardiovascular events in end-stage renal disease. *J Am Soc Nephrol* 2004;**15**:420–6.

## IMAGES IN CARDIOLOGY

doi: 10.1136/hrt.2005.080259

### Mahaim tachycardia and intravenous adenosine

A 35-year-old woman presented to the emergency department with palpitations and breathlessness. ECG recordings demonstrated a wide complex tachycardia with left bundle branch block (LBBB) morphology. A rhythm strip (lead II) is shown. Retrograde P waves are visible after each QRS complex (grey arrow). Intravenous adenosine was administered as a rapid 12 mg bolus, resulting in sudden termination of the tachycardia (arrow 1). After a few ventricular escape beats, sinus node activity returns with an LBBB QRS morphology similar to that during the tachycardia (arrow 2). Over the next few seconds the sinus rate increases and the QRS complexes become gradually narrower until they look almost normal.

Mahaim fibres are atriofascicular or atrioventricular accessory pathways that conduct slowly with decremental properties and only in the antegrade direction from atrium to ventricle. Their ventricular insertion is usually into or adjacent to the right bundle or right ventricular free wall. Mahaim tachycardias have their antegrade limb through the accessory pathway (producing a left bundle branch block morphology) and retrograde conduction through the atrioventricular node with visible retrograde P waves. Adenosine terminates the tachycardia as both the atrioventricular node and Mahaim fibre are blocked. The sinus node is also transiently affected. During the first few sinus beats, there is antegrade conduction preferentially through the Mahaim fibre, producing a pronounced ventricular pre-excitation pattern similar to left bundle



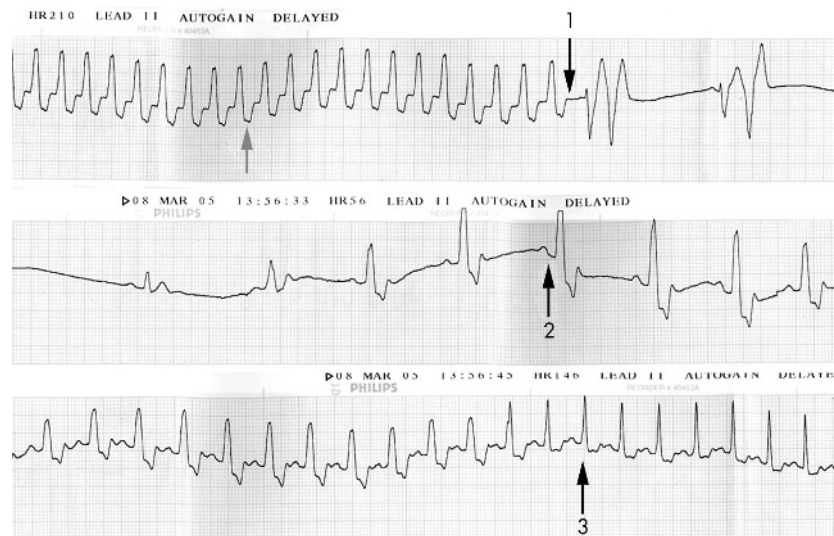

Continuous ECG rhythm strip of lead II. The grey arrow indicates retrograde P waves during tachycardia; arrow 1 indicates tachycardia termination with adenosine; arrow 2 indicates sinus rhythm with pronounced ventricular pre-excitation; arrow 3 indicates sinus tachycardia with minimal pre-excitation.

branch block and identical to the morphology during tachycardia. During the subsequent sinus tachycardia and increase in sympathetic activity that follows, and as the effects of the adenosine wear off, atrioventricular node conduction improves and pre-excitation becomes less pronounced before almost disappearing.

T R Betts  
tim.betts@orh.nhs.uk