

**Statistical analysis:** Alistair S Hall, Rajiv Das, and Niamh Killcullen

**Database management:** Peter Tooze

**Key investigators:** M Appleby, W Baig, SG Ball, PD Batin, KE Berkin, JM Blaxill, T Bloomer, WP Brooksby, JC Cowan, R Crook, C Dickinson, S Grant, H Larkin, RV Lewis, S Lindsey, AF Mackintosh, J Mclenachan, S McGerrary, LCA Morley, GW Morrison, CB Pepper, EJ Perrins, MM Pye, G Reynolds, RJ Sapsford, NP Silvertown, JH Smyllie, RN Stevenson, LB Tan, CJP Welsh, GJ Williams, JI Wilson, and AV Zezulka

## REFERENCES

- 1 **Joint European Society of Cardiology/American College of Cardiology Committee.** Myocardial infarction redefined: a consensus document of the Joint European Society of Cardiology/American College of Cardiology committee for the redefinition of myocardial infarction. *Eur Heart J* 2000;**21**:1502–13.
- 2 **World Health Organization.** Working Group on the establishment of ischemic heart disease registers. Report of the Fifth Working Group, Copenhagen. *WHO Reg Publ Eur Ser*, 1972;**821**(suppl 5).
- 3 **Joint International Society and Federation of Cardiology/World Health Organization.** Nomenclature and criteria for diagnosis of ischemic heart disease. Report of the Joint International Society and Federation of Cardiology/World Health Organization task force on standardization of clinical nomenclature. *Circulation* 1979;**59**:607–9.
- 4 **Fox KA, Birkhead J, Wilcox R, et al.** British Cardiac Society Working Group on the definition of myocardial infarction. *Heart* 2004;**90**:603–9.
- 5 **Newby LK, Alpert JS, Ohman EM, et al.** Changing the diagnosis of acute myocardial infarction: implications for practice and clinical investigations. *Am Heart J* 2002;**144**:957–80.
- 6 **White HD.** Things ain't what they used to be: impact of a new definition of myocardial infarction [editorial]. *Am Heart J* 2002;**144**:933–7.
- 7 **Apple FS, Wu AHB, Jaffe AS.** European Society of cardiology and American College of Cardiology guidelines for redefinition of myocardial infarction: how to use existing assays clinically and for clinical trials. *Am Heart J* 2002;**144**:981–6.
- 8 **Meier MA, Al-Badr WH, Cooper JV, et al.** The new definition of myocardial infarction: diagnostic and prognostic implications in patients with acute coronary syndromes. *Arch Intern Med* 2002;**162**:1585–9.
- 9 **Bertrand ME, Simoons ML, Fox KAA, et al.** Management of acute coronary syndromes in patients presenting without persistent ST-segment elevation. Task Force of the European Society of Cardiology. *Eur Heart J* 2002;**23**:1809–40.
- 10 **Antman EM, Tanasijevic MJ, Thompson B, et al.** Cardiac-specific troponin I levels to predict the risk of mortality in patients with acute coronary syndromes. *N Engl J Med* 1996;**335**:1342–9.
- 11 **Fox KAA, Goodman SG, Klein W, et al.** Management of acute coronary syndromes. Variations in practice and outcome: findings from the global registry of acute coronary events (GRACE) study. *Eur Heart J* 2002;**23**:1177–89.
- 12 **FRISC II Investigators.** Invasive compared with non-invasive treatment in unstable coronary-artery disease: FRISC II prospective randomised multicentre study. Fragmin and fast revascularisation during instability in coronary artery disease investigators. *Lancet* 1999;**354**:708–15.
- 13 **Cannon CP, Weintraub WS, Demopoulos LA, et al.** Comparison of early invasive and conservative strategies in patients with unstable coronary syndromes treated with the glycoprotein IIb/IIIa inhibitor tirofiban. *N Engl J Med* 2001;**344**:1879–87.
- 14 **Braunwald E, Antman EM, Beasley JW, et al.** ACC/AHA guidelines for the management of patients with unstable angina non-ST segment elevation myocardial infarction: a report of the American College of Cardiology/American Heart Association task force on practice guidelines (committee on the management of patients with unstable angina). *J Am Coll Cardiol* 2000;**36**:970–1062.
- 15 **Bavry AA, Kumbhani DJ, Quiroz R, et al.** Invasive therapy along with glycoprotein IIb/IIIa inhibitors and intracoronary stents improves survival in non-ST-segment elevation acute coronary syndromes: a meta-analysis and review of the literature. *Am J Cardiol* 2004;**93**:830–5.
- 16 **Keeley EC, Boura JA, Grines CL.** Primary angioplasty versus intravenous thrombolytic therapy for acute myocardial infarction: a quantitative review of 23 randomised trials. *Lancet* 2003;**361**:13–20.
- 17 **Morrow DA, Antman EM, Snapinn S, et al.** An integrated clinical approach to predicting the benefit of tirofiban in non-ST elevation acute coronary syndromes: application of the TIMI risk score for UA/NSTEMI in PRISM-PLUS. *Eur Heart J* 2002;**23**:223–9.
- 18 **Yusuf S, Zhao F, Mehta SR, et al.** Effects of clopidogrel in addition to aspirin in patients with acute coronary syndromes without ST segment elevation. *N Engl J Med* 2001;**345**:494–502.
- 19 **National Institute for Clinical Excellence.** Guidance on the use of glycoprotein IIb/IIIa inhibitors in the treatment of acute coronary syndromes, Technology Appraisal Guidance No 47. London: NICE, 2002.
- 20 **Pell JP, Simpson E, Rodger JC, et al.** Impact of changing diagnostic criteria on incidence, management, and outcome of acute myocardial infarction: retrospective cohort study. *BMJ* 2003;**326**:134–5.

## IMAGES IN CARDIOLOGY

doi: 10.1136/hrt.2005.067652

### Aneurysm arising from the left sinus of Valsalva and rupturing into the left ventricle: a rare entity



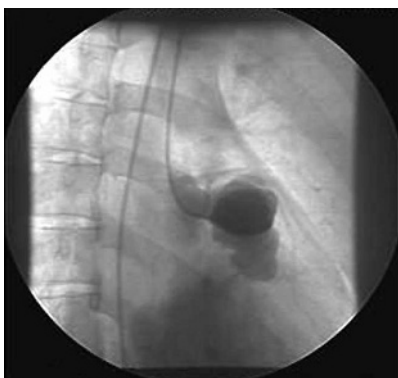

**A** 23 year old man presented complaining of gradually progressive breathlessness on exertion of six years' duration. There was no history of angina, syncope, oliguria, swollen feet, cyanosis, recurrent respiratory tract infections, rheumatic fever, or prolonged fever. On examination there were signs of mild aortic regurgitation but no features of Marfan's syndrome. Transoesophageal echocardiography was suggestive of an aneurysm arising from the left sinus of Valsalva (LSOV) and rupturing into the left ventricle. At cardiac catheterisation pressures in all the cardiac chambers were normal and oximetry did not reveal step-up in any cardiac chamber. The sinus of Valsalva aneurysm (SOVA) was entered with a pigtail catheter and dye injected here was seen exiting during diastole via a rupture at the tip of the aneurysm, which had a sock-like shape. The flow was not seen in systole as left ventricular systole obliterated the site of communication (panel and video; to view video footage visit the *Heart* website—<http://www.heartjnl.com/supplemental>).

SOVA are usually congenital in origin and are also seen rarely in patients with Marfan's syndrome or following infective endocarditis. Congenital SOVA most commonly arise from the right or non-coronary sinus (95%) while those from the LSOV are rare (< 5%). A SOVA aneurysm arising from the LSOV and rupturing into the left ventricle is the rarest of all SOVA and in such cases a congenital aetiology is unlikely. No other aetiology was obvious in this case.

V Bhatia  
S Khadse  
S Vaidya

vinmonica@yahoo.co.in

To view video footage visit the  
*Heart* website—<http://www.heartjnl.com/supplemental>

