

to discontinue medication, regarded as unnecessary around the perioperative period, that is not later restarted.⁴

Atherosclerosis is a chronic progressive disease and, while surgical revascularisation can improve a patient's clinical condition, the consequences of subsequent disease progression should be recognised and patients should be offered all available preventive measures to reduce heart attack, stroke, and other cardiovascular events.

Authors' affiliations

N Sambu, D S Wald, M Seddon, I A Simpson, Department of Cardiology, Southampton General Hospital, Southampton, UK

Competing interests: None declared

Correspondence to: Dr David Wald, Department of Cardiology, Southampton General Hospital, Tremona Road, Southampton SO16 6YD, UK; davidwald@hotmail.com

Accepted 26 August 2005

REFERENCES

- 1 **EUROASPIRE II Study Group**. Lifestyle and risk factor management and use of drug therapies in coronary patients from 15 countries: principal results from EUROASPIRE II Euro heart survey programme. EUROASPIRE II study group. *Eur Heart J* 2001;**22**:554–72.
- 2 **De Backer G**, Ambrosioni E, Borch-Johnsen K, *et al*. European guidelines on cardiovascular disease prevention in clinical practice. Third Joint Task Force of European and other societies on cardiovascular disease prevention in clinical practice. *Eur Heart J* 2003;**24**:1601–10.
- 3 **Wald NJ**, Law MR. A strategy to reduce cardiovascular events by more than 80%. *BMJ* 2003;**326**:1419–23.
- 4 **Archbold RA**, Zaman AG, Curzen NP, *et al*. Prescribing of ACE inhibitors and statins after bypass surgery: a missed opportunity for secondary prevention? *Br J Cardiol* 2003;**10**:36–43.
- 5 **Danchin N**, Grenier O, Ferrieres J, *et al*. Use of secondary preventive drugs in patients with acute coronary syndromes treated medically or with coronary angioplasty: results from the nationwide French PREVENIR survey. *Heart* 2002;**88**:159–62.

IMAGES IN CARDIOLOGY

doi: 10.1136/hrt.2005.073379

Intramycardial dissecting haemorrhage and multiple left ventricular thrombus formations in subacute myocardial infarction and antiphospholipid syndrome

A 68 year old man was admitted complaining of chest discomfort and severe dyspnoea. During the preceding month he was admitted to a neurological department with a generalised epileptic crisis. Brain magnetic resonance imaging (MRI) demonstrated ischaemic lesions in the region of the right medial cerebral artery.

Clinical evaluation revealed signs of biventricular heart failure. An ECG showed sinus rhythm and left bundle branch block. Laboratory evaluation was notable for a positive antiphospholipid syndrome (anticardiolipin antibodies and lupus anticoagulants positive), and revealed also the following pathological findings: platelets 62 000/mm³; international normalised ratio (INR) 1.7; creatine kinase (CK) 461 U/l; CK-MB 115 U/l; troponin T 0.03 µg/l; factor VIII 399%. Transthoracic echocardiography (TTE) showed left ventricular (LV) enlargement, severe dysfunction, and spontaneous echo contrast; a large echo-free neocavitation involving the LV apex, clearly delimited by endocardium towards the middle portion of ventricular cavity, was detected. In the basal inferior wall a thrombus formation was seen. Myocardial contrast echocardiography demonstrated no opacification in the apical neocavitation with incomplete perfusion of the endomyocardial border (panels A and B). These findings suggested an intramycardial dissecting haemorrhage formed after subacute myocardial infarction. Further assessment was performed using cardiac MRI and confirmed the diagnosis of an apical intramycardial haematoma (panels C and D).

The patient underwent coronary angiography that revealed severe three coronary vessel disease, indicating the need for coronary artery bypass graft surgery. Follow up showed spontaneous retraction of the



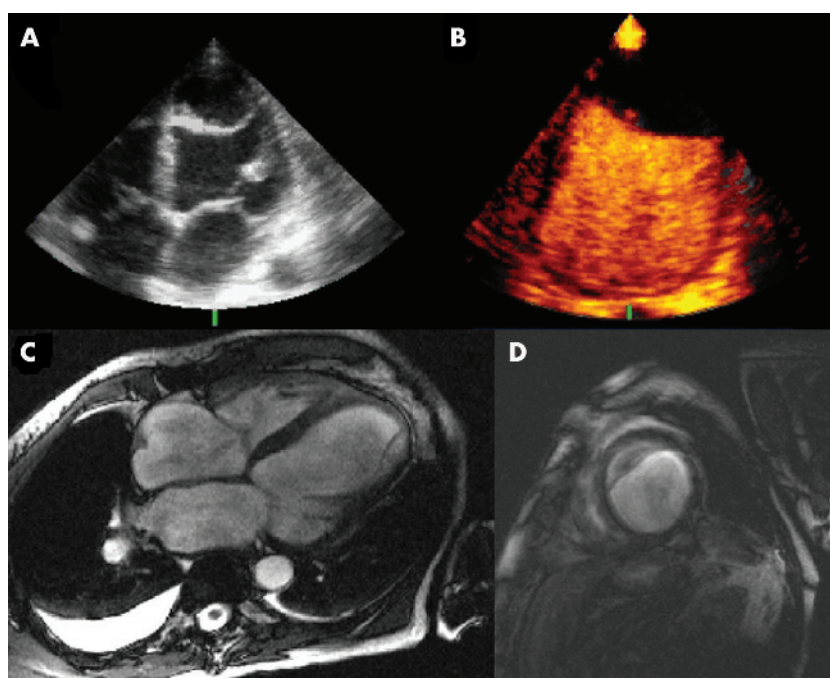

dissecting haematoma and persistent basal thrombus. The pre-surgery TTE revealed recent thrombus formations in the left ventricle, despite intravenous heparin treatment. Heart surgery was performed and the patient was subsequently discharged.

**E Bahlmann
C Schneider
K-H Kuck**

doc_edda@hotmail.com