

## ORIGINAL ARTICLE

# Detection of human papillomavirus in large cell neuroendocrine carcinoma of the uterine cervix: a study of 12 cases

W Grayson, L F Taylor, U Allard, A J Tiltman

*J Clin Pathol* 2002;**55**:108–114

See end of article for authors' affiliations

Correspondence to:  
Dr W Grayson,  
Department of Anatomical  
Pathology, School of  
Pathology, NHLS, PO Box  
1038, Johannesburg  
2000, South Africa;  
wayneg@  
mail.saimr.wits.ac.za

Accepted for publication  
31 July 2001

**Aim:** To investigate the role of human papillomavirus (HPV) in large cell neuroendocrine carcinoma (LCNEC) of the uterine cervix.

**Methods:** Twelve archival, immunohistochemically and/or electron microscopically confirmed cases of cervical LCNEC were studied. Non-isotopic in situ hybridisation (NISH) was performed on the formalin fixed, paraffin wax embedded biopsies using digoxigenin labelled probes to HPV types 6, 11, 16, 18, 31, and 33. The tumours were then subjected to polymerase chain reaction (PCR) analysis using GP5+/GP6+ consensus primers to the HPV L1 gene, in addition to type specific primers to the E6 and E6/E7 genes.

**Results:** HPV-16 was detected by NISH and/or PCR in seven of the 12 carcinomas. Two additional tumours were HPV-18 positive by NISH and/or PCR. HPV DNA was not detected in the three remaining cases.

**Conclusion:** Integration of high risk HPV, in particular type 16 and to a lesser extent type 18, is associated with this uncommon variant of cervical carcinoma.

Large cell neuroendocrine carcinoma (LCNEC) of the uterine cervix is an uncommon, clinically aggressive malignant neoplasm, with fewer than 50 cases documented in the literature.<sup>1–5</sup> It is generally accepted that integration of high risk HPV into the host genome is the single most important event in the evolution of cervical cancer.<sup>6</sup> There is a well documented association between high risk HPV infection and cervical intraepithelial neoplasia (CIN),<sup>7</sup> squamous cell carcinoma,<sup>8</sup> adenocarcinoma,<sup>9,10</sup> adenosquamous carcinoma,<sup>9</sup> and rare variants of cervical cancer, including adenoid cystic carcinoma,<sup>11</sup> adenoid basal carcinoma,<sup>12</sup> and recently, malignant mixed Müllerian tumours of the uterine cervix.<sup>13</sup> Although there is a known association between HPV-18 integration and small cell carcinoma of the cervix,<sup>14</sup> only a few cervical LCNECs have been the subject of molecular investigation for HPV infection.<sup>3–5</sup> Our present series, the largest to date, explores the role of high risk HPV infection in the evolution of this rare, possibly underdiagnosed, variant of cervical cancer.

"It is generally accepted that integration of high risk HPV into the host genome is the single most important event in the evolution of cervical cancer"

## METHODS

### Biopsy material

Twelve formalin fixed, paraffin wax embedded biopsy specimens of cervical LCNEC were retrieved from the archival surgical and consultation files of our department. Parallel

sections from each case were stained with haematoxylin and eosin, and the histological diagnoses reviewed using recognised morphological criteria.<sup>15</sup>

### Immunohistochemistry

Further parallel sections were cut for the purposes of immunohistochemical confirmation of neuroendocrine differentiation. The sections were incubated with antibodies to broad spectrum cytokeratin (MNF 116), synaptophysin, and chromogranin A. Table 1 lists the sources and dilutions of the antibodies used. The presence of paranuclear dot-like immunostaining with MNF 116, in combination with positive staining for synaptophysin and/or chromogranin A, was considered to be diagnostic of neuroendocrine differentiation in these large cell neoplasms.

### Electron microscopy

Additional biopsy material was obtained from cases 3 and 11, and submitted in a solution of 3% paraformaldehyde and 0.1% glutaraldehyde. The specimens were postfixed in 2% osmium tetroxide in Millonig's buffer, followed by dehydration with ethanol and subsequent embedding in Spurr's resin. The

**Abbreviations:** CIN, cervical intraepithelial neoplasia; HPF, high power field; HPV, human papillomavirus; LCNEC, large cell neuroendocrine carcinoma; NISH, non-isotopic in situ hybridisation; PCR, polymerase chain reaction; TBT, Tris buffered saline

**Table 1** Immunohistochemical stains used

Antibody	Source	Dilution	Method
MNF 116	Dako, Glostrup, Denmark	1/100	StreptABC/HRP (Duet)
Antisynaptophysin	Dako, Glostrup, Denmark	1/20	StreptABC/HRP (Duet)
Antichromogranin A	Dako, Glostrup, Denmark	1/100	ABC

ABC, avidin biotin complex; HRP, horseradish peroxidase.

**Table 2** PCR primer sequences used for the human papillomavirus (HPV) L1,<sup>7</sup> HPV E6,<sup>18</sup> HPV E6/E7,<sup>19</sup> and  $\beta$  globin genes<sup>20</sup>

Primer	5'→3' nucleotide sequence	Target
GP5+	TTTGTACTGTGGTAGATACTAC	HPV L1
GP6+	GAAAAATAAACTGTAAATCATATTC	HPV L1
HPVpF	AAGGGCGTAACCGAAATCGGT	HPV E6
HPV16R	GTTTGCAGCTCTGTGCATA	HPV E6
HPV18R	GTGTTCAAGTCCGTGCACA	HPV E6
HPV33R	GTCTCCAATGCTTGGCACA	HPV E6
HPVpU-1M	TGTCAAAAACCGTTGTGTCC	HPV E6/E7
HPVpU-31B	TGCTAATTCGGTGCTACCTG	HPV E6/E7
HPVpU-2R	CAACTTCATCCACGTTACCC	HPV E6/E7
GH20	GAAGAGCCAAGGACAGGTAC	$\beta$ Globin
PCO4	CAACTTCATCCACGTTACCC	$\beta$ Globin

tissue was sectioned on an ultratome and stained with a saturated solution of uranyl acetate and Reynold's lead citrate. The sections were examined on a Hitachi H-600 transmission electron microscope.

### Non-isotopic in situ hybridisation (NISH)

NISH was performed using a previously described technique.<sup>12</sup> Briefly, 4  $\mu$ m thick sections obtained from each paraffin wax embedded tumour sample were placed on to slides pretreated with aminopropyltriethoxysilane (Sigma, St Louis, Missouri, USA), allowed to dry overnight at 42°C, and then dewaxed and rehydrated according to a standard protocol. The slides were treated with 3% hydrogen peroxide in methanol to reduce non-specific peroxidase activity. Unmasking of nucleic acids was facilitated by limited proteolysis in proteinase K (500  $\mu$ g/ml) at 37°C. The reaction was stopped in distilled water after 15 minutes. The slides were then air dried, before the addition of 6  $\mu$ l aliquots of hybridisation mix containing 2 ng/ $\mu$ l of digoxigenin labelled HPV types 6, 11, 16, 18, 31, or 33 (obtained from Professor CS Herrington, Liverpool University, UK). Drying was prevented by the application of a coverslip on to each section. The slides were then placed in a moist Petri dish. Target DNA and probe were denatured in a hot air oven at 95°C for 15 minutes, and then allowed to hybridise at 42°C for two hours. Sections were subjected to two posthybridisation washes of five minutes each in 4 $\times$  standard saline citrate buffer, followed by incubation in TBT (Tris buffered saline containing 3% (wt/vol) bovine serum albumin and 0.05% (vol/vol) Triton X-100) for 10 minutes and 20% normal rabbit serum for 20 minutes. Conventional immunohistochemical techniques were used for the detection of hybridised probe. The sections were incubated for 30 minutes with monoclonal antidigoxigenin (1/2000 dilution; Sigma), followed by biotinylated rabbit antimouse F(ab')<sub>2</sub> fragment (1/200 dilution; Dako, Glostrup, Denmark) for 30 minutes. Final incubation was in avidin-peroxidase conjugate (1/75 dilution; Dako) containing powdered non-fat milk (0.05 mg/ $\mu$ l) to reduce non-specific nuclear staining. All dilutions of antisera were made up in TBT. Sections were incubated in DAB as chromogen substrate, followed by light counterstaining in Mayer's haematoxylin. Each run included positive controls derived from tissues known to contain the specific HPV types under investigation. The NISH signal pattern was evaluated using the criteria of Cooper *et al.*<sup>7,16</sup>

### Polymerase chain reaction (PCR)

Two 10  $\mu$ m tissue sections from each biopsy were applied to a clean glass slide. Strict PCR protocol was adhered to at all times to prevent contamination and cross contamination of samples. Sections were dewaxed, rehydrated, rinsed in sterile distilled water, and allowed to air dry. DNA was extracted from the samples using the Qiagen QIAmp tissue kit (Qiagen Ltd,

Dorking, UK). In summary, the samples were digested overnight in a lysis buffer containing proteinase K (Boehringer Mannheim, Mannheim, Germany) at 55°C, followed by precipitation of DNA with ethanol in a spin column. Finally, the DNA was eluted with distilled water. Three separate primer sets were used for the detection of HPV.<sup>17-19</sup> These included GP5+/GP6+ primers to the HPV L1 gene, an HPV E6 based detection set for HPV types 16, 18, and 33 (Takara Shuzo, Saga, Japan), and an E6/E7 based typing set for the detection of both benign (HPV-6 and HPV-11) and malignancy associated viral types (HPV types 16, 18, 31, 33, 35, 52b, and 58) (Takara Shuzo). Table 2 lists the primer sequences used. A volume of 10  $\mu$ l of each DNA sample was amplified using each of these primer sets. Parallel amplification of the  $\beta$  globin gene (GH20 and PCO4) was performed to determine the integrity of the DNA in each sample (table 2).<sup>20</sup> Each 50  $\mu$ l reaction for the L1 amplification contained 10mM Tris/HCl (pH 8.3), 50mM KCl, 3.5mM MgCl<sub>2</sub>, 200 $\mu$ M dNTP, 2 U Taq polymerase (Boehringer Mannheim, Randburg, South Africa), and 0.5 $\mu$ M each of the GP5+ and GP6+ primers. Each 50  $\mu$ l reaction for the E6 and E6/E7 amplification contained 10mM Tris/HCl (pH 8.3), 50mM KCl, 1.5mM MgCl<sub>2</sub>, 200 $\mu$ M dNTP, 1.25 U Taq polymerase (Boehringer Mannheim, South Africa), and 0.25 $\mu$ M each of the E6 or E6/E7 primers. Forty cycles of a three step amplification for HPV L1 were performed on a Perkin Elmer thermocycler according to the following protocol: denaturation for four minutes at 94°C, followed by 40 cycles of incubation at 94°C for one minute, 40°C for two minutes, and 72°C for 1.5 minutes. This was followed by a five minute extension period at 72°C. E6 and E6/E7 PCR was performed under the following conditions: denaturation for four minutes at 94°C, followed by 30 cycles of incubation at 94°C for 0.5 minutes, 55°C for two minutes, and 72°C for two minutes. This was followed by a seven minute extension period at 72°C.

Aliquots of 15  $\mu$ l of each amplification product were analysed for the expected product size of 150 bp (HPV L1), 228–268 bp (HPV E6/E7 for virus types 16, 18, 31, 33, 35, 52b, and 58), 140 bp (HPV E6 for virus types 16, 18, and 33), 141 bp (HPV E6 for virus type 33), and 268 bp ( $\beta$  globin) on 3% agarose gels stained with ethidium bromide. For the E6/E7 based typing, the PCR products were digested with restriction enzymes (Acc I, Afa I, Ava II, and Bgl II), followed by agarose gel electrophoresis. Separate gels were used for the L1, E6, E6/E7, and  $\beta$  globin analyses. The molecular weight of the products was determined with DNA molecular weight marker V (pBR 322 DNA cleaved with HAE III; Boehringer Mannheim, South Africa). Extracted DNA from paraffin wax sections known to contain HPV DNA was used as a positive control. Two negative control tubes were set up using the same PCR method as above. Extracted sample DNA was omitted from one tube, whereas DNA extracted from tissue not harbouring HPV DNA was added to the second of the tubes. Gels were viewed with an ultraviolet transilluminator, and



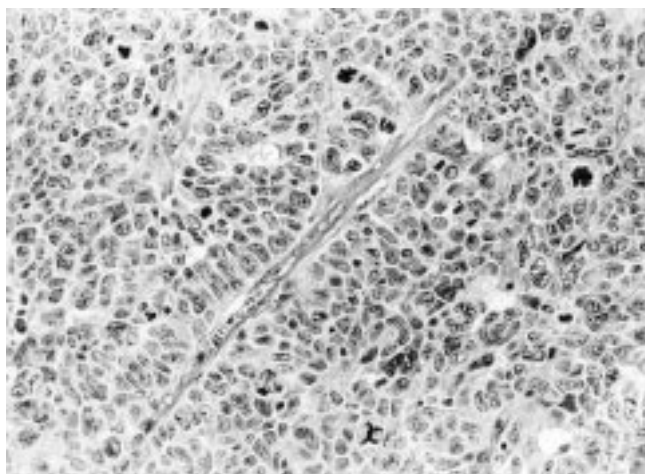

**Figure 1** High power photomicrograph of large cell neuroendocrine carcinoma of the cervix showing characteristic trabecular morphology. Note large, mitotically active tumour cells with evidence of focal palisading.



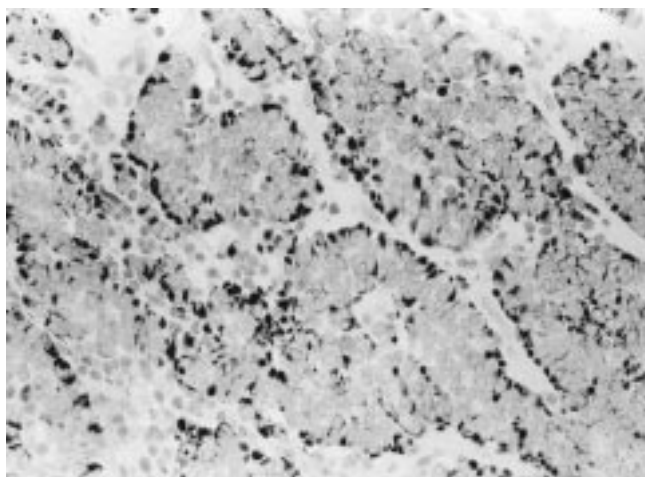

**Figure 2** Positive immunostaining with MNF 116. Note characteristic paranuclear dot-like accentuation of the staining pattern in this typical large cell neuroendocrine carcinoma.

photographed on instant black and white film (Fujifilm, Tokyo, Japan).

## RESULTS

### Clinical material

Age was known in 11 of the 12 cases, and ranged from 42 years to 74 years (mean, 59.6). Eleven patients were black and one was white.

### Light microscopy

All 12 biopsy specimens showed a high grade malignant neoplasm composed of relatively large cells with moderate amounts of eosinophilic cytoplasm, ill defined intercellular borders, and large pleomorphic vesicular nuclei with irregular nuclear contours and prominent nucleoli (fig 1). Most of the cases exhibited a predominantly solid, trabecular and organoid growth pattern, with vague peripheral palisading by tumour cells within the neoplastic islands. Ill defined pseudorosettes were encountered in five cases. All of the lesions were characterised by extensive surface ulceration and geographical areas of tumour necrosis. Two tumours also contained much smaller neoplastic epithelial islands reminiscent of those encountered in adenoid basal carcinoma. Microscopic foci of malignant squamous differentiation were seen in three cases. There was brisk mitotic activity, with all 12 neoplasms showing in excess of 10 mitoses/10 high power



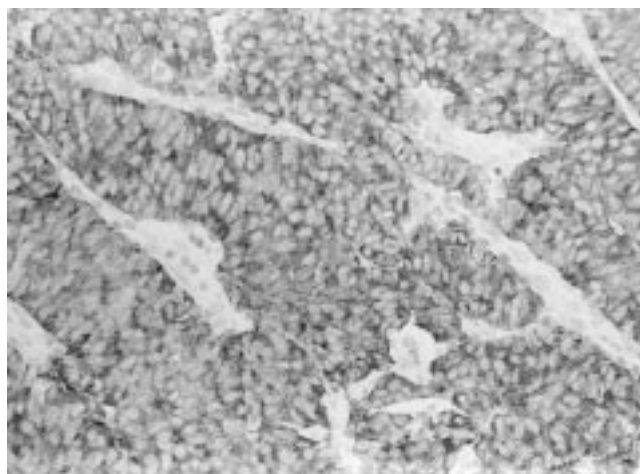

**Figure 3** Diffuse immunostaining for synaptophysin in large cell neuroendocrine carcinoma, confirming the presence of neuroendocrine differentiation in this cervical neoplasm.



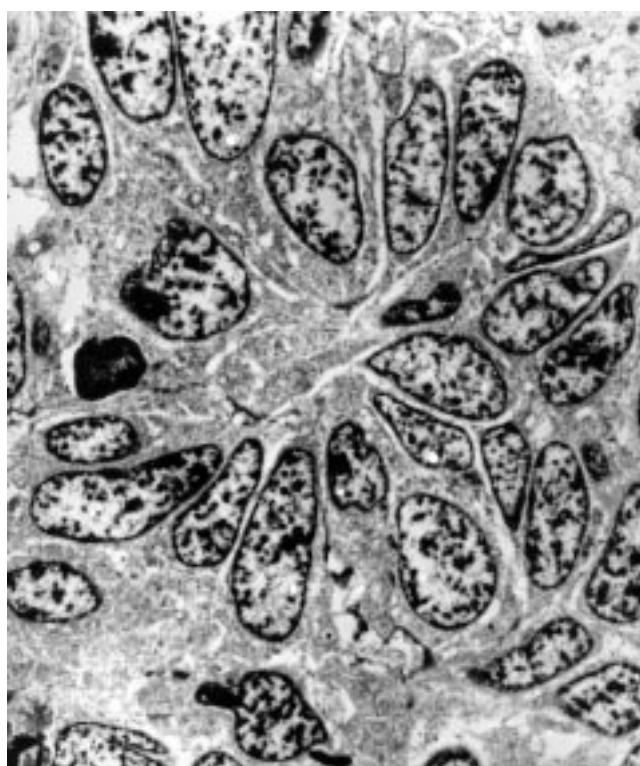

**Figure 4** Electron photomicrograph of pseudorosette in large cell neuroendocrine carcinoma, case 10 (uranyl acetate and lead citrate; original magnification,  $\times 5250$ ).

fields (HPFs). In some lesions, there were in excess of 13 mitoses in a single HPF. Small foci of residual, non-ulcerated, benign surface squamous epithelium were present in five cases, whereas in case 8 there was evidence of CIN III. Case 8 was composed predominantly of large, solid basaloid islands with peripheral palisading. Several of the tumour cells in cases 1 and 9 contained eosinophilic intracytoplasmic granules, a phenomenon that has been described previously in LCNEC of the cervix.<sup>2</sup> None of the tumours showed an accompanying squamous cell carcinomatous or adenocarcinomatous component. In case 6, however, there was a minor adjacent component of small cell neuroendocrine carcinoma. An unusual feature in case 3 was the focal presence of small extracellular cylinders of non-Congophilic basement membrane-like material. These microscopic areas were morphologically reminiscent of similar foci described in the





**Figure 5** Unusual large cell neuroendocrine carcinoma (case 3) showing neoplastic epithelial cells enveloping a small cylinder of redundant basal lamina, and an ultrastructural appearance reminiscent of adenoid cystic carcinoma (uranyl acetate and lead citrate; original magnification,  $\times 8400$ ). Inset: intracytoplasmic dense core neurosecretory granules (uranyl acetate and lead citrate; original magnification,  $\times 31\,500$ ).

solid variant of adenoid cystic carcinoma of the cervix.<sup>21</sup> Elsewhere, however, the appearances were more typical of LCNEC.

### Immunohistochemistry

Neuroendocrine differentiation was confirmed immunocytochemically in all but one case, namely, case 10. The biopsy in case 10 was completely non-immunoreactive, a phenomenon attributed to prolonged fixation. Additional material from this case was thus submitted for ultrastructural confirmation of neuroendocrine differentiation. However, the 11 immunoreac-



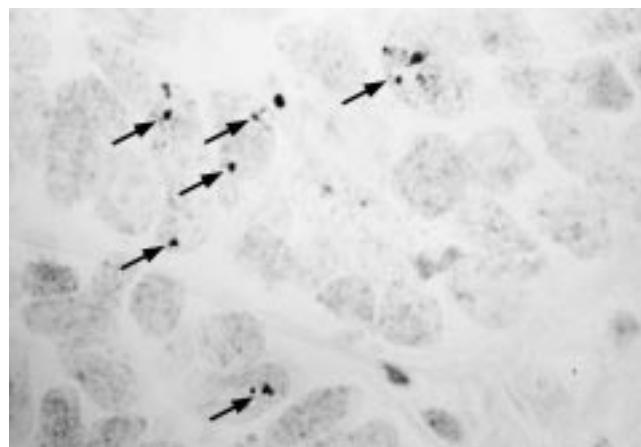

**Figure 6** Non-isotopic in situ hybridisation showing integrated human papillomavirus type 16 in a cervical large cell neuroendocrine carcinoma, with arrows indicating punctate (type 2) signals in the nuclei of the malignant epithelial cells.

tive tumours showed diffuse positive staining with MNF 116 (fig 2), and moderate to intense immunostaining for synaptophysin (fig 3). There was characteristic paranuclear dot-like accentuation of the cytokeratin staining pattern with MNF 116. None of the lesions was positive for chromogranin A.

### Electron microscopy

Ultrastructural examination of biopsy material from cases 3 and 10 confirmed the presence of large pleomorphic epithelial cells with well developed intercellular desmosomes. The irregular nuclei were pleomorphic, with granular chromatin and one or more prominent nucleoli. Pseudorosettes were encountered in case 10 (fig 4). The cytoplasm of the tumour cells in both lesions contained glycogen and numerous scattered dense core neurosecretory granules (fig 5), confirming the presence of a carcinoma with neuroendocrine differentiation. In case 3, there were extremely focal areas with an adenoid cystic carcinoma-like ultrastructural appearance,<sup>20</sup> characterised by neoplastic epithelial cells enveloping small cylinders of redundant basal lamina (fig 5). Amyloid fibrils were not identified.

### NISH

The NISH signal pattern was assessed according to the criteria of Cooper *et al.*<sup>7-16</sup> Table 3 summarises the NISH results. Five of the 12 tumours were found to harbour integrated HPV-16

**Table 3** Synopsis of human papillomavirus (HPV) status of 12 cervical large cell neuroendocrine carcinomas by NISH and PCR

Case No.	NISH		PCR					
	HPV type	Signal type	HPV L1	HPV E6/E7 (benign group)	HPV E6/E7 (malignant group)	HPV E6/E7, type specific* (HPV type)	HPV E6, type specific†	
							HPV-16	HPV-18
1	16	2	+	—	—		—	—
2	Negative		—	—	—		—	—
3	16	2, 3	+	—	+	16	+	—
4	Negative		—	—	—		—	—
5	Negative		+	—	—		+	—
6	Negative		—	—	—		—	—
7	16	2, 3	+	—	+	16	+	—
8	Negative		+	—	+	16	+	—
9	18	2	+	—	+	18	—	+
10	Negative		+	—	+	18	—	+
11	16	2	+	—	+	16	+	—
12	16	2	+	—	+	16	+	—

HPV types 6, 11, 31, and 33 were not detected with NISH.

\*HPV types 6, 11, 31, 33, 52b, and 58 were not detected with this restriction endonuclease digestion system; †HPV type 33 not detected.

NISH, non-isotopic in situ hybridisation; PCR, polymerase chain reaction.



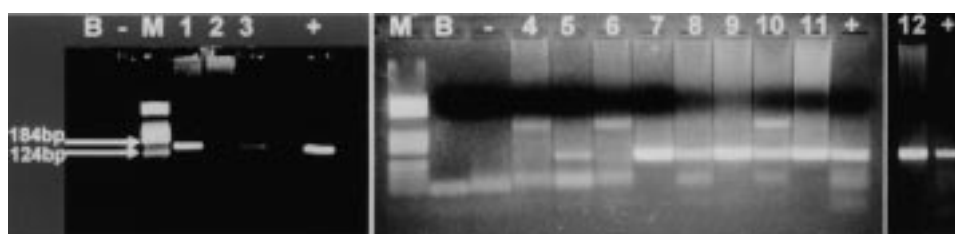

**Figure 7** Polymerase chain reaction confirmation of the human papillomavirus L1 gene in nine of the 12 cases of large cell neuroendocrine carcinoma, with expected product size of 150 bp. B, blank; -, negative control; M, molecular weight marker; +, positive control.

DNA, as shown by the presence of punctate (type 2) signals in three lesions, and admixed type 2 and type 3 (combined punctate and diffuse) nuclear signals in two cases (fig 6). One case showed type 2 NISH signals for HPV-18. Type 1 (diffuse) signals indicative of episomal HPV DNA were not encountered in any of the cases. Furthermore, there were no signals for HPV types 6, 11, 31, or 33.

### PCR

Table 3 shows the comparative NISH and PCR results. Amplimers of the HPV L1 gene were detected in nine of the 12 cases, including all six NISH positive tumours (fig 7). Type specific PCR using both of the methods described above confirmed the presence of a specific HPV type in all six NISH positive neoplasms (HPV-16 in five, HPV-18 in one). The E6 and E6/E7 type specific PCR methods detected HPV-16 and HPV-18, respectively, in two of the three NISH negative, L1 PCR positive tumours. Three LCNECs were NISH negative and PCR negative.

### DISCUSSION

Over the years, much terminological confusion has surrounded endocrine neoplasms of the uterine cervix. This has resulted in a plethora of diagnostic terms, making it difficult to determine the incidence, histological criteria, clinical behaviour, and optimal treatment for lesions that form part of the spectrum of cervical neuroendocrine tumours. This is compounded by the fact that although the World Health Organisation's classification of uterine cervical neoplasms recognises carcinoid tumour and small cell carcinoma of the cervix as specific entities, there is a conspicuous omission of lesions such as atypical carcinoid tumour and LCNEC from that classification.<sup>22</sup> In 1996, a workshop was convened under the auspices of the College of American Pathologists and the National Cancer Institute to clarify these issues.<sup>15</sup> A new classification was proposed that encompasses four entities; namely, typical (classic) carcinoid tumour, atypical carcinoid tumour, large cell neuroendocrine carcinoma, and small (oat) cell carcinoma.<sup>15</sup> This classification scheme is identical to that used for pulmonary neuroendocrine neoplasms, and uses the same diagnostic criteria for each of the entities.<sup>23</sup> Criteria for the diagnosis of cervical LCNEC include the presence of large cells with vesicular nuclei and prominent nucleoli, a mitotic index in excess of 10/10 HPFs, geographical areas of tumour necrosis, and positive staining with appropriate neuroendocrine markers.<sup>2-5, 15</sup> All of the cases in our series fulfilled these diagnostic criteria, although one case (case 10) was non-immunoreactive and required ultrastructural confirmation of the light microscopic diagnosis of LCNEC.

"It is quite possible that LCNECs are frequently misdiagnosed as poorly differentiated squamous cell carcinomas or poorly differentiated adenocarcinomas"

LCNEC of the cervix is now recognised as a distinct clinicopathological entity. Although fewer than 50 cases have been reported,<sup>2-5</sup> it has been suggested that the lesion may not be as

uncommon as was originally thought.<sup>5</sup> It is quite possible that LCNECs are frequently misdiagnosed as poorly differentiated squamous cell carcinomas or poorly differentiated adenocarcinomas, based upon the identification of focal areas of squamous or glandular differentiation, respectively.<sup>2-5</sup> In such cases, the subtle neuroendocrine features of the large cell neoplasm are easily overlooked. In our present series, one tumour showed microscopic and ultrastructural evidence of basement membrane-like material, resulting in morphological overlap with the rarely reported solid variant of cervical adenoid cystic carcinoma.<sup>21-24</sup> Two additional lesions contained microscopic basaloid islands similar to those observed in cervical adenoid basal carcinoma.<sup>12-24</sup> Therefore, it is apparent that the accurate diagnosis of cervical LCNEC is dependent not only on an adequately sized biopsy specimen, but also a high index of suspicion. Accurate diagnosis of this uncommon form of cervical cancer is of prognostic importance. Recent studies have reaffirmed the biologically aggressive nature of LCNEC. Based on their data and an extensive review of the literature, Gilks *et al* identified a 65% mortality within three years of diagnosis, with frequent extra-abdominal metastases.<sup>2</sup> Patients with stage I LCNEC also have a poor outcome. In a recent review of 21 cases of stage I LCNEC, 12 patients had died of disease after a median survival period of 16 months.<sup>2</sup> The mortality rate thus appears to be similar to that of small cell cervical carcinoma. Furthermore, occasional examples of cervical small cell carcinoma with a variable component of LCNEC have been reported in the literature,<sup>3</sup> and one LCNEC (case 6) in our series harboured a microscopic area of small cell carcinoma. Therefore, a close histogenetic relation seems to exist between large cell and small cell neuroendocrine carcinomas. For many years, pulmonary pathologists endeavoured to separate small cell carcinomas of the lung from non-small cell pulmonary neoplasms, largely for therapeutic reasons.<sup>25</sup> In recent years, however, it has become apparent that both small cell and large cell forms of neuroendocrine bronchogenic carcinoma exist, and that both represent aggressive histological subtypes.<sup>26</sup> This issue was dealt with in a recently published proposal for the updated terminology of neuroendocrine neoplasms.<sup>25</sup> According to this classification, both tumour types are simply designated grade 3 neuroendocrine carcinoma, whereas classic carcinoid and atypical carcinoid are

**Table 4** Summary of studies investigating the role of human papillomavirus (HPV) in large cell neuroendocrine carcinoma (LCNEC) of the cervix

Reference	HPV type	No. of cases positive
Mannion <i>et al</i> (1998) <sup>3</sup>	16/18*	2/5†
Wistuba <i>et al</i> (1999) <sup>4</sup>	18	1/2
Yun <i>et al</i> , (1999) <sup>5</sup>	16	1/1
Present series (2001)	16, 18‡	9/12‡

\*Also rare positive signals with HPV-31/33 probe in some cases;  
†exact number of HPV positive LCNECs not specifically stated;  
‡HPV-16 detected by NISH and/or PCR in seven tumours and HPV-18 detected by NISH and/or PCR in two tumours.  
NISH, non-isotopic in situ hybridisation; PCR, polymerase chain reaction.

## Key messages

- Integration of high risk HPV, in particular type 16 and to a lesser extent type 18, is associated with large cell neuroendocrine carcinoma of the uterine cervix
- The additional role played by host factors at a genetic level in all histological subtypes of cervical cancer is still unclear and warrants further investigation

regarded as grade 1 and grade 2 neuroendocrine carcinomas, respectively.<sup>25</sup> Whether or not this terminology will gain the acceptance of gynaecological pathologists, however, still remains to be seen.

Only three previous studies have explored the role of HPV in LCNEC (table 4).<sup>3–5</sup> The first such study was by Mannion *et al* in 1998.<sup>3</sup> This study comprised 38 cases, of which five were classified as pure LCNEC, and a further three were classified as small cell carcinoma with focal LCNEC. The role of HPV was investigated by NISH in 10 of the 38 tumours.<sup>3</sup> Although it was stated that eight of 10 cases showed punctate staining with the HPV-16/18 probe, a shortcoming of this study is the fact that the exact number of HPV positive LCNECs was not mentioned specifically.<sup>3</sup> Three of the eight HPV-16/18 positive tumours also showed rare punctate signals with the HPV-31/33 probe.<sup>3</sup> Wistuba *et al* used PCR to investigate 15 neuroendocrine tumours of the cervix for the presence of HPV DNA, including two LCNECs.<sup>4</sup> One of the two LCNECs was found to harbour HPV-18, whereas the other case was PCR negative.<sup>4</sup> Yun *et al* reported a case of cervical LCNEC in which integrated HPV-16 was demonstrated by NISH, not only within the LCNEC component, but also within the overlying CIN III.<sup>5</sup>

It has been suggested that in addition to viral exposure, host factors or other non-viral factors may play a role in the evolution of cervical cancer.<sup>27</sup> Several recent publications have focused on the role of the p53 tumour suppressor gene and the short arm of chromosome 3 in both neuroendocrine and non-neuroendocrine cervical neoplasms.<sup>3, 4, 27</sup> We were able to demonstrate integrated HPV-16 and, to a lesser extent, HPV-18 (both high risk HPV types) in a large number of the LCNECs in our present series. However, the demonstration of high risk HPV integration is an almost ubiquitous finding in most cervical carcinoma subtypes, yet LCNEC is an uncommon variant despite its confirmed association with HPV. It is plausible that both HPV integration and loss of heterozygosity at 3p loci may be required for the evolution of cervical neuroendocrine carcinomas of both small cell and large cell type.<sup>3</sup> It is also curious that although LCNEC is an aggressive neoplasm associated with high risk HPV types (16 and 18), adenoid basal carcinoma of the cervix, another HPV-16 associated neoplasm, generally pursues an indolent clinical course.<sup>12</sup> However, rare examples of adenoid basal carcinoma of the cervix may exhibit divergent differentiation and show more aggressive growth.<sup>12, 24</sup> The additional role played by host factors at a genetic level in all histological subtypes of cervical cancer remains to be fully elucidated, and clearly warrants further investigation.

## ACKNOWLEDGEMENT

This study was supported by grants from the SA Institute for Medical Research, and the HE Griffin Trust administered by the University of the Witwatersrand. The clones used in the preparation of the probes for NISH were obtained from Dr E-M de Villiers, Papillomavirus Referenzzentrum, Heidelberg, Germany (HPV types 6, 11, 16, 18), Dr AT Lorincz, Digene Diagnostics, Silver Spring, Maryland, USA (HPV 31), and Professor C Orth, Institut Pasteur, Paris, France (HPV-33). The authors thank Mrs G King for the electron photomicrography, and Messrs M Lanesman and G Hall for their assistance with the photomicrography.

## Authors' affiliations

**W Grayson, L F Taylor, U Allard, A J Tiltman**, Department of Anatomical Pathology, School of Pathology, University of the Witwatersrand and the National Health Laboratory Service, PO Box 1038, Johannesburg 2000, South Africa  
**H A Rhemtula**, Department of Obstetrics and Gynaecology, University of the Witwatersrand and the Chris Hani-Baragwanath Hospital, PO Box 2013, Johannesburg 2013, South Africa

## REFERENCES

- 1 Walker AN, Mills SE, Taylor PT. Cervical neuroendocrine carcinoma: a clinical and light microscopic study of 14 cases. *Int J Gynecol Pathol* 1988;**7**:64–74.
- 2 Gilks CB, Young RH, Gersell DJ, *et al*. Large cell carcinoma of the uterine cervix: a clinicopathologic study of 12 cases. *Am J Surg Pathol* 1997;**21**:905–14.
- 3 Mannion C, Park WS, Man YG, *et al*. Endocrine tumors of the cervix. Morphologic assessment, expression of human papillomavirus, and evaluation for loss of heterozygosity on 1p, 3p, 11q, and 17p. *Cancer* 1998;**83**:1391–400.
- 4 Wistuba II, Thomas B, Behrens C, *et al*. Molecular abnormalities associated with endocrine tumors of the uterine cervix. *Gynecol Oncol* 1999;**72**:3–9.
- 5 Yun K, Nam-Pyo C, Glassford GN. Large cell neuroendocrine carcinoma of the uterine cervix: a report of a case with coexisting cervical intraepithelial neoplasia and human papillomavirus 16. *Pathology* 1999;**31**:158–61.
- 6 Cooper K, McGee JO'D. Human papillomavirus, integration and cervical carcinogenesis: a clinicopathological perspective. *J Clin Pathol* 1997;**50**:1–3.
- 7 Cooper K, Herrington CS, Graham AK, *et al*. In situ human papillomavirus (HPV) genotyping of cervical intraepithelial neoplasia in South African and British patients: evidence for putative HPV integration in vivo. *J Clin Pathol* 1991;**44**:400–5.
- 8 Cooper K, Herrington CS, Graham AK, *et al*. In situ evidence for HPV 16, 18, 33 integration in cervical squamous cell cancer in Britain and South Africa. *J Clin Pathol* 1991;**44**:406–9.
- 9 Gordan AN, Bornstein J, Kaufman RH, *et al*. Human papillomavirus associated with adenocarcinoma and adenosquamous carcinoma of the cervix: analysis by in situ hybridization. *Gynecol Oncol* 1989;**35**:345–8.
- 10 Cooper K, Herrington CS, Lo ES-F, *et al*. Integration of human papillomavirus types 16 and 18 in cervical adenocarcinoma. *J Clin Pathol* 1992;**45**:382–4.
- 11 Grayson W, Taylor L, Cooper K. Detection of integrated high risk human papillomavirus in adenoid cystic carcinoma of the uterine cervix. *J Clin Pathol* 1996;**49**:805–9.
- 12 Grayson W, Taylor L, Cooper K. Adenoid basal carcinoma of the uterine cervix: Detection of integrated papillomavirus in a rare tumor of putative "reserve cell" origin. *Int J Gynecol Pathol* 1997;**16**:307–12.
- 13 Grayson W, Taylor L, Cooper K. Carcinosarcoma of the uterine cervix: a report of eight cases with immunohistochemical analysis and evaluation of human papillomavirus status. *Am J Surg Pathol* 2001;**25**:338–47.
- 14 Stoler MH, Rhodes CR, Whitbeck A, *et al*. Human papillomavirus types 16 and 18 gene expression in cervical neoplasias. *Hum Pathol* 1992;**23**:117–28.
- 15 Albores-Saavedra J, Gersell D, Gilks B, *et al*. Terminology of endocrine tumors of the uterine cervix. Results of a workshop sponsored by the College of American Pathologists and the National Cancer Institute. *Arch Pathol Lab Med* 1997;**121**:34–9.
- 16 Cooper K, Herrington CS, Strickland JE, *et al*. Episomal and integrated human papillomavirus in cervical neoplasia shown by non-isotopic in situ hybridisation. *J Clin Pathol* 1991;**44**:990–6.
- 17 Zehbe I, Sällström JF, Evander M, *et al*. Nonradioisotopic detection and typing of human papillomaviruses by use of polymerase chain reaction and single-strand conformation polymorphism. *Diagn Mol Pathol* 1996;**5**:206–13.
- 18 Shimada M, Fukushima M, Mukai H, *et al*. Amplification and specific detection of transforming gene region of human papillomavirus 16, 18 and 33 in cervical carcinoma by means of the polymerase chain reaction. *Jpn J Cancer Res* 1990;**81**:1–5.
- 19 Fujinaga Y, Shimada M, Okazawa K, *et al*. Simultaneous detection and typing of genital human papillomavirus DNA using the polymerase chain reaction. *J Gen Virol* 1991;**72**:1039–44.
- 20 Bauer HM, Greer CE, Manos MM. Determination of genital papillomavirus infection by consensus polymerase chain reaction amplification. In: Herrington CS, McGee JO'D, eds. *Diagnostic molecular pathology—a practical approach*, Vol. II. Oxford: Oxford University Press, 1991:131–51.
- 21 Albores-Saavedra J, Manivel C, Mora A, *et al*. The solid variant of adenoid cystic carcinoma of the cervix. *Int J Gynecol Pathol* 1992;**11**:2–10.
- 22 Scully RE, Bonfiglio TA, Kurman RJ, *et al*. *Histological typing of female genital tract tumors. World Health Organization international histological classification of tumors*, New York: Springer-Verlag, 1994.

- 23 **Colby TV**, Koss MN, Travis WD. Tumors of the lower respiratory tract. In: *Atlas of tumor pathology*, 3rd series, fascicle 13. Washington DC: Armed Forces Institute of Pathology, 1995.
- 24 **Grayson W**, Taylor L, Cooper K. Adenoid cystic and basal carcinoma of the uterine cervix: comparative morphologic, mucin and immunohistochemical profile of two rare neoplasms of putative "reserve cell" origin. *Am J Surg Pathol* 1999;**23**:448–58.
- 25 **Wick MR**. Neuroendocrine neoplasia: current concepts. *Am J Clin Pathol* 2000;**113**:331–5.
- 26 **Jiang SX**, Kameya T, Shoji M, et al. Large cell neuroendocrine carcinoma of the lung: a histologic and immunohistochemical study of 22 cases. *Am J Surg Pathol* 1998;**22**:526–37.
- 27 **Crum CP**. The molecular biology of neuroendocrine cervical carcinoma: are we witnessing early or late events? *Gynecol Oncol* 1999;**72**:1–2.

### New JCP online submission and review system

We are pleased to inform authors and reviewers of the new online submission and review system at JCP. Developed by High-Wire Press (CA, USA), Bench Press is a fully integrated electronic system that utilises the web to allow rapid and efficient submission of manuscripts. It also allows the peer review process to be conducted entirely online. We are one of the first journals in the BMJ Special Journals group to go online in this way. The aim, apart from saving trees, is to speed up the often frustratingly slow process (for both authors and editors) from submission to publication. Many reviewers might appreciate this too. Authors may submit their manuscript in any standard word processing software. Acceptable standard graphic formats include: jpeg, tiff, gif, and eps. The text and graphic files are automatically converted to PDF for ease of distribution and reviewing purposes. Authors are asked to approve their submission before it formally enters the reviewing process. On approval by the authors, the submission is passed to the editor and/or reviewers via the web. All transactions are secure.

To access the system click on "SUBMIT YOUR MANUSCRIPT HERE" on the JCP homepage: <http://www.jclinpath.com>, or you can access Bench Press directly at <http://submit-jcp.bmjjournals.com>.

We are very excited with this new development and would encourage authors and reviewers to use the online system whenever possible. As editors, we will use it all the time, the up side being lack of need to travel to the editorial office to deal with papers, the down side having no more excuses to postpone decisions on papers because we are "at a meeting"!

The system is very easy to use and should be a big improvement on the current peer review process. Full instructions can be found on Bench Press <http://submit-jcp.bmjjournals.com> and JCP online at <http://www.jclinpath.com>. Please contact Natalie Davies, Project Manager, [ndavies@bmjgroup.com](mailto:ndavies@bmjgroup.com), for any further information.

**H Holzel, P van Diest**