

CARDIOVASCULAR MEDICINE

Myocardial performance index for assessment of left ventricular outcome in successfully recanalised anterior myocardial infarction

M Kato, K Dote, S Sasaki, K Goto, H Takemoto, S Habara, D Hasegawa

Heart 2005;91:583–588. doi: 10.1136/hrt.2004.035758

See end of article for authors' affiliations

Correspondence to:
Dr Masaya Kato,
Department of Cardiology,
Hiroshima City Asa
Hospital, 2-1-1
Kabeminami, Asakita-ku,
Hiroshima 731-0293,
Japan; ms-katou@asa-
hosp.city.hiroshima.jp

Accepted 13 July 2004

Objective: To investigate whether the myocardial performance index (MPI) can predict left ventricular functional outcome in patients with early recanalisation after anterior acute myocardial infarction (MI) and to determine when the index should be measured.

Design: MPI was measured serially by two dimensional Doppler echocardiography after successful percutaneous coronary intervention (PCI). Left ventricular function was evaluated by echocardiography and left ventriculography. To assess coronary microvascular damage, the coronary flow velocity pattern was measured immediately after PCI with a Doppler guidewire.

Setting: Hiroshima City Asa Hospital.

Patients: 32 consecutive patients with their first anterior acute MI who had complete occlusion of left anterior descending coronary artery.

Interventions: Successful PCI within six hours of symptom onset.

Main outcome measures: Left ventricular anterior wall motion score index (A-WMSI), left ventricular end diastolic pressure (LVEDP), left ventricular ejection fraction (LVEF), and left ventricular end diastolic volume (LVEDV).

Results: There was a significant negative correlation between MPI on day 2 and the coronary diastolic deceleration time ($r = -0.66$, $p < 0.002$), as well as a significant positive correlation with the coronary diastolic deceleration rate ($r = 0.74$, $p < 0.0001$). MPI on day 2 was significantly correlated with the short and long term changes of A-WMSI and with the short term changes of LVEDP. Furthermore, MPI on day 2 was significantly correlated with the short and long term changes of LVEF ($r = -0.52$, $p < 0.003$, and $r = -0.64$, $p < 0.0008$, respectively) and of LVEDV ($r = 0.51$, $p < 0.003$, and $r = 0.41$, $p < 0.05$, respectively).

Conclusions: Doppler derived MPI on day 2, representative of the early coronary microvascular state, can predict the left ventricular functional outcome after early successful recanalisation of a patient's first anterior acute MI.

Myocardial salvage after reperfusion may be limited by deleterious changes in the microcirculation of the previously ischaemic tissue, which can result in a progressive decrease of capillary blood flow to potentially viable myocytes (the no reflow phenomenon). The acute loss of part of the myocardium also results in an abrupt increase of the load on the rest of the heart that induces myocardial remodelling.¹ Studies^{2–5} have shown that the optimum time for estimating microvascular integrity by myocardial contrast echocardiography to predict myocardial viability may be one day after recanalisation in acute myocardial infarction (MI). These studies have shown that microvascular injury is already partially healed and neovascularisation is occurring within the infarcted area on day 2 after the event.

The myocardial performance index (MPI) is a simply measurable Doppler derived index of combined systolic and diastolic myocardial performance, which is reported to be useful for evaluating the prognosis after acute MI.^{6–9} The present study investigated whether the MPI can be used to predict left ventricular functional outcome in patients with early recanalisation after acute anterior MI, as well as the optimum time to measure the index for predicting left ventricular outcome.

METHODS

Patient population and study design

Among 70 consecutive patients with their first anterior acute MI and emergency percutaneous coronary intervention

(PCI), we enrolled 32 consecutive patients (24 men and eight women) aged from 45–82 years (mean (SD) age 66 (11) years) with a completely occluded proximal or middle segment of the left anterior descending coronary artery on emergency coronary angiography and who underwent successful PCI within six hours after the onset of symptoms. Acute MI was diagnosed on the basis of chest pain lasting for over 30 minutes, ST elevation of at least 2 mm in two adjacent leads on the ECG, and an increase of serum creatine kinase to more than twice the upper limit of normal. We excluded 13 patients with spontaneous coronary recanalisation, one patient with occlusion of the distal segment of the left anterior descending coronary artery, six patients who underwent PCI more than six hours after symptom onset, eight patients whose cardiac function could not be evaluated by emergency left ventriculography because of their poor haemodynamic function, and 10 patients with restenosis or reocclusion of the culprit lesion within six months after revascularisation. None of the enrolled patients had atrial fibrillation, atrial flutter, atrioventricular block, severe mitral or aortic valvar disease, or severe pericardial effusion. In all patients, MPI was measured serially just after, one day after,

Abbreviations: A-WMSI, anterior wall motion score index; LVEDP, left ventricular end diastolic pressure; LVEDV, left ventricular end diastolic volume; LVEF, left ventricular ejection fraction; MI, myocardial infarction; MPI, myocardial performance index; PCI, percutaneous coronary intervention; TIMI, thrombolysis in myocardial infarction

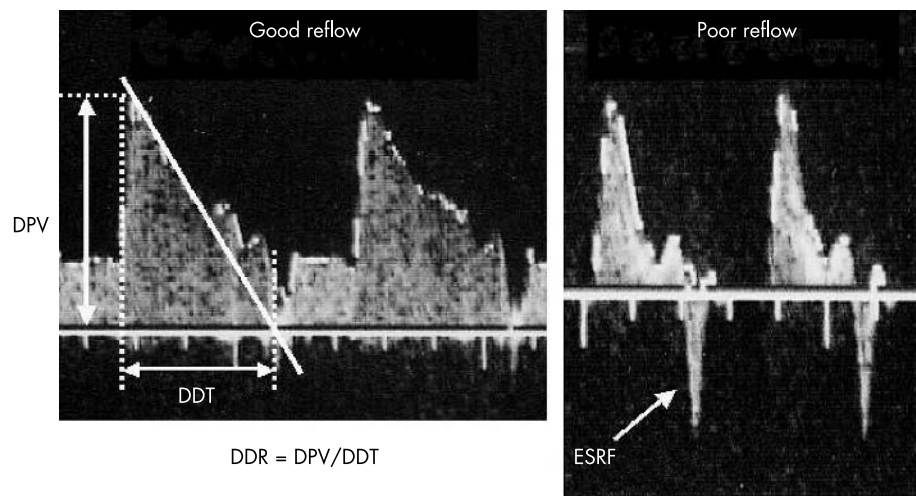

Figure 2 Schema for measurement of Doppler coronary flow velocity spectra. Peak antegrade coronary flow velocity during diastole (DPV) and deceleration time of diastolic velocity (DDT) are determined. The rate of decrease of flow velocity during diastole is calculated as the diastolic deceleration rate (DDR). Pathological rapid early coronary systolic retrograde flow (ESRF) is defined as a negative peak velocity ≥ 10 cm/s and duration ≥ 60 ms (arrow).

peak velocity ≥ 10 cm/s and duration ≥ 60 ms.¹⁴ All measurements were repeated three times and the mean values were calculated.

Statistical analysis

Data are expressed as the mean (SD). The χ^2 test and the *t* tests were used to compare categorical and continuous variables, respectively, between groups. Linear regression analysis was used to determine the relation between continuous variables. A probability value of $p < 0.05$ was considered to indicate significance.

RESULTS

Patient characteristics

Table 1 summarises baseline characteristics of 32 patients. Stents were placed in 29 patients. Two patients were treated with directional coronary atherectomy alone and one patient was treated with balloon angioplasty alone. No patients died during the first year after the onset of MI.

Table 1 Baseline characteristics of 32 patients

Age (years)	66 (11)
Men	24 (75%)
Elapsed time from symptom onset to reperfusion (hours)	3.4 (1.5)
Culprit site	
Proximal LAD	14 (44%)
Middle LAD	18 (56%)
Killip class \geq II	3 (9%)
IABP deployment	3 (9%)
Hypertension	20 (63%)
Diabetes mellitus	11 (34%)
Hyperlipidaemia	18 (56%)
Current smoking	12 (38%)
Oral drugs after PCI	
ACE inhibitor	24 (75%)
ARB	3 (9%)
β Blocker	1 (3%)
Calcium antagonist	1 (3%)
Nitrate	1 (3%)
Statin	15 (47%)
Ticlopidine	31 (97%)
Aspirin	19 (59%)

Data are numbers of patients or mean (SD).

ACE, angiotensin converting enzyme; ARB, angiotensin II receptor blocker; IABP, intra-aortic balloon pump counterpulsation; LAD, left anterior descending artery; PCI, percutaneous coronary intervention.

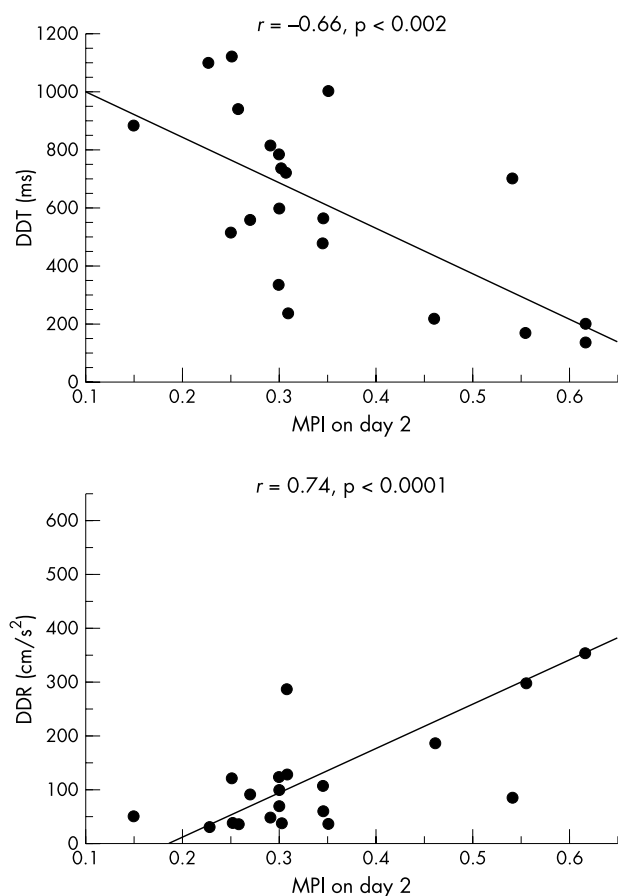

Figure 3 Correlation between MPI on day 2 and the coronary diastolic flow pattern. MPI on day 2 has a significant negative correlation with coronary diastolic deceleration time (DDT) but a significant positive correlation with coronary diastolic deceleration rate (DDR).

MPI and coronary flow velocity patterns

Mean (SD) MPI one day after PCI (0.34 (0.13)) was significantly less than at one week after PCI (0.42 (0.17)). MPI just after PCI (0.37 (0.13)) was similar to MPI on day 2 and day 7. Early systolic retrograde coronary flow was observed in nine of the 22 patients. In patients with early systolic retrograde coronary flow, MPI on day 2 after PCI was significantly larger than in patients without such flow (0.43

Table 2 Correlation between serial measurements of myocardial performance index (MPI) and left ventricular functional variables

	MPI					
	Just after PCI		Day 2		Day 7	
	r	p Value	r	p Value	r	p Value
Peak CK	0.11	0.56	0.74	<0.0001	0.29	0.11
Peak CK-MB	0.004	0.98	0.71	<0.0001	0.16	0.39
Percentage change in A-WMSI after PCI						
After 1 week	0.18	0.33	0.44	<0.02	0.23	0.20
After 6 months	0.11	0.60	0.62	<0.002	0.30	0.14
Percentage change in LVEDP after PCI						
After 1 week	0.26	0.16	0.38	<0.04	0.07	0.71
After 6 months	0.18	0.41	0.16	0.45	0.14	0.52
Percentage change in LVEF after PCI						
After 1 week	-0.24	0.19	-0.52	<0.003	-0.32	0.07
After 6 months	-0.22	0.31	-0.64	<0.0008	-0.29	0.16
Percentage change in LVEDV after PCI						
After 1 week	0.17	0.37	0.51	<0.003	0.24	0.18
After 6 months	0.03	0.87	0.41	<0.05	0.16	0.47

A-WMSI, anterior wall motion score index; CK, creatine kinase; CK-MB, creatine kinase MB isoenzyme; LVEDP, left ventricular end diastolic pressure; LVEDV, left ventricular end diastolic volume; LVEF, left ventricular ejection fraction.

(0.13) ν 0.29 (0.09), $p < 0.007$), whereas MPI immediately after PCI was similar in both groups (0.41 (0.13) ν 0.36 (0.14), $p = 0.41$). There was a significant negative correlation between MPI on day 2 and the peak systolic coronary flow velocity ($r = -0.54$, $p < 0.02$). Moreover, MPI on day 2 was negatively correlated with the coronary diastolic deceleration time and positively correlated with the coronary diastolic deceleration rate (fig 3). At one week after PCI, MPI was also larger in patients who had early systolic retrograde coronary flow than in patients who did not have early systolic retrograde coronary flow (0.50 (0.21) ν 0.32 (0.14), $p < 0.04$).

MPI and left ventricular function

A significant positive correlation was observed between MPI on day 2 and the peak concentrations of creatine kinase and creatine kinase MB isoenzyme (table 2). LVEDP and LVEDV before PCI were not correlated with MPI on day 2. LVEF before PCI was only weakly correlated with MPI on day 2 ($r = -0.35$, $p < 0.05$). A-WMSI just after PCI was significantly correlated with MPI on day 2 ($r = 0.47$, $p < 0.008$). Although MPIs measured immediately after PCI (0.37 (0.13)) and one week after PCI (0.42 (0.30)) were not correlated with

the percentage changes of A-WMSI, LVEDP, LVEF, and LVEDV at one week and six months after PCI, MPI measured on day 2 (0.34 (0.13)) was significantly correlated with these parameters (table 2). Table 3 shows the actual changes in LVEDP, LVEF, and LVEDV in patients with MPI ≤ 0.35 and > 0.35 .

DISCUSSION

This is the first study to show that the MPI on day 2 reflects myocardial perfusion after coronary revascularisation and that MPI can be used to predict the outcome of left ventricular systolic and diastolic function and the extent of time dependent left ventricular dilatation in the remote period after acute anterior MI. A recent study⁶⁻⁹ showed that MPI reflects the severity of left ventricular dysfunction and has prognostic value in patients with acute MI. Moller and colleagues⁷ showed that the Doppler derived MPI measured on day 1 is a predictor of early left ventricular dilatation and cardiac death after a first acute MI. Most of the patients in these studies, however, did not undergo emergency direct PCI and it is uncertain whether the culprit coronary lesions were successfully recanalised. All of our study patients were successfully treated with PCI within six hours after the onset of symptoms and were alive during a one year follow up after MI. Furthermore, other studies included patients with various infarction sites and only 34–52% with acute anterior MI. Although Poulsen and colleagues⁶ observed serial changes of MPI in acute MI, they measured MPI only on days 1 and 5 after admission and observed only a weak correlation between MPI and peak creatine kinase MB isoenzyme. Recent studies^{15, 16} failed to find any independent prognostic impact of global MPI in patients with acute MI. Baseline LVEF, left ventricular systolic volume index, and E wave deceleration time emerged as strong independent predictors of death and heart failure. However, those studies also examined patients with various infarction sites and without successful direct PCI.

Mean MPIs in the prior studies were greater than the value measured in our study. In several previous studies the normal mean (SD) of MPI has been determined to be 0.35 (0.05). Indeed, the normal mean of MPI in patients with no history of heart diseases, normal blood pressure, and normal two dimensional and Doppler echocardiography in our institute was 0.34 (0.05). It is unknown exactly why MPI in many patients with anterior MI was lower than what is seen in

Table 3 MPI on day 2 and left ventricular functional variables

	MPI on day 2		p Value
	≤ 0.35	> 0.35	
A-WMSI			
Just after PCI	2.80 (0.12)	2.91 (0.22)	0.07
1 Week after PCI	2.52 (0.58)	2.97 (0.20)	<0.03
6 Months after PCI	1.85 (0.63)	2.60 (0.71)	<0.02
LVEDP (mm Hg)			
Just after PCI	30 (5)	30 (8)	0.70
1 Week after PCI	20 (5)	24 (6)	0.09
6 Months after PCI	21 (5)	25 (5)	0.08
LVEF (%)			
Just after PCI	46 (7)	42 (10)	0.26
1 Week after PCI	54 (12)	42 (12)	<0.02
6 Months after PCI	66 (12)	49 (19)	<0.02
LVEDV (ml)			
Just after PCI	123 (26)	129 (16)	0.47
1 Week after PCI	121 (34)	144 (26)	0.06
6 Months after PCI	114 (36)	144 (43)	0.09

Data are mean (SD).

healthy people. One possibility is that left ventricular functions are overcompensated by non-infarcted and salvaged myocardium during the 24 hours after successful PCI. In support of this view, MPI was significantly less one day after PCI than one week after PCI.

Previous studies with a Doppler guidewire^{14 17–19} have shown that a low average systolic peak velocity, a rapid diastolic flow velocity deceleration time, a high diastolic flow velocity deceleration rate, and the existence of early systolic retrograde coronary flow immediately after PCI reflect more severe microvascular damage in the area at risk and are related to no reflow phenomenon. The coronary blood flow pattern was reported to be only slightly improved during the 24 hours after PCI.¹⁷ Previous studies of patients with acute MI^{2–5} have suggested that the optimum time to estimate microvascular integrity by myocardial contrast echocardiography for predicting myocardial viability may be one day after revascularisation. Our MPI results support these reports of left ventricular systolic function after PCI. We showed that the extent of time dependent left ventricular dilatation may also be determined by one day after recanalisation.

Postinfarction left ventricular remodelling is influenced by various mechanical, neurohormonal, and genetic factors. This process has been arbitrarily divided into an early phase during which the infarct zone expands and a late phase associated with time dependent left ventricular dilatation, distortion of ventricular shape, and mural hypertrophy. Although late remodelling is influenced by various factors including the renin–angiotensin system (providing the rationale for treatment with angiotensin converting enzyme inhibitors), left ventricular time dependent dilatation and deterioration of left ventricular contractility in the remote period may be determined in the early stage after successful revascularisation. Previous studies^{2 3} have suggested that microvascular injury was already partially healed and that neovascularisation within the infarcted area had begun by day 2. Indeed, our Doppler guidewire study showed that MPI on day 2 reflected the damage to the coronary microvasculature immediately after PCI. Therefore, there seems to be a need for more effective methods of preventing microvascular injury within 24 hours after coronary revascularisation. Nevertheless, left ventricular diastolic dysfunction after MI could not be completely determined in the early phase because Doppler derived MPI on day 2 did not predict the change in LVDP during six months in our study.

MPI is a simply measurable Doppler derived index of combined systolic and diastolic myocardial performance,^{6–9 20 21} which is easily applicable to the assessment of overall right and left ventricular myocardial function. In brief, left ventricular systolic dysfunction lengthens the pre-ejection period and shortens the ejection time, so that the pre-ejection period to ejection time ratio increases. The value of the time constant of left ventricular relaxation increases through all stage of diastolic dysfunction, so that isovolumic relaxation time becomes prolonged with abnormal relaxation. Shortened ejection time with premature mitral valve closure and prolongation of isovolumic contraction time compensate for increased left ventricular filling pressure. As a result, MPI increases and provides functional information.²² The advantages of this index are reported to be less dependence on the heart rate and blood pressure, no influence of geometric changes of the ventricle, easy quantitative assessment, suitability for follow up studies, and cost effectiveness. Most patients with acute MI can be easily evaluated with this index when compared with other methods such as myocardial contrast echocardiography, dobutamine stress echocardiography, Doppler guidewire studies, and thallium-201 scintigraphy.^{2 3 14 17 23–25} However, the MPI is unsuitable for the evaluation of left ventricular function in patients with

atrial fibrillation, atrial flutter, atrioventricular block, severe mitral or aortic valvar disease, and severe pericardial effusion because these factors significantly influence the patterns of left ventricular inflow and outflow.

Study limitations

We excluded patients with atrial fibrillation, atrial flutter, atrioventricular block, severe mitral or aortic valvar disease, and severe pericardial effusion. As with other methods, the MPI may be affected to some degree by loading conditions.²⁶ This is the limitation of our study of Doppler derived MPI.

Conclusions

Doppler derived MPI on day 2 after early successful coronary revascularisation may be representative of the early coronary microvascular state and can predict the eventual improvement of left ventricular systolic function and late remodelling in patients with their first anterior acute MI. Further investigations seem to be needed to develop more effective methods for preventing microvascular injury within 24 hours after coronary revascularisation.

Authors' affiliations

M Kato, K Dote, S Sasaki, K Goto, H Takemoto, S Habara, D Hasegawa, Department of Cardiology, Hiroshima City Asa Hospital, Hiroshima, Japan

REFERENCES

- 1 Sutton MG, Sharpe N. Left ventricular remodeling after myocardial infarction: pathophysiology and therapy. *Circulation* 2000;**101**:2981–8.
- 2 Sakuma T, Hayashi Y, Sumii K, et al. Prediction of short- and intermediate-term prognoses of patients with acute myocardial infarction using myocardial contrast echocardiography one day after recanalization. *J Am Coll Cardiol* 1998;**32**:890–7.
- 3 Sakuma T, Otsuka M, Okimoto T, et al. Optimal time for predicting myocardial viability after successful primary angioplasty in acute myocardial infarction: a study using myocardial contrast echocardiography. *Am J Cardiol* 2001;**87**:687–92.
- 4 Lepper W, Sieswerda GT, Vanoverschelde JL, et al. Predictive value of markers of myocardial reperfusion in acute myocardial infarction for follow-up of left ventricular function. *Am J Cardiol* 2001;**88**:1358–63.
- 5 Lepper W, Hoffmann R, Kamp O, et al. Assessment of myocardial reperfusion by intravenous myocardial contrast echocardiography and coronary flow reserve after primary percutaneous transluminal coronary angioplasty in patients with acute myocardial infarction. *Circulation* 2000;**101**:2368–74.
- 6 Poulsen SH, Jensen SE, Nielsen JC, et al. Serial changes and prognostic implications of a Doppler-derived index of combined left ventricular systolic and diastolic myocardial performance in acute myocardial infarction. *Am J Cardiol* 2000;**85**:19–25.
- 7 Møller JE, Sondergaard E, Poulsen SH, et al. The Doppler echocardiographic myocardial performance index predicts left-ventricular dilation and cardiac death after myocardial infarction. *Cardiology* 2001;**95**:105–11.
- 8 Szymanski P, Rezler J, Stec S, et al. Long-term prognostic value of an index of myocardial performance in patients with myocardial infarction. *Clin Cardiol* 2002;**25**:378–83.
- 9 Møller JE, Egstrup K, Kober L, et al. Prognostic importance of systolic and diastolic function after acute myocardial infarction. *Am Heart J* 2003;**145**:147–53.
- 10 Schiller NB, Shah PM, Crawford M, et al. Recommendations for quantitation of the left ventricle by two-dimensional echocardiography: American Society of Echocardiography Committee on Standards, Subcommittee on Quantitation of Two-Dimensional Echocardiograms. *J Am Soc Echocardiogr* 1989;**2**:358–67.
- 11 Smart SC, Sawada S, Ryan T, et al. Low-dose dobutamine echocardiography detects reversible dysfunction after thrombolytic therapy of acute myocardial infarction. *Circulation* 1993;**88**:405–15.
- 12 Kennedy JW, Trenholme SE, Kasser IS. Left ventricular volume and mass from single-plane cineangiogram: a comparison of anteroposterior and right anterior oblique methods. *Am Heart J* 1970;**80**:343–52.
- 13 Haase J, Di Mario C, Slager CJ, et al. In-vivo validation of on-line and off-line geometric coronary measurements using insertion of stenosis phantoms in porcine coronary arteries. *Cathet Cardiovasc Diagn* 1992;**27**:16–27.
- 14 Iwakura K, Ito H, Takiuchi S, et al. Alteration in the coronary blood flow velocity pattern in patients with no reflow and reperfused acute myocardial infarction. *Circulation* 1996;**94**:1269–75.
- 15 Schwammenthal E, Adler Y, Amichai K, et al. Prognostic value of global myocardial performance indices in acute myocardial infarction: comparison to measures of systolic and diastolic left ventricular function. *Chest* 2003;**124**:1645–51.

- 16 **Hole T**, Skaerpe T. Myocardial performance index (Tei index) does not reflect long-term changes in left ventricular function after acute myocardial infarction. *Echocardiography* 2003;**20**:1–7.
- 17 **Lepper W**, Sieswerda GT, Franke A, et al. Repeated assessment of coronary flow velocity pattern in patients with first acute myocardial infarction. *J Am Coll Cardiol* 2002;**39**:1283–9.
- 18 **Kawamoto T**, Yoshida K, Akasaka T, et al. Can coronary blood flow velocity pattern after primary percutaneous transluminal coronary angiography predict recovery of regional left ventricular function in patients with acute myocardial infarction? *Circulation* 1999;**100**:339–45.
- 19 **Wakatsuki T**, Nakamura M, Tsunoda T, et al. Coronary flow velocity immediately after primary coronary stenting as a predictor of ventricular wall motion recovery in acute myocardial infarction. *J Am Coll Cardiol* 2000;**35**:1835–41.
- 20 **Tei C**, Nishimura RA, Seward JB, et al. Noninvasive Doppler-derived myocardial performance index: correlation with simultaneous measurements of cardiac catheterization measurements. *J Am Soc Echocardiogr* 1997;**10**:169–78.
- 21 **Yeo TC**, Dujardin KS, Tei C, et al. Value of a Doppler-derived index combining systolic and diastolic time intervals in predicting outcome in primary pulmonary hypertension. *Am J Cardiol* 1998;**81**:1157–61.
- 22 **Szymanski P**, Rezler J, Stec S, et al. Long-term prognostic value of an index of myocardial performance in patients with myocardial infarction. *Clin Cardiol* 2002;**25**:378–83.
- 23 **Botvinick EH**, Perez-Gonzalez JF, Dunn R, et al. Late prognostic value of scintigraphic parameters of acute myocardial infarction size in complicated myocardial infarction without heart failure. *Am J Cardiol* 1983;**51**:1045–51.
- 24 **Picano E**, Sicari R, Landi P, et al. Prognostic value of myocardial viability in medically treated patients with global left ventricular dysfunction early after an acute uncomplicated myocardial infarction: a dobutamine stress echocardiographic study. *Circulation* 1998;**98**:1078–84.
- 25 **Sicari R**, Varga A, Picano E, et al. Comparison of combination of dipyridamole and dobutamine during echocardiography with thallium scintigraphy to improve viability detection. *Am J Cardiol* 1999;**83**:6–10.
- 26 **Moller JE**, Poulsen SH, Egstrup K. Effects of preload alterations on a new Doppler echocardiographic index of combined systolic and diastolic performance. *J Am Soc Echocardiogr* 1999;**13**:1065–72.

IMAGES IN CARDIOLOGY

doi: 10.1136/hrt.2004.040667

The “tricolore” sign of heart failure

A 73 year old male patient with ischaemic cardiomyopathy and congestive heart failure (New York Heart Association functional class IV) presented with cachexia and chronic pleural effusion. He was sent for abdominal and thoracic computed tomography (CT) scans to rule out malignancy. Aside from cardiomegaly and pleural effusion the CT showed few developmental cysts of the liver but no suspicion of a malignant tumour.

The images were unusual for a distinctive trilaminar contrast density in the inferior vena cava (panel A) that was found 70 seconds after dye injection into the right cubital vein. The opaque bottom layer was explained by a substantial retrograde flow of almost undiluted contrast medium below the level of the right atrium. The middle layer consisted of contrasted blood returning from both renal veins into the

inferior vena cava after first passing through the kidneys. The top layer represented poorly contrasted blood mainly returning from the lower extremities.

This study is remarkable because there was almost no admixture between these three distinctly contrasted layers. We attribute this “tricolore phenomenon” of heart failure to the physicochemical properties of the contrast medium in coherence with slow laminar flow secondary to low cardiac output.

H Liptau
J Gellissen
H Schunkert

heribert.schunkert@innere2.uni-luebeck.de



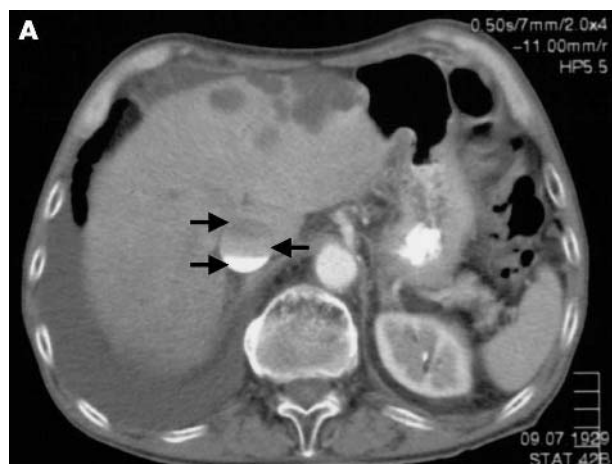

Abdominal CT scan 70 s after antecubital intravenous administration of 70 ml contrast medium (flow 2 ml/s) in a patient with low output heart failure. Note the inferior vena cava displays three distinct layers of contrasted blood (61 HU, 126 HU, and 785 HU, arrowheads), indicating slow laminar blood flow.



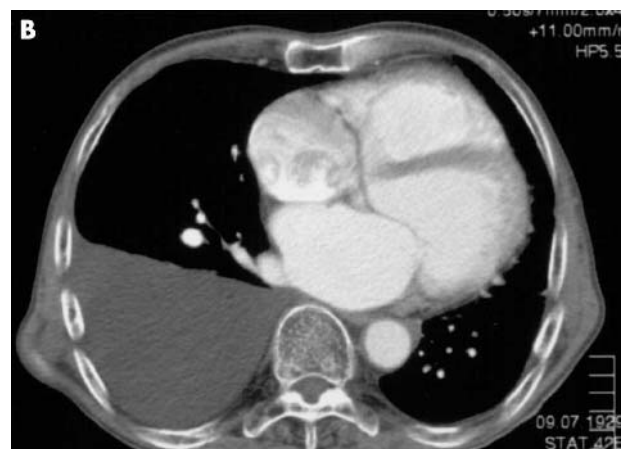

Thoracic CT scan depicting basal parts of the enlarged heart. A seemingly turbulent influx of contrast medium is seen in the right atrium while the other cardiac cavities display a homogeneous density.