

CASE REPORT

Giant left atrial mass in an asymptomatic patient

S Lamparter, R Moosdorf, B Maisch

Heart 2004;90:e24 (<http://www.heartjnl.com/cgi/content/full/90/5/e24>). doi: 10.1136/hrt.2003.028910

A large atrial myxoma, attached in an atypical location, was identified in the left atrium of a 70 year old patient. Although the tumour occupied a large part of the left atrium the patient remained in sinus rhythm and displayed no symptoms.

Atrial myxoma is the most common benign primary tumour of the heart and may be a major cause of patient morbidity and mortality. Clinical manifestations depend on the chamber in which the myxoma is located and include rhythm disturbances, embolisation, heart failure, myocardial infarction and even sudden death. However, in an asymptomatic patient it is more difficult to reach a diagnosis.

CASE REPORT

We report on a 70 year old female patient who was admitted to hospital with a diagnosis of two isolated hepatic metastases originating from colorectal cancer. A left sided hemicolectomy had been performed one year earlier because of mechanical bowel obstruction caused by a sigma carcinoma without the presence of distant metastases. Surgery was followed by adjuvant chemotherapy with 5-fluorouracil and leucovorin.

At presentation the patient appeared to be in excellent health with no major complaints. On physical examination, the patient was afebrile, normotensive, and had a regular pulse rate without orthostatic changes. Cardiovascular examination revealed a high grade protosystolic murmur at



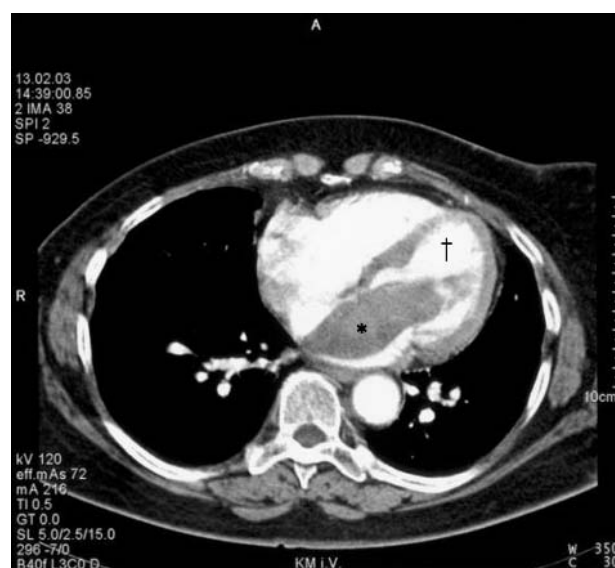

Figure 1 Computed tomographic scan of the thorax showing a space occupying mass (*) attached to the posterolateral wall of the left atrium, prolapsing into the left ventricular cavum (†).

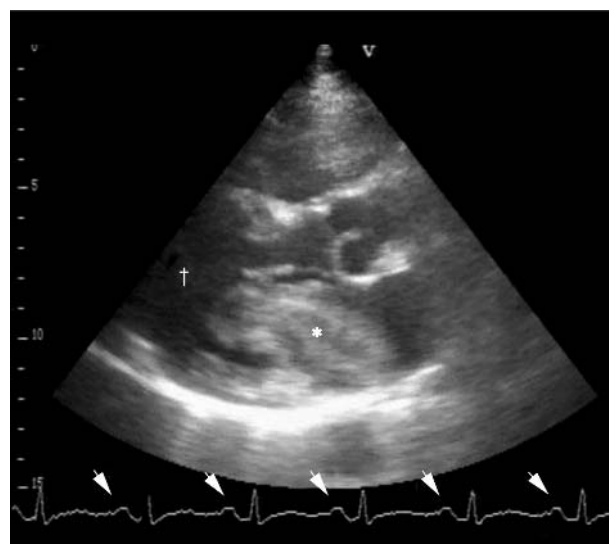

Figure 2 Echocardiogram showing some details as in fig 1; although the left atrium is almost completely occupied by the myxoma, the patient is still in sinus rhythm (arrowheads).

the apex radiating into the axilla. No jugular venous distension was observed. The findings on abdominal and pulmonary examination were unremarkable and a detailed neurological examination gave normal results. During the staging procedures, a 10 × 3 cm tumour mass was identified in the left atrium by computer tomography (fig 1). Echocardiography studies demonstrated a partly cystic tumour mass with attachment at the posterior left atrial wall (fig 2) and showed a diastolic prolapse into the mid-left

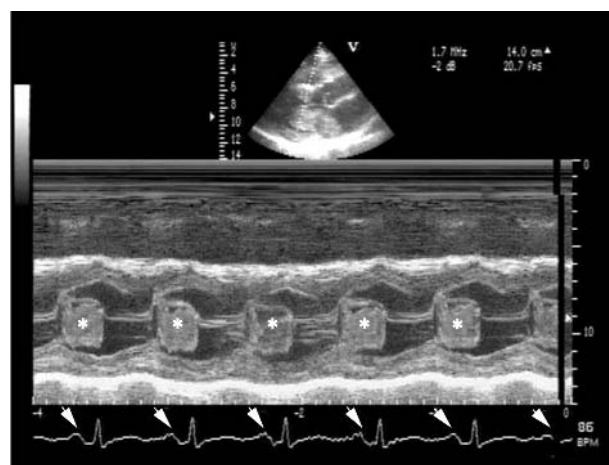

Figure 3 Further echocardiogram showing diastolic prolapse into the mid-left ventricular cavum, the patient remaining in sinus rhythm all the time.



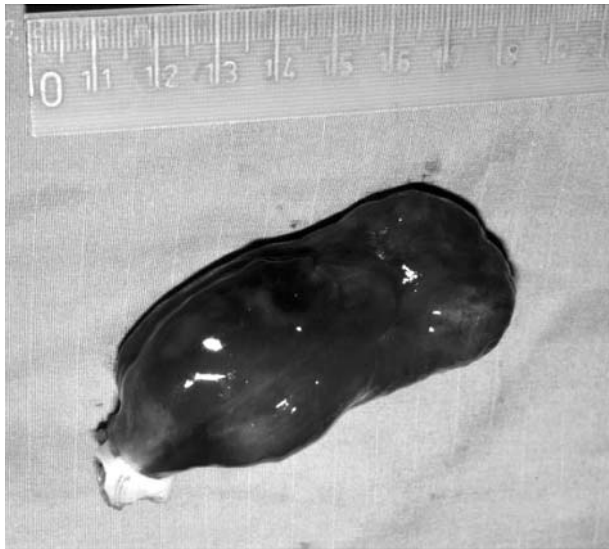

Figure 4 Macroscopic aspect of the resected mass.

ventricular cavum (fig 3). The inter-atrial septum and the left atrial auriculum were free of any tumour mass. A pericardial effusion was not detected. The antegrade mitral flow was unaffected with no sign of obstruction; however, a moderate mitral regurgitation with secondary pulmonary hypertension was affected because of an impediment of co-adaptation of the mitral leaflets by the tumour. Although there was almost complete occupation of the left atrium by the tumour mass, the patient was still in sinus rhythm without any history of rhythm disturbances. After uneventful resection of the tumour (fig 4), histological analysis of the mass revealed abundant myxomatous stroma, which is characteristic of myxoma, adjacent to normal myocardium.¹

DISCUSSION

The present case demonstrates some interesting features. Firstly, the usual site of attachment of a myxoma is in the area of the fossa ovalis. It is rare to find a myxoma attached at the posterior left atrial wall and this raised suspicion of malignancy, especially as the patient had an underlying metastatic disease. Furthermore, various clinical signs and symptoms produced by cardiac myxomas have been reported in the literature; however, asymptomatic giant cardiac myxomas of the left atrium, as described in this patient, are very rare. In the US Armed Forces Institute of Pathology series only 16 of 130 patients with left and right heart myxomas were asymptomatic and myxomas were detected incidentally.² The patient described here was still in sinus rhythm although an atrial distension caused by mitral regurgitation was detected. Taken together, asymptomatic giant left atrial myxomas are very rare, they can attach at atypical locations, and in such cases underlying malignancy should be considered.

Authors' affiliations

S Lamparter, B Maisch, Department of Internal Medicine and Cardiology, Heart Centre, Philipps University of Marburg, Marburg, Germany

R Moosdorf, Department of Thoracic Surgery, Heart Centre, Philipps University of Marburg

Correspondence to: Dr S Lamparter, Department of Internal Medicine and Cardiology, Philipps University, Baldingerstrasse, D-35033 Marburg, Germany; lamparte@mail.uni-marburg.de

Accepted 13 November 2003

REFERENCES

- 1 **Ferrans VJ**, Roberts WC. Structural features of cardiac myxomas. Histology, histochemistry, and electron microscopy. *Hum Pathol* 1973;4:111-46.
- 2 **McAllister HA Jr**, Fenoglio JJ Jr. tumors of the cardiovascular system. Fascicle 15, second series. *Atlas of tumor pathology*. Washington, DC: Armed Forces Institute of Pathology, 1978.