

Salmonella osteomyelitis in childhood

A report of 63 cases seen in Nigerian children of whom 57 had sickle cell anaemia

A A ADEYOKUNNU AND R G HENDRICKSE

Department of Paediatrics, University College Hospital, Ibadan, Nigeria, and Department of Tropical Paediatrics, Liverpool School of Tropical Medicine

SUMMARY A review of 63 Nigerian children with salmonella osteomyelitis showed that in all but 2 of them the disease occurred in association with HbS either in the homozygous state (57 patients) or in heterozygous combination with other haemoglobins (4 patients). Osteomyelitis was most prevalent during the first 2 years of life, and boys were more often affected than girls. In the majority, multiple sites were involved and lesions were usually bilateral and often symmetrical. *Salmonella* sp. was isolated from blood or pus, or both, in all patients. In some patients additional pathogens were also isolated from blood or pus. Clinical presentation was variable. In many patients the illness was slight and they were treated entirely as outpatients, but serious toxæmia, severe bone lesions with pathological fractures, and chronic suppuration occurred in others. Most patients responded well to chloramphenicol and conservative management. There were 4 deaths. 17 patients recovered with sequelae.

It is suggested that the peculiar susceptibility of patients with sickle cell anaemia to salmonella osteomyelitis is due to spread of salmonella from the intestine facilitated by devitalisation of gut caused by intravascular sickling, and that infarcts in bone became infected either by transient bacteraemia or by activation of dormant foci of salmonella in bone marrow when tissues are devitalised. It is further suggested that immunological defects in sicklers may impair host response to infection, while haemolysis and hepatic dysfunction, both of which occur in sickle cell anaemia, favour propagation of salmonellae.

Salmonella infections are universally prevalent and the infection rate is considerably higher in early childhood than later in life.¹⁻³ Clinical manifestations of infection are many and various but reports indicate that salmonella osteomyelitis is peculiarly rare.⁴⁻⁹ Patients with sickle cell anaemia appear to have a greater susceptibility to this complication than nonsicklers.¹⁰⁻¹¹ Salmonella osteomyelitis, even among patients with sickle cell anaemia cannot, on the basis of reports published to date, be regarded as common.

The first report of the peculiar association of sickle cell anaemia with salmonella osteomyelitis was by Carrington in 1925.¹² In 1951, Hodges and Holt in the USA,¹³ and Lambotte-Legrand in the

Belgian Congo³⁵ independently drew attention to the special susceptibility of patients with sickle cell anaemia to salmonella osteomyelitis.^{13 35} This observation has been amply confirmed by others.^{5 11 14-16} These reports were based on very small numbers of patients, and one of the largest series published to date is that of Hendrickse and Collard in 1960,¹⁶ who reported on 13 cases of salmonella osteomyelitis in Nigerian children, the majority of whom had sickle cell anaemia.

We report here experience of 63 cases of salmonella osteomyelitis, seen over an 8-year period in the Children's Department of University College, Hospital, Ibadan in only 2 of whom the condition was unassociated with HbS.

Patients

All the 63 patients were Nigerian children, mainly of Yoruba origin, living in south-western Nigeria where the hospital is situated. Table 1 shows their

Department of Paediatrics, University College Hospital, Ibadan

A A ADEYOKUNNU, senior lecturer

Department of Tropical Paediatrics, Liverpool School of Tropical Medicine

R G HENDRICKSE, professor of tropical paediatrics

Table 1 Sex and haemoglobin type in 63 patients

Sex	Haemoglobin type				
	SS	SC	AS	SF	AA
Male (n=36)	33	1	—	1	1
Female (n=27)	24	—	1	1	1
Total	57	1	1	2	2

sex and Hb type. It will be seen that 57 patients had sickle cell anaemia (homozygous S disease), two had Hb (AA) and the remainder had HbS in heterozygous combination with Hb A, C, or F. Findings in the S-homozygotes will be presented separately from findings in other patients.

Findings in patients with sickle cell anaemia (HbSS).

Age and sex

Table 2 shows the ages and sexes of patients: boys predominate and in the under 2-year age group there is a 2:1 male to female ratio. It will also be noted that the condition was particularly prevalent during the first 2 years of life and tended to become less so in successive age groups.

Seasonal incidence (Table 3)

Cases occur throughout the year but there is a pronounced increase in prevalence between the months of October and December at the end of the rainy season.

Sites

In most patients, osteomyelitis was present in multiple sites (Table 4). The sites affected varied

Table 4 Number of sites* of salmonella osteomyelitis in 57 patients

No. of sites	No. of cases
1	7
2	17
3	13
4	9
5	5
6 or more	6

*Anatomical sites—for example, hand or foot—not individual bones.

according to the age of the patient. The small bones of the hands and feet were more commonly affected in the youngest patients (Table 5), while in the older ones it was more likely to be the long bones of the arms and legs. In most patients lesions were bilateral and often remarkably symmetrical.

Summary of bacteriology

The diagnosis of salmonella osteomyelitis was based on culture of *Salmonella* sp. from blood in 19 cases, pus in 27 cases, and blood and pus in 11 cases. Species identified included *Salmonella typhi*, *Salmonella typhimurium*, *Salmonella paratyphi*, *Salmonella dublin*, *Salmonella enteritidis*, *Salmonella* group G (probably *Salmonella poona*). In a number of patients specific species identification was not possible because of the lack of specific antisera.

In 31 patients the only pathogens isolated were salmonellae. A remarkable feature of many patients was the isolation of one or more other pathogens, in addition to salmonellae, from pus or blood, or both. In 18 patients one other pathogen was identified (Table 6) while in 8 patients two or more other

Table 2 Ages and sexes of 57 patients with HbSS anaemia complicated by salmonella osteomyelitis

Age (months)	Male (n=33)	Female (n=23)	Total (n=57)
<12	9	4	13 (+1 sex not recorded)
12-23	7	3	10
24-35	3	5	8
36-47	3	2	5
48-59	6	2	8
60-71	1	3	4
72-120	4	4	8

Table 3 Seasonal incidence of 57 cases of salmonella osteomyelitis

Season	No. of cases
January to March	12
April to June	11
July to September	11
October to December	23

Table 5 Frequency of anatomical sites in patients with multiple lesions

Site	Right	Left	Bilateral	Total	Age (years)		
					<2	2-6	7-10
Hand	8	6	8	22	16	4	2
Forearm	3	7	11	21	11	6	4
Humerus	2	3	7	12	4	3	5
Foot	6	3	10	19	16	2	1
Tibia	3	6	14	23	12	5	6
Femur	3	5	2	9	6	2	1
Spine	2	2	2	6	2	2	2
Ribs	—	—	—	3	1	1	1

Table 5b Sites in patients with single lesions

Site	No. of cases (n=7)
Hand	1
Forearm	1
Foot	2
Tibia or fibula	2
Sternum	1

Table 6 Additional pathogens isolated from patients with sickle cell anaemia and salmonella osteomyelitis

Organism	No. of cases (n=18)	Source from which isolated		
		Blood	Pus	Blood and pus
<i>Staphylococcus pyogenes</i>	8	6	1	1
Coliforms	5	2	1	2
<i>Staphylococcus saprophyticus</i>	1	1	—	—
<i>Pseudomonas aeruginosa</i>	1	—	1	—
Micrococci	1	1	—	—
Streptococcus group A	1	—	1	—
<i>Shigella</i> sp.	1	1	—	—

Table 7 Patients with multiple pathogens in addition to salmonellae

No. of pathogens	No. of cases	Types of organisms from pus
2	5	Staphylococcus + Streptococcus (2 cases). Staphylococcus* + coliforms. Staphylococcus* + pseudomonas. Coliforms + diphtheroids*
3	2	Staphylococcus + coliform + streptococcus group B. Coliforms* + streptococcus + pseudomonas
4	1	Staphylococcus* + Streptococcus* + coliforms + diphtheroids

*Organisms recovered from blood.

pathogens were isolated (Table 7). Mixed infection was more common in the very young (less than 2 years) than in other age groups.

In 14 patients mixed infections were detected during the initial investigation. In the remainder the additional pathogens were detected when bacteriological investigations were repeated during the course of the illness in patients not responding well to treatment.

Clinical presentation

Patients with sickle cell anaemia are prone to develop periodic episodes of pain in their limbs, of variable severity and duration due to bone ischaemia, consequent on intravascular sickling and occlusion of vessels, leading to infarction. In the very young, the bones of the hands and feet are commonly affected and this leads to painful swelling of the extremities, the 'hand-foot syndrome,' which is one of the characteristic manifestations of sickle cell anaemia in Africa. In older children the long bones of the limbs tend to be more frequently affected than the hands and feet.

The onset of salmonella osteomyelitis is usually indistinguishable initially from nonseptic infarction and in many cases the diagnosis of osteomyelitis is suspected only when symptoms fail to respond to

nonspecific measures—such as rest, increased fluid intake, analgesics, and alkalis. In some patients intensity of pain, evidence of local inflammatory reaction, and pronounced pyrexia and toxæmia at the time of presentation suggest osteomyelitis, but it should be noted that similar symptoms can be presented by patients with widespread noninfected infarcts.

Some of our patients were first seen some time after the onset of osteomyelitis with complaints of persistent pain and loss of function in limbs, painful swellings localised to small bones of hands and feet or other sites, or occasionally with pathological fractures or discharging sinuses. In many of the older patients who showed gross x-ray evidence of bone destruction, although local pain and tenderness were generally evident, other signs of inflammation—such as redness, increased heat, and swelling—were often not very evident.

The relatively 'slight' course of the disease in many patients is reflected by the fact that 29 patients in this series were treated entirely as outpatients with satisfactory results. Among the cases admitted for treatment there were several in whom the immediate cause for admission was not directly related to bone infection—for example measles, severe gastroenteritis with dehydration, pneumonia, and severe anaemia. The main reasons for admitting patients with salmonella osteomyelitis were: (1) extensive bone involvement requiring immobilisation; (2) special surgical procedures, such as open drainage; (3) pathological fractures of weight-bearing bones; (4) initial pronounced toxæmia, with widespread and severely painful limbs; (5) unsatisfactory response to outpatient management. In addition, some patients lived too far away for outpatient treatment.

Radiological findings

The x-ray findings in the early stages of salmonella osteomyelitis are indistinguishable from those due to aseptic infarction. Both the small and the long bones show the same pattern except that generally in the latter only the diaphysis is implicated. It is manifested by early periosteal reaction along the whole length of the shaft of the bone which gradually becomes more pronounced and invests the diaphysis almost as an involucrum, but eventually the original diaphysis becomes partially absorbed and merges with the new periosteal envelope leaving a slightly thickened shaft. The epiphysis because of its richer blood supply usually, but not always, escapes. Also of note at the initial stage of the disease is the presence of linear intracortical fissuring paralleling the shaft adjacent to the medullary involvement. Short intraosseous sinus tracts seem to occur between the obvious

medullary infection and cortical fissure. As the disease continues, there is progressive destruction of the bone which may lead to a 'moth-eaten' appearance extending throughout the shafts of long bones with surrounding periosteal new bone formation of variable extent and density (Fig. 1). In some patients there may be localised areas of extreme rarefaction in the shafts of bones and pathological fractures tend to occur at those sites (Fig. 2). Periarticular bone disease may lead to septic arthritis especially in the hip and shoulder region but generally septic arthritis is not a common complication of salmonella osteomyelitis. Destruction of



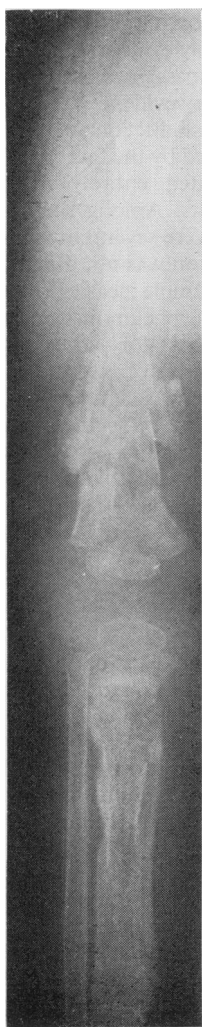

Fig. 1 Extensive bone destruction with cortical fissuring and periosteal new bone formation.



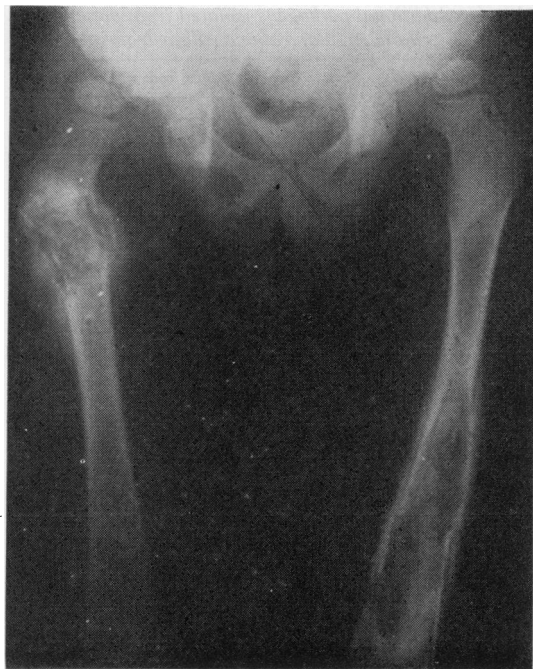

Fig. 2 Note areas of rarefaction with pathological fractures in both femora.

bones around joints may lead to dislocation or to other permanent deformity of joints. Involvement of epiphyses may lead to their destruction with subsequent impairment of bone growth (Fig. 3).

The extent to which recovery can occur in bones which are grossly diseased is often remarkable and complete restitution of normal architecture (Fig. 4, a and b) can take place in bones which initially appear to be totally destroyed.

As previously noted most patients have multiple bone involvement, and lesions are commonly bilateral and often remarkably symmetrical (Fig. 5). Salmonella osteomyelitis may also occur in sites other than the limbs. Fig. 6 (a and b) shows early and late changes in a patient with spinal involvement.

Course and prognosis

Most patients were treated initially with chloramphenicol in a dose of 80 mg/kg per day for 3 to 4 weeks. On this regimen clinical improvement was usually evident within a week and x-ray improvement demonstrated within 2 to 4 weeks.

24 patients recovered completely without any sequelae. 12 patients defaulted before complete resolution of lesions: in 10 of them there was clear evidence of clinical improvement when last seen but 2 patients defaulted while the disease was still active.

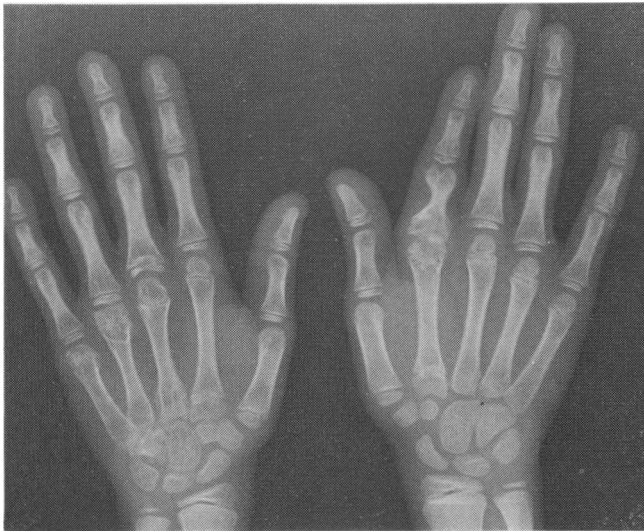

Fig. 3 Impaired growth proximal phalanx R-index finger after osteomyelitis.

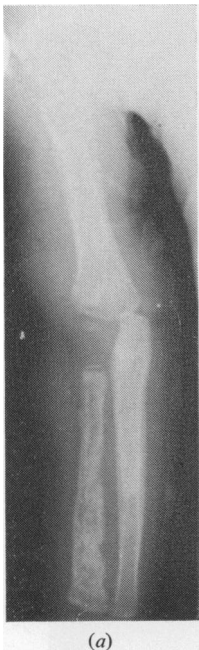

Fig. 4a Extensive disease of humerus, radius, and ulna, 1963.



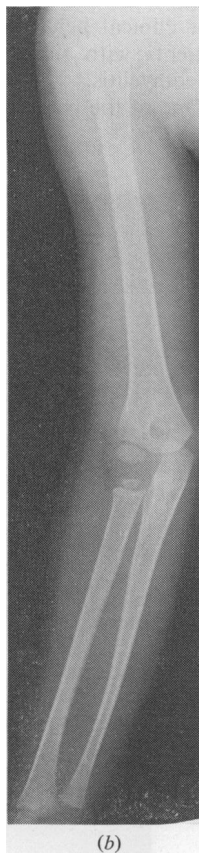

Fig. 4b Same patient 1967 with normal bones.

Four patients died. Two deaths appeared to be due to overwhelming septicaemia in the acute phase of the disease. In 2 other cases the deaths were reported to us 8 to 18 weeks after the patients had been lost to follow-up. 17 patients recovered with sequelae (Table 8).

Salmonella osteomyelitis in patients without sickle cell anaemia. Table 9 summarises findings in 6 patients who did not have sickle cell anaemia (SS). One patient had sickle cell haemoglobin-C disease (SC) and was clinically indistinguishable from those with sickle cell anaemia and required blood transfusion for severe anaemia. Two patients had HbS in association with HbF. One of these was a neonate and may well have been a case of sickle cell anaemia masked by fetal Hb. This patient had overwhelming infection with *Salmonella* sp., coliforms, and staphylococcus, and died soon after admission. Osteomyelitis was confined to the right femur. The

Table 8 *Sequelae to salmonella osteomyelitis*

Condition	No. of cases (n=17)
Destruction of small bones in hands or feet with resultant shortening of fingers or toes	6
Shortening or deformity, or both, of long bones	
Femur	3
Tibia and fibula	1
Radius and ulna	1
Flexion deformity of elbow	1
Other skeletal deformity	
Spine	1
Sternum	1
Persistent discharging sinus	2
Cosmetic, disfiguring scar on leg and arm in a young girl	1



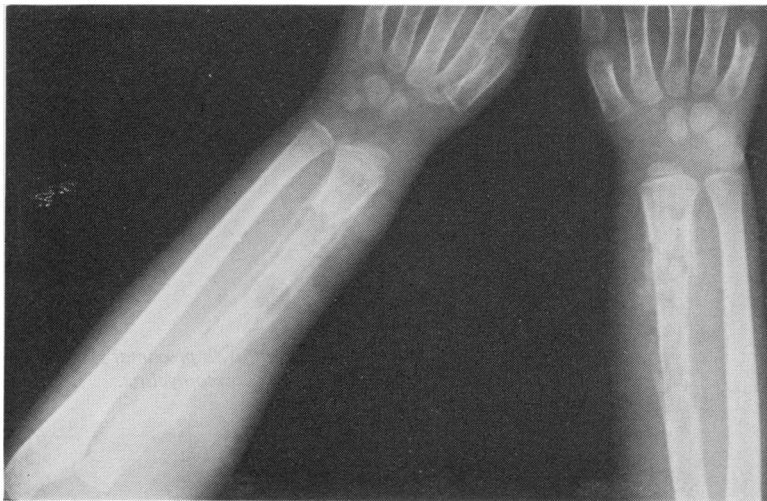

Fig. 5 Osteomyelitis affecting both radii. Note bilateral and symmetrical involvement and pathological fractures.

other patient with HbS and HbF was 18-months old and was an example of hereditary persistence of HbF in heterozygous combination with HbS. He had a septic right shoulder which required surgical drainage, but he defaulted from follow-up before full recovery.

One patient, a 3-year-old girl with sickle cell trait, had osteomyelitis in multiple sites. *Salmonella* sp. and coliforms were isolated from pus and *Staphylococcus pyogenes* from blood. She showed a good response to chloramphenicol but required

surgical drainage of pus, and recovered completely. Her clinical behaviour was similar to that of our patients with sickle cell anaemia and salmonella osteomyelitis.

One of the patients with entirely normal Hb who



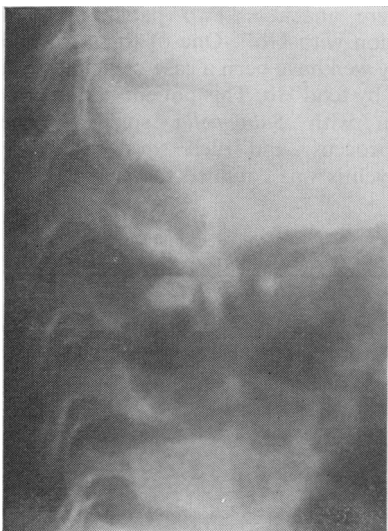

Fig. 6a Osteomyelitis of spine, early changes.



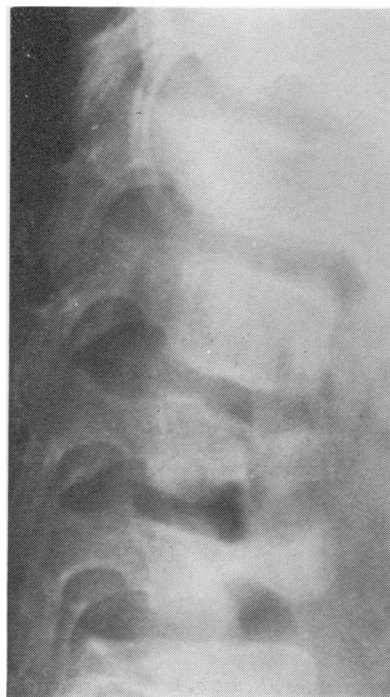

Fig. 6b Same patient showing healing.

Table 9 *Salmonella osteomyelitis in patients without sickle cell anaemia*

	Age (years)	Sex	Hb type	Source of salmonella	Other organisms isolated and source	Sites of osteomyelitis	Treatment	Outcome
1	10	M	AA	Pus	Nil	Right hand and right radius and ulna both tibiae and fibulae	Chloramphenicol and other antibiotics	Complete recovery
2	$\frac{1}{2}$ -1	F	AA	Pus	Nil	Both humeri also had purulent meningitis	Chloramphenicol and other antibiotics	Defaulted before complete recovery
3	3	F	AS	Pus	Staphylococcus from blood; coliforms from pus	Right humerus and forearm with pathological fractures in 2 sites	Chloramphenicol. Surgical drainage	Complete recovery
4	1/12	F	SF	Pus and stool	Staphylococcus from blood; coliforms from pus	Right femur	Chloramphenicol and other antibiotics, IV therapy, aspiration of pus	Died: dehydration acidosis and septicaemia
5	1 $\frac{1}{2}$	M	SF	Pus	Nil	Right shoulder	Chloramphenicol. Surgical drainage	Defaulted
6	6-10	M	SC	Pus	Nil	Both hands, left forearm, both femora	Chloramphenicol. Blood transfusions	Recovery with shortening of left femur. Sinus discharge

developed salmonella osteomyelitis was a 10-year-old boy who was initially regarded as a case of sickle cell anaemia both on clinical and x-ray criteria. He had osteomyelitis in multiple sites and the lesions in the legs were bilateral and symmetrical. He ran a chronic course and was slow to respond to treatment, but ultimately he made a complete recovery. Fig. 7 shows x-ray appearances on admission. The remarkable similarity between his bone lesions and those seen in salmonella osteomyelitis in sickle cell anaemia is worthy of note. This patient's Hb was repeatedly examined and confirmed as HbAA.

The other patient with normal Hb was a girl under one year of age who presented with purulent meningitis (no organism recovered from CSF) and bilateral osteomyelitis of the humeri from which *Salmonella* sp. was isolated from aspirated pus. She recovered from her meningitis on chloramphenicol and other antibiotics but defaulted before she had recovered fully from the osteomyelitis.

Discussion

A wide variety of salmonellae are endemic in Ibadan¹⁷⁻¹⁸ and are a frequent cause of morbidity in childhood. The finding of only 2 patients with normal Hb among 63 patients who had salmonella osteomyelitis, of whom 57 had sickle cell anaemia, reinforces previous observations^{5 7-8 10} of the peculiar susceptibility of sicklers to this combination, and its rarity in the normal population.

The diagnosis of osteomyelitis in patients with sickle cell anaemia presents peculiar difficulties as bone lesions secondary to infarction present clinical

and x-ray features which may be indistinguishable from bone infection.^{9 19-21} Experience shows that salmonella osteomyelitis should be considered whenever the course of a patient with sickle cell anaemia suggests bone infection. Because of the rarity of salmonella osteomyelitis⁷⁻⁹ it is equally true to assume that its occurrence suggests haemoglobinopathy until the contrary is proved.

Multiple sites of bone involvement reported to be characteristic of salmonella osteomyelitis in patients with sickle cell anaemia^{11 15-16} occurred with remarkable frequency in this series as well. Also of note is the bilateral and symmetrical nature of the lesions in many cases.

Our findings confirm earlier reports^{15-16 22} that the disease is particularly common in infancy and early childhood and becomes less so with advancing age. A contrary view is that the age prevalence is more apparent than real because of the poor survival of patients with sickle cell anaemia in the population studied.¹¹ Survival of patients with sickle cell anaemia has improved considerably in our population during the last decade and it can be confirmed that salmonella osteomyelitis is rare after adolescence.

Response to treatment with chloramphenicol was satisfactory in most patients but the drug had to be given for long periods as therapeutic response is generally slow. Notwithstanding prolonged and sometimes repeated use of chloramphenicol, aplastic anaemia or other blood dyscrasia was not observed in any patient.

The reasons for the peculiar susceptibility of patients with sickle cell anaemia to salmonella infections and the mechanisms responsible for

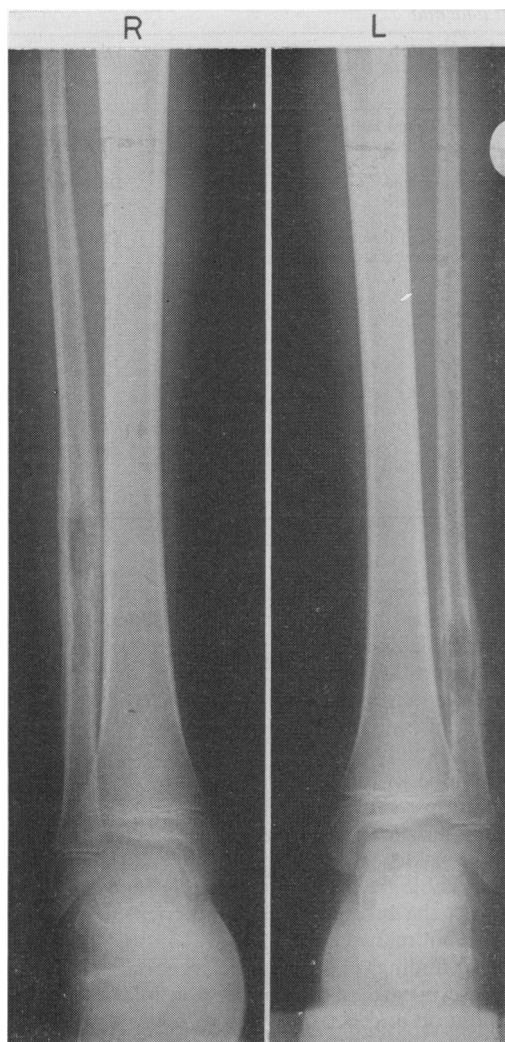

Fig. 7 *Salmonella* osteomyelitis in a nonsickler (HbAA), note symmetrical lesions in fibulae.

osteomyelitis have not been fully elucidated. The similarity in the presentation and distribution of osteomyelitis to aseptic infarction in sickle cell anaemia suggests an opportunistic role of the salmonella in the pathogenesis of the osteomyelitis, but our observation of a case with normal Hb and salmonella osteomyelitis, whose clinical behaviour was indistinguishable from our cases of sickle cell anaemia, argues in favour of a more specific role for the organism in the pathogenesis and pattern of osteomyelitis.

Patients with sickle cell anaemia show an increased susceptibility to infection and acute infection is a

major cause of death in this disease.¹¹ Susceptibility to infection could, on general grounds be expected to be increased in patients prone to periodic infarctive episodes that devitalise tissues in many anatomical sites but additionally, there is evidence of specific immunological derangements that occur in sickle cell anaemia.

In young patients with splenomegaly a form of functional asplenia, which is transfusion reversible, may occur with depression of splenic phagocytic function which is permanently lost when auto-splenectomy occurs at a later age.²³⁻²⁴ Clearance of infecting organisms from the circulation will be impaired in these circumstances. There is evidence also that sera from patients with sickle cell anaemia may be deficient in opsonising ability for pneumococci^{11 37} and this has been shown to be related to a reduced ability to fix the third component of complement to the bacterial cell surface owing to an abnormality in the alternate pathway of complement activity.²⁵ Notwithstanding these subtle cellular immune abnormalities, studies on host reaction to intramuscular salmonella vaccine in sickle cell anaemia have shown normal antibody responses.²⁶⁻²⁷ The immunological deficiencies which have been noted in sickle cell anaemia appear to be age related, with older subjects tending to show more persistent abnormalities. The greater susceptibility of younger rather than older patients to salmonella osteomyelitis suggests that while immunological derangements may contribute to the pathogenesis of the lesions they are unlikely to be a major determinant of the pathology.

Gastrointestinal defences against exogenous enteric pathogens like salmonellae include the level of gastric acidity, integrity of mucosal surfaces, and normal liver function.²⁸⁻²⁹ Gastric acid secretion appears to be normal in sickle cell anaemia³⁰ and direct evidence that disease secondary to sickling in the gastrointestinal tract enhances susceptibility to bacteraemia is largely lacking.^{7 36} But, liver function is often impaired in sickle cell anaemia in childhood³¹ and structural damage leading to hepatic fibrosis occurs with increasing age.^{29 32} There is also experimental evidence in animals that morbidity from salmonella infection is enhanced by haemolysis with or without anaemia.³³

Taking all available evidence into account the occurrence of salmonella osteomyelitis in sickle cell anaemia seems to reflect both the peculiarities of the lesion in sickle cell anaemia and peculiarities of the *Salmonella* sp.

We suggest that the pathogenesis is as follows:

1. In areas like Ibadan, where sanitation is poor, the population is exposed to frequent gastrointestinal infection with *Salmonella* sp. to which infants and young children are especially susceptible.

2. In sicklers, haematogenous spread is probably facilitated by devitalisation of gut caused by intravascular sickling. Abdominal 'crises' are common in sickle cell anaemia and presumably involve the same basic mechanism responsible for crises in other anatomical sites. Lack of direct proof of blood spread from devitalised gut is not surprising considering the technical constraints on such investigation and does not invalidate the concept which is consistent with the basic pathology in sickle cell anaemia.
3. The expanded marrow in sickle cell anaemia with its increased metabolic activity, high oxygen demands, and sluggish circulation is especially vulnerable to infarction. The characteristic x-ray changes in bone are consistent with interruption of medullary blood supply with persistence of intact periosteal vascular bed. In infancy and early childhood the collateral circulation to medulla via periosteal vessels is poorly developed³⁴ and this observation is consistent with the increased susceptibility of the very young to osteomyelitis.
4. *Salmonellae* characteristically tend to linger in bone marrow long after other sites are sterile, and dormant medullary foci proliferate if tissues are devitalised by infarction or other causes.
5. In sicklers, hepatic dysfunction and persistent haemolysis provide favourable conditions for propagation of *Salmonella* sp., while immunological derangements may diminish the effectiveness of the host's response to infection.

References

- 1 Seligmann E, Saphra I, Wasserman M. *Salmonella* infections in man. Analysis of 1000 cases bacteriologically identified by the New York *Salmonella* Center. *Am J Hyg* 1943; **38**: 226-49.
- 2 Seligmann E, Saphra I, Wasserman M. *Salmonella* infections in USA. A second series of 2000 human infections recorded by the New York *Salmonella* Center. *J Immunol* 1946; **54**: 69-87.
- 3 Edwards P R, Bruner D W, Moran A B. Further studies on the occurrence and distribution of *salmonella* types in the United States. *J Infect Dis* 1948; **83**: 220-31.
- 4 Vandepitte J, Colaert J, Lambotte-Légrand J, Lambotte-Légrand C, Perin F. Les ostéites à *Salmonella* chez les Sicklanémiques. A propos de 5 observations. *Ann Soc Belge Med Trop* 1953; **33**: 511-22.
- 5 Hughes J G, Carrol D S. *Salmonella* osteomyelitis complicating sickle cell disease. *Pediatrics* 1957; **19**: 184-91.
- 6 Saphra I, Winter J W. Clinical manifestation of salmonellosis in man: evaluation of 7779 human infections identified at New York *Salmonella* Center. *N Engl J Med* 1957; **256**: 1128-34.
- 7 Roberts A R, Hilburg L E. Sickle cell disease with *salmonella* osteomyelitis. *J Pediatr* 1958; **52**: 170-5.
- 8 Black P F, Kunz L J, Swartz M N. Salmonellosis—a review of some unusual aspects. *N Engl J Med* 1960; **262**: 811-7.
- 9 Diggs L W. Bone and joint lesions in sickle cell disease. *Clin Orthop* 1967; **52**: 119-43.
- 10 Golding J S R, MacIver J E, Went L H. The bone changes in sickle cell anaemia and its genetic variants. *J Bone Joint Surg Br* 1959; **41B**: 711-8.
- 11 Barrett-Connor E. Bacterial infections and sickle cell anemia. An analysis of 250 infections in 166 patients and review of the literature. *Medicine (Baltimore)* 1971; **50**: 97-112.
- 12 Carrington G L, Davison W C. Multiple osteomyelitis due to bacillus paratyphosus B. Demonstration of bacillus in fresh blood preparation. *Johns Hopkins Med J* 1925; **36**: 428-30.
- 13 Hodges F J, Holt J F. *Year book of radiology*. Chicago: Year Book Publishers, 1951: 89.
- 14 Smith W S. Sickle cell anemia and salmonella osteomyelitis. *Ohio State Med J* 1953; **49**: 692-5.
- 15 Hendrickse R G, Collard P. *Salmonella* osteitis in Nigerian children. *Lancet* 1960; **1**: 80-2.
- 16 de Torregrosa M V, Dapena R B, Hernandez H, Ortiz A. Association of salmonella caused osteomyelitis and sickle-cell disease. Report of three cases. *JAMA* 1960; **174**: 354-6.
- 17 Collard P, Sen R. *Salmonella* types isolated in Ibadan, Nigeria. *Trans R Soc Trop Med Hyg* 1958; **52**: 283-7.
- 18 Collard P, Sen R. Salmonellosis at Ibadan, Nigeria. Fifth report: strains isolated during 1956-60. A report from the National *Salmonella* Centre for Nigeria. *West Afr Med J* 1962; **11**: 106-12.
- 19 Wigh R, Thompson H J, Jr. Cortical fissuring in osteomyelitis complicating sickle cell anaemia. *Radiology* 1950; **55**: 553-5.
- 20 Cockshott P, Middlemiss H. Haemoglobin diseases. In: Middlemiss H, ed. *Tropical radiology*. London: Heinemann Medical, 1961: 75-97.
- 21 Reynolds J. *The roentgenological features of sickle cell disease and related hemoglobinopathies*. Springfield: Thomas, 1965.
- 22 Giaccai L, Idriss H. Osteomyelitis due to salmonella infection. *J Pediatr* 1952; **41**: 73-8.
- 23 Pearson H A, Spencer R P, Cornelius E A. Functional asplenia in sickle cell anemia. *N Engl J Med* 1969; **281**: 923-6.
- 24 Pearson H A, Cornelius E A, Schwarz A D, Zelson J H, Wolfson S L, Spencer R P. Transfusion-reversible functional asplenia in young children with sickle cell anemia. *N Engl J Med* 1970; **283**: 334-7.
- 25 Johnston R B, Jr, Newman S L, Struth A G. An abnormality of the alternate pathway of complement activation in sickle cell disease. *N Engl J Med* 1973; **288**: 803-8.
- 26 Robbins J B, Pearson H A. Normal response of sickle cell anemia patients to immunization with salmonella vaccines. *J Pediatr* 1965; **66**: 877-82.
- 27 Ogunye O O. Cellular immune response in sickle cell anaemia (abstracts). 2nd International Conference on Paediatrics in the Tropics, Ibadan 1976: 32-3.
- 28 Anderson T R, Zimmerman L E. Relapsing fever in Korea. A clinico-pathologic study of 11 fatal cases with special attention to association with salmonella infections. *Am J Pathol* 1955; **31**: 1083-109.
- 29 Song Y S. Hepatic lesions in sickle cell anemia. *Am J Pathol* 1957; **33**: 331-51.
- 30 Wosornu J L, Konotey-Ahulu F I D. Studies on gastric acid secretion in sickle cell anaemia (abstract). *Ghana Med J* 1969; **8**: 150-1.

- ³¹ Hendrickse R G. Sick cell anaemia in Nigerian children. *Cent Afr J Med* 1960; **6**: 2, 45-57.
- ³² Green W T, Conley C L, Berthrong M. The liver in sickle cell anemia. *Johns Hopkins Med J* 1953; **92**: 99-127.
- ³³ Kaye D, Gill F A, Hook E W. Factors influencing host resistance to salmonella infections. The effects of hemolysis and erythrophagocytosis. *Am J Med Sci* 1967; **254**: 205-15.
- ³⁴ Weinberg A G, Currarino G. Sick cell dactylitis histopathological observations. *Am J Clin Pathol* 1972; **58**: 518-23.
- ³⁵ Lambotte-Legrand J A, Lambotte-Legrand C. L'anémie a hematies falciformes chez l'enfant indigène du Bas-Congo. *Mémoires de l'Institut Royal Colonial Belge, Section des sciences naturelles et médicales* 1951; **19**: 7, 93.
- ³⁶ Schatten W E, Desprez J D, Holden W D. A bacteriologic study of portal vein blood in man. *Arch Surg* 1955; **71**: 404-7.
- ³⁷ Winkelstein J A, Drachman R H. Deficiency of pneumococcal serum opsoning activity in sickle cell disease. *N Engl J Med* 1968; **279**: 459-66.

Correspondence to Professor R G Hendrickse, Department of Tropical Paediatrics, Liverpool School of Tropical Medicine, Pembroke Place, Liverpool L3 5QA.

Received 21 March 1979