

Figure 1 Plasma levels of cefuroxime in children with meningitis.

showed that adequate blood levels were obtained and maintained throughout the treatment period. In 3 children the concentration of cefuroxime in

CSF was determined and found to be between 1.5 and 9 µg/ml.

Comment

Satisfactory therapeutic blood and CSF levels of cefuroxime are obtained in children with bacterial meningitis, if a dose of 25 mg/kg is given by IV infusion every 4 hours. CSF levels were several times higher than the MICs for *N. meningitidis* (0.025 µg/ml) and *H. influenzae* (0.5 µg/ml). No toxic side effect was noted and all the children made a good recovery. Although one patient was treated successfully with cefuroxime alone after the first day on triple therapy, further clinical studies with cefuroxime are needed to determine whether this new cephalosporin should become a first-line treatment of bacterial meningitis.

We thank Mr John Ayrton of Glaxo Research Limited for the cefuroxime analyses.

References

- Goldacre, M. J. (1977). Acute bacterial meningitis in childhood: aspects of prehospital care in 687 cases. *Archives of Disease in Childhood*, **52**, 501-503.
- Kinmonth, A.-L., Storrs, C. N., and Mitchell, R. G. (1978). Meningitis due to chloramphenicol-resistant *Haemophilus influenzae* type b. *British Medical Journal*, **1**, 694.
- Lambert, H. P. (1974). Acute meningitis. *British Journal of Hospital Medicine*, 268-274.
- O'Callaghan, C. H., Sykes, R. B., Ryan, D. M., Foord, R. D., and Muggleton, P. W. (1976). Cefuroxime—a new cephalosporin antibiotic. *Journal of Antibiotics*, **29**, 29-37.

Correspondence to Dr J. A. Kuzemko, Peterborough District Hospital, Thorpe Road, Peterborough PE3 6DA.

Idiopathic hypoparathyroidism with extrapyramidal and myopathic features

R. O. WALTERS

The Hospital for Sick Children, Great Ormond Street, London

SUMMARY A case of idiopathic hypoparathyroidism and basal ganglia calcification with extrapyramidal motor and myopathic features is described. The extrapyramidal motor and myopathic features disappeared when normocalcaemia was restored with treatment, suggesting that they resulted from hypocalcaemia.

Idiopathic hypoparathyroidism is an uncommon disease of childhood in which the typical neuromuscular disorders are tetany, fits, and mental retardation. Extrapyramidal and myopathic features have only rarely been described.

Case report

A 12-year-old boy presented with a 2-year history of

sudden episodes of generalised tingling, followed immediately by uncontrollable muscle spasms with his limbs assuming bizarre postures, occasionally resulting in his falling to the ground. The episodes occurred 2 or 3 times a week and appeared to be more severe and more frequent after exercise.

He was the only child of healthy unrelated parents. His early growth and development had been normal. When aged 3, he was noted to have an abnormal gait attributed to coxa vara; there was some improvement with treatment, but he continued at times to walk stiffly on tiptoe. His parents felt that for 2 years he had lacked drive, but his school performance had remained satisfactory.

On examination, he was an intelligent boy of normal stature with no dysmorphic features. He had a mask-like facies, exhibited a poverty of movement, and walked with a slow stiff gait; he had strikingly increased muscle tone in all limbs without muscle wasting, tenderness, or weakness; deep tendon reflexes were diminished; he had difficulty in performing rapid repetitive movements, but he was not ataxic and had no sensory deficit. Chvostek's sign was positive and he exhibited chronic carpo-pedal spasm.

Investigations. Plasma calcium $1.37\text{--}1.83$ mmol/l ($5.48\text{--}7.32$ mg/100 ml), phosphate $2.49\text{--}2.87$ mmol/l ($7.7\text{--}8.9$ mg/100 ml), magnesium $0.66\text{--}0.70$ mmol/l ($1.6\text{--}1.7$ mg/100 ml), albumin $44\text{--}49$ g/l ($4.4\text{--}4.9$ g/100 ml), alkaline phosphatase $183\text{--}272$ IU/l; urine calcium excretion 0.15 mmol/24 h (6 mg/24 h), phosphate excretion 10.21 mmol/24 h (0.32 g/24 h). Serum parathormone (PTH) 50 pg/ml (normal $250\text{--}680$), serum 25 hydroxycholecalciferol 27.5 μ g/ml (normal $5\text{--}30$). Plasma creatine kinase (CPK) 13.0 μ mol/ml per hour at 37°C (normal $0.25\text{--}3.6$), alanine aminotransferase 23 IU/l, aspartate aminotransferase 22 IU/l. An Ellsworth Howard test showed a phosphaturic response to PTH. ECG showed a prolonged QTc of 0.49 seconds. An x-ray of skull was normal, but computerised axial tomography (CAT) showed dense calcification in both lentiform and caudate nuclei and in both cerebral hemispheres (Figure). EEG showed an excess of large amplitude slow activity without localising or paroxysmal features.

Blood count, ESR, blood urea and glucose, plasma electrolytes, creatinine, bilirubin, immunoglobulins, cortisol and ACTH, serum thyroxine and TSH, urine analysis, urine amino-acids, and faecal fat excretion were normal; no autoantibodies were detected.

A diagnosis of idiopathic hypoparathyroidism was made and treatment was started with dihydro-tachysterol (DHT), with calcium and magnesium

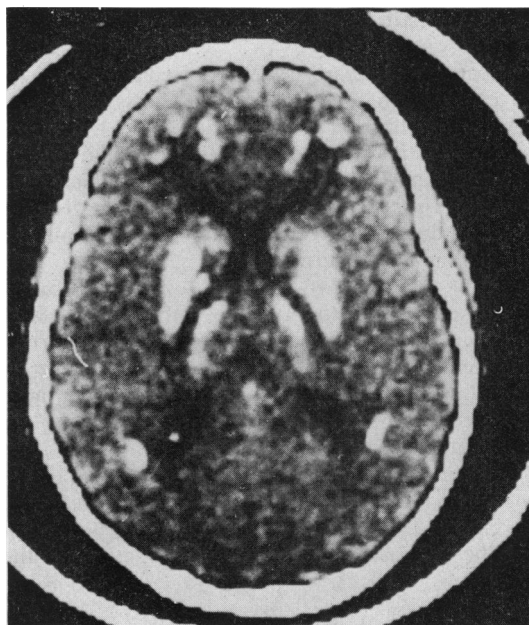

Figure CAT showing dense intracranial calcification which was not apparent on skull x-ray.

supplements, and aluminium hydroxide. There was a rapid response to treatment with complete relief of symptoms and signs when the plasma calcium rose above 1.9 mmol/l (7.6 mg/100 ml). Maintenance therapy with DHT 0.5 mg daily continues and the patient remains well.

Discussion

The patient had idiopathic hypoparathyroidism and basal ganglia calcification demonstrated by CAT. He exhibited extrapyramidal motor manifestations, in part related to exercise, which disappeared when normocalcaemia was restored. He also exhibited increased CPK activity to a level associated with myopathy which returned to normal when normocalcaemia was restored. While basal ganglia calcification will be seen more easily in the future by CAT, and therefore may be found more often in idiopathic hypoparathyroidism in childhood, extrapyramidal motor manifestations and raised CPK activity are both rare and do not appear to have been described previously in association with this condition.

Muenter and Whisnant (1968) reviewed the association between extrapyramidal motor manifestations and basal ganglia calcification, and found that the neurological deficit was usually reversible

when the patients with hypoparathyroidism were treated.

Tabaee-Zadeh *et al.* (1972) reported a patient with paroxysmal kinesogenic choreoathetosis and basal ganglia calcification due to idiopathic hypoparathyroidism, in whom the extrapyramidal motor features improved when normocalcaemia was restored. They suggested that the movement disorder might be due to a direct effect of hypocalcaemia on already damaged neurones.

Hower *et al.* (1974) described a child with myopathy and idiopathic hypoparathyroidism with increased CPK activity which returned to normal with treatment. They suggested that hypocalcaemia led to lowered cell membrane potentials resulting in increased cell membrane permeability allowing the escape of cytoplasmic proteins.

The findings in this patient suggest that the extrapyramidal motor features were not due directly to the basal ganglia calcification, but that both they and the increased CPK activity resulted from the

effects of hypocalcaemia on cell membrane potentials of neurones and muscle.

I am grateful to Dr D. B. Grant for advice and for permission to describe a patient under his care, and to Dr R. D. Hoare for the CAT scan.

References

- Hower, J., Struck, H., Tackmann, W., and Bohlmann, H-G. (1974). Myopathy and elevated serum enzymes in a case of hypoparathyroidism. *Zeitschrift für Kinderheilkunde*, **116**, 193-196.
- Muenter, M. D., and Whisnant, J. P. (1968). Basal ganglia calcification, hypoparathyroidism, and extrapyramidal motor manifestations. *Neurology (Minneapolis)*, **18**, 1075-1083.
- Tabaee-Zadeh, M. J., Frame, B., and Kappahn, K. (1972). Kinesogenic choreoathetosis and idiopathic hypoparathyroidism. *New England Journal of Medicine*, **286**, 762-763.

Correspondence to Lt Col. R. O. Walters, RAMC, Cambridge Military Hospital, Aldershot, Hants.

Half life of theophylline in the preterm baby with apnoeic attacks

D. M. KING, A. F. HEELEY, AND J. A. KUZEMKO

Departments of Biochemistry and Paediatrics, District Hospital, Peterborough

SUMMARY Plasma theophylline levels were measured by an enzyme immunoassay method in 6 preterm babies. The method gave accurate and rapid results. The study showed a considerably prolonged half life of an oral preparation.

Xanthine derivatives have become established as a method of treatment of recurrent apnoeic attacks in the preterm baby (Lucey, 1975). However, because of the interpatient variation and prolonged half-life of theophylline in such babies (Giacioia *et al.*, 1976), it is essential that plasma levels be estimated frequently so that adequate doses of the drug can be maintained and serious side effects avoided.

We used an enzyme immunoassay method (EMIT, Syva) for determining plasma theophylline levels on as little as 10 µl plasma. It was known that plasma concentrations measured by either high pressure liquid chromatography or EMIT showed excellent agreement (Chang and Bastiani, 1977).

Patients and methods

Six preterm babies were studied. Details of gestation periods and birthweights are given in the Table. After one attack of apnoea lasting at least 25 seconds, a single oral theophylline preparation was given by a nasogastric tube (theophylline BP as sodium glyconate salt 5 mg/kg). Plasma theophylline levels (µg/ml) were measured at 0, 2, 4, 8, 12, 24, and 48 hours. If a baby had a second attack of apnoea during the period he was withdrawn from the study.

Plasma theophylline levels were estimated by enzyme immunoassay using the EMIT-aad kit

Table Details of the 6 preterm babies

Case	Age (days)	Birthweight (g)	Gestation (weeks)	Theophylline half life (hours)
1	3	1370	31	35
2	5	2500	36	33
3	11	1400	31	25
4	2	1030	28	64
5	3	2240	37	32
6	12	1950	34	24