

Intestinal obstruction by stones in a turtle

Sheila C. Rahal, Carlos R. Teixeira, Gladys B. Castro, Luiz C. Vulcano

A 2½-year-old, female, red-eared slider (*Trachemys scripta elegans*) was admitted to the Veterinary Hospital with a history of anorexia, no defecation, and difficulty in swimming for 19 d. She was fed shrimps and a commercial diet for turtles, and was kept in a small artificially illuminated aquarium. She had been ingesting and expelling aquarium stones for 3 mo.

The animal was lethargic and depressed; the shell was normal. Ventrodorsal radiography showed intestinal dilation, associated with numerous radiopaque foreign bodies (Figure 1). We elected to do surgery. Anesthesia was induced with ketamine [15 mg/kg body weight (BW)] and midazolam (0.5 mg/kg BW), administered IM, and maintained with halothane, using a face mask. The turtle was positioned in dorsal recumbency. A rectangular piece of the plastron was cut out. A ventral midline incision was made through the coelomic membrane. The 2 venous sinuses were not damaged. The intestine was distended with visible pressure necrosis and perforated areas (Figure 2). Three full-thickness longitudinal incisions were made along the antimesenteric border of the intestine. One hundred and five stones were removed. The enterotomy was sutured with 5-0 nylon in a simple interrupted pattern. Perforations were treated by debridement and primary suture. The abdomen was washed with sterile saline and the coelomic membrane sutured with 5-0 nylon in a simple continuous pattern. The plastral flap was replaced and fixed with 4 orthopedic wires placed through drilled holes; a layer of dental acrylic was placed over the incision. Oral metronidazole (20 mg/kg BW, q12h, for 5 d), cloranfenicol (50 mg/kg BW, q12h, for 10 d), and vitamins were administered postoperatively. The turtle returned to the water 24 h later; the owner was advised to increase the size of aquarium and remove the stones. The turtle's appetite returned after 5 d. Five months after the surgery, the turtle was active, eating, and swimming without difficulty. Healing of the plastron takes from 1 to 2 y (1).

Conservative treatment (2,3) would have been a bad choice in this case, because the intestine was perforated. Although laparotomy in turtles can be performed without incising the shell (4–6), the shell was incised to

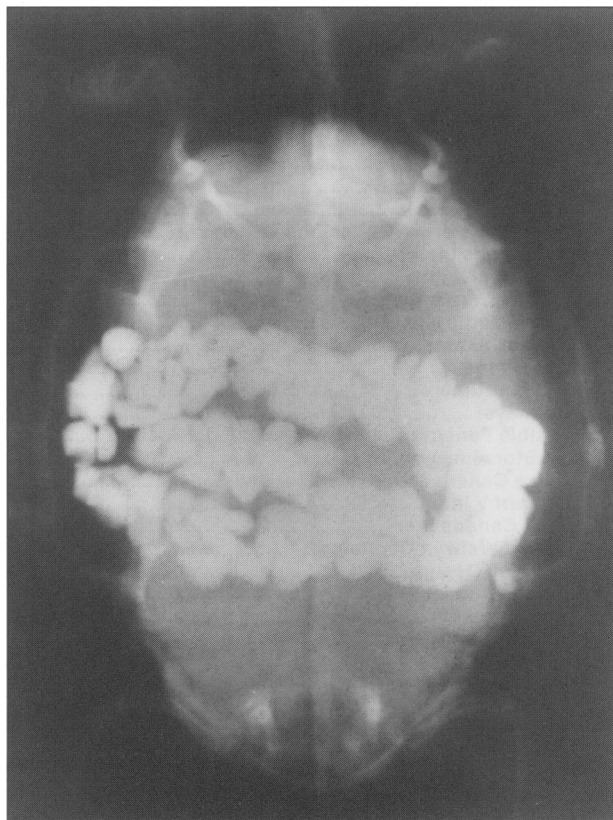

Figure 1. Ventrodorsal radiograph showing numerous radiopaque foreign bodies in the intestine.



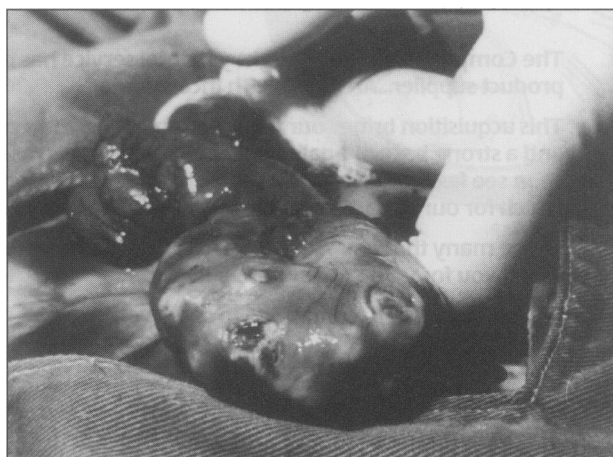

Figure 2. Pressure necrosis and perforated areas in the intestine induced by the foreign bodies.

Department of Veterinary Surgery and Anesthesiology (Rahal, Teixeira, Castro) and Department of Animal Reproduction and Radiology (Vulcano), Faculdade de Medicina Veterinária e Zootecnia – UNESP Botucatu, Caixa Postal 560 – Rubião Júnior, s/n, CEP:18618-000 – Botucatu (SP) Brazil.

improve access for removing the great number of stones. The possible reasons (3,5,7) for ingestion of the stones are difficult to explain. The diet seemed adequate and the animal did not have nutritional osteodystrophy with a soft and misshapen shell (3,5,8). The small size of the aquarium could have contributed to the abnormal behavior, similar to that observed in a tortoise kept in an enclosure with a sandy substrate (8).

References

1. Holt PE. Healing of a surgically induced shell wound in a tortoise. *Vet Rec* 1981; 108: 102.
2. Holt PE, Cooper JE, Needham JR. Diseases of tortoises: A review of seventy cases. *J Small Anim Pract* 1979; 20: 269-286.
3. Payne-Johnson M. A case of intestinal impaction in a Marginated Tortoise (*Testudo marginata*). *J Small Anim Pract* 1984; 25: 453-456.
4. Isenbugel E, Barandun G. Surgical removal of a foreign body in a bastard turtle. *Vet Med Small Anim Clin* 1981; 76: 1766-1768.
5. Gould WJ, Yaegar AE, Glennon JC. Surgical correction of an intestinal obstruction in a turtle. *J Am Vet Med Assoc* 1992; 200: 705-706.
6. Brannian RE, Park S. A soft tissue laparotomy technique in turtles. *J Am Vet Med Assoc* 1984; 185: 1416-1417.
7. Bennet RA, Mader DR. Soft tissue surgery. In: Mader DR, ed. *Reptile Medicine and Surgery*. Philadelphia: WB Saunders, 1996: 287-298.
8. Jacobson ER. Causes of mortality and diseases in tortoises: A review. *J Zoo Wildl Med* 1994; 3-17.

INDEX OF ADVERTISERS INDEX DES ANNONCEURS

3M Animal Care Products	323
Anitech Enterprises Inc.	392
AVID Canada	324, 392
Bayer Inc.	322, 326
C.D.M.V.	331
Christian Veterinary Missions of Canada	384
Clark Cages Inc.	336
Cornell University	390
Creature Wares Limited	392
Encore MedEquip Ltd.	391
Gallant Custom Laboratories Inc.	392
Hoptech Inc.	322, 391
Ideal Instrument	390
Informavet	323
Invisible Fencing Company, Inc.	391
Karl Storz Imaging Inc.	323
Konica Canada Inc. — Medical Division	324
Lifelearn V Inc.	322
Merial Canada Inc.	IBC
Midland Walwyn Capital Inc.	323
Nature by Design	392
Novartis Animal Health Canada Inc.	IBC, 321, 324, OBC
Novopharm Limited	323

Palliser Animal Health Laboratories Ltd.	391
Pfizer Animal Health	322, 328
Pneumotec Services	392
Pottruff & Smith Insurance Brokers Inc.	391
Provel Division, Elanco Animal Health	385, 386
Raytech International Inc.	392
Respirecare	392
Sage-London Industries Ltd.	376
Schering Plough Animal Health	325
Somerville National Leasing & Rental Limited.	391
Strathcona Prescription Center	384
The British Institute of Homeopathy	390
The Iams Company	323
The St. George Company Ltd.	391
Thornell Corporation	322
University of Guelph	336
University of London	389
University of Prince Edward Island	389
University of Saskatchewan	388, 389, 390
Veterinary Anesthesia Northwest	392
Veterinary Medical Diets	322
Wilson, Jack & Grant	391

The participation of advertisers in the CVJ is an indication of their commitment to the advancement of veterinary medicine in Canada. We encourage our readers to give their products and services appropriate consideration. — Ed.

Le support des annonceurs démontre leur engagement pour l'avancement de la médecine vétérinaire au Canada. Nous vous encourageons à prendre connaissance de leurs services et produits. — NDLR

TRANSITION

Sage-London

The Company that has brought you total service has recently joined Canada's fastest growing Dental and Medical product supplier... Arcona Health Incorporated.

This acquisition brings your veterinarian customers a greater selection of products, many new house brand items and a strong base of qualified technical support across Canada. For our customers in Western Canada, you will now see faster delivery as we incorporate distribution into Arcona's state-of-the-art facility in Delta, BC. Please watch for our updated catalogue showing many of these new products.

To the many that have supported our very rapid growth and now during our transition to the Arcona family, we thank you for your support and patience.

We look forward to continuing to serve you.

Bruce Kennedy
General Manager

Sage-London
A division of Arcona Health Inc.

Phone: 1-800-461-9223

Fax: (604) 623-8212