

MEDICAL STAFF CONFERENCE

Manifestations and Treatment of Acromegaly

These discussions are selected from the weekly staff conferences in the Department of Medicine, University of California, San Francisco. Taken from transcriptions, they are prepared by Drs. Sydney E. Salmon and Robert W. Schrier, Assistant Professors of Medicine, under the direction of Dr. Lloyd H. Smith, Jr., Professor of Medicine and Chairman of the Department of Medicine. Requests for reprints should be sent to the Department of Medicine, University of California, San Francisco, San Francisco, Ca. 94122.

DR. SMITH: * We are very fortunate to have Dr. Seymour Levin with us today to discuss the manifestations and treatment of acromegaly.

DR. LEVIN: † It has been 85 years since Marie's¹ description of acromegaly and 45 years since Davidoff's² detailed review of the clinical findings in 100 patients seen at the Peter Bent Brigham Hospital from 1913 to 1926. Davidoff's study remains one of the most valuable analyses of the disease though published in an age in which treatment of this condition was just beginning. I would like to review with you some of our clinical findings and compare them with those of Davidoff. In addition, I will discuss metabolic studies in 50 patients before and after cryohypophysectomy, the major form of treatment now used at the University of California, San Francisco.

Acromegaly is a disease which is the result of the chronic effects of excessive pituitary growth hormone (somatotropin) secreted during adult life. It is of interest that the Davidoff studies, and collaborative surgical and pathological studies with Harvey Cushing, were done at the same time growth-producing properties of the pituitary were being discovered at this school by

Evans and Long.³ Table 1 compares the clinical data in Davidoff's patients with those in our series. The sex distribution and age are surprisingly similar. The shorter duration of symptoms in our patients is probably the result of earlier detection today.

Symptoms

The symptoms reported in the two series are shown in Table 2, arranged according to the time sequence of appearance. The earliest symptoms are of a nonspecific nature. Cosmetic changes are often apparent to others, but not to the patient until later. The more frequent occurrence of sexual dysfunction in the Davidoff series, as compared with our study, is probably related to longer duration of the disease in their patients.

Paresthesias are an early symptom and may result initially from metabolic effects of growth hormone upon the nerves⁴ rather than from an entrapment of the median nerve (carpal tunnel syndrome) which occurs later in the illness. Figure 1 shows a patient at 25 years of age. At that time she noted some tingling of her hands, but did not see a physician. Her features, however, were suggestive of very early acromegaly. Over the years she experienced fatigue; but it wasn't until six months ago, at the age of 46

*Lloyd H. Smith, Jr., M.D., Professor and Chairman, Department of Medicine.

†Seymour R. Levin, M.D., Assistant Research Physician, Metabolic Research Unit.

TABLE 1.—Clinical Review of Acromegaly

	<i>Davidoff (1926)</i>	<i>Present Study (1971)</i>
Number of Patients	100	50
Sex	44% M, 56% F	50% M, 50% F
Mean Age	Slightly over 40 years	42 (21 - 65) years
Duration of Symptoms	About 15 years	9.6 years

TABLE 2.—Symptoms in Acromegaly

	<i>Davidoff (1926)</i>	<i>Present (1971)</i>
<i>Earliest</i>		
Fatigue or Lethargy	42%	82%
Paresthesias	30%	62%
Amenorrhea	73% of females	32% of females
Headache	87%	64%
<i>Later</i>		
Excessive Perspiration	60%	88%
Weight Gain	39%	76%
Photophobia	12%	46%
Acral Enlargement	100%	96%
Voice Change	?	50%
Decreased Libido	38%	27%
<i>Late</i>		
Joint Pain	?	76%
Cardiac Symptoms	?	12%

TABLE 3.—Signs in Acromegaly

	<i>Davidoff (1926)</i>	<i>Present (1971)</i>
Acral Changes	100%	96%
The Warm, Moist, Fleshy, Handshake	?	96%
Hypertension	?	23%
Goiter	25%	18%
Lactation	4%	8%
<i>Dermal Changes</i>		
Fibromata Mollusca	27%	38%
Acanthosis Nigricans	?	26%

(Figure 1), that her headache became so severe that she sought help, and the diagnosis of acromegaly was made. Besides cosmetic deformity, she was found to have suprasellar extension of the pituitary tumor, glucose intolerance, early heart failure, lactation, and hypertrophic arthritis. Earlier detection and treatment might have avoided this extreme progression of the disease.



Figure 1.—Patient at age 25 with very early symptoms, and at age 46 with late symptoms and signs of acromegaly.

Physical Signs

The physical signs of acromegaly were quite similar in the two series (Table 3). However, Davidoff did not mention the warm, moist, fleshy handshake, reflecting hypermetabolism and increased soft tissue mass, which we consider so characteristic of acromegaly.

Lactation was present in two males and two postmenopausal females in our series. Lactation may occur in many types of pituitary disorders.⁵ It is often not noted by the patient and requires proper examination by the physician to extrude some milk. A gentle, para-areolar pressure is followed by a symmetrical, firm rolling movement of the nipple with the sides of the thumbs (Figure 2). Large tumors which have been present for a long time appear most likely to be associated with the presence of lactation. Inhibition of prolactin inhibitory factor (PIF) in the hypophyseal stalk is probably responsible for lactation in patients with pituitary tumors. Reduced secretion of PIF is thought to allow for the release of pituitary prolactin and subsequent lactation. In addition, growth hormone itself may have some lactogenic effects.^{6,7}

Of the skin changes, acanthosis nigricans has been of interest to us, since we have seen it in six of our last 23 patients. Microscopic skin folding and increased pigment produce a dark, carpet-like texture to the skin in the axillae (Figure 3). It may provide an important clue to the existence of acromegaly, as well as other pituitary tumors.⁸ Controversy exists as to whether in acromegaly the lesion should be called "pseudo"-acanthosis nigricans, a condition which occurs in areas of excessive sweating and pressure and is identical histologically with true acanthosis ni-

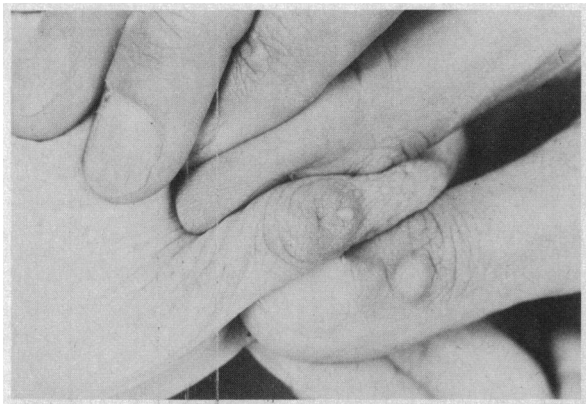

Figure 2.—Demonstration of galactorrhea by gentle extrusion of milk, using a rolling motion with the thumbs.

gricans. We have, however, seen this skin lesion in patients with acromegaly who were not sweating excessively and did not have thickened skin.

Radiological Signs

Davidoff² reported radiographic demonstration of an enlarged sella turcica in 93 percent of his patients, while we have seen this condition in 90 percent of our patients. This finding is often accompanied by enlarged frontal sinuses, hyperostosis frontalis, and enlarged mandible (Figure 4). Most of these changes are the result of remodeling of bone due to proliferative changes in cartilage.

Soft tissue thickening of the hands and an enlarged sesamoid bone (Figure 4) are frequently present. An increased sesamoid index,⁹ that is, greatest longitudinal diameter times greatest horizontal diameter of the thumb sesamoid bone (upper limit of normal is 29 mm), is probably not as reliable a sign as is the heel pad thickness. Steinbach¹⁰ reported eight years ago that the best radiological sign is a thickened heel pad. This is the shortest vertical distance from the calcaneus to the volar surface of the foot (Figure 4). Ninety-eight percent of our patients have heel pad thickness over 22 mm, which is considered the upper limits of normal.

All of our patients had pneumoencephalography (PEG) to delineate the upper limits of the pituitary gland. A recently appreciated radiological finding is the "empty sella syndrome"^{11,12} which was seen with the PEG in 8 percent of our patients. This condition represents an abnormal extension of the subarachnoid space downward into the sella, so that air introduced during the



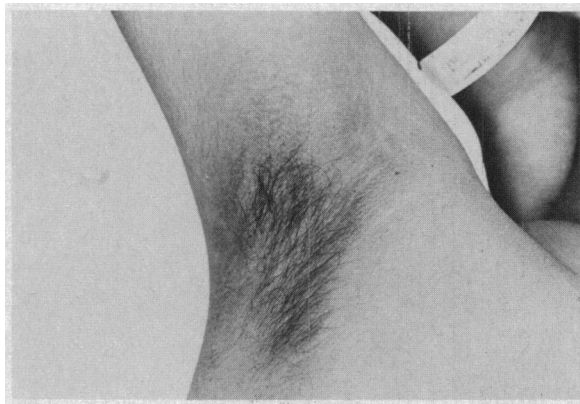

Figure 3.—Acanthosis nigricans in a patient with acromegaly.

PEG extends into this space (Figure 5). Thus, the sella is not really empty, but is occupied by the pituitary gland and subarachnoid space. Many conditions, including perfectly normal endocrine states may be associated with an "empty sella."¹³ The incidence of subarachnoid space observed extending into the sella radiologically in our series is less than that seen anatomically in a random autopsied population;¹⁴ thus this finding has no specificity for acromegaly.

Laboratory Studies

While physical symptoms and signs and radiological findings are helpful, the definitive diagnosis of acromegaly is best made in the laboratory. The finding of an increased level of the fasting human growth hormone (HGH), which is not suppressible by glucose,¹⁵ is the most definitive means of diagnosing acromegaly. We therefore measure HGH both after fasting and one hour after 100 gm of oral glucose. Acromegalic patients have HGH which is usually above 10 m μ g per ml and does not suppress after glucose. In 20 percent of our patients a rise in HGH was seen after oral glucose. Non-acromegalic subjects, especially premenopausal women, may have elevations of HGH above the normal value of 5 m μ g per ml with stress, prolonged fasting, anxiety or exercise; but one hour after ingestion of 100 grams of glucose, HGH decreases to less than 1 m μ g per ml. The elevation of fasting HGH and its non-suppressibility by glucose may result from the secretion of excessive hypothalamic growth hormone releasing factor (GHRF), although this factor has not yet been measured directly.¹⁶

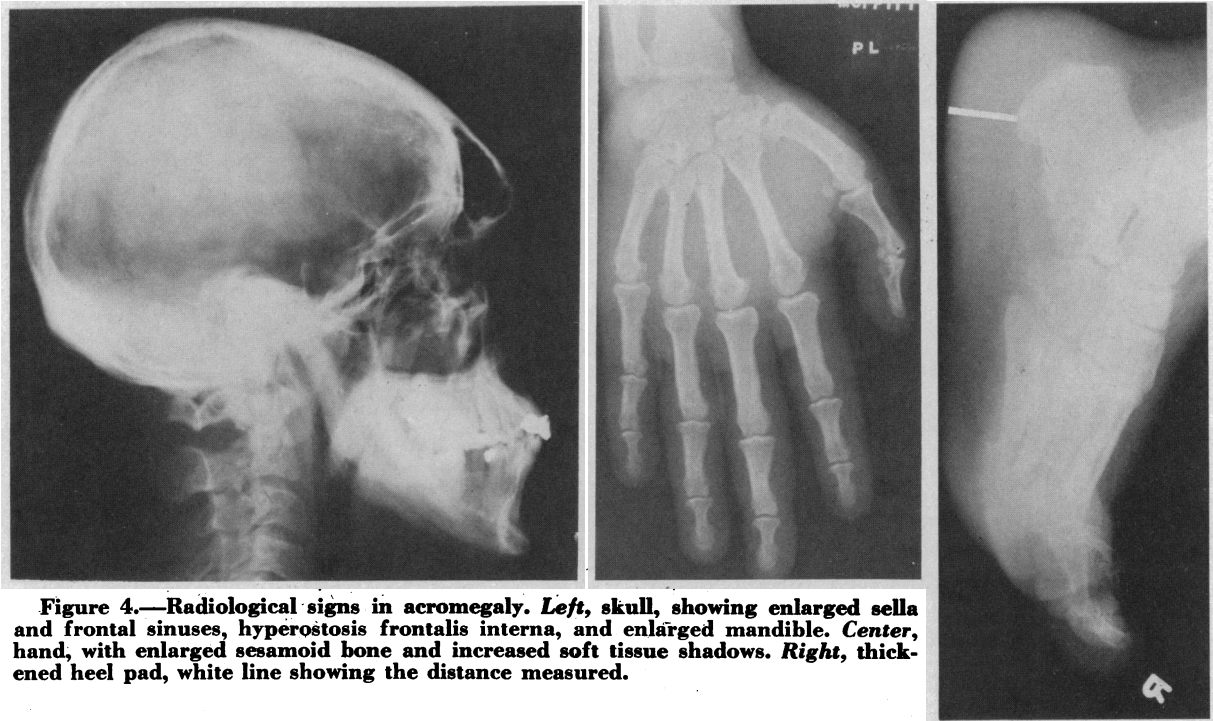

Figure 4.—Radiological signs in acromegaly. *Left*, skull, showing enlarged sella and frontal sinuses, hyperostosis frontalis interna, and enlarged mandible. *Center*, hand, with enlarged sesamoid bone and increased soft tissue shadows. *Right*, thickened heel pad, white line showing the distance measured.

The diurnal pattern of HGH secretion in normal subjects and in acromegalic patients is strikingly different.¹⁷⁻²⁰ Normally, morning values are less than 5 m μ g per ml in the recumbent, fasting state, and there is an early fall after meals. Three to four hours after meals there may often be a small rise in HGH (3 to 8 m μ g per ml) in ambulatory subjects. At night, 45 to 90 minutes after falling asleep, normal subjects have a considerable rise in HGH which is often as high as 10 to 35 m μ g per ml. The peak level occurs when the

electroencephalogram (EEG) sleep pattern is associated with nonrapid eye movements, and this level of HGH can be altered by changing sleep cycles.²¹

In contrast to normal subjects, the acromegalic patient has high HGH levels which do not vary consistently with meals or sleep. This chronic, nonrhythmic secretion of high levels of HGH results in the physical and metabolic changes characteristic of acromegaly.

The metabolic effects of HGH may occur only when the structure of the hormone is altered to form "sulfation factor".^{22,23} This factor, when exposed to rachitic rat cartilage *in vitro*, will increase the uptake of radioactive sulfur, thymidine,²⁴ and proline²⁵ by the tissues, thereby reflecting growth of cartilage. Unaltered HGH instilled directly into the cartilage preparation *in vitro* will not cause increased sulfur uptake.

In addition to measuring HGH after a glucose load, the glucose tolerance test and serum immunoreactive insulin provide excellent means of following the patient's acromegalic status with relationship to the effect on carbohydrate metabolism. Preoperatively, we have observed hyperinsulinism in 66 percent of our patients in the presence or absence of an abnormal glucose tolerance test. An effect of HGH as a peripheral insulin antagonist has been suggested and re-

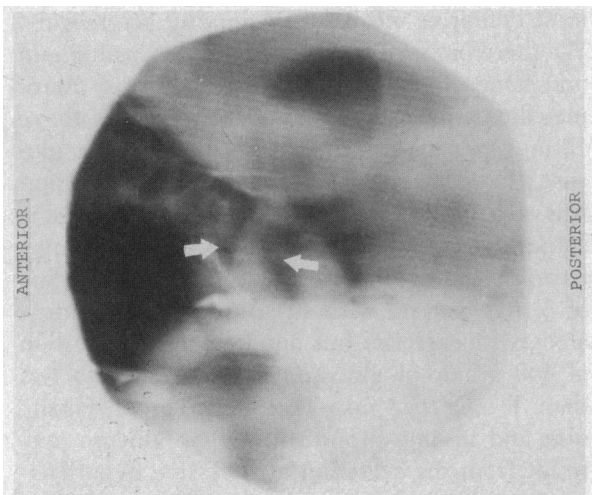

Figure 5.—Pneumoencephalogram showing an "empty sella" in a patient with acromegaly. White arrows show air anterior and posterior to the pituitary gland.

lated to increased lipolysis and free fatty acid oxidation subsequently interfering with glycolytic pathways.^{23,26,27,28} Although direct insulinotropic actions of HGH have not been demonstrated *in vitro*, effects on insulin secretion may be involved in hyperinsulinism observed in acromegaly. When HGH levels are reduced, most patients have a concomitant improvement in glucose tolerance and lowering of insulin levels.

Assessment of adrenal and thyroid function should be undertaken in the acromegalic patient. To test adrenal function the metyrapone²⁹ and insulin hypoglycemia tests^{30,31} are useful. Thyroid function is evaluated using the total thyroxine levels, T₃ uptake, and radioactive iodine uptake. In most instances, thyroid and adrenal function are found to be normal in acromegaly.

Recently, in collaboration with Drs. A. Charro and S. Friedman, we have measured gonadotropin levels using radioimmune assays for luteinizing hormone (LH) and follicular stimulating hormone (FSH). Using clomiphene citrate, an inhibitor of estrogen activity which results in stimulation of hypothalamic releasing factors and subsequent pituitary gonadotropin secretion, we have studied LH and FSH in acromegaly.³² It had been thought formerly that in acromegaly gonadotropin secretion was deficient as a result of tumor expansion. Yet, in ten of twelve male patients with acromegaly and decreased libido the basal levels of LH and FSH were normal, and these levels increased normally during clomiphene administration. However, basal testosterone levels were low and response to increased endogenous gonadotropins was impaired. Thus, the gonadal testosterone response to gonadotropins, but not the gonadotropin levels, is reduced in acromegaly. The mechanism for this low testicular output of testosterone is unknown but may relate to an atypical structure of LH or FSH or both; or it is due to interference by HGH of testicular biosynthetic or secretory processes.

Occasionally other endocrine diseases are found with acromegaly. In our series of 50, we have seen four patients with thyroid nodules, two patients with hyperparathyroidism and one patient with Graves' disease.

Therapy

A recent mortality study of 194 patients by Wright et al³³ showed that after 45 years of age the annual death rate in patients with acro-

TABLE 4.—*Acromegaly Treatment Used Today*

1. Irradiation
 - a) Conventional Radiotherapy (34, 35, 36)
 - b) Implants: Yttrium⁹⁰, gold¹⁹⁸ (37)
 - c) Heavy particle; proton beam; alpha particle (38, 39)
2. Surgical
 - a) Craniotomy (40)
 - b) Transsphenoidal, direct vision (41)
 - c) Stereotaxic
 - 1) Cryosurgery (42, 43, 44)
 - 2) Radiofrequency (45)
 - 3) Ultrasonic (46)
3. Medical
 - a) Medroxyprogesterone (47, 48)
 - b) Chlorpromazine (49)

megaly was two to three times greater than in the normal population. Furthermore, the mortality rate was even greater in those patients with clinical diabetes. The most frequent causes of death were related to cardiovascular, cerebrovascular and respiratory diseases. The mortality rate in patients who had received some forms of treatment for acromegaly was less, thus documenting the need for treatment of this chronic disease.

The various forms of treatment are shown in Table 4 with accompanying references.³⁴⁻⁴⁹ The treatment used at the University of California, San Francisco, is cryohypophysectomy. Reduction in HGH levels is observed within a few days after cryosurgical treatment, whereas after radiation months or years may pass before low levels are attained. Metabolic responses to cryohypophysectomy are seen within a few weeks after operation.⁵⁰ Of the surgical approaches, the stereotaxic (that is, use of radiological guidance in performing the procedure) methods avoid craniotomy and extensive manipulation of brain tissue.

Experience with medroxyprogesterone as a medical means of reducing HGH has provided interesting new possibilities, but results have varied. The efficacy of chlorpromazine, an inhibitor of HGH responses in normal men (probably by acting upon hypothalamic pathways), remains to be evaluated in acromegaly.

Transsphenoidal cryohypophysectomy, as performed by Drs. John Adams and Robert Seymour of the University of California, San Francisco, Department of Neurosurgery, consists of the pas-

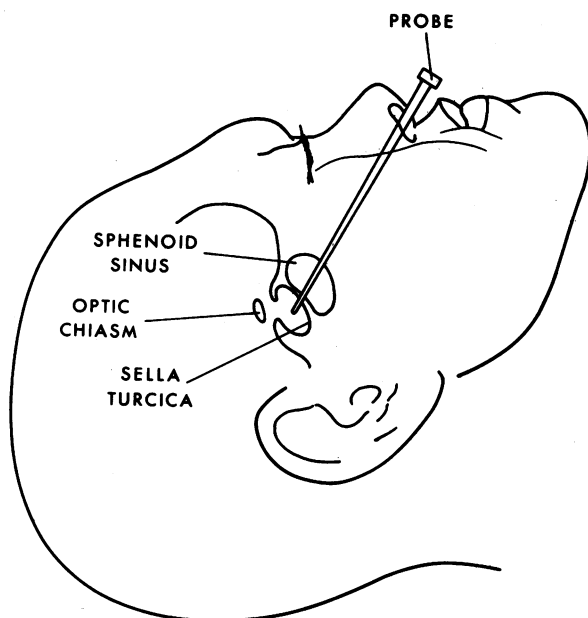

Figure 6.—Diagram of transsphenoidal surgical approach to pituitary gland with the cryohypophysectomy probe.

sage of a probe through the sphenoid sinus into the sella turcica (Figure 6) with subsequent placement of lesions in the pituitary by cold injury. This is done with lateral image intensifier and anterior-posterior polaroid x-ray guidance. Local anesthesia is used so that vision and eye movements can be evaluated throughout the procedure. Biopsy material also can be obtained through the probe. Pronounced suprasellar extension, as observed on pneumoencephalography, is a relative contra-indication to this form of surgical treatment, since cold injury might be conducted to the optic nerve.

Eighty-two percent of our 50 patients have been followed at least one year after operation. Drs. Nathan Becker, Fred Hofeldt and Victor Schneider collaborated in the evaluation of these patients who were in hospital at the General Clinical Research Center. Several endocrine and metabolic abnormalities may occur after treatment. During the first postoperative week there are alterations in water balance which are often predictable as to time and are triphasic in sequence. A diabetes insipidus syndrome occurred in one-third of our patients within the first 48 postoperative hours. This usually subsided; then during the fourth to sixth postoperative days hyponatremia occurred in one-fifth of the patients.⁵¹ This condition is associated with a posi-

tive water balance and is best treated by water restriction. The concentration of sodium in the urine may be normal or high, and the syndrome appears to be primarily related to an inappropriate secretion of antidiuretic hormone (ADH). In two of the 50 patients a clinical picture of diabetes insipidus, which could be treated with chlorpropamide,⁵² occurred on the eighth to tenth postoperative day. Thus, a triphasic sequence of altered water balance (consisting of an early ADH deficiency syndrome, then excessive release of ADH, and finally the late appearance of ADH deficiency) may occur after pituitary operation.⁵³ We have never observed all three phases to occur in the same patient. These changes have been described in humans after head injuries⁵⁴ and stalk sections⁵³ and in experimental animals after hypophysectomy.⁵⁵

Other short and long term complications of cryohypophysectomy for acromegaly are seen in Table 5. Of interest is the fact that the procedure appears to reduce the release of HGH without causing hypopituitarism in the majority (88 percent) of patients.

Beneficial effects may be observed as early as the first postoperative week, when the patient notes less bulk in hand and facial tissues. During the ensuing weeks and years many symptoms subside in association with the reduced level of HGH. We have considered optimal response to be a fall in HGH level to less than 10 m μ g per ml. We have correlated the extent of HGH changes with improvement of symptoms (Table 6). Most symptoms are improved to a greater degree in patients whose HGH levels decrease to less than 10 m μ g per ml after treatment. Improvement in some symptoms, such as fatigue, headache and arthralgias, could not, however, be correlated with the level of HGH. Reversal of cosmetic alterations can be expected to occur only in those cases which are diagnosed and treated early in the course of the disease. Although soft tissue enlargement can be reduced, bony and cartilaginous changes show only minimal improvement.

The mean fasting HGH before cryosurgical operation in our 50 patients was 52 m μ g per ml. Postoperatively, at most recent follow-up examinations (eight patients at six weeks, 17 patients at one year, 11 patients at two years, 11 patients at three years, three patients at four years), the mean fasting HGH was 16.8 m μ g per ml. The majority of patients (76 percent) have postoperative

TABLE 5.—Complications of Cryohypophysectomy

Incidence/Total Patients	
<i>First 10 postoperative days</i>	
Diabetes insipidus	10/50
Hyponatremia	5/28
Optic problems	9/50*
CSF rhinorrhea	3/50
Meningitis	2/50 (D. pneumonia)
Deaths	None
<i>Late postoperative period (over 6 weeks)</i>	
Adrenal insufficiency	6/50
Hypothyroidism	5/50
Diabetes Insipidus	2/50

*7 patients with paralysis of extraocular muscles, 2 patients with visual field defects.

HGH less than 10 m μ g per ml. Before operation 44 percent of the patients had an abnormal oral glucose tolerance test, while 8 percent had overt clinical diabetes. At our recent follow-up examination after operation only 28 percent of the patients had an abnormal glucose tolerance test, but all 8 percent still had overt clinical diabetes, although milder than it was preoperatively. The incidence of hyperinsulinemia was reduced in most patients as well.⁵⁶

In summary, the classical appearance of a patient with far-advanced acromegaly makes the diagnosis easy. The challenge to physicians, however, is to detect and treat the disease before cosmetic, metabolic, and vascular changes are far advanced. Using a practical and precise method of measuring HGH before and after a glucose load allows such early detection of the disease.

Cryohypophysectomy is a form of treatment which alters the metabolic derangements in acromegaly, often without interfering with other pituitary functions.⁵⁷ At present this procedure appears to be a rapid, safe, and effective means of lowering HGH levels and thereby improving or preventing many of the clinical and metabolic disorders observed in acromegaly.

REFERENCES

1. Marie P: Sur deux cas d'acromégalie: hypertrophie singulière non congénitale des extrémités supérieures, inférieures et céphalique, *Rev. de med.*, Par 6, 297-333, 1886
2. Davidoff LM: Studies in acromegaly. II. Historical note. *Endocrinology* 10:453-483, 1926
3. Evans HM, Long JA: The effect of the anterior lobe of the hypophysis administered intraperitoneally upon growth, and the maturity and oestrus cycles of the rat. *Anat Rec* 21:62-63, 1921
4. Evans HM, Briggs JH, Dixon JS: In *The pituitary gland*. Harris GW, Donovan BT (eds) p 467, Butterworths 1966
5. Young, RL, Bradley EM, Goldzieher JW, et al: Spectrum of non-puerperal galactorrhoea: Report of two cases evolving through the various syndromes. *J Clin Endocr Metab* 27:461-466, Apr 1967

TABLE 6.—Relationship of Alteration of Symptoms to Postoperative Growth Hormone Level*

	Postoperative HGH (m μ g/ml)	
	<10 m μ g/ml	>10 m μ g/ml
Acral Changes	53%	33%
Excessive Perspiration	72%	58%
Decreased Libido	33%	0%
Amenorrhea	29%	0%
Photophobia	31%	0%
Fatigue	33%	33%
Headaches	50%	55%
Arthralgias	56%	55%

*Values indicates percentage of patients with particular symptom that improved following cryohypophysectomy.

6. Lyons WR, Johnson RE, Cole RD, et al: Mammary growth hormone, Nature and Actions, Smith RW, Gaebler OH, Long GNH (eds); Henry Ford Hospital 1955, 461-472
7. Li CH: Chemistry of lactogenic hormones, *Proc Ciba Foundation Symposium*, May 11, 1971 p 8 (abst)
8. Brown J, Winklemann RK, Randall RV: Acanthosis nigricans and pituitary tumors: Report of 8 cases. *JAMA* 198:619-623, Nov 7, 1966
9. Kleinberg DL, Young JS, Kupperman HS: The sesamoid index—An aid in the diagnosis of acromegaly. *Ann Int Med* 64:1075-1078, May 1966
10. Steinbach HL, Russell W: Measurement of the heel-pad as an aid to the diagnosis of acromegaly. *Radiology* 82:418-422, Mar 1970
11. Zatz LM, Janon EA, Newton TH: The enlarged sella and the intrasellar cistern. *Radiology* 92:1085-1091, Nov 1969
12. Lee WM, Adams JE: The empty sella syndrome. *J Neurosurg* 28:351-356, Apr 1968
13. Caplan RH: Endocrine studies in patients with the "empty sella syndrome". *Arch Intern Med* 123:611-619, Jun 1969
14. Bergland RM, Ray BS, Torack RM: Anatomical variations in the pituitary gland and adjacent structures in 224 human autopsy cases. *J Neurosurg* 28:93-99, Feb 1968
15. Earll JM, Sparks LL, Forsham PH: Glucose suppression of serum growth hormone in the diagnosis of acromegaly. *JAMA* 201:628-630, Aug 21, 1967
16. Hagen TC, Lawrence AM, Kirshtein L: In vitro release of monkey pituitary growth hormone by acromegalic plasma. *J Clin Endocr* 33:448-451, Sep 1971
17. Pallotta JA, Kennedy PJ: Response of plasma insulin and growth hormone to carbohydrate and protein feeding. *Metabolism* 17:901-908, Oct 1968
18. Lundbaeck K, Christensen NJ, Jensen VA, et al: Diabetes, diabetic angiopathy and growth hormone. *Lancet* 2:131-133, Jul 18, 1970
19. Hunter WM, Friend JAR, Strong JA: The diurnal pattern of plasma growth hormone concentration in adults. *J Endocrin* 34:139-146, Feb 1966
20. Daughaday WH: Growth hormone assay in acromegaly, gigantism, dwarfism and hypopituitarism. *Postgrad Med* 46:84-91, Nov 1969
21. Sassun JF, Parker DC, Mace JW, et al: Human growth hormone release: Relation to slow-wave sleep and sleep-walking cycles. *Science* 65:513-515, Aug 1, 1969
22. Bala RM, Ferguson KA, Beck JC: Plasma biological and immuno-reactive human growth hormone-like activity. *Endocrinology* 87:506-516, Sep 1970
23. Daughaday WH, Kipnis DM: The growth promoting and anti-insulin action of somatotropin. *Recent Progress Hormone Research*, 22: 49-99, 1966
24. Daughaday WH, Reeder C: Synchronous activation of DNA synthesis in hypophysectomized rat cartilage by growth hormone. *J Lab Clin Med*, 68:357-368, Sep 1966
25. Daughaday WH, Moriz IK: Conversion of proline-U-C¹⁴ to labeled hydroxyproline by rat cartilage in vitro: Effects of hypophysectomy, growth hormone, and cortisol. *J Lab Clin Med*, 59:741-752, May 1962
26. Randle PJ, Garland PB, Hales CN: Interactions of metabolism and the physiologic role of insulin. *Recent Progress Hormone Research*, 22:1-48, 1966
27. Aron PL, Rabinowitz D, Zierler KL: Acromegaly—hot or cold? Some clinical and metabolic observations. *J Chronic Dis*, 19:799-810, 1966
28. Chattopadhyay DP, Akerblom HK, Martin JM: In vitro metabolism of glucose by adipose tissue from rats bearing a growth hormone secreting tumor (MtTW15). *Diabetes* 18:387-391, Jun 1969
29. Liddle GW, Estep HL, Kendall JW, et al: Clinical application of a new test of pituitary reserve. *J Clin End & Metab* 19:875-894, Aug 1959

30. Greenwood FC, Landon J, Stamp TCB: Plasma sugar, free fatty acid, cortisol, growth hormone response to insulin. I. In control subjects. *J Clin Invest* 45:429-436, Mar 1966
31. Landon J, Greenwood FC, Stamp TCB, et al: The plasma sugar, free fatty acid, cortisol, and growth hormone response to insulin and the comparison of this procedure with other tests of pituitary and adrenal function. II. In patients with hypothalamic or pituitary dysfunction or anorexia nervosa. *J Clin Invest* 45:437-443, Mar 1966
32. Charro AL, Prizant M, Levin S, et al: Clomiphene in the evaluation of the pituitary-gonadal axis in acromegaly: Prog VII Panam Congr Endocr, Sao Paulo, Brazil, Aug 16-21, 1970
33. Wright AD, Hill DM, Lowy C, et al: Mortality in acromegaly. *Quart J Med* 39:1-16, Jan 1970
34. Roth J, Gordon P, Brace K: Efficacy of conventional pituitary irradiation in acromegaly. *New Engl J Med* 282:1385-1391, Jun 18, 1970
35. Lawrence AM, Pinsky SM, Goline ID: Conventional radiation therapy in acromegaly. *Arch Int Med* 128:369-377, Sep 1971
36. Kozak GP, Vagnucci AI, Lauler DP, et al: Acromegaly pre-and postpituitary irradiation. *Metabolism* 15:290-303, Apr 1966
37. Forrest APM, Thomas JP, Richards SH, et al: Radioactive implants of the pituitary for endocrine disease. *Proc Royal Soc Med* 63: 616-618, Jun 1970
38. Lawrence JH, Tobias CA, Linfoot JA, et al: Successful treatment of acromegaly: Metabolic and clinical studies in 145 patients. *J Clin Endocr Metab* 31: 180-198, Aug 1970
39. Dawson DM, Dingman JF: Hazards of proton beam pituitary irradiation. *New Engl J Med* 282:1434, Jun 18, 1970
40. Ray BS, Horwith M, Mantalen C: Surgical hypophysectomy as a treatment for acromegaly. *Clinical Endocrinology*, E B Astwood, C E Cassidy (eds) Vol II, pp 93-102, Grune & Stratton, 1968
41. Hardy J: Transphenoidal microsurgery of the normal and pathological pituitary. *Clin Neurosurg* 16:185-217, 1969, Chpt 10
42. Rand RW: Cryosurgery of the pituitary in acromegaly: Reduced growth hormone levels following hypophysectomy in 13 cases. *Ann Surgery* 164:587-592, Oct 1966
43. Adams JE, Seymour RJ, Earll JM, et al: Transsphenoidal cryohypophysectomy in acromegaly: Clinical and endocrinologic evaluation. *J Neurosurg* 28:100-104, Jan 1968
44. Maddy JA, Winternitz WW, Norrel H, et al: Acromegaly: Treatment by cryoablation. *Ann Int Med* 71:497-505, Sep 1969
45. Zervas NT: Stereotaxic radiofrequency surgery of the normal and the abnormal pituitary gland. *New Engl J Med* 280:420-437, Feb 20, 1969
46. Arslan M: Ultrasonic selective hypophysectomy. *Proc Roy Soc Med* 61:7-13, Jan 1968
47. Lawrence AM, Kirshtein L: Progestins in the medical management of active acromegaly. *J Clin Endocr Metab* 30:646-652, May 1970
48. Malarkey WB, Daughaday WH: Variable response of plasma GH in acromegalic patients treated with medroxyprogesterone acetate. *J Clin Endocrinol* 33:424-431, Sep 1971
49. Kolodny HD, Sherman L, Singh A, et al: Acromegaly treated with chlorpromazine. *New Engl J Med* 284:819-822, Apr 15, 1971
50. Levin S, Schneider V, Rubin, et al: Rapid metabolic responses and lasting effects of cryohypophysectomy for acromegaly. *Clin Res* 20:178, Feb 1972
51. Levin SR, Becker N, Seymour RJ, et al: Hyponatremia following cryohypophysectomy for acromegaly. *Prog End Society* p 179 (Abst #286) Jun 1970
52. Ettinger B, Forsham PH: Mechanism of chlorpropamide antidiuresis in diabetes insipidus. *J Clin Endocrinol* 31:552-555, Nov 1970
53. Timmons RL, Dugger GS: Water and salt metabolism following pituitary stalk section. *Neurology* 18:790-800, Aug 1969
54. Walker AE: The acute head injury: A multidisciplinary problem. *Neurologia Medico-Chirurgica* 9:7-20, 1967
55. Hollinshead WH: Interphase of diabetes insipidus. *Proc Mayo Clinic Staff Mtgs* 39:92-100, Feb 1964
56. Levin SR, Becker N, Hofeldt FD: Relation of carbohydrate intolerance to the results of cryohypophysectomy in acromegaly. *Proc Endocrine Soc*, Jun 1971, p A157 (Abstract #229)
57. Becker N, Levin SR, Adams JE, et al: Intactness of the hypothalamic-pituitary adrenal (HPA) axis after transsphenoidal cryohypophysectomy for acromegaly. *Prog End Soc* p 148 (Abstract #223) Jun 1970

THE OPHTHALMOLOGIST IN DIABETES

When do you think we as internists should send our diabetic patients to an ophthalmologist for evaluation?

I think that any patient who shows diabetic retinopathy of any extent should be sent to an ophthalmologist for complete evaluation of the fundus. If the internist who is following the patient for the diabetes is not accustomed to dilating the pupil once in a while for a fairly complete evaluation of the fundus, then I think that any person who has had diabetes for 10 years or longer, regardless of whether anything is seen in the fundus, should be sent to an ophthalmologist. A patient who is developing other complications, other vascular complications from their diabetes, either nephropathy or neuropathy, deserves a very thorough evaluation of the fundus. I think this is more important today than ever because we now realize that there is something that can be done for these people if they are seen early enough. Although we don't understand the exact mechanism of the pathogenesis, we do know enough about the evolution of the disease process to know that if it can be blocked at certain stages, the horrors that we see can sometimes be prevented. So in answer to the question once again, any patient who shows any degree of diabetic retinopathy should be evaluated by an ophthalmologist.

—EDWARD OKUN, M.D., St. Louis

Extracted from *Audio-Digest Internal Medicine*, Vol. 17, No. 23, in the Audio-Digest Foundation's subscription series of tape-recorded programs. For subscription information: 1930 Wilshire Blvd., Suite 700, Los Angeles, Ca. 90057