

## A comparison of the assessment of mitral valve area by continuous wave Doppler and by cross sectional echocardiography

FRANCESCO LOPERFIDO, FRANCESCO LAURENZI, FABRIZIO GIMIGLIANO, FAUSTINO PENNASTRI, LUIGI M BIASUCCI, CARLO VIGNA, FRANCESCO DE SANTIS, ANGELA FAVUZZI, ELISABETTA ROSSI, UGO MANZOLI

*From the Department of Cardiology, Catholic University of Sacro Cuore, Rome, Italy*

**SUMMARY** Transmitral pressure half time (PHT) was assessed by continuous wave Doppler in 44 patients with rheumatic mitral valve stenosis (14, pure mitral valve stenosis; 15, combined mitral stenosis and regurgitation; and 15 with associated aortic valve regurgitation). The mitral valve area, derived from transmitral pressure half time by the formula  $220/\text{pressure half time}$ , was compared with that estimated by cross sectional echocardiography. The transmitral pressure half time correlated well with the mitral valve area estimated by cross sectional echocardiography. The correlation between pressure half time and the cross sectional echocardiographic mitral valve area was also good for patients with pure mitral stenosis and for those with associated mitral or aortic regurgitation. The regression coefficients in the three groups of patients were significantly different. Nevertheless, a transmitral pressure half time of 175 ms correctly identified 20 of 21 patients with cross sectional echocardiographic mitral valve areas  $< 1.5 \text{ cm}^2$ . There were no false positives. The Doppler formula significantly underestimated the mitral valve area determined by cross sectional echocardiography by 28 (9)% in 19 patients with an echocardiographic area  $> 2 \text{ cm}^2$  and by 14.8 (8)% in 25 patients with area of  $< 2 \text{ cm}^2$ . In thirteen patients with pure mitral valve stenosis Gorlin's formula was used to calculate the mitral valve area. This was overestimated by cross sectional echocardiography by  $0.16 (0.19) \text{ cm}^2$  and underestimated by Doppler by  $0.13 (0.12) \text{ cm}^2$ . Continuous wave Doppler underestimated the echocardiographic mitral valve area in patients with mild mitral stenosis. The Doppler formula mitral valve area =  $220/\text{pressure half time}$  was more accurate in predicting functional (haemodynamic) than anatomical (echocardiographic) mitral valve area.

Cross sectional echocardiography gives an accurate estimate of mitral valve area.<sup>1</sup> When echocardiographic images are unsatisfactory,<sup>1-8</sup> Doppler echocardiography is an alternative method of assessing the mitral valve area.<sup>9-16</sup> The Doppler estimate of mitral valve area correlated well with the results of catheterisation even when there was mitral regurgitation or low cardiac output.<sup>13 16 17</sup> The results of heart catheterisation may not be the "gold standard"

for mitral valve area assessment because coexistent mitral regurgitation will lead to inaccuracy.<sup>18-20</sup> Even in patients with pure mitral stenosis, catheterisation is probably less accurate than cross sectional echocardiography in predicting the anatomical mitral valve orifice.<sup>1</sup>

There are only a few studies in which Doppler and cross sectional echocardiographic estimates of mitral valve area were compared,<sup>21 22</sup> and the influence of mitral regurgitation was not specifically considered.<sup>22</sup> We investigated the value of transmitral pressure half time, determined by continuous wave Doppler,<sup>9 10 13 16 17</sup> in predicting the echocardiographic mitral valve area in patients with

Requests for reprints to Dr Francesco Loperfido, Istituto di Cardiologia, Università Cattolica S Cuore, Policlinico A Gemelli, L.go Gemelli 8, 00168 Rome, Italy.

mitral stenosis. We also examined the influence of associated mitral or aortic regurgitation on this comparison.

## Patients and methods

### PATIENTS

From June 1984 to the end of January 1985, 52 consecutive patients with rheumatic mitral stenosis were examined by cross sectional echocardiography and continuous and pulsed wave Doppler. Patients in whom cross sectional echocardiography showed thickened mitral leaflets, abnormal diastolic motion of the mitral leaflet, and a mitral valve area of  $<3 \text{ cm}^2$  were considered for subsequent analysis. Patients with previous mitral valvotomy, aortic valve stenosis, or a history of arterial hypertension were excluded. Nine patients were excluded because of inadequate echocardiographic studies and three because Doppler studies were unsatisfactory. Thus we studied 44 patients (38 women and 6 men) aged 24 to 77 years (mean 46 (12)). At the time of investigation 28 patients were in sinus rhythm and 16 in atrial fibrillation. We subdivided the patients into three groups on the basis of Doppler and heart catheterisation findings (when available): group 1 had pure mitral stenosis; group 2 had mitral stenosis and regurgitation; and group 3 had mitral stenosis (with or without mitral valve regurgitation) and aortic regurgitation.

### CROSS SECTIONAL ECHOCARDIOGRAPHIC AND DOPPLER METHODS

Cross sectional echocardiographic and Doppler studies were performed by means of a real time phased-array system (Toshiba SSH-40A) connected to a Doppler unit (Toshiba SS-21B). Transducers with a frequency of 2.4 and 3.5 MHz were used for imaging and pulsed wave Doppler and 2.4 MHz for continuous wave Doppler.

Cross sectional echocardiography was performed by the standard technique. We assessed the mitral valve area from the parasternal short axis view, taking care to image the orifice from a transducer location that was perpendicular to the valve at the level of its maximal narrowing and at optimal gain settings.<sup>1</sup> Mitral valve area was automatically calculated on the video screen by use of a built-in system of movable electronic callipers on the stop frame that showed mitral valve opening in early ventricular diastole. The inner margin of the orifice was traced.<sup>2,4,5</sup>

Transmitral flow was examined by continuous wave Doppler from the apex with the patient in the left lateral decubitus position.<sup>17</sup> The Doppler signal reproduced as an audio signal and the spectral anal-

ysis of frequencies was obtained in real time by fast Fourier transform. The maximum measurable frequency for continuous wave Doppler was 12 kHz. In all studies the cutoff frequency of the filter was 400 Hz. Care was taken to obtain spectral patterns with an uninterrupted high frequency profile.<sup>13,23</sup> Velocity profiles were recorded at a speed of 50 mm/s on a Sony videotape recorder. Hard copies for subsequent analysis were reproduced with a strip chart recorder. In each study the incident Doppler beam was kept nearly perpendicular to mitral valve plane by means of intermittent cross sectional echocardiographic imaging. We did not correct for the Doppler flow angle.

We calculated the transmitral peak pressure drop ( $\Delta P$ ) by measuring the maximal velocity ( $V$ ) in early diastole and by use of the equation:  $\Delta P = 4V^2$ . The transmitral mean pressure drop was calculated from the curve that we obtained by calculating the pressure drop for several points during diastole.<sup>13</sup> We measured velocity at the upper limit of the frequency

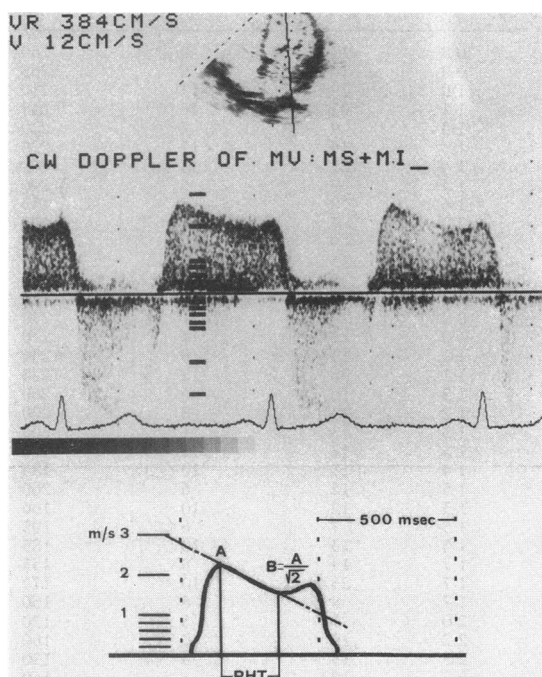

Fig 1 (Top) Transmitral flow velocity curve obtained by continuous wave Doppler from the apical approach. (The solid line within the echocardiographic image is the Doppler beam.) (Middle) Flow velocity profile; flow below the zero line in systole indicates mitral regurgitation. The first 5 bars above and below the zero line represent calibration of 0.2 m/s and the next bars represent 1 m/s. (Bottom) Method for obtaining transmitral pressure half time (PHT). A, peak velocity; B, half peak pressure.

profile. Peak and mean pressure drop were expressed as mm Hg. Atrioventricular pressure half time was obtained by dividing the peak velocity by 1.4 and by measuring the time from the peak velocity to the point at which this decrease in velocity was found (fig 1).<sup>17</sup> Data were rounded to 5 ms. Peak and mean pressure drops and pressure half time were measured as the mean of 10 consecutive cardiac cycles either in sinus rhythm or atrial fibrillation.<sup>13</sup>

Mitral and aortic regurgitation were assessed by pulsed wave Doppler.<sup>24-28</sup> Mitral regurgitation was identified in apical four chamber and parasternal long axis views when a high-pitched, whistling audio signal was present within the left atrium for at least one third of systole.<sup>20-23</sup> When a mitral regurgitant flow was audible we used a cross sectional echo-

cardiographic image of the left atrial area to obtain a semiquantitative assessment of regurgitant flow distribution. Mitral regurgitation was graded as: 1+, turbulence just behind mitral valve; 2+, extension of turbulence to the inferior half of left atrium; and 3+, turbulence spreading even further.<sup>24</sup> Aortic regurgitation was identified in apical right anterior oblique (or equivalent) and parasternal long axis views when there was diastolic turbulence within the left ventricle. It was differentiated from mitral stenosis flow by: (a) locating the sample volume immediately under the aortic leaflets; (b) accurately timing the onset of turbulence before mitral valve opening by simultaneous M mode echocardiographic recording.<sup>24-26</sup> A distribution of Doppler frequencies that was typical of the aortic regurgitation, in which a

Table Cross sectional echocardiographic, continuous wave Doppler echocardiographic, and heart catheterisation data in 44 patients with rheumatic mitral valve stenosis

Patient No	Cross sectional		Doppler		Catheterisation			MR	AR
	MVA (cm <sup>2</sup> )	Peak gradient (mm Hg)	Mean gradient (mm Hg)	PHT (ms)	MVA (cm <sup>2</sup> )	Mean gradient (mm Hg)	MVA (cm <sup>2</sup> )		
1	0.8	13	9	260	0.8	8	1.0	—	—
2	0.9	14	8	265	0.8	10	0.7	—	—
3	1.0	19	17	210	1.0	NA	NA	—	—
4	1.1	27	16	245	0.9	16	1.0	—	—
5	1.3	9	7	220	1.0	8	1.4	—	—
6	1.3	14	12	220	1.0	9	1.2	—	—
7	1.4	21	15	200	1.1	10	1.2	—	—
8	1.4	9	5	190	1.2	6	1.3	—	—
9	1.6	8	5	155	1.4	6	1.6	—	—
10	2.0	7	6	150	1.5	4	1.7	—	—
11	2.0	9	7	140	1.6	8	1.7	—	—
12	2.1	15	8	135	1.6	5	1.6	—	—
13	2.2	8	6	120	1.8	7	1.9	—	—
14	2.4	13	8	110	2.0	4	2.1	—	—
15	0.9	23	21	240	0.9	17	NA	+	—
16	1.0	21	14	210	1.0	16	NA	+	+++
17	1.1	14	9	250	0.9	13	NA	—	++
18	1.1	38	12	220	1.0	15	NA	+	—
19	1.2	10	6	200	1.1	10	NA	++	—
20	1.2	13	8	220	1.0	NA	NA	++	++
21	1.3	13	11	200	1.1	16	NA	++	—
22	1.3	14	11	195	1.1	6	NA	++	+++
23	1.4	13	10	185	1.2	NA	NA	++	—
24	1.5	12	6	200	1.1	NA	NA	—	+++
25	1.5	12	10	160	1.3	9	NA	+	—
26	1.5	7	6	195	1.1	NA	NA	++	++
27	1.5	13	10	185	1.2	18	NA	+	++
28	1.7	13	8	155	1.4	NA	NA	+	—
29	1.7	23	10	170	1.3	12	NA	+++	++
30	1.7	8	6	150	1.4	9	NA	++	++
31	2.0	7	5	120	1.8	6	NA	+	+++
32	2.2	19	10	160	1.4	NA	NA	++	—
33	2.3	13	5	130	1.7	NA	NA	—	+++
34	2.3	10	4	160	1.4	8	NA	+	—
35	2.3	10	6	160	1.4	NA	NA	++	—
36	2.4	8	5	130	1.7	NA	NA	—	++
37	2.4	13	10	130	1.7	15	NA	++	++
38	2.5	6	4	130	1.7	6	NA	—	++
39	2.6	11	7	150	1.5	6	NA	++	—
40	2.7	12	6	105	2.1	8	NA	+	++
41	2.7	18	6	145	1.5	NA	NA	+++	—
42	2.8	13	5	115	1.9	NA	NA	+++	—
43	2.9	18	7	105	2.1	8	NA	+++	—
44	2.9	12	4	105	2.1	13	NA	+++	—

AR, aortic regurgitation; MVA, mitral valve area; MR, mitral regurgitation; PHT, pressure half time; NA, not available.

decreasing diastolic pattern is accompanied by a corresponding audio signal, was also assessed by continuous wave Doppler.<sup>6</sup> Artefacts due to excessive noise and wall movements were excluded.<sup>27-29</sup>

#### CARDIAC CATHETERISATION

Cardiac catheterisation was performed in 32 patients within 24 hours of the Doppler studies. In patients with pure mitral stenosis, mitral valve area was calculated by Gorlin's formula<sup>18</sup> from left ventricular pulmonary capillary wedge pressure recordings and cardiac output was determined by the Fick method. Mitral and aortic regurgitation were assessed by standard angiographic techniques. No attempt was made to calculate mitral valve area in patients with mitral regurgitation. The haemodynamic and Doppler studies were not performed simultaneously.

#### STATISTICAL ANALYSIS

Cross sectional echocardiographic, continuous Doppler, and cardiac catheterisation data were measured by three different pairs of observers who were unaware of the results of the other studies. We took the mean of each pair of measurements. Mean (SD) interobserver variability was 3 (3)% for the cross sectional echocardiographic mitral valve area and 5 (4)% for Doppler pressure half time; this resembles variability in previous studies.<sup>30,31</sup> Interobserver variability for the haemodynamic mitral valve area was 4 (3)%. When appropriate we analysed the data by analysis of variance, paired and unpaired *t* tests, linear regression, and the non-

regression method for assessing agreement between different methods, recently described by Bland and Altman.<sup>32</sup>

#### Results

##### PATIENT DATA

Pulsed wave Doppler and angiographic data, when available, showed pure mitral stenosis in 14 patients, mitral stenosis and regurgitation in 15, and mitral stenosis and aortic regurgitation in 15 (10 with and 5 without mitral regurgitation). Mitral regurgitation was graded as 1+ in nine patients, 2+ in 11, and 3+ in five. Pulsed wave Doppler grading of mitral regurgitation was confirmed in 14 of 16 patients undergoing angiography. In two patients the angiographic grade of mitral regurgitation was slightly underestimated by pulsed wave Doppler. Cross sectional echocardiographic mitral valve area was <1 cm<sup>2</sup> in five patients, from 1 to 1.5 cm in 16, and >1.5 cm<sup>2</sup> in 23. The table shows the cross sectional echocardiographic, pulsed and continuous wave Doppler, and catheterisation results.

The peak transmitral pressure drop ranged from 7 to 38 mm Hg (mean (SD) 14.7 (8)), the mean transmitral pressure drop ranged from 4 to 21 mm Hg (mean (SD) 7 (3.9)). Peak and mean pressure drops were not significantly different in the 19 patients with mitral stenosis and no mitral regurgitation (including five with aortic regurgitation) (cross sectional echocardiographic mitral valve area 1.6 (0.5) cm<sup>2</sup>) and in the 20 patients with associated mi-

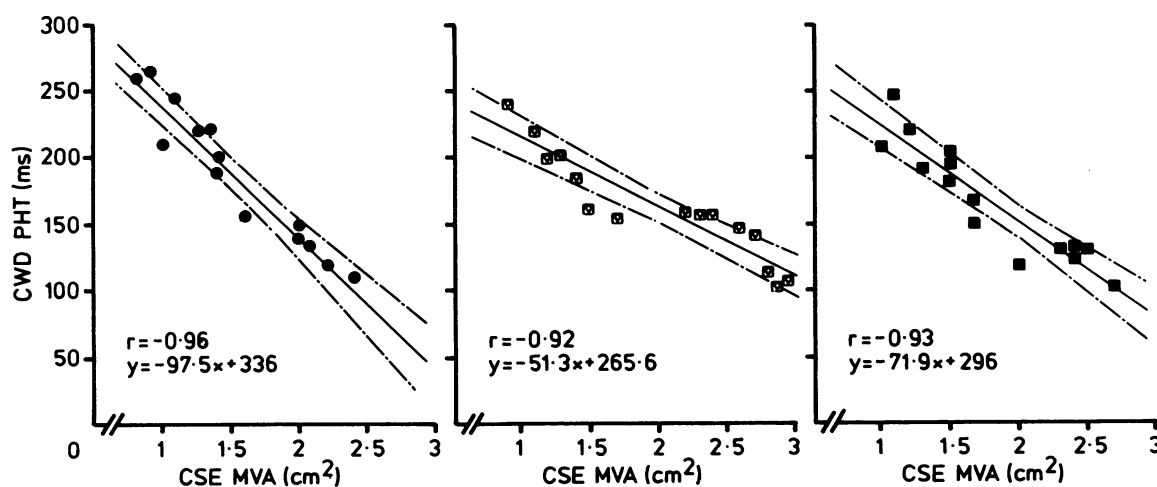

Fig 2 Regressions between continuous wave Doppler transmitral pressure half time (CWD PHT) and cross sectional echocardiographic mitral valve area (CSE MVA) in patients with pure mitral valve stenosis (●), with associated mitral regurgitation (□), and with aortic regurgitation (■). Broken lines indicate the confidence intervals of the regression line. The slope of regression in patients with pure mitral stenosis was significantly different from that in patients with associated mitral ( $p < 0.001$ ) or aortic ( $p < 0.01$ ) regurgitation.

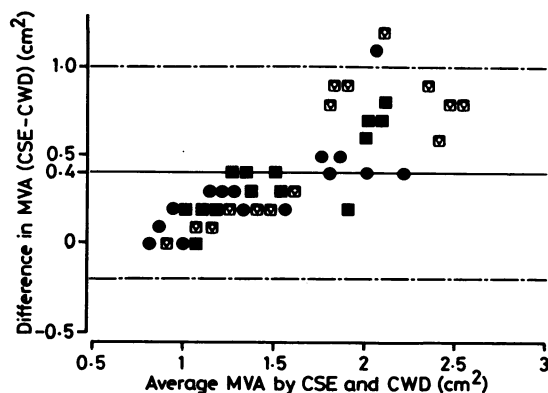

Fig 3 Agreement between cross sectional echocardiographic (CSE) and continuous wave Doppler (CWD) (220/PHT) estimates of mitral valve area (MVA).<sup>32</sup> Difference in mitral valve area (y axis) plotted against the mean value of the two areas (x axis, average mitral valve area) in 44 patients with pure mitral stenosis or mitral stenosis associated with mitral or aortic regurgitation. Cross sectional echocardiography overestimated the Doppler area by  $0.41 \text{ cm}^2$  (solid line). Broken lines show  $\pm 2 \text{ SD}$  ( $-0.2 \text{ cm}^2$  and  $+1 \text{ cm}^2$ ). The overestimation by cross sectional echocardiography increases with the size of the mitral valve area. Symbols as in fig 2.

tral regurgitation and with a comparable mitral valve area ( $1.6 (0.5 \text{ cm}^2)$  (peak pressure drop  $12.2 (5.7)$  vs  $14.5 (7.2) \text{ mmHg}$ ; mean pressure drop  $8.4 (3.9)$  vs  $9.3 (3.8) \text{ mmHg}$ )).

#### TRANSMITRAL PRESSURE DROP AND PRESSURE HALF TIME VERSUS CROSS SECTIONAL ECHOCARDIOGRAPHIC MITRAL VALVE AREA

The cross sectional echocardiographic mitral valve area correlated poorly with peak and mean transmitral pressure drops ( $r = -0.29$  and  $-0.44$  respectively). The correlation between continuous wave Doppler pressure half time and cross sectional echocardiographic mitral valve area was good ( $r = -0.91$ ;  $p < 0.001$ ). Figure 2 shows separate regression lines for patients with pure mitral stenosis ( $r = -0.96$ ), for patients with mitral stenosis and regurgitation ( $r = -0.92$ ), and for patients with associated aortic regurgitation ( $r = -0.93$ ). The slope of the regression line for patients with pure mitral stenosis differed significantly from those of the groups with associated mitral ( $p < 0.001$ ) or aortic valve regurgitation ( $p < 0.01$ ).

Mean transmitral pressure half time was significantly longer in patients with cross sectional echocardiographic mitral valve area  $< 1 \text{ cm}^2$  ( $230 (27) \text{ ms}$ ) than in those with valve areas of from  $1$  to  $1.5 \text{ cm}^2$  ( $205 (23) \text{ ms}$ ) and  $> 1.5 \text{ cm}^2$  ( $136 (20) \text{ ms}$ ) ( $p < 0.001$ ). When a cross sectional echocardiographic mitral valve area of  $1.5 \text{ cm}^2$  was used to distinguish patients with severe stenosis and those with less severe mitral stenosis, a Doppler pressure half time of  $> 175 \text{ ms}$  correctly classified 20 of 21 patients with mitral valve area  $< 1.5 \text{ cm}^2$ . No patient with a cross sectional echocardiographic mitral valve area  $> 1.5 \text{ cm}^2$  had mitral stenosis classified as severe by continuous wave Doppler.

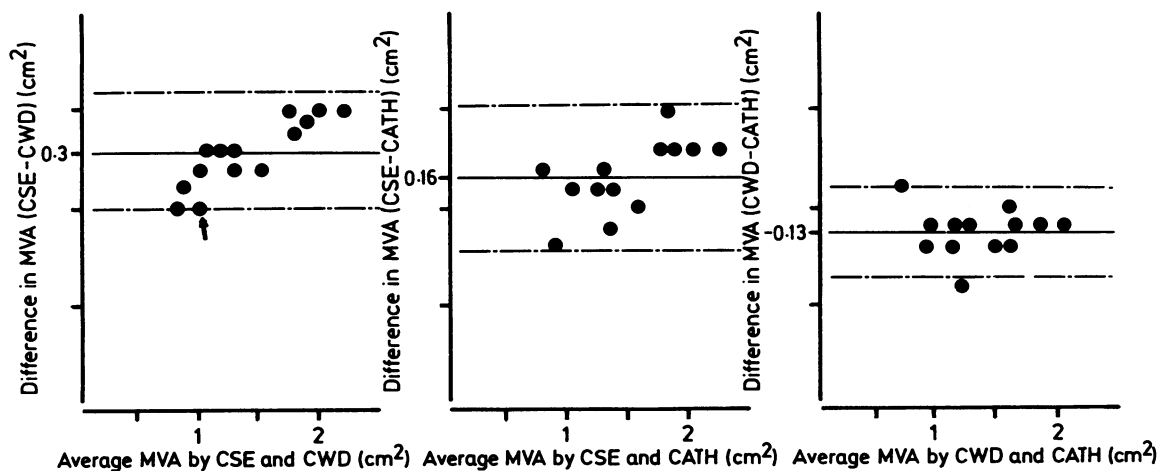

Fig 4 Plot of the differences between cross sectional echocardiographic (CSE), continuous wave Doppler (CWD), and haemodynamic mitral valve area (Gorlin's formula) in patients with pure mitral valve stenosis (legend and symbols as in fig 3). The arrow indicates a patient with pure mitral stenosis in whom catheterisation was not performed. The haemodynamic area was overestimated by cross sectional echocardiography and underestimated by Doppler. Doppler and haemodynamic estimates, however, agreed more with each other than with echocardiography. Cath = catheterisation.

#### CONTINUOUS WAVE DOPPLER VERSUS CROSS SECTIONAL ECHOCARDIOGRAPHIC ESTIMATES OF MITRAL VALVE AREA

We found that a cross sectional echocardiographic mitral valve area of  $1 \text{ cm}^2$  corresponded to a transmitral pressure half time (PHT) value of 220 ms. This confirmed results previously reported by Hatle and Angelsen, who found a similar correspondence between cardiac catheterisation and Doppler data.<sup>17</sup> The formula: mitral valve area =  $220/\text{PHT (ms)}$ , however, underestimated the corresponding echocardiographic mitral valve area by  $0.41 (0.30) \text{ cm}^2$  (fig 3). The larger the orifice, the greater the underestimate:  $0.2 (0.12) \text{ cm}^2$  (15 (8)% of absolute mitral valve area) in the 25 patients with a cross sectional echocardiographic mitral valve area of  $< 2 \text{ cm}^2$  and  $0.70 (0.26) \text{ cm}^2$  (28 (9)%) in the 19 patients with echocardiographic area of  $> 2 \text{ cm}^2$  (12 with associated mitral valve regurgitation) ( $p < 0.01$ ) (fig 3). The degree of underestimation was  $0.30 (0.15) \text{ cm}^2$  in patients with pure mitral stenosis,  $0.56 (0.41) \text{ cm}^2$  in those with combined mitral stenosis and regurgitation, and  $0.40 (0.23) \text{ cm}^2$  in the group with associated aortic regurgitation.

#### ECHOCARDIOGRAPHIC AND DOPPLER ESTIMATES VERSUS CARDIAC CATHETERISATION MITRAL VALVE AREAS IN PATIENTS WITH PURE MITRAL STENOSIS

In fig 4 cross sectional echocardiographic and continuous wave Doppler estimates of mitral valve area in the 13 patients with pure mitral stenosis who underwent cardiac catheterisation are compared with the haemodynamic estimate. Though both cross sectional echocardiographic and Doppler estimates correlated closely with the Gorlin's estimate ( $r = 0.96$  and  $0.94$ , respectively), cross sectional echocardiography overestimated the haemodynamic area by  $0.16 (0.19) \text{ cm}^2$  and Doppler underestimated it by  $0.13 (0.12) \text{ cm}^2$  ( $p < 0.01$ ).

#### Discussion

Cross sectional echocardiography gives an accurate assessment of mitral valve area<sup>1 2-4</sup> except in patients with suboptimal images.<sup>3-5</sup> In some patients, however, there is a considerable difference between estimates of mitral valve area by cross sectional echocardiography and by cardiac catheterisation.<sup>4</sup> This has been attributed to limitations of both techniques.<sup>1-8</sup>

Doppler echocardiography can also be used to assess mitral valve area by means of transmitral pressure half time<sup>9 10 13 17</sup>—that is the time required for the diastolic atrioventricular pressure gradient to fall to half its initial value.<sup>33 34</sup> This method has been

validated against cardiac catheterisation.<sup>16 17</sup> Catheterisation, however, is not the gold standard for mitral valve area assessment.<sup>1 20-23 33-35</sup> Recently, Smith *et al* reported a good correlation between both Doppler and cross sectional echocardiography and the haemodynamic mitral valve area in patients with unoperated mitral stenosis.<sup>22</sup> In those who had had mitral valvotomy Doppler was more accurate.<sup>22</sup> The influence of associated mitral or aortic regurgitation on the agreement between Doppler and cross sectional echocardiography was not specifically evaluated in the study of Smith *et al*.<sup>22</sup>

We found that Doppler transmitral pressure half time correlated with the cross sectional echocardiographic estimate of mitral valve area. Like other groups,<sup>9 10 13 16 17</sup> we did not find that mitral or aortic regurgitation substantially influenced the degree of this correlation, though they did modify the slope of the regressions. As reported elsewhere,<sup>17</sup> a transmitral pressure half time value of  $> 175 \text{ ms}$  was specific in predicting a mitral valve area of  $< 1.5 \text{ cm}^2$ . Further prospective studies are needed to establish the sensitivity and specificity of this criterion.

Hatle *et al* used the empirical formula,  $220/\text{PHT}$ , to determine the haemodynamic mitral valve area.<sup>13 17</sup> This formula was reliable for estimating the cross sectional echocardiographic mitral valve area too.<sup>16 17 22</sup> Doppler formula and cross sectional echocardiographic estimates of mitral valve area did not agree completely in our study, however. We found that the Doppler method underestimated the echocardiographic mitral valve area by 15% in patients with valve area of  $< 2 \text{ cm}^2$  and by 28% in those with valve area of  $> 2 \text{ cm}^2$ . There are several explanations for differences between our results and those of previous workers.<sup>16 17 22</sup> Firstly, we examined more patients with mild mitral stenosis or with associated severe mitral regurgitation than did previous studies.<sup>13 16 17 22</sup> Even though mitral regurgitation should not per se alter the Doppler estimate of mitral valve area, because transmitral pressure half time is independent of the absolute flow rate,<sup>17</sup> we found that mitral regurgitation influenced the regression between pressure half time and echocardiographic area. Others have reported that the Doppler formula is less accurate when flow rates are high<sup>36</sup> or mitral regurgitation is present.<sup>37</sup> In our study the degree of Doppler underestimation increased with mitral valve size. Since severe mitral valve regurgitation was seen only in those patients with a mitral valve area  $> 2 \text{ cm}^2$ , we could not establish whether valve size or severe mitral regurgitation was the major determinant of Doppler underestimation.

Second, cross sectional echocardiography, Doppler echocardiography, and cardiac cath-

eterisation may not measure the same variable. The exact point at which narrowing of mitral valve complex is maximal may be missed by cross sectional echocardiography, generally in patients with previous commissurotomy.<sup>1,22</sup> Extensive calcification or fibrosis of the submitral apparatus, however, may increase the transmitral gradient to more than the value determined at the level of the leaflet tips.<sup>1,5,17</sup> This condition might result in a large discrepancy between echocardiographic and Doppler or cardiac catheterisation estimates of mitral valve area in patients with severe mitral stenosis, in whom the submitral apparatus is more frequently affected.<sup>1</sup>

The third reason for the disagreement between Doppler and echocardiographic estimates of mitral valve area may be that the empirical Doppler formula, mitral valve area = 220/PHT, does not predict the true anatomical mitral valve area. In previous studies, cross sectional echocardiographic mitral valve area was on average 0.3 cm<sup>2</sup> larger than the cardiac catheterisation estimate.<sup>4,8</sup> It has been suggested that cross sectional echocardiography measures the anatomical mitral valve area, whereas cardiac catheterisation estimates the functional mitral valve area.<sup>1,22</sup> Haemodynamic considerations suggest that the functional area will be somewhat smaller than the anatomical one. In our patients with pure mitral stenosis, Doppler and cardiac catheterisation estimates of mitral area, although not obtained simultaneously, agreed with each other more than with cross sectional echocardiography. Both Doppler and cardiac catheterisation underestimated the echocardiographic area especially in patients with mild mitral stenosis. The different composition of our study group may explain why our results differ from those of Smith *et al* who found that both Doppler and echocardiography overestimated the haemodynamic area in a group of patients who, according to Gorlin's formula, had mitral valve area of  $\leq 1.6$  cm<sup>2</sup> (including a few with severe mitral regurgitation).<sup>22</sup> Our data suggest that the Doppler formula, which is based on a hyperbolic relation between transmitral pressure half time and mitral valve area, is more accurate in predicting the functional mitral valve area, as assessed by cardiac catheterisation, than the anatomical one, as assessed by cross sectional echocardiography. Further studies are needed to evaluate a potential influence of this disagreement between Doppler and cross sectional echocardiography on the clinical decision for or against surgery in patients with moderate mitral valve stenosis.

## References

- 1 Weyman AE. *Cross-sectional echocardiography*. Philadelphia: Lea and Febiger, 1982:146-73.
- 2 Henry WL, Griffith JM, Michaelis LL, McIntosh CL,

- Morrow AG, Epstein SE. Measurement of mitral orifice area in patients with mitral valve disease by real-time two-dimensional echocardiography. *Circulation* 1975;51:827-31.
- 3 Nichol PM, Gilbert BW, Kisslo JA. Two-dimensional echocardiographic assessment of mitral stenosis. *Circulation* 1977;55:120-33.
- 4 Wann LS, Weyman AE, Feigenbaum H, Dillon JC, Johnston KW, Eggelton RC. Determination of mitral valve area by cross-sectional echocardiography. *Ann Intern Med* 1978;88:337-41.
- 5 Naito M, Morganroth J, Mardelli TJ, Chen CC, Dreyfus LS. Rheumatic mitral valve stenosis: cross sectional echocardiographic analysis. *Am Heart J* 1980;100:34-40.
- 6 Marino P, Zanolla L, Perini GP, Salazzari GC, Conti F, Poppi A. Critical assessment of two-dimensional echocardiographic estimation of the mitral valve area in rheumatic mitral valve disease: calcific deposits in the valve as a major determinant of the accuracy of the method. *Eur Heart J* 1981;2:197-203.
- 7 Schweizer P, Bardos P, Krebs W, *et al*. Morphometric investigations in mitral stenosis using two dimensional echocardiography. *Br Heart J* 1982;48:54-60.
- 8 Glover MU, Warren SE, Vieweg WVR, Ceretto MJ, Samtoy LM, Hagan AD. M mode and two dimensional echocardiographic correlation with findings at catheterization and surgery in patients with mitral stenosis. *Am Heart J* 1983;51:98-102.
- 9 Holen J, Aaslid R, Landmark K, Simonsen S. Determination of pressure gradient in mitral stenosis with a non-invasive ultrasound Doppler technique. *Acta Med Scand* 1976;199:445-60.
- 10 Holen J, Aaslid R, Landmark K, Simonsen S, Ostrem T. Determination of effective orifice area in mitral stenosis from non-invasive ultrasound Doppler data and mitral flow rate. *Acta Med Scand* 1977;201:83-8.
- 11 Kalmanson D, Veyrat C, Bouchareine F, Degroote A. Non-invasive recording of mitral valve flow velocity patterns using pulsed Doppler echocardiography: application to diagnosis and evaluation of mitral valve disease. *Br Heart J* 1977;39:517-28.
- 12 Hatle L, Brubakk A, Tromsdal A, Angelsen B. Non-invasive assessment of pressure drop in mitral stenosis by Doppler ultrasound. *Br Heart J* 1978;40:131-40.
- 13 Hatle L, Angelsen B, Tromsdal A. Noninvasive assessment of atrio-ventricular pressure half-time by Doppler ultrasound. *Circulation* 1979;60:1096-104.
- 14 Diebold B, Theroux P, Bourassa MG, *et al*. Non-invasive pulsed Doppler study of mitral stenosis and mitral regurgitation: preliminary study. *Br Heart J* 1979;42:168-75.
- 15 Thuillez C, Theroux P, Bourassa MG, *et al*. Pulsed Doppler echocardiographic study of mitral stenosis. *Circulation* 1980;61:381-7.
- 16 Stamm RB, Martin RP. Quantification of pressure gradients and areas across stenotic valves by Doppler ultrasound. *J Am Coll Cardiol* 1983;2:707-18.
- 17 Hatle L, Angelsen B. *Doppler ultrasound in cardiology. Physical principles and clinical applications*. Philadelphia: Lea and Febiger, 1985:110-24.
- 18 Gorlin R, Gorlin SG. Hydraulic formula for calculation

- of area of stenotic mitral valve, other cardiac valves and central circulatory shunts. *Am Heart J* 1951;41:1-29.
- 19 Selzer A, Willet FM, McCaughey J, Feichtmeir TV. Uses of cardiac catheterization in acquired heart disease. *N Engl J Med* 1957;257:121-5.
- 20 Askenazy J, Carlson J, Alpert JS, Dexter L. Mitral valve area in combined mitral stenosis and regurgitation. *Circulation* 1976;54:480-3.
- 21 Denning K, Dacian S, Hall D, Rudolph W. Doppler echocardiographic, 2-dimensional echocardiographic and invasive hemodynamic determination of valve orifice area in mitral valve stenosis. A comparative study [Abstract]. *J Am Coll Cardiol* 1985;5:404.
- 22 Smith M, Handshoe R, Handshoe S, Kwan OL, De Maria AN. Comparative accuracy of two-dimensional echocardiography and Doppler pressure half-time methods in assessing severity of stenosis in patients with and without prior commissurotomy. *Circulation* 1986;73:100-7.
- 23 Robson J, Flaxman JC. Measurement of the end-diastolic pressure gradient and mitral valve area in mitral valve stenosis by Doppler ultrasound. *Eur Heart J* 1984;5:660-7.
- 24 Miyatake K, Nimura Y, Sakakibara H, et al. Localisation and direction of mitral regurgitant flow in mitral orifice studied with combined use of ultrasonic pulsed Doppler technique and two dimensional echocardiography. *Br Heart J* 1982;48:449-58.
- 25 Veyrat C, Ameer A, Mas S, Lessana A, Abitbol G, Kalmanson D. Pulsed Doppler echocardiographic indices for assessing mitral regurgitation. *Br Heart J* 1984;51:130-8.
- 26 Bommer WJ, Maspes R, Miller L, Mason DT, De Maria AN. Quantification of aortic regurgitation with two-dimensional Doppler echocardiography [Abstract]. *Am J Cardiol* 1981;47:412.
- 27 Esper R. Detection of mild aortic regurgitation by range-gated pulsed Doppler echocardiography. *Am J Cardiol* 1982;50:1037-43.
- 28 Veyrat C, Ameer A, Gourtchiglovian C, Lessana A, Abitbol G, Kalmanson D. Calculation of pulsed Doppler left ventricular outflow tract regurgitant index for grading the severity of aortic regurgitation. *Am Heart J* 1984;108:507-15.
- 29 Richards KL, Cannon SR, Crawford MH, Sorensen S. Noninvasive diagnosis of aortic and mitral valve disease with pulsed Doppler spectral analysis. *Am J Cardiol* 1982;51:1122-7.
- 30 Marino P, Zanolla L, Nidasio GP, Nicolosi GL, Fabbri A. Interpretative reproducibility of two dimensional echocardiographic images. Analysis of intraobserver and beat to beat reproducibility of the mitral valve orifice. *Eur Heart J* 1983;4:733-7.
- 31 Gardin JM, Dabestani A, Matin K, Allfie A, Russell D, Henry WL. Reproducibility of Doppler aortic blood flow measurements: studies on intraobserver, interobserver and day-to-day variability in normal subjects. *Am J Cardiol* 1984;54:1092-8.
- 32 Bland JM, Altman DG. Statistical methods for assessing agreement between two methods of clinical measurement. *Lancet* 1986;i:307-10.
- 33 Libanoff AJ, Rodbard S. Evaluation of the severity of mitral stenosis and regurgitation. *Circulation* 1966;33:218-26.
- 34 Libanoff AJ, Rodbard S. Atrioventricular pressure half-time. Measure of mitral valve orifice area. *Circulation* 1968;38:144-50.
- 35 Seitz WS, Hosenpud J, Schutz R. An orifice formula independent of mitral pressure gradient for the evaluation of prosthetic mitral valve obstruction. *Eur Heart J* 1984;5:932-40.
- 36 Sagar KB, Wann LS. Doppler mitral pressure half-time is not an independent predictor of mitral valve area [Abstract]. *J Am Coll Cardiol* 1986;7:61A.
- 37 Gonzales MA, Child JS, Krivokapich J. Quantification of mitral stenosis: a comparative study of two-dimensional and Doppler echocardiography and intracardiac hemodynamics [Abstract]. *J Am Coll Cardiol* 1986;7:61A.