

Relationship between Expression of Sex Steroid Receptors and Structure of the Seminal Vesicles after Neonatal Treatment of Rats with Potent or Weak Estrogens

Karin Williams, Jane S. Fisher, Katie J. Turner, Chris McKinnell, Philippa T.K. Saunders, and Richard M. Sharpe

MRC Human Reproductive Sciences Unit, Centre for Reproductive Biology, Edinburgh, Scotland

In this study we evaluated the effect of manipulating the estrogen and androgen environment of the neonatal male rat on subsequent immunorexpression of sex steroid receptors in the seminal vesicles (SVs) at age 18 days. The aim was to establish to what extent such changes were associated with and predictive of changes in SV structure/composition. Treatments were either diethylstilbestrol (DES; 10, 1, or 0.1 µg/injection), ethinyl estradiol (EE; 10 µg/injection), tamoxifen (2 mg/kg/day), flutamide (50 mg/kg), a gonadotropin-releasing hormone antagonist (GnRHa; 10 mg/kg), genistein (4 mg/kg/day), octylphenol (2 mg/injection), or bisphenol A (0.5 mg/injection). Compared with controls, treatment with DES (10 µg) induced loss of epithelial and stromal androgen receptor (AR) immunorexpression coincident with induction of stromal progesterone receptor (PR) immunorexpression and upregulation of stromal immunorexpression of estrogen receptor-α (ERα). These changes were associated with gross distortion (increase) of the normal stromal:epithelial tissue proportions in the SVs. DES (1 µg) and EE induced similar but less pronounced changes, and DES (0.1 µg) had no noticeable effect. Tamoxifen and flutamide induced PR and slightly upregulated ERα immunorexpression but had only a minor or no effect on AR expression and the stromal:epithelial ratio, though flutamide retarded normal development of the SVs. The latter was also evident in GnRHa-treated males, but otherwise this treatment had no effect on AR and PR immunorexpression. None of the foregoing treatments had any detectable effect on the immunorexpression of ERβ in stromal or epithelial cells. The major treatment-induced changes in immunorexpression of AR, PR, and ERα and lack of change in ERβ were confirmed by Western blots of SV protein extracts. None of the three weak (environmental) estrogens tested caused any detectable change in sex steroid receptor immunorexpression or SV tissue composition. We conclude that treatment-induced loss of AR is a prerequisite for altered stromal:epithelial proportions in the SVs and that such loss is always associated with induction of PR and upregulation of ERα; the latter two changes are insufficient on their own to bring about such a change. Nevertheless, induction of PR expression was always associated with altered SV development and is a potentially useful marker because it is not normally expressed in male reproductive tissues. **Key words:** androgen-estrogen balance, androgen receptor, epithelium, estrogen receptor-α, estrogen receptor-β, progesterone receptor, stroma. *Environ Health Perspect* 109:1227-1235 (2001). [Online 24 November 2001]

<http://ehpnet1.niehs.nih.gov/docs/2001/109p1227-1235williams/abstract.html>

Ever since the work of Jost (1,2), it has been recognized that hormones, particularly testicular androgens, play a vital role in the development of the male reproductive system. More recent work, using approaches such as the administration of antiandrogens (e.g., flutamide) or inhibitors of 5α-reductase (e.g., finasteride), has confirmed this role (3). Similarly, the widespread expression of androgen receptors (AR) in stromal and epithelial cells throughout the reproductive tract of the male during fetal and neonatal life (4,5) and the failure of these tissues to develop normally when inactivating mutations of the AR are present (6,7) also point to important effects of androgens on these target cells. However, in the last few years it has become apparent that estrogen receptors (ER), predominantly ERβ, are distributed as widely as are AR in male reproductive tissues during development (8-11), and coexpression of AR and ERβ and/or ERα in stromal and epithelial cells probably occurs throughout most of the reproductive tract (11-13)

Although knockout studies involving ERα and/or ERβ have failed so far to identify major changes in the developing reproductive tract (12), with the notable exception of the efferent ducts in male ERα knockout mice (14), studies in which rodents have been exposed to exogenous estrogens administered during pregnancy or to pups neonatally have shown major adverse effects on all parts of the developing reproductive tract (15,16). This includes effects on the testis (11,17), efferent ducts (18,19), epididymis and vas deferens (10,11), prostate (20,21), and seminal vesicles (9). Such findings have helped fuel concern about potentially similar adverse effects of environmental estrogens on the developing male.

The contrast between absence of major reproductive tract abnormalities in transgenic mice in which estrogen action is restricted and the widespread adverse changes that occur after administration of exogenous estrogens to normal rats and mice is puzzling. Our recent studies have suggested possible

explanations for this puzzle. First, we have shown that doses of estrogens that cause abnormalities of the testis, efferent ducts, epididymis, and vas deferens in rats when administered neonatally also induce widespread loss of expression of AR (11), thus restricting the ability of androgens to act on these tissues; similar changes have been reported in earlier studies of the developing prostate (22,23). Second, we have shown that neonatal estrogen treatment results in dose-dependent induction of progesterone receptor (PR) expression in stromal, but not epithelial, cells throughout much of the reproductive tract of the male (9). Estrogen induction of PR expression is recognized as one of the classic effects of estrogen action on the uterus (24), but in normal male rats PR expression in reproductive tract tissues is completely absent (9). Studies by others have also shown that estrogens can induce PR expression in male reproductive tissues (25-27) as well as expression of lactoferrin in the seminal vesicles (28-31)—lactoferrin also being a uterine protein that is inducible by estrogens. Estrogen induction of PR and lactoferrin in male reproductive tract tissues is enhanced by castration (25,28) (i.e., by the removal of androgens). This implies that the balance in action between androgens and estrogens may be a critical factor in determining the response of the developing reproductive tract to exogenous estrogens. We reached a similar conclusion in our own studies, but also suggested that induction of abnormalities occurred only when androgen action was impaired coincident with supranormal estrogen action (11). Taken together, these findings suggest that altered expression of AR (reduced) and/or PR (induced) may be defining features of estrogen induction of abnormalities of the developing male reproductive

Address correspondence to R. M. Sharpe, MRC Human Reproductive Sciences Unit, Centre for Reproductive Biology, 37 Chalmers Street, Edinburgh EH3 9ET, Scotland, UK. Telephone: +44-131-229-2575. Fax: +44-131-228-5571. E-mail: r.sharpe@hrs.mrc.ac.uk

We are grateful to R. Deghenghi and Europeptides for their generous gift of GnRH antagonist and to J. MacDonald for expert assistance.

This work was supported in part by the European Centre for the Ecotoxicology of Chemicals (ECE-TOC), by a Strategic Research Fund Award from AstraZeneca plc and by contract QLK4-1999-01422 from the European Union.

Received 5 February 2001; accepted 2 May 2001.

system. Other evidence suggests that altered expression of ERs, particularly increased expression of ER α , could also be important in this regard (10,32–34).

Although the findings outlined above are strongly suggestive, there are important data gaps and some inconsistencies. For example, it is unclear whether interference with androgen production or action alone during development (i.e., in the absence of estrogen treatment) induces changes in sex steroid receptor expression. It is also unresolved whether changes induced by estrogens are also evident at low doses and whether weak environmental estrogens might also induce comparable changes. To address these issues, we sought to identify which manipulations of the sex steroid environment in neonatal life in the rat were able to alter expression of AR, PR, and ERs in a target tissue of the developing male reproductive tract. For this purpose we chose the seminal vesicles because our preliminary findings and others in the literature (see above) had suggested that estrogen-induced changes in receptor expression were clearly demonstrable in this tissue.

Materials and Methods

Animals and treatments. Wistar rats were bred and housed in our animal facility under standardized conditions. On day 2 (day of birth = day 1), all-male litters of 8–14 pups were derived by cross-fostering, and one or other of the following treatments was initiated by subcutaneous injection.

a) We administered diethylstilbestrol (DES; Sigma, St. Louis, MO, USA) at a dose of either 10, 1, or 0.1 μ g in 20 μ L corn oil on days 2, 4, 6, 8, 10, and 12. We have shown previously that this dosing regime encompasses doses that do (10 μ g) or do not (0.1 μ g) induce reproductive tract abnormalities and changes in AR and PR expression (9,11,35).

b) We administered ethinyl estradiol (EE; Sigma) similarly to DES at a dose of 10 μ g per injection.

c) We administered the mixed estrogen agonist/antagonist tamoxifen (Sigma) at a dose of 2 mg/kg in 20 μ L corn oil on days 2–16. This dose was chosen based on previous studies in the literature (36).

d) We administered bisphenol A (BisA; Aldrich Chemicals Limited, Dorset UK) at a dose of 0.5 mg in 20 μ L corn oil on days 2–12. This was the highest dose that could be kept in solution for administration and is capable of inducing biologic effects on the developing male (35).

e) We administered 4-*tert*-octylphenol (Aldrich) at a dose of 2 mg in 20 μ L corn oil on days 2–12. This was the highest dose that could be kept in solution for administration and is capable of inducing biologic effects on the developing male (35).

f) We administered genistein (Sigma), an isoflavonoid phytoestrogen, at a dose of 4 mg/kg/day in 2 mL/kg vehicle, as described elsewhere (35). This dose was chosen based on reported values for total isoflavonoid intake by human infants fed on a 100% soy formula diet (37).

g) We administered a potent, long-acting GnRH antagonist (GnRHa; Antarelix, Europeptides, Argenteuil, France) at a dose of 10 mg/kg in 20 μ L 5% mannitol on postnatal days 2 and 5 only. We have shown that this treatment regime is sufficient to switch off pituitary gonadotropin secretion until beyond day 18 with resultant suppression of Leydig cell development and of endogenous testosterone levels (11,13,17). This suppression causes retardation of development of the testis similar to that observed in DES (10 μ g)-treated animals and helps distinguish whether DES-induced changes stem from this change rather than a specific effect of estrogen action.

h) We administered the AR antagonist flutamide (Sigma) at a dose of 50 mg/kg in 20 μ L corn oil on days 2, 4, 6, 8, 10, and 12. This dose was chosen because it interferes with masculinization of male pups when administered to pregnant rats (3).

i) We administered the appropriate vehicle for the appropriate period (e.g., 20 μ L corn oil on days 2, 4, 6, 8, 10, and 12 as a control). Because no discernible differences were apparent among the various control groups used for treatments, data from these animals were pooled for analysis.

Tissue recovery, fixation, and processing. Animals were killed on postnatal day 18 by inhalation of either flurothane or CO₂ followed by cervical dislocation. Day 18 was chosen for study because our previous studies have shown that at this age there are maximal changes in AR and PR expression after estrogen treatment (9–11). We collected tissue from groups of 11–15 animals from each of the treatment groups specified above, except for treatment *c*, where *n* = 3. The bladder–prostate–seminal vesicle complex was dissected out whole and was immersion fixed in Bouin's fixative for 5.5 hr at room temperature. At this point the seminal vesicles were dissected away from the bladder complex and transferred into 70% ethanol before being processed into paraffin blocks in an automated processor. In some instances, seminal vesicles were dissected free at the time of death and were frozen for protein extraction as described below.

Antibodies. For immunolocalization studies we used the following antisera: ER β was immunolocalized with a polyclonal antibody raised in sheep (S40) to a peptide specific for the hinge (D) domain of human ER β conjugated to keyhole limpet hemocyanin

(Affinity, Exeter, UK) according to standard methods (Diagnostic Services Scotland, Carlisle, UK) as previously described (9). Immunolocalization of ER α used monoclonal antibody NCL-ER-6F11 produced by NovoCastra (Newcastle upon Tyne, UK) (9,10). PR was immunolocalized using a polyclonal C-19 antibody produced by Santa Cruz as described previously (9). AR was immunolocalized using the polyclonal N-20 antibody from Santa Cruz (11). The specificity of the various antibodies has been demonstrated in our laboratory by using Western blots (see also below), and further details can be found in the references cited.

Immunohistochemistry. Sections were cut at 3–5 μ m and floated onto slides coated with 2% 3-aminopropyltriethoxy-silane (Sigma) and dried overnight at 50°C. Slides were dewaxed and rehydrated, and endogenous peroxidase was blocked using 3% (v/v) hydrogen peroxide in methanol. After washing in water, sections underwent antigen retrieval by pressure cooking at 1 bar/5 min in 0.01 M citrate buffer, pH 6 (PR, AR, and ER α) or in 0.01 M glycine 0.03% EDTA, pH 3.5 (ER β). After release of the pressure valve, the sections were allowed to stand for 20 min, washed twice (5 min each) in 0.05M Tris-buffered saline (TBS), pH 7.4, and blocked for 30 min with 20% normal rabbit serum (NRS) for ER α and ER β or with normal swine serum (NSS) containing 5% bovine serum albumin for AR and PR. The antiserum/preabsorbed antibody (see below) was then diluted in the appropriate normal serum (ER α 1:20 dilution NRS, ER β 1:1,000 dilution NRS, PR and AR 1:200 NSS) and 100–200 μ L was added to each slide before incubation at 4°C overnight in a humidity chamber. The slides were then washed in TBS (2 \times 5 min) before incubation for 30 min with a biotinylated second antibody—namely, rabbit antimouse (ER α) or swine antirabbit (AR, PR; all from Dako, High Wycombe, Buckinghamshire, UK) or rabbit antisheep serum (ER β ; Vector Labs, Burlingame, CA, USA), diluted 1:500 in 20% normal serum. After two washes in TBS (2 \times 5 min), avidin–biotin-conjugated horseradish peroxidase (Dako) was applied for 30 min. After two final washes in TBS, a solution of diaminobenzidine was applied (Dako). The slides were developed until the color reached the required intensity in control sections, and the reaction was then stopped by immersing the slides in distilled water. Slides were counterstained with hematoxylin before being dehydrated by immersion in a graded series of ethanol and then being cleared in xylene. A coverslip was fixed over the sections using Pertex mounting medium (Cell Path, Hemel Hempstead, UK).

To confirm the specificity of the various antibodies used for immunocytochemistry, the primary antibody was preabsorbed with $10 \times$ w/w peptide/recombinant protein to which the antibody was raised (PR, ER β , and ER α) or by omission of the primary antibody (AR). In each case, this abolished all immunostaining for each of the antibodies used in this study. Full details of these procedures can be found elsewhere (9–11,38).

Evaluation of immunorexpression and its semiquantitation. To ensure the reproducibility of findings, we repeated immunolocalization studies for PR, AR, ER β , and ER α on three to five separate occasions using sections from at least three animals in each of the treatment groups. Sections from animals in each of the treatment groups were run in parallel. We used a subjective scoring method (ranging from – to +++) to score the intensity of immunostaining for each of the receptors in stromal and epithelial cells of the seminal vesicles. For this evaluation, the scoring was made by reference to tissues from control and rats treated with 10 μ g DES. The latter group was chosen as a positive treatment control in which major changes in immunorexpression of AR, PR, and ER α were induced. To aid further in the semiquantitation, we included tissues from animals treated with lower doses of DES (1 or 0.1 μ g) to provide a reference dose–response curve. The average scores for intensity of immunorexpression are based on systematic analysis of a total of at least six

animals from two separate experiments, except for tamoxifen-treated animals; for these, the data are based on three animals from one experiment.

We examined and photographed immunostained sections using an Olympus Provis microscope (Olympus Optical, London, UK) fitted with a Kodak DCS330 camera (Eastman Kodak, Rochester, NY, USA). Captured images were stored on a Macintosh G4 computer (Apple Computer, Inc., Cupertino, CA, USA) and compiled using Photoshop 5.0 (Adobe Systems, Inc., Mountain View, CA, USA) before being printed using an Epson Stylus 750 color printer (Seiko Epson Corp., Nagano, Japan).

Protein extracts and Western analysis. Seminal vesicles (SV) from some of the animals described under treatments were dissected out immediately after death and frozen on dry ice. These tissues were stored at -70°C until required. Whole SVs were then ground to a powder under N_2 in a pestle and mortar and transferred into tubes cooled on dry ice. Approximately 200 mg of ground tissue was transferred onto ice and 200–400 μL cold buffer A [1 mM Hepes, pH 7.9; 10 mM KCl; 0.1 mM EDTA; 0.1 mM EGTA; 1 mM dithiothreitol; 1x protease complete (Roche, Lewes, East Sussex, UK)] was added and the tube vortexed. The tissue was incubated at 4°C for 15 min to allow the cellular membranes to swell before the addition of 25 μL 10% Nonidet NP-40 (Sigma) and vigorous vortexing of the tube. The tissue

homogenate was then microcentrifuged for 30 sec at 4°C before determination of protein concentration by spectrophotometry. The supernatant was then snap frozen in 100- and 400- μg aliquots that were discarded after a single thaw cycle.

Protein samples were analyzed on 4–20% gradient SDS-PAGE gels (Invitrogen, Groningen, the Netherlands) used according to the manufacturer's instructions. The gels were loaded with the denatured protein sample and were run in parallel with prestained molecular weight markers (Bio-Rad Laboratories, Hertfordshire, UK). The gels were then transferred onto polyvinylidene difluoride membranes (Immobilon-P; Millipore, Watford, UK) using a Novex miniblitter and following the manufacturer's instructions. The membranes were then blocked for 2–3 hr in 5% skimmed milk powder (Marvel) in TBST (TBS, 0.05% Tween-20; Sigma). The PR antibody was added at a dilution of 1:200, ER α antibody at 1:50, AR antibody at 1:200, and ER β antibody at 1:2,000 and incubated overnight at 4°C . After repeated washing (2×15 min then 4×5 min) in TBST, the relevant peroxidase-conjugated second antibody was added (1:4,000) in 5% skimmed milk/TBST, and incubation continued for 2 hr. The second antibodies used were donkey antirabbit (Amersham), donkey antimouse (Amersham), or rabbit antisheep (Diagnostic Services Scotland, Carlisle, UK). After repeated extensive washes (2×15 min then 4×5 min), specific signals were detected using the ECL detection system (Amersham) and hyperfilm (Kodak) following the manufacturers' instructions.

Preabsorption with $10 \times$ w/w peptide/recombinant protein to which the antibody was raised (PR, ER β , and ER α) abolished all reactivity on Western blots for each of the antibodies used in this study (9,10).

Results

Effect of neonatal treatments on gross morphology of the SVs. In DES (10 μg)-treated animals, the SVs were reduced in size and exhibited a massive increase in the relative proportions of stromal to epithelial tissue when compared with controls (Figure 1, Table 1); this was probably the result of undergrowth of the epithelium, which was very sparse. The noticeable reduction in branching of the SV epithelium when compared with controls (Figures 1–3, Table 1) was one manifestation of this change. Similar but less pronounced changes in SV morphology were also evident in animals treated with DES (1 μg ; Figures 1 and 2). Neonatal treatment with 10 μg EE caused changes in SV morphology that were intermediate between those induced by the 10- and 1- μg doses of

Table 1. Summary of gross morphologic changes to the seminal vesicles in the various treatment groups.

Neonatal treatment	Stromal:epithelial ratio	Epithelial branching
DES 10 μg	Increased +++	Reduced +++
DES 1 μg	Increased +	Reduced +
DES 0.1 μg	Normal	Normal
EE 10 μg	Increased +	Reduced +
Tamoxifen	Increased \pm	Reduced +
Bisphenol A	Normal	Normal
Octylphenol	Normal	Normal
Genistein	Normal	Normal
GnRH antagonist	Normal	Normal
Flutamide	Normal	Reduced +

The magnitude of any change is scored as + to +++ and is based on analysis of at least six animals per group (except for tamoxifen, where $n=3$).

Table 2. Summary of changes in the intensity of immunorexpression of sex steroid receptors in the seminal vesicles of rats from the various treatment groups on day 18.

Neonatal treatment	ER α		ER β		AR		PR	
	Stroma	Epithelium	Stroma	Epithelium	Stroma	Epithelium	Stroma	Epithelium
Control	+	–	+++	+++	+++	+++	–	–
DES 10 μg	+++	–	+++	+++	+	–	+++	–
EE	++	–	+++	+++	++	+	++	–
Tamoxifen	++	–	+++	+++	+++	+++	++	–
Bisphenol A	+	–	+++	+++	+++	+++	–	–
Octylphenol	+	–	+++	+++	+++	+++	–	–
Genistein	+	–	+++	+++	+++	+++	–	–
GnRH α	++/+	–	+++	+++	+++	+++	–	–
Flutamide	++	–	+++	+++	++	++	++	–

Results are based on the semiquantification of sections from at least six animals per group (except for tamoxifen, where $n=3$) and by comparison with sections from control and DES 10 μg -treated animals.

DES (not shown, but summarized in Table 1). Tamoxifen treatment induced patchy disturbance of stroma:epithelial proportions, and this treatment and flutamide appeared to cause minor reductions in epithelial branching (Figure 3, summarized in Table 1). None of the other treatments caused any detectable change in stromal:epithelial proportions or branching in the SVs (Table 1, Figure 1).

Immunorexpression of sex steroid receptors in SVs of control rats at day 18. In controls, ARs were immunorexpressed intensely in the nuclei of most epithelial cells and many stromal cells (Figure 2). In contrast, PR immunorexpression was absent from all cells, and immunorexpression of ER α was restricted to a small number of stromal cells (Figure 2). The cellular distribution of ER β immunorexpression in control rats was comparable to that of AR, and there was no consistent difference in the intensity of immunorexpression in epithelial and stromal cell nuclei (Table 2, Figure 3).

Effect of treatment with DES, EE, or GnRHa on sex steroid receptor immunorexpression in SVs at day 18. Neonatal treatment with DES produced major, dose-dependent changes in the immunorexpression of AR, PR, and ER α (Figure 2, Table 2) but no change in ER β (Table 2, Figure 3; not all data shown). AR immunorexpression in epithelial cells of the SVs was completely absent in DES (10 μ g)-treated animals and stromal expression was reduced markedly in intensity when compared with controls. In the same animals there was widespread induction of PR immunorexpression in stromal but not in epithelial cells and a marked increase in the intensity and/or number of cells immunorexpressing ER α in stromal tissue of the SVs. Neonatal administration of a 1- μ g dose of DES induced similar but less marked changes in each of these parameters, whereas administration of 0.1 μ g DES was without detectable effect when compared with controls (Figure 2). In contrast to the effect of administering 10 μ g DES, neonatal treatment with a GnRH antagonist (GnRHa)—which caused retardation of development of the testis, including Leydig cells, comparable to that evident in DES (10 μ g)-treated rats (11,13,39)—failed to alter AR or PR immunorexpression compared with controls, though a minor but consistent increase in stromal immunorexpression of ER α was evident (Figure 2, Table 2).

Effect of treatment with weak (environmental) estrogens, with tamoxifen, or with the AR antagonist flutamide on sex steroid receptor immunorexpression in SVs at day 18. Neonatal treatment with genistein, octylphenol, or bisphenol-A had no discernible effect on SV morphology or on sex

steroid receptor immunorexpression in SVs when compared with controls. None of the changes evident in DES-treated rats, such as relative increase in stromal tissue or induction of stromal PR immunorexpression and loss of epithelial AR immunorexpression, were evident in any of the rats treated with these weak estrogens at a high dose (Figures 1 and 3, Table 2). In contrast, tamoxifen treatment clearly induced PR immunorexpression in stromal cells of the SVs and caused a small increase in stromal ER α immunorexpression, comparable to changes induced by treatment with DES. However, in contrast to the DES treatment, tamoxifen had only minor effects on epithelial AR immunorexpression when compared to the major reduction that was evident in DES (10 and 1 μ g doses)-treated rats (Figures 2 and 3, Tables 2 and 3). Neonatal treatment with flutamide also had effects on sex steroid receptor immunorexpression in the SVs (Figure 3, Table 2). It induced stromal PR immunorexpression and slightly but consistently upregulated immunorexpression of ER α in stromal cells, changes consistent with those induced by the two higher doses of DES (Table 2). However, in contrast to DES treatment, flutamide administration caused only a minor reduction in epithelial AR immunorexpression (Figure 3, Table 2). Although it retarded development of the SVs to some extent (they were smaller with less epithelial branching than in controls), flutamide treatment did not detectably alter the relative proportions of stromal and

epithelial tissue in the way that DES treatment did (Figure 1, Table 3).

ER β was immunorexpressed in the nuclei of epithelial and many stromal cells in the SVs. None of the treatments administered, including all three doses of DES, caused any detectable change in the pattern or intensity of immunorexpression of ER β (Figure 3, Table 2).

Western analysis of sex steroid receptor expression in the SVs at day 18. We used Western analysis to confirm the specificity of the antibodies used for immunolocalization studies and to confirm some of the major changes in sex steroid receptor immunorexpression after some of the treatments.

There was no detectable PR band in protein extracts of SVs from control animals, whereas a band was clearly detectable in SVs from DES (10 μ g)- and flutamide-treated rats (Figure 4), both of which showed induction of stromal expression of PR by immunohistochemistry. The apparent M_r of the band detected in the latter two groups comigrated with the band detected in the uterine sample, used as a positive control. The molecular weight of the band detected corresponds to the 110-kDa PR-B form as reported by Estes (40).

There was a strong AR band detected in protein extracts of SVs from control and flutamide treated animals, with some indication of a reduction in signal present in the flutamide treatment group (Figure 4). There was no detectable band in the SV protein extract derived from DES treated rats. The

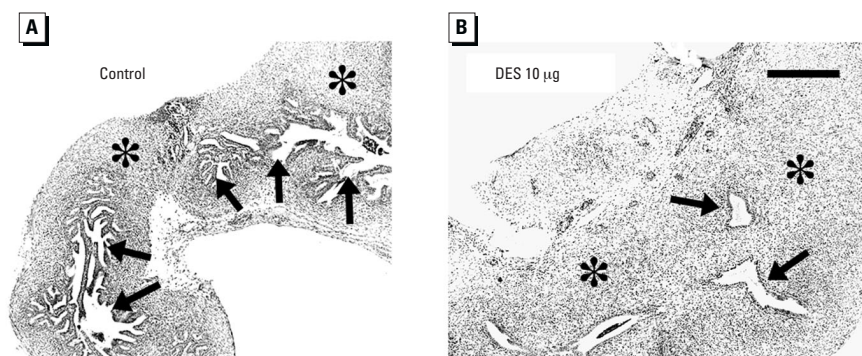

Figure 1. Effect of neonatal hormonal manipulations on the gross structure of the seminal vesicles at day 18 in the rat. Cross-sections show (A) the seminal vesicle of a control rat and (B) an animal treated neonatally with 10 μ g DES. DES treatment greatly reduced the amount of epithelial tissue (arrows) in relation to stromal tissue (asterisks). Reduction in epithelial tissue was also accompanied by a reduction in branching, and the effect of other treatments on this aspect of gross morphology can be judged from Figures 2 and 3. Scale bar = 500 μ m.

Table 3. Summary of the association between treatment-induced changes in receptor immunorexpression and the occurrence of major morphologic abnormalities in the seminal vesicles.

Treatment group	Morphologic abnormalities ^a	Receptor immunorexpression change		
		AR	PR	ER α
DES 10 μ g	+++	↓↓↓	↑↑↑	↑↑
Tamoxifen	+	↓	↑↑	↑
Flutamide	None ^b	↓	↑↑	↑

^aRelative increase in stromal tissue and a relative decrease in epithelial tissue. ^bNo change in stromal:epithelial proportions but there was retardation of general development.

size of the AR band was approximately 113 kDa, corresponding well with the predicted size of 110 kDa (41,42).

The ER α antibody did not recognize recombinant ER β but detected a band of approximately 75 kDa on Western blots when recombinant ER α was used (Figure 4). Increased expression of ER α in SV extracts from DES (10 μ g)- and EE (10 μ g)-treated animals was evident, confirming the increased stromal expression of this receptor evident by immunohistochemistry. However, extracts of SVs from flutamide-treated animals showed little apparent change from control values in expression of ER α protein, in contrast to the slightly increased immunoexpression of ER α that was evident in tissue sections (Figure 3).

The ER β antibody did not recognize recombinant ER α but did detect two bands corresponding to the long (59 kDa) and

short (53 kDa) forms of recombinant ER β . No change in expression of ER β was evident in SV extracts from any of the treatment groups tested (Figure 4).

Discussion

The present findings confirm and extend our earlier results showing that neonatal estrogen treatment is able to induce major changes in the pattern and intensity of sex steroid receptor expression in a target tissue of the male reproductive system, the SVs. Loss of immunoexpression of AR, especially in epithelial cells of the SVs, was induced by neonatal estrogen treatment coincident with upregulation of ER α (but not ER β) immunoexpression and the induction of PR immunoexpression in stromal cells. Induction of these changes depended on the dose of DES administered and could be mimicked

completely by a synthetic estrogen, EE, and partly by the mixed estrogen agonist/antagonist tamoxifen. Induction of morphologic changes to the SVs, notably relative overgrowth of stromal tissue and undergrowth of epithelial tissue when compared with controls, also coincided with the alterations in immunoexpression of the sex steroid receptors in the DES/EE treatment groups. A novel finding was that neonatal administration of the AR antagonist flutamide was also able to induce some of the changes in receptor expression induced by DES and EE, notably induction of stromal PR expression and a small increase in stromal ER α expression. This was unexpected because these changes coincide with induction of gross morphologic abnormalities in DES-treated rats, whereas neonatal flutamide administration is unable to induce these changes (9,11), as

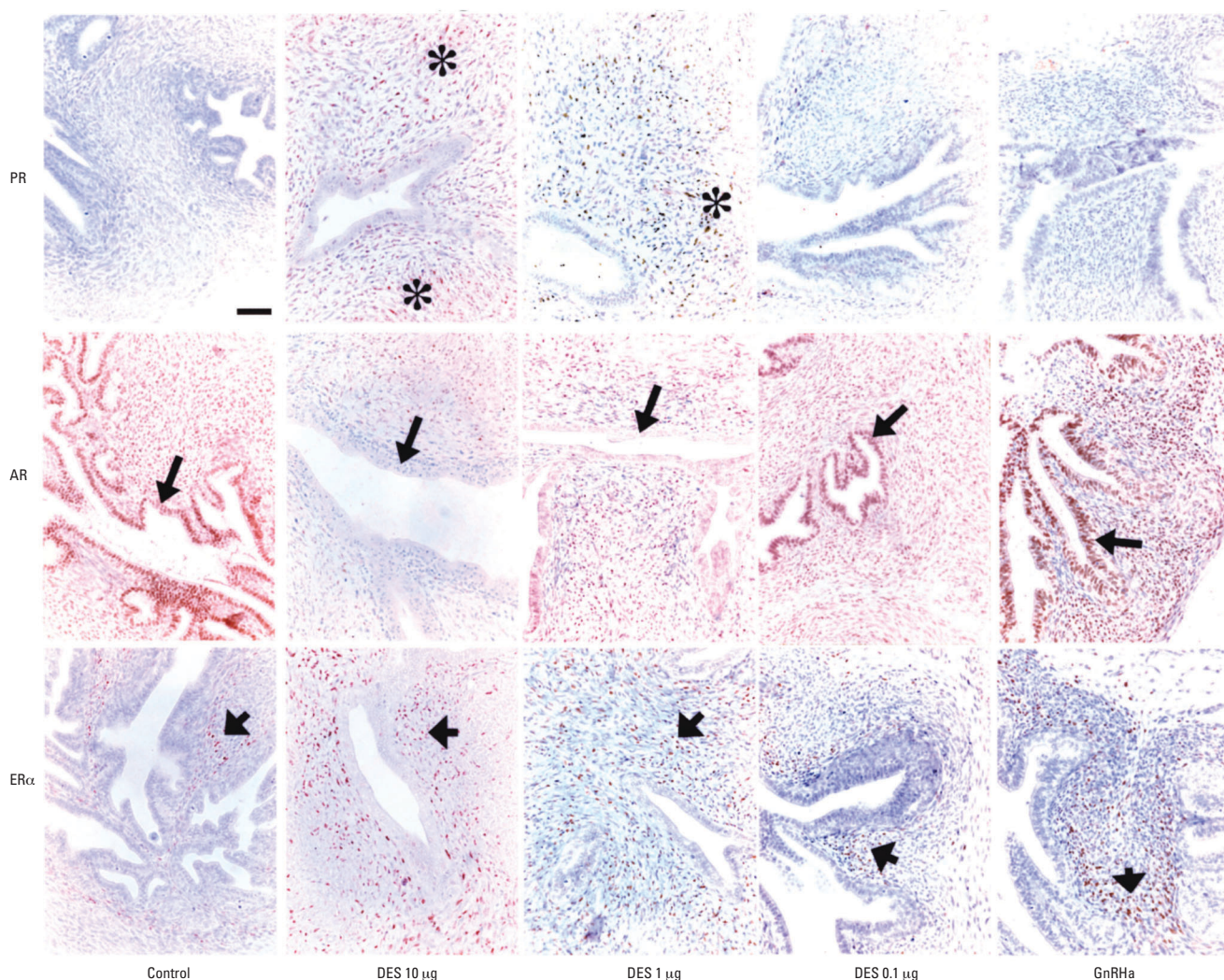

Figure 2. Effect of neonatal treatment with various doses of DES or with GnRHa on immunoexpression (brown staining) of PR, AR, and ER α in the SVs on day 18. Note the complete absence of PR immunoexpression in control SV but its dose-dependent induction in stromal tissue (asterisks) by DES. This induction correlates with loss of epithelial AR immunoexpression (long arrows) and reduction in stromal cell expression of AR when compared with control. Some increase in stromal cell immunoexpression of ER α (short arrows) is also evident in association with induction of PR in DES-treated animals. Note also the dose-dependent inhibition of epithelial branching in SVs from DES-treated animals. SVs from GnRHa-treated rats were indistinguishable from control. Scale bar = 100 μ m.

exemplified by its failure to disrupt the stromal:epithelial proportions of the SVs in the present study in the way that DES did. These findings therefore support our suggestion (11,13) that some, and possibly all, of the detrimental effects of DES administration on the developing male reproductive tract require disruption of the normal androgen:estrogen balance, such that androgen action is lowered and estrogen action is raised at the same time. In this regard, the present findings showing no effect of neonatal administration of genistein, bisphenol A, or octylphenol at high doses on sex steroid receptor immunorepression and SV morphology adds to the evidence that only potent estrogens at high doses induce gross abnormalities of the developing male reproductive tract. Induction of changes in the pattern of sex steroid receptors in the developing reproductive system of the male is probably therefore an intrinsic aspect of the mechanisms leading to morphologic abnormalities in neonatally estrogen-treated rats and is perhaps predictive of such changes.

It is well established that perinatal estrogen treatment of rats and mice can induce lifelong changes to the prostate that involve relative overgrowth of stromal tissue and relative undergrowth of epithelial tissue (9,20,43–46). Similar changes have also been

described for the SVs (46), as confirmed in the present studies, and for the epididymis and vas deferens (10,11). The mechanisms responsible for these changes have not been defined, though studies of the prostate (23) and epididymis/vas deferens (10,11) have shown that the changes coincide with loss of expression of the AR. At face value these studies could therefore be interpreted as providing evidence that the morphologic changes induced by perinatal estrogen treatment are simply a consequence of interference with androgen action, an interpretation that fits logically with the key role of androgens in development of the male reproductive system. However, in studies in which we have blocked androgen production (neonatal treatment with a GnRH antagonist) or action (flutamide) in neonatal rats, we have been unable to induce macroscopic changes to the stromal:epithelial tissue ratio in either the epididymis/vas deferens (11) or SVs (present study), although both treatments retarded development of the tissues in question (i.e., they were smaller), confirming interference with androgen production/action. Our recent finding that neonatal estrogen treatment was also able to induce stromal cell expression of PR in the epididymis, seminal vesicles, and parts of the prostate (9) raised the possibility

that this change might play a role, because its induction was also associated with gross changes in the stromal:epithelial ratio. Earlier findings have shown induction of ERs in endometrial (47) and epididymal and seminal vesicle tissue (48) as a consequence of neonatal estrogen treatment, and our findings suggest that changes in the tissue-specific pattern of expression of ER α may be important in the development of the epididymis and vas deferens (10) and similar findings exist for the prostate (49). Given these various findings, we surmise that loss of AR expression in combination with induction of PR, and/or with induction of ERs, might be causally linked in triggering changes to the stromal:epithelial ratio. We therefore tested this hypothesis by evaluating expression of each of these receptors in the SVs of rats treated neonatally with potent or weak estrogens, tamoxifen, flutamide, or a GnRH antagonist and relating these to whether or not macroscopic changes to the stromal:epithelial ratio were induced.

Because differences within the SVs in stromal and epithelial expression of AR, PR, and ER α (but not ER β) were considered likely, our method of choice for these studies was immunocytochemistry, using antibodies for which the specificity had been previously established (see “Methods”). Specificity was

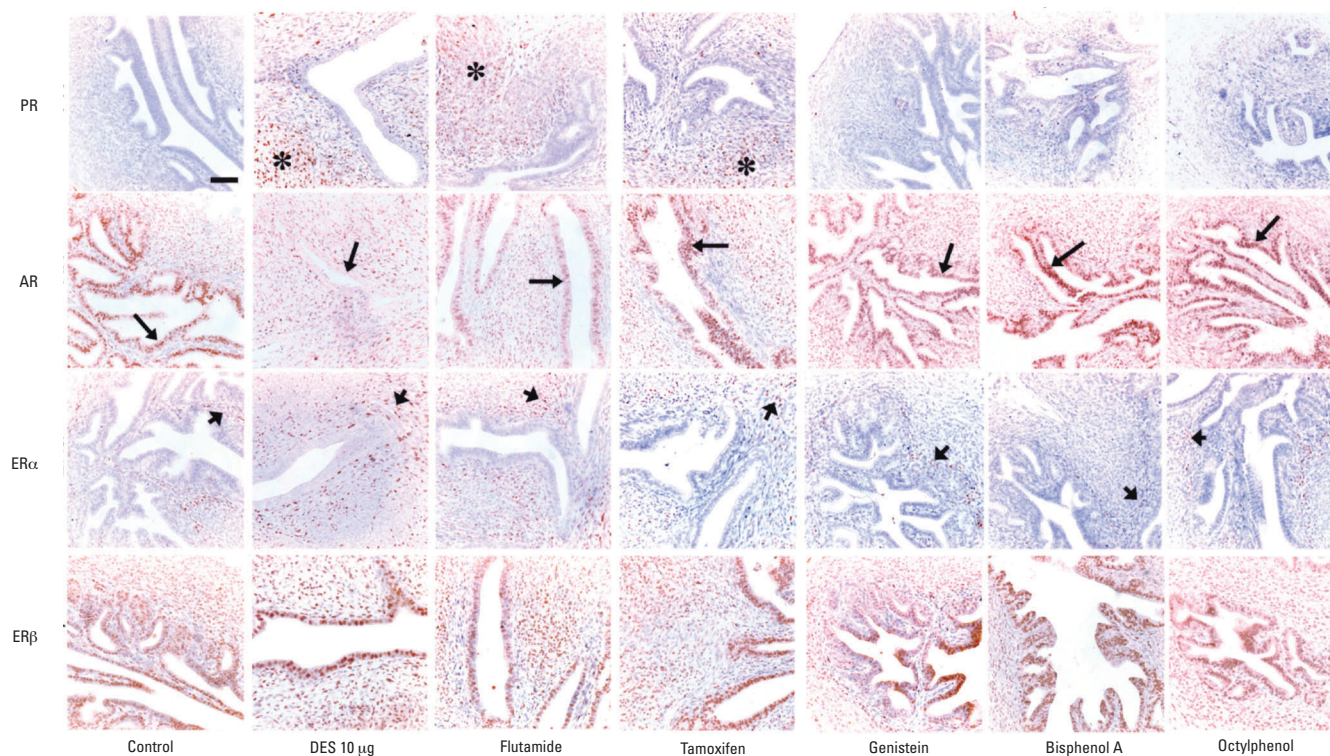

Figure 3. Comparative effects of neonatal treatment with various hormonally active compounds on immunorepression (brown staining) of PR, AR, ER α and ER β in the SVs on day 18. Sections of SV from control and DES (10 μ g)-treated rats are shown for comparison. Flutamide and tamoxifen, as well as DES, induced stromal immunorepression of PR (asterisks) and small increases in stromal cell immunorepression of ER α (small arrows), and there was evidence of reduced epithelial branching in these two groups. However, only DES induced complete loss of epithelial AR immunorepression (long arrows), although in flutamide-treated animals there was evidence of reduced intensity of epithelial AR expression. Neonatal treatment with genistein, bisphenol A, or octylphenol had no discernible effect on any of the above aspects. Immunorepression of ER β was unaffected by any of the treatments. Scale bar = 100 μ m.

also confirmed in the present studies, and some of the major treatment-induced changes in receptor immunorexpression on sections were confirmed by Western analysis using the same antibodies. The results obtained confirm our earlier studies (9) by showing that neonatal DES treatment dose-dependently induced immunorexpression of PR in stromal tissue of the SVs and demonstrated for the first time that this was associated with loss of AR immunorexpression, especially from epithelial cells, and increased immunorexpression of ER α in stromal cells; these changes were coincident with gross distortion of the stromal:epithelial tissue ratio at the highest DES dose. Similar changes were induced by EE. We therefore tested the effects of tamoxifen treatment because this compound displays a range of effects from complete antagonism to pure estrogen agonism, depending on the concentration, sex of the animal, target organ, and period of use (50). Neonatal treatment of male mice with tamoxifen induces various abnormalities to the reproductive tract (36,51), and its administration to adult male rats reduced the weight of the SV, ventral prostate, and epididymides (52,53). Although tamoxifen

treatment was able to induce immunorexpression of PR and to slightly upregulate immunorexpression of ER α in stromal tissue of the SVs in the present studies, it had only minor effects on epithelial immunorexpression of AR and on the stromal:epithelial tissue ratio. The effect of flutamide was tested as it is a pure antiandrogen (54) that acts by displacing androgen from and binding to the AR (55). Similar to tamoxifen, neonatal treatment with flutamide also induced immunorexpression of PR and induced minor upregulation of the immunorexpression of ER α in stromal tissue but had only minor effects on epithelial immunorexpression of AR and failed to grossly alter the stromal:epithelial tissue ratio. It is emphasized, however, that the SVs from flutamide-treated rats were noticeably smaller than in controls and there was somewhat less epithelial branching.

On the basis of the comparative effects of neonatal treatment with DES, tamoxifen, or flutamide, we conclude that induction of PR expression and upregulation of ER α expression in stromal tissue of the SVs are not sufficient on their own to cause gross abnormalities of SV tissue composition. For the latter to occur, loss of expression of AR,

especially in epithelial cells, must also occur. Conversely, treatment-induced loss of AR expression in the reproductive tract of the developing male is associated with induction of stromal PR expression and, at least in some tissues, with altered stromal cell expression of ER α . The one notable exception to the latter generalization is the testis, in which loss of AR expression (11) is not accompanied by PR induction (9) and is not associated consistently with increased expression of ER α (11). The present findings also add to our other results (9–11) in demonstrating that expression of ER β remains unaffected by the different treatments and their associated effects on tissue structure and receptor expression. Although our findings suggest that there could be several pathways via which estrogen treatment induces SV and other reproductive tract abnormalities, loss of AR expression is clearly the dominant factor. How this loss is induced and whether it involves solely ER-mediated or other pathways (e.g., interaction with the AR in some way) remains unknown, and the present findings do not clarify this position.

In our previous studies showing induction of PR expression in male reproductive tissues as a result of neonatal DES treatment, we suggested that this finding might be considered loosely as feminization of the tissues in question, because PR is not normally expressed in the male reproductive system, whereas it is expressed normally in the uterus. However, the present studies show that, in the SVs at least, PR expression can also be induced by treatment with an antiandrogen, and other findings have shown that either castration (25) or estrogen treatment in adulthood (25,26) can also induce PR expression in the prostate. These various findings are perhaps best reconciled by concluding that disturbance of the androgen:estrogen balance in the male, either by raising estrogen action or by lowering androgen action, is sufficient in some male reproductive tissues (SVs, prostate) to induce PR expression. In this regard there is similar evidence from the female to suggest dual, and opposing, roles of estrogens and androgens in the induction of uterine PR expression (56). However, it is notable in the present studies that, whereas flutamide induced PR expression in the SVs, treatment with a GnRH antagonist, which is an effective antiandrogen because of its suppression of androgen production, failed to have any effect. This difference implies that interaction of flutamide with the AR is necessary for PR induction, at least in the developing SVs. It remains unclear why there should be an apparently inherent ability for induction of PR expression in the male reproductive system when it is not normally expressed there. Whether this

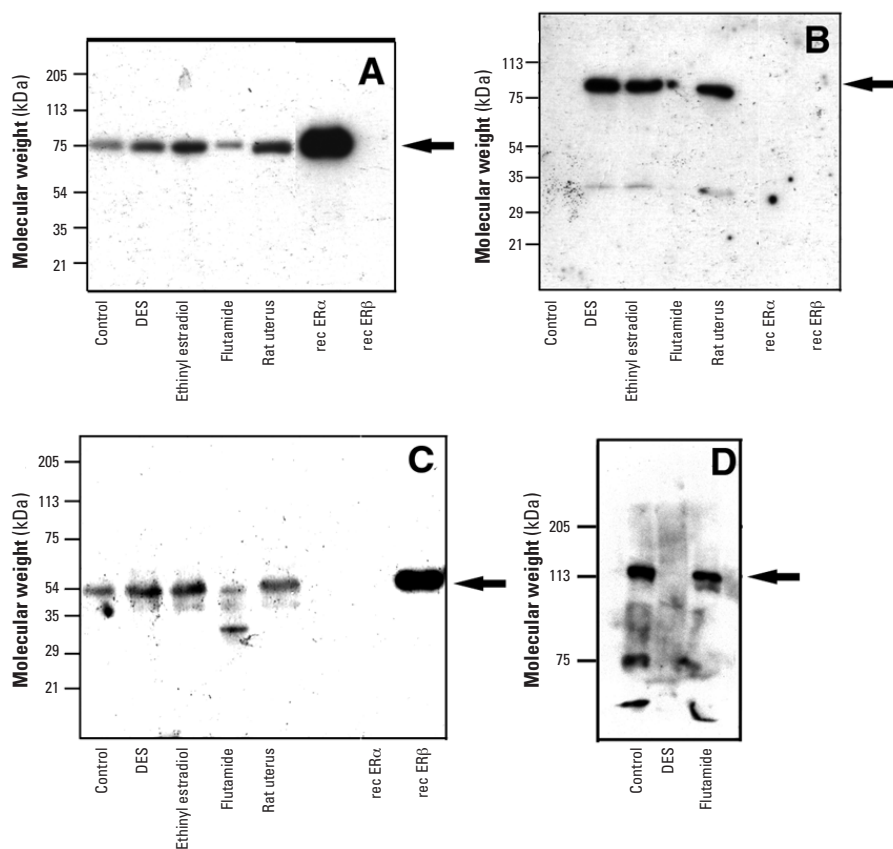

Figure 4. Western blot analysis of (A) ER α , (B) PR, (C) ER β , and (D) AR expression in the SVs on day 18 from selected treatment groups. rec, recombinant. Various positive controls were included, such as recombinant ER α and ER β or extracts of rat uterus. Arrows show the expected size of the relevant full-length receptor protein. The lower molecular weight bands on the AR blot are breakdown products that probably result from the freeze-thawing that takes place during protein extraction (11).

can be interpreted as evidence for lifelong plasticity of the reproductive system is a moot point.

In contrast to the effects of DES, tamoxifen, and flutamide, none of the weak environmental estrogens tested in the present studies (genistein, octylphenol, bisphenol A) was able to affect any of the end points studied, despite the administration of extremely high doses. Based on their weak estrogenicity, this result was perhaps predictable when compared with the dose–response relationship for DES. However, because only a single high dose of each compound was evaluated, we cannot rule out the possibility that lower doses might, paradoxically, be able to induce effects that are then lost at higher doses (57). Nevertheless, a logical conclusion from the present studies is that only agents that can grossly suppress AR expression at the same time as increasing or inducing expression of ER α and PR are likely to induce gross developmental abnormalities of the male reproductive system. This conclusion is supported by previous findings (11). In this regard, induction of PR expression is certainly a useful guide because its induction was always associated with a change in SV development or gross structure. Moreover, the fact that PR expression is nondetectable in the normal male reproductive system (9) means that there is a very clear baseline against which to evaluate any treatment-induced change.

REFERENCES AND NOTES

- Jost A. Recherche sur la différenciation de l'embryo de lapin. III. Rôle des gonades fœtales dans la différenciation sexuelle somatique. *Arch Anat Microsc Morphol Exp* 36:272–315 (1947).
- Jost A. Hormonal factors in the sex differentiation of the mammalian foetus. *Philos Trans Roy Soc Lond Series B* 259:119–130 (1970).
- Imperato-McGinley J, Sanchez RS, Spencer JR, Yee B, Vaughan ED. Comparison of the effects of the 5 α -reductase inhibitor finasteride and the antiandrogen flutamide on prostate and genital differentiation: dose-response studies. *Endocrinology* 131:1149–1156 (1992).
- Cooke P, Young P, Cunha G. Androgen receptor expression in developing male reproductive organs. *Endocrinology* 128:2867–2873 (1991).
- Bentvelsen FM, Brinkmann AO, van der Schoot P, van der Liden JE, van der Kwast TH, Boersma WJ, Schroder FH, Nijman JM. Developmental pattern and regulation by androgens of androgen receptor expression in the urogenital tract of the rat. *Mol Cell Endocrinol* 113:245–253 (1995).
- Hjort O, Sinnecker GH, Holterhus PM, Nitsche EM, Kruse K. The clinical and molecular spectrum of androgen insensitivity syndromes. *Am J Med Genet* 63:218–222 (1996).
- Brown TR. Human androgen insensitivity syndrome. *J Androl* 16:299–303 (1995).
- Saunders PTK, Maguire SM, Gaughan J, Millar MR. Expression of estrogen receptor beta (ER beta) in multiple rat tissues. *J Endocrinol* 154: R13–R16 (1997).
- Williams K, Saunders PTK, Atanassova N, Fisher JS, Turner KJ, Millar MR, McKinnell C, Sharpe RM. Induction of progesterone receptor immunoreactivity throughout the male reproductive tract after neonatal estrogen treatment of rats. *Mol Cell Endocrinol* 164: 117–131 (2000).
- Atanassova N, McKinnell C, Williams K, Turner KJ, Fisher JS, Saunders PTK, Millar MR, Sharpe RM. Age, cell and region-specific immunoreactivity of ER α (but not ER β) during postnatal development of the epididymis and vas deferens of the rat and disruption of this pattern by neonatal treatment with diethylstilbestrol. *Endocrinology* 142:874–886 (2001).
- McKinnell C, Atanassova N, Williams K, Fisher JS, Walker M, Turner KJ, Saunders PTK, Sharpe RM. Suppression of androgen action and the induction of gross abnormalities of the reproductive tract in male rats treated neonatally with diethylstilbestrol. *J Androl* 22:323–338 (2001).
- Sharpe RM. The roles of oestrogen in the male. *Trends Endocrinol Metab* 9:371–377 (1998).
- Williams K, McKinnell C, Saunders PTK, Walker M, Fisher JS, Turner KJ, Atanassova N, Sharpe RM. Neonatal exposure to potent and environmental oestrogens and abnormalities of the male reproductive system in the rat: evidence for importance of the androgen:oestrogen balance and assessment of the relevance to man. *Hum Reprod Update* 7:236–247 (2001).
- Hess RA, Bunick D, Lee K-H, Enmark E, Haggblad J, Nilsson S, Gustafsson J-A. A role for estrogens in the male reproductive system. *Nature* 390:509–512 (1997).
- Newbold RR, McLachlan JA. Diethylstilbestrol-associated defects in murine genital tract development. In: *Estrogens in the Environment II* (McLachlan JA, ed). New York:Elsevier, 1985:288–318.
- Arai Y, Mori T, Suzuki Y, Bern HA. Long-term effects of perinatal exposure to sex steroids and diethylstilbestrol on the reproductive system of male mammals. *Int Rev Cytol* 84:235–268 (1983).
- Atanassova N, McKinnell C, Walker M, Turner KJ, Fisher JS, Morley M, Millar MR, Groome NP, Sharpe RM. Permanent effects of neonatal estrogen exposure in rats on reproductive hormone levels, Sertoli cell number, and the efficiency of spermatogenesis in adulthood. *Endocrinology* 140:5364–5373 (1999).
- Acetiero J, Lanero M, Parrado R, Pena E, Lopez-Beltran A. Neonatal exposure of male rats to estradiol benzoate causes rete testis dilatation and backflow impairment of spermatogenesis. *Anat Rec* 252:17–33 (1998).
- Fisher JS, Turner KJ, Fraser HM, Saunders PTK, Brown D, Sharpe RM. Immunoreactivity of Aquaporin-1 in the efferent ducts of the rat and marmoset monkey during development, its modulation by estrogens, and its possible role in fluid resorption. *Endocrinology* 139:3935–3945 (1998).
- Pykkänen L, Santti R, Newbold RR, McLachlan JA. Regional differences in the prostate of the neonatally estrogenized mouse. *Prostate* 18:117–129 (1991).
- Pykkänen L, Makela S, Valve E, Harkonen P, Toikkanen S, Santti R. Prostatic dysplasia associated with increased expression of c-myc in neonatally estrogenized mice. *J Urol* 149:1593–1601 (1993).
- Prins GS, Birch L. Neonatal estrogen exposure up-regulates estrogen receptor expression in the developing and adult rat prostate lobes. *Endocrinology* 138:1801–1809 (1997).
- Prins GS, Birch L. The developmental pattern of androgen receptor expression in rat prostate lobes is altered after neonatal exposure to estrogen. *Endocrinology* 136:1303–1314 (1995).
- de Ziegler D, Fanchin R, de Moustier B, Bulletti C. The hormonal control of endometrial receptivity: estrogen (E $_2$) and progesterone. *J Reprod Immunol* 39:149–166 (1998).
- West NB, Chang CS, Liao SS, Brenner RM. Localization and regulation of estrogen, progesterone and androgen receptors in the seminal vesicle of the rhesus monkey. *J Steroid Biochem Mol Biol* 37:11–21 (1990).
- Brenner RM, West NB, McClellan MC. Oestrogen and progesterone receptors in the reproductive tract of male and female primates. *Biol Reprod* 42:11–19 (1990).
- Lau K, Leav I, Ho S. Rat estrogen receptor- α and - β , and progesterone receptor mRNA expression in various prostatic lobes and microdissected normal and dysplastic epithelial tissues of the Noble rat. *Endocrinology* 139:424–427 (1998).
- Limanowski A, Miskowiak B, Otulakowski B. Effect of estrogenization in the first day of life on the reproductive system in male rats. *Histol Histopathol* 9:59–63 (1994).
- Beckman WC Jr, Newbold RR, Teng CT, McLachlan JA. Molecular feminization of mouse seminal vesicle by prenatal exposure to diethylstilbestrol: altered expression of mRNA. *J Urol* 151:1370–1378 (1994).
- Newbold RR, Pentecost BT, Yamashita S, Lum K, Miller JV, Nelson P, Blair J, Kong H, Teng CT, McLachlan JA. Female gene expression in the seminal vesicle of mice after prenatal exposure to diethylstilbestrol. *Endocrinology* 124:2568–2576 (1989).
- Pentecost BT, Newbold RR, Teng CT, McLachlan JA. Prenatal exposure of male mice to diethylstilbestrol alter the expression of the lactotransferrin gene in seminal vesicles. *Mol Endocrinol* 2:1243–1248 (1988).
- Yuasa H, Ono Y, Ohna C, Shimuz N, Yamanka H, Uchida T, Mizuma H, Aoki K, Suzuki K. The estrogen-induced changes of estrogen receptor in seminal vesicle of the immature castrated rat. *Acta Urol Jpn* 42:33–37 (1996).
- Yuasa H, Fukubori Y, Ono Y, Tomita N, Suzuki K, Yamanaka H. Immunohistochemical characteristics of estrogen receptor alpha positive cells in glandular epithelium of the rat seminal vesicle. *Tohoku J Exp Med* 187:25–35 (1999).
- Couse JF, Dixon D, Yates M, Moore A, Lindzey J, Korach KS. Estrogen receptor- α knockout mice exhibit resistance to the acute and long-term effects of neonatal diethylstilbestrol (DES) exposure in the female reproductive tract [Abstract]. In: *Programme & Abstracts of 11th International Congress of Andrology*, Sydney, Australia. (2000).
- Atanassova N, McKinnell C, Turner KJ, Walker M, Fisher JS, Morley M, Millar MR, Groome NP, Sharpe RM. Comparative effects of neonatal exposure of male rats to potent and weak (environmental) estrogens on spermatogenesis at puberty and the relationship to adult testis size and fertility: evidence for stimulatory effects of low estrogen levels. *Endocrinology* 141:3898–3907 (2000).
- Iguchi T, Hirokawa M. Changes in male genital organs of mice exposed neonatally to tamoxifen. *Proc Jpn Acad Series B* 62:157–160 (1986).
- Setchell KDR, Zimmer-Nechemias L, Cai J, Heubi JE. Exposure of infants to phytoestrogens from soy-based infant formula. *Lancet* 350:23–27 (1997).
- Saunders PTK, Millar MR, Williams K, Macpherson S, Harkiss D, Anderson RA, Orr B, Groome NP, Scobie G, Fraser HM. Differential expression of estrogen receptor- α and - β and androgen receptor in the ovaries of marmosets and humans. *Biol Reprod* 63:1098–1105 (2000).
- Sharpe RM, Atanassova N, McKinnell C, Parte P, Turner KJ, Fisher JS, Kerr JB, Groome NP, Macpherson S, Millar MR, Saunders PTK. Abnormalities in functional development of the Sertoli cells in rats treated neonatally with diethylstilbestrol: a possible role for estrogens in Sertoli cell development. *Biol Reprod* 59:1084–1094 (1998).
- Estes PA, Suba EJ, Lawler-Heavner J, Elashry-Stowers D, Wei LL, Toft DO, Sullivan WP, Horwitz KB, Edwards DP. Immunologic analysis of human breast cancer progesterone receptors. 1. Immunofluorescence purification of transformed receptors and production of monoclonal antibodies. *Biochemistry* 26:6250–6262 (1987).
- Bentvelsen FM, McPhaul MJ, Wilson JD, George FW. The androgen receptor of the urogenital tract of the fetal rat is regulated by androgen. *Mol Cell Endocrinol* 105:21–26 (1994).
- Blok LJ, Bartlett JMS, Bolt-de Vries J, Themmen AP, Brinkmann AO, Weinbauer GF, Nieschlag E, Grootegoed JA. Effect of testosterone deprivation on expression of the androgen receptor in rat prostate, epididymis and testis. *Int J Androl* 15:182–198 (1992).
- Jarred RA, Cancilla B, Prins GS, Thayer KS, Cunha GS, Risbridger GP. Evidence that estrogens directly alter androgen-regulated prostate development. *Endocrinology* 141:3471–3477 (2000).
- Singh J, Handelsman DJ. Morphometric studies of neonatal estrogen imprinting in the mature mouse prostate. *J Endocrinol* 162:39–48 (1999).
- Gaytan F, Bellod C, Aguilar R, Lucena MC. Morphometric analysis of the rat ventral prostate and seminal vesicles during prepubertal development: effects of neonatal treatment with estrogen. *Biol Reprod* 35:219–225 (1986).
- Turner T, Edery M, Mills KT, Bern HA. Influence of neonatal diethylstilbestrol treatment on androgen and estrogen receptor levels in the mouse anterior prostate, ventral prostate and seminal vesicle. *J Steroid Biochem* 32:559–564 (1989).
- Sato T, Ohta Y, Okamura H, Hayashi S, Iguchi T. Estrogen receptor (ER) and its messenger ribonucleic acid expression in the genital tract of female mice exposed neonatally to tamoxifen and diethylstilbestrol. *Anat Rec* 244:374–385 (1996).
- Sato T, Chiba A, Hayashi S, Okamura H, Ohta Y, Takasugi N, Iguchi T. Induction of estrogen receptor and cell division in genital tracts of male mice by neonatal exposure to diethylstilbestrol. *Reprod Toxicol* 8:145–153 (1994).

49. Risbridger GP, Wang H, Young P, Kurita T, Wong YZ, Lubahn D, Gustafsson J-A, Cunha GS. Evidence that epithelial and mesenchymal estrogen receptor- α mediates effects of estrogen on prostatic epithelium. *Dev Biol* 229:432–442 (2001).
50. MacGregor J, Jordan V. Basic guide to the mechanisms of antiestrogen action. *Pharmacol Rev* 50:151–196 (1998).
51. Nakai M, Uchida K, Teuscher C. The development of male reproductive organ abnormalities after neonatal exposure to tamoxifen is genetically determined. *J Androl* 20:626–634 (1999).
52. Gill-Sharma MK, Gopalkrishnan K, Balasinar N, Parte P, Jayaramen S, Juneja HS. Effects of tamoxifen on the fertility of male rats. *J Reprod Fertil* 99:395–402 (1993).
53. Parte PP, Balasinar N, Gill-Sharma MK, Juneja HS. Effect of 5 α -dihydrotestosterone implants on the fertility of male rats treated with tamoxifen. *J Androl* 21:525–533 (2000).
54. Poyet P, Labrie F. Comparison of the antiandrogenic/androgenic activities of flutamide, cyproterone acetate and megestrol acetate. *Mol Cell Endocrinol* 42:283–288 (1985).
55. Simard J, Luthy I, Guay J, Belanger A, Labrie F. Characteristics of interaction of the antiandrogen flutamide with the androgen receptor in various target tissues. *Mol Cell Endocrinol* 44:261–270 (1986).
56. Schmidt W, Katzenellenbogen B. Androgen-uterine interactions: an assessment of androgen interaction with the testosterone- and estrogen-receptor systems and stimulation of uterine growth and progesterone-receptor synthesis. *Mol Cell Endocrinol* 15:91–108 (1979).
57. vom Saal FS, Cooke PS, Buchanana DL, Palanza P, Thayer KA, Nagel SC, Parmigiani S, Weshons WV. A physiologically based approach to the study of bisphenol A and other estrogenic chemicals on the size of reproductive organs, daily sperm production and behavior. *Toxicol Ind Health* 14:239–260 (1998).