

Skeletal Scintigraphy

I. ROSS McDOUGALL, MB, ChB, PhD, FRCP(G), *Stanford, California*

Skeletal scintigraphy, using phosphates or diphosphonates labeled with technetium 99m, is a sensitive method of detecting bone abnormalities. The most important and most frequent role of bone scanning is evaluating the skeletal areas in patients who have a primary cancer, especially a malignant condition that has a tendency to spread to bone areas. The bone scan is superior to bone radiographs in diagnosing these abnormalities; 15 percent to 25 percent of patients with breast, prostate or lung cancer, who have normal roentgenograms, also have abnormal scintigrams due to metastases. The majority of bone metastases appear as hot spots on the scan and are easily recognized. The incidence of abnormal bone scans in patients with early stages (I and II) of breast cancer varies from 6 percent to 26 percent, but almost invariably those patients with scan abnormalities have a poor prognosis and should be considered for additional therapies. Progression or regression of bony lesions can be defined through scanning, and abnormal areas can be identified for biopsy. The incidence of metastases in solitary scan lesions in patients with known primary tumors varies from 20 percent to 64 percent. Bone scintigraphy shows positive uptake in 95 percent of cases with acute osteomyelitis. Stress fractures and trauma suspected in battered babies can be diagnosed by scanning before there is radiological evidence. The procedure is free from acute or long-term side effects and, except in cases of very young patients, sedation is seldom necessary.

Although the test is sensitive, it is not specific and therefore it is difficult to overemphasize the importance of clinical, radiographic, biochemical and scanning correlation in each patient.

SKELETAL SCINTIGRAPHY, bone scanning, is one of the most important tests in nuclear medicine. There are two main reasons for this: first, the availability of a variety of bone-seeking phosphate and diphosphonate compounds which can be conveniently and efficiently labeled with technetium 99m; and second, the development of de-

tecting devices which are capable of producing high resolution, whole body images. The benefits of the agents labeled with ^{99m}Tc are that they produce a low radiation dose in patients, their half-lives are convenient for producing images two to four hours after their administration, and the monoenergetic gamma ray (140 keV) is ideal for current imaging devices. Whole body images allow all bones to be evaluated, a task diagnostic radiologists do not undertake with equanimity. Some centers have instruments capable of producing

From the Division of Nuclear Medicine, Stanford University Medical Center, Stanford, California.

Reprint requests to: I. Ross McDougall, MB, ChB, PhD, Division of Nuclear Medicine, Stanford University Medical Center, Stanford, CA 94305.

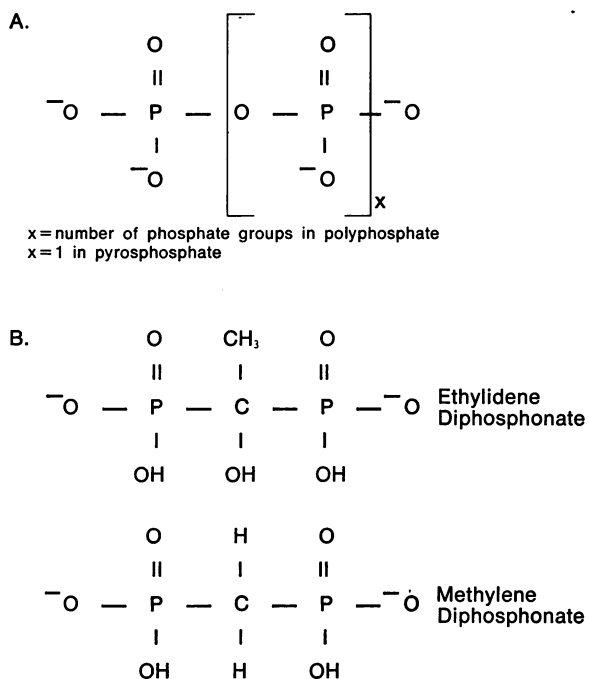

Figure 1.—Structure of phosphates and phosphonates

whole body tomographic images, from which the depth of lesions can be evaluated.

This article will deal with the pharmacology of the bone scanning agents and some important aspects of methodology. The value of bone scanning in patients with cancer will be described, with particular emphasis on breast and prostate cancer. There will follow sections on the use of bone scintigraphy in infectious diseases of the skeleton and in various metabolic bone disorders. A section is devoted to *benign* bone disorders including osteonecrosis and trauma. Nonskeletal disorders seen on bone scan and finally artifacts will be discussed. Joint diseases are not described in this article.

Radiopharmaceutical Agents and Pharmacokinetics

There are several phosphate and phosphonate compounds that can be labeled with $^{99\text{m}}\text{Tc}$. The phosphates include pyrophosphate, polyphosphate¹ and monfluorophosphate.² They have the basic structure shown in Figure 1A. Phosphonates include hydroxy-ethylidene diphosphonate^{3,4} and methylene diphosphonate; their structure is shown in Figure 1B. All of these compounds are available in commercial kits which can be labeled simply and efficiently *in vitro* with $^{99\text{m}}\text{Tc}$. There are some minor differences in the distribution of these agents after intravenous injection *in vivo*.

In general, the phosphonates are cleared from the blood more rapidly by the kidneys and about 60 percent to 70 percent of the material is found in the urine in six hours.⁵ The more rapid renal clearance of phosphonates produces a more intense ratio of bone to the background and in some cases a higher ratio of tumor to bone. Therefore, phosphonate scans are easier to interpret. Many investigators agree that the image obtained with diphosphonates is superior to that obtained with phosphates⁶ and there is clinical information to suggest that when both agents are compared in the same patient additional lesions are seen in diphosphonate scans.^{7,8} Methylene diphosphonate produces a higher ratio of bone to background than ethylidene diphosphonate at all intervals between a half hour to five hours, but it has yet to be shown that additional lesions are detected with this agent.^{9,10}

The risk of toxicity from these agents is extremely small in view of the small doses of pharmaceutical agents used¹¹ and the author is unaware of any clinical or metabolic problems that could be attributed to them.

The phosphate and phosphonates attach to hydroxyapatite crystals through a combination of physical and chemical methods (chemisorption). This leads to the question of increased uptake in abnormal areas such as carcinoma or abscess. The most important factor is blood flow to the bones; increased blood flow to lesions is responsible for increased uptake. A second factor is increased metabolic activity in reactive bone-surrounding lesions, which is less likely because the radiopharmaceutical agent is not primarily in bone cells.

Methods

Bone scans are made about three hours after the intravenous injection of the bone scanning agent. Snow and Weber¹² compared normal and abnormal bone areas with soft tissue in a detailed study using pyrophosphate. They showed that a delay of three to four hours is optimal. In contrast, Potsaid and co-workers¹³ believed there was no loss in quality if imaging was conducted at two hours; however, they used diphosphonate. Curtailing the time between injection and scanning to less than two hours is unwise, because the higher background level of radioactivity reduces the quality of the image.

Under certain circumstances there is an advantage in delaying the scan longer than four hours

after injection of the radiopharmaceutical agent.¹⁴ If a proportion of the agent is infiltrated at the time of injection there is a gradual resorption of radioactivity from this site, which causes a higher background, and waiting for six hours frequently produces a better image. If bladder activity makes assessment of the pelvis difficult, even when images are made immediately after micturition, a delay of 24 hours will greatly reduce the bladder contribution.¹⁵ In a study comparing 4-hour and 24-hour bone scans, lesions were enhanced in 13 of 23 patients in the delayed scan: in fact in five patients, abnormalities not seen at four hours became apparent at the later time. The longer the image is delayed, the less radioactivity will be present and the longer the scanning will take.¹⁶

Each study of a patient has to be evaluated in the context of the clinical problem to be answered. In the majority of patients the scan will be made between two and four hours after injection of the radiopharmaceutical agent.

It is common for spot films to be obtained of areas that appear suspicious on whole body scans. These help determine whether or not a true abnormality is present and are useful in planning biopsy sites and radiotherapy treatment ports. Marking of scan abnormalities for bone biopsy requires meticulous attention and close cooperation between the nuclear physician and the surgeon, who should be present when skin markers, overlying a bony abnormality, are placed.

Under most circumstances, unprocessed bone scans provide all the information the referring physician requires. Several groups of investigators have evaluated quantitation of scans by comparing the uptake of radioactivity in lesions with that in normal bone, or soft tissue.¹⁷⁻²⁰ This requires the camera to be interfaced with a computer, so that areas of interest can be outlined and count rates within these areas can be measured. A numerical result is obtained from this information and this number can be used for comparison with the numerical result from the same region in subsequent scans. It remains to be seen whether this type of quantitation will provide additional clinically useful information.

In adults, the administered dose of ^{99m}Tc is in the range of 15 to 25 mCi and in children correspondingly lower doses are based on age and weight. Patients of all ages can be evaluated, but in the younger-age groups it may be necessary to have a hypnotic prescribed before attempting the

scan. In children it is also wise to inject the radiopharmaceutical agent through an indwelling catheter; this makes the procedure less traumatic for both patient and physician, and also prevents infiltration of the material.

The distribution of a radiopharmaceutical agent is symmetrical in persons without abnormalities. The area with most intense uptake in adults is the axial skeleton. In children it is the metaphyses of long bones. The quality of image deteriorates as the age of the patient increases, and as the thickness of adipose tissue increases. There are variations in normal findings which can only be recognized by reviewing large numbers of scans with knowledge of each patient's history, review of appropriate roentgenograms and subsequent follow-up studies. This article does not dwell on the normal bone scan; Figures 2 and 3, however, show normal scans in an adult and in a child, respectively.

Bone Scanning in Patients With Malignant Disease

Carcinoma of the breast, lung, prostate, kidney and thyroid metastasize to bone areas. The first three are common types of cancer and the occurrence of skeletal metastases significantly alters the prognoses. There are now numerous studies confirming that bone scanning is more sensitive than roentgenograms in evaluating the presence of metastatic lesions.²¹⁻²⁵ In most cases multiple abnormalities of the axial skeleton and ribs, and the pattern of these abnormalities, make the diagnosis of metastasis most likely. Scans are more sensitive than roentgenograms because 50 percent of bone mineral content must be lost before a lesion is radiographically visible,²⁶ and the scan depends on different factors for positive uptake.

The indications for bone scanning in patients with cancer are: (1) to determine that no metastases are present and (2) to determine the presence of metastases. In ideal circumstances it would be advantageous to have the scan interpreted before surgical operation on the primary lesion is done, because the presence of metastatic lesions might make a major difference in the extent of the procedure. This would be especially true of cancer of the lung, in which the presence of bone metastasis might be considered a reason to cancel surgical treatment. On the other hand, many lesions in the breast are benign and it would be unjustifiable to obtain preoperative scans in all patients in whom breast lumps are to be re-

SKELETAL SCINTIGRAPHY

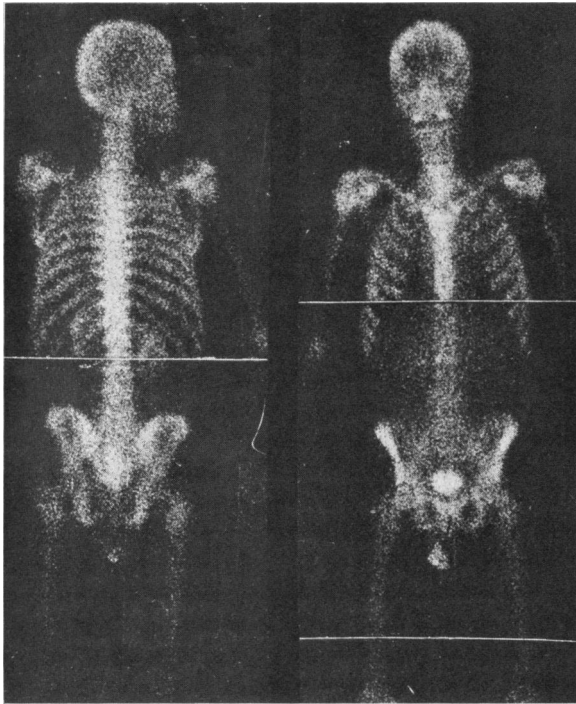

Figure 2.—Anterior and posterior images of the skeleton in a 37-year-old man. Normal distribution of methylene diphosphonate labeled with technetium 99m showing homogeneous symmetrical activity in the axial skeleton.

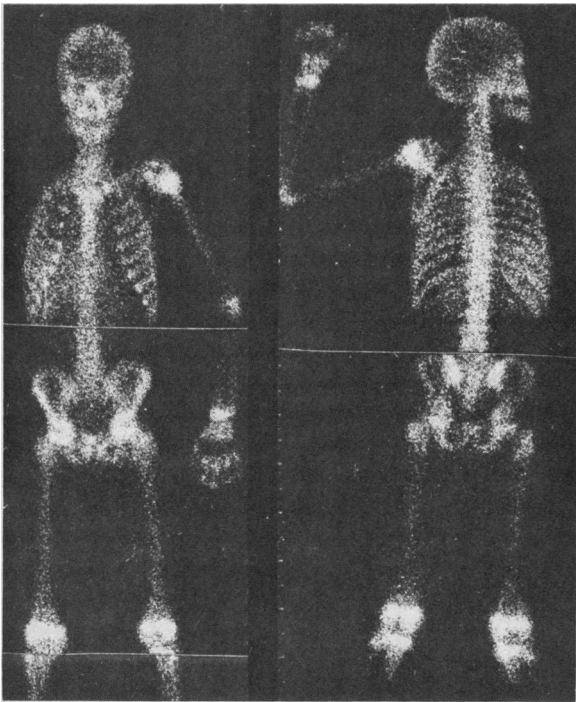

Figure 3.—Posterior and anterior images in a 12-year-old boy who had a right arm disarticulated for treatment of osteogenic sarcoma. The scan is otherwise normal and compared with Figure 1 shows more intense uptake in the growing ends of long bones.

moved. In patients considered most likely to have cancer of the breast, a preoperative scan would be appropriate to (1) define the optimal place for bone biopsy, (2) record progression or regression of disease, (3) provide prognostic information and (4) obtain data about the natural history of cancers with and without bony metastasis.

As far as is possible, from published information, these points will be discussed below.

Breast Cancer

The prevalence of bone metastases on scans from patients with cancer of the breast varies considerably among published reports. It is not possible to explain these differences on the basis of different radiopharmaceutical agents, imaging techniques or detecting equipment. Most likely the differences are related to different patient populations being evaluated.

Campbell and associates²⁷ found abnormal scans in 26 percent of 80 patients; 18 percent of the abnormal scans were from patients with stage I cancer, and 41 percent in patients with stage II. The site of the breast lesion, or its size, did not correlate with the presence of metastatic lesions; however, there was a high correlation between the presence of these lesions in axillary nodes and an abnormal scan. After 12 months, 54 percent of the patients with abnormal scans had clinical evidence of disseminated disease, compared with 5.7 percent of the patients with normal scans. In a series of 192 patients, abnormal scans were found in only nine patients (5 percent); systemic disease developed in eight (88 percent) of the nine patients and four died. Nine of the 183 patients whose scans were originally normal subsequently had abnormal scans (5 percent).²⁸ In 50 patients with early cancer of the breast Galasko²⁹ found bone metastases in 12 (24 percent) who had normal roentgenograms. Disseminated disease developed in all of them and ten patients (83 percent) died within five years. These findings contrasted with the five-year mortality of 34 percent of the patients with normal scans. Citrin and associates³⁰ conducted a study using sequential scans in 75 patients with stage I or stage II cancer of the breast. Scans from 11 patients (14 percent) showed evidence of metastases and scans from 13 patients changed from normal to abnormal in the course of the study. These patients did poorly whereas only one of 51 patients who had persistently normal scans died. Gerber and co-workers³¹ found bone metastases in only 6 percent

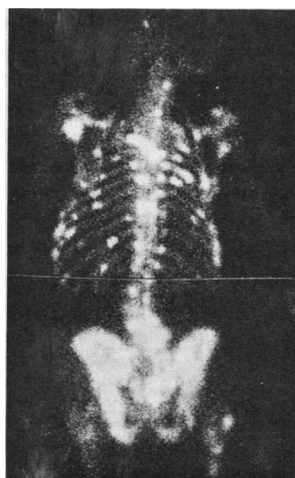

Figure 4.—Multiple abnormalities appearing as areas of intense uptake in a patient with metastatic cancer of the prostate.

of 122 patients, but noted a change from normal to abnormal within three months in some patients.

A varying proportion of patients with early primary cancer of the breast (stage I or II) have lesions seen on bone scans (6 percent to 26 percent). A greater percentage of those with advanced cancer of the breast have bone scan findings consistent with metastases. The scan is useful in determining the stages of cancer.³² Patients with bone metastases, as well as those patients whose bone scan changes from normal to abnormal, have a poor prognosis. It would seem that patients with abnormal scans should be considered for additional therapy, which would be dictated by other factors such as age, menstrual status and estrogen receptor status of the cancer.

Prostate Cancer

Prostate cancer, the most common cancer in men, has a strong tendency to spread to bone areas and the bone scan appearance of metastases in this condition is frequently striking (Figure 4).

In a review of 219 patients, 43 percent of those with proven metastases to the bone and an abnormal scan had no bone pain, 39 percent had normal levels of acid phosphatase and 23 percent had normal values for alkaline phosphatase. In 24 percent of the patients with normal values for enzymes and no clinical evidence of bone disease the scan showed abnormalities which were proved to be metastatic lesions.³³

Shafer and Reinke³⁴ carried out studies in 110 patients with cancer of the prostate; 77 had normal bone scans and after two years there was no evidence of skeletal involvement. However, in 18 patients of this group there originally was a rise



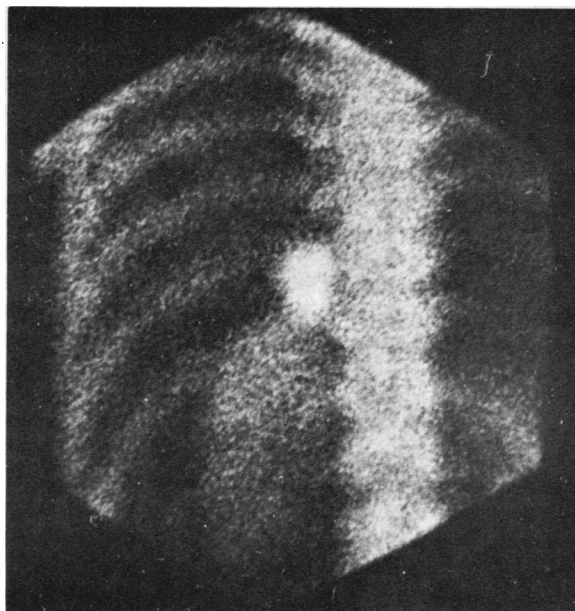

Figure 5.—Spot view showing focal uptake of methylene diphosphonate labeled with technetium 99m between ribs on the left side. This was subsequently proven to be metastatic osteogenic sarcoma in the lung.

in levels of alkaline phosphatase and in 12 patients an elevation in levels of acid phosphatase. In the 37 patients with abnormal scans due to metastases, only 25 had abnormal radiograph results, 20 had abnormal alkaline phosphatase levels and 18 had elevated acid phosphatase levels. Pistenma and co-workers²¹ found that acid phosphatase did not help differentiate between those patients with and those patients without metastases to the bone.

The bone scan is the most sensitive test for detecting metastatic lesions of the bone in patients with cancer of the prostate and should be part of the evaluation in each patient.

Miscellaneous Tumors

Williams and associates³⁵ compared skeletal scintigraphy, plain radiographs and serum alkaline phosphatase in 100 patients with cancer of the lung. In this group 56 patients had no evidence of metastases after 18 months follow-up or at the time of death. Bone scans and radiographs were normal in all of these cases. The bone scans were abnormal in 37 of 44 cases in which metastases eventually appeared; and the scans were abnormal in seven cases in which radiographs were normal and there was no bone pain. It is interesting that six of the seven scans giving false-negative findings were in patients with oat-cell carci-

noma. Hypertrophic pulmonary osteoarthropathy appears as increased linear uptake of radioactivity in the edge of long bones, and is most commonly associated with primary cancer of the lung^{36,37} but can be found in other diseases.³⁸

Hatfield and associates³⁹ found that only one patient of 16 with pancreatic carcinoma had bone metastasis detected on scan; and in their review of the literature they found autopsy or radiographic evidence of metastases in only 5 percent of 2,155 cases. Similarly Feldman and Plonk⁴⁰ found a low incidence of bone metastases in patients with midgut carcinoid tumors. Nevertheless, the 5 percent incidence of bone metastases in patients with carcinoma of the colon and rectum has been reached without bone scans and is most likely an underestimate.⁴¹

Of 99 patients with urogenital cancer there were abnormal scans in 59; in 52 of the 59 there were abnormal radiographs, but in an additional 11 of the 99 patients the scan showed more extensive involvement than the radiograph.⁴²

Osteogenic Sarcoma

Primary bone tumors appear as expansile areas of increased uptake most frequently in the metaphyseal region of long bones such as the tibia

and the femur. Metastatic lesions, even those in soft tissues such as lymph nodes and lungs,⁴³⁻⁴⁶ may show active uptake of the bone scanning agents (Figure 5).

Solitary Hot Lesion on Bone Scan

Most bone scans are done to determine the presence of metastatic lesions in patients with known primary cancer. A problem often encountered is the finding of a solitary abnormality in contrast to multiple lesions. Corcoran and co-workers⁴⁷ found this in 171 (15 percent) of 1,129 patients with nonskeletal primary cancer. A definite cause for the scan abnormality was found in 90 cases and 58 cases (64 percent) were due to metastatic disease. In a retrospective study of 861 bone scans, 63 (7.3 percent) showed a solitary lesion; 30 of these 63 were in patients with known primary cancer, and a diagnosis of the scan abnormality was made in 21 of these 30 patients.⁴⁸ Only four lesions (20 percent) were metastatic, and the remaining 17 were benign lesions of the bone discovered serendipitously. However, none of these patients had cancer commonly associated with spread to the skeleton, and several patients died of cancer before the causes of the bone scan abnormality could be deter-

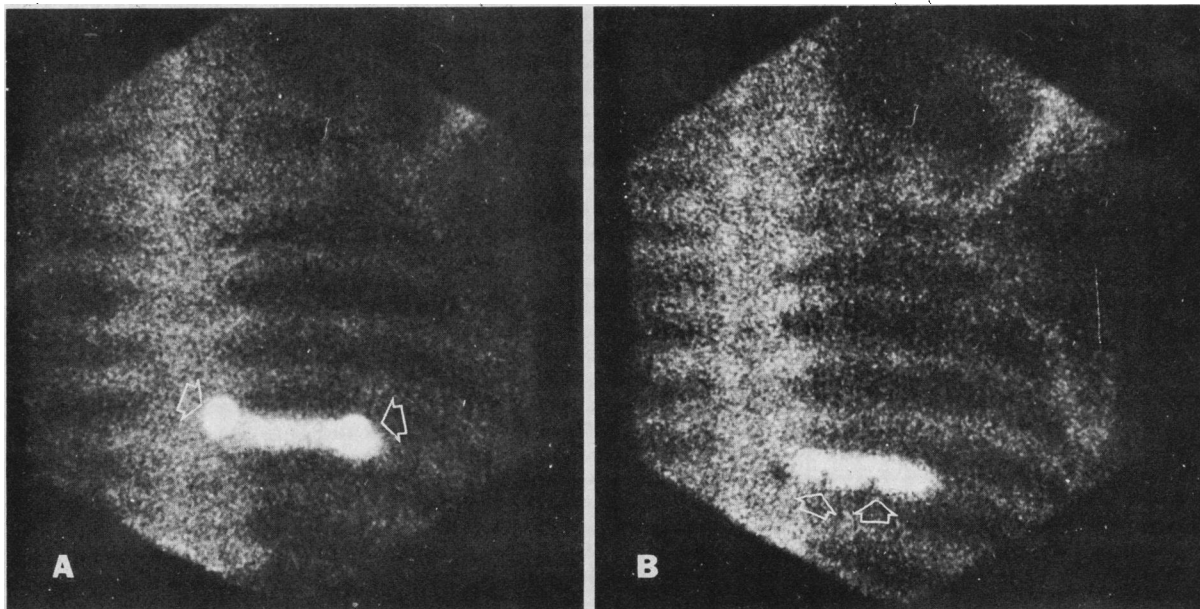

Figure 6.—A rib abnormality which was the solitary lesion on scan in a 57-year-old man with cancer of the prostate. **A**, technetium markers (shown by arrows) were used to position the lesion. Skin marks were then placed in the exact site of the technetium 99m markers as a guide for biopsy. If this technique is employed, great care must be taken to ensure that the patient is in exactly the same position for biopsy as for the scan. **B**, lead markers, which appear as small photopenic areas indicated by arrows, were placed over the abnormal rib. When lesions are marked in this fashion a standard radiograph will then define the exact site of the lesion. Ribs are not easy to count on scan, because the 1st and 12th ribs may be difficult to identify.

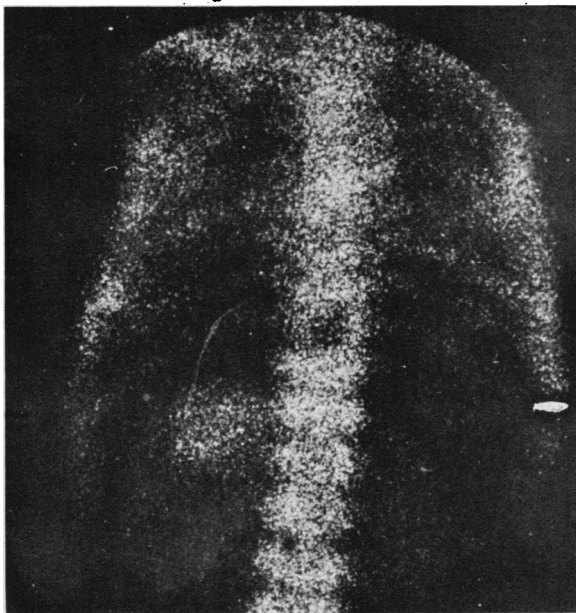

Figure 7.—Photon deficient areas in the spine of an 18-month-old child with metastatic neuroblastoma. The primary tumor shows hyperconcentration of the bone scanning agent.

mined. Therefore the 20 percent figure may be somewhat low.

Rather than be discouraged with scans because of the low incidence of malignancy shown in solitary bone lesions (20 percent to 64 percent), clinicians should accept the fact that scans are sensitive but not specific. A false-negative scan, a normal scan with radiological or clinical evidence of cancer, is rare (probably less than 2 percent) but many benign lesions of the bone will be shown and may be difficult to differentiate from metastatic lesions. Frequently, the position of the abnormality (in a joint, for example), the clinical history or a specific radiograph will define the exact nature of a solitary lesion. A single bone scan abnormality with normal radiographic results should be viewed with suspicion for neoplasm, and close clinical, scintigraphic or radiological follow-up studies would be advisable. Figures 6A and 6B show a single rib lesion in a patient with prostate cancer; the x-ray films in this case showed no abnormalities. Prostate cancer was found on a biopsy specimen of the bone. The figure also shows two methods of marking the exact position for biopsy.

Tofe and co-workers,⁴⁹ in an analysis of 1,143 whole body scans from various institutes, found single abnormalities in 4 percent of the skulls and 9 percent of the extremities. Half of the skull

lesions and 63 percent of the single extremity lesions were found in patients with primary cancer of the breast, lung or prostate. Although the true incidence of cancer in these lesions was not defined, the findings emphasize two facts: first, the importance of obtaining whole body skeletal scintigrams, and second, the need to view with considerable respect any bone scan abnormality in patients with tumors in the breast, lung or prostate.

Abnormalities Appearing as Cold Areas

Most pathologic conditions of bone, such as tumors, infection or trauma, appear more intense than normal bone on a scan because there is a greater concentration of the radiopharmaceutical agent in, or around, the lesion. It is now being recognized with increasing frequency that lesions can also appear less intense. Metastasis,⁵⁰⁻⁵³ sickle cell infarction,^{50,52} benign tumors,⁵⁴ osteomyelitis and Perthes disease have been described as causes of cold areas. (The last two disorders are discussed more fully in appropriate sections.) Figure 7 shows cold spinal lesions in an infant with metastatic neuroblastoma.

The most probable causes of this finding are (1) the lesions are predominantly osteolytic; (2) the underlying pathologic condition causes reduced blood flow to the area; (3) the specific lesion causes less reactive new bone formation, or (4) any combination of these. Although the finding is uncommon, clinicians should be aware of the possibility and aware that *cold* lesions surrounded by normal bone are harder to see than *hot* lesions.

Summary of Bone Scan in Patients with Malignant Disease

Bone scintigraphy is a highly sensitive test for diagnosing the presence of metastatic lesions of bone, particularly in patients with primary cancer of the breast or prostate. It is useful preoperatively or perioperatively to determine the need for additional therapy and to follow sequentially the stability, progression or regression of disease. The scan has a considerable role in diagnosing cancer of the lung and genitourinary and colorectal areas, and a lesser role in diagnosing cancer of the pancreas. Provided surgical staging with bone marrow biopsy is undertaken in patients with Hodgkin disease and non-Hodgkin lymphoma, the major role of bone scan in these diseases is to

TABLE 1.—*The Ratio of Bone to Soft Tissue Radioactivity in Three Disorders*

<i>Patients Studied</i>	<i>Ratio of bone/soft tissue radioactivity at 4 hours</i>
Normal	4.05 (± 0.69)
Primary hyperparathyroidism	3.76 (± 0.26)
Renal osteodystrophy	6.29 (± 1.6)
Osteomalacia	6.06 (± 1.85)

detect patients in whom there are relapses localized in the bone or marrow.

Metabolic Bone Diseases

This section deals with primary hyperparathyroidism, osteomalacia and renal osteodystrophy (secondary hyperparathyroidism). Frequently bone scans show a characteristic pattern, especially in osteomalacia.⁵⁵ The characteristic features, which may not all be present in one patient, are a subjective impression of increased bone uptake of tracer, beading of the costochondral junction, increased activity in the calvarium and mandible, faint renal images and prominent (tie) sternum and pseudofractures. These findings have been described individually, or in combination, by other investigators.⁵⁶⁻⁵⁸

Investigators have analyzed the information by measuring plasma radioactivity (at specific times after injection of the bone scanning material), whole body retention, urinary outputs, and ratio of bone to soft tissue radioactivity. Using the data from Fogelman and co-workers,⁵⁹ the ratio of bone to soft tissue radioactivity in different disorders is shown in Table 1. The results in cases of primary hyperparathyroidism are not different from normal findings, and although patients with osteomalacia and renal osteodystrophy have a higher ratio of bone to soft tissue radioactivity than do patients without the diseases, there is considerable overlap.

Krishnamurthy and associates⁶⁰ carried out studies in 12 patients with hyperparathyroidism by using bone scans, blood clearance of the radiopharmaceutical agent, urinary excretion of the radiopharmaceutical agent and standard radiographs. In seven of the 12 patients there were abnormal scans. These investigators could not differentiate, on the basis of blood clearance, between patients with primary hyperparathyroidism and patients without disease. Wiegmann and associates⁶¹ found that 11 of 20 patients with primary hyperparathyroidism had normal bone to soft tissue ratios, whereas five patients with sec-

ondary hyperparathyroidism could be differentiated from persons without disease.

In summary, in patients with well established metabolic bone disease the scan may show a characteristic pattern which should not be confused with that of metastatic disease. Earlier cases may not be easy to recognize and additional tests on blood and urine to determine the rate of clearance of the radiopharmaceutical agent might be helpful in osteomalacia and secondary hyperparathyroidism. This is not the case in primary hyperparathyroidism, which may be difficult to diagnose on the basis of radionuclide studies.

Paget Disease

In Paget disease of the skeleton, bone scans frequently have a characteristic appearance.^{62,63} Entire bones such as the femur, tibia and ilium appear thicker and show intense uptake of the radiopharmaceutical agent. This is most likely due to increased flow of blood to diseased bones.

In mild cases, biochemical results including alkaline phosphatase and urinary hydroxyproline may be normal, though the bone scan clearly delineates abnormal areas.⁶⁴ Moderately severe cases can be diagnosed clinically, biochemically and by scanning. It was hoped that serial scans or analysis of the bone scan, including evaluation of blood clearance and urinary excretion of the radiopharmaceutical agent, would provide an accurate method of evaluating the response of the disease to therapy (such as with thyrocalcitonin). This is the case in patients with a mild form of the disease, but not in moderate or severe cases.⁶⁴

Osteomyelitis

Early diagnosis of osteomyelitis is important so that destruction of bone and septic metastasis can be prevented. Radiographic changes may not occur for ten days to several weeks after the onset of the disease, and any test that directs physicians' attention to an abnormal site at an earlier time is a great advantage. Bone scintigraphy is a sensitive method of detecting osteomyelitis by showing increased uptake of radiopharmaceutical agents in the region of bone abscess.

Duszynski and co-workers,⁶⁵ using bone scans, diagnosed the disease correctly in 18 of 19 patients who subsequently were shown to have osteomyelitis. In only one case in this group were the abnormalities not shown on a radiograph. In another series of 19 patients with proven osteo-

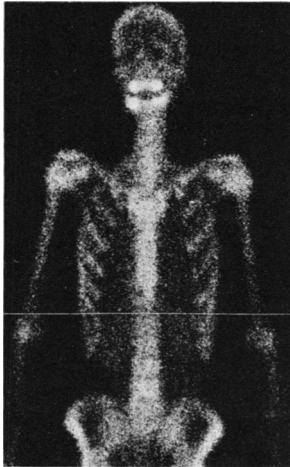

Figure 8.—Anterior view of head and torso in a patient with Hodgkin disease which shows intense uptake in maxilla and mandible resulting from a severe dental disease with apical abscesses.

myelitis, the bone scans showed the abnormal sites in 16 cases. In ten of the 16 cases roentgenograms showed no abnormalities.⁶⁶ Kempf and van der Linden⁶⁷ found scans to be positive in all of 14 cases in which patients were thought to have osteomyelitis; in seven cases the roentgenograms showed abnormalities at the time of scanning, and in the remainder there were abnormal findings on roentgenograms 1 to 20 weeks after the scintigrams were done. Osteomyelitis found in unusual sites such as the mandible^{68,69} or sacroiliac regions⁷⁰ can be detected. Figure 8 shows the scan appearance of apical dental disease. Handmaker and Leonards⁷¹ showed that the scan may be abnormal within 24 hours of the appearance of symptoms; however, this raises an important question regarding the meaning of normal scan results in cases of suspected osteomyelitis. In most series there is a small number of patients in whom the scan does not show abnormal uptake; in two studies discussed above, this occurred in one of 19 patients⁶⁵ and in three of 19 patients.⁶⁶ Indeed, there are reports of cases in which osteomyelitis appears as a cold area.⁷²⁻⁷⁵ Clinicians should be aware of the fact that osteomyelitis does not always appear as a hot area. Most likely in the early phase of osteomyelitis, acute inflammation of the bone and marrow causes thrombosis of arterioles and capillaries, and reduces the blood flow to the area. With reduced blood flow, a reduced amount of the radiopharmaceutical agent is deposited, and a normal or cold area appears on the scan. A model of osteomyelitis in rabbits showed similar findings.⁷⁶ What should be done in the small number of patients in whom osteomyelitis is suspected, when scans and radiographs are normal? Probably the best

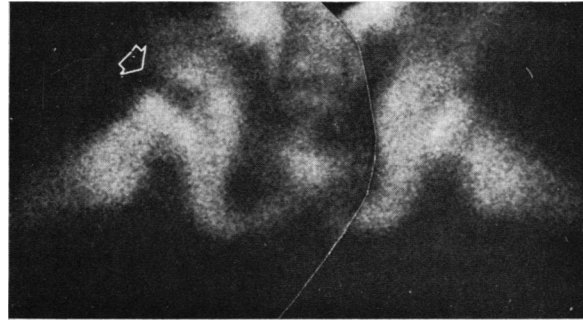

Figure 9.—Spot view of hip joints in an 8-year-old showing Perthes disease.

approach is to use a gallium 67 scan; results are almost always abnormal in these circumstances. Because the bone scan is usually abnormal and because of the higher radiation dose and poorer resolution of ⁶⁷Ga, it is unnecessary to use ⁶⁷Ga scans in all cases. ⁶⁷Ga scans are preferable to conventional bone scintigraphy for determining whether or not the infection has resolved, because the bone scan may remain abnormal for weeks or months. In most patients, careful clinical judgment and evaluation of leukocyte counts and differentials, and the erythrocyte sedimentation rate, may be more satisfactory in determining resolution—and they are less expensive. An alternative, but not yet fully evaluated approach, would be to use autologous leukocytes labeled with indium 111.

Uncommon chronic forms of osteomyelitis, such as tuberculosis⁷⁷ and leprosy,⁷⁸ may be noted on scans as areas of increased uptake of radiopharmaceutical agents. Scans also have been found useful in diagnosing osteomyelitis in drug abusers.⁷⁹

Bone scintigraphy is a sensitive method of detecting osteomyelitis. Whether or not earlier diagnosis of the disease will result in a shorter period of treatment remains to be seen.

Benign and Traumatic Abnormalities

Osteonecrosis

There have been considerable data supporting the fact that bone scans are superior to standard radiographs for the early detection of osteonecrosis. If the scan is conducted at a very early stage in the evolution of the osteonecrosis, a cold avascular area will be seen. This is more frequently encountered in patients with Perthes disease than in those with steroid-induced osteonecrosis.⁸⁰ It is more likely that the scan will show

increased uptake of radiopharmaceutical agents around the affected area, probably as a result of reactive bone formation.^{81,82} Figure 9 shows an avascular hip in a patient with Perthes disease.

Trauma

Most cases of bone trauma are best evaluated with roentgenography; however, stress fractures are frequently not recognized on radiography until the healing phase occurs. If it is important to record the presence of a fracture—such as in troops or athletes—a bone scan is a sensitive method of showing the lesion.^{83,84} Bone scans are also valuable in diagnosing and showing the extent of trauma in battered babies.⁸⁵

Nonskeletal Abnormalities Seen on Bone Scan

A large number of nonskeletal abnormalities, both malignant and benign, concentrate bone-seeking radiopharmaceutical agents. The most important is acute myocardial infarction, and pyrophosphate labeled with technetium 99m is used commonly as an aid in making this diagnosis.^{86,87} Cerebral infarct⁸⁸ and cerebral tumors⁸⁹ show positive uptake as do a spectrum of hepatic disorders including metastatic lesions of the colon,⁹⁰ amyloidosis,⁹¹ and hepatic necrosis.⁹² Primary cancer of the breast⁹³ and a normal breast⁹⁴ can occasionally show increased concentration. This list is not complete and readers are referred to the reviews by Fratzkin⁹² and Oren and Uszler.⁹⁵

Renal Findings on Bone Scan

Of bone scanning agents, 50 percent to 60 percent are cleared by the kidneys and excreted in the urine; as a result, it is not unusual for renal or bladder lesions to be detected. Therefore, it is important for these structures to be carefully evaluated when a bone scan is read.

In an analysis of 1,711 bone scans, renal abnormalities were found in 247.⁹⁶ In all, 52 were graded as significant and included polycystic disease and renal cell carcinoma. Hydronephrosis, hydroureter, cysts, carcinoma and nonfunctioning kidney were among nine abnormalities found in 52 patients.⁹⁷ Vieras and Boyd⁹⁸ found that only one of 751 normal-appearing kidneys on bone scan had a radiographic renal abnormality, and when the radionuclide image was abnormal the result was confirmed radiographically in 84 percent of patients. Unexpected renal findings have also been described by Mandel and associates⁹⁹

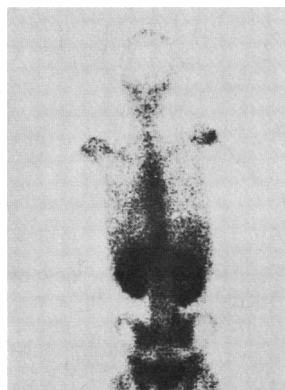

Figure 10.—Intense uptake of bone-seeking radiopharmaceutical agent in the kidneys of a child who had received antitumor chemotherapy.

and rare renal malformations, such as horseshoe kidney, have been encountered.

Renal carcinoma usually appears as a filling defect on the scan¹⁰⁰ but there are reports of cases in which there is increased uptake in the tumor,^{101,102} a finding that has not been adequately explained.

Lutrin and co-workers¹⁰³ have described intense uptake of bone scanning agents in the kidneys of children receiving antitumor chemotherapy (Figure 10). This association was noted in children who had received cyclophosphamide, doxorubicin hydrochloride and vincristine. The cause of this finding has not been defined, but it is probably related to direct toxicity of the antitumor drugs in renal tubular cells.

Artifacts on Bone Scintigram

One half of the x-rays emitted by technetium 99m are attenuated by 5 cm of tissue. Denser materials overlying the patient such as a silicone breast prosthesis, belt buckle, hip flask or pacemaker may conceal bones and pathologic conditions may be overlooked.¹⁰⁴ Occasionally barium in the bowel¹⁰⁵ or even a large meal¹⁰⁶ can cause a photopenic area. Contamination with urine containing radioactivity may produce a false positive lesion. The nuclear specialist should be responsible for evaluating each scan before the patient is discharged from the department. It may be necessary to correlate clinical information, review past history of trauma, obtain spot views of abnormal areas and even to do some detective work to explain each abnormality on the scan.

REFERENCES

1. Subramanian G, McAfee JG, Bell EG, et al: ^{99m}Tc-labeled polyphosphate as a skeletal imaging agent. *Radiology* 102:701-704, Mar 1972
2. Citrin DL, Bessent RG, Greig WR: Clinical evaluation of ^{99m}Tc-labeled monofluorophosphate: A comparison with ethane-hydroxy-diphosphonate. *J Nucl Med* 15:1110-1112, Dec 1974
3. Yano Y, McRae J, Van Dyke DC, et al: Technetium-99m-labeled stannous ethane-1-hydroxy-1,1-diphosphonate: A new bone scanning agent. *J Nucl Med* 14:73-78, Feb 1973

SKELETAL SCINTIGRAPHY

4. Castronovo FP, Callahan RJ: New bone scanning agent: ^{99m}Tc -labeled 1-hydroxy-ethylidene-1, 1-disodium phosphate. *J Nucl Med* 13:823-827, Nov 1972
5. Citrin DL, Bessent RG, Tuohy JB, et al: A comparison of phosphate bone-scanning agents in normal subjects and patients with malignant disease. *Br J Radiol* 48:118-121, Feb 1975
6. Citrin DL, Bessent RG, McGinley E, et al: Dynamic studies with ^{99m}Tc -HEDP in normal subjects and in patients with bone tumors. *J Nucl Med* 16:886-890, Oct 1975
7. Silberstein EB, Maxon HR III, Alexander GW Jr, et al: Clinical comparison of technetium-99m-diphosphonate and pyrophosphate in bone scintigraphy: Concise communication. *J Nucl Med* 19:161-163, Feb 1978
8. Fogelman I, McKillop JH, Citrin DL: A clinical comparison of ^{99m}Tc -hydroxyethylidene diphosphonate (H.E.D.P.) and ^{99m}Tc -pyrophosphate in the detection of bone metastases. *Clin Nucl Med* 2:364-367, Oct 1977
9. Rosenthal L, Arzoumanian A, Lisbona R, et al: A longitudinal comparison of the kinetics of ^{99m}Tc -MDP and ^{99m}Tc -E.H.D.P. in humans. *Clin Nucl Med* 2:232-234, Jul 1977
10. Rudd TG, Allen DR, Smith FD: Tc-99m methylene diphosphonate (MDP) vs Tc-99m 1-hydroxy ethylidene diphosphonate (HEDP): Clinical comparison 3rd Annual Western Regional Meeting Society Nuclear Medicine, Vancouver, 1978, Paper C-2
11. Stevenson JS, Eckelman WC, Sobocinski PF, et al: The toxicity of Sn-pyrophosphate: Clinical manifestations prior to acute LD₅₀. *J Nucl Med* 15:252-256, Apr 1974
12. Snow RM, Weber DA: Time-dependent image quality using ^{99m}Tc -pyrophosphate. *J Nucl Med* 16:879-882, Oct 1975
13. Potsaid MS, Guiberteau MJ, McKusick KA: Quality of bone scans compared with time between dose and scan. *J Nucl Med* 18:787-789, Aug 1977
14. Kaplan WD, Holman BL, Liebow PA, et al: Enhanced detection of a skeletal lesion with delayed ^{99m}Tc -polyphosphate bone scanning. *J Nucl Med* 15:47-49, Jan 1974
15. Greyson ND, Walker D: Delayed imaging to distinguish bone lesions from urinary tract activity. *Radiology* 124:524-526, Aug 1977
16. Harloff R, Front D: The value of delayed (24-hour) bone scintigraphy. *Clin Nucl Med* 3:39-42, Feb 1978
17. Citrin DL, Bessent RG, Tuohy JB, et al: Quantitative bone scanning: A method of assessing response of bone metastases to treatment. *Lancet* 1:1132-1133, Jun 1974
18. Holmes RA, Isitman AT: Qualitative and quantitative imaging with ^{99m}Tc -polyphosphate and ^{99m}Tc -diphosphonate. Proceedings of the 3rd International Symposium of Nuclear Medicine. Karlovy Vary, Czechoslovakia 1975, pp 546-556
19. Lurye DR, Castronovo FP Jr, Potsaid MS: An improved method for quantitative bone scanning. *J Nucl Med* 18:1069-1073, Nov 1972
20. Holmes RA: Quantification of skeletal Tc-99m labeled phosphates to detect metabolic bone disease. *J Nucl Med* 19:330-331, Mar 1978
21. Pistenna DA, McDougall IR, Kriss JP: Screening for bone metastases—Are only scans necessary? *JAMA* 231:46-50, Jan 1975
22. Pabst HW, Langhammer H: Detection and differential diagnosis of bone lesions by scintigraphy. *Eur J Nucl Med* 2:261-268, Dec 1977
23. Blair RJ, McAfee JG: Radiological detection of skeletal metastases: Radiographs versus scans. *Int J Radiat Oncol Biol Phys* 1:1201-1205, Nov-Dec 1976
24. Hopkins GB, Kristensen KAB: Whole body skeletal scintiphography in the detection of occult metastatic breast carcinomas. *Calif Med* 119:10-13, Oct 1973
25. Nordman E, Marjamaki H, Tannila O: The reliability of ^{99m}Tc -pyrophosphate scintigraphy in the diagnosis of bony metastases. *Ann Clin Res* 9:31-34, Feb 1977
26. Edelstyn GA, Gillespie PJ, Grebell FS: The radiological demonstration of osseous metastases: Experimental observations. *Clin Radiol* 18:158-162, Apr 1967
27. Campbell DJ, Banks AJ, Oates GD: The value of preliminary bone scanning in staging and assessing the prognosis of breast cancer. *Br J Surg* 63:811-816, Nov 1976
28. Davies CJ, Griffiths PA, Preston BJ, et al: Staging breast cancer: Role of bone scanning. *Br Med J* 2:603-605, Sep 1977
29. Galasko CS: The role of skeletal scintigraphy in detection of metastatic breast cancer. *World J Surg* 1:295-298, May 1977
30. Citrin DL, Furnival CM, Bessent RG, et al: Radioactive technetium phosphate bone scanning in preoperative assessment and follow-up study of patients with primary cancer of the breast. *Surg Gynecol Obstet* 143:360-364, Sep 1976
31. Gerber FH, Goodreau JJ, Kirchner PT, et al: Efficacy of preoperative and postoperative bone scanning in the management of breast carcinoma. *N Engl J Med* 297:300-303, Aug 1977
32. Hammond N, Jones SE, Salmon SE, et al: Predictive value of bone scans in an adjuvant breast cancer program. *Cancer* 41:138-142, Jan 1978
33. Schaffer DL, Pendergrass HP: Comparison of enzyme, clinical radiographic and radionuclide methods of detecting bone metastases from carcinoma of the prostate. *Radiology* 121:431-434, Nov 1976
34. Shafer RB, Reinke DB: Contribution of the bone scan, serum acid and alkaline phosphatase, and the radiographic bone survey to the management of newly diagnosed carcinoma of the prostate. *Clin Nucl Med* 2:200-203, Jun 1977
35. Williams SJ, Green M, Kerr IH: Detection of bone metastases in carcinoma of bronchus. *Br Med J* 1:1004, Apr 1977
36. Chaudhuri TK, Chaudhuri TK, Schapiro RL, et al: Positive ^{87m}Sr bone scan in a case of hypertrophic pulmonary osteoarthropathy. *J Nucl Med* 13:120-121, Jan 1972
37. Donnelly B, Johnson PM: Detection of hypertrophic pulmonary osteoarthropathy of skeletal imaging with ^{99m}Tc -labeled diphosphonate. *Radiology* 114:389-391, Feb 1975
38. Costello P, Gramm HF, Lokich J: Detection of hypertrophic pulmonary osteoarthropathy associated with pulmonary metastatic disease. *Clin Nucl Med* 2:397-399, Nov 1977
39. Hatfield DR, Deland FH, Maruyama Y: Skeletal metastases in pancreatic carcinoma: Study by isotopic bone scanning. *Oncology* 33:44-47, 1976
40. Feldman JM, Plonk JW: ^{99m}Tc -pyrophosphate bone scans in patients with metastatic carcinoid tumors. *J Med* 8:71-80, Jan 1977
41. Antoniadis J, Croll MN, Walner RJ, et al: Bone scanning in carcinomas of the colon and rectum. *Dis Colon Rectum* 19:139-143, Mar 1976
42. Parthasarathy KL, Landsberg R, Bakshi SP, et al: Detection of bone metastases in urogenital malignancies utilizing ^{99m}Tc -labeled phosphate compounds. *Urology* 11:99-102, Jan 1978
43. Teates CD, Brower AC, Williamson BRJ: Osteosarcoma extraosseous metastases demonstrated on bone scans and radiographs. *Clin Nucl Med* 2:298-302, Sep 1977
44. Brower AC, Teates CD: Positive ^{99m}Tc -polyphosphate scan in case of metastatic osteogenic sarcoma and hypertrophic pulmonary osteoarthropathy. *J Nucl Med* 15:53-55, Jan 1974
45. Flowers WM Jr: ^{99m}Tc -polyphosphate uptake within pulmonary and soft-tissue metastases from osteosarcoma. *Radiology* 112:377-378, Aug 1974
46. Ghaed N, Trall JH, Pinsky SM, et al: Detection of extraosseous metastases from osteosarcoma with ^{99m}Tc -polyphosphate bone scanning. *Radiology* 112:373-375, Aug 1974
47. Corcoran RJ, Thrall JH, Kyle RW, et al: Solitary abnormalities in bone scans of patients with extraosseous malignancies. *Radiology* 121:663-667, Dec 1976
48. Rappaport AH, Hoffer PB, Genant HK: Unifocal bone findings by scintigraphy. *West J Med* 129:188-192, Sep 1978
49. Tofe AJ, Francis MD, Harvey WJ: Incidence of solitary skull and extremity involvement in whole body scintigrams. *J Nucl Med* 17:755-756 Aug 1976
50. Goergen T, Halpern S, Alazraki N, et al: The "photon deficient" area: A new concept in bone scanning. *J Nucl Med* 15:495, Jun 1974
51. Vieras F, Herzberg DL: Focal decreased skeletal uptake secondary to metastatic disease. *Radiology* 118:121-122, Jan 1976
52. Sy WM, Westring DW, Weinberger G: "Cold" lesions on bone imaging. *J Nucl Med* 16:1013-1016, Nov 1975
53. Benz G, Brandeis WE, Geiger H, et al: "Cold" lesion in bone scan of an osteogenic metastasis of Wilm's tumor. *Pediatr Radiol* 6:233-234, Feb 1978
54. Winter PF, Perl LJ: Cold areas in bone scanning. *J Nucl Med* 17:755 Aug 1976
55. Fogelman I, McKillop JH, Bessent RG, et al: The role of bone scanning in osteomalacia. *J Nucl Med* 19:245-248, Mar 1978
56. Singh BN, Kesala A, Mehta SP, et al: Osteomalacia on bone scan simulating skeletal metastases. *Clin Nucl Med* 2:181-183, Jun 1977
57. Singh BN, Spies SM, Mehta SP, et al: Unusual bone scan presentation in osteomalacia: Symmetrical uptake—A suggestive sign. *Clin Nucl Med* 3:292-295, Jul 1978
58. Sy WM: Bone scan in hyperparathyroidism. *J Nucl Med* 15:1089-1091, Dec 1974
59. Fogelman I, Bessent RG, Turner JG, et al: The use of whole-body retention of Tc-99m diphosphonate in the diagnosis of metabolic bone disease. *J Nucl Med* 19:270-275, Mar 1978
60. Krishnamurthy GT, Brickman AS, Blahd WH: Technetium-99m-Sn-pyrophosphate pharmacokinetics and bone image changes in parathyroid disease. *J Nucl Med* 18:236-242, Mar 1977
61. Wiegmann T, Rosenthal L, Kaye M: Technetium-99m-pyrophosphate bone scans in hyperparathyroidism. *J Nucl Med* 18:231-235, Mar 1977
62. Serafini AN: Paget's disease of bone. *Semin Nucl Med* 6:47-58, Jan 1976
63. Miller SW, Castronovo FP, Pendergrass HP, et al: Technetium ^{99m}Tc -labeled diphosphonate bone scanning in Paget's disease. *Am J Roentgenol* 121:177-183, May 1974
64. Waxman AD, Ducker S, McKee D, et al: Evaluation of ^{99m}Tc diphosphonate kinetics and bone scans in patients with Paget's disease before and after calcitonin treatment. *Radiology* 125:761-764, Dec 1977
65. Duszynski DO, Kuhn JP, Afshani E, et al: Early radionuclide diagnosis of acute osteomyelitis. *Radiology* 117:337-340, Nov 1975
66. Gelfand MJ, Silberstein EB: Radionuclide imaging—Use in diagnosis of osteomyelitis in children. *JAMA* 237:245-247, Jan 1977

SKELETAL SCINTIGRAPHY

67. Kempf HA, van der Linden W: Scintigraphy with ^{99m}Tc -tripolyphosphate in the early diagnosis of osteomyelitis. *Nuklearmedizin* 15:53-55, Apr 1976
68. Graffman S, Rangne A: Scintigraphy in diagnosis of osteomyelitis of the jaws. *Int J Oral Surg* 6:247-250, Oct 1977
69. Tow DE, Garcia DA, Jansons D, et al: Bone scan in dental disease. *J Nucl Med* 19:845-847 Jul 1978
70. Miller JH, Gates GF: Scintigraphy of sacroiliac pyarthrosis in children. *JAMA* 238:2701-2704, Dec 1977
71. Handmaker H, Leonards R: The bone scan in inflammatory osseous disease. *Semin Nucl Med* 6:95-105, Jan 1976
72. Russin LD, Staab EV: Unusual bone-scan findings in acute osteomyelitis: Case report. *J Nucl Med* 17:617-619, Jul 1976
73. Teates CD, Williamson BR: "Hot and cold" bone lesion in acute osteomyelitis. *AJR* 129:517-518, Sep 1977
74. Epreman BE, Perez LA: Imaging strategy in osteomyelitis. *Clin Nucl Med* 2:218-220, Jul 1977
75. Trackler RT, Miller KE, Sutherland DH, et al: Childhood pelvic osteomyelitis presenting as a "cold" lesion on bone scan: Case report. *J Nucl Med* 17:620-622, Jul 1976
76. Rinsky L, Goris ML, Schurman DJ, et al: ^{99m}Tc Technetium bone scanning in experimental osteomyelitis. *Clin Orthop* 128:361-366, Oct 1977
77. Citrin DL, McKillop JH: Atlas of Technetium Bone Scans. Philadelphia, London, Toronto, WB Saunders Co, 1978, pp 172-173
78. Goergen TG, Resnick D, Lomonaco A, et al: Radionuclide bone-scan abnormalities in leprosy: Case reports. *J Nucl Med* 17:788-790, Sep 1976
79. Waxman AD, Bryan D, Siemsen JK: Bone scanning in the drug abuse patient: Early detection of hematogenous osteomyelitis. *J Nucl Med* 14:647-650, Sep 1973
80. Danigelis JA, Fisher RL, Ozonoff MB, et al: ^{99m}Tc polyphosphate bone imaging in Legg-Perthes disease. *Radiology* 115:407-413, May 1975
81. Alavi A, McCloskey JR, Steinberg ME: Early detection of avascular necrosis of the femoral head by ^{99m}Tc diphosphonate bone scan: A preliminary report. *Clin Orthop* 127:137-141, Sep 1977
82. D'Ambrosia RD, Shoji H, Riggins RS, et al: Scintigraphy in the diagnosis of osteonecrosis. *Clin Orthop* 130:139-143, Jan-Feb 1978
83. Geslien GE, Thrall JH, Espinosa JL, et al: Early detection of stress fractures using ^{99m}Tc polyphosphate. *Radiology* 121:683-687, Dec 1976
84. Fordham EW, Ramachandran PC: Radionuclide imaging of osseous trauma. *Semin Nucl Med* 4:411-429, Oct 1974
85. Harcke HT: Bone imaging in infants and children: A review. *J Nucl Med* 19:324-329, Mar 1978
86. Bonte FJ, Parkey PW, Graham DK, et al: A new method for radionuclide imaging of myocardial infarct. *Radiology* 110:473-474, Feb 1974
87. Willerson JT, Parkey RW, Buja LM, et al: Are ^{99m}Tc -stannous pyrophosphate myocardial scintigrams clinically useful? *Clin Nucl Med* 2:137-145, Apr 1977
88. Grames GM, Jansen C, Carlsen EN, et al: The abnormal bone scan in intracranial lesions. *Radiology* 115:129-134, Apr 1975
89. Chaudhuri TK, Chaudhuri TK, Gulesserian HP, et al: Extraosseous noncalcified soft tissue uptake of ^{99m}Tc polyphosphate. *J Nucl Med* 15:1054-1056, Nov 1974
90. Garcia AC, Yeh SDJ, Benua RS: Accumulation of bone-seeking radionuclides in liver metastasis from colon carcinoma. *Clin Nucl Med* 2:265-269, Aug 1977
91. Vanek JA, Cook SA, Bukowski RM: Hepatic uptake of ^{99m}Tc 99m-labeled diphosphonate in amyloidosis: Case report. *J Nucl Med* 18:1086-1088, Nov 1977
92. Fratkin MJ: Hepatic uptake of bone seeking radiopharmaceuticals. *Clin Nucl Med* 2:286-287, Aug 1977
93. Berg GR, Kalisher L, Osmond JD, et al: ^{99m}Tc -diphosphonate concentration in primary breast carcinoma. *Radiology* 109:393-394, Nov 1973
94. McDougall IR, Pistenna DA: Concentration of ^{99m}Tc diphosphonate in breast tissue. *Radiology* 112:655-657, Sep 1974
95. Oren VD, Uszler JM: Liver metastases of oat cell carcinoma of the lung detected on ^{99m}Tc -diphosphonate bone scan. *Clin Nucl Med* 3:355-358, Sep 1978
96. Maher FT: Evaluation of renal and urinary tract abnormalities noted on scintiscans. *Mayo Clin Proc* 50:370-378, Jul 1975
97. Park CH, Glassman LM, Thomson NL, et al: Reliability of renal imaging obtained incidentally in ^{99m}Tc -polyphosphate bone scanning. *J Nucl Med* 14:534-536, Jul 1973
98. Vieras F, Boyd CM: Diagnostic value of renal imaging incidental to bone scintigraphy with ^{99m}Tc -phosphate compounds. *J Nucl Med* 16:1109-1114, Dec 1975
99. Mandel P, Saxe B, Spatz M: Urologic serendipity in whole body bone scanning. *Urology* 3:283-287, Mar 1974
100. Jackman SJ, Maher FT, Hattery RR: Detection of renal cell carcinoma with ^{99m}Tc polyphosphate imaging of bone—A case report. *Mayo Clin Proc* 49:297-299, May 1974
101. Singh BN, Ryerson TW, Kesela BA, et al: ^{99m}Tc -diphosphonate uptake in renal cell carcinoma. *Clin Nucl Med* 2:95-99, Mar 1977
102. Sham R, Sain A, Silver L, et al: Localization of ^{99m}Tc -phosphate compounds in renal tumours. *J Nucl Med* 18:311-312, Mar 1977
103. Lutrin CL, McDougall IR, Goris ML: Intense concentration of technetium-99m pyrophosphate in the kidneys of children treated with chemotherapeutic drugs for malignant disease. *Radiology* 128:165-167, Jul 1978
104. McDougall IR, Pistenna DA: Rib abnormality hidden by breast prosthesis. *J Nucl Med* 15:379-380 May 1974
105. Karelitz JR, Richards JB: Pseudophotopenic defect due to barium in the colon. *Clin Nucl Med* 3:414, Oct 1978
106. Croft BY, Teates CD: "Lunch syndrome," a bone-scanning artifact: Case report. *Clin Nucl Med* 3:137-138, Apr 1978