

Case reports

Cardiac tamponade in a case of meningococcal meningitis

PAUL GUÉRET, MAURICE BUCHALTER

From the Cardiology Department, Royal City of Dublin Hospital, Dublin, Ireland

SUMMARY A 17 year old girl developed cardiac tamponade during the course of a meningococcal meningeal illness. Pericardiectomy was eventually required to alleviate the tamponade.

Case report

The patient, a 17 year old girl, presented to another institution with a 36 hour history of headache and vomiting. On admission she was pyrexial and had pronounced photophobia and neck stiffness. Cardiac auscultation was normal. The clinical diagnosis of meningitis was confirmed when a lumbar puncture yielded cloudy cerebrospinal fluid containing no glucose, protein > 200 mg/dl, white cell count > 12 000 cells/ml. Staining showed gram negative intracellular diplococci, and culture confirmed the growth of *Neisseria meningitidis*.

Treatment with intravenous benzyl penicillin, one megaunit hourly, was started. The next day she became tachypnoeic and later complained of pleuritic chest pain. Auscultation showed a pleuropericardial rub. Electrocardiogram showed changes consistent with pericarditis. Echocardiography one day later showed a moderately large pericardial effusion without evidence of tamponade. White cell count was $14\,300 \times 10^9/l$ of which 90% were polymorphs. She was transferred to our unit for specialist care.

Forty eight hours after transfer her condition deteriorated and pronounced respiratory distress developed. Echocardiography showed enlargement of the pericardial effusion with tamponade, as demonstrated by right ventricular outflow tract collapse during diastole.

Pericardiocentesis produced 200 ml of turbid straw coloured fluid, containing abundant white cells, 50% of which were polymorphs and 50% lymphocytes. The fluid contained 100 mg/dl of protein. Gram stain and culture were negative. The patient improved considerably but only transiently. Thirty six hours later echocardiography again showed tam-

ponade, but on this occasion a large solid element could be seen impinging on the right ventricle (Figure). This was presumed to be thrombus secondary to aspiration trauma. The patient's condition deteriorated and white cell count was $23\,000 \times 10^9/l$.

A further pericardiocentesis was attempted, but it was impossible to aspirate sufficient fluid to alleviate the tamponade. In consultation with the cardiac surgeon pericardiectomy was deemed to be necessary.

At operation several very large fibrin clots were noted, compressing the right and left ventricles. More than 400 ml of sterile cloudy fluid was removed from a very fibrinous pericardial sac. The volume of the fibrin clots was estimated to be > 100 ml.

Postoperative recovery was uneventful and the patient was discharged two weeks later. There was no further complication at a follow up at four months.

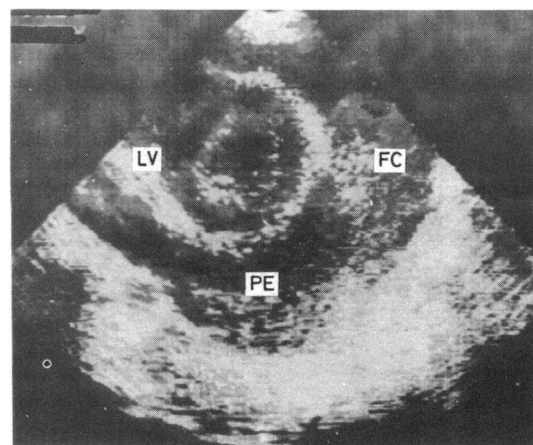

Figure Echocardiograph in parasternal short axis view showing large fibrin clot in pericardial effusion. LV, left ventricle; PE, pericardial effusion; FC, fibrin clot.

Discussion

Pericarditis complicating meningococcal infection has been well described. The reported incidence varies from <1%,^{1,2} to 4–6%,³ to as much as 19%,^{4,5} depending on the various criteria used. Cardiac tamponade as a complication of primary meningococcal pericardial infection is also well described, but review of published reports showed only five cases of tamponade caused by primary meningeal infection.^{3,4,6,7}

The effusion is commonly believed to be secondary to bacterial seeding of the pericardium. Herrick in 1918 who described 12 cases of pericarditis secondary to meningococcal meningitis found at least two cases with positive gram stain in the pericardial aspirate; indeed one of these cases had tamponade as well.³ Morse *et al*, however, believe that the effusion is likely to be secondary to an immunological hypersensitivity reaction.⁴

In our case, in view of the rapid onset of the effusion, the large number of white cells in the aspirate, and the fibrinous nature of the effusion and pericardium, we feel that bacterial seeding is likely to be the cause of the effusion.

Of the five previously described cases, one was not diagnosed until after death,³ the others were all

treated by pericardiocentesis, and two cases were also given steroids.^{6,7} The presence of fibrin clots and the failure of pericardiocentesis in our case led us to surgery. We believe this to be the first reported case of tamponade secondary to meningeal meningococcal infection that has required pericardiotomy.

References

- 1 Johnson M, Alvin A. A 12 year review of acute bacterial meningitis in Stockholm. *Scand J Infect Dis* 1971; 3: 141–9.
- 2 Hoyne AL, Browne RH. 727 meningococcal cases, an analysis. *Ann Intern Med* 1948; 28: 24–32.
- 3 Herrick WW. Meningococcal pericarditis with a report of 12 cases. *Med Clin North Am* 1918; 2: 411–26.
- 4 Morse JR, Ortesky MI, Hudson JA. Pericarditis as a complication of meningococcal pericarditis. *Ann Intern Med* 1971; 74: 212–7.
- 5 Laird WP, Nelson JD, Huffines FD. The frequency of pericardial effusion in bacterial meningitis. *Pediatrics* 1979; 63: 764–70.
- 6 Lukash WM. Massive pericardial effusion due to meningococcal meningitis. *JAMA* 1963; 185: 598–600.
- 7 Lebowitz WB, Nespole AJ. Purulent pericarditis complicating meningococcal meningitis. *Am J Dis Child* 1967; 113: 385–9.