

## Ultrastructural identification of folliculo-stellate cells in the pars distalis of the cat and dog pituitary gland\*

C. GIROD AND M. LHÉRITIER †

*Laboratoire d'Histologie-Embryologie, Faculté de Médecine Alexis Carrel,  
12 rue Guillaume Paradin, F—69372 Lyon, Cédex 08, France and*

*† Hazleton-Ift, Les Oncins, l'Arbresle, France*

(Accepted 9 May 1985)

### INTRODUCTION

In the last decade, considerable descriptive information on ultrastructural aspects of the mammalian pituitary pars distalis, especially in rodent species, has accumulated (reviewed by Girod, 1984). Relatively few papers, however, have dealt with the identification of cell types in the pars distalis of the cat and dog. Using tinctorial and/or histochemical methods, light microscopists have described various types of cell in the anterior lobe of the hypophysis in the cat (Dawson, 1946; Racadot & Herlant, 1956, 1958; Galgano & Della Corte, 1959; Della Corte, 1960; Racadot, 1961; Tavares de Sousa, 1961; Bade & Echave-Llanos, 1962; Heath, 1965; Amat, 1970; Girod, 1976) and the dog (Hartman, Fain & Wolfe, 1946; Goldberg & Chaikoff, 1952; Mikami & Ono, 1956; Purves & Griesbach, 1957; Wolfe, 1959; Carlon, 1967; Haase, 1967; Haase & Wächtler, 1968; Solcia, Capella & Vassallo, 1969; El Etreby & Tüshaus, 1973; El Etreby, Günzel & Wrobel, 1975; El Etreby & Fath El Bab, 1977; Attia, 1978; Attia & Zayed, 1979). More recently, immunocytochemical methods have been used to identify cell types in the adenohypophysis of the cat and dog (for review, see Girod, 1983). The present study of the pituitary gland has been undertaken in an attempt to establish the ultrastructural characteristics of folliculo-stellate cells in the cat and dog pars distalis.

### MATERIALS AND METHODS

Adult male and female domestic cats and Beagle dogs were used. Under Nembutal anaesthesia, pituitary glands were quickly removed and small fragments of the pars distalis were isolated.

Tissue fragments for electron microscopy were fixed in 2% glutaraldehyde in 0.2% sodium cacodylate buffer, pH 7.4, for 30 minutes to 2 hours at 4 °C. After washing in buffer overnight, they were postfixed in 1% osmium tetroxide in 0.1M cacodylate buffer. After washing in buffer (3 × 5 minutes) and dehydration in an ascending series of ethanol concentrations, specimens were embedded in Araldite. Ultrathin sections were prepared with a Reichert OMU-3 ultramicrotome and stained with uranyl acetate and lead citrate. They were examined and photographed using a Jeol JEM-7 electron microscope.

\* Reprint requests to Professor Girod.

## RESULTS

Comparison of the ultrastructural characteristics of folliculo-stellate cells in the anterior lobe of the cat and dog pituitary gland shows that there are features in common in addition to species-specific features.

*Common features*

Certain features were found which did not differ between the two sexes.

In general folliculo-stellate cells were always stellate; they were few in number and were intermingled with the endocrine cells. Long expanding cytoplasmic processes extended between some but not all granular cells of various types (somatotrophic, prolactin, 'corticotrophic' and glycoprotein secreting cells) without any special relationship to one cell or another. These processes could be very thin, only 20 nm in diameter. They reached the basal lamina which surrounded the cords of glandular cells and which separated them from the perivascular space; here the processes often enlarged to form 'end feet' or 'vascular feet' bordering the perivascular space. Two or more folliculo-stellate cells surrounded a small cavity, round or elongated in shape; in some sections, this cavity was reduced to a narrow pseudolumen; in such circumstances, interdigitations between neighbouring folliculo-stellate cells could be seen. A variable number of microvilli sectioned in various planes protruded into the follicular cavity. The latter was located in the centre of the cell cords in such a manner that no single granular cell marked the boundary of the cavity. Occasionally, isolated cilia sharing a 9+0 fibril pattern projected into the follicular cavity; in some cases transverse sections of cilia were seen in the cytoplasm.

A number of common cytological features were seen. The cytoplasm was always agranular. The nucleus was variable in shape: ovoid, elongated or sometimes slightly indented. Cytoplasmic organelles were poorly developed and sparsely distributed in the cytoplasm. The juxtanuclear Golgi complex was reduced to short saccules compactly arranged and surrounded by vesicles but showed no evidence of secretory granule formation. Mitochondria, generally round in shape, were scattered throughout the cytoplasm. Granular endoplasmic reticulum was limited to small isolated cisternae while the agranular endoplasmic reticulum was sparse; free ribosomes, polysomes, lysosome-like bodies and lipid droplets were randomly distributed in the cytoplasm and also within long expanding processes. The plasma membrane of neighbouring folliculo-stellate cells bounding a follicular cavity offered specialisations such as terminal bars (zonulae occludentes and zonulae adhaerentes) or desmosomes. Such membrane specialisations, however, were uncommon along cytoplasmic processes or between folliculo-stellate cells and granular cells.

---

Fig. 1. Folliculo-stellate cells in the cat pituitary gland. Portions of two such cells limit a follicular cavity, with some microvilli. The lumen of the cavity appears empty. Junctional complexes (*JC*) are present between the folliculo-stellate cells and also between them and a granular cell. In all Figures, folliculo-stellate cells are intermingled with granular cells.  $\times 9900$ .

Fig. 2. Folliculo-stellate cells in the cat pituitary. Three such cells limit a follicular cavity containing microvilli sectioned in various planes. There are junctional complexes (*JC*) between folliculo-stellate cells. In one cell, there is a small Golgi complex (*G*).  $\times 9900$ .

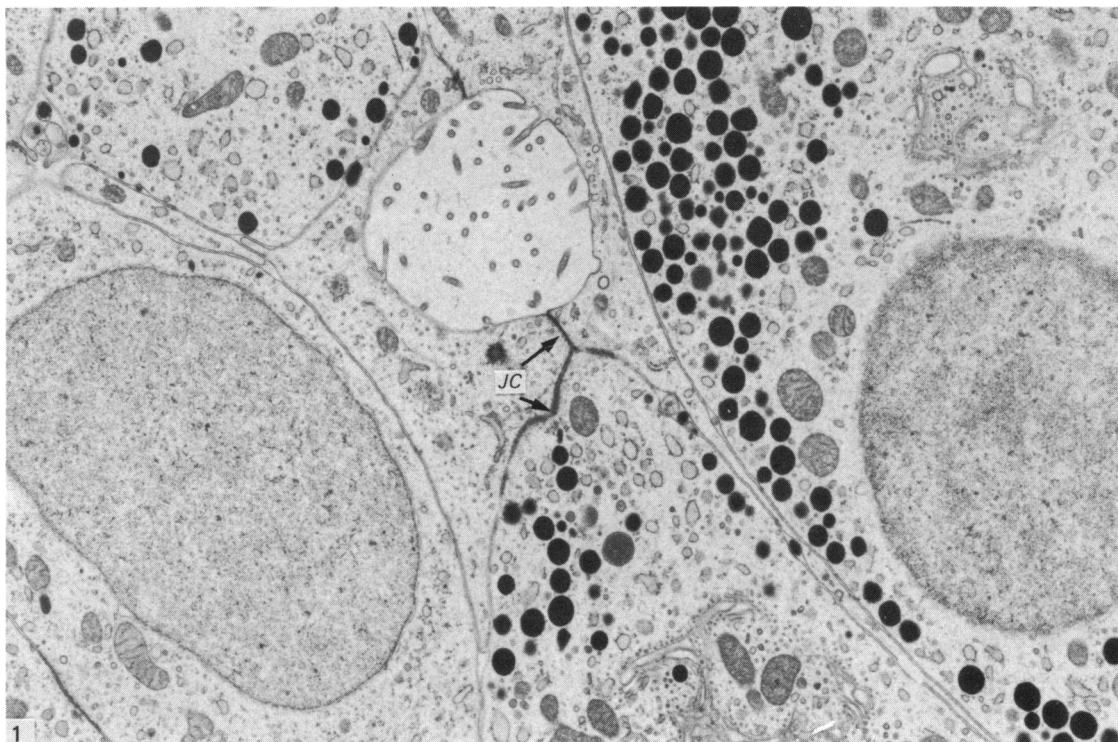

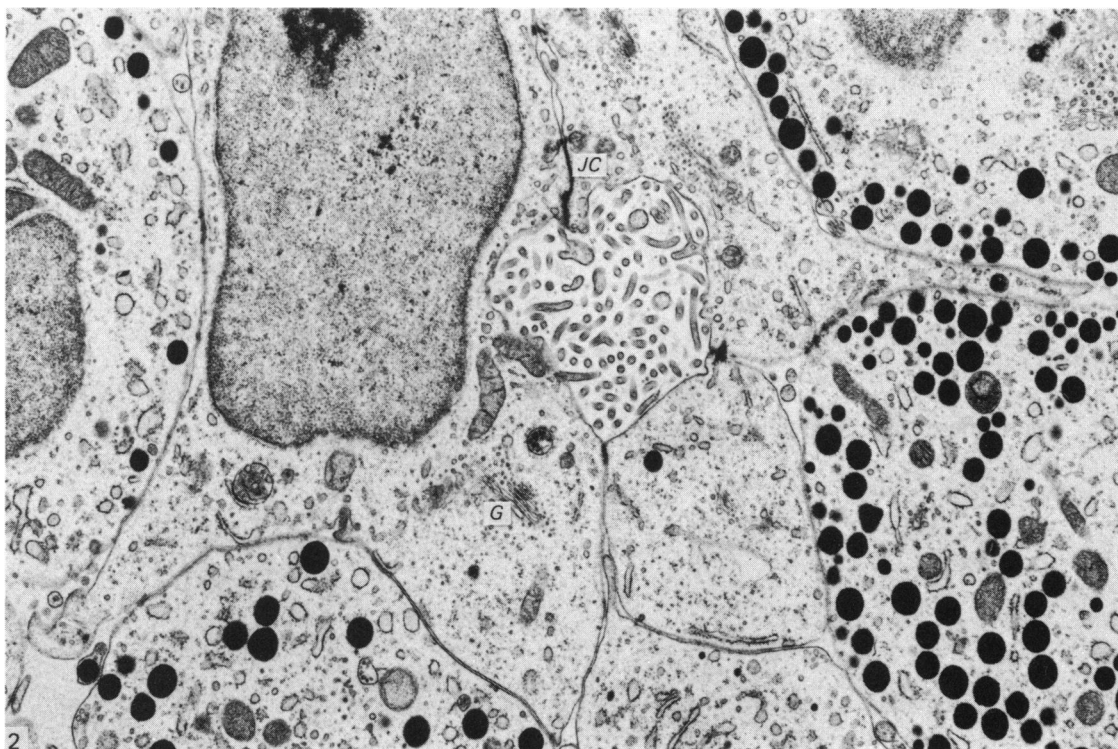

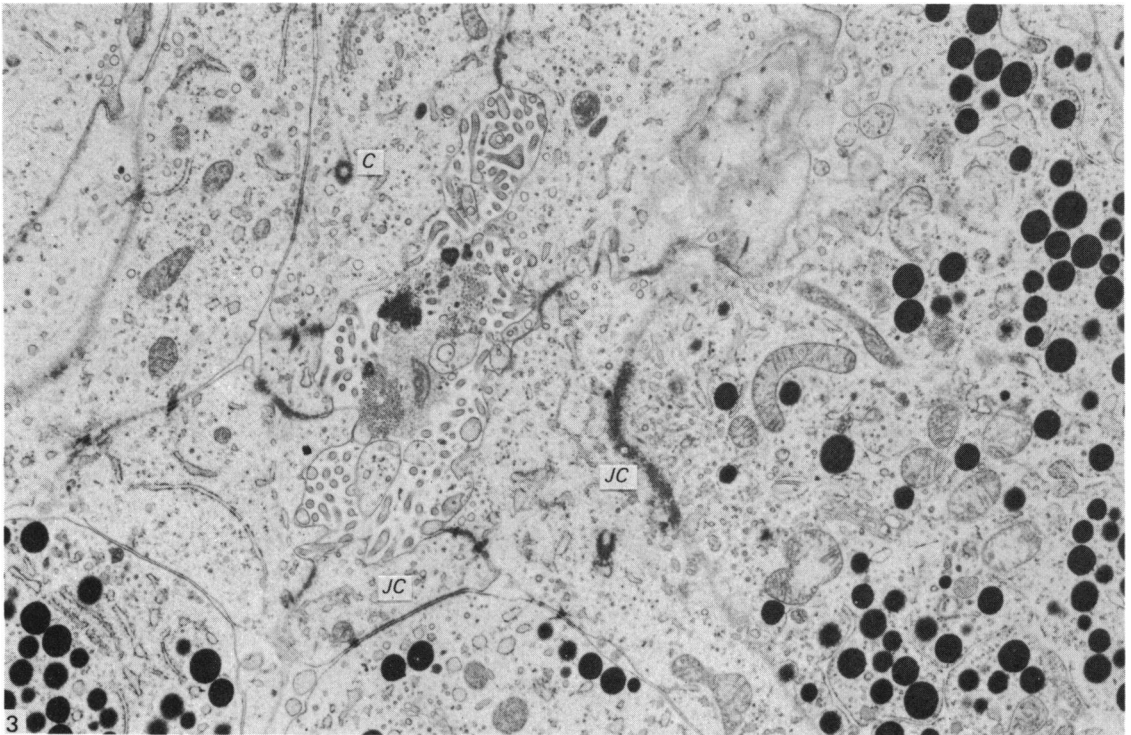

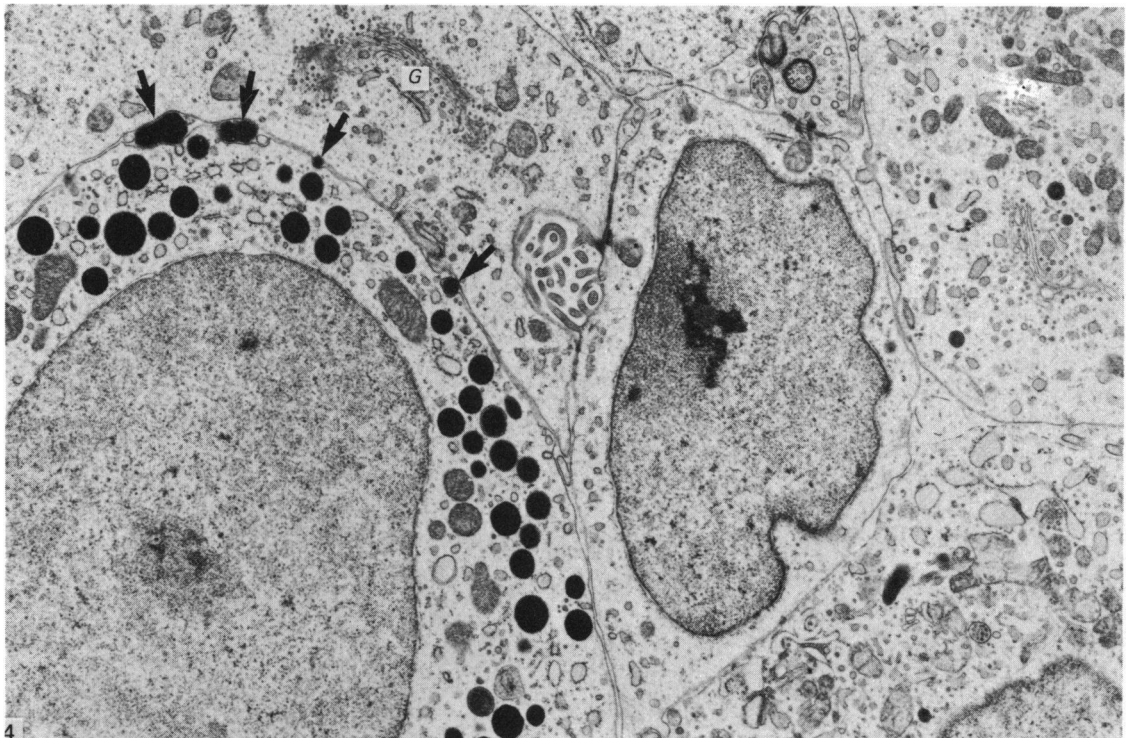

**Fig. 3.** Folliculo-stellate cells in the cat pituitary. An elongated follicular cavity with numerous microvilli. Junctional complexes (*JC*) occur between these cells and between this type of cell and granular cells. *C*, isolated centriole.  $\times 9900$ .

**Fig. 4.** Folliculo-stellate cells in the cat pituitary. A small portion of the follicular cavity containing microvilli. The nucleus is slightly indented and a Golgi complex (*G*) is seen. In the granular cell, note the presence of several examples of exocytosis (arrows).  $\times 9900$ .





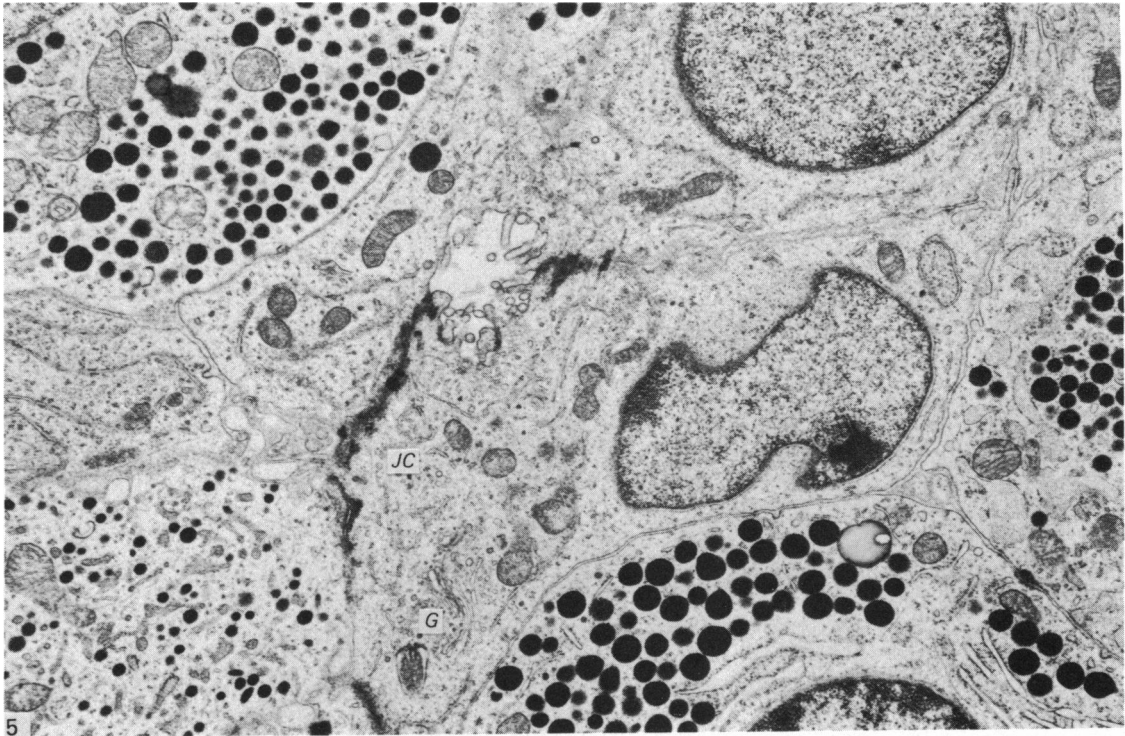

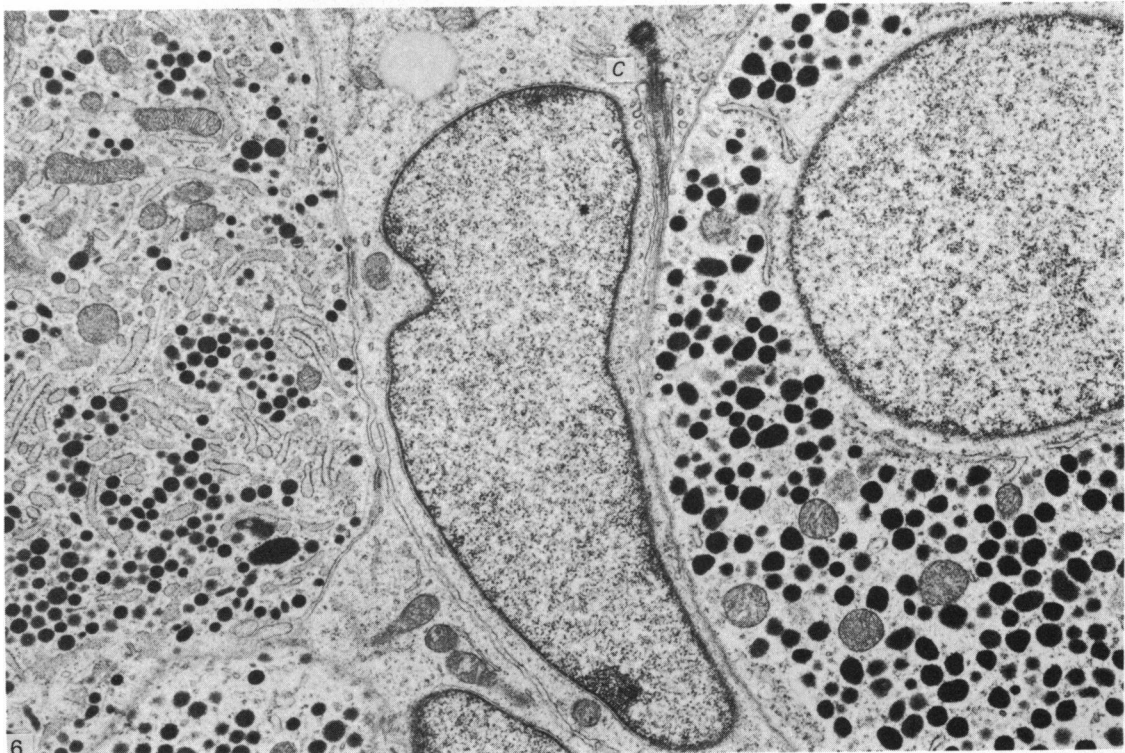

**Fig. 5.** Folliculo-stellate cells in the dog pituitary. A small follicular cavity containing microvilli. G, Golgi apparatus; JC, junctional complexes.  $\times 9900$ .

**Fig. 6.** Folliculo-stellate cells in the dog pituitary. A portion of the cell body containing an elongated nucleus. C, cilium with a basal corpuscle.  $\times 9900$ .



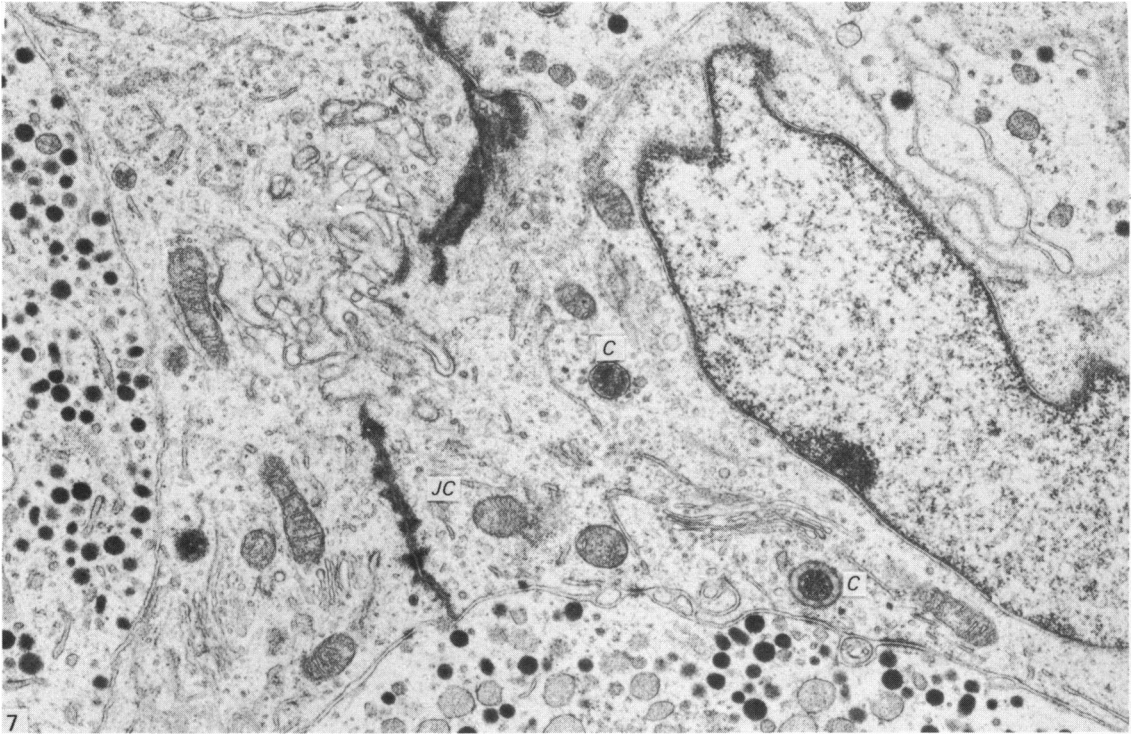

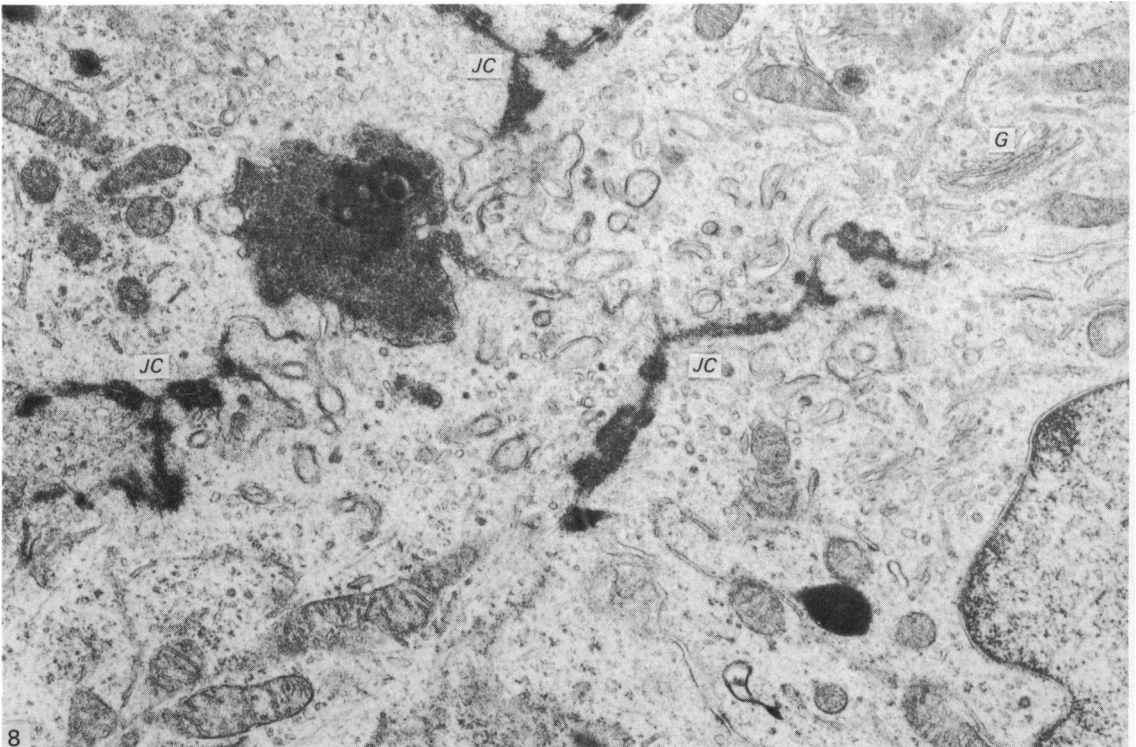

**Fig. 7.** Folliculo-stellate cells in the dog pituitary. A pseudolumen with cytoplasmic interdigitations in connection with a narrow cavity containing osmiophilic material. There are cross sections (C) of two isolated cilia (9+0) in the cytoplasm. JC, junctional complexes.  $\times 28\ 700$ .

**Fig. 8.** Folliculo-stellate cells in the dog pituitary. A larger follicular cavity containing osmiophilic material. JC, junctional complexes ; G, Golgi apparatus.  $\times 28\ 700$ .

### Particular features

Each species demonstrated particular features.

In the cat (Figs. 1–4) the follicular cavity was often round or elongated and contained numerous microvilli; the lumen of the cavity appeared empty.

In the dog (Figs. 5–8) the follicular cavity had a variable appearance: in some sections, it appeared large and contained an osmiophilic dense material, while in others the narrow lumen was limited by interdigitations between adjacent folliculo-stellate cells. Sometimes close connections between mitochondria and junctional complexes could be seen.

### DISCUSSION

The presence of folliculo-stellate cells in the anterior lobe of the pituitary gland has been reported in numerous vertebrate species (Girod & Lhéritier, 1981; Vila-Porcile & Olivier, 1984). Nevertheless, the ultrastructural identification of these cells in the cat and dog pituitary is poorly documented.

In the cat, these cells have been observed by Yoshida (1962, 1966) and by Olivier, Vila-Porcile, De Brye & Nouët (1971). According to Yoshida, the hypophysial anterior lobe contains agranular cells, so-called 'peculiar chromophobes', lining pseudo-follicles. Olivier *et al.* have reported that folliculo-stellate cells in the cat consist of a network of agranular cells, sometimes stellate shaped, with a prominent glycogen content and small, dense mitochondria; the follicular cavities, of variable size and shape, contain a colloid substance.

In dog, folliculo-stellate cells have been observed in control animals by Kagayami (1965), Gale (1972) and Nunez & Gershon (1981), and in spontaneous pituitary tumours associated with Cushing's disease by Capen & Koestner (1967) and Capen, Martin & Koestner (1967). The general features of these cells in the dog pars distalis are their stellate shape and long expanding cytoplasmic processes, and the follicular organisation. Dense material or colloid in the follicular cavity is generally observed. According to an isolated report by Nunez & Gershon (1981) paracrystalline structures showing a highly regular pattern of membranes with alternating light and dark squares can be seen limited to the granular endoplasmic reticulum.

While the ultrastructural characteristics of folliculo-stellate cells have been described in specimens of all classes of vertebrates, there is little information about the functional significance of this type of cell. Various hypotheses have been presented in recent reviews (Young, 1976; Girod & Lhéritier, 1981; Vila-Porcile & Olivier, 1984) to which reference may be made. The present structural observations contribute to the ultrastructural identification of folliculo-stellate cells in two mammalian species, but provide no argument in favour of one or other functional hypothesis. Therefore, future work must determine whether folliculo-stellate cells are supporting cells or cells with some other biological activity.

### SUMMARY

Ultrastructural features of folliculo-stellate cells of the anterior lobe of the pituitary gland have been described in the cat and dog. These cells are agranular and form the lining of tiny follicles into which microvilli project. Long expanding cytoplasmic processes are intermingled with granular cells of various types without special

relationships to one cell type or another. A few features are reported which are peculiar to each species. The results are compared with those previously described.

We wish to thank Mr Daniel Chabran and Mrs Mireille Raccurt for excellent technical assistance.

#### REFERENCES

- AMAT, P. (1970). Cytologie adénohypophysaire au cours du post-partum. *Bulletin de l'Association des anatomistes* **147**, 61–67.
- ATTIA, M. A. (1978). Modified tetrachrome staining technique for the adenohipophysis of dogs, rats and rabbits. *Archives of Toxicology* **40**, 295–301.
- ATTIA, M. A. & ZAYED, I. (1979). Cytological study on the anterior pituitary of Beagle bitches treated subcutaneously with progesterone for 13 weeks. *Archives of Toxicology* **42**, 147–157.
- BADE, E. G. & ECHAVE-LLANOS, J. M. (1962). Citología de la pars distalis de la hipófisis del gato. *Revista de la Sociedad argentina de biología* **38**, 184–200.
- CAPEN, C. C. & KOESTNER, A. (1967). Functional chromophobe adenomas of the canine adenohipophysis. An ultrastructural evaluation of a neoplasm of pituitary corticotrophs. *Pathologia veterinaria* **4**, 326–347.
- CAPEN, C. C., MARTIN, S. L. & KOESTNER, A. (1967). Neoplasms in the adenohipophysis of dogs. *Pathologia veterinaria* **4**, 301–325.
- CARLON, N. (1967). Cytologie du lobe antérieur de l'hypophyse du chien. *Zeitschrift für Zellforschung und mikroskopische Anatomie* **78**, 76–91.
- DAWSON, A. B. (1946). Some evidences of specific secretory activity of the anterior pituitary gland of the cat. *American Journal of Anatomy* **78**, 347–409.
- DELLA CORTE, F. (1960). Osservazioni istologiche sull'adenoipofisi di embrioni, di neonati e di soggetti giovani di gatto domestico. *Monitore zoologico italiano* **68** (suppl.), 295–299.
- EL ETREBY, M. F. & FATH EL BAB, M. R. (1977). Localization of gonadotrophic hormones in the dog pituitary gland. A study using immunoenzyme histochemistry and chemical staining. *Cell and Tissue Research* **183**, 167–175.
- EL ETREBY, M. F. & TÜSHAUS, U. (1973). Differentialfärbung zur Darstellung von Wachstumshormon und Prolaktin produzierenden Zellen des Hypophysenvorderlappens. *Histochemie* **33**, 121–127.
- EL ETREBY, M. F., GÜNZEL, P. & WROBEL, K.-H. (1975). Cytologische und immunenzymcytochemische Studien am Hypophysenvorderlappen der Beagle-Hündin während verschiedener Reproduktionsphasen. *Endokrinologie* **64**, 129–146.
- GALE, T. F. (1972). An electron microscopic study of the pars distalis of the dog adenohipophysis. *Zeitschrift für Anatomie und Entwicklungsgeschichte* **137**, 188–199.
- GALGANO, M. & DELLA CORTE, F. (1959). I tipi cellulari dell'adenoipofisi nel maschio di gatto domestico. *Bollettino di zoologia* **26**, 35–40.
- GIROD, C. (1976). Histochemistry of the adenohipophysis. In *Handbuch der Histochemie*, vol. VIII (suppl.), part 4 (ed. W. Graumann & K. Neumann), pp. 1–325. Stuttgart: G. Fischer Verlag.
- GIROD, C. (1983). Immunocytochemistry of the vertebrate adenohipophysis. In *Handbuch der Histochemie*, vol. VIII, part 5 (ed. W. Graumann & K. Neumann), pp. 1–536. Stuttgart: G. Fischer Verlag.
- GIROD, C. (1984). Fine structure of the pituitary pars distalis. In *Ultrastructure of Endocrine Cells and Tissues* (ed. P. M. Motta), pp. 12–28. Boston: Martinus Nijhoff.
- GIROD, C. & LHÉRITIER, M. (1981). Ultrastructure des cellules folliculostellaires de la pars distalis de l'hypophyse chez le *Spermophile* (*Citellus variegatus* Erxleben), le *Graphiure* (*Graphiurus murinus* Desmaret) et le *Hérissou* (*Erinaceus europaeus* Linnaeus). *General and Comparative Endocrinology* **43**, 105–122.
- GOLDBERG, R. C. & CHAIKOFF, I. L. (1952). On the occurrence of six cell types in the dog anterior pituitary. *Anatomical Record* **112**, 265–274.
- HAASE, E. (1967). Vergleichend makroskopische, quantitative, mikroskopische-anatomische sowie histochemische Untersuchungen am Hypophysen verschiedener Arten der Familie Canidae Gray 1821. *Zeitschrift für wissenschaftliche Zoologie* **176**, 1–121.
- HAASE, E. & WÄCHTLER, K. (1968). Histochemische Untersuchungen am Hypophysenvorderlappen von Caniden. *Zoologischer Anzeiger* **31** (suppl.), 172–176.
- HARTMANN, J. F., FAIR, W. R. & WOLFE, J. M. (1946). A cytological study of the anterior hypophysis of the dog with particular reference to the presence of a fourth cell type. *Anatomical Record* **95**, 11–27.
- HEATH, E. H. (1965). Application of the performic acid-alcian blue-periodic acid-Schiff orange G stain to sections of pituitary glands from domestic mammals. *American Journal of Veterinary Research* **26**, 368–373.
- KAGAYAMA, M. (1965). The follicular cell in the pars distalis of the dog pituitary gland: an electron microscope study. *Endocrinology* **77**, 1053–1060.



- MIKAMI, S. & ONO, K. (1956). Cytological studies on the dog anterior pituitary with special reference to its staining properties. *Reports of Agricultural Department of Iwate University* **2**, 440–448.
- NUNEZ, E. A. & GERSHON, M. D. (1981). Specific paracrystalline structures of rough endoplasmic reticulum in the follicular (stellate) cells of the dog adenohypophysis. *Cell and Tissue Research* **215**, 215–221.
- OLIVIER, L., VILA-PORCILE, E., DE BRYE, C. & NOUËT, J. C. (1971). Les cellules folliculaires du lobe antérieur de l'adénohypophyse du chat adulte. *Bulletin de l'Association des anatomistes* **152**, 814–815.
- PURVES, H. D. & GRIESBACH, W. E. (1957). A study on the cytology of the adenohypophysis of the dog. *Journal of Endocrinology* **14**, 361–370.
- RACADOT, J. (1961). Nouvelles recherches sur les types cellulaires du lobe antérieur de l'hypophyse du chat. *Comptes rendus de l'Association des anatomistes* **109**, 680–685.
- RACADOT, J. & HERLANT, M. (1956). Le lobe antérieur de l'hypophyse chez la chatte durant la gestation et l'allaitement. *Comptes rendus des séances de l'Académie des sciences* **243**, 1447–1449.
- RACADOT, J. & HERLANT, M. (1958). Les types cellulaires du lobe antérieur de l'hypophyse de la chatte au cours de la gestation et de la lactation. *Comptes rendus de l'Association des anatomistes* **100**, 905–910.
- SOLCIA, E., CAPELLA, C. & VASSALLO, G. (1969). Lead-haematoxylin as a stain for endocrine cells. Significance of staining and comparison with other selective methods. *Histochemie* **20**, 116–126.
- TAVARES DE SOUSA, A. (1961). Sur l'identification des deux types de cellules gonadotropes dans l'hypophyse du chat. *Anatomischer Anzeiger* **109**, 397–399.
- VILA-PORCILE, E. & OLIVIER, L. (1984). The problem of the folliculo-stellate cells in the pituitary gland. In *Ultrastructure of Endocrine Cells and Tissues* (ed. P. M. Motta), pp. 64–76. Boston: Martinus Nijhoff.
- WOLFE, J. M. (1959). Cytological and cytochemical characteristics of the cells of the anterior hypophysis of the dog. *Anatomical Record* **133**, 442.
- YOSHIDA, Y. (1962). Chromophobes in the mammalian anterior pituitary gland as revealed by the electron microscope. *IVth Congress, International Academy of Pathology (Zürich)*, pp. 76–78.
- YOSHIDA, Y. (1966). Electron microscopy of the anterior pituitary gland under normal and different experimental conditions. *Methods and Achievements in Experimental Pathology* **1**, 439–454.
- YOUNG, B. A. (1976). The agranular cells of the pituitary gland. *IRCS Journal of Medical Science* **4**, 1–3.