M9



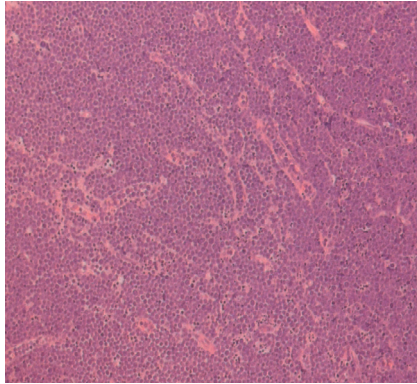

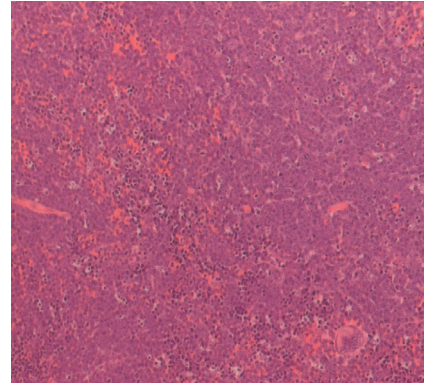

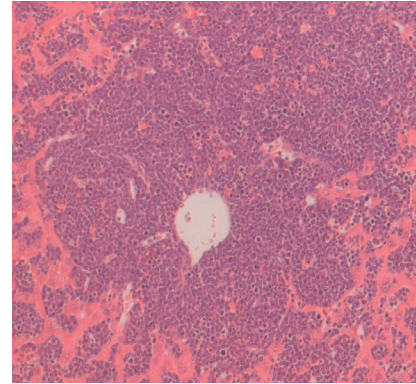

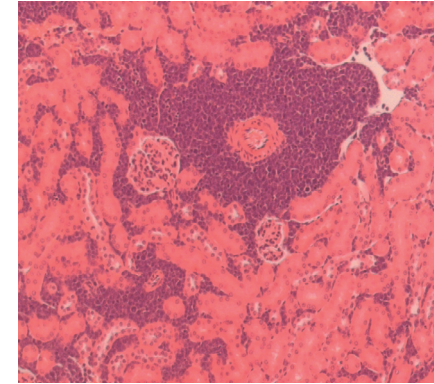

M21



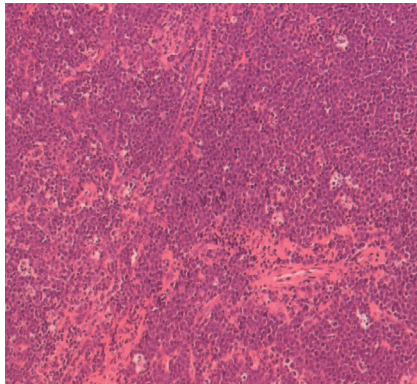

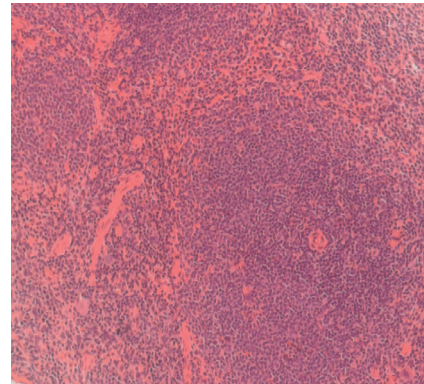

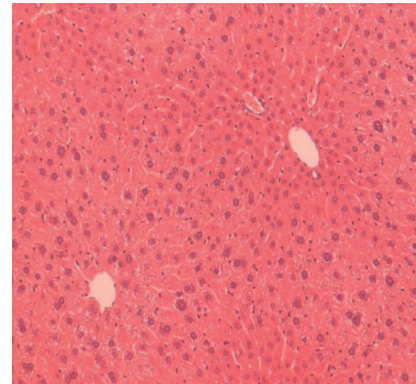

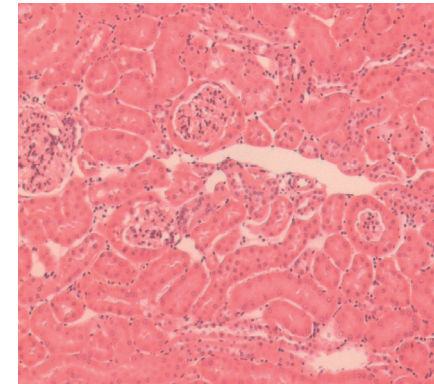

M6



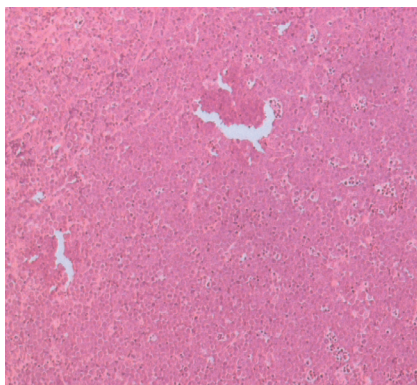

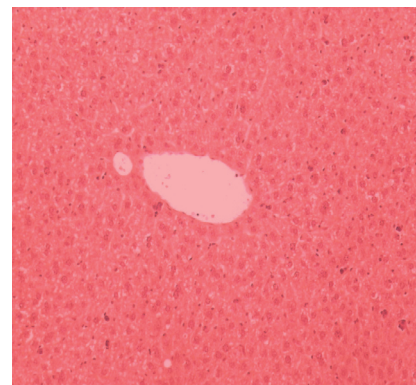

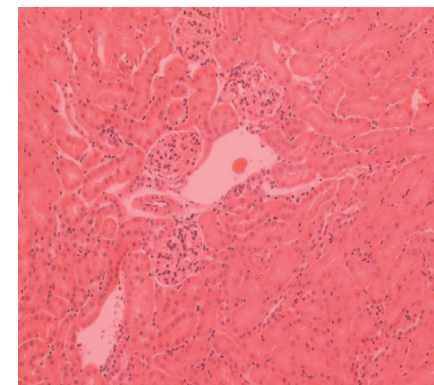

Thymus

Spleen

Liver

Kidney

Supplemental Figure S2

Histological characteristics of leukaemias in *Ews-ERG* invertebrate mice

Ews-ERG;Rag1-Cre mice (and *Ews-ERG* controls) were monitored for approximately 17 months. Individual mice were culled and post-mortem conducted when signs of ill health were observed. Leukaemia was established by various criteria (see Methods). Histological sections of tissues from mice with thymoma, illustrating three levels of severity of leukaemic infiltration. Tissues were fixed in 10% formalin and wax embedded, followed by sectioning and staining with H&E. Mouse M9 had the most severe phenotype, with thymus and spleen heavily disrupted by tumour cells and marked peri-vascular deposits of leukocytes in liver and kidney. Mouse M21 had severe alterations to thymus and spleen but little involvement of liver or kidney. M6 has the least severe phenotype, with only its thymus being involved with an abnormal structure.

Sections were 0.4µm thick and photographed at 400X times.