

# CASE REPORTS

Refer to: Weller MH: Bilateral eventration of the diaphragm. West J Med 124:415-419, May 1976

## Bilateral Eventration of the Diaphragm

MICHAEL H. WELLER, MD  
*Long Beach*

DIAPHRAGMATIC EVENTRATION REFERS to absence or deficiency of diaphragmatic muscle, with resultant elevation. Bilateral diaphragmatic eventration is uncommon, and the prognosis is usually poor. The purpose of this report is to describe three cases and to review the roentgenographic appearance of bilateral eventration and the literature.

### Reports of Cases

Case 1. A 2,180-gram boy was born at 37 weeks gestation after an otherwise uncomplicated pregnancy. There was immediate respiratory distress. The Apgar score was 1 and 4 at one and five minutes respectively. Following endotracheal intubation, high ventilatory pressures were required. No bowel sounds were heard in the chest. The abdomen was scaphoid. Diaphragmatic hernia was suspected.

Results of initial arterial blood gas analysis included oxygen pressure ( $\text{Po}_2$ ) of 49, an arterial carbon dioxide pressure ( $\text{Pco}_2$ ) of 52 and a pH of 7.10. Arterial oxygen saturation was 75 percent. On a roentgenogram of the chest, pronounced elevation of both hemidiaphragms was seen, consistent with bilateral eventration. The stomach was in normal position (Figure 1). Despite maximum respirator settings, an arterial  $\text{Po}_2$  above 50 could not be obtained. Right diaphragmatic plication was carried out at several hours of

age. Postoperatively, the right lung would not expand to fill the pleural space (Figure 2). The infant died at 19 hours of age. Findings on post-mortem examination confirmed elevation of both hemidiaphragms. Histologic examination of the diaphragm showed only collagen, with no muscle fibers. The lungs were hypoplastic and weighed a total of 10 grams. Microscopically, bronchi and alveolar ducts were seen, with only rare alveoli. Hyaline membranes lined many alveolar ducts. The vessels were thick and immature. Focal hemorrhage was present.

CASE 2. A 2,700-gram boy was born after a pregnancy complicated by mild polyhydramnios and premature rupture of membranes. The Apgar score was 5, both at birth and at three minutes. There was immediate grunting and cyanosis. Chest wall motion and lung ventilation were diminished, and there was obvious use of accessory respiratory muscles. Findings on arterial blood gas analysis showed a  $\text{Po}_2$  of 55, a  $\text{Pco}_2$  of 74 and a pH of 7.16. On radiographs of the chest, persistent right-sided diaphragmatic elevation was noted (Figure 3). Fluoroscopic examination showed restricted motion of both hemidiaphragms, but no para-

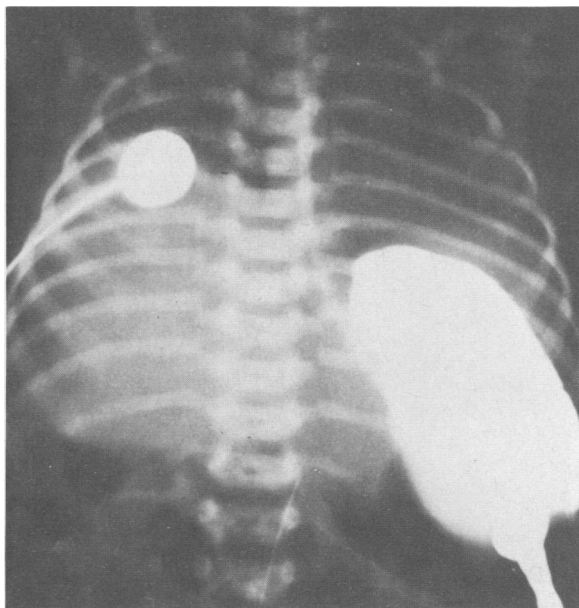

Figure 1.—(Case 1) Bilateral elevation of the diaphragm is present. The elevated dome of the left hemidiaphragm can be seen faintly just above the barium-filled fundus.

From the Department of Radiology, University Hospital, University of California, San Diego, School of Medicine, San Diego.

Submitted revised August 6, 1975.

Reprint requests to: Michael Weller, MD, Department of Radiology, Memorial Hospital Medical Center of Long Beach, P.O. Box 1428, Long Beach, CA 90801.

## CASE REPORTS

doxical motion. Progressive atelectasis of the left lower lobe occurred despite manual ventilation. On day 14, a right diaphragmatic plication was carried out with only mild initial improvement, and subsequent diaphragmatic elevation. The infant died on day 30. Results of postmortem examination showed bilateral diaphragmatic eventration, bilateral pneumonia and interstitial fibrosis. There was no pulmonary hypoplasia. Findings were within normal limits on histologic examination of the brain stem, spinal cord, peripheral nerve and skeletal muscle.

**CASE 3.** A 2,948-gram boy was born by cesarean section for nonprogressive labor and ruptured

membranes. Apgar scores were 3 and 5 at one and five minutes. Cyanosis, grunting, decreased thoracic excursion and decreased basilar breath sounds were noted. On arterial blood gas analysis, there was a  $PO_2$  of 59, a  $PCO_2$  reported at greater than 100 and a pH of 7.02. On a radiograph of the chest, elevation of both hemidiaphragms and bilateral lower lobe atelectasis were seen (Figure 4). The ribs and clavicles were thin, but there were no rib fractures. Skeletal survey disclosed overconstriction of the shafts of the tubular bones and diminished muscle bulk. Progressive central nervous system dysfunction occurred. A diagnosis of arthrogryposis multiplex congenita was made. Findings from a skeletal muscle biopsy were "compatible with neurogenic atrophy." The infant died at 15 days of age. On postmortem examination, bilateral eventration of the diaphragm was noted, worse on the right, which consisted mostly of fibrous tissue. The lungs weighed slightly less than normal and showed a mild lack of development of the periphery. Vessels and alveolar ducts extended to within two or three alveoli of the pleura. Skeletal muscle showed pronounced fibrous replacement. The brain stem, spinal cord and peripheral nerve were found to be normal.

## Discussion

Eventration refers to diaphragmatic elevation due to muscular deficiency. It is more often unilateral, and may present at any age.\* Unilateral

\*References 3-5,8,9,11-13,15,19-21,25-30,32,34,35



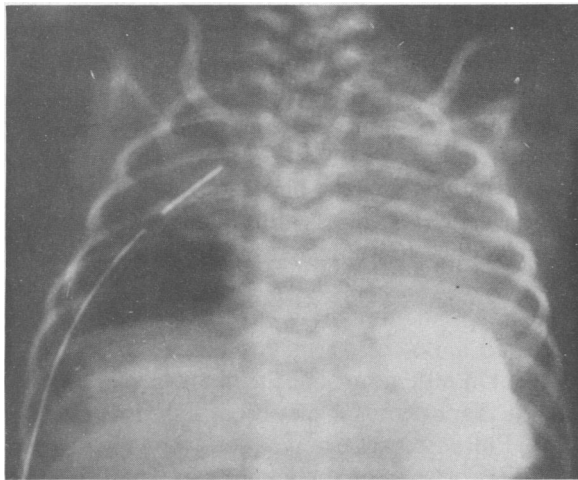

**Figure 2.**—(Case 1) Postoperative radiograph of the chest made following right diaphragmatic plication. There is failure of expansion of the hypoplastic right lung.



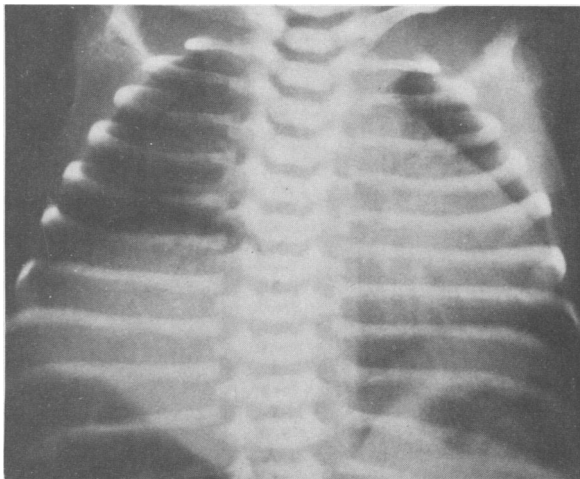

**Figure 3.**—(Case 2) Radiograph of the chest made during the first 24 hours of life showing elevation of the right hemidiaphragm. The left hemidiaphragm is not elevated but at autopsy was found to contain no muscle.



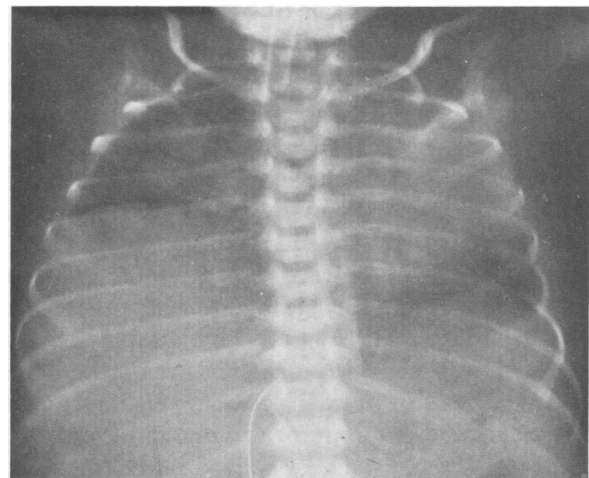

**Figure 4.**—(Case 3) Radiograph of the chest made at 12 hours of age shows right diaphragmatic elevation. On subsequent radiographs, left sided elevation was seen as well. There is atelectasis involving both lungs. The ribs and clavicles have a slender, poorly ossified appearance.

TABLE 1.—Review of Cases of Bilateral Eventration

Author(s)	Age	Sex	Onset of Symptoms	Symptoms	Radiologic Findings	Surgical Procedures	Pulmonary Hypoplasia	Comment
Landon <sup>19</sup> 1936	4 wks	Male	Birth	Cyanosis, dyspnea	Chest x-ray: elevation of right hemidiaphragm. Fluoroscope: diminished diaphragmatic excursion on the right; normal excursion on the left.	No	....	Died day 80. Autopsy: right hemidiaphragm-peripheral muscle only. Left hemidiaphragm central fibrous membrane without muscle. Anomalous right lung fissures.
Avnet <sup>1</sup> 1962	5 days	Male	Birth	Transient respiratory distress, cyanosis (but had meconium staining)	Bilateral anterior eventration (pneumoperitoneography)	No	....	Died age 6 weeks. Autopsy: Potter's facies. Multiple congenital anomalies. Cerebral toxoplasmosis. Bilateral anterior eventration.
	10 mos	Male	....	Asymptomatic	Bilateral anterior eventration (pneumoperitoneography)	No	....	No follow-up. Angiogram-coarctation aorta (mild)
Lundstrom and Allen <sup>22</sup> 1966	5 wks	?	....	Asymptomatic	Chest x-ray: elevation of left hemidiaphragm. Pneumoperitoneography: bilateral eventration	Yes; bilateral (staged)	....	Surgical findings: Diminished muscle anteriorly and laterally. ? absent spleen.
Firestone and Taybi <sup>14</sup> 1967	5 mos	?	5 mos.	Shortness of breath. Feeding difficulties	Bilateral anterior eventration (pneumoperitoneography)	Yes; bilateral	....	Died postoperatively. Autopsy: Bilateral anterior eventration, chronic pulmonary inflammation.
Wayne et al <sup>37</sup> 1973	3 days	Female	Birth	Labored respirations, mild cyanosis	X-ray film of chest: elevation of both hemidiaphragms. Bilateral pneumonia. Fluoroscope: diminished excursions of both hemidiaphragms	No	....	Died day 12. Autopsy: Congenital cytomegalovirus infection-urine and cerebrospinal fluid. Almost total aplasia of skeletal muscle of diaphragm with muscle fibers at periphery only. "Normal" phrenic nerves.
Briggs et al <sup>7</sup> 1973	2 hrs	Female	Birth	Respiratory distress, cyanosis	Elevation of right hemidiaphragm. "Small lungs," basal atelectasis	No	....	Died day 19. Autopsy: diaphragm shows no sign of muscle. Bilateral pulmonary hypoplasia. Congenital rubella.
Mellins et al <sup>24</sup> 1974	5 wks	Male	4 wks	Cyanosis, tachypnea	Bilateral anterior eventration	Yes	....	Died as 4 mos. Autopsy: eventration bilateral. Werdnig-Hoffmann disease.
	2 mos	Male	7 wks	Respiratory distress, cyanosis	Bilateral anterior eventration	Yes	....	Died at 5 mos. Autopsy: eventration bilateral. Werdnig-Hoffmann disease.
Weller 1975	Newborn	Male	Birth	Respiratory distress	Bilateral complete eventration	Yes	Yes	Died at 19 hours. Autopsy: No diaphragmatic muscle. Pronounced bilateral pulmonary hypoplasia.
	Newborn	Male	Birth	Respiratory distress, cyanosis	X-ray film of chest: elevation of both hemidiaphragms, right greater than left. Fluoroscope: diminished excursion bilaterally	Yes	....	Died at 1 mo. Autopsy: diaphragm contains no muscle on right, little muscle on left. Spinal cord, peripheral nerve normal.
	Newborn	Male	Birth	Respiratory distress, cyanosis	Bilateral complete eventration, basal atelectasis. Diminished peripheral muscle mass; thin gracile ribs and long bones	No	Mild	Died at 13 days. Clinical diagnosis: arthrogryposis multiplex congenita. Autopsy: absence of diaphragmatic muscle on right. Diminished muscle on left. Normal spinal cord, peripheral nerves. Atrophic muscles.

## CASE REPORTS

eventration is more common in males, and on the left side.<sup>11,19,20,27,30,32</sup> similar to diaphragmatic hernia. Respiratory distress is the usual presentation in the neonate.

Eventration is often confused with diaphragmatic hernia clinically and roentgenographically. The two may be impossible to differentiate surgically,<sup>6,11</sup> especially when abdominal contents are contained in a "sac" of parietal pleura and parietal peritoneum.<sup>18</sup> When eventration is present, there is an intermediate fibromuscular layer representing rudimentary diaphragm which may be difficult to identify. The clinical course is variable, and depends on the amount of diaphragmatic muscle and promptness of diaphragmatic plication. The prognosis in infants with unilateral eventration is guarded,<sup>3,19-21,25,26,35</sup> comparable to that of babies with acquired phrenic nerve paralysis.<sup>11,15-17,29,33</sup>

The details of the nine previous cases of bilateral eventration appear in Table 1. The three cases reported are similar in clinical and roentgenologic features. Respiratory distress and cyanosis began at birth. Diaphragmatic elevation was seen on radiographs of the chest. In two of the three infants, the right hemidiaphragm was more elevated than the left. Basal atelectasis was seen in two babies. Fluoroscopically, in the patient in Case 2 decreased diaphragmatic excursion bilaterally was seen. All three patients died, despite unilateral diaphragmatic plication in Cases 1 and 2. At post-mortem examination, the diaphragm in Case 1 was found to have no muscle. The diaphragm in Cases 2 and 3 showed no muscle on the right and diminished muscle on the left. Of additional interest in Case 3 is the clinical diagnosis of arthrogryposis multiplex congenita, and the muscle biopsy consistent with neurogenic atrophy.

The cause of death in this disorder is unclear. Pulmonary hypoplasia is not a consistent post-mortem finding. (Table 1). The lungs in Case 1 were severely hypoplastic. This baby had total absence of diaphragmatic muscle. There was no pulmonary hypoplasia in Case 2, and only mild hypoplasia in Case 3. With *partial* eventration, the cause of death is probably pneumonia, rather than pulmonary hypoplasia.

### Etiology

The cause of eventration is unknown. A defect in embryogenesis is suggested by the presence of eventration in newborns and the fetus<sup>2,23</sup> and oc-

currence of frequent coincident anomalies.\* Associated ipsilateral cephalad ectopia of the kidney,<sup>8</sup> and other abdominal organs,<sup>5,36</sup> similar to diaphragmatic hernia, support a defect in embryogenesis. The mechanism of muscularization of the primitive diaphragm is not clear. Diaphragmatic muscle may arise *in situ* from condensed mesenchyme.<sup>38</sup> Muscularization may also occur from posteriorly by invasion of cervical myotomes migrating with intact nerve supply.<sup>19,26,35</sup> If this process fails, absence of diaphragmatic muscle or incomplete anterior muscularization could result. Mechanical interference with bronchiolar differentiation could then eventuate in pulmonary hypoplasia. Finally, as the pleural spaces enlarge, chest wall muscle may contribute to muscular investment of the diaphragm.<sup>6</sup> Incomplete development of pleural spaces might lead to peripheral muscularization only, but cannot explain anterior eventration. Failure of myotome migration may lead to anterior eventration. Most patients with anterior muscle deficiency have been relatively asymptomatic, and have a longer survival.<sup>1,14,22,24,27,35</sup> In babies with early respiratory distress, there either is no diaphragmatic muscle or only peripheral muscle.<sup>13,19,20,25</sup> If failure of pleural "burrowing" is the responsible mechanism in these patients, pulmonary hypoplasia could be primary, rather than secondary.

Failure of peripheral nerve development may result in eventration.<sup>5</sup> The phrenic nerve has been noted to be absent,<sup>15</sup> small or normal in various reports.<sup>5,11,25,30,32</sup> Partial eventration occurs with arthrogryposis multiplex congenita,<sup>12</sup> and a disease in sheep, similar to human arthrogryposis, shows evidence of muscular aplasia of the diaphragm.<sup>2</sup> Two patients with bilateral anterior eventration subsequently died of central nervous system disease at five and seven months of age.<sup>24</sup> In Cases 2 and 3, the brain, cervical cord and peripheral nerves showed no evidence of anterior-horn cell disease. In Case 3, findings in a premortem skeletal muscle biopsy were "compatible with neurogenic atrophy."

Congenital infection has been linked with eventration. There are reports of associated congenital rubella,<sup>7</sup> cytomegalovirus infection<sup>37</sup> and cerebral toxoplasmosis.<sup>1</sup> Perhaps viral or parasitic infection in utero affects central or peripheral nervous development resulting in neurogenic atrophy of the diaphragm. Death may occur before development of peripheral muscle disease.

\*References 1,4,11,20,21,25,32,35

## CASE REPORTS

### Summary

The three cases reported are similar radiographically and confirm the uniformly dismal prognosis of bilateral eventration when symptoms are present at birth. The cause is probably a defect in embryogenesis, although the roles of central and peripheral diaphragmatic innervation, and of congenital infection are still unclear.

### REFERENCES

1. Avnet NL: Roentgenologic features of congenital bilateral anterior diaphragmatic eventration. *Am J Roentgen* 88:743-750, Oct 1962
2. Beck WC: Etiologic significance of eventration of the diaphragm. *Arch Surg* 60:1154-1160, Jun 1950
3. Berdon WE, Baker DH, Amoury R: The role of pulmonary hypoplasia in the prognosis of newborn infants with diaphragmatic hernia and eventration. *Am J Roentgen* 103:413-421, Jun 1968
4. Bisgard JD, Robertson GE: Congenital eventration of the diaphragm. Surgical management. *Am J Surg* 70:95-99, Oct 1945
5. Bovornkitti S, Kangsadal P, Sangvichien S, et al: Neurogenic muscular aplasia (eventration) of the diaphragm. *Am Rev Respir Dis* 82:876-880, Dec 1960
6. Bremer JL: The diaphragm and diaphragmatic hernia. *AMA Arch Pathol* 36:539-549, Dec 1943
7. Briggs VA, Reilly BJ, Loewig K: Lung hypoplasia and membranous diaphragm in the congenital rubella syndrome—A rare case. *J Can Assoc Radiol* 24:126-127, Jun 1973
8. Bulgrin JG, Holmes FH: Eventration of the diaphragm with high renal ectopia—A case report. *Radiology* 64:249-251, Feb 1955
9. Butsch WL, Leahy LJ: A technique for the surgical treatment of congenital eventration of the diaphragm in infancy. *J Thorac Surg* 20:968-973, Dec 1950
10. Carter RE, Waterston DJ, Aberdeen E: Hernia and eventration of the diaphragm in childhood. *Lancet* 1:656-659, 31 Mar 1962
11. Christensen P: Eventration of the diaphragm. *Thorax* 14:311-319, Dec 1959
12. Crastnopol P, Hochberg LA, Kroop IG: Surgical correction of eventration of diaphragm in patient with arthrogryposis. *AMA Arch Surg* 70:114-119, Jan 1955
13. DeBord, RA, Giunta EJ: Congenital eventration of the diaphragm. *J Thorac Surg* 31:731-736, Jun 1956
14. Firestone FN, Taybi H: Bilateral diaphragmatic eventration: demonstration by pneumoperitoneography. *Surgery* 62:954-957, Nov 1967
15. Garbaccio C, Gyepes MT, Fonkalsrud EW: Malfunction of the intact diaphragm in infants and children. *Arch Surg* 105:57-61, Jul 1972
16. Greene W, Hunt CE: Paralysis of the diaphragm (abst). *J Pediatr* 84:913-914, Jun 1974
17. Jewett TC Jr, Thomson NB Jr: Iatrogenic eventration of the diaphragm in infancy. *J Thorac Cardiovasc Surg* 48:861-866, Nov 1964
18. Kenigsberg K, Gwinn JL: The retained sac in repair of posterolateral diaphragmatic hernia in the newborn. *Surg* 57:894-897, June 1965
19. Landon JF: Eventration of the diaphragm. *J Pediatr* 8:593-599, May 1936
20. Laxdal OE, McDougall H, Mellin GW: Congenital eventration of the diaphragm. *N Engl J Med* 250:401-408, 11 Mar 1954
21. Lee SS: Congenital eventration of the diaphragm in infancy. *Nc Med J* 31:9-13, Jan 1970
22. Lundstrom CH, Allen RP: Bilateral congenital eventration of the diaphragm—Case report with roentgen manifestations. *AJR* 97:216-217, May 1966
23. Meckel JF: *In Zwanziger HL: De Hernia Diaphragmatica: Dessertatio Inauguralis Medico-Chirurgica*. 1819, Halae, p 26
24. Mellins RB, Mays AP, Gold AP, et al: Respiratory distress as the initial manifestation of Werdnig-Hoffman disease. *Pediatrics* 53:33-40, Jan 1974
25. Michelson E: Eventration of the diaphragm. *Surgery* 49:410-422, Mar 1961
26. Paris F, Blasco E, Canto A, et al: Diaphragmatic eventration in infants. *Thorax* 28:66-72, Jan 1973
27. Patra BS, Vyas PN, Upadhyay RH: Surgery in eventration of diaphragm. *Indian J Chest Dis* 15:226-232, Jul 1973
28. Sakula J: Congenital eventration of the right half of the diaphragm (specimen). *Proc R Soc Med* 33:629, Aug 1940
29. Sethi G, Reed WA: Diaphragmatic malfunction in neonates and infants. Diagnosis and treatment. *J Thorac Cardiovasc Surg* 62:138-143, Jul 1971
30. Shah-Mirany J, Schmitz GL, Watson RR: Eventration of the diaphragm. *Arch Surg* 96:844-850, May 1968
31. Smith BT: Isolated phrenic nerve palsy in the newborn. *Pediatrics* 49:449-451, Mar 1972
32. State D: The surgical correction of congenital eventration of the diaphragm in infancy. *Surgery* 25:461-468, Mar 1949
33. Stauffer UG, Rickham PP: Acquired eventration of the diaphragm in the newborn. *J Ped Surg* 7:635-640, Dec 1972
34. Stephenson RH, Hopkins WA: Volvulus of the stomach complicating eventration of the diaphragm—Report of a case. *Am J Gastro-enterol* 41:225-234, Mar 1964
35. Thomas TV: Congenital eventration of the diaphragm. (Collective Review). *Ann Thorac Surg* 10:180-192, Aug 1970
36. Thomas TV: Nonparalytic eventration of the diaphragm. *J Thorac Cardiovasc Surg* 55:586-593, Apr 1968
37. Wayne ER, Burrington JD, Meyers DN, et al: Bilateral eventration of the diaphragm in a neonate with congenital cytomegalic inclusion disease. *J Ped* 83:164-165, Jul 1973
38. Wells LJ: Development of human diaphragm and pleural sacs. *Contrib Embryol* (Nos. 231-41) 35:107-134, 1954

Refer to: Hirschfeld DS, Emilson BB: Mitral valve vegetation simulating left atrial myxoma. *West J Med* 124:419-423, May 1976

## Mitral Valve Vegetation Simulating Left Atrial Myxoma

DAVID S. HIRSCHFELD, MD

BIANKA B. EMILSON, Tech Eng (Sweden)  
San Francisco

THE ECHOCARDIOGRAPHIC appearance of vegetations in patients with endocarditis was first described by Dillon and associates in 1973.<sup>1</sup> Several subsequent reports have substantiated the important role of echocardiography in the diagnosis of endocarditis involving the aortic valve.<sup>2-4</sup> Considerably less has been written on the echocardiographic pattern of mitral valve vegetations. We recently saw a patient with mitral valve endocarditis in whom findings on an echocardiogram initially suggested the presence of a left atrial myxoma. The subsequent disappearance of the abnormal echoes concomitant with effective medical treatment of the endocarditis suggests that the mass of echoes noted represented a vegetation attached to the mitral valve.

From the Medical Service, San Francisco General Hospital, and the Department of Medicine, University of California, San Francisco.

Submitted July 18, 1975.

Reprint requests to: David S. Hirschfeld, MD, c/o Editorial Office, San Francisco General Hospital, 1001 Potrero Avenue, San Francisco, CA 94110.