



A novel approach for gingiva thickness measurements around lower anterior teeth by means of dental magnetic resonance imaging

Linda Schwarz¹ · Ewald Unger² · André Gahleitner³ · Xiaohui Rausch-Fan⁴ · Erwin Jonke¹

Received: 24 August 2023 / Accepted: 18 December 2023
© The Author(s) 2023

Abstract

Objective This diagnostic accuracy study aims to present the first measurements of gingiva thickness around lower anterior teeth using dental magnetic resonance imaging (MRI) and to compare these measurements with two established methods: (1) gingival phenotype assessment via periodontal probing, and (2) the superimposition of cone-beam computed tomography (CBCT) scans with intraoral scans of teeth and gums.

Materials and methods Ten patients with substantial orthodontic treatment need and anterior mandibular crowding were consecutively included in this clinical case series. After periodontal probing, each patient underwent a CBCT scan, an intraoral scan of the mandible, and an MRI investigation using a novel mandibula 15-channel dental coil.

Results The mean gingiva thickness was 0.72 mm measured on MRI and 0.97 mm measured on CBCT, with a mean difference between the measurement methods of 0.17 ± 0.27 mm ($p < 0.001$). Measurement agreement between the index tests (MRI and CBCT) and the clinical reference standard (probing) yielded an overall percent agreement of 64.94% and 47.02% for MRI and CBCT, respectively. Teeth with thin phenotypes were associated with lower soft tissue dimensions in both free (MRI: 0.56 mm vs. CBCT: 0.79 mm) and supracrestal gingiva (MRI: 0.75 mm vs. CBCT: 1.03 mm) when compared to those with thick phenotypes. However, only the measurements obtained from MRI scans showed statistically significant differences between the two phenotypes.

Conclusion Dental MRI successfully visualizes delicate structures like the gingiva in the anterior mandible and achieves a high correlation with superimposed CBCT scans, with clinically acceptable deviations.

Clinical relevance The present study helps to establish dental MRI as a radiation-free alternative to conventional radiographic methods.

Keywords MRI · Lower incisors · Gingival thickness · Orthodontic treatment · Gingival phenotype

Introduction

Understanding the role of gingiva thickness has increasingly gained the attention of researches in recent years, marking a notable shift from the focus on gingiva width, which has already been the subject of numerous investigations [1]. The characterization of gingiva morphology has introduced two main types: scalloped and thin or flat and thick gingiva [2]. In the event of inflammation or any other type of insult, the soft tissue in a thin phenotype responds with more inflammatory changes and an increased likelihood of gingival recession [3]. In the past, approaches to measuring gingiva thickness encompassed invasive methods such as transgingival insertion of an endodontic instrument [4, 5], a syringe [6], or caliper measurements after tooth extraction [7, 8] under local anesthesia. A minimally

✉ Linda Schwarz
linda.schwarz@meduniwien.ac.at

¹ Division of Orthodontics, University Clinic of Dentistry, Medical University of Vienna, Sensengasse 2a, 1090 Vienna, Austria

² Center for Medical Physics and Biomedical Engineering, Medical University of Vienna, Spitalgasse 23, 1090 Vienna, Austria

³ Department of Biomedical Imaging and Image-Guided Therapy, Medical University of Vienna, Spitalgasse 23, 1090 Vienna, Austria

⁴ Center of Clinical Research, University Clinic of Dentistry, Medical University of Vienna, Sensengasse 2a, 1090 Vienna, Austria

invasive method of visual inspection of the transparency of a periodontal probe through the sulcus emerged as an alternative, yielding satisfactory accuracy [7, 9]. However, this method's outcomes do not directly measure gingival thickness; they rather yield a dichotomous result that is susceptible to inter-observer and -operator variations [10].

Orthodontic treatment can inadvertently lead to dehiscence in the buccal bone plate due to unwanted proclination of the lower incisors in the course of initial orthodontic treatment [11]. This phenomenon is particularly pronounced in patients with thin gingiva phenotype [12]. This, in turn, increases the risk for gingival recessions, as they are normally preceded by inadequate alveolar bone support for the affected tooth. Lower incisors were found to be the most susceptible teeth to develop labial recessions [13]. Consequently, knowledge of both soft and hard tissue dimensions before onset of orthodontic treatment may therefore help to devise the best possible orthodontic treatment plan. Nonetheless, the impact of orthodontic treatment on the emergence of gingival recessions remains a subject of ongoing debate within the literature [13–15]. This might stem from the lack of prospective trials investigating tissue dimensions around the teeth during orthodontic treatment [13, 14], along with the uncertainty about diagnostic reliability of clinically relevant examinations [15].

Cone-beam computed tomography (CBCT) has emerged as a dependable tool for assessing hard tissue dimensions [16, 17]. However, the direct measurement of soft tissues presents challenges due to their adhesion to lips, cheeks, and tongue [18, 19], in addition to the CBCT's limitations in terms of resolution and contrast [20]. Recent research attempts have explored innovative techniques, including the use of lip retractors [21] and the superimposition of CBCT images onto intraoral scans to assess labial gingiva thickness [22, 23]. Nevertheless, a comprehensive evaluation of mandibular periodontal conditions utilizing this approach has not yet been undertaken [21, 23, 24]. Moreover, CBCT may not be ideal for follow-up examinations, especially in adolescents, due to concerns regarding radiation exposure. In contrast, magnetic resonance imaging (MRI) examinations provide excellent contrast for soft tissues; however, it lacks in capability to capture hard tissue signals [25]. Literature has already introduced the successful *in vivo* application of a dedicated dental coil for MRI applications [26–28]. Through the utilization of such coils and the optimization of MRI sequencing [29], the achievement of high resolution imaging for both soft and hard tissues becomes possible.

The primary objective of this consecutive controlled case series was to assess the potential of dental MRI for measurement of gingiva dimensions around the lower anterior teeth in patients with anterior crowding, and who are about to start orthodontic treatment. Furthermore, the study aimed

to compare these measurements with those derived from superimposed CBCT scans and from periodontal probing.

Materials and methods

Patients

The sample consisted of adolescent patients with substantial orthodontic treatment need and anterior mandibular crowding who were consecutively included in this prospective clinical case series. They were all about to undergo orthodontic therapy at the Department of Orthodontics of the University Clinic of Dentistry (Medical University of Vienna, Austria) between April 2022 and April 2023. The following inclusion criteria had to be met: 12–18 years of age, substantial orthodontic treatment need according to the Index of Orthodontic Treatment Need (IOTN) [30], anterior crowding in the mandible of > 3 mm, and fully erupted permanent teeth in the lower jaw. Exclusion criteria were history of claustrophobia, presence of gingival recessions, cranio-maxillofacial anomalies, and medication intake that influence the structure of periodontal structures. The patients and caregivers gave written informed consent for the MRI examinations and for publication of this case series, including accompanying images. The study protocol was conducted in accordance with the Declaration of Helsinki and was approved by the Ethics Committee of the Medical University of Vienna (EK Nr: 1654/2021).

Study protocol

The patients were scheduled for 3D imaging of the mandible using MRI, and CBCT at the Department of Radiology, University Clinic of Dentistry, Vienna, before application of the orthodontic appliance in the lower jaw. As a clinical reference test, visual inspection of the transparency of a periodontal probe (Marquis probe) through the sulcus was performed to assess the gingival phenotype [9]. Visibility of the probe (visible: thin phenotype or invisible: thick phenotype) was recorded. Finally, an intraoral scan of the mandible was conducted in the same appointment using an intraoral scanner (iTero 2, Align Technology, California).

MRI and CBCT acquisition

MRI examinations were performed using a 3 T MRI system (Magnetom Skyra, Siemens Healthcare GmbH, Germany) and a Mandibula 15-Ch Dental Coil (Noras MRI products GmbH, Germany). The patients were examined with lips and tongue in a resting position. A cotton gauze was inserted in the anterior region of the lower vestibule without pressure for retraction of the lower lip. A PD weighted sequence with

fat suppression was applied. Sequence parameters were: 2D sequence, 150 mm FoV read, 142 degrees flip angle, 46 sections, time of acquisition 5:58 min, base resolution 320, and low SAR RF pulse type (Fig. 1).

CBCT examinations were performed using a 3D Accuitomo imaging system (3D Accuitomo, J.Morita Corporation, Japan). The volume was restricted to 40×40 mm, and the settings were as follows: 90 kV, 7 mA, scan time 10.5 s, voxel size 0.8/0.8/0.8 mm.

MRI and CBCT measurements

After clinical assessment of periodontal phenotypes by probing, the two index tests were conducted: the thickness of gingiva at different apico-coronal levels was measured on superimposed CBCT and MRI scans to establish mean values for lower incisors in thick and thin gingival phenotypes. Image reconstruction of both MRI and CBCT scans for visual analysis was performed using Mimics

Innovation Suite (Materialise, Belgium). All image reconstruction steps and all the measurements were done by the same examiner (L.S.). To allow for measurements of soft tissues on CBCT scans, the DICOM-data of the radiographic examination was superimposed with the stereolithography (STL-)file of the corresponding intraoral scan by using Mimics Innovation Suite (Fig. 2b). For superimposition, the hard tissues in the CBCT scan (i.e., bones, teeth) were reconstructed using the segmentation tools in Mimics. This segmentation process was achieved by creating a “mask” from the DICOM data using the CBCT threshold setting for enamel suggested by the software. By doing this, a 3D visualization of the CBCT dataset was created (Fig. 3), and the 3D model of the intraoral scan was manually moved to align with the mask. Then, detailed aligning was achieved using the global alignment tool of the software.

Axial, coronal, and sagittal planes were rotated to match the inclination, angulation, and rotation of the anterior

Fig. 1 Example of a patient right before image acquisition. The dental mandibular coil is not yet fully adjusted around the patient's head

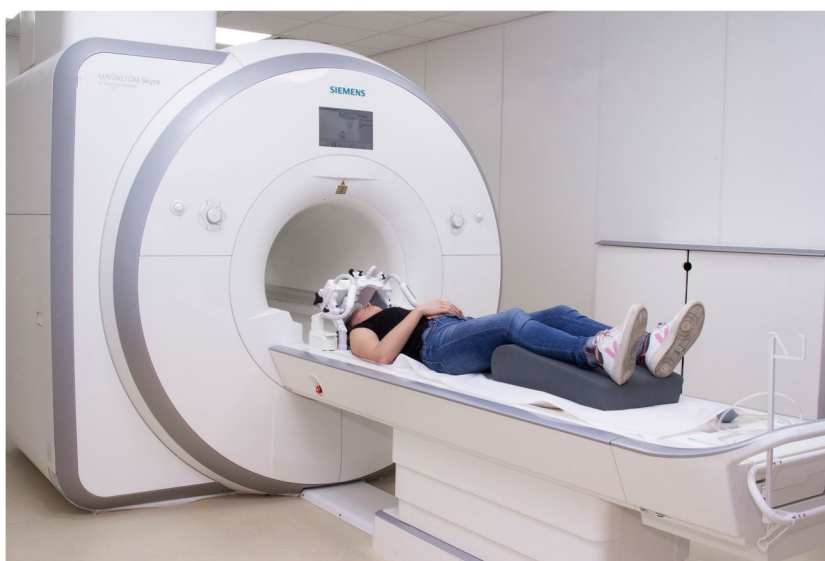

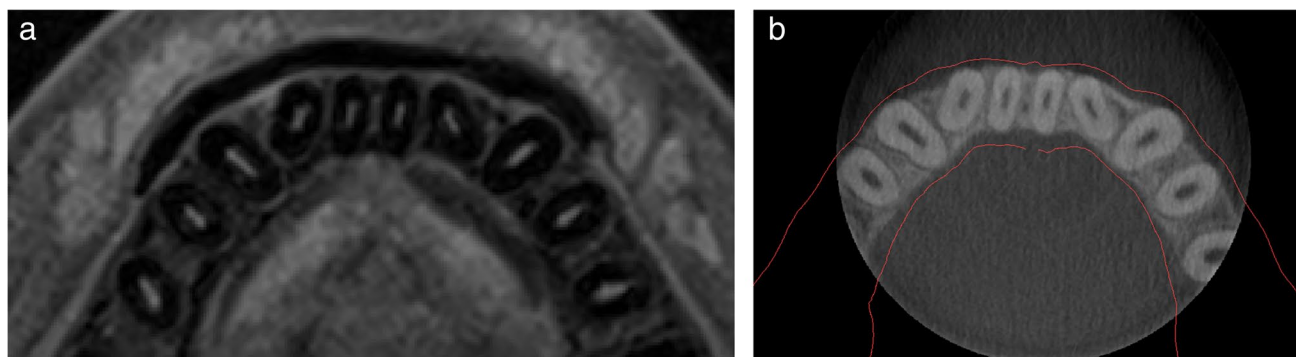

Fig. 2 Example of analyzed image datasets: **a** horizontal plane of MRI; **b** horizontal plane of superimposed CBCT/intraoral scan of the same patient

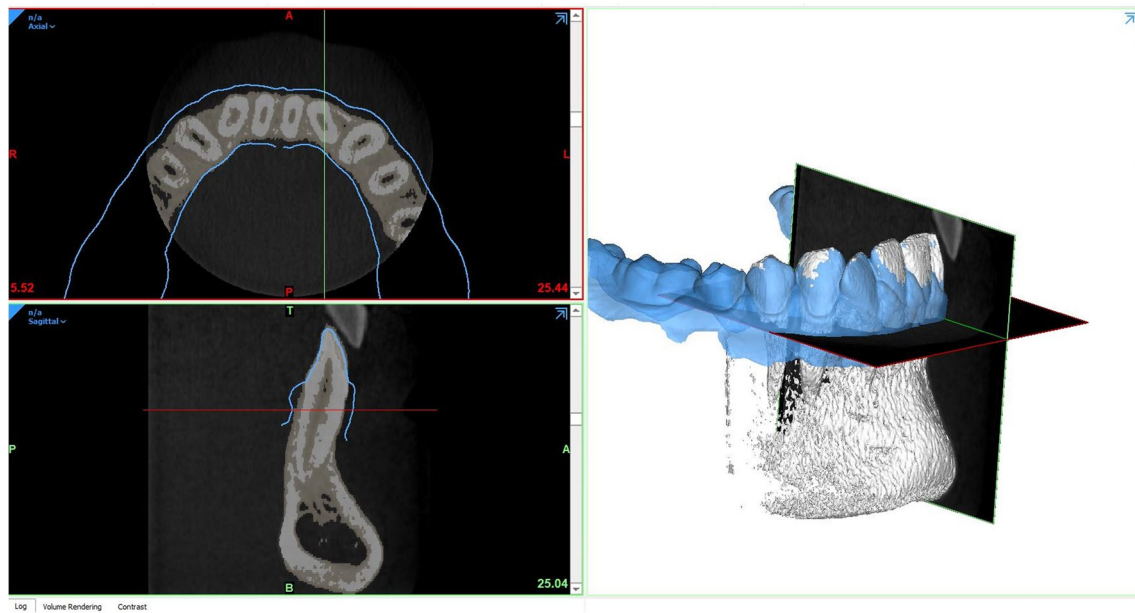

Fig. 3 Representative example of the superimposition of an intraoral scan (blue color) with the CBCT dataset in Materialize Mimics after the creation of a 3D reconstruction from the DICOM data

teeth. Measurements were taken perpendicularly to the long axis of the tooth (Fig. 4).

The following parameters were chosen for measurement:

- free gingiva (1 mm below gingival margin)
- supracrestal gingiva (1 mm above alveolar crest)
- crestal gingiva (1 mm below alveolar crest)

Six dentogingival units (canine – canine) per MRI were examined, making a total of 18 measurements per MRI/CBCT. To assess intra-rater reliability, five MRI scans were measured twice in a random order 2 months after the first measurements by the same examiner (L.S.).

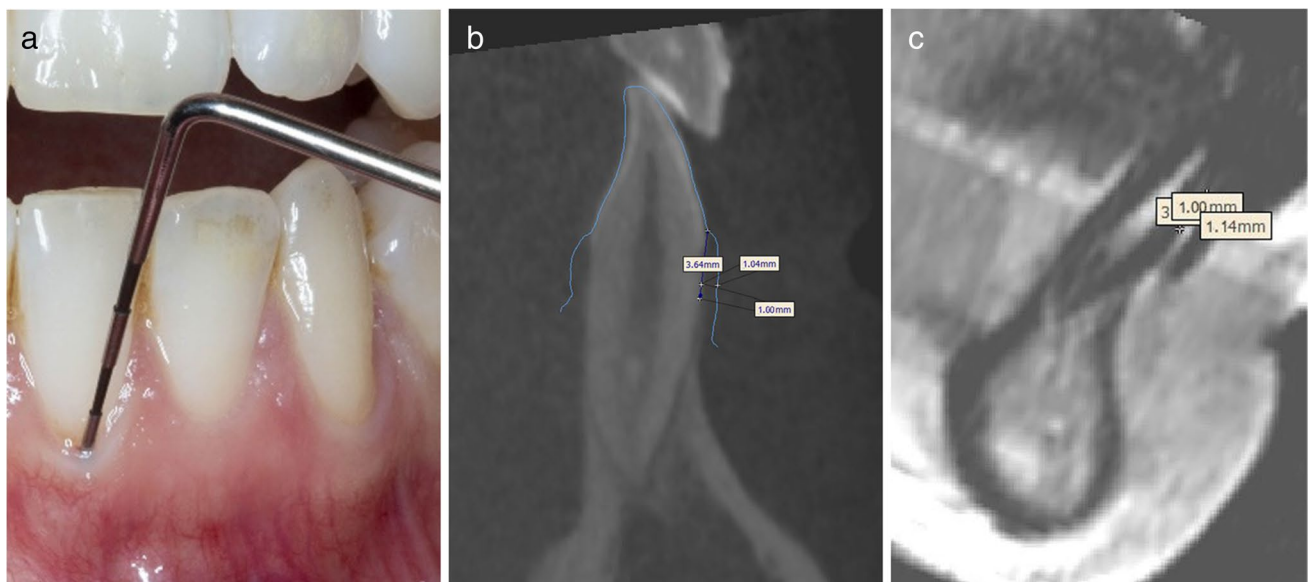

Fig. 4 Representative examples of the three measurement methods: **a** periodontal probing of the gingival sulcus to assess probe transparency, **b** sagittal section through the axis of the lower left incisor with

supracrestal measurement of the gingival thickness, **c** sagittal section through axis of the lower left incisor with supracrestal measurement of the gingival thickness

Statistical analysis

Descriptive statistics were used to present soft tissue dimensions. All data were analyzed using SPSS version 25.0 (IBM Corporation, Armonk, NY). An evaluation of data distribution was conducted by visually inspecting histograms and applying the Kolmogorov–Smirnov-test. Pairwise *t* tests were performed to compare the differences between measurements obtained from MRI and CBCT scans, and Mann–Whitney *U* testing was performed to compare gingival dimensions between thick and thin phenotypes. For subgroup analysis, a log-transformation approach was employed to achieve a normal distribution of the data. Reported *p* values refer to *t* tests performed post log-transformation, whereas mean values and standard deviations were back-transformed to facilitate more comprehensive interpretation. For subgroup analysis of tooth types (canine, lateral incisor, and central incisor), mean values for left and right teeth were calculated. Intra-rater reliability was estimated through the computation of the intraclass correlation coefficient (ICC), which was applied to evaluate the thickness measurements of free, supracrestal, and subcrestal gingiva. Statistical analysis for measurement agreements between the index tests (MRI and superimposed CBCT) and the clinical reference standard (periodontal probing) was performed by calculating Overall Percent Agreement (OPA, overall agreement between both index tests and the reference), Negative Percent Agreement (NPA, agreement between thick phenotypes), and Positive Percent Agreement (PPA, agreement between thin phenotypes). The cutoff value of 0.8 mm was chosen to distinguish between thin and thick phenotypes on MRI and CBCT measurements.

Results

Ten patients (five male, five female) with a mean age of 14.21 ± 1.82 years were included. Forty-three out of 60 teeth were classified as thin gingival phenotype via periodontal probing. Due to movement artifacts, one MRI dataset could not be used for further analysis, and the dataset had to be excluded. In total, 144 measurements from nine patients on MRI and 151 measurements on superimposed CBCT scans were taken (Table 1). ICC yielded a good intra-class correlation of 0.837 of average measures (95% CI: 0.752–0.892).

Difference between MRI and CBCT measurements

Measurements obtained from superimposed CBCT scans consistently reached higher values when compared to corresponding measurements obtained from MRI, as demonstrated in Tables 2 and 3. As depicted in Table 2, the thickness of the gingiva was lowest in the free gingiva region

Table 1 Case summary

| | | Teeth | Measurements (missing values) ¹ |
|------|-----------------|-------|--|
| MRI | Central incisor | 18 | 50 (4) |
| | Lateral incisor | 18 | 49 (5) |
| | Canine | 18 | 45 (9) |
| CBCT | Central incisor | 18 | 53 (1) |
| | Lateral incisor | 18 | 52 (2) |
| | Canine | 17 | 46 (8) |

¹Cases were considered missing values when the tissue borders were not clearly visible

(0.62 mm on MRI and 0.85 mm on CBCT, $p < 0.001$), while the highest mean value was observed in the supracrestal gingiva (0.85 mm on MRI and 1.10 mm on CBCT, $p < 0.001$). The mean difference between measurements taken from MRI and superimposed CBCT scans accounted for 0.17 ± 0.27 mm and was statistically significant (Table 2, $p < 0.001$). Within the free gingiva region, measurements around each of the three tooth types (central incisor, lateral incisor, and canine) exhibited significant differences between MRI and CBCT (Table 3). The mean differences in free gingiva thickness measurements were 0.16 mm for central incisors ($p < 0.001$), 0.20 mm for lateral incisors ($p = 0.028$), and 0.15 mm around canines ($p = 0.042$). The most pronounced difference in the supracrestal gingiva was observed around lateral incisors with a difference of 0.24 mm ($p = 0.024$). Overall, both the highest and smallest differences, while lacking statistical significance, were measured in the subcrestal region, accounting for 0.087 mm around lateral incisors ($p = 0.333$) and for 0.26 mm around canines ($p = 0.155$), as presented in Table 3.

The Bland–Altman plot (Fig. 5) showed that the mean bias between MRI and CBCT measurements was -0.17 ± 0.27 mm, and the limits of agreement were -0.69 and 0.35 . This indicates good agreement between the two methods of measurement, but with a trend towards greater dimensions on CBCT measurements.

Thin vs. thick phenotypes

Thin and thick gingival phenotypes, as assessed by periodontal probing, demonstrated a correlation with the corresponding measurements of the free and supracrestal gingiva obtained from MRI scans (as shown in Table 4). For teeth, where periodontal probing indicated thin gingival phenotypes (meaning the periodontal probe was visible through the periodontal sulcus), a statistically significant difference in gingival dimensions was seen in comparison to teeth with thick phenotypes. Specifically, within the free gingiva region, thin phenotypes exhibited a mean gingiva thickness

Table 2 Mean thickness (mm) of gingiva measured at different apico-coronal levels on MRI and superimposed CBCT

| | MRI (N) | CBCT (N) | Mean Difference ^o (N) | <i>p</i> value |
|----------------------|-------------------|-------------------|----------------------------------|----------------|
| Free gingiva | 0.62 ± 0.65 (54) | 0.85 ± 0.32 (53) | 0.17 ± 0.21 (53) | < 0.001* |
| Supracrestal gingiva | 0.85 ± 0.67 (47) | 1.10 ± 0.33 (52) | 0.19 ± 0.30 (47) | < 0.001* |
| Subcrestal gingiva | 0.73 ± 0.73 (43) | 0.95 ± 0.29 (46) | 0.14 ± 0.29 (39) | 0.005* |
| All | 0.72 ± 0.67 (144) | 0.97 ± 0.29 (151) | 0.17 ± 0.27 (139) | < 0.001* |

^o “Difference” refers to the mean difference in gingiva thickness between corresponding measurements obtained from superimposed CBCT scans and MRI scans. Positive values indicate a greater thickness measured on CBCT, while negative values indicate a greater thickness measured on MRI

**p* values < 0.05 are considered statistically significant

Table 3 Mean difference of gingiva thickness measurements (mm) obtained from superimposed CBCT scans and MRI scans depending on region and tooth type

| Region | Tooth type (N) | Mean difference ^o | <i>p</i> value |
|----------------------|----------------------|------------------------------|----------------|
| Free gingiva | Central incisor (18) | 0.16 ± 0.16 | < 0.001* |
| | Lateral incisor (18) | 0.20 ± 0.26 | 0.028* |
| | Canine (17) | 0.15 ± 0.20 | 0.042* |
| Supracrestal gingiva | Central incisor (16) | 0.16 ± 0.32 | 0.219 |
| | Lateral incisor (16) | 0.24 ± 0.26 | 0.024* |
| | Canine (14) | 0.20 ± 0.35 | 0.224 |
| Subcrestal gingiva | Central incisor (16) | 0.12 ± 0.26 | 0.172 |
| | Lateral incisor (14) | 0.087 ± 0.32 | 0.333 |
| | Canine (9) | 0.26 ± 0.30 | 0.155 |

Bonferroni-Holm correction was applied for multiple testing

^o “Difference” refers to the mean difference in gingiva thickness between corresponding measurements obtained from superimposed CBCT scans and MRI scans. Positive values indicate a greater thickness measured on CBCT, while negative values indicate a greater thickness measured on MRI

**p* values < 0.05 are considered statistically significant

of 0.56 mm, while thick phenotypes displayed a thickness of 0.82 mm ($p=0.030$). In the supracrestal gingiva region, thin phenotypes had a mean gingiva thickness of 0.75 mm, whereas thick phenotypes exhibited a thickness of 1.11 mm ($p=0.012$). However, no statistically significant association was observed between measurements obtained from superimposed CBCT scans and the phenotypes assessed through periodontal probing. Specifically, thin gingival phenotypes exhibited a free gingiva thickness of 0.79 mm on CBCT scans, while thick phenotypes displayed a thickness of 1.02 mm ($p=0.14$). Likewise, in the region of the supracrestal gingiva, thin phenotypes showed a thickness of 1.03 mm, whereas thick phenotypes had a thickness of 1.26 mm ($p=0.141$). Furthermore, dimensions of the subgingival gingiva did not demonstrate a significant correlation with gingival phenotypes, both in the MRI and superimposed CBCT scans.

The calculation of measurement agreement (Table 5) showed a higher overall agreement between MRI measurements and periodontal probing (OPA 64.94%) compared to CBCT measurements (47.02%). Measurement agreement between periodontal probing and CBCT or MRI measurements varied considerably depending on the region of

Fig. 5 Agreement between MRI and CBCT measurements (Bland–Altman plot)

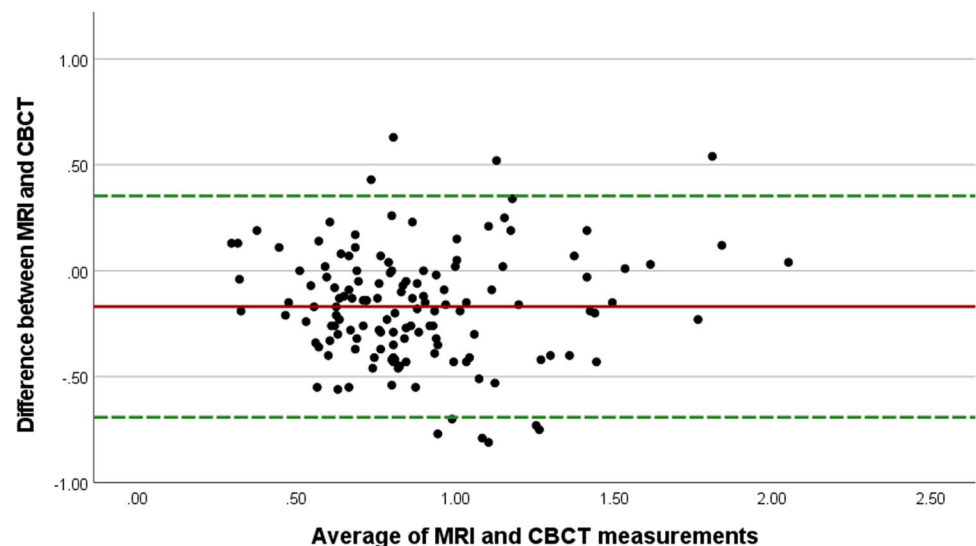

Table 4 Gingiva thickness measurements (mm) obtained from superimposed CBCT scans and MRI scans in thin and thick gingival phenotypes

| Region | Imaging method | Thin gingival phenotype (N) | Thick gingival phenotype (N) | <i>p</i> value |
|----------------------|----------------|-----------------------------|------------------------------|----------------|
| Free gingiva | MRI | 0.56 ± 0.69 (39) | 0.82 ± 0.65 (15) | 0.030* |
| | CBCT | 0.79 ± 0.26 (38) | 1.02 ± 0.42 (15) | 0.14 |
| Supracrestal gingiva | MRI | 0.75 ± 0.70 (33) | 1.11 ± 0.69 (14) | 0.012* |
| | CBCT | 1.03 ± 0.27 (37) | 1.26 ± 0.41 (15) | 0.141 |
| Subcrestal gingiva | MRI | 0.78 ± 0.25 (32) | 0.69 ± 0.72 (10) | 0.868 |
| | CBCT | 0.93 ± 0.29 (34) | 0.99 ± 0.31 (12) | 0.540 |

Mann–Whitney *U* testing for differences in gingiva thickness between thin and thick phenotypes

Bonferroni–Holm correction was applied for multiple testing

**p* values < 0.05 are considered statistically significant

Table 5 Measurement agreement between the index tests (MRI and CBCT) and the clinical reference standard (probing)

| Region | | OPA | PPA ^o | NPA |
|----------------------|------|--------|------------------|--------|
| Free gingiva | MRI | 75.93% | 87.18% | 46.67% |
| | CBCT | 61.11% | 58.97% | 66.67% |
| Supracrestal gingiva | MRI | 74.07% | 74.36% | 73.33% |
| | CBCT | 37.03% | 20.51% | 80.00% |
| Subcrestal gingiva | MRI | 48.15% | 61.54% | 13.33% |
| | CBCT | 48.15% | 46.15% | 53.33% |
| Overall | MRI | 64.94% | 72.73% | 71.43% |
| | CBCT | 47.02% | 45.45% | 37.61% |

OPA overall percent agreement, PPA positive percent agreement, NPA negative percent agreement

^oPPA describes the measurement agreement for thin phenotypes, and NPA the measurement agreement for thick phenotypes

measurement. In the free gingiva, MRI measurements had high agreement with periodontal probing for the detection of thin gingival phenotypes (PPA 87.18%), but only 46.67% agreement for the detection of thick phenotypes. In contrast, the PPA between MRI and probing was 74.36%, and the NPA was 73.33% in the supracrestal region.

Discussion

Gingival thickness directly impacts the biomechanical response of periodontal tissues to orthodontic forces. Thicker gingiva is often associated with increased tissue resilience, offering enhanced protection against the potential adverse effects of orthodontic forces [3]. In contrast, thin gingiva may be more susceptible to damage, leading to complications such as recession, root resorption, and compromised stability of teeth [31]. Precise assessment of gingival thickness helps orthodontists to choose optimal treatment modalities, force magnitudes, and appliances, thereby optimizing treatment outcomes while minimizing the risk of undesirable consequences. In clinical research, accurate

knowledge of the dimensions of healthy gingival is essential for evaluating the results of periodontal surgery.

In the present study, the utilization of dental MRI exhibited an advantage in discriminating gingival phenotypes in comparison to CBCT, which is likely attributed to the good soft tissue contrast provided by MRI. Periodontal probing indicated a thin gingival phenotype in cases where the periodontal probe was visible through the periodontal sulcus. A statistically significant variation in gingival dimensions was noted between thin and thick phenotypes on measurements obtained from MRI scans, which was most prominently observed within the free gingiva and supracrestal gingiva. However, prior investigations primarily confirmed this correlation solely for free gingiva thickness [22, 23].

No universal cutoff values have yet been established to differentiate between thick and thin phenotypes [32]. Some studies define thick or thin phenotypes with gingival thickness threshold of 1 mm [5, 7], others with a threshold of 1.5 mm [33]. Differences in tissue thickness at different apico-coronal levels and the lack of consensus concerning the reference anatomical landmark may contribute to the inconsistencies observed in previous studies when defining gingiva phenotypes [22, 23, 34]. A study, which correlated thin and thick phenotypes with direct transgingival measurements, noted a mean gingiva thickness of 1.23 mm in thin phenotypes and of 1.73 mm in thick phenotypes [33], which does not correspond to the dimensions obtained in the present study (thin phenotypes with 0.75 mm vs. thick phenotypes with 1.11 mm in supracrestal gingiva). It is important to note that the mentioned study conducted the measurements halfway between the gingival margin and the mucogingival junction. This reference point cannot be directly correlated to the reference points adopted in the current study. Furthermore, the mean values acquired from the referenced study describe the thickness around both upper and lower incisors. However, when indirect assessment of gingival thickness (i.e., probing) was compared with direct measurements (radiographic or transgingival probing), studies found that the gingiva becomes non-transparent at a

thickness of 0.8 mm [35–38]. In thin phenotypes, free gingival thickness was 0.65 mm [23] and 0.4 mm in the crestal region [38]. Therefore, in the present study, the threshold value of 0.8 mm was chosen as the cutoff value for the classification of thin and thick phenotypes.

Interestingly, the comparison of two different measurement techniques (transgingival probing vs. CBCT scans) revealed elevated tissue dimensions on CBCT images that are analogous to the current investigation [37]. Specifically, the mean gingiva thickness obtained through transgingival probing was 0.85 mm, while the corresponding value from CBCT scans was 0.94 mm. These measurements were taken at the level of the CEJ, which aligns closely with the supracrestal measurements adopted in the current study. Accordingly, the current study revealed a thickness of 0.85 mm on MRI and of 1.10 mm on CBCT images at the supracrestal level.

Clinical comparability between dental MRI and CBCT was demonstrated in earlier studies, even though CBCT had significantly heightened accuracy [39]. Remarkably, the relatively lower spatial resolution did not substantially impair measurement reliability [40]. However, some measurement sites revealed structures with dimensions of around 0.2 mm, which lies within the borderline range of image resolution of CBCT [11]. It is plausible that thin osseous lamellae might remain undetected by both MRI and CBCT methodologies. CBCT, although demonstrating good correlation with clinical measurements through transgingival probing [41], exhibited statistically significant deviations when compared to the gold-standard micro-CT [42]. Thus, CBCT presents an approximation of the true value, which could only be assessed by micro-CT or histological images that are beyond the scope of this clinical study.

Similar to an earlier study [40], the MRI acquisition protocol was successfully performed within a brief timeframe of less than 10 min, and no application of contrast agents was necessary. Dental MRI has been evaluated for preoperative diagnostic utility in dental implant placement [39], third molar surgery [43], and orthognathic surgery [40]. The employment of non-ionizing MRI offers the advantage of reduced radiation exposure when compared to CBCT, which is of particular concern in adolescents requiring follow-up examinations [44, 45]. Nevertheless, the clinical implementation of dental MRI remains constrained due to its limited accessibility, elevated costs [40], and its susceptibility to artefacts caused by metallic elements [46]. These considerations should be kept in mind by orthodontic practitioners prior to initiating orthodontic treatments if MRI investigations are planned. Another limitation of the dental MRI scans obtained in the current investigation is the absence of sufficient image contrast for accurately identifying the cemento-enamel junction (CEJ). This makes comparison of MRI with existing data obtained from CBCT studies

difficult, as the CEJ often serves as a reliable landmark in radiographic images [23, 24, 37].

As all measurements and image reconstructions were performed by a single examiner, all measurements are similarly calibrated. However, this may also introduce a source of subjectivity. Although the image reconstruction and superimposition were done in a standardized manner by an experienced examiner, the post-processing of digital intraoral scans into finalized STL files can introduce deviations from the true gingival dimension. In addition, most software solutions require a scan repair to remove invalid elements or holes to ensure a more robust processing of the STL file during image registration, which in turn may alter the dimensions of the model.

In order to validate the results of the present study, future investigations conducted by multiple investigators are desirable. Finally, future studies might include larger sample sizes or the use of lip retractors for CBCT acquisition instead of superimposed intraoral scans.

Conclusions

In the context of the current study, dental MRI and superimposed CBCTs effectively captured gingival dimensions within the buccal aspect of the anterior mandible, with clinically acceptable deviations.

Author contribution Conceptualization: L.S. and E.J.; methodology: A.G., L.S., X.R-F.; software: E.U.; validation: L.S., X.R-F and E.J.; formal analysis: L.S.; investigation: L.S.; resources: E.U. and E.J.; data curation: L.S.; writing—original draft preparation: L.S.; writing—review and editing: L.S., X.R-F., E.J.; supervision: X.R-F and E.J. All authors have read and agreed to the published version of the manuscript.

Funding Open access funding provided by Medical University of Vienna.

Data Availability The data that support the findings of this study are not openly available due to reasons of sensitivity and are available from the corresponding author upon reasonable request.

Declarations

Ethical approval and consent to participate The study was conducted in accordance with the Declaration of Helsinki and approved by the Ethics Committee of the Medical University of Vienna (EK Nr: 1654/2021). Informed consent was obtained from all subjects involved in the study.

Competing interests The authors declare no competing interests.

Open Access This article is licensed under a Creative Commons Attribution 4.0 International License, which permits use, sharing, adaptation, distribution and reproduction in any medium or format, as long as you give appropriate credit to the original author(s) and the source,

provide a link to the Creative Commons licence, and indicate if changes were made. The images or other third party material in this article are included in the article's Creative Commons licence, unless indicated otherwise in a credit line to the material. If material is not included in the article's Creative Commons licence and your intended use is not permitted by statutory regulation or exceeds the permitted use, you will need to obtain permission directly from the copyright holder. To view a copy of this licence, visit <http://creativecommons.org/licenses/by/4.0/>.

References

- Muller HP, Eger T (2002) Masticatory mucosa and periodontal phenotype: a review. *Int J Periodontics Restorative Dent* 22(2):172–183
- Ochsenbein C, Ross S (1969) A reevaluation of osseous surgery. *Dent Clin North Am* 13(1):87–102
- Kao RT, Pasquinelli K (2002) Thick vs. thin gingival tissue: a key determinant in tissue response to disease and restorative treatment. *J Calif Dent Assoc* 30(7):521–6.
- Shah R, Sowmya NK, Mehta DS (2015) Prevalence of gingival biotype and its relationship to clinical parameters. *Contemp Clin Dent* 6(Suppl 1):S167–S171
- Egreja AM, Kahn S, Barceleiro M, Bittencourt S (2012) Relationship between the width of the zone of keratinized tissue and thickness of gingival tissue in the anterior maxilla. *Int J Periodontics Restorative Dent* 32(5):573–579
- Olsson M, Lindhe J, Marinello CP (1993) On the relationship between crown form and clinical features of the gingiva in adolescents. *J Clin Periodontol* 20(8):570–577
- Kan JY, Morimoto T, Rungcharassaeng K, Roe P, Smith DH (2010) Gingival biotype assessment in the esthetic zone: visual versus direct measurement. *Int J Periodontics Restorative Dent* 30(3):237–243
- Fu JH, Yeh CY, Chan HL, Tatarakis N, Leong DJ, Wang HL (2010) Tissue biotype and its relation to the underlying bone morphology. *J Periodontol* 81(4):569–574
- De Rouck T, Eghbali R, Collys K, De Bruyn H, Cosyn J (2009) The gingival biotype revisited: transparency of the periodontal probe through the gingival margin as a method to discriminate thin from thick gingiva. *J Clin Periodontol* 36(5):428–433
- Claffey N, Shanley D (1986) Relationship of gingival thickness and bleeding to loss of probing attachment in shallow sites following nonsurgical periodontal therapy. *J Clin Periodontol* 13(7):654–657
- Sheng Y, Guo HM, Bai YX, Li S (2020) Dehiscence and fenestration in anterior teeth: comparison before and after orthodontic treatment. *J Orofac Orthop* 81(1):1–9
- Rasperini G, Acunzo R, Cannalire P, Farronato G (2015) Influence of periodontal biotype on root surface exposure during orthodontic treatment: a preliminary study. *Int J Periodontics Restorative Dent* 35(5):665–675
- Bin Bahar BSK, Alkhalid SR, Kaklamanos EG, Athanasiou AE (2020) Do orthodontic patients develop more gingival recession in anterior teeth compared to untreated individuals? A systematic review of controlled studies. *Int Orthod* 18(1): 1–9
- Tepedino M, Franchi L, Fabbro O, Chimenti C (2018) Post-orthodontic lower incisor inclination and gingival recession-a systematic review. *Prog Orthod* 19(1):17
- Joss-Vassalli I, Grebenstein C, Topouzelis N, Sculean A, Katsaros C (2010) Orthodontic therapy and gingival recession: a systematic review. *Orthod Craniofac Res* 13(3):127–141
- Ganji KK, Alswilem RO, Abouonq AO, Alruwaili AA, Alam MK (2019) Noninvasive evaluation of the correlation between thickness of the buccal bone and attached gingiva of maxillary premolars. *J Esthet Restor Dent* 31(3):240–245
- Temple KE, Schoolfield J, Noujeim ME, Huynh-Ba G, Lasho DJ, Mealey BL (2016) A cone beam computed tomography (CBCT) study of buccal plate thickness of the maxillary and mandibular posterior dentition. *Clin Oral Implants Res* 27(9):1072–1078
- Januário AL, Barriviera M, Duarte WR (2008) Soft tissue cone-beam computed tomography: a novel method for the measurement of gingival tissue and the dimensions of the dentogingival unit. *J Esthet Restor Dent* 20(6): 366–73; discussion 374
- Kobayashi K, Shimoda S, Nakagawa Y, Yamamoto A (2004) Accuracy in measurement of distance using limited cone-beam computerized tomography. *Int J Oral Maxillofac Implants* 19(2):228–231
- Benavides E, Rios HF, Ganz SD, An CH, Resnik R, Reardon GT, Feldman SJ, Mah JK, Hatcher D, Kim MJ, Sohn DS, Palti A, Perel ML, Judy KW, Misch CE, Wang HL (2012) Use of cone beam computed tomography in implant dentistry: the International Congress of Oral Implantologists consensus report. *Implant Dent* 21(2):78–86
- de Freitas Silva BS, Silva JK, Silva LR, de Lima KL, Mezaiko E, Roriz VM, Evangelista K, Yamamoto-Silva FP (2023) Accuracy of cone-beam computed tomography in determining gingival thickness: a systematic review and meta-analysis. *Clin Oral Investig* 27(5): 1801–1814
- Stein JM, Lintel-Höping N, Hammächer C, Kasaj A, Tamm M, Hanisch O (2013) The gingival biotype: measurement of soft and hard tissue dimensions - a radiographic morphometric study. *J Clin Periodontol* 40(12):1132–1139
- Bednarz-Tumidajewicz M, Sender-Janczek A, Zborowski J, Gedrange T, Konopka T, Prylińska-Czyżewska A, Dembowska E, Bednarz W (2020) In vivo evaluation of periodontal phenotypes using cone-beam computed tomography, intraoral scanning by computer-aided design, and prosthetic-driven implant planning technology. *Med Sci Monit* 26:e924469
- Kim SH, Lee JB, Kim MJ, Pang EK (2018) Combining virtual model and cone beam computed tomography to assess periodontal changes after anterior tooth movement. *BMC Oral Health* 18(1):180
- Ludwig U, Eisenbeiss AK, Scheifele C, Nelson K, Bock M, Hennig J, von Elverfeldt D, Herdt O, Flügge T, Hövener JB (2016) Dental MRI using wireless intraoral coils. *Sci Rep* 6:23301
- Flügge T, Hövener JB, Ludwig U, Eisenbeiss AK, Spittau B, Hennig J, Schmelzeisen R, Nelson K (2016) Magnetic resonance imaging of intraoral hard and soft tissues using an intraoral coil and FLASH sequences. *Eur Radiol* 26(12):4616–4623
- Sedlacik J, Kutzner D, Khokale A, Schulze D, Fiehler J, Celik T, Gareis D, Smeets R, Friedrich RE, Heiland M, Assaf AT (2016) Optimized 14 + 1 receive coil array and position system for 3D high-resolution MRI of dental and maxillo-mandibular structures. *Dentomaxillofac Radiol* 45(1):20150177
- Prager M, Heiland S, Gareis D, Hilgenfeld T, Bendszus M, Gaudino C (2015) Dental MRI using a dedicated RF-coil at 3 Tesla. *J Craniomaxillofac Surg* 43(10):2175–2182
- Assaf AT, Zrnc TA, Remus CC, Schönfeld M, Habermann CR, Riecke B, Friedrich RE, Fiehler J, Heiland M, Sedlacik J (2014) Evaluation of four different optimized magnetic-resonance-imaging sequences for visualization of dental and maxillo-mandibular structures at 3 T. *J Craniomaxillofac Surg* 42(7):1356–1363
- Brook PH, Shaw WC (1989) The development of an index of orthodontic treatment priority. *Eur J Orthod* 11(3):309–320
- Newman MG, Takei HH, Carranza FA (2012) Carranza's clinical periodontology. Elsevier Saunders, St. Louis, p 23
- Kloukos D, Koukos G, Doulis I, Sculean A, Stavropoulos A, Katsaros C (2018) Gingival thickness assessment at the mandibular

- incisors with four methods: a cross-sectional study. *J Periodontol* 89(11):1300–1309
33. Lee WZ, Ong MMA, Yeo AB (2018) Gingival profiles in a select Asian cohort: a pilot study. *J Investig Clin Dent* 9(1). <https://doi.org/10.1111/jicd.12269>
 34. Vandana K, Goswami P (2016) Gingival thickness: critical clinical dimension of periodontium. *CODS J Dent* 8(2):108–120
 35. Kloukos D, Kalimeri E, Koukos G, Stahli A, Sculean A, Katsaros C (2022) Gingival thickness threshold and probe visibility through soft tissue: a cross-sectional study. *Clin Oral Investig* 26(8):5155–5161
 36. Frost NA, Mealey BL, Jones AA, Huynh-Ba G (2015) Periodontal biotype: gingival thickness as it relates to probe visibility and buccal plate thickness. *J Periodontol* 86(10):1141–1149
 37. Shao Y, Yin L, Gu J, Wang D, Lu W, Sun Y (2018) Assessment of periodontal biotype in a young Chinese population using different measurement methods. *Sci Rep* 8(1):11212
 38. Rossell J, Puigdollers A, Girabent-Farres M (2015) A simple method for measuring thickness of gingiva and labial bone of mandibular incisors. *Quintessence Int* 46(3):265–271
 39. Hilgenfeld T, Kästel T, Heil A, Rammelsberg P, Heiland S, Bendszus M, Schwindling FS (2018) High-resolution dental magnetic resonance imaging for planning palatal graft surgery—a clinical pilot study. *J Clin Periodontol* 45(4):462–470
 40. Juerchott A, Freudlsperger C, Weber D, Jende JME, Saleem MA, Zingler S, Lux CJ, Bendszus M, Heiland S, Hilgenfeld T (2020) In vivo comparison of MRI- and CBCT-based 3D cephalometric analysis: beginning of a non-ionizing diagnostic era in craniomaxillofacial imaging? *Eur Radiol* 30(3):1488–1497
 41. Gkogkos A, Kloukos D, Koukos G, Liapis G, Sculean A, Katsaros C (2020) Clinical and radiographic gingival thickness assessment at mandibular incisors: an ex vivo study. *Oral Health Prev Dent* 18(1):607–617
 42. Tayman MA, Kamburoğlu K, Küçük Ö, Ateş F, Günhan M (2019) Comparison of linear and volumetric measurements obtained from periodontal defects by using cone beam-CT and micro-CT: an in vitro study. *Clin Oral Investig* 23(5):2235–2244
 43. Al-Haj Husain A, Stadlinger B, Winklhofer S, Piccirelli M, Valdec S (2023) Magnetic resonance imaging for preoperative diagnosis in third molar surgery: a systematic review. *Oral Radiol* 39(1):1–17
 44. Stratis A, Zhang G, Jacobs R, Bogaerts R, Bosmans H (2019) The growing concern of radiation dose in paediatric dental and maxillofacial CBCT: an easy guide for daily practice. *Eur Radiol* 29(12):7009–7018
 45. Kapila SD, Nervina JM (2015) CBCT in orthodontics: assessment of treatment outcomes and indications for its use. *Dentomaxillofac Radiol* 44(1):20140282
 46. Eggers G, Rieker M, Kress B, Fiebach J, Dickhaus H, Hassfeld S (2005) Artefacts in magnetic resonance imaging caused by dental material. *MAGMA* 18(2):103–111

Publisher's Note Springer Nature remains neutral with regard to jurisdictional claims in published maps and institutional affiliations.