

Syndrome of the month

The Denys-Drash syndrome

R F Mueller

Drash *et al*¹ described two unrelated children who presented with ambiguous genitalia, both of whom had a unilateral Wilms' tumour, and subsequently developed progressive renal failure. Denys *et al*² had previously described a child with male pseudohermaphroditism, Wilms' tumour, and a nephropathy in association with sex chromosomal mosaicism. Review of published reports shows 150 cases³⁻⁶⁴ of what has subsequently been called the Drash or, more correctly, the Denys-Drash syndrome.⁶⁵

Clinical features

GENITALIA

The classical presentation of the Denys-Drash syndrome is in the newborn period as a child with ambiguous genitalia. Although some of the cases of the Denys-Drash syndrome present with normal male external genitalia, the vast majority will appear phenotypically female or have ambiguous genitalia (table 1). The majority of cases of the Denys-Drash syndrome with any one of these three phenotypes of their external genitalia will have a normal male karyotype. The relative paucity of cases with a female karyotype may be because of underdiagnosis of the syndrome in phenotypic females with the nephropathy or as a result of underascertainment because of the previous poor survival of children with renal failure in infancy or early childhood.

The findings in the internal genitalia in the Denys-Drash syndrome are extremely variable (table 2). While the internal genitalia in some of the cases will be appropriate for their exter-

Table 1 External genitalia findings and chromosomes in the Denys-Drash syndrome

External genitalia	Chromosomes	
Male (19/150)	46,XY	7/19
	46,XX	1/19
	BS -	1/19
	ND	10/19
Female (63/150)	46,XY	25/63
	46,XX	15/63
	BS -	1/63
	ND	22/63
Ambiguous (65/150)	46,XY	42/65
	46,XX	0/65
	46,XX,XY	1/65
	BS -	8/65
	BS +	1/65
	ND	13/65
? (3/150)	46,XY	2/3
	ND	1/3

? = not reported, BS +/- buccal smear positive/negative, ND = not done.

nal genitalia, it is much more common for the internal genitalia to be inappropriate, that is, Wolffian structures to be present in a phenotypic female, or for both Müllerian and Wolffian structures to be present. In addition, the gonads are often dysgenic (streak gonads or immature, infantile, or rudimentary testicular tissue) or both testicular and ovarian tissue are present or inappropriate for the external genitalia and the chromosomal sex, that is, male pseudohermaphroditism or true hermaphroditism.^{66,67}

RENAL FEATURES

The renal involvement in the Denys-Drash syndrome is classically two fold; the development of a progressive nephropathy and Wilms' tumour (table 3). The age of presentation of the nephropathy is usually in the first year. The nephropathy is a primary feature as part of the syndrome and not secondary to other mechanisms as previously suggested, such as

Department of
Clinical Genetics,
Ashley Wing,
St James's Hospital,
Beckett Street, Leeds
LS9 7TF, UK
R F Mueller

Table 2 Internal genitalia findings in the Denys-Drash syndrome

External genitalia	Internal genitalia					Gonads
	?	W	M	W + M	N	
Male (19/19)	15	—	—	—	—	?
	1	—	2	—	—	Dysgenic
	—	—	1	—	—	Ovaries
	—	—	—	—	—	Testes
Female (65/73)	—	—	—	—	—	Absent
	39	—	—	—	—	?
	7	1	8	3	2	Dysgenic*
	2	—	2	—	—	Ovaries
Ambiguous (62/65)	—	1	—	—	—	Testes
	—	—	—	—	—	Absent
	16	2	2	—	—	?
	10	6	8	4	—	Dysgenic*
	—	—	—	—	—	Ovaries
	5	—	2	4	—	Testes
	2	—	—	—	—	Absent

* Dysgenic includes immature, infantile, rudimentary, and dysgenic testes, ovotestis, and fibrous streak.
? = no details, W = Wolffian derived structures, M = Müllerian derived structures, W + M = both, N = neither present.

Table 3 Renal findings in the Denys-Drash syndrome

Nephropathy	143/150 (95%)
Details	104/143
Range of age of onset	0-01 - 17 years
Average age of onset	1-37 years
Wilms' tumour laterality	111/150 (74%)
Unilateral	89/111 (80%)
Left	15/89
Right	21/89
?	53/89
Bilateral	22/111 (20%)
Age of presentation with tumour	77/111
Range	0-01-13 years
Average	1-65 years

? = not reported.

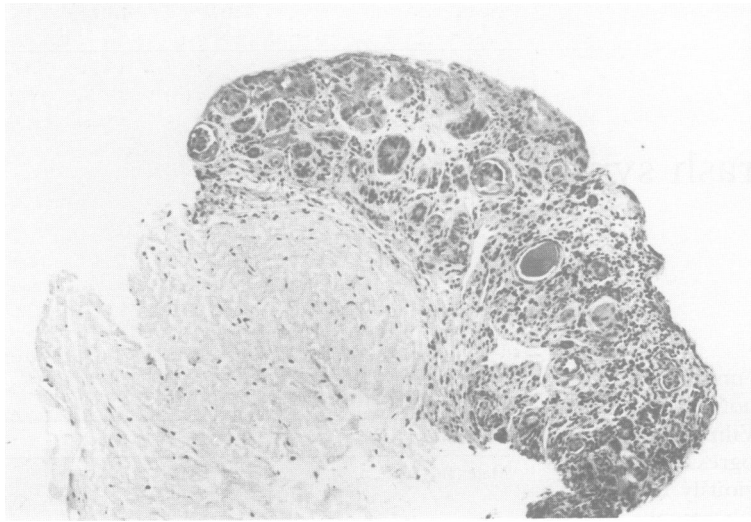

Figure 1 Low power PAS stained slide of a renal biopsy specimen from a child with the Denys-Drash syndrome showing generalised nephrosclerosis with atrophied and dilated collecting tubules.

irradiation to normal kidneys, haemodynamic injury, or hyperfiltration after nephrectomy. If the nephropathy is absent, one might consider the diagnosis of the WAGR syndrome (see below). If, however, the external genitalia are female and the internal genitalia consist of both Müllerian and Wolffian derived structures, or if there are male chromosomes, one can be certain of the diagnosis of the Denys-Drash syndrome.

Renal biopsy typically shows mesangial sclerosis which is classically diffuse but can be focal and is characterised by an expanded fibrillar increase in the mesangial matrix, an increase in the mesangial cells of the glomeruli with hypertrophied vacuolised podocytes, thickened glomerular capillary basement membranes, dilated tubules, often containing hyaline casts, with tubulointerstitial infiltrate and fibrosis^{37 48 68} (figs 1 and 2).

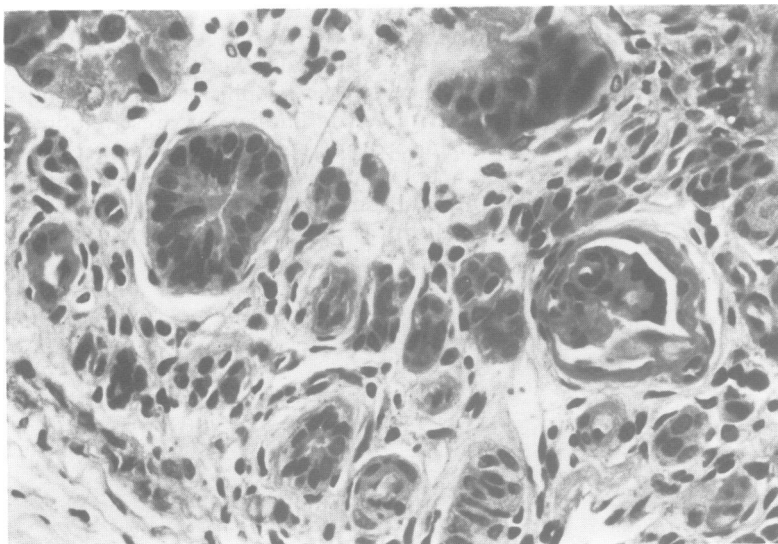

Figure 2 High power PAS stained slide of a renal biopsy specimen from a child with the Denys-Drash syndrome showing a sclerosed glomerulus with a thickened Bowman's capsule and generalised tubular atrophy.

The Wilms' tumour frequently presents as an abdominal mass, but often presents concurrently in a confounding manner with the nephropathy owing to the similar age of onset. It is important to follow up children presenting with apparently isolated Wilms' tumour, especially if there are any abnormalities of the external genitalia, for the possibility of the nephropathy.⁴² In the cases with unilateral Wilms' tumour for which information was available, the tumour occurred slightly more frequently on the right.

Not all cases of the Denys-Drash syndrome reported developed a Wilms' tumour. This can be accounted for, in part, by the age of onset of the nephropathy and progression to end stage renal failure in the first year, often before renal dialysis and transplantation was generally available in this age group. The diagnosis of the Denys-Drash syndrome will not be obvious in cases of Wilms' tumour with normal female external genitalia but if the internal genitalia include Wolffian derived structures or dysgenetic gonads or both, especially with male chromosomes, one can be certain of the diagnosis of the Denys-Drash syndrome.

GONADAL MALIGNANCIES (TABLE 4)

Six of the children with the Denys-Drash syndrome have developed gonadoblastoma.^{29 35 43 51} In four of these the gonadoblastoma was bilateral. In addition, two of the cases with bilateral gonadoblastoma had a unilateral juvenile granulosa cell tumour. The risk for development of gonadal malignancies overlaps with the Frasier syndrome (see below).

Associated findings

There are other physical findings in a number of case reports, some of which are almost certainly incidental (for example, myotonia), others probably being part of the syndrome (for example, structural renal abnormalities) (table 5).

Natural history

For the cases where there is information available, just less than one third were alive at the time of the report, with a range from 3 months to 21 years (table 6). Of those who died, the average age of death was 2 years, with a range from 1 month to just over 7 years. The primary cause of death was renal failure owing to the

Table 4 Gonadal malignancies in the Denys-Drash syndrome

Gonadal malignancies	6/150 (4%)
Type	
Gonadoblastoma	6/8
Bilateral	4/6
Unilateral	2/6
JGCT*	2/8
Unilateral	2/2
Age	
Range	1.25-2.6 years
Average	1.67 years

* JGCT = juvenile granulosa cell tumour.

Table 5 Associated findings in the Denys-Drash syndrome

Type	No + Ref
Renal	
Unilateral hydronephrosis	1 ¹²
Duplication renal pelvis/ureters	1 ²³
Double left kidney	1 ²⁵
Horseshoe kidney	1 ⁴¹
Cardiac	
Ventricular septal defect	1 ²¹
Miscellaneous isolated	
Inguinal hernia	1 ¹⁹
Monozygous twins	1 ²²
Contractures	1 ⁴⁵
Androgen receptor abnormality	1 ⁴⁸
Sensorineural deafness	1 ⁴⁸
Congenital nystagmus	1 ⁵⁸
Multiple	
Cleft palate, mental retardation, nystagmus	1 ⁴⁸
Aniridia, mental retardation (del 11p13)	1 ⁴⁸
Cerebral atrophy, mental retardation, chronic bronchitis, low IgG	1 ⁶⁰
Craniosynostosis, mental retardation, horseshoe kidney	1 ⁶⁰
Total	15/150 (10%)

nephropathy. It is likely that the prognosis for children with the Denys-Drash syndrome will improve because of increasing availability of renal transplantation.

Management

The management of children with the Denys-Drash syndrome can be likened to "walking a multidimensional tight rope". Monitoring for the progressive nature of the nephropathy is essential. Treatment of renal failure is often determined by the practical difficulties of offering peritoneal dialysis, haemodialysis, or renal transplantation in infancy or early childhood.

Bilateral nephrectomy for children with end stage renal failure owing to the Denys-Drash syndrome has been suggested to obviate the risk of developing Wilms' tumour. More recently it has been suggested that, in children with the syndrome who are hypertensive at the time of instituting dialysis, unilateral nephrectomy should be carried out with the second kidney being removed at the time of transplantation. If the child is not hypertensive, ipsilateral nephrectomy should be carried out at the time of transplantation, screening the remaining kidney with six monthly ultrasound.⁶⁹

Owing to the possible associated risk of gonadal malignancy in some of the cases of the Denys-Drash syndrome, elective gonadec-

tomy should be seriously considered as an option because of the difficulty in effective screening for gonadal malignancies. This is important to keep in mind in the future with the likelihood of improved long term survival as a result of the increasing availability of renal transplantation in the younger child.

Differential diagnosis

WAGR SYNDROME

There is phenotypic overlap with Wilms' tumour in association with aniridia, genitourinary abnormalities, and mental retardation (the WAGR syndrome)⁷⁰⁻⁷³ as evidenced by the occurrence of aniridia and mental retardation in one of the cases with the Denys-Drash syndrome.⁴⁸ The diagnosis can be difficult in the cases with abnormalities of the external genitalia in association with a Wilms' tumour but without the nephropathy, as previously mentioned.

FRASIER SYNDROME

Frasier *et al*⁷⁴ reported a pair of female monozygous twins, one of whom presented with abdominal pain and was subsequently found to have streak gonads with a teratoma, and went on to develop chronic renal failure. Her twin was also found to have streak gonads with a gonadoblastoma in situ. Both twins had a normal male karyotype. Moorthy *et al*⁷⁵ suggested that this and subsequent similar reports⁵⁸⁻⁷⁶⁻⁸³ represented a separate syndrome, the Frasier syndrome. The nephropathy is similar to that seen in patients with the Denys-Drash syndrome but is usually of a later age of onset.

The reports of occasional gonadal malignancies in a small proportion of the case reports of the Denys-Drash syndrome (see above) suggest that if patients with the Denys-Drash syndrome survive long enough they could be at risk of developing a gonadal malignancy.

NEPHROTIC SYNDROME IN THE FIRST YEAR OF LIFE

In children presenting with nephrotic syndrome in the first year of life, one should consider in the differential diagnosis congenital nephrosis of the Finnish type, idiopathic nephrosis, diffuse mesangial proliferation, minimal change or focal segmental sclerosis, and isolated diffuse mesangial sclerosis.⁶⁸⁻⁸⁴

DIFFUSE MESANGIAL SCLEROSIS

Isolated diffuse mesangial sclerosis occurs as a possible autosomal recessive disorder on the basis of a report of five affected persons in an Arab-Israeli family. In addition, it has been reported in a male and female sib pair with associated ocular findings, consisting of nystagmus and absent foveal reflection in the male with mental retardation, while his sister had nystagmus, bilateral optic atrophy, and abnormal maculae.⁸⁵

Table 6 Natural history of the Denys-Drash syndrome

Alive	48/150 (32%)
Age	
Range	0-25-21 years
Average	4-65 years
Treatment	
Dialysis	8/48
Transplanted	13/48
Death	57/150 (38%)
Age	
Range	0-1-7.5 years
Average	2 years
Cause of death	
Renal failure	46/57
Sepsis	2/57
Wilms' tumour	1/57
Steroids	1/57
Surgery	1/57
Not reported	6/57
Outcome not reported	45/150 (30%)

Aetiology and genetics

The Denys-Drash syndrome usually occurs sporadically. There are, however, reports of one affected male and female sib pair⁵ as well as an affected male twin pair.²²

The demonstration of constitutional deletions of 11p13 as the smallest region of overlap in persons with the WAGR syndrome, and the loss of constitutional heterozygosity of this region, led to the isolation of candidate cDNA sequences and the tumour suppressor gene, WT1, and identification of mutations within it being responsible for the development of Wilms' tumour.⁸⁶⁻⁹⁴

The WT1 gene has 10 exons producing four distinct mRNAs owing to two alternative

splice sites in exons 5 and 9 encoding a protein of 45–49 kDa, with features including nuclear localisation, four contiguous Cys₂-His₂ zinc finger domains, and an amino-terminus rich in proline and glutamine, suggestive of its function as a DNA binding protein.⁹⁵ The zinc finger domains of the WT1 polypeptide are active during the G₀ to G₁ transition of the cell cycle in cultured cells. The WT1 gene also shows considerable homology to and recognises similar binding sites to the epidermal growth receptor and the Krox family, which are important nuclear intermediates in signal transduction expression.⁹⁶

The WT1 gene is expressed during nephrogenesis in condensed renal mesenchyme, specifically the renal vesicle, and glomerular epithelial cells and would therefore appear to have a role in glomerular development during kidney organogenesis.⁹⁷ In addition, high levels of WT1 mRNA expression are observed in developing gonads in early fetal development. In mature gonads, WT1 expression is restricted to the Sertoli cells of testes and granulosa and epithelial cells of ovaries.⁹¹ These findings made the WT1 gene an obvious candidate gene for the Denys-Drash syndrome.

TYPES OF MUTATION

All of the constitutional mutations so far reported in the Denys-Drash syndrome have been near or within the zinc finger coding region of the WT1 gene^{51 54 55 57 59-64 98} (table 7). The same C to T transition missense mutation at amino acid 394 in exon 9 involving the third zinc finger of the WT1 gene has been reported in 17 of the 34 cases of the Denys-Drash syndrome in which a molecular defect has been identified.

The G to A transition at +5 of the splice donor site within intron 9 is the only other mutation reported more than once in the Denys-Drash syndrome.^{54 62} This mutation would prevent the production of WT1 isoforms containing exon 9.

A further five have mutations within exon 9 affecting zinc finger III, seven have mutations within exon 8 affecting zinc finger II, and one each have mutations in exons 7 and 6; the former would affect zinc finger I. The latter mutation generates a premature stop codon owing to a frameshift which would result in a gene product without any of the zinc fingers. The adenosine insertion in exon 9 reported would result in an altered reading frame leading to an abnormal proline rich C-terminus of zinc finger III and a truncated gene product missing zinc finger IV owing to generation of a premature stop codon.⁶¹

Although 22 of the 34 mutations so far identified occur in exon 9 suggesting that mutations in the third zinc finger may be a "hot spot" for mutations leading to the Denys-Drash phenotype,⁶¹ there is no consistent pattern to the mutations reported in the Denys-Drash syndrome. There is, however, marked variation in the phenotypic features seen in the case reports with the most common

Table 7 Findings in the WT1 gene in the Denys-Drash syndrome

Author	Mutation	Location	No
Pelletier <i>et al</i> ⁵¹	C to T missense transition	³⁹⁴ Arg to Trp Exon 9—Zn finger III	7
	G to A missense transition	³⁹⁶ Asp to Gly Exon 9—Zn finger III	1
	G to A missense transition	³⁹⁶ Asp to Asn Exon 9—Zn finger III	1
	G to A missense transition	³⁶⁶ Arg to His Exon 8—Zn finger II	1
Bruening <i>et al</i> ⁵⁴	C to T missense transition	³⁹⁴ Arg to Trp Exon 9—Zn finger III	1
	G to A missense transition	+ 5 of splice donor site within intron 9	1
	G to A missense transition	Cys ³³⁰ to Tyr Exon 7—Zn finger I	1
	G to C transversion	Arg ³⁹⁴ to Pro Exon 9—Zn finger III	1
Coppes <i>et al</i> ⁵⁵	C to T missense transition	³⁹⁴ Arg to Trp Exon 9—Zn finger III	2
	C to T missense transition	³⁷⁷ His to Tyr exon 8—Zn finger II	1
Baird <i>et al</i> ⁵⁷	C to T missense transition	³⁹⁴ Arg to Trp Exon 9—Zn finger III	3
	G to A missense transition	³⁹⁵ Asp to Asn Exon 9—Zn finger III	1
	G to A missense transition	³⁶⁵ Arg to His Exon 8—Zn finger II	1
	G insertion generates stop codon	Pos 821 Exon 6	1
Poulat <i>et al</i> ⁵⁹	C to T missense transition	³⁹⁴ Arg to Trp Exon 9—Zn finger III	1
Little <i>et al</i> ⁶⁰	C to T missense transition	³⁹⁴ Arg to Trp Exon 9—Zn finger III	1
	G to A transition	³⁹⁶ Asp to Asn Exon 9—Zn finger III	1
	T to G missense transversion	³⁶⁰ Cys to Gly Exon 8—Zn finger II	1
	C to T transversion	³⁶² Arg to Stop Exon 8—Zn finger II	1
Ogawa <i>et al</i> ⁶¹	C to G missense transversion	³⁷³ His to Cys Exon 8—Zn finger II	1
	A insertion Generates stop codon	Position 1534 Exon 9—Zn finger III	1
Konig <i>et al</i> ⁶²	G to A missense transition	+ 5 of splice donor site within intron 9	1
Sakai <i>et al</i> ⁶³	C to T missense transition	³⁹⁴ Arg to Trp Exon 9—Zn finger III	2
	G to A missense transition	³⁵⁵ Cys to Tyr Exon 8—Zn finger II	1
Clarkson <i>et al</i> ⁶⁴	G to A missense transition	³⁶⁰ Cys to Tyr Exon 8—Zn finger II	1

mutation, and the same mutation in tumour and constitutional DNA has been reported in a female with isolated Wilms' tumour without any genitourinary abnormalities.⁹⁹ In addition, a variety of mutations in the WT1 gene have been reported in patients with isolated Wilms' tumour or with associated genital abnormalities, including deletions of the whole WT1 gene.⁹¹⁻⁹⁴

The means by which mutations in the WT1 gene result in the phenotypic findings seen in the Denys-Drash syndrome could involve the role of the WT1 gene product as a DNA binding protein. Loss of the zinc fingers through generation of premature stop codons or alteration of their function through mutations within the zinc fingers would alter the DNA binding function of the WT1 gene product. It has been suggested that the development of Wilms' tumour occurs through the mechanism of a *trans* dominant gain of function or "dominant negative mutation",^{54,60} while it has also been suggested that the renal and genital abnormalities may be the result of a change of function of the WT1 gene product. Alternatively, mutations involving the splice sites would result in alternative splicing of the WT1 gene producing an altered differential expression of the WT1 isoforms.

Suggestions that mutations in the WT1 gene may be responsible for other syndromes or developmental abnormalities have not been borne out by reports to date. Analysis of the WT1 gene in three patients with Frasier syndrome showed no evidence of any mutations in exon 9, although mutations elsewhere in the WT1 gene cannot be excluded.⁵⁹ Analysis of the WT1 gene in 12 males with isolated genital abnormalities showed no evidence of mutations although, again, the techniques used for mutational identification cannot exclude the possibility of a mutation being responsible for isolated genital abnormalities.⁶⁴

PARENTS

Analysis of the WT1 gene in 27 parents of 14 cases showed no evidence of the mutation present in their offspring suggesting that in the majority of instances the Denys-Drash syndrome arises as a new mutation.^{51,54,55,57,61,63} The father of one case, although phenotypically normal, was shown to be constitutionally heterozygous for the same mutation as his affected child.⁵⁵ This latter observation could be either because the father was a somatic mosaic for the mutation, or because of reduced penetrance of the WT1 gene or genomic imprinting. The latter explanation is unlikely as the WT1 gene has been shown to exhibit similar expression with both maternal and paternal transmission.⁹⁴

TUMOUR FINDINGS

Analysis of DNA from the Wilms' tumours from four of the cases showed that they were heterozygous for the same mutation identified constitutionally.^{57,60} In three of the patients with the Denys-Drash syndrome,⁵¹ analysis of

the tumours showed loss of the normal WT1 allele and the tumours from two of the other cases were homozygous for the constitutional mutation.⁶⁰

- 1 Drash A, Sherman F, Hartmann WH, Blizzard RM. A syndrome of pseudohermaphroditism, Wilms tumour, hypertension, and degenerative renal disease. *J Pediatr* 1970;76:585-93.
- 2 Denys P, Malvaux P, van den Berghe H, Tanghe W, Proesmans W. Association d'un syndrome anatomo-pathologique de pseudohermaphroditisme masculin, d'une tumeur de Wilms, d'une néphropathie parenchymateuse et d'un mosaïcisme XX/XY. *Arc Fr Pédiatr* 1967;24:729-39.
- 3 Raubitschek K. Über eine bosartige Nierengeschwulst bei einem kindlichen hermaphroditen. *Frankfurt Z Pathol* 1912;10:206-18.
- 4 Smith N. Glomerulonephritis, Wilms's tumor and horse-shoe kidney in an infant. *Arch Pathol* 1946;42:549-54.
- 5 Stump TA, Garrett RA. Bilateral Wilms' tumor in a male pseudohermaphrodite. *J Urol* 1954;72:1146-52.
- 6 Castleman B. Case records of the Massachusetts General Hospital: weekly clinicopathological exercises—case 44061. *N Engl J Med* 1958;258:289-95.
- 7 Zunin C, Soave F. Association of nephrotic syndrome and nephroblastoma in siblings. *Ann Pediatr (Paris)* 1964;203:29-38.
- 8 Grupe WE, Cuppage FD, Heymann W. Congenital nephrotic syndrome with interstitial nephritis. *Am J Dis Child* 1966;111:482-9.
- 9 Lines DR. Nephrotic syndrome and nephroblastoma. *J Pediatr* 1968;72:264-5.
- 10 Spear GS, Hyde TP, Gruppo RA, Slusser R. Pseudohermaphroditism, glomerulonephritis with the nephrotic syndrome, and Wilms' tumor in infancy. *J Pediatr* 1971;79:677-81.
- 11 Knudson AG, Strong LC. Mutation and cancer: a model for Wilms' tumor of the kidney. *J Natl Cancer Inst* 1972;8:313-24.
- 12 Barakat AY, Papadopoulou ZL, Chandra RS, Hollerman CE, Calcagno PL. Pseudohermaphroditism, nephron disorder and Wilms tumour: a unifying concept. *Pediatrics* 1974;54:366-9.
- 13 DiToro R, Lama G. Si di un caso di nefroblastoma associato a syndrome nefrosica. *Minerva Pediatr* 1974;26:724-7.
- 14 Row PG, Cameron JS, Turner DR, et al. Membranous nephropathy. Long term follow-up and association with neoplasia. *Q J Med* 1975;44:207-39.
- 15 Pendergrass TW. Congenital anomalies in children with Wilms' tumor. *Cancer* 1976;37:403-8.
- 16 Gotloib L, London R, Rosenmann E. Infantile nephrotic syndrome due to glomerulonephritis in a male pseudohermaphrodite. *Isr J Med Sci* 1976;12:52-8.
- 17 Wolff OH, Barratt TM, Pincott J, et al. Two children with kidney disease. *BMJ* 1978;2:867-72.
- 18 Rajfer J, Mendelsohn G, Arnheim J, Jeffs RD, Walsh PC. Dysgenetic male pseudohermaphroditism. *J Urol* 1978;119:525-7.
- 19 Chattas AJ, Delgado N, Gallo GE, Schwartzman E, Canepa C, Sojo ET. Asociación de tumor de Wilms, pseudohermafroditismo y nefropatía glomerular. *Bol Med Hosp Inf Mex* 1979;36:1203-12.
- 20 Chang CH, Brough AJ, Perrin E, Primack W, Fleischmann L. A nephron disorder associated with Wilms' tumour. *Pediatr Res* 1979;13:511A.
- 21 Gertner JM, Kauschansky A, Giesker DW, Siegel NJ, Breg WR, Genel M. XY gonadal dysgenesis associated with the congenital nephrotic syndrome. *Obstet Gynecol (Suppl)* 1980;55:66-9.
- 22 Carter JE, Dimmick JE, Lirenman DS. Congenital nephrosis with gonadal dysgenesis in twins. *Pediatr Res* 1980;14:1004A.
- 23 Goldman SM, Garfinkel DJ, Oh KS, Dorst JP. The Drash syndrome: male pseudohermaphroditism, nephritis and Wilms tumour. *Pediatr Radiol* 1981;14:87-91.
- 24 Rajfer J. Association between Wilms' tumor and gonadal dysgenesis. *Urology* 1981;125:388-90.
- 25 Ringert RH, Pistor K. Nephroblastoma associated with mesangioproliferative glomerulonephritis. *Eur Urol* 1982;8:125-6.
- 26 McCoy FE, Franklin WA, Aronson AJ, Spargo BH. Glomerulonephritis associated with male pseudohermaphroditism and nephroblastoma. *Am J Surg Pathol* 1983;7:387-95.
- 27 Kaneko M, Saito S, Tsuchida Y, Nakajo T, Akiyama M. Wilms' tumour, nephron disorder and ambiguous genitalia. *Z Kinderchir* 1983;38:345-9.
- 28 Houghton DC, Ridgeway D, Talwalker Y. Association of Wilms tumour (WT) and sclerosing glomerulonephritis (GN). *Kidney Int* 1983;23:194A.
- 29 Fisher JE, Andres GA, Cooney DR, MacDonald M. A syndrome of pure gonadal dysgenesis: gonadoblastoma, Wilms' tumour and nephron disease. *Lab Invest* 1983;48:4-5P.
- 30 Thorner P, McGraw M, Weitzman S, et al. Wilms' tumour and glomerular disease: occurrence with features of membranoproliferative glomerulonephritis and secondary focal, segmental glomerulosclerosis. *Arch Pathol Lab Med* 1984;108:141-6.

- 31 Koyanagi T, Hiram M, Taniguchi K, et al. Wilms tumor and nephrotic syndrome in male pseudohermaphroditism. *Urology* 1984;24:595-600.
- 32 Koufos A, Hansen MF, Lampkin BC, et al. Loss of alleles at loci on human chromosome 11 during genesis of Wilms' tumour. *Nature* 1984;309:170-2.
- 33 Fearon ER, Vogelstein B, Feinberg AP. Somatic deletion and duplication of genes on chromosome 11 in Wilms' tumours. *Nature* 1984; 309:176-8.
- 34 Behesti M, Mancer JFK, Hardy BE, Churchill BM, Bailey JD. External genital abnormalities associated with Wilms tumor. *Urology* 1984;24:130-3.
- 35 Eddy AA, Mauer SM. Pseudohermaphroditism, glomerulopathy, and Wilms tumour (Drash syndrome): frequency in end-stage renal failure. *J Pediatr* 1985;106:584-7.
- 36 Waldherr R, Ostertag-Korner D. Wilms' tumour and glomerulopathy. *Arch Pathol Lab Med* 1985;109:7-8.
- 37 Habib R, Loirat C, Gubler MC, et al. The nephropathy associated with male pseudohermaphroditism and Wilms tumour (Drash syndrome): a distinctive glomerular lesion—report of 10 cases. *Clin Nephrol* 1985;24:269-78.
- 38 Kiproff DD, Colwin RB, Melersky RT. Focal and segmental glomerulosclerosis and proteinuria associated with unilateral renal agenesis. *J Pediatr* 1986;108:105-8.
- 39 Welch TR, McAdams J. Focal glomerulosclerosis as a late sequela of Wilms tumor. *J Pediatr* 1986;108:105-9.
- 40 Gusmano R, Perfumo F, Raspino M, Ferretti A. Nephropathy associated with Wilms' tumor. *Nephron* 1987;45:242-6.
- 41 Gallo GE, Chemes HE. The association of Wilms' tumor, male pseudohermaphroditism and diffuse glomerular disease (Drash syndrome): report of 8 cases with clinical and morphological findings and review of the literature. *Pediatr Pathol* 1987;7:175-89.
- 42 Friedman AL, Finlay JL. The Drash syndrome revisited: diagnosis and follow-up. *Am J Med Genet (Suppl)* 1987;3:293-6.
- 43 Manivel JC, Sibley RK, Dehner LP. Complete and incomplete Drash syndrome: a clinicopathologic study of live cases of a dysontogenetic-neoplastic complex. *Hum Pathol* 1987;18:80-9.
- 44 Feiner HD, Camuto P, Wolman SR. Subclinical Wilms' tumor in incomplete Drash syndrome. *Hum Pathol* 1987;18:1077.
- 45 Turleau C, Niaudet P, Sultan C, et al. Partial androgen receptor deficiency and mixed gonadal dysgenesis in Drash syndrome. *Hum Genet* 1987;75:81-3.
- 46 Boechat MI, Kangaroo H. MR imaging in Drash syndrome. *J Comp Assisted Tomography* 1988;2:405-8.
- 47 Jensen JC, Ehrlich RM, Hanna MK, Fine RN, Grunberger I. A report of 4 patients with the Drash syndrome and a review of the literature. *J Urol* 1989;141:1174-6.
- 48 Jadresic L, Leake J, Gordon I, et al. Clinicopathologic review of twelve children with nephropathy, Wilms tumour, and genital abnormalities (Drash syndrome). *J Pediatr* 1990;117:717-25.
- 49 Hutson JM, Werther G. Pseudohermaphroditism, glomerulopathy and Wilms-tumour (Drash syndrome)—a case-report. *J Paediatr Child Health* 1990;26:227-9.
- 50 Melocoton TL, Salusky IB, Hall TR, Cohen AH, Ehrlich RM, Fine RN. A case report of Drash syndrome in a 46,XX female. *Am J Kidney Dis* 1991;18:503-8.
- 51 Pelletier J, Bruening W, Kashtan CE, et al. Germline mutations in the Wilms' tumor suppressor gene are associated with abnormal urogenital development in Denys-Drash syndrome. *Cell* 1991;67:437-47.
- 52 Crawshaw PA, Watson AR, Rance CH. Intussusception nephrosis and Drash syndrome. *Eur J Pediatr* 1991;150:813-14.
- 53 Heppe RK, Koyle MA, Beckwith JB. Nephrogenic tests in Wilms-tumor patients with the Drash syndrome. *J Urol* 1991;145:1225-8.
- 54 Bruening W, Bardeesy N, Silverman BL, et al. Germline intronic and exonic mutations in the Wilms' tumour gene (WT1) affecting urogenital development. *Nature Genet* 1992;1:144-8.
- 55 Coppes MJ, Liefers GJ, Higuchi M, Zinn AB, Balfe JW, Williams BRG. Inherited WT1 mutation in Denys-Drash syndrome. *Cancer Res* 1992;52:6125-8.
- 56 Buyukpamukcu M, Kutluk T, Buyukpamukcu N, Sarioglu F, Akyuz C. Renal tumors with pseudohermaphroditism and glomerular-disease. *Acta Oncol* 1992;31:745-8.
- 57 Baird PN, Santos A, Groves N, Jadresic L, Cowell JK. Constitutional mutations in the WT1 gene in patients with the Denys-Drash syndrome. *Hum Mol Genet* 1992;1:301-5.
- 58 Coze C, Gentet JC, Chapuis E, et al. Syndrome de Drash. *Pediatric* 1993;48:757-60.
- 59 Poulat F, Morin D, Konig A, et al. Distinct molecular-origins for Denys-Drash and Frasier syndromes. *Hum Genet* 1993;91:285-6.
- 60 Little MH, Williamson KA, Mannens M, et al. Evidence that WT1 mutations in Denys-Drash syndrome patients may act in a dominant-negative fashion. *Hum Mol Genet* 1993;2:259-64.
- 61 Ogawa O, Eccles R, Yun K, Mueller RF, Holdaway MDD, Reeve AE. A novel insertion mutation at the third zinc finger coding region of the WT1 gene in Denys-Drash syndrome. *Hum Mol Genet* 1993;2:203-4.
- 62 Konig A, Jakubiczka S, Wieacker P, Schlosser HW, Gessler M. Further evidence that imbalance of WT1 isoforms may be involved in Denys-Drash syndrome. *Hum Mol Genet* 1993;2:1967-8.
- 63 Sakai A, Tadokoro K, Yanagisawa H, et al. A novel mutation of the WT1 gene (a tumor suppressor gene for Wilms' tumor) in a patient with Denys-Drash syndrome. *Hum Mol Genet* 1993;2:1969-70.
- 64 Clarkson PA, Davies HR, Williams DM, Chaudary R, Hughes IA, Patterson MN. Mutational screening of the Wilms' tumour gene, WT1, in males with genital abnormalities. *J Med Genet* 1993;30:767-72.
- 65 Barakat AY. Nomenclature of Drash syndrome. *Clin Nephrol* 1988;29:107.
- 66 Edidin DV. Pseudohermaphroditism, glomerulopathy, and Wilms tumor (Drash syndrome). *J Pediatr* 1985;107:988.
- 67 Eddy A, Mauer SM. Reply. *J Pediatr* 1985;107:988.
- 68 Habib RT. Nephrotic syndrome in the 1st year of life. *Pediatr Nephrol* 1993;7:347-53.
- 69 Gagnadoux MF, Habib R. Should bilateral-nephrectomy be carried out in all children with diffuse mesangial sclerosis prior to renal transplantation in view of the connection with Drash syndrome and therefore the risk of a Wilms' tumor developing? *Pediatr Nephrol* 1992;6:266.
- 70 DiGeorge AM, Harley RD. The association of aniridia, Wilms' tumor and genital anomalies. *Arch Ophthalmol* 1966;75:796-8.
- 71 Pendergrass T. Congenital anomalies in children with Wilms' tumor: a new survey. *Cancer* 1976;37:403-8.
- 72 Breslow NE, Beckwith JB. Epidemiological features of Wilms' tumor: results of the national Wilms' tumor study. *J Natl Cancer Inst* 1982;68:429-36.
- 73 Behesti M, Mancer JFK, Hardy BE, Churchill BM, Bailey JD. External genital abnormalities associated with Wilms' tumor. *Urology* 1984;24:130-3.
- 74 Frasier SD, Bashore RA, Mosier HD. Gonadoblastoma associated with pure gonadal dysgenesis in monozygous twins. *J Pediatr* 1964;64:740-5.
- 75 Moorthy AV, Chesney RW, Lubinsky M. Chronic renal failure and XY gonadal dysgenesis: Frasier syndrome—a commentary on reported cases. *Am J Med Genet (Suppl)* 1987;3:297-302.
- 76 Blanchet P, Daloz P, Lesage R, Papas S, Van Campenhout J. XY gonadal dysgenesis with gonadoblastoma discovered after kidney transplantation. *Am J Obstet Gynecol* 1977;129:221-2.
- 77 Harkins PG, Haning RV, Shapiro SS. Renal failure with XY gonadal dysgenesis: report of the second case. *Obstet Gynecol* 1980;56:751-2.
- 78 Simpson JL, Chaganti RSK, Mouradian J, German J. Chronic renal disease, myotonic dystrophy and gonadoblastoma in XY gonadal dysgenesis. *J Med Genet* 1982;19:73-6.
- 79 Haning RV, Chesney RW, Moorthy AV, Gilbert EF. A syndrome of chronic renal failure and XY gonadal dysgenesis in young phenotypic females without genital ambiguity. *Am J Kidney Dis* 1985;6:40-8.
- 80 Kinberg JA, Angle CR, Wilson RB. Nephropathy-gonadal dysgenesis type 2: renal failure in 3 siblings with XY dysgenesis in one. *Am J Kidney Dis* 1987;9:507-10.
- 81 Thomalla JV. Chronic renal failure in an obese adolescent. *Hosp Pract* 1990;25:128-33.
- 82 Bailey WA, Zwingman TA, Reznik VM, et al. End-stage renal-disease and primary hypogonadism associated with a 46,XX karyotype. *Am J Dis Child* 1992;146:1218-23.
- 83 Schmit K, Tulzer G, Tulzer W. Nephropathie gonadendysgenesie—oder inkomplettes Drash syndrom? *Klin Padiatr* 1992;204:123-5.
- 84 Habib R, Gubler MC, Antignac C, Loirat C, Gagnadoux MF. Syndrome nephrotique congenital ou infantile avec sclerose mesangiale diffuse. *Ann Pediatr (Paris)* 1990;37:73-7.
- 85 McKusick V. *Mendelian inheritance in man*. 10th ed. Baltimore: Johns Hopkins University Press, 1992.
- 86 Dao DD, Schroeder WT, Chao LY, et al. Genetic mechanisms of tumour-specific loss of 11p DNA sequences in Wilms' tumour. *Am J Hum Genet* 1987;41:202-217.
- 87 Haber DA, Buckler AJ, Glaser T, et al. An internal deletion within an 11p13 zinc finger gene contributes to the development of Wilms' tumour. *Cell* 1990;61:1257-69.
- 88 Call KM, Glaser T, Ito CY, et al. Isolation and characterization of the Egr-1 gene product, a DNA-binding zinc finger protein induced by differentiation and growth signals. *Mol Cell Biol* 1990;10:1931-9.
- 89 Mannens M, Devilee P, Blik J, et al. A loss of heterozygosity in Wilms' tumors, studied for six putative tumor suppressor regions, is limited to chromosome 11. *Cancer Res* 1990;50:3279-83.
- 90 Ton CCT, Huff V, Call KM, et al. Smallest region of overlap in Wilms' tumor deletions uniquely implicates an 11p13 zinc finger gene as the distance locus. *Genomics* 1991;10:293-7.
- 91 Pelletier J, Bruening W, Li FP, Haber DA, Glaser T, Housman DE. WT1 mutations contribute to abnormal genital system development and hereditary Wilms' tumour. *Nature* 1991;353:431-4.
- 92 Huff V, Miwa H, Haber DA, et al. Evidence for WT1 as a Wilms tumor (WT) gene: intragenic germinal deletion in bilateral WT. *Am J Hum Genet* 1991;48:997-1003.
- 93 Gessler M, Poustka A, Cavanee W, Neve RL, Orkin SH, Bruns GAP. Homozygous deletion in Wilms' tumour of a zinc-finger gene identified by chromosome jumping. *Nature* 1990;343:774-8.
- 94 Little MH, Prosser J, Condie A, Smith PJ, Heyningen VV, Hastie ND. Zinc finger point mutations with the WT1 gene in Wilms tumor patients. *Proc Natl Acad Sci USA* 1992;89:4791-5.
- 95 Haber DA, Sohn R, Buckler AR, Pelletier J, Call K, Housman DE. Alternative splicing and genomic structure

- of the Wilms' tumour gene, WT1. *Proc Natl Acad Sci USA* 1991;**88**:9618-22.
- 96 Rauscher FJ, Morris JF, Tournay OE, Cook DM, Curran T. Binding of the Wilms' tumor locus zinc finger protein to the EGR-1 consensus sequence. *Science* 1990;**250**:1259-62.
- 97 Pritchard-Jones K, Fleming S, Davidson D, *et al.* The candidate Wilms' tumour gene is involved in genitourinary development. *Nature* 1990;**346**:194-7.
- 98 Jadresic L, Wadey RB, Buckle B, Barratt TM, Mitchell CD, Cowell JK. Molecular analysis of chromosome region 11p13 in patients with Drash syndrome. *Hum Genet* 1991;**86**:497-501.
- 99 Akasaka Y, Kikuchi H, Nagai T, Hiraoka N, Kato S, Hata J. A point mutation found in the WT1 gene in sporadic Wilms' tumor without genitourinary abnormalities is identical with the most frequent point mutation in Denys-Drash syndrome. *FEBS Lett* 1993;**317**:39-43.