

## CLINICAL IMAGE

# Acute myocarditis after the third dose of COVID-19 mRNA-1273 vaccine

Takayuki Yamada MD, PhD 

Asunaro Clinic, Takasaki, Japan

**Correspondence**

Takayuki Yamada, Asunaro Clinic, Takasaki, Gunma Prefecture 370-3521, Japan.

Email: [asunaro.clinic.takasaki@gmail.com](mailto:asunaro.clinic.takasaki@gmail.com)

Keywords: cardiovascular medicine, family medicine

A 43-year-old previously healthy man presented with acute diarrhea and constant general fatigue for 11 days. In addition, he complained of a cough and arthralgia that persisted for 2 days. Twenty-two days earlier, he received his third dose of the mRNA-1273 (Moderna) coronavirus disease 2019 (COVID-19) vaccine. Prior to this illness, he had no contact with any individuals with fever, including those positive for severe acute respiratory syndrome coronavirus 2. After the first two vaccine doses, he developed a moderate fever that lasted for 1 day

on both occasions. Upon arrival at our clinic, he appeared unwell, and his vital signs were as follows: blood pressure of 122/90 mmHg, heart rate of 125 beats/min, body temperature of 36.3°C, respiratory rate of 26 breaths/minute, and transcutaneous oxygen saturation of 93% in room air. His COVID-19 antigen test result was negative. An electrocardiogram (Figure 1) revealed inverted T waves in precordial leads V3–V6 and aVL. Echocardiography revealed diffuse left ventricular dysfunction indicating acute myocarditis with heart failure.



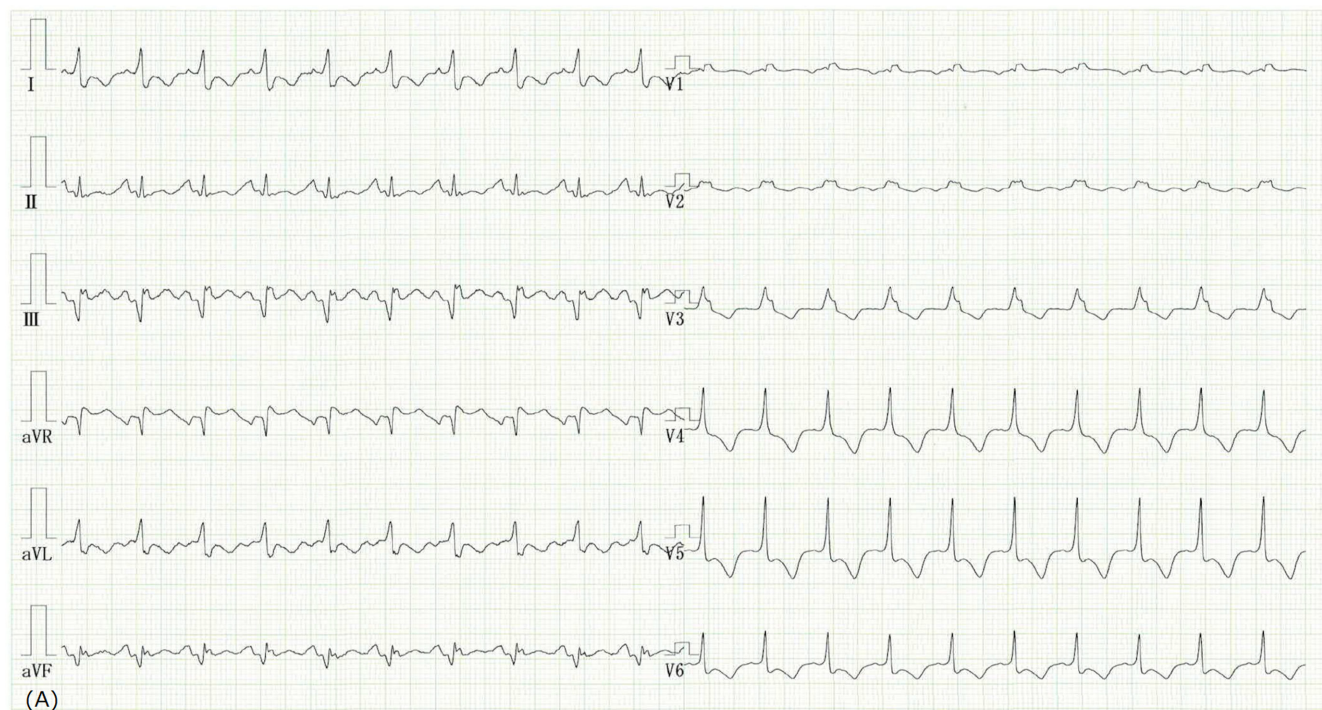

**FIGURE 1** An electrocardiogram revealing inverted T waves in precordial leads V3–V6 and aVL.

This is an open access article under the terms of the [Creative Commons Attribution](https://creativecommons.org/licenses/by/4.0/) License, which permits use, distribution and reproduction in any medium, provided the original work is properly cited.

© 2023 The Author. *Journal of General and Family Medicine* published by John Wiley & Sons Australia, Ltd on behalf of Japan Primary Care Association.

Consequently, he was immediately admitted to a hospital. His laboratory tests revealed an elevated C-reactive protein level of 14.4 mg/dl, aspartate aminotransferase of 511 U/L, alanine aminotransferase of 575 U/L, and NT-proB-type natriuretic peptide of 3433 pg/ml. Diuretic administration and bed rest improved his medical condition. Moreover, he was discharged from the hospital after 9 days. The incidence of myocarditis subsequent to the second dose of the vaccine is higher than after the first dose. The incidence of myocarditis following the third dose of vaccine did not appear significantly higher than that observed after the second dose of vaccine.<sup>1</sup> Although COVID-19 vaccine-associated myocarditis is rare,<sup>2</sup> it must be considered in patients complaining of constant general fatigue postvaccination.

## ACKNOWLEDGMENTS

We would like to thank Mr. Toshihiko Sugihara (SystemCRAFT, Hiroshima, Japan) for the technical assistance with photo editing and Editage ([www.editage.com](http://www.editage.com)) for English language editing.

## CONFLICT OF INTEREST

The author declare no conflict of interest.

## ETHICS APPROVAL STATEMENT

Ethical approval was not required for this study.

## PATIENT CONSENT STATEMENT

Written informed consent was obtained from the patient to publish this report as per the journal's patient consent policy.

## ORCID

Takayuki Yamada  <https://orcid.org/0000-0002-6455-2598>

## REFERENCES

1. Simone A, Herald J, Chen A, Nayak R, Shen YJA, Lee MS. Acute myocarditis following a third dose of COVID-19 mRNA vaccination in adults. *Int J Cardiol.* 2022;365:41–3.
2. Edwards KM, Orenstein WA. COVID-19: Vaccines - UpToDate [Internet]. [Accessed 2022 Apr 12]. Available from: [https://www.uptodate.com/contents/covid-19-vaccines?search&source=-search\\_result&selectedTitle=2~141&usage\\_type=default&display\\_rank=1#H2581314898](https://www.uptodate.com/contents/covid-19-vaccines?search&source=-search_result&selectedTitle=2~141&usage_type=default&display_rank=1#H2581314898)

**How to cite this article:** Yamada T. Acute myocarditis after the third dose of COVID-19 mRNA-1273 vaccine. *J Gen Fam Med.* 2023;24:188–189. <https://doi.org/10.1002/jgf2.604>