

Possibility of inducing glandular stomach cancer in rats exposed to asbestos

F M KOGAN, N N VANCHUGOVA, V N FRASCH

From the Research Institute of Labour Hygiene and Professional Disease, 620014 Sverdlovsk, USSR

ABSTRACT The possibility of glandular stomach cancer being induced was studied in 75 random bred white rats exposed to chrysotile asbestos. A perforated polyethylene capsule containing 100 mg asbestos and filler (beef fat and natural wax mixture 1:1) was introduced in an artificial bag placed on the greater curvature of the stomach. A capsule containing filler only was introduced in a similar way in 40 control rats. In the following 25 months, 18 tumors of the stomach and abdominal cavity were found in the rats treated with asbestos (eight adenomas, two adenocarcinomas, one carcinosarcoma, one forestomach cancer, one intestinal adenocarcinoma, two peritoneal mesotheliomas, and three abdominal lymphoreticulosarcomas.) Among the control rats no such tumors were found. The results of the experiment are discussed in connection with epidemiological data on stomach cancer in asbestos workers.

An increased rate of stomach cancer in men occupationally exposed to asbestos has been reported in several epidemiological investigations.¹⁻⁴ Similar assumptions are considered in respect of the action of asbestos in drinking water.^{5,6} Using the retrospective method we have shown that the incidence of cancer in men engaged in asbestos mining or industries is significantly higher than in the general population.⁷ Increased mortality from intestinal cancer has also been observed for those exposed to asbestos.

It is known, however, that despite their importance, epidemiological investigations cannot unambiguously trace aetiological factors. We believe that experiments on the direct action of asbestos on the stomach wall will confirm its role. Attempts to induce stomach cancer experimentally have been made solely by the ingestion of asbestos with food or water; negative results have been obtained in most studies⁸⁻¹⁴ (R Truhaut, personal communication, 1982). The conclusions drawn were based on experiments with rats, hamsters,^{10,14} and monkeys.⁹ Some of these investigations were performed on a large number of animals. Thus 1850 rats were used in one of the experiments by the National Institute of Environmental Health and Safety (USA)¹⁵; 5158 rats in another experiment¹⁶; and 759 hamsters in the experiments of the National Toxicological Program¹³; whereas Truhaut used more than 1200 rats (personal communication). At the same time the few

investigations in which the ingestion of asbestos with food seemed to cause malignant tumors in the gastrointestinal tract,¹⁷⁻¹⁹ display several technical inaccuracies and have been subjected to much criticism (see, for instance, Smith²⁰).

When evaluating the results of experiments on the induction of stomach cancer with asbestos ingested with food or water it is necessary to take into account that negative results do not rule out the possible role of asbestos in the aetiology of stomach cancer, since the conditions of exposure of the stomach wall to asbestos differ greatly from the conditions of continuous stomach exposure to asbestos after its clearance by the respiratory escalator mechanism after inhalation.^{21,22} In fact, when asbestos is ingested with food its contact time with the stomach wall is limited by the time the food stays in the stomach, which does not exceed two to three hours. By contrast, dust clearance from the lungs comes continuously into the mouth and this process ensures that the dust is in continuous contact with the stomach wall.

To solve the problem of the role of asbestos in the aetiology of stomach cancer a technique is needed to ensure continuous contact of the stomach wall with asbestos. This condition is met to a considerable extent when a perforated plastic capsule containing the substance under study is introduced into the stomach. Continuous contact of the suspected carcinogen with the stomach wall is ensured by its supply through the capsule perforations. Different variants of the capsule method have been used for the

induction of stomach cancer with radiation²³ or various carcinogens.^{24–26}

In our experiment use was made of Arkhipov's technique²⁶ to provide direct and continuous contact of the stomach wall with asbestos supplied from the perforated capsule. The capsule was placed into an artificially formed bag in the stomach wall ("small stomach").

Material and methods

Random bred white rats bred in the nursery of the Academy of Medical Sciences of the USSR were used. The 2–3 month old rats were narcotised by ether and the skin on the abdomen was cut at a distance of 1 cm from the midline. After opening the abdominal cavity the stomach was brought out through the incision and a 1 cm long cut was made on the forestomach. Through the cut a capsule containing asbestos mixed with filler (experimental group) or filler alone (control animals) was introduced. An artificial bag (small stomach) was formed around the capsule. The pocket was fastened with a soft wire clip to keep the capsule inside the bag and to ensure continuous contact of its contents with the stomach wall (see fig 1 for operation design). The correct shape of the clip selected allowed traumatisation of the tissue to be reduced. After the formation of the small stomach the wound was sutured in accordance with the normal rules of surgery.

The capsules used (7–9 mm in diameter) were blown from heated polyethylene tubes. Perforations were made with a hot needle diameter 0.5 mm; 20–26 perforations were made, close to the maximum possible. Each capsule was filled with 100 mg chrysotile asbestos mixed with filler through the inlet opening. After a series of preliminary experiments beef fat and natural wax mixture (1:1) with a moderate density at the rat's body temperature was selected as the filler.

After the postoperative period the animals were observed throughout their life. When performing morphological identification of tumours the classification and histological criteria of Nagayo²⁷ were used.

Results

As mentioned above, different variants of the capsule method have been used for modelling contact with the stomach wall of suspected carcinogen by several authors. Our experiment, however, required a series of preliminary experiments to determine the optimal filler; in a separate series of experiments we attempted to find out whether the capsule was indispensable, especially as some experiments have examined the possible carcinogenicity of some plastic materials.

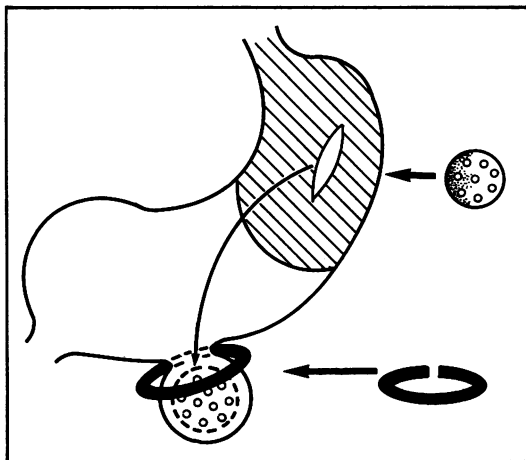

Fig 1 The operative design.

When asbestos and filler pills were used instead of capsules even pills from natural wax having the highest melting point (at a rat's body temperature) remained in the stomach for only three months in a third of the cases, whereas the mass of the pills was reduced to a quarter of the initial value.²⁸ Capsules ensured that the asbestos remained in contact with the mucous membrane of the stomach wall until the end of the experiment, when at least a quarter of the initial amount of dust remained in the capsule.

The operation described is rather traumatic and many rats died soon after the operation.

When analysing local changes (within the surgical field) it should be noted that all the animals, both experimental and control, had pronounced changes in the abdominal cavity. Adhesions, an increase in stomach size, and, in some animals, external signs of gastric dyskinesia—that is, congestion of food and flatulence—were observed. Opening the stomach cavity showed pronounced hyperplasia of the serous and muscular layers, erosions of the stomach wall, atrophic and hypertrophic gastritis, and, in some cases, ulceration. It is possible to connect such histological changes, which were described many times in clinical and experimental surgical operations on the stomach, with the operative procedure.

The induction of tumours was studied in two separate series of experiments. In the first the surviving animals were killed at month 17. In this series only benign tumours of the glandular stomach and one malignant tumour of the adjacent tissue were found. These results have been published elsewhere.²⁹ The table presents these results in comparison with the results of the second series of experiments.

In the second series of experiments the animals

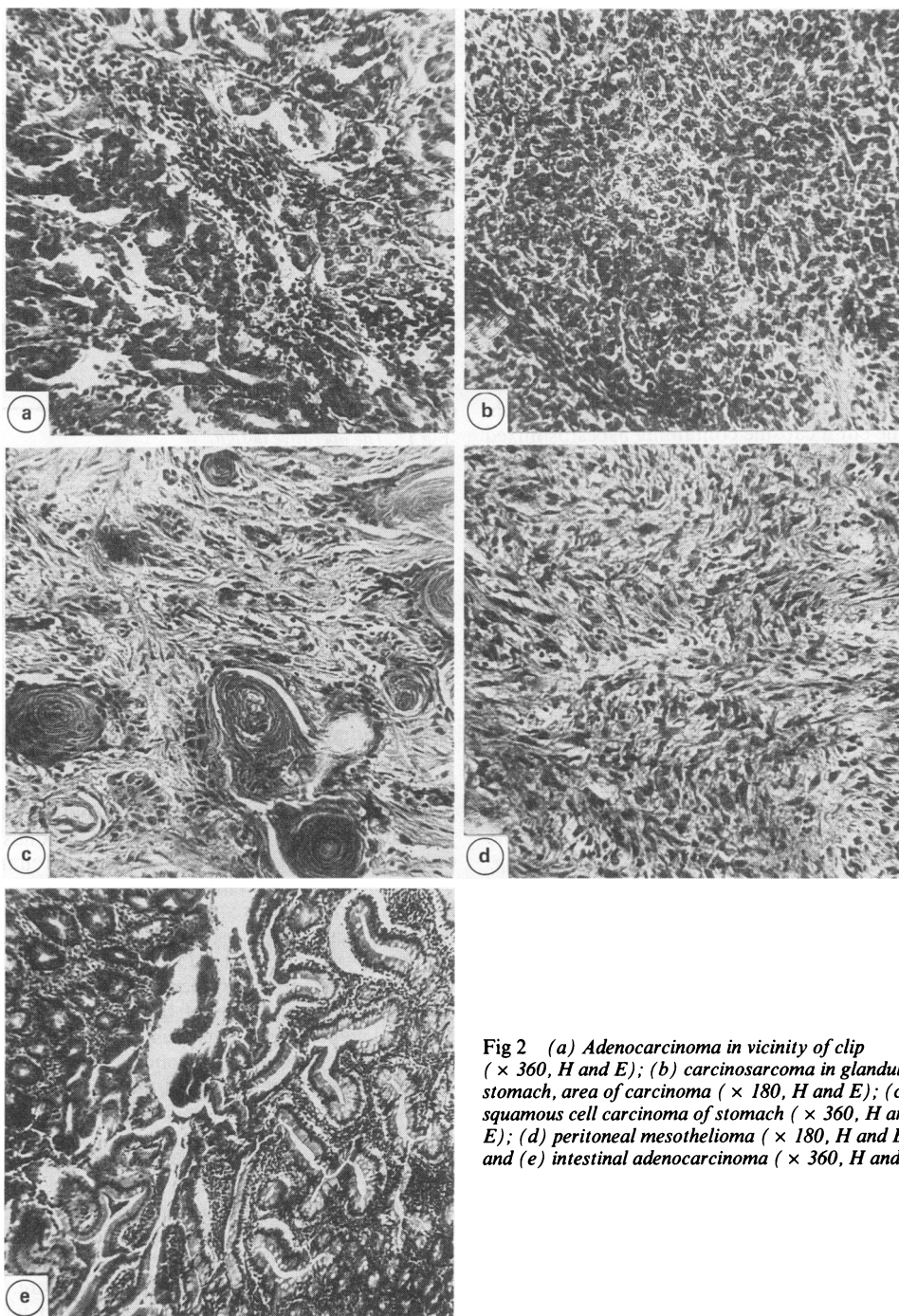

Fig 2 (a) Adenocarcinoma in vicinity of clip ($\times 360$, H and E); (b) carcinosarcoma in glandular stomach, area of carcinoma ($\times 180$, H and E); (c) squamous cell carcinoma of stomach ($\times 360$, H and E); (d) peritoneal mesothelioma ($\times 180$, H and E); and (e) intestinal adenocarcinoma ($\times 360$, H and E).

Table Classification of tumours in the abdominal cavity of rats exposed to asbestos administered into the small stomach

No of series of experiments	No of animals surviving to 6 months	Types of tumours						
		Benign tumours of stomach	Cancers in glandular stomach	Forestomach cancers	Small intestine cancers	Mesotheliomas	Sarcomas	Total
1st series*	26	5	—	—	—	—	1	6
Controls*	26	—	—	—	—	—	—	—
2nd series	49	3	3	1	1	2	2	12
Controls	14	—	—	—	—	—	—	—

*From Blokhin and Kogan.²⁹

were observed throughout their life. In several cases rats which survived to 2.5 years were killed. Both benign and malignant tumours were observed in these experiments (table).

In the glandular part of the stomach within the zone of the small stomach three malignant tumours were found—two adenocarcinomas and one carcinosarcoma (figs 2a and b). Compared with analogous tumours in man, these tumours displayed a lower degree of anaplasia and poor infiltration. One rat with adenocarcinoma of the stomach had a metastasis in the liver. One case of squamous cell carcinoma of the stomach originating, most probably, in the forestomach was observed (2c).

It is important to note also the development of two peritoneal mesotheliomas in the vicinity of the clip separating the small stomach from the main part of the stomach. The tumours were $3 \times 2.5 \times 1.5$ cm and $3 \times 3 \times 2$ cm, respectively. Histologically they were mesotheliomas with sarcoma like cells (fig 2d).

In addition to the stomach tumours and mesotheliomas, three more malignant tumours were found—one adenocarcinoma of the small intestine and two fibrosarcomas in the vicinity of the clip (fig 2e).

Thus the histological investigation of 75 rats showed a total of 18 tumours of the stomach and abdominal cavity, of which eight were benign and 10 malignant. These tumours were observed between 1.5 and 2.5 years after the beginning of the experiment; no such tumours were observed in the control rats.

We have not observed any differences between control and experimental groups in the number or histological type of tumours in other organs and tissues.

Discussion

When interpreting the data obtained in these experiments it is necessary to take into account that the rate of spontaneous tumours of the stomach and specifically of the glandular stomach in rats is low,^{27 30–32} ranging from none to estimates as low as hundredths or even thousandths of a per cent.^{27 30–32} The fact that in 24% of the animals in

our experiment tumours developed in the abdominal cavity raises the possibility that they were caused by asbestos. The possible carcinogenic effect of adhesions, the suture materials in the abdominal cavity, and the polyethylene coating of the clip cannot be ruled out. The intraperitoneal administration of polyethylene films has resulted, in some cases, in malignancies developing in the abdominal cavity^{33–35}

Surgical intervention is connected with traumatization of the stomach wall. The traumatic factors are the clip, forming the small stomach, and the plastic capsule with its roughness caused by the perforations made in it. The incidence of tumours in the stomach after surgical operation in man amounts to 6%.³⁶ To account for the possible effect of these factors, analogous operative manipulations were performed on 40 control rats and no tumours were found in this group. Thus there are grounds to consider that the tumours in the stomach and the adjacent part of the abdominal cavity were induced by asbestos. This is supported by two mesotheliomas—serous—found in the experimental group that are characteristic of exposure to asbestos.

We are far from drawing practical conclusions based on the data of this experiment alone. At the same time, the results of this investigation support data we have obtained from several epidemiological investigations: malignant tumours of the stomach together with bronchogenic cancer of the lung and mesothelioma of the pleura and the peritoneum may be caused by continuous exposure to asbestos containing dust. This concept is in accord with the suggestion of a systemic or multipotential carcinogenic potential of asbestos (see, for example, Goldsmith³⁷).

We much appreciate the help of Dr N I Sherenesheva (All-Union Oncological Research Centre, Moscow) and Dr N N Vlasov (Research Oncological Institute, Leningrad) for generous advice in the histological interpretation of our results.

References

- 1 Selikoff IJ. Epidemiology of gastrointestinal cancer. *Environ Health Perspect* 1974;9:299–305.

- 2 Miller AB. Asbestos fibre dust and gastro-intestinal malignancies. Review of literature with regard to a cause/effect relationship. *J Chronic Dis* 1978;31:23-33.
- 3 Hiller U, Lange H, Rämisch R, Hiller M. Maligne Tumoren des Gastrointestinaltraktes bei Patienten mit asbestinduzierter Pleurahyalinose. *Deutsche Gesundheitswesen* 1983;38:1098-102.
- 4 Tait N. Further reasons why the asbestos problem remains unresolved. *Health and Safety at Work* 1984;6:76-8.
- 5 Conforti PM, Kanarek MS, Jackson AJ, Cooper RC, Marchio JC. Asbestos in drinking water and cancer in the San Francisco bay area. *J Chronic Dis* 1981;34:211-24.
- 6 Nicholson WJ. Human cancer risk from ingested asbestos: a problem of uncertainty. *Environ Health Perspect* 1983;53:111-3.
- 7 Kogan FM, Guselnicova NA. Current state and perspectives of studying the malignant tumour's problems in the asbestos industry in the USSR. In: Domnin SG, Katsnelson BA, eds. *Occupational diseases of dust aetiology*. Moscow: Erisman Institute of Hygiene, 1981:24-9.*
- 8 Webster I. The ingestion of asbestos fibres. *Environ Health Perspect* 1974;9:199-202.
- 9 Gross P, Harley RA, Swinborne LA, Davis J, Greene WB. Ingested mineral fibers: do they penetrate tissue or cause cancer? *Arch Environ Health* 1974;29:341-7.
- 10 Smith WE, Hubert DD, Sobel HJ, Peters ET, Doerfler TE. Health of experimental animals drinking water and without amosite asbestos and other mineral particles. *J Environ Pathol Toxicol Oncol* 1980;3:277-300.
- 11 Douharn KI, Berg EW, Will LA, Leininger JK. The effects of long-term ingestion of asbestos on the colon of F 344 rats. *Cancer* 1980;45:1073-84.
- 12 Hilding AC, Hilding DA, Larson DM, Aufderheide AC. Biological effects of ingested amosite asbestos, taconite tailings, diatomaceous earth and Lake Superior water in rats. *Arch Environ Health* 1981;36:298-303.
- 13 Bolton RE, Davis JMG, Lamb D. The pathological effects of prolonged asbestos ingestion in rats. *Environ Res* 1982;2:134-50.
- 14 National Toxicology Program. *Technical report on the lifetime carcinogenesis studies of amosite asbestos in Syrian golden hamsters (feed studies)*. Tringle Park, N Carolina: National Institutes of Health, US Department of Health and Human Services Research, 1983.
- 15 Moore SA. *National Institute of Environmental Health and Safety oral asbestos studies*. Gaitsberg: National Bureau of Standards, 1977:153-61. (Special publ 506.)
- 16 Anonymous. Government animal feeding effect of ingested asbestos. *A/C Pipe Producers Association Advisory* 1981 (July), 1.
- 17 Cunningham HM, Moodie CA, Lawrence GA, Pontefract RD. Chronic effects of ingested asbestos in rats. *Arch Environ Contam Toxicol* 1977;6:507-13.
- 18 Gibel W, Lohs K, Horn K, Wildner GP, Hoffman F. Experimental study of carcinogenic activity of asbestos filters after oral administration. *Arch Geschwulstforsch* 1976;46:437-42.
- 19 Ward JM, Frank AL, Wenk M, Devor D, Tarone RE. Ingested asbestos and intestinal carcinogenesis in F 344 rats. *J Environ Pathol Toxicol Oncol* 1980;3:301-12.
- 20 Smith WE. *Report on summary workshop on ingested asbestos*. Meeting arranged by US Environmental Protection Agency in Breidenbach Research Center, Cincinnati, Ohio, report prepared for Canadian Asbestos Information Centre, 1982.
- 21 Watson JA, Spritzer AA, Auld JA, Quethoff MA. Deposition and clearance following inhalation and intratracheal injection of particles. *Arch Environ Health* 1969;19:51-8.
- 22 Dannenberg AM. Influence of environmental factors on the respiratory tract (summary and perspectives). *J Reticulo-endothelial Society* 1977;22:273-90.
- 23 Moore GE, Smith G, Brakney EL. Use of intragastric balloons containing P³² in an attempt to produce adenocarcinoma of the stomach in the mouse. *JNCI* 1953;13:963-77.
- 24 Arkhipov IN. New effective method for ensuring the long-term contact between carcinogens and glandular stomach wall. *Pathological Physiology and Experimental Therapy* 1968;Apr:73-6.*
- 25 Majima S, Takahashi T, Narisawa T, Yamaquedei I. Attempt at experimental production of carcinoma in gastric ulcer. *Toxoku Journal of Experimental Medicine* 1966;90:277-90.
- 26 Volfson NI. On histogenesis of hyperplastic changes in the stomach in mice. *Vopr Oncol* 1979;25:66-71.*
- 27 Nagayo T. Tumours of the stomach. In: *Pathology of tumours in laboratory animals*. Vol I. *Tumours of the rat*. Lyon: International Agency for Research on Cancer, 1973:101-40. (Sci publ No 5.)
- 28 Vanchugova NN, Frasch VN, Kogan FM. On the migration of asbestos fibres from "artificial bag" of rat's stomach. In: Domnin SG, Katsnelson BA, eds. *Occupational diseases of dust aetiology*. Moscow: Erisman Institute of Hygiene, 1982:45-8.*
- 29 Blokhin VA, Kogan FM. Experimental data on the cancerogenic action of some chromium salts and chrysotile-asbestos on the stomach. In: Domnin SG, Katsnelson BA, eds. *Occupational diseases of dust aetiology*. Moscow: Erisman Institute of Hygiene, 1981:43-7.*
- 30 Streltsova VN, Moskalev JI. Blastomogenic effect of radiation. *Moscow Medicin* 1964:167-81.*
- 31 Rowlatt UF. Neoplasms of the alimentary canal of rats and mice. In: Cotchin E, Roe FJC, eds. *Pathology of laboratory rats and mice*. Oxford: Blackwell, 1967:57-82.
- 32 Pliss GB, Jogannsen MG, Romanov K. Tumour's pattern of random bred white rats from nursery of Leningrad's Institute of Oncology. *Vopr Oncol* 1982;28:75-8.*
- 33 Hueper WC. Cancer induction by polyurethane and polysilicone plastics. *JNCI* 1964;33:1005-27.
- 34 Shabad LM. Plastic induced cancerogenesis. In: Rakov IA, ed. *Actual problems in oncology*. Leningrad, 1966:6-12.*
- 35 Shitkov KT, Talalaeva AW. Sarcomas of rat's stomach induced by DMBA and cellophane. *Vopr Oncol* 1979;25:62-5.*
- 36 Esipov BK, Jaglinski BA. On the preneoplastic changes of glandular part in postoperative stomach. In: Kozhevnicova EP, ed. *Pathogenesis diagnostics and treatment of malignant neoplasms*. Kujbishev: Medical Institute, 1984:57-61.*
- 37 Goldsmith JK. Asbestos as a systemic carcinogen: the evidence from eleven cohorts. *Am J Ind Med* 1982;3:341-8.

* In Russian.