

## Research Article

# Radiographic Examination before Dental Extraction from Dentists' Perspective

Atheer Talib Jiboon <sup>1</sup>, Faaiz Y. Alhamdani <sup>2</sup>, and Nagham Hussein Ali <sup>2</sup>

<sup>1</sup>Department of Oral and Maxillofacial Surgery, College of Dentistry, Mustansiriyah University, Baghdad, Iraq

<sup>2</sup>Clinical Sciences Department, College of Dentistry, Ibn Sina University of Medical and Pharmaceutical Sciences, Baghdad, Iraq

Correspondence should be addressed to Atheer Talib Jiboon; [dr\\_athear85@yahoo.com](mailto:dr_athear85@yahoo.com)

Received 30 September 2022; Revised 3 December 2022; Accepted 23 January 2023; Published 22 March 2023

Academic Editor: Giuseppe Minervini

Copyright © 2023 Atheer Talib Jiboon et al. This is an open access article distributed under the Creative Commons Attribution License, which permits unrestricted use, distribution, and reproduction in any medium, provided the original work is properly cited.

**Background.** It is generally agreed that radiographic examination is important before dental extraction. It provides information about the roots and the surrounding tissues. In terms of practice, it does not seem to be a universally implemented protocol regarding the use of dental radiology before dental extraction. Besides, the type of radiographic technique is not specified. Some references prefer periapical dental radiographs. Others prefer orthopantomography, or even cone beam computed tomography Delpachitra et al. (2021) [1]. In terms of the dental practice, it is not clear whether there is a universally adopted protocol regarding the use of dental radiographs before dental extraction. **Aim of the study.** To assess dental professionals' perspective toward radiographic examination before conventional dental extraction. **Materials and Methods.** A Google form questionnaire was circulated to different dental professionals using mainly ResearchGate, in addition to different social media platforms. **Results.** One hundred and forty-five dentists participated in the questionnaire. The respondents were divided according to the country of current practice: national (Iraqi), regional (Middle Eastern), and international participants. Out of 144 respondents, 51.4% percent of the participants were international, while 40.3% were Iraqis, and 8.3% were from the Middle East. The need for dental radiography in all dental extraction procedures was reported in the majority of responses ( $n = 86$ ). Only 11 dentists think there is no necessity for radiographic examination before conventional extraction. The chi-square test showed a highly significant relationship between the country of current practice and the need for X-ray examination for conventional dental extraction ( $P < 0.01$ ). Seventy-six dentists prefer periapical radiographs. Thirty-five preferred orthopantomography. A highly significant relationship was found between the country of practice and the X-ray technique ( $P < 0.01$ ). **Conclusion.** The study showed that there is no universally adopted protocol regarding the use of dental radiography before dental extraction. The country of practice appears to govern the dentists' decisions regarding the need for an X-ray and the type of radiography prior to dental extraction. Periapical radiographs for posterior teeth seem to be the preferable choice before dental extraction.

## 1. Introduction

It is generally agreed that radiographic examination is important before dental extraction. It provides information about the roots and the surrounding tissues.

In terms of practice, it does not seem to be a universally implemented protocol regarding the use of dental radiology before dental extraction. Besides, the type of radiographic technique is not specified. Some references prefer periapical dental radiographs. Others prefer orthopantomography, or

even cone beam computed tomography [1]. In terms of the dental practice, it is not clear whether there is a universally adopted protocol regarding the use of dental radiographs before dental extraction.

The current dental practice has shown considerable improvement in terms of diagnosis and management. The utilization of a diversity of dental educational materials in social media [2] and telemedicine seems to play a significant role [3]. However, oral hygiene measures remain suboptimal worldwide [4, 5]. Advanced tooth decay still represents

a problem. Hence, dental extraction remains an accepted treatment. Dental extraction continues to be the most common oral surgical procedure in dental practice [6].

Doing proper dental extraction is an essential prerequisite for a qualified dentist. Proper dental extraction mandates performing the procedure with the least possible trauma to the surrounding tissue [7]. Minimizing trauma to the adjacent tissue during dental extraction necessitates adequate knowledge about the condition of the tooth and the surrounding structures.

It is generally agreed that radiographic examination is important before dental extraction [8]. It is essential in providing information about different root conditions and abnormalities, such as resorption, ankylosis, and hypercementosis. In addition, it shows the presence of any tooth-related pathologies and the proximity of vital structures and surrounding structures [9, 10].

In terms of practice, it does not seem to be a widely implemented protocol regarding the use of dental radiology before dental treatment. Besides, there is no specified radiographic technique for each condition. Some references refer to dental radiograph [11]. Others prefer orthopantomographic view [12] or even cone beam computed tomography [13, 14]. In Iraqi Dental Iraqi Academic Institutes, dental radiographs are not always requested for dental extraction.

## 2. Aim of the Study

To investigate dental professionals' perspective toward dental radiography before conventional dental extraction.

## 3. Materials and Methods

A Google form questionnaire was circulated to different dental professionals in different countries and diverse academic and professional qualifications. The questionnaire aimed to identify the areas of agreement on the situations where the radiographic investigation might be necessary.

The questionnaire was circulated using ResearchGate and different social media platforms, such as Viber, WhatsApp, and Facebook Messenger. Respondents were divided according to the country of current practice into nationals (Iraqis), Middle Eastern, and internationals.

Statistical analysis was performed using both descriptive and inferential statistical tests. The chi-square test was used to examine the relationship between nominal and ordinal variables. The Spearman correlation test was used to identify the relationship between ordinal variables.  $P < 0.05$  was considered the statistical value for significance. IBM® SPSS, Ver 25 was the implemented statistical software for analysis.

## 4. Results

**4.1. Demographic Data.** One hundred and forty-five dentists participated in the questionnaire (Table 1). Out of 144 respondents 51.4% percent of the participants were international, while 40.3% were Iraqis, and 8.3% were from the Middle East. The international dentists were: 34 from the

TABLE 1: Study demographics.

Study variables	No. of respondents
<i>Country of current practice</i>	
Iraq	58
Regional (Middle East)	12
International	74
<i>Years of practice</i>	
Less than 5 years	17
5 to 10 years	27
11 to 15 years	25
16 to 20 years	26
More than 20 years	50
<i>Country of the highest degree of graduation</i>	
Iraq	91
Regional (Middle East)	4
International	50
<i>Qualification</i>	
Bachelor degree	53
Diploma/Master	64
PhD/Doctorate	25

United Kingdom, 9 from Canada, 7 from the United States of America, 5 from Sweden, 3 from Brazil, 3 from India, 2 from Australia, 2 from Malaysia, 2 from Tanzania, 1 from each of the following countries; Hungary, Portuguese, Nigeria, New Zealand, Italy, and South Korea. Out of 12 Middle Eastern countries, 5 were from United Arab Emirates, 2 from each of the following countries; Oman, Jordan, and Palestine. One participant was from Turkey.

**4.2. Medico-Legal Obligation.** As shown in Figure 1, the majority of respondents stated that there is no medico-legal obligation regarding taking an X-ray before dental extraction. Seven dentists out of 58 (12.1%) who practice dentistry in Iraq reported the presence of medico-legal obligation in using radiographic investigation before dental extraction. Six dentists out of 12 (50%) who practice dentistry in the Middle East reported the presence of a medico-legal obligation of using X-ray, whereas 55 out of 74 dentists (74.3%) with current international practice reported the presence of such an obligation.

**4.3. The Need for Dental Investigation.** From dentists' perspectives, the need for dental radiography in all dental extraction procedures was reported in the majority of responses ( $n = 86$ , 59%). Dentists who think radiography is useful in certain situations were 48 (33%) dentists. Only 11 (8%) dentists think there is no necessity for radiographic examination before conventional extraction (Figure 2). The chi-square test showed a highly significant relationship between the country of current practice and the country of highest academic qualification and the need for X-ray examination for conventional dental extraction ( $P < 0.01$ ).

Most of the dentists ( $n = 47$ , 54.7%), who believe that X-ray is necessary before conventional extraction chose PA radiography as their preferred method. Twenty-two (25.6%) chose both PAs in conjunction with OPG. Fifteen dentists (17.4%) preferred orthopantomography, whereas only 2

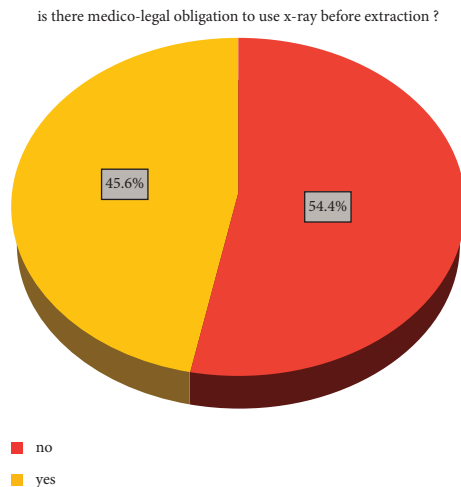

FIGURE 1: Is there medico-legal obligation to use X-ray before extraction?

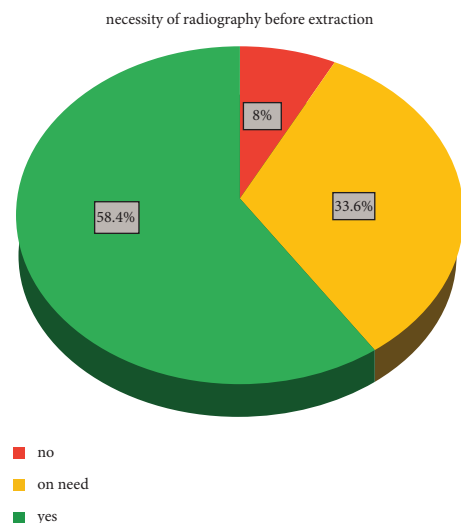

FIGURE 2: Necessity of radiography before extraction.

participants (2.3%) chose cone beam computed tomography as their preferred diagnostic modality.

It should be mentioned, however, that in foreign countries, there was no significant relationship between the qualification and the need for radiographic examination before the extraction process ( $P > 0.05$ ).

**4.4. Types of Dental Radiography before Dental Extraction.** Figure 3 gives the percentages of each X-ray technique preferred by the respondents. Seventy-six dentists prefer periapical radiographs. Thirty-five preferred orthopantomography. More than one type of X-ray was preferred by 30 participants, whereas 4 dentists preferred cone beam computed tomography. A highly significant relationship was found between the country of practice and the X-ray technique ( $P < 0.01$ ), but no significant relationship was found between the academic qualification and the radiographic technique ( $P > 0.05$ ). Neither

academic qualification, nor years of experience were found to have a significant relationship with the type of radiograph ( $P > 0.05$ ).

The choice of teeth for radiographic investigation is demonstrated in Figure 4. All posterior teeth, including premolars and all wisdom teeth categories showed comparable preferences (no = 54 and 53, respectively). Only 14 dentists prefer radiographic examination for molar teeth. The country of practice was found to have a highly significant relationship with the type of tooth to be examined before extraction ( $P < 0.01$ ).

**4.5. Justifications for Radiographic Examination.** As shown in Figure 5, almost 2/3 of the respondents (73 dentists) stated their reason for taking an X-ray for the examination of both tooth roots and the presence of periapical pathology. This is followed by 19 dentists who justified their request for X-rays by root-related reasons alone. Only 11 out of 105 dentists stated that the presence of a periapical lesion is the reason for an X-ray examination. Country of practice again was found to have a highly significant relationship with the reason for taking radiographs before extraction ( $P < 0.01$ ). Country of current practice and years of experience were not found to have a significant relationship with the reason for radiographic examination ( $P > 0.05$ ).

## 5. Discussion

The dentist has the responsibility of dental radiographic imaging, interpretation, and making the clinical imaging accordingly. This means, by default radiographic examination and interpretation is an essential part in the dentist's job [15]. This makes radiographic examination an important diagnostic tool in the dentist's arsenal to reach the accurate diagnosis. However, according to both the American Dental Association and the Faculty of General Dental Practice in the United Kingdom, there is no evidence to support routine radiographic investigation before dental extraction, and it is governed by the dentist's judgment. [16, 17] In Iraqi dental schools, radiographic investigation is not an essential requirement before dental extraction [18].

The country of practice, as revealed by the study data, seems to be a major influential factor in the need for radiography before exodontia, whatever the dentist's qualification was. This might reflect the importance of medico-legal obligations in certain countries. The need for a radiograph before each dental extraction will not only protect the dentist from any error in decision-making but also reflects the importance of shared decision-making. The patients should be informed about the treatment option in the light of the diagnosis and allowed to be involved in the treatment decision [19]. This protects the dentist from any claim of negligence [20].

Medico-legal obligations, as stated in the literature, do not specify the necessity of dental radiography before dental extraction. They rather stress the negligence aspect of practice, which might result in various complications [21]. These complications might the dentist's position against any

what is the type of x ray imaging you think is the most appropriate before dental extraction?

149 responses

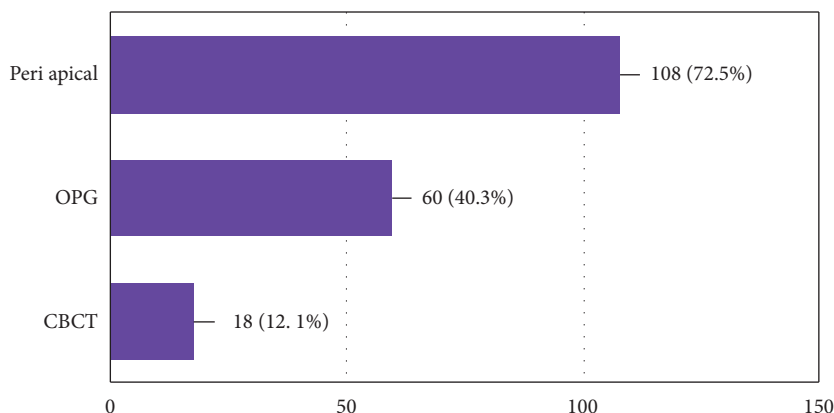

FIGURE 3: What is the type of X-ray imaging you think is the most appropriate before dental extraction?

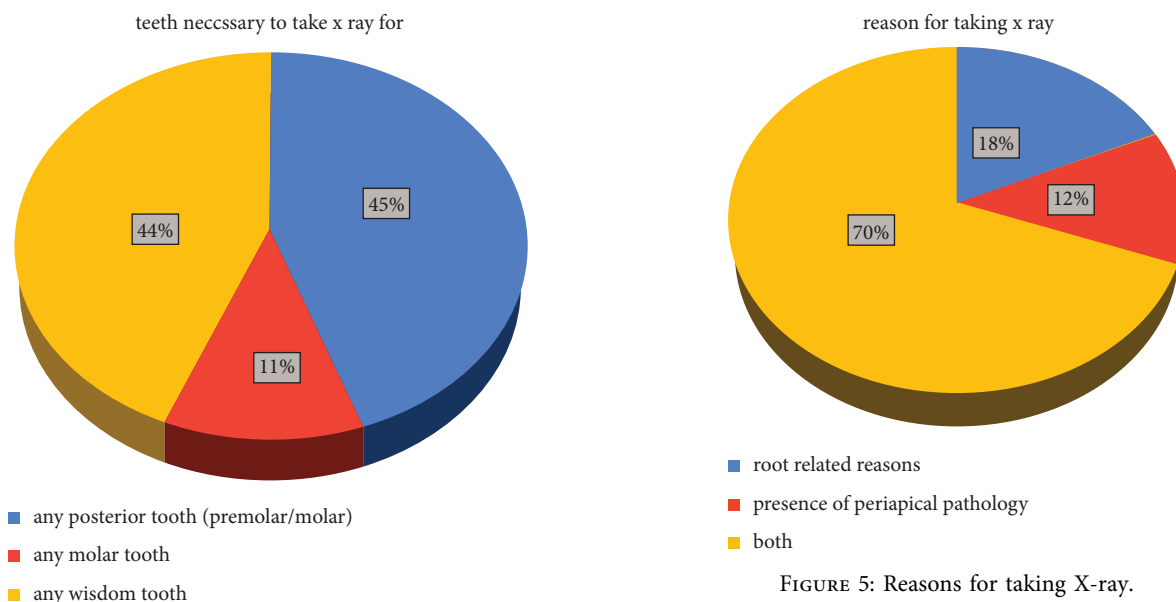

FIGURE 4: Teeth necessary to take X-ray for.

FIGURE 5: Reasons for taking X-ray.

medico-legal claims by the patient [20]. Medico-legal obligations, as the study suggests, do not enjoy the same level of awareness and implementation among different countries.

It is worth mentioning that dental practitioners should consider the radiation hazard if a radiographic examination is to be considered. Luckily, the introduction of digital periapical radiography seems to offer less radiation hazard compared to the conventional periapical film [22]. This could encourage dentists who work in well-equipped dental centers to use digital periapical radiographs in their practice.

Over half of the respondents preferred periapical radiographs before dental extraction. Understandably, periapical radiography provides more accurate information about the tooth condition compared to orthopantomography. Periapical radiographs are the gold standard two-dimensional imaging method. It offers adequate information

about the roots and associated pathologies [23, 24]. Cone beam computed tomography was preferred by a small minority of the participants, despite its superiority [25]. This radiographic modality is more expensive and not available in most private dental practice premises.

Orthopantomography has been chosen by almost half of the respondents, either alone or in conjunction with periapical radiographs. Given the limited view provided by periapical radiographs, the orthopantomography has the advantage of providing an overview of dental arches and jawbones. Besides, it is a useful alternative imaging technique for patients with severe gag reflexes [24, 26]. However, it has a major drawback, which is the superimposition at the premolar area. This technique-related superimposition affects the clarity of the image in this particular region [27].

The country of current practice influences the choice of teeth to be examined radiographically. According to the study data, molars do not have a particular radiographical

feature compared to premolars. Both molars and premolars need to be examined for their roots and their relationship with the adjacent vital structures, such as the maxillary sinus [28–30] and the inferior alveolar canal, especially for impacted lower third molars [31, 32].

Neither qualification nor years of experience seem to influence the dentist's decision regarding the choice of X-ray type and what is it needed for. This might reflect that radiographic investigation is a matter of regulation rather than opinion. Whether this opinion is influenced by the qualification or the experience is debatable.

An important limitation of the study is the number of respondents. Wider participation would provide better insight into the differences in practice regarding radiographic examination before dental extraction.

Nevertheless, the dentists' responses could help to establish a guideline for academic Iraqi dental institutes. These guidelines can be implemented in both the public and private sectors.

## 6. Conclusion

The study showed that there is no universally adopted protocol regarding the use of dental radiography before dental extraction. The country of practice appears to govern the dentists' decisions regarding the need for an X-ray and the type of radiography prior to dental extraction. Periapical radiographs for posterior teeth seem to be the preferable choice before dental extraction.

## Data Availability

Data are available upon request.

## Conflicts of Interest

The authors declare that they have no conflicts of interest.

## References

- [1] S. Delpachitra, A. Sklavos, and R. Kumar, *Principles of Dentoalveolar Extractions*, John Wiley & Sons, West Sussex, UK, 2021.
- [2] C. Duman, "YouTube™ quality as a source for parent education about the oral hygiene of children," *International Journal of Dental Hygiene*, vol. 18, no. 3, pp. 261–267, 2020.
- [3] G. Minervini, D. Russo, A. S. Herford et al., "Teledentistry in the management of patients with dental and temporomandibular disorders," *BioMed Research International*, vol. 2022, Article ID 7091153, 7 pages, 2022.
- [4] V. V. Tachalov, L. Y. Orekhova, T. V. Kudryavtseva et al., "Making a complex dental care tailored to the person: population health in focus of predictive, preventive and personalised (3P) medical approach," *The EPMA Journal*, vol. 12, no. 2, pp. 129–140, 2021.
- [5] M. Woodward and A. J. Rugg-Gunn, "Chapter 8: milk, yoghurts and dental caries," *Monographs in Oral Science*, vol. 28, pp. 77–90, 2020.
- [6] W. L. Adeyemo, A. L. Ladeinde, and M. O. Ogunlewe, "Influence of trans-operative complications on socket healing following dental extractions," *The Journal of Contemporary Dental Practice*, vol. 8, 2007.
- [7] O. Gbotolorun, I. Dipo-Fagbemi, A. Olojede, S. Ebigwei, and J. Adetoye, "Are systemic antibiotics necessary in the prevention of wound healing complications after intra-alveolar dental extraction?" *International Journal of Oral and Maxillofacial Surgery*, vol. 45, no. 12, pp. 1658–1664, 2016.
- [8] N. Rogers and C. Pickett, *Basic Guide to Oral and Maxillofacial Surgery*, John Wiley & Sons, Chennai, India, 1st edition, 2017.
- [9] J. R. Hupp, "Principles of routine exodontia," in *Contemporary Oral and Maxillary Surgery*, J. R. Hupp and M. R. Tucker, Eds., ELSEVIER, Philadelphia, PA, USA, 7th edition, 2019.
- [10] L. Andersson, "Dentoalveolar surgery," in *Essentials of Oral and Maxillofacial Surgery*, M. A. T. Pogrel, K.-E. Kahnberg, and L. Andersson, Eds., John Wiley & Sons, West Sussex, UK, 1st edition.
- [11] K. P. Hall and C. A. Klene, "Routine extraction of teeth," in *ATLAS OF ORAL & MAXILLOFACIAL SURGERY*, D. KADEMANI and P. S. TIWANA, Eds., Elsevier, Missouri, MO, USA, 2016.
- [12] D. Oreadi, "Surgical extractions," in *Manual of Oral Surgery for the General Dentist*, P. Mehra and R. D'Innocenzo, Eds., John Wiley & Sons, Hoboken, NJ, USA, 2nd edition, 2016.
- [13] S. Delpachitra, A. Sklavos, and R. Kumar, Eds., *Principles of Dentoalveolar Extractions*, John Wiley & Sons, West Sussex, UK, 2021.
- [14] S. Barbhui, R. Shetty, P. Joshi et al., "Evaluation of root anatomy and canal configuration of human permanent maxillary first molar using cone-beam computed tomography: a systematic review," *International Journal of Environmental Research and Public Health*, vol. 19, no. 16, Article ID 10160, 2022.
- [15] B. M. Chang, D. M. Munoz, R. B. Donoff, T. Kinnunen, and R. F. Wright, "A 10-year survey of US deans: trends, challenges, and mentoring in prosthodontics. Part 2," *Journal of Prosthodontics*, vol. 21, no. 1, pp. 65–72, 2012.
- [16] Department of Scientific Information, E.S.T.R., Ada Science & Research Institute, and Llc, *X-Rays/Radiographs*, American Dental Association, Chicago, IL, USA, 2021.
- [17] K. Horner and K. A. Eaton, *Selection Criteria for Dental Radiography*, Faculty of General Dental Practice UK, London, UK, 2018.
- [18] A. T. Jiboon, A. J. Alsheikh, F. Alhamdani, M. Hussein, Z. Waleed, and T. Saad, "The necessity of radiographic investigation before dental extraction from a student's perspective," *Asian Journal of Oral Health and Allied Sciences*, vol. 12, no. 11, pp. 11–15, 2022.
- [19] L. D. Pollan, "Professionalism and ethics," in *Fonseca, ORAL and MAXILLOFACIAL SURGERY*, D. E. Frost, B. Le, and M. P. Powers, Eds., Elsevier, Missouri, MO, USA, 3rd edition, 2018.
- [20] R. Gambhir, A. Vashist, R. Sohi, P. Talwar, and S. Parhar, "Legal modalities in dental patient management and professional misconduct," *SRM Journal of Research in Dental Sciences*, vol. 5, no. 2, p. 91, 2014.
- [21] S. J. Pharande, "Medicolegal aspects of dental practice—an overview," *Journal of Dental & Allied Sciences*, vol. 1, no. 1, p. 1, 2012.
- [22] M. Alcaraz, C. Parra, Y. Martinez Beneyto, E. Velasco, and M. Canteras, "Is it true that the radiation dose to which patients are exposed has decreased with modern radiographic

- films?" *Dentomaxillofacial Radiology*, vol. 38, no. 2, pp. 92–97, 2009.
- [23] Z. B. Arslan, H. Demir, D. Berker Yildiz, and F. Yasar, "Diagnostic accuracy of panoramic radiography and ultrasonography in detecting periapical lesions using periapical radiography as a gold standard," *Dentomaxillofacial Radiology*, vol. 49, no. 6, Article ID 20190290, 2020.
- [24] G. M. Ness and K. C. Powers, "Basic and complex exodontia and surgical management of impacted teeth," in *Fonseca ORAL and MAXILLOFACIAL SURGERY*, M. P. Powers, D. E. Frost, and B. Le, Eds., Elsevier, Missouri, MO, USA, 3rd edition, 2018.
- [25] I. G. G. Choi, A. R. G. Cortes, E. S. Arita, and M. A. P. Georgetti, "Comparison of conventional imaging techniques and CBCT for periodontal evaluation: a systematic review," *Imaging science in dentistry*, vol. 48, no. 2, pp. 79–86, 2018.
- [26] W. C. Scarfe, G. F. Williamson, and C Gamble Company, *Practical Panoramic Radiography*, Oral B, Belmont, CA, USA, 2011.
- [27] K. Kamburoğlu, E. Kolsuz, S. Murat, S. Yuksel, and T. Ozen, "Proximal caries detection accuracy using intraoral bitewing radiography, extraoral bitewing radiography and panoramic radiography," *Dentomaxillofacial Radiology*, vol. 41, no. 6, pp. 450–459, 2012.
- [28] Y. Gu, C. Sun, D. Wu, Q. Zhu, D. Leng, and Y. Zhou, "Evaluation of the relationship between maxillary posterior teeth and the maxillary sinus floor using cone-beam computed tomography," *BMC Oral Health*, vol. 18, no. 1, pp. 164–167, 2018.
- [29] R. R. Fry, D. Patidar, S. Goyal, and A. Malhotra, "Proximity of maxillary posterior teeth roots to maxillary sinus and adjacent structures using Denta scan®," *Indian Journal of Dentistry*, vol. 7, no. 3, p. 126, 2016.
- [30] A. Sharan and D. J. O. S. Madjar, "Correlation between maxillary sinus floor topography and related root position of posterior teeth using panoramic and cross-sectional computed tomography imaging," *Oral Surgery, Oral Medicine, Oral Pathology, Oral Radiology & Endodontics*, vol. 102, no. 3, pp. 375–381, 2006.
- [31] K. Nakamori, K. Fujiwara, A. Miyazaki et al., "Clinical assessment of the relationship between the third molar and the inferior alveolar canal using panoramic images and computed tomography," *Journal of Oral and Maxillofacial Surgery*, vol. 66, no. 11, pp. 2308–2313, 2008.
- [32] W. Qi, J. Lei, Y. N. Liu, J. N. Li, J. Pan, and G. Y. Yu, "Evaluating the risk of post-extraction inferior alveolar nerve injury through the relative position of the lower third molar root and inferior alveolar canal," *International Journal of Oral and Maxillofacial Surgery*, vol. 48, no. 12, pp. 1577–1583, 2019.