

Long term evolution of adult onset Still's disease seen in an infectious diseases department

Sir: Adult onset Still's disease was first reported by Bywaters¹ in 1971, who stated that the long term articular prognosis was good. Several studies have shown, however, that severe joint lesions do occur and often leave patients with severe sequelae.²⁻⁵ Cabane *et al*⁶ found that the incidence of hip disease was 50% and that hip replacement was required in seven out of 18 cases. This letter reports the long term outcome of 10 patients with adult onset Still's disease who presented to an infectious diseases department and were followed up for more than three years.

All 10 patients were more than 16 years old (mean 36 years (range 20-56)) and fulfilled the American Rheumatism Association criteria for adult onset Still's disease⁸; in eight patients all four major criteria (fever, arthritis, rash, leucocytosis) were present and the diagnosis was definite. Diagnosis was only probable in two patients because of the absence of the characteristic rash. Arthritis most commonly affected the knees (seven patients), wrists (four), and ankles (two), and was monoarticular (six) or pauciarticular (four) in distribution. The patients were followed up for a mean of 8.9 years (range 3-17).

Long term outcome was assessed according to the disease activity scale defined by Cush *et al*² and is reported in the table. Systemic disease activity was the dominant aspect of the illness in eight out of 10 patients in whom articular involvement was mild or absent. Five of these eight patients had a single episode of systemic disease followed by clinical and biological remission. Currently, they have discontinued treatment after a mean duration of 20 months and a mean follow up period of six years. Three of these eight patients had a polycyclic systemic disease pattern defined by multiple episodes of systemic disease without severe articular involvement. Chronic articular disease was identified in two other patients with polycyclic systemic disease superimposed on persistent peripheral arthritis. Joints in these two patients, including shoulders, wrists, and knees, were affected with asymmetric polyarticular disease. It should be noted that the hip joints were spared. The patients were negative for rheumatoid factor. Radiographs showed moderate subchondral erosions without narrowing of the articular space. Chronic arthritis in these two patients was controlled by a methotrexate regimen. The first patient was treated with this drug for two years (15 mg weekly) and is now asymptomatic, 2.5 years after discontinuation of all treatment. The methotrexate regimen was recently started by the second patient and is controlling the arthritis. Corticosteroid

treatment alone had been ineffective in both these patients. Articular destruction was moderate in both patients and arthrodesis or articular prostheses were not required. Finally, the outcome for all 10 patients was favourable and they remained in functional class I of the American Rheumatism Association functional status classification.

Our observations confirm the favourable prognosis of the systemic manifestations of adult onset Still's disease. Furthermore, they suggest that the prognosis of the articular manifestations may also be favourable. This is not consistent with several earlier studies.³⁻⁵ This discrepancy might be due to differences in the way in which the patients were recruited. Our study group comprised patients admitted to an infectious diseases department owing to prolonged fever of unknown origin without prominent articular signs. Previous studies used groups of patients admitted to departments of internal medicine or rheumatology. Cush *et al*² indeed showed that patients with mild articular manifestations at presentation tend to have a considerably better functional status after prolonged follow up than those with more severe articular manifestations. The shorter follow up periods in this study, as compared with previous studies, might explain the more favourable articular prognosis suggested by our results. Nevertheless, in the group described by Cabane *et al*⁶ joint destruction appeared between one and eight years after the diagnosis and hip destruction in less than four years. In contrast, no hip disease or marked articular destruction were found in our patients with a mean follow up of 8.9 years.

BERTRAND GODEAU
CATHERINE LEPOT
CHRISTIAN PERRONNE
DOMINIQUE SALMON-CERON
JEAN-LOUIS VILDE
*Department of Infectious
and Tropical Diseases
Bichat/Claude Bernard Hospital
Paris
France*

MARCEL FRANCIS KAHN
*Department of Rheumatology
Bichat/Claude Bernard Hospital
Paris, France*

Correspondence to: Dr B Godeau, 68 Bd Arago, 75013 Paris, France.

- 1 Bywaters E G L. Still's disease in the adult. *Ann Rheum Dis* 1971; 30: 121-33.
- 2 Cush J J, Medsger T A, Christy W C, Herbert D C, Cooperstein L A. Adult onset Still's disease: clinical course and outcome. *Arthritis Rheum* 1987; 30: 186-94.
- 3 Larson E B. Adult Still's disease: evolution of a clinical syndrome and diagnosis, treatment, and follow-up of 17 patients. *Medicine (Baltimore)* 1984; 63: 82-91.
- 4 Ohta A, Yamaguchi M, Kaneoka H, Nagayoshi T, Hida M. Adult Still's disease: review of 228

cases from the literature. *J Rheumatol* 1987; 14: 1139-46.

- 5 Cabane J, Michon A, Ziza J M, *et al*. Comparison of long term evolution of adult onset and juvenile onset Still's disease, both followed up for more than 10 years. *Ann Rheum Dis* 1990; 49: 283-5.
- 6 Reginato A J, Schumacher H R, Baker D G, O'Connor C R, Ferreiros J. Adult onset Still's disease: experience in 23 patients and literature review with emphasis on organ failure. *Semin Arthritis Rheum* 1987; 17: 39-57.

Septic arthritis due to *Nocardia caviae*

Sir: A 75 year old man from a nursing home with past medical history of osteoarthritis, mild diet controlled non-insulin dependent diabetes mellitus, and hypertension was admitted in October 1988 with loculated left pleural effusion and infiltrates in the left lower lung field. Despite extensive evaluation no definite cause could be found. The patient was treated intravenously with antibiotics and was discharged after his condition stabilised.

In January 1990, while he was in hospital after peripheral vascular surgery, he developed left knee joint pain. Physical examination at that time showed an elderly, moderately built man with blood pressure 130/70, pulse rate 84/min, temperature 37.5°C. Chest examination showed decreased breath sounds and dry rales at the left base. There was a grade II/VI systolic ejection murmur at the right upper sternal border with regular heart rhythm. Examination of the left knee showed heat, marked tenderness, decreased range of motion, and moderate synovial effusion. The aspirated joint fluid was purulent and had a rosy colour. The white blood cell count showed 415×10^9 cells/l, of which 93% were neutrophils. Empirical treatment was started with nafcillin intravenously 6 g/day. After three days culture of this fluid yielded *Nocardia caviae*. Drug treatment was switched to trimethoprim 160 mg-sulphamethoxazole 800 mg every 12 hours orally with subsequent addition of amoxycillin-clavulanate 500 mg every eight hours orally. Blood and sputum cultures were negative. The chest radiograph was stable and showed persistent minimal left pleural effusion with pleural reaction, which had not changed for 14 months. An x ray examination of the left knee showed degenerative changes, soft tissue swelling with joint effusion, and no sign of osteomyelitis.

Left knee arthrocentesis was performed periodically to monitor the progression of the disease. The leucocyte count in the synovial fluid gradually decreased with change of colour to opaque yellow despite persistent growth of *N. caviae*. After six weeks of antibiotic treatment the synovial fluid white cell count was 4.9×10^9 cells/l and it was sterile. The patient's symptoms and signs of septic arthritis gradually improved. Treatment with amoxycillin-clavulanate was continued for a total of 12 weeks. Trimethoprim-sulphamethoxazole was discontinued after eight weeks because of a minimal rise in blood urea and creatinine. No further synovial fluid accumulation has been noted, and the patient has continued to have a functionally stable left knee.

Nocardia caviae is an uncommon cause of human disease, usually seen in immunocompromised hosts. Although septic arthritis caused by *N. asteroides*¹⁻³ and *N. brasiliensis*⁴ has been described, nocardial arthritis due to *N. caviae*, to our knowledge, has not been previously reported.

The predisposing factors for nocardial infection in the patient described here were mild, diet controlled non-insulin dependent

Treatment and outcome of 10 patients with adult onset Still's disease followed up for more than three years

Case No	Duration of follow up (years)	Treatment*	Duration of initial treatment (months)	Outcome
1	8	CS, MTX	12	Chronic articular
2	14	CS, MTX	6	Chronic articular
3	6	CS	36	Polycyclic systemic
4	17	CS	8	Polycyclic systemic
5	15	CS	180	Polycyclic systemic
6	3	CS	5	Monocyclic systemic
7	7	CS	30	Monocyclic systemic
8	5.5	CS, ASA	30	Monocyclic systemic
9	5.5	CS	30	Monocyclic systemic
10	8	ASA	6	Monocyclic systemic

*ASA=acetylsalicylic acid; CS=corticosteroid; MTX=methotrexate.

diabetes mellitus and hypertension, inactive lifestyle at a nursing home with chronic osteoarthritis and minimal persistent left pleural disease of over one year's duration and of uncertain cause. The patient had also been treated for herpes zoster infection about one year before the development of nocardial arthritis. Possibly, therefore, he might have had a subnormal immune defence mechanism against opportunistic infections. The patient's chest radiograph showed marked improvement in pleural disease after treatment of the arthritis with trimethoprim-sulphamethoxazole/amoxycillin-clavulanate. This suggests that the portal of entry was the respiratory tract, and the patient might have had chronic pleural disease with culture negative nocardial infection.

Successful treatment of nocardial septic arthritis seem to require prolonged antibiotic treatment for three to six months or longer.⁵ From among all the antibiotics tested in vivo and in vitro, the use of trimethoprim-sulphamethoxazole in the treatment of human nocardiosis has been well established.^{5,6} There is some evidence to suggest that amoxycillin-clavulanate may be useful in the treatment of nocardial infections.⁷

In summary, septic arthritis due to *Nocardia caviae* occurred in an elderly patient with multiple underlying diseases and was successfully treated with trimethoprim-sulphamethoxazole/amoxycillin-clavulanate combination antibiotic regimen. To our knowledge, *N. caviae* arthritis has not been previously reported. Nocardial infection must be considered when undiagnosed, longstanding pleuropulmonary disease persists in an immunocompromised patient who later develops septic arthritis. Finally, although it requires the long term use of antibiotics, septic arthritis due to *N. caviae* can be treated successfully.

N P TORRE
B K KIM
Sisters of Charity Hospital
2157 Main Street
Buffalo, New York 14214
USA

- 1 DiVittorio G, Carpenter J T Jr, Bennett J C. Arthritis in systemic nocardiosis. *South Med J* 1982; 75: 507-8.
- 2 Wilkerson R D, Taylor D C, Opal S M, Curl W W. Nocardia asteroides sepsis of the knee. *Clin Orthop* 1985; 197: 206-8.
- 3 Rao K V, O'Brien T J, Anderson R C. Septic arthritis due to Nocardia asteroides after successful kidney transplantation. *Arthritis Rheum* 1981; 24: 99-101.
- 4 Cons F, Trevino A, Lavallo C. Septic arthritis due to Nocardia brasiliensis (letter). *J Rheumatol* 1985; 12: 1019-21.
- 5 Curry W A. Human nocardiosis, a clinical review with selected case reports. *Arch Intern Med* 1980; 140: 818-26.
- 6 Adams H G, Beeler B A, Wann L S, Chin C K, Brooks G F. Synergistic action of trimethoprim and sulphamethoxazole for Nocardia asteroides: efficacious therapy in five patients. *Am J Med Sci* 1984; 287: 8-12.
- 7 Kitzis M D, Gutmann L, Acar J F. In-vitro susceptibility of Nocardia asteroides to 21 B-lactam antibiotics, in combination with three B-lactamase inhibitors, and its relationship to the B-lactamase content. *J Antimicrob Chemother* 1985; 15: 23-30.

Sex ratios in HLA related autoimmune disease

Sir: With respect to the interesting article by James¹ we would like to describe data which support the hypothesis that sex ratios are disturbed in the families of probands with HLA related autoimmune disease.

Primary Sjögren's syndrome is a heterogeneous disease with a strong female pre-

Female: male sex ratio among family members of patients with primary Sjögren's syndrome

	Women	Men	χ^2 or Fisher's test	p Value
Index cases (n)	38	2	20.3	<0.001
Total relatives* (n)	150	74	13.3	<0.001
Relatives in study† (n)	142	65	95.4	<0.001
Siblings in study (n)	49	27	3.25	<0.1
Offspring of probands (n)	19	22	0.11	<0.1

*Refers to the potential pool of relatives.

†Refers to the relatives actually seen.

ponderance.² A large family study of the disease has been completed in north east England and confirmed the association between HLA-DR3 and primary Sjögren's syndrome.³ The families were ascertained from 40 white probands who all satisfied Fox's criteria for definite primary Sjögren's syndrome.⁴ Two hundred and seven relatives from a potential pool of 224 were included. The table shows the female: male sex ratio among the family members.

There was a trend for a female excess in siblings, though this did not reach statistical significance. A significant female preponderance, however, was seen in index cases and for the relatives as a whole. The availability of all the family pedigrees shows this to be a true phenomenon and not merely attributable to those consenting to the study.

We have reported definite/probable primary Sjögren's syndrome occurring exclusively in the female relatives with a strong association with HLA-DR3 (5/8 (63%)).³ In addition, a cohort of young relatives (under 45 years) who expressed some features consistent with primary Sjögren's syndrome were also identified. Twenty eight of these 45 subjects were female (female: male ratio 1.65:1, $\chi^2=1.365$, NS). For these women there was a strong association with HLA-DR3 (18/28 (64%)) compared with the association for the men (5/17 (29%), $\chi^2=3.85$, $p<0.05$). We suggested that these women may be at risk of developing definite primary Sjögren's syndrome in the future, and a prospective study will help to support or refute this hypothesis.

This suggests that the inheritance of HLA-DR3 may influence the sex ratio of the offspring as well as the susceptibility to primary Sjögren's syndrome.

HELEN FOSTER
CLIVE KELLY
IAN GRIFFITHS
Department of Rheumatology
Royal Victoria Infirmary
Newcastle upon Tyne
NE1 4LP

- 1 James W H. Sex ratios and hormones in HLA related rheumatic diseases. *Ann Rheum Dis* 1991; 50: 401-4.
- 2 Strand V, Talal N. Advances in the diagnosis and concept of Sjögren's syndrome (autoimmune exocrinopathy). *Bull Rheum Dis* 1979; 30: 1046-76.
- 3 Foster H, Walker D, Charles P, Kelly C, Cavanagh G, Griffiths I. Association of DR3 with susceptibility to and severity of primary Sjögren's syndrome in a family study. *Br J Rheumatol*. In press.
- 4 Fox R I, Robinson C, Curd J, Cozin F, Howell F V. Sjögren's syndrome: proposed criteria for rheumatoid arthritis. *Arthritis Rheum* 1986; 29: 577-85.

Nanocolloid scintigraphy for rheumatic diseases of the hands

Sir: The importance of early diagnosis of inflammatory rheumatic diseases has been emphasised recently. Nevertheless, the

medical history and the physical examination of patients are difficult to assess, and laboratory and radiological modifications are often delayed. For several years scintigraphy has been proposed as a helpful device for diagnosis of initial or atypical bone and joint diseases. Most studies were performed with technetium-99m (^{99m}Tc) bisphosphonates, but other isotopes are now available.¹ Among these, ^{99m}Tc labelled nanocolloid, which spreads to the extravascular space at sites of inflammation with increased vascular permeability² is under study. As its clinical usefulness is still a matter for debate we compared joint pain, joint swelling, radiographs, and a palmar view scintigraphy (45 minutes after intravenous injection of 925 MBq of ^{99m}Tc nanocolloid; 200 000 counts or 15 minutes) of the hands of 27 subjects (seven controls, five patients with nodular osteoarthritis, and 15 with classical or definite rheumatoid arthritis (RA)) who were examined in our department. The wrist, the metacarpal joints, the interphalangeal joint of the thumb, and the second to fifth proximal interphalangeal joints of each hand were included in the study, giving a total of 594 joints.

Joint pain and swelling, radiographic abnormalities, and nanocolloid scintigraphy were estimated on a four point scale: 0 representing a normal and 3 a very painful or swollen joint, a severe radiological change, or a marked increase of the isotopic uptake. The clinical assessment was made just after radiography and scintigraphy by an observer who was unaware of the results of the previous investigations. Six patients with RA also underwent ^{99m}Tc diphosphonopropane-dicarboxylic acid scintigraphy on adjoining days.

Joint isotopic uptake was usually easily discernible, but interpretation was difficult in several subjects owing to diffuse longitudinal uptake (fig 1) attributed to tenosynovial accumulation in three of seven controls, three of five patients with nodular osteoarthritis (without tenosynovitis), and four of 15 patients

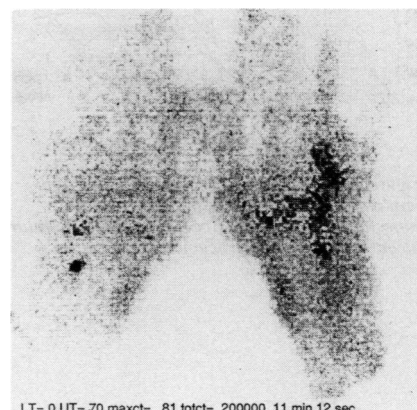

Figure 1 Technetium-99m labelled nanocolloid scintigram. Accumulation in the joints and along the tenosynovial sheath of the fourth left finger.