



Since January 2020 Elsevier has created a COVID-19 resource centre with free information in English and Mandarin on the novel coronavirus COVID-19. The COVID-19 resource centre is hosted on Elsevier Connect, the company's public news and information website.

Elsevier hereby grants permission to make all its COVID-19-related research that is available on the COVID-19 resource centre - including this research content - immediately available in PubMed Central and other publicly funded repositories, such as the WHO COVID database with rights for unrestricted research re-use and analyses in any form or by any means with acknowledgement of the original source. These permissions are granted for free by Elsevier for as long as the COVID-19 resource centre remains active.

Journal Pre-proof

Aseptic meningitis after BNT-162b1 COVID-19 vaccination

Amanda CY. Chan, Benjamin YQ. Tan, Yihui Goh, Shaun SY. Tan, Paul A. Tambyah



PII: S2666-3546(21)00209-X

DOI: <https://doi.org/10.1016/j.bbih.2021.100406>

Reference: BBIH 100406

To appear in: *Brain, Behavior, & Immunity - Health*

Received Date: 24 August 2021

Revised Date: 6 November 2021

Accepted Date: 11 December 2021

Please cite this article as: Chan, A.C., Tan, B.Y., Goh, Y., Tan, S.S., Tambyah, P.A., Aseptic meningitis after BNT-162b1 COVID-19 vaccination, *Brain, Behavior, & Immunity - Health* (2022), doi: <https://doi.org/10.1016/j.bbih.2021.100406>.

This is a PDF file of an article that has undergone enhancements after acceptance, such as the addition of a cover page and metadata, and formatting for readability, but it is not yet the definitive version of record. This version will undergo additional copyediting, typesetting and review before it is published in its final form, but we are providing this version to give early visibility of the article. Please note that, during the production process, errors may be discovered which could affect the content, and all legal disclaimers that apply to the journal pertain.

© 2021 Published by Elsevier Inc.

Aseptic Meningitis After BNT-162b1 COVID-19 Vaccination

***Amanda CY Chan^{1,2}, *Benjamin YQ Tan^{1,2}, Yihui Goh¹, Shaun SY Tan³, Paul A Tambyah^{2,4}**

*The first 2 authors contributed equally to the manuscript

1. Division of Neurology, Department of Medicine, National University Health System, Singapore
2. Department of Medicine, Yong Loo Lin School of Medicine, National University of Singapore, Singapore
3. Department of Laboratory Medicine, National University Hospital, Singapore.
4. Division of Infectious Diseases, Department of Medicine, National University Health System, Singapore

Corresponding Author:

Amanda CY Chan, MBBS, MRCP (UK), FRCP (Edin)
Senior Consultant, Division of Neurology, Department of Medicine, National University Health System, Singapore
Email: amanda_chan@nuhs.edu.sg
Contact: (065) 6779-5555

The COVID-19 pandemic has had an unprecedented impact on healthcare systems globally, giving rise to significant morbidity and mortality. Vaccination has been widely regarded as the most important strategy to contain the pandemic. Whilst local side-effects of the BNT-162b1 (Pfizer-BioNTech) vaccine are well known, concern has emerged due to sporadic reports of immune-mediated adverse effects.^{1,2} As of August 19, 2021, 4.54 million individuals had received COVID-19 vaccines in Singapore.³ We report a case series of two patients who developed aseptic meningitis after vaccination.

Informed Consent

Written informed consent was obtained from both patients for publication of this case series. A copy of the written consent is available for review.

Case Presentation

Case 1. A 43-year-old woman presented 4 days after the second dose of BNT-162b1 vaccination with fever, severe headache, myalgia, and generalized papular rashes over her trunk, back, upper and lower limbs. Apart from uterine fibroids, she had no significant past medical history. She was managed initially as for infectious meningitis with ceftriaxone and acyclovir. Brain magnetic resonance imaging (MRI) was performed which showed no abnormal parenchymal or leptomeningeal enhancement. Serum C-reactive protein (CRP) and her erythrocyte sedimentation rate (ESR) were elevated at 162mg/L and 54mm/hr respectively. Lumbar puncture revealed a mildly elevated opening pressure of 22cmH₂O, and cerebrospinal fluid (CSF) assessment revealed a lymphocytic pleocytosis of 265 leukocytes/uL with an elevated protein of 0.96g/L. Flow cytometry of the CSF showed leukocytes comprising predominantly small T-cells (84% of total nucleated cells) admixed with smaller numbers of monocytes, B, and NK-cells. In addition, the CD4⁺ T-cell population was moderately expanded resulting in a skewed CD4:CD8 ratio of 8.4. B and NK-cells were non-clonal and unremarkable in phenotype. Other extensive investigations for an underlying infectious, malignant or auto-immune etiology were unremarkable (Table 1). Antimicrobials were subsequently stopped, and the patient was managed with non-steroidal anti-inflammatory drugs (NSAIDs). Her symptoms of fever, myalgia and rashes completely resolved and her headache improved upon discharge. At follow-up one month later, she remained well and asymptomatic.

Case 2. A 38-year-old woman with no past medical history reported a new-onset headache, nausea and neck pain starting on day 10 after the first dose of BNT-162b1 vaccination. She presented to our hospital at about 3 weeks post vaccination as her headache was persistent and debilitating. Brain magnetic resonance imaging (MRI) showed a tiny 0.4 cm enhancing linear focus seen in the right hemispheres with faint T2W/FLAIR hyperintensity suggestive of a capillary telangiectasia, with otherwise no abnormal parenchymal or leptomeningeal enhancement. Her ESR was elevated at 31mm/hr. Lumbar puncture revealed a normal opening pressure of 17cmH₂O, and CSF assessment revealed lymphocytic pleocytosis of 340 leukocytes/uL with an elevated protein of 0.74g/L. Unmatched oligoclonal bands were present in the CSF. Flow cytometry of the CSF showed hypercellularity, comprising mostly T-cells (88.7% of total nucleated cells) and increased numbers of NK-cells (8.7% of total cells). Smaller numbers of monocytes, B-cells and plasma cells were also present. T-cells showed a mildly skewed CD4:CD8 ratio of 3.9. B and NK-cells were unremarkable in phenotype and non-clonal. Other investigations were unremarkable (Table 1). She was treated with non-steroidal anti-inflammatory drugs (NSAIDs) and her headache had resolved upon discharge. The patient remained well and asymptomatic at one-month follow-up.

In both patients, SARS-CoV2 PCR tests of a nasopharyngeal swab sent during their admissions returned as negative. We determined antibody status in the patients' serum and CSF using the Elecsys Anti-SARS-CoV-2 antibody tests (Roche Diagnostics, Switzerland) according to the manufacturer's

instructions for serum. These are electrochemiluminescent sandwich immunoassays using a recombinant protein targeting the nucleocapsid (N) and spike (S) antigens respectively. Both patients demonstrated presence of spike antibodies in both sera and CSF, but absence of nucleocapsid antibodies suggesting that they have had mRNA vaccines targeting the spike protein, but no prior exposure to COVID-19 (Figure 1).⁴

Discussion

As of November 2, 2021, 7.13 billion doses of COVID-19 vaccines have been administered globally, with 49.7% of the world population having received at least one dose of a COVID-19 vaccine. In Singapore, 82.7% of the population is fully vaccinated.⁵ While the benefits of the COVID vaccines far outweigh the risks, side effects continue to be reported, some of which are common, such as headache⁶, and others are much rarer. Although most of these headaches are benign and self-limiting, in patients with severe symptoms, the possible differential diagnosis of aseptic meningitis needs to be investigated.

The incidence of aseptic meningitis varies worldwide and with age. It has been reported as 37 cases per 10,000 admissions in Singapore⁷ in a pediatric cohort, while it has been reported as 11 cases per 100,000 person-years in the United States of America⁸. Children are expected to have a higher annual incidence, ranging from 70 cases per 100,000 in children younger than one year, 5.2 cases per 100,000 in children one to 14 years of age, and 7.7 per 100,000 in adults in Europe.^{9,10} Drug-induced aseptic meningitis is rare and a diagnosis of exclusion. Common causative agents would include nonsteroidal anti-inflammatory drugs, antimicrobials, intravenous immunoglobulin, intrathecal agents, and vaccines.¹¹ The initial reports and observations of aseptic meningitis after measles-mumps-rubella (MMR) vaccines were case reports and case series. This risk was later confirmed at 1 per 10,000 – 15,000 doses upon post-marketing surveillance.¹² While further surveillance is required to prove association and causation of COVID vaccination and aseptic meningitis in our patients, we believe that it is important to alert clinicians of this potential association.

Saito et al. recently reported a similar case of aseptic meningitis after administration of the BNT-162b1 (Pfizer-BioNTech) vaccine.¹³ Aseptic meningitis after vaccination has previously been detailed in influenza¹⁴ and mumps, measles and rubella vaccinations¹⁵. mRNA vaccines utilize the translational machinery of cells to produce properly folded and fully functional proteins. The majority of the protein produced will be incorporated as a part of the class I major histocompatibility complexes (MHC), and presented to CD8+ and CD4+ cells. Host dendritic cells that are transfected by an mRNA vaccine process the assembly of class II MHC and present it to immune cells.¹⁶

Antibodies directed at the spike protein are elevated in both our patients in both sera and CSF. Patient 1 had a total spike antibody of >250 U/mL (non-reactive (NR) <0.8 U/mL) in the sera and CSF, while Patient 2 had a level of 83.4 U/mL in the sera, and 0.9 U/mL (NR<0.8 U/mL) in the CSF. A high CD4+/CD8+ ratio in the blood has been associated with a good response towards other vaccines and a predictor of higher antibody titers^{17,18} in certain populations.¹⁹ CD4+ T cells regulate the response of CD8+ T cells after vaccination through complex mechanisms.²⁰ The CD4+/CD8+ ratio has been used as a marker of immune activation and immune senescence in acquired immunodeficiency syndrome (AIDS) and non-AIDS events.²¹ In the CSF, adaptive immune cells have different phenotypes. Proportions of T cell subsets were significantly increased in neuroinflammatory disorders, with CD4+ T cells proportionally more expanded than in CD8+ T cells.²² An elevated CSF CD4+/CD8+ ratio has been reported in aseptic meningitis²³, multiple sclerosis, tension headache²⁴, neurosarcoidosis²⁵ and myasthenia gravis²⁶. Notably, in aseptic meningitis, CD4+ T lymphocytes were found to be increased in the acute phase, and decreased in the recovery phase, while CD8+ T-lymphocytes gradually accumulated in the recovery phase²⁷, translating to a high CD4+/CD8+ ratio in the acute phase of aseptic meningitis, and a low CD4+/CD8+ ratio in the recovery phase. A strong neuroinflammatory response

is seen in both of our patients described here, with elevated CD4+/CD8+ ratio of 8.4 in Patient 1, and 3.9 in Patient 2 in the CSF, reflecting the acute phase of aseptic meningitis and immune activation.

While the blood brain barrier (BBB) is usually impermeable to circulating leukocytes and antibodies, in some neurological infections, antigens are presented to the endothelial basement membrane and parenchymal basement membrane, causing antigen-specific CD4+ T cells to secrete IFN- γ . This reduces tight junctions between endothelial cells, allowing a regulated opening of the BBB for the entry of antibodies to enter in order to provide protection against neurotropic viruses. However, controlled access is required in order to prevent autoreactive CD4+ T-cells from destroying vascular barriers and the BBB as occurs with an unregulated immune system.¹⁰ In a study of 31 patients with COVID-19 and neurological manifestations the majority had a low ratio of CSF to serum IgG suggesting that the presence of antibodies in the CSF was due to a leaky BBB. On the other hand, there are reports of patients with COVID disease who had evidence of intrathecal synthesis of antibodies by various indices or measures such as albumin ratios or unmatched oligoclonal bands.^{28,29} The one previous report of aseptic meningitis following mRNA vaccination (also in a middle aged Asian woman interestingly) showed a serum:CSF SARS-CoV2 antibody ratio of >2 without evidence of intrathecal synthesis. For other causes of vaccine induced aseptic meningitis detected through pharmacovigilance exercises, the pathophysiology has not been clearly defined¹⁴, however with the live attenuated yellow fever vaccine, intrathecal synthesis of antibodies has been documented in cases of aseptic meningitis.³⁰ Our two cases had high ratios of serum:CSF antibody levels, however, at least one case had mismatched oligoclonal bands suggesting the possibility of intrathecal synthesis of antibodies to the spike protein.

Conclusion

The mRNA vaccines currently in use are known to be reactogenic with a range of inflammatory adverse events which have not been completely explained, such as myocarditis in young men. Aseptic meningitis might be another complication that clinicians need to be alerted to, although larger surveillance studies are needed to establish if indeed post vaccination rates of aseptic meningitis are consistently above baseline. Both our cases and the previous Japanese case recovered completely with no residual neurological deficits. At present, the benefits of vaccination with these vaccines outweigh the risks although the quest for a better vaccine with fewer adverse effects and the ability to prevent transmission in addition to preventing severe disease must continue.

References

1. Cines DB, Bussel JB. SARS-CoV-2 vaccine-induced immune thrombotic thrombocytopenia. In: Mass Medical Soc; 2021.
2. Rela M, Jothimani D, Vij M, Rajakumar A, Rammohan A. Auto-immune hepatitis following COVID vaccination. *Journal of Autoimmunity*. 2021;123:102688.
3. Oxford Martin School UoO. Our World in Data. Coronavirus (COVID-19) Vaccinations Web site. <https://ourworldindata.org/covid-vaccinations?country=SGP>. Published 2021. Accessed August 22, 2021, 2021.
4. Ebinger JE, Fert-Bober J, Printsev I, et al. Antibody responses to the BNT162b2 mRNA vaccine in individuals previously infected with SARS-CoV-2. *Nature Medicine*. 2021;27(6):981-984.
5. Hannah Ritchie EM, Lucas Rod�s-Guirao, Cameron Appel, Charlie Giattino, Esteban Ortiz-Ospina, Joe Hasell, Bobbie Macdonald, Diana Beltekian, Max Roser Coronavirus Pandemic (COVID-19). <https://ourworldindata.org/coronavirus>. Published 2020. Accessed 3 November 2021, 2021.
6. Sekiguchi K, Watanabe N, Miyazaki N, et al. Incidence of headache after COVID-19 vaccination in patients with history of headache: A cross-sectional study. *Cephalalgia*. 2021;03331024211038654.
7. Tee WS, Choong CT, Lin RV, Ling AE. Aseptic meningitis in children--the Singapore experience. *Ann Acad Med Singap*. 2002;31(6):756-760.
8. Hammer SM, Connolly KJ. Viral aseptic meningitis in the United States: clinical features, viral etiologies, and differential diagnosis. *Curr Clin Top Infect Dis*. 1992;12:1-25.
9. Martin NG, Iro MA, Sadarangani M, Goldacre R, Pollard AJ, Goldacre MJ. Hospital admissions for viral meningitis in children in England over five decades: a population-based observational study. *The Lancet Infectious Diseases*. 2016;16(11):1279-1287.
10. Kupila L, Vuorinen T, Vainionp�� R, Hukkanen V, Marttila RJ, Kotilainen P. Etiology of aseptic meningitis and encephalitis in an adult population. *Neurology*. 2006;66(1):75.
11. Jolles S, Sewell WAC, Leighton C. Drug-Induced Aseptic Meningitis. *Drug Safety*. 2000;22(3):215-226.
12. Miller E, Andrews N, Stowe J, Grant A, Waight P, Taylor B. Risks of Convulsion and Aseptic Meningitis following Measles-Mumps-Rubella Vaccination in the United Kingdom. *American Journal of Epidemiology*. 2007;165(6):704-709.
13. Saito K, Shimizu T, Suzuki-Inoue K, Ishida T, Wada Y. Aseptic meningitis after vaccination of the BNT162b2 mRNA COVID-19 vaccine. *Neurological Sciences*. 2021.
14. Bihan K, Weiss N, Th��ophile H, Funck-Brentano C, Lebrun-Vignes B. Drug-induced aseptic meningitis: 329 cases from the French pharmacovigilance database analysis. *British journal of clinical pharmacology*. 2019;85(11):2540-2546.
15. Miller E, Farrington P, Goldacre M, et al. Risk of aseptic meningitis after measles, mumps, and rubella vaccine in UK children. *The Lancet*. 1993;341(8851):979-982.
16. Park JW, Lagniton PNP, Liu Y, Xu RH. mRNA vaccines for COVID-19: what, why and how. *Int J Biol Sci*. 2021;17(6):1446-1460.
17. Sari F, Taskapan H. Good response to HBsAg vaccine in dialysis patients is associated with high CD4+/CD8+ ratio. *Int Urol Nephrol*. 2012;44(5):1501-1506.
18. Avelino-Silva VI, Miyaji KT, Mathias A, et al. CD4/CD8 Ratio Predicts Yellow Fever Vaccine-Induced Antibody Titers in Virologically Suppressed HIV-Infected Patients. *J Acquir Immune Defic Syndr*. 2016;71(2):189-195.
19. Strazielle N, Creidy R, Marcus C, Boucraut J, Ghersi-Egea JF. T-Lymphocytes Traffic into the Brain across the Blood-CSF Barrier: Evidence Using a Reconstituted Choroid Plexus Epithelium. *PLoS One*. 2016;11(3):e0150945.
20. Laidlaw BJ, Craft JE, Kaech SM. The multifaceted role of CD4+ T cells in CD8+ T cell memory. *Nature Reviews Immunology*. 2016;16(2):102-111.

21. Bruno G, Saracino A, Monno L, Angarano G. The revival of an “old” marker: CD4/CD8 ratio. *Aids Rev.* 2017;19(2):81-88.
22. Han S, Lin YC, Wu T, et al. Comprehensive Immunophenotyping of Cerebrospinal Fluid Cells in Patients with Neuroimmunological Diseases. *The Journal of Immunology.* 2014;192(6):2551-2563.
23. Ross JS, Magro C, Szyfelbein W, Sorensen S. Cerebrospinal fluid pleocytosis in aseptic meningitis: Cytomorphic and Immunocytochemical features. *Diagnostic cytopathology.* 1991;7(5):532-535.
24. Mix E, Olsson T, Correale J, et al. B cells expressing CD5 are increased in cerebrospinal fluid of patients with multiple sclerosis. *Clinical & Experimental Immunology.* 1990;79(1):21-27.
25. Paule R, Denis L, Chapuis N, et al. Lymphocyte Immunophenotyping and CD4/CD8 Ratio in Cerebrospinal Fluid for the Diagnosis of Sarcoidosis-related Uveitis. *Ocular Immunology and Inflammation.* 2021;29(2):290-298.
26. Müller KM, Taskinen E, Iivanainen M. Elevated cerebrospinal fluid CD4+/CD8+ T cell ratio in myasthenia gravis. *Journal of neuroimmunology.* 1990;30(2-3):219-227.
27. Tabata N, Oitani K, Morita K, et al. T cell subsets in peripheral blood and cerebrospinal fluid from children with aseptic meningitis. *Pediatrics International.* 1994;36(6):632-636.
28. Alexopoulos H, Magira E, Bitzogli K, et al. Anti-SARS-CoV-2 antibodies in the CSF, blood-brain barrier dysfunction, and neurological outcome: Studies in 8 stuporous and comatose patients. *Neurology-Neuroimmunology Neuroinflammation.* 2020;7(6).
29. Lewis A, Frontera J, Placantonakis DG, et al. Cerebrospinal fluid in COVID-19: A systematic review of the literature. *J Neurol Sci.* 2021;421:117316.
30. Pires-Marczeski FC, Martinez VP, Nemirovsky C, Padula PJ. Intrathecal antibody production in two cases of yellow fever vaccine associated neurotropic disease in Argentina. *J Med Virol.* 2011;83(12):2208-2212.

Table 1: Relevant investigations and workup of aseptic meningitis patients

	Patient 1	Patient 2
Initial blood investigations	Complete blood count, kidney and liver function, thyroid function, HIV Ag-Ab screen, syphilis Ab, Vitamin B12/folate, procalcitonin, PT/PTT/INR, vasculitis screen (ANA, ENA-screen, ANCA antibodies, anti-ds-DNA, C3/C4 levels, rheumatoid factor), hepatitis B and C serology, blood anaerobic and aerobic cultures unremarkable	Complete blood count, kidney and liver function, thyroid function, HIV Ag-Ab screen, syphilis Ab, Vitamin B12/folate, C-reactive protein, PT/PTT/INR, vasculitis screen (ANA, ENA-screen, ANCA antibodies, anti-ds-DNA, C3/C4 levels), anti-phospholipid antibodies unremarkable
Initial CSF investigations	<p>WBC 265cells/uL Lymphocytes, 91% Neutrophils, 4% Mono/Macrophages, 5% RBC <1cell/uL</p> <p>Protein 0.96g/L Glucose 2.9mmol/L</p> <p>Infective PCR panel negative (Escherichia coli K1, Haemophilus influenzae, Listeria monocytogenes, Neisseria meningitidis, Streptococcus agalactiae, Streptococcus pneumoniae, Cytomegalovirus, Enterovirus, Herpes simplex virus 1, Herpes simplex virus 2, Human herpesvirus 6, Human parechovirus, Varicella zoster virus, Cryptococcus neoformans/gattii)</p> <p>Gram stain, AFB smear and anaerobic culture unremarkable</p> <p>CSF TB molecular negative</p> <p>Oligoclonal bands absent in both cerebrospinal fluid and serum</p> <p>Cytology showed no atypical large lymphoid cells or carcinoma cells.</p>	<p>WBC 340cells/uL Lymphocytes, 95% Neutrophils, 0% Mono/Macrophages, 5% RBC <1cell/uL</p> <p>Protein 0.74g/L Glucose 2.6mmol/L</p> <p>Infective PCR panel negative (Escherichia coli K1, Haemophilus influenzae, Listeria monocytogenes, Neisseria meningitidis, Streptococcus agalactiae, Streptococcus pneumoniae, Cytomegalovirus, Enterovirus, Herpes simplex virus 1, Herpes simplex virus 2, Human herpesvirus 6, Human parechovirus, Varicella zoster virus, Cryptococcus neoformans/gattii)</p> <p>Gram stain, AFB smear and anaerobic culture unremarkable</p> <p>Cytology showed no malignant cells seen.</p>

Further workup	<p>All infective workup negative:</p> <ul style="list-style-type: none"> • Serum Chikungunya IgM and IgG • Throat and stool swab enterovirus PCR • Multiplex throat swab (Respiratory pathogens tested include: Influenza A, Influenza B, Respiratory Syncytial Virus, Coronavirus (229E), Coronavirus (OC43), Coronavirus (NL63), Coronavirus (HKU1), Parainfluenza virus Type 1, Parainfluenza virus Type 2, Parainfluenza virus Type 3, Parainfluenza virus Type 4, Metapneumovirus, Enterovirus/Rhinovirus, Adenovirus, Chlamydophila pneumoniae, Mycoplasma pneumoniae, Bordetella parapertussis, Bordetella pertussis, SARS-CoV-2) • Urine chlamydia trach, neisseria gonorrhoeae PCR • CSF herpes simplex virus and varicella zoster virus DNA <p>Anti-neuronal antibody workup from CSF and serum negative:</p> <ul style="list-style-type: none"> • AMPA-R, Amphiphysin, AGNA-1, ANNA-1, ANNA-2, ANNA-3, CASPR2-IgG, CRMP-5-IgG, DPPX, GFAP, IgLON5, LGI1, mGLUR1, NIF, NMDA-R, PCA-1, PCA-2, PCA-Tr 	CT thorax, abdomen and pelvis: No suspicious lesion or significant findings.
----------------	---	--

Figure 1: Anti-spike (U/ml) and anti-nucleocapsid (COI) levels in the serum and cerebrospinal fluid of the two patients, log scale. Cutoffs for anti-spike and anti-nucleocapsid assays represented with dotted lines.



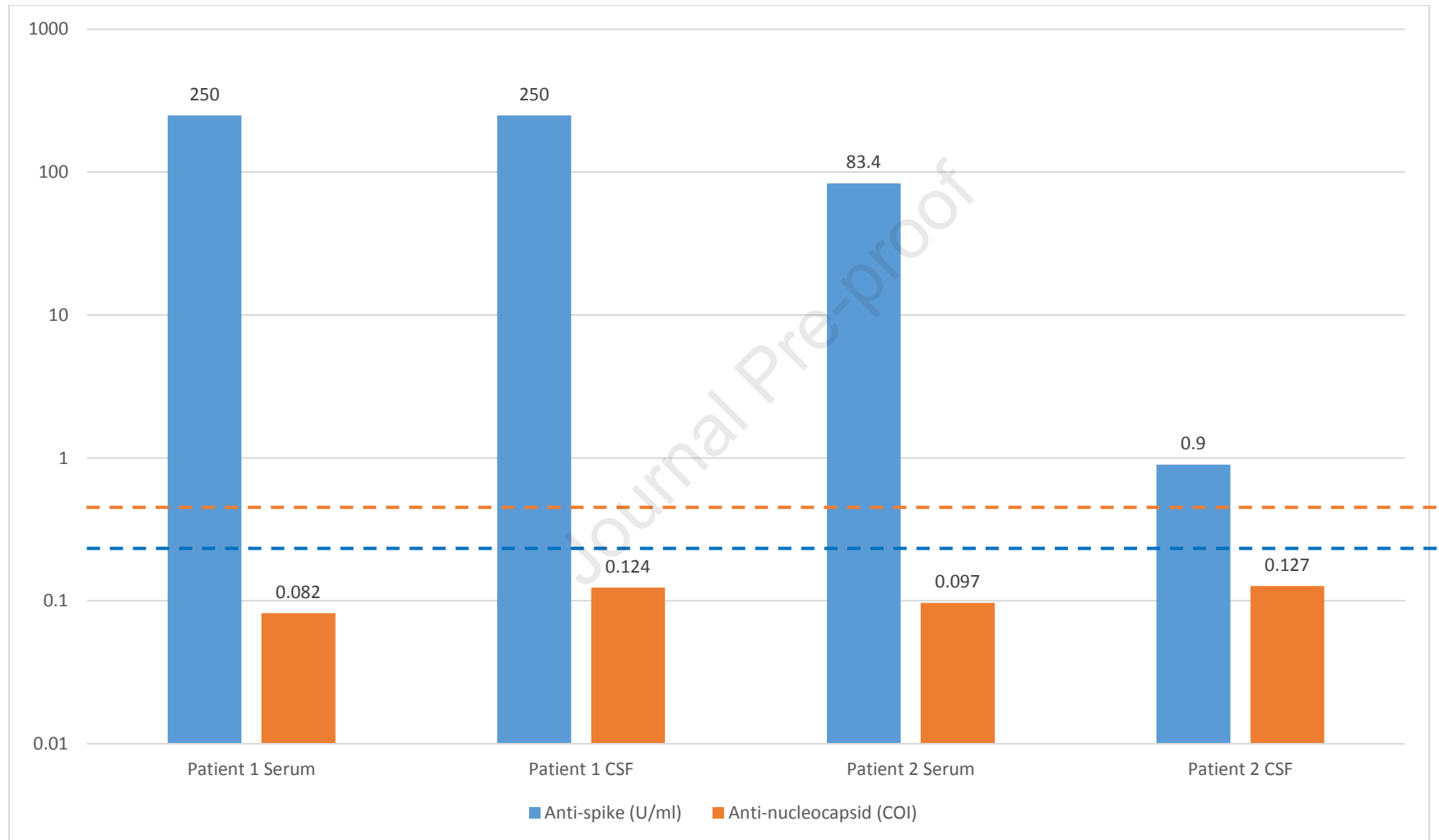

Highlights

- Vaccination has been widely regarded as the most important strategy to contain the COVID-19 pandemic.
- Whilst local side-effects of the BNT-162b1 (Pfizer-BioNTech) vaccine are well known, concern has emerged due to sporadic reports of immune-mediated adverse effects.
- We report a case series of two patients who developed aseptic meningitis after vaccination.
- The mRNA vaccines currently in use are known to be reactogenic with a range of inflammatory adverse events which have not been completely explained, such as myocarditis in young men.
- Aseptic meningitis might be another manifestation that clinicians need to be alerted to.

Declaration

All authors have no competing interests to declare.