



Since January 2020 Elsevier has created a COVID-19 resource centre with free information in English and Mandarin on the novel coronavirus COVID-19. The COVID-19 resource centre is hosted on Elsevier Connect, the company's public news and information website.

Elsevier hereby grants permission to make all its COVID-19-related research that is available on the COVID-19 resource centre - including this research content - immediately available in PubMed Central and other publicly funded repositories, such as the WHO COVID database with rights for unrestricted research re-use and analyses in any form or by any means with acknowledgement of the original source. These permissions are granted for free by Elsevier for as long as the COVID-19 resource centre remains active.

## Methods

Study period: 2.04.2021 - 31.04.2021. A cohort of 57 people was recruited.

## Results

12% (7) reported a fatal outcome (seizures in acute stroke period//epilepsy+severe COVID-19/symptomatic epilepsy - metastases in brain + COVID-19)

In 81% (46), COVID-19 was successfully treated. In 7% (4), a transfer to another specialized hospital.

1. Patients are unable to report whether they have had previous epilepsy episodes - 17.6% (10).
2. An epilepsy episode developed for the first time - 33.3% (19).
3. Epilepsy episodes have been reported before - 49.1% (28).

According to the etiology of the epilepsy syndrome (on classification 1):

1. The background of acute neurological disorder (cerebral edema: acute stroke period//newly detected large brain mass) - 7%(0-4-0);
2. The background of exogenous intoxication by alcohol and psychoactive substances - 25.5% (6-4-11);
3. Unclear etiology - 19.3% (4-7-0);
4. Poststroke seizure - 12.3% (0-3-4);
5. Idiopathic epilepsy - 8.8% (0-0-5);
6. Symptomatic epilepsy (the background of brain masses) - 8.8% (0-0-5);
7. In the structure of other diseases - 5.3% (0-0-3).

## Conclusions

Frequency of admission "COVID-19 + epilepsy syndrome" less in comparison over the same period:

1. The etiology of exogenous intoxication still predominates;
2. The mortality in the cohort is not higher than in other groups.

doi:[10.1016/j.jns.2021.119845](https://doi.org/10.1016/j.jns.2021.119845)



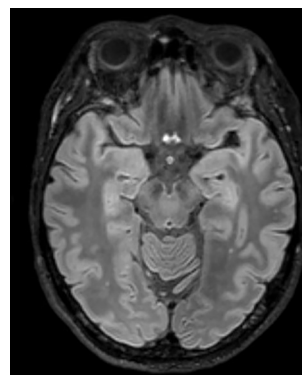

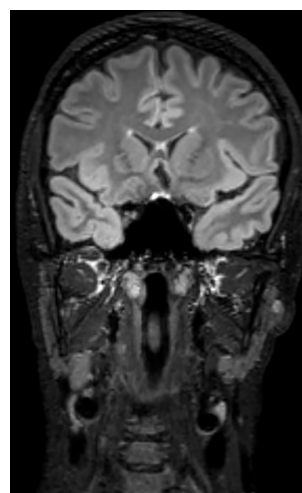

## 119846

### Unusual brain MRI finding in a patient with COVID-induced persistent cacosmia

Gaia Fanella<sup>a</sup>, Simone Beretta<sup>a</sup>, Francesco Pasini<sup>a</sup>, Claudio Baiata<sup>a</sup>, Andrea De Vito<sup>b</sup>, Gianpaolo Basso<sup>c</sup>, Carlo Ferrarese<sup>ad</sup>, <sup>a</sup>University of Milano-Bicocca, Neurology, Ospedale San Gerardo, Monza, Italy, <sup>b</sup>University of Milano-Bicocca, Neuroradiology, Monza, Italy, <sup>c</sup>University of Milano-Bicocca, Medicine & Surgery, Monza, Italy, <sup>d</sup>University of Milano-Bicocca, School of Medicine and Surgery, Monza, Italy

## Background and aims

Olfactory dysfunction is emerging as a key symptom of COVID-19 along with other neurological complications. Herein we describe a case of persistent cacosmia with an unusual finding on brain MRI.

## Methods

In March 2020, a 50-year-old woman with no relevant medical history developed fever, dry cough, diffuse muscle pain, sudden onset of anosmia and ageusia. She was diagnosed with COVID-19 by positive result on PCR analysis. Her clinical course was uncomplicated. Anosmia and ageusia started improving after two months. However, during the recovery phase she started perceiving distorted and unpleasant smells in response to stimuli (cacosmia) as well as sudden unpleasant smell sensations without any odorant stimuli (phantosmia). These symptoms persisted for 9 months, therefore she was referred to our neurology clinic.

## Results

Neurological objective examination was normal. EEG with olfactory stimulation showed a normal pattern. Brain MRI was performed after 10 months from the onset of symptoms. 3D FLAIR images showed an evident cortical hyperintensity in the medial olfactory stria and in the adjoining cortex of the subcallosal gyrus (Figs. 1–2).

## Conclusions

This report shows an unprecedented signal alteration on MRI in a patient with persistent cacosmia and phantosmia 10 months after SARS-CoV-2 infection, reinforcing the hypothesis of SARS-CoV-2 neurotropic propagation through the olfactory system.

doi:[10.1016/j.jns.2021.119846](https://doi.org/10.1016/j.jns.2021.119846)

## 119847

### A post COVID-19 Guillain-Barre syndrome

Evgenii Vladislavov, MU-Sofia, Neurology, Sofia, Bulgaria

## Background and aims

Guillain-Barré syndrome consists group of clinical syndromes that manifests as an acute or subacute autoimmune inflammatory polyradiculoneuropathy with resultant weakness and diminished reflexes. It is also part of so-called Yuki syndrome. Its annual