



Since January 2020 Elsevier has created a COVID-19 resource centre with free information in English and Mandarin on the novel coronavirus COVID-19. The COVID-19 resource centre is hosted on Elsevier Connect, the company's public news and information website.

Elsevier hereby grants permission to make all its COVID-19-related research that is available on the COVID-19 resource centre - including this research content - immediately available in PubMed Central and other publicly funded repositories, such as the WHO COVID database with rights for unrestricted research re-use and analyses in any form or by any means with acknowledgement of the original source. These permissions are granted for free by Elsevier for as long as the COVID-19 resource centre remains active.

## **VITT following Ad26.COV2.S vaccination presenting without radiographically-demonstrable thrombosis**

Tracking no: ADV-2021-005388R1

Vanessa Kennedy (University of California, San Francisco, United States) Chelsea Wong (University of California, San Francisco, United States) Jessica Hong (University of California, San Francisco, United States) Theodore Peng (University of California, San Francisco, United States) Sam Brondfield (University of California, San Francisco, United States) Linda Reilly (University of California, San Francisco, United States) Patricia Cornett (University of California, San Francisco, United States) Andrew Leavitt (UCSF, United States)

### **Abstract:**

We report a case of vaccine-induced immune thrombotic thrombocytopenia (VITT) in a young man diagnosed 13 days after Ad26.COV2.S COVID-19 (Johnson & Johnson/Janssen) vaccination. He presented to us with five days of progressive left leg pain, thrombocytopenia, hypofibrinogenemia, and markedly elevated D-dimers, but without radiographically-demonstrable thrombosis. Despite negative imaging, we initiated treatment for presumptive VITT given the striking clinical picture that included the timing of his recent adenovirus-based COVID-19 vaccine, leg symptoms, marked thrombocytopenia, and consumptive coagulopathy. He received intravenous immune globulin (IVIG), prednisone, and argatroban and was discharged seven days later much improved. His positive Platelet Factor 4 (PF4) ELISA antibody test returned after treatment was initiated. To our knowledge, this is the first reported case of VITT following Ad26.COV2.S vaccination presenting without radiographically-demonstrable thrombosis. Our patient highlights the importance of knowing vaccine status and initiating treatment as soon as possible in the right clinical setting, even in the absence of radiographic evidence of thrombus. Early VITT recognition and treatment provides an opportunity to prevent serious thrombotic complications.

**Conflict of interest:** No COI declared

**COI notes:**

**Preprint server:** No;

**Author contributions and disclosures:** VK, CW, PC, and AL provided concept and design; VK, CW, JH, TP, and SB acquired data, including patient management; VK, CW, SB, PC, AL wrote and revised manuscript; LR provided expert interpretation of the vascular ultrasound.

**Non-author contributions and disclosures:** No;

**Agreement to Share Publication-Related Data and Data Sharing Statement:** For original data, please contact [vanessa.kennedy@ucsf.edu](mailto:vanessa.kennedy@ucsf.edu).

**Clinical trial registration information (if any):**

# Platelet count, fibrinogen, D-Dimer, and treatment over time



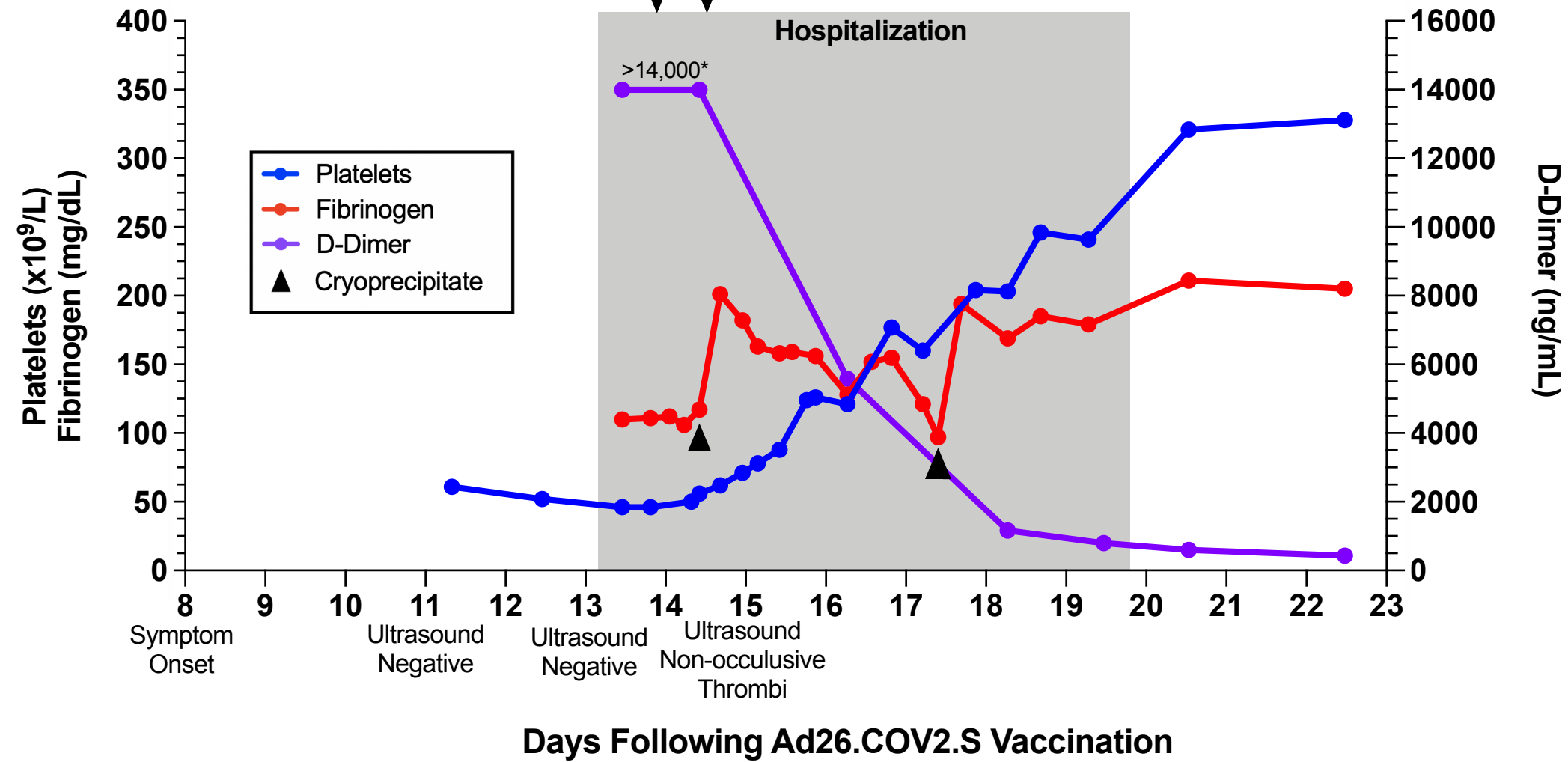

# **VITT following Ad26.COV2.S vaccination presenting without radiographically demonstrable thrombosis**

Vanessa E. Kennedy MD<sup>1</sup>, Chelsea C. Wong AGPCNP-BC<sup>1</sup>, Jessica M. Hong BA<sup>2</sup>, Theodore Peng, MD<sup>2</sup>, Sam Brondfield MD<sup>1</sup>, Linda M. Reilly MD<sup>3</sup>, Patricia Cornett MD<sup>1</sup>, Andrew D. Leavitt MD<sup>1,4</sup>

1. Division of Hematology/Oncology, Department of Medicine, University of California San Francisco, San Francisco, CA
2. School of Medicine, University of California San Francisco, San Francisco, CA
3. Department of Surgery, University of California San Francisco, San Francisco, CA
4. Department of Laboratory Medicine, University of California San Francisco, San Francisco, CA

Corresponding Author:

Vanessa E. Kennedy  
Department of Medicine, University of California San Francisco  
505 Parnassus Avenue  
Room M1286, Mailbox 1270  
San Francisco, CA 94134

+1-606-875-6621  
vanessa.kennedy@ucsf.edu

**Running Head:** VITT following Ad26.COV2.S vaccination

**Abstract Word Count:** 169

**Text Word Count:** 1,200

**Figure Count:** 1

## **Abstract**

We report a case of vaccine-induced immune thrombotic thrombocytopenia (VITT) in a young man diagnosed 13 days after Ad26.COV2.S COVID-19 (Johnson & Johnson/Janssen) vaccination. He presented to us with five days of progressive left leg pain, thrombocytopenia, hypofibrinogenemia, and markedly elevated D-dimers, but without radiographically-demonstrable thrombosis. Despite negative imaging, we initiated treatment for presumptive VITT given the striking clinical picture that included the timing of his recent adenovirus-based COVID-19 vaccine, leg symptoms, marked thrombocytopenia, and consumptive coagulopathy. He received intravenous immune globulin (IVIG), prednisone, and argatroban and was discharged seven days later much improved. His positive Platelet Factor 4 (PF4) ELISA antibody test returned after treatment was initiated. To our knowledge, this is the first reported case of VITT following Ad26.COV2.S vaccination presenting without radiographically-demonstrable thrombosis. Our patient highlights the importance of knowing vaccine status and initiating treatment as soon as possible in the right clinical setting, even in the absence of radiographic evidence of thrombus. Early VITT recognition and treatment provides an opportunity to prevent serious thrombotic complications.

## **Key Points:**

- We report a case of VITT following Ad26.COV2.S COVID-19 vaccination without radiographically demonstrable thrombosis at presentation.
- Early VITT recognition and treatment with non-heparin anticoagulation can prevent severe thrombotic complications.

## Introduction

A rare syndrome involving thrombosis and thrombocytopenia has been reported following COVID-19 vaccination with a recombinant adenoviral vector encoding the SARS-CoV-2 spike protein, including 41 reported cases following ChAdOx1 nCoV-19 (AstraZeneca) vaccination<sup>1-5</sup> and 28 cases following administration of over 8.7 million Ad26.COV2.S (Johnson & Johnson/Janssen) vaccinations in the United States.<sup>6-8</sup>

Based on these reports, a new pathologic entity has been proposed, variably termed thrombosis with thrombocytopenia syndrome (TTS) and vaccine-induced immune thrombotic thrombocytopenia (VITT).<sup>9</sup> The cases are notable for significant thrombocytopenia and thrombosis, often in atypical locations including cerebral venous sinus and intraabdominal thrombosis in the portal, splenic, hepatic, and splanchnic veins. Some patients experienced arterial thrombosis, and many have had multiple thromboses.<sup>1-3,5,6</sup> As of May 7, 2021, 3 (11%) of the 28 reported and published cases of VITT following Ad26.COV2.S vaccination<sup>6,7,10,11</sup> and 16 (39%) of the 41 reported patients with VITT following ChAdOx1 nCoV-19 vaccination,<sup>1-5</sup> had died from this syndrome; many others suffered significant morbidity. Due to the clinical and laboratory resemblance of VITT to autoimmune or spontaneous heparin-induced thrombocytopenia (HIT),<sup>12</sup> initial providers looked for and found anti-Platelet Factor 4 (PF4) antibodies in their patients despite lack of prior heparin exposure.<sup>1-3</sup>

These case reports have led to guidelines to help identify patients with VITT. Current working case definitions include: (1) SARS-CoV-2 vaccination with recombinant adenoviral vector in the prior 5-30 days, (2) venous or arterial thrombosis, (3) thrombocytopenia, and (4) presence of anti-PF4 antibodies.<sup>8,9</sup> In addition, exceedingly high D-dimer levels have been universally reported in VITT patients following ChAdOx1 nCoV-19 vaccination<sup>1-3</sup> and low fibrinogen levels are common, suggesting a coincident consumptive coagulopathy similar to severe autoimmune HIT.<sup>12,13</sup> We present a case of VITT in a man who presented 13 days after receiving the Ad26.COV2.S vaccine without radiographically-demonstrable thrombosis who was successfully treated with intravenous immune globulin (IVIG), glucocorticoids, and non-heparin anticoagulation.

### **Case Description and Methods**

Eight days after receiving the Ad26.COVS vaccine, an otherwise healthy 32-year-old man developed left leg pain, erythema, and gravity-dependent venous distention. Three days later, he presented to an urgent care center. A lower extremity ultrasound was negative for deep venous thrombosis and a complete blood count (CBC) showed thrombocytopenia with a platelet count of  $61 \times 10^9/L$ . Due to the unexplained thrombocytopenia, he returned the following day. A repeat CBC showed a platelet count of  $52 \times 10^9/L$  that remained unexplained. The next day he presented to our emergency department with worsening leg pain. He was otherwise asymptomatic post-vaccination.

On presentation, he reported left leg pain regardless of position, and physical examination revealed left leg venous distention and erythema upon standing. When asked about COVID vaccine status, he reported that he had not previously been asked. Laboratory evaluation demonstrated worsening thrombocytopenia with a platelet count of  $43 \times 10^9/L$ , elevated prothrombin time of 16.3 seconds (INR 1.4), elevated activated partial thromboplastin time of 35 seconds, decreased fibrinogen of 110 mg/dL, and markedly elevated D-dimer of  $>14,000$  ng/mL. A lower extremity ultrasound was again negative for thrombosis from the proximal femoral vein to the ankle. Chest/abdomen/pelvis computed tomography with contrast demonstrated no thrombosis. Brain magnetic resonance imaging revealed patent sinuses without thrombosis. VITT was suspected given his vaccination history, symptoms, and laboratory findings. He was admitted and started on 1 g/kg of IVIG daily for two days to increase his platelet count and given 1 mg/kg of prednisone.

The following day his pain worsened. Despite lack of radiographically-demonstrable thrombosis, anticoagulation with argatroban was started. Later that day, the enzyme-linked immunosorbent assay (ELISA) for anti-PF4 antibodies (Immucor, Norcross, GA, USA) drawn the day prior returned strongly positive at 2.79 optical-density (OD) units (normal,  $\leq 0.40$ ) in the absence of added heparin; the assay was negative in the presence of high-dose heparin (100 U/mL). The confirmatory washed-platelet heparin-induced platelet activation assay was positive.

His platelets rose quickly in response to the IVIG (Fig. 1), allowing us to start anticoagulation. Within 24 hours of starting argatroban, his pain began to improve. Given persistent venous distention, a repeat lower extremity ultrasound was performed that demonstrated reflux throughout the deep veins and the greater saphenous vein from the saphenofemoral junction to the mid-calf. The exam also identified non-occlusive thrombi in the left distal popliteal vein and peroneal vein, which were not present on admission.

Over the next few days his platelets rose steadily, D-dimers fell precipitously, and he was transitioned from argatroban to apixaban (Fig. 1). On the 6<sup>th</sup> hospital day, repeat anti-PF4 ELISA remained positive (OD 2.68) in the absence of added heparin; negative in the presence of high-dose heparin (100U/mL). The confirmatory washed-platelet heparin-induced platelet activation assay was now negative. On the 7<sup>th</sup> hospital day, he was discharged home. Seven days after discharge, the anti-PF4 ELISA remained positive (OD 2.32), the washed-platelet heparin-induced platelet activation assay remained negative, and his INR, aPTT, fibrinogen, platelet count and D-dimer had normalized.

The patient consented for this case report, which includes retrospective chart review and prospective data collection.

## **Results and Discussion**

The understanding of the clinical spectrum and natural history of VITT is evolving.<sup>8,9,14</sup> Given our patient's presenting history and exam, thrombocytopenia, markedly elevated D-dimers, and low fibrinogen, we initiated treatment for presumed VITT despite the absence of radiographically-demonstrable thrombosis and before his anti-PF4 ELISA resulted. To our knowledge, this is the first reported case of VITT following Ad26.COV2.S vaccination without radiographically-demonstrable thrombosis at presentation.

Our patient's clinical course suggests that early VITT recognition and immediate treatment initiation provides a window of opportunity wherein non-heparin-based anticoagulation may prevent serious thrombotic complications. It also highlights the critical importance of knowing



COVID-19 vaccine history, something that he was not asked when he first presented with leg symptoms and ‘unexplained’ thrombocytopenia. A recent report describes a woman who presented with petechiae 9 days after ChAdOx1 nCoV-19 vaccination and was found to have thrombocytopenia, hypofibrinogenemia, markedly elevated D-dimer, but no demonstrable thrombosis at presentation. She was treated with IVIG and non-heparin anticoagulation and was discharged without known thrombosis development, but repeat imaging was not reported.<sup>4</sup> That case and ours demonstrate that there is a window wherein early treatment can prevent serious VITT complications. We suggest that patients who present with thrombocytopenia and markedly elevated D-dimers 5-30 days following adenovirus-based COVID-19 vaccination receive non-heparin anticoagulation independent of radiographically-demonstrable thrombosis and pending anti-PF-4 ELISA results.

On the day of presentation, our patient’s anti-PF4 ELISA and the confirmatory platelet activation assay were positive. Five, 13, and 43 days later, the anti-PF4 ELISA remained strongly positive, but the confirmatory platelet activation assay was negative, the latter likely due to the impact of IVIG on the platelet activation assay<sup>15,16</sup>. It will be important to define the time course for positive anti-PF4 antibodies in patients with VITT, and to understand risk of long-term thrombosis, spontaneous recurrence, and safety of future heparin or adenovirus-based vaccine exposure.

VITT remains a rare complication. However, given the large number of people anticipated to receive adenovirus-based COVID-19 vaccination, it is critical that clinicians recognize the presenting clinical spectrum of this emerging syndrome. We need to anticipate that VITT will have various presentations, much like HIT itself.<sup>17</sup> The diagnostic criteria for VITT will need continued refinement, including criteria that support early intervention. Timely recognition will be essential to prevent catastrophic complications and will require knowing the patient’s vaccine history.

**Data sharing statement**

For original data, please contact [vanessa.kennedy@ucsf.edu](mailto:vanessa.kennedy@ucsf.edu).

**Acknowledgements**

The authors thank Agnes Y. Y. Lee, University of British Columbia, for critical reading of the manuscript.

**Authorship**

Contribution: VK, CW, PC, and AL provided concept and design; VK, CW, JH, TP, and SB acquired data, including patient management; VK, CW, SB, PC, AL wrote and revised manuscript; LR provided expert interpretation of the vascular ultrasound.

**Conflict-of-interest disclosures**

The authors declare no competing financial interests.

## References

1. Greinacher A, Thiele T, Warkentin TE, Weisser K, Kyrle PA, Eichinger S. Thrombotic Thrombocytopenia after ChAdOx1 nCov-19 Vaccination. *N Engl J Med*. 2021.
2. Schultz NH, Sorvoll IH, Michelsen AE, et al. Thrombosis and Thrombocytopenia after ChAdOx1 nCoV-19 Vaccination. *N Engl J Med*. 2021.
3. Scully M, Singh D, Lown R, et al. Pathologic Antibodies to Platelet Factor 4 after ChAdOx1 nCoV-19 Vaccination. *N Engl J Med*. 2021.
4. Thaler J, Ay C, Gleixner KV, et al. Successful treatment of vaccine-induced prothrombotic immune thrombocytopenia (VIPIT). *J Thromb Haemost*. 2021.
5. Bayas A, Menacher M, Christ M, Behrens L, Rank A, Naumann M. Bilateral superior ophthalmic vein thrombosis, ischaemic stroke, and immune thrombocytopenia after ChAdOx1 nCoV-19 vaccination. *The Lancet*. 2021;397(10285):e11.
6. Muir KL, Kallam A, Koepsell SA, Gundabolu K. Thrombotic Thrombocytopenia after Ad26.COV2.S Vaccination. *N Engl J Med*. 2021.
7. See I, Su JR, Lale A, et al. US Case Reports of Cerebral Venous Sinus Thrombosis With Thrombocytopenia After Ad26.COV2.S Vaccination, March 2 to April 21, 2021. *JAMA*. 2021.
8. Shimabukuro, Tom. Center for Disease Control and Prevention (CDC) Advisory Committee on Immunization Practices (ACIP). Update: Thrombosis with thrombocytopenia syndrome (TTS) following COVID-19 vaccination. May 12, 2021.
9. Bussel JB CJ, Cines DB, Dunbar CE, Michaelis LC, Kreuziger LB, Lee AYY, Pabinger I. . American Society of Hematology: Thrombosis with Thrombocytopenia Syndrome (also termed Vaccine-induced Thrombotic Thrombocytopenia). Version 1.2, last updated April 25, 2021. <https://www.hematology.org/covid-19/vaccine-induced-immune-thrombotic-thrombocytopenia>.
10. Centers for Disease Control and Prevention (CDC): Press Release. FDA and CDC Lift Recommended Pause on Johnson & Johnson (Janssen) COVID-19 Vaccine Use Following Thorough Safety Review. April 23, 2021. <https://www.cdc.gov/media/releases/2021/fda-cdc-lift-vaccine-use.html>.
11. Lee, GM. Centers for Disease Control and Prevention (CDC): Vaccine Safety Technical (VaST) Work Group Advisory Committee on Immunization Practices. April 23, 2021. <https://www.cdc.gov/vaccines/acip/meetings/downloads/slides-2021-04-23/05-COVID-Lee-508.pdf>.
12. Greinacher A, Selleng K, Warkentin TE. Autoimmune heparin-induced thrombocytopenia. *J Thromb Haemost*. 2017;15(11):2099-2114.
13. Cines DB, Bussel JB. SARS-CoV-2 Vaccine-Induced Immune Thrombotic Thrombocytopenia. *N Engl J Med*. 2021.
14. Nazy I, Sachs UJ, Arnold DM, et al. Recommendations for the clinical and laboratory diagnosis of vaccine-induced immune thrombotic thrombocytopenia (VITT) for SARS-CoV-2 infections: Communication from the ISTH SSC Subcommittee on Platelet Immunology. *Journal of Thrombosis and Haemostasis*;n/a(n/a).
15. Warkentin TE, Climans TH, Morin PA. Intravenous Immune Globulin to Prevent Heparin-Induced Thrombocytopenia. *N Engl J Med*. 2018;378(19):1845-1848.
16. Mohanty E, Nazir S, Sheppard JI, Forman DA, Warkentin TE. High-dose intravenous immunoglobulin to treat spontaneous heparin-induced thrombocytopenia syndrome. *J Thromb Haemost*. 2019;17(5):841-844.

17. Warkentin TE. Laboratory diagnosis of heparin-induced thrombocytopenia. *Int J Lab Hematol.* 2019;41 Suppl 1:15-25.

## Figure Legend

**Figure 1. Platelet count, fibrinogen, D-Dimer, and treatment over time.** The X-axis indicates the days following Ad26.COV2.S vaccination. The left Y-axis indicates platelet count and fibrinogen concentration; the right Y-axis indicates D-Dimer concentration. Normal range for platelet count ( $140-450 \times 10^9/L$ ), fibrinogen (202-430 mg/dL), D-dimer ( $<500 \text{ ng/mL}$ ).  $* > 14,000$  is the maximum D-dimer value reported by our laboratory. Hospitalization, the gray shaded column, indicates the time from presentation to our emergency department until discharge from the hospital. IVIG (1 gm/kg) was administered to increase platelet count to allow for safe initiation of anticoagulation. Cryoprecipitate (1st dose 10 units; 2<sup>nd</sup> dose 5 units) was given to improve fibrinogen levels to allow for safe initiation of anticoagulation. Prednisone 1mg/kg/day with taper. Therapeutic argatroban was dosed for target aPTT of 60-80 seconds. Apixaban 10 mg twice daily x 7 days followed by 5 mg twice daily.