



Since January 2020 Elsevier has created a COVID-19 resource centre with free information in English and Mandarin on the novel coronavirus COVID-19. The COVID-19 resource centre is hosted on Elsevier Connect, the company's public news and information website.

Elsevier hereby grants permission to make all its COVID-19-related research that is available on the COVID-19 resource centre - including this research content - immediately available in PubMed Central and other publicly funded repositories, such as the WHO COVID database with rights for unrestricted research re-use and analyses in any form or by any means with acknowledgement of the original source. These permissions are granted for free by Elsevier for as long as the COVID-19 resource centre remains active.

# Antineutrophil Cytoplasmic Autoantibody–Associated Glomerulonephritis Following the Pfizer-BioNTech COVID-19 Vaccine

Geoffrey K. Dube<sup>1</sup>, Luke J. Benvenuto<sup>2</sup> and Ibrahim Batal<sup>3</sup>

<sup>1</sup>Division of Nephrology, Department of Medicine, Columbia University Irving Medical Center, New York, New York, USA;

<sup>2</sup>Division of Pulmonary, Allergy and Critical Care Medicine, Department of Medicine, Columbia University Irving Medical Center, New York, New York, USA; and <sup>3</sup>Department of Pathology & Cell Biology, Columbia University Irving Medical Center, New York, New York, USA

**Correspondence:** Geoffrey K. Dube, Department of Medicine, Division of Nephrology, Columbia University Medical Center, 622 W 168th Street, PH4-124, New York, New York 10032, USA. E-mail: [Gkd4@cumc.columbia.edu](mailto:Gkd4@cumc.columbia.edu)

Received 4 June 2021; revised 30 July 2021; accepted 9 August 2021

*Kidney Int Rep* (2021) ■, ■–■; <https://doi.org/10.1016/j.ekir.2021.08.012>

© 2021 International Society of Nephrology. Published by Elsevier Inc. This is an open access article under the CC BY-NC-ND license (<http://creativecommons.org/licenses/by-nc-nd/4.0/>).

## INTRODUCTION

Coronavirus infectious disease 2019 (COVID-19), caused by severe acute respiratory syndrome coronavirus 2 (SARS-CoV-2), has caused significant global morbidity and mortality since first emerging as a pathogen at the end of 2019. Acute kidney injury, most commonly due to acute tubular injury, is a frequent finding in COVID-19, occurring in 17% to 37% of patients.<sup>1–3</sup> *De novo* glomerular disease is much less common with COVID-19, although cases of new-onset collapsing glomerulopathy, immune-complex glomerulonephritis, and antineutrophil cytoplasmic autoantibody (ANCA)-associated glomerulonephritis have been reported.<sup>4–6</sup> The development and rapid use of several effective vaccines against SARS-CoV-2 has helped reduce spread of the virus in countries able to implement a vaccination program. Although the vaccines are well tolerated and major side effects are uncommon, case reports have emerged of rare side effects, including vaccine-induced immune thrombotic thrombocytopenia and minimal change disease.<sup>7,8</sup> We report here a case of pauci-immune crescentic glomerulonephritis associated with *de novo* development of ANCAs following vaccination with the Pfizer-BioNTech COVID-19 vaccine.

## CASE REPORT

A 29-year-old woman was referred for evaluation of acute kidney injury. She had a history significant for congenital diffuse cystic lung disease, attributed to a mutation in the surfactant *SFTPC* gene. She had

progressive lung failure complicated by pulmonary hypertension and was on the waitlist for a lung transplant. Her medications included tadalafil, macitentan, and escitalopram. She had chronic dyspnea and dry cough, which were stable over the preceding 6 months. Her review of systems was otherwise negative, and she reported no symptoms suggestive of infection in the past year or recent change in medications. On examination, her blood pressure was 117/81 mm Hg, her lungs had bilateral crackles (chronic), and there was no edema and no neurologic or skin findings. Her baseline creatinine was 0.8 mg/dl 1 week prior to receiving her first dose of the Pfizer-BioNTech COVID-19 vaccine. Sixteen days after receiving her second vaccine dose, her creatinine had increased to 1.25 on routine laboratory tests. Routine laboratory tests 7 weeks after her second dose of vaccine showed a creatinine of 1.91 mg/dl. Further evaluation showed the following: urine with 12 red blood cells / high-power field; urine albumin-creatinine ratio 633 µg/mg; serum albumin 4.4 g/dl; C3 108 mg/dl; C4 29 mg/dl; negative serologic test results for hepatitis B, hepatitis C, and HIV; negative test results for antiglomerular basement antibody and proteinase 3 (PR3)-ANCA; and a positive test result for myeloperoxidase (MPO)-ANCA at 71 AU (arbitrary units)/ml. Test results for ANCA 2 years earlier was negative. Screening test results for SARS-CoV-2 were negative 2 months before the first dose of vaccine and 3 weeks after the second dose of vaccine.

A percutaneous kidney biopsy was performed 9 weeks after the second vaccine dose. The light microscopy sample contained 44 glomeruli, of which 8 were globally sclerotic. Of the 36 nonglobally sclerotic



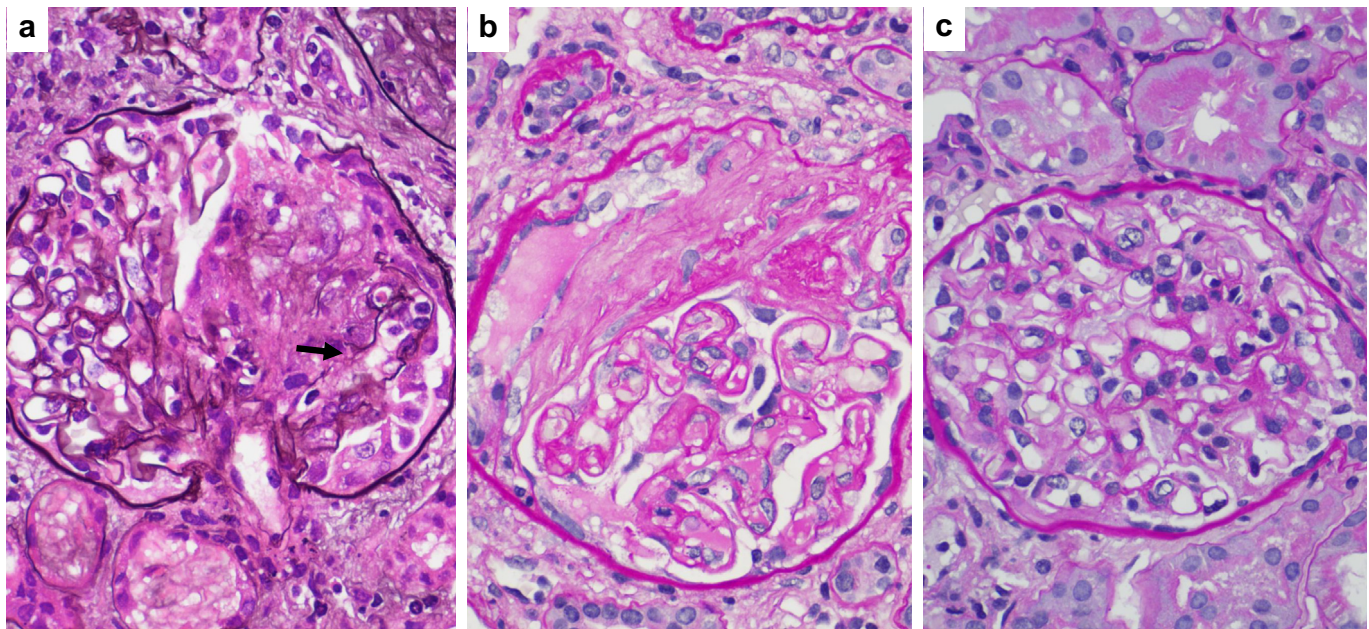

**Figure 1.** Kidney biopsy findings. (a) A glomerulus with a segmental cellular crescent and a focus of glomerular basement membrane rupture (arrow) (Jones methenamine silver, original magnification  $\times 600$ ). (b) A glomerulus with a segmental cellular crescent (Periodic acid–Schiff, original magnification  $\times 600$ ). (c) A noninvolved glomerulus showing no significant mesangial hypercellularity or sclerosis, open capillaries without endocapillary proliferation, and lack of extracapillary lesions (Periodic acid–Schiff, original magnification  $\times 600$ ).

glomeruli, 9 showed cellular crescents (Figure 1a), 5 displayed fibrocellular crescents, and 7 exhibited fibrous crescents (Figure 1b). The remaining glomeruli appeared of normal size without significant mesangial proliferation, mesangial sclerosis, or endocapillary proliferation (Figure 1c). These findings were accompanied by mild diffuse mononuclear interstitial inflammation, foci of moderate tubulitis, and scattered red blood cell casts. These changes were superimposed on 40% tubulointerstitial scarring and mild vascular sclerosis. Except for fibrin staining in Bowman space in 4 of the 7 sampled glomeruli, which was consistent with crescents, the remaining immunofluorescence findings were essentially unremarkable. Electron microscopic evaluation revealed focal foot process effacement without discrete electron-dense deposits. Taken together, the above findings were consistent with pauci-immune crescentic glomerulonephritis, correlating with her positive MPO-ANCA serologies.

Based on the results of her biopsy, she was started on treatment for her ANCA-associated glomerulonephritis with steroids (methylprednisolone 500 mg daily for 3 doses, followed by prednisone 1 mg/kg daily), rituximab (1000 mg for 2 doses, spaced 2 weeks apart), and intravenous cyclophosphamide (500 mg for 2 doses, spaced 2 weeks apart). At last follow-up, 10 weeks after her biopsy, her creatinine was 1.01 mg/dl, her albumin-creatinine ratio was 1393  $\mu\text{g}/\text{mg}$ , her urine showed 0 to 2 red blood cells / high-power field, and her MPO-ANCA titer was negative.

## DISCUSSION

Several vaccines have been associated with the development of postvaccination autoimmune phenomena, including multiple case reports of *de novo* ANCA-associated vasculitis following seasonal influenza vaccination.<sup>9,51</sup> To date, there are a few reports of ANCA-associated glomerulonephritis following both the Moderna and Pfizer COVID-19 vaccines.<sup>S2–S4</sup> Although there is no definitive test to prove causality, the development of MPO-ANCA in a patient with previous negative testing, acute kidney injury, and crescentic glomerulonephritis occurring shortly after vaccination raises suspicion that the 2 events are more than coincidence.

Events leading to the development of ANCA and ANCA-associated vasculitis are not well understood, although infectious agents and other environmental exposures may play a role. Several groups have found an increased prevalence of autoantibodies in patients with COVID-19 infection. Vlachoyiannopoulos *et al.*

**Table 1.** Teaching points

1. Vaccines rarely are associated with the development of postvaccination autoimmune phenomena, including *de novo* ANCA vasculitis.
2. Although the SARS-CoV-2 vaccines are exceptionally safe and effective, *de novo* ANCA-associated glomerulonephritis can be associated with recent COVID-19 vaccination.
3. ANCA-associated vasculitis should be considered in the differential diagnosis of acute kidney injury following COVID-19 vaccination.

ANCA, antineutrophil cytoplasmic autoantibody; COVID-19, coronavirus disease 2019; SARS-CoV-2, severe acute respiratory syndrome coronavirus 2.



examined 29 patients with severe COVID-19 and found p-ANCA in 2 patients and c-ANCA in 2 patients. However, using enzyme-linked immunosorbent assay, they were unable to identify any known ANCA specificities in these 4 patients.<sup>55</sup> Similarly, Sacchi *et al.* found ANCA in 10 of 40 patients (25%) with COVID-19, although they were only able to identify a known ANCA specificity in 1 patient (PR3-ANCA).<sup>56</sup> There have been several case reports of *de novo* ANCA-associated glomerulonephritis occurring in patients with COVID-19,<sup>6</sup> lending support to the hypothesis that SARS-CoV-2, or the immune response to the virus, could trigger the development of ANCA, leading to ANCA-associated vasculitis.

There are at least 6 case reports of new-onset ANCA occurring within 1 month of patients receiving the seasonal influenza vaccine. Four cases were associated with MPO-ANCA and 2 cases with PR3-ANCA.<sup>9</sup> Two patients developed end-stage kidney disease, suggesting that ANCA-associated vasculitis occurring after influenza vaccination may have a similar clinical course as ANCA-associated vasculitis occurring in other settings. Several mechanisms have been suggested to explain the association of *de novo* ANCA and influenza vaccine, including an immune response to either the vaccine antigen or one of the excipients in the vaccine. In support of the former, in 1 patient who developed ANCA-associated vasculitis following influenza vaccination, stimulation of the peripheral blood mononuclear cells with 6 of 8 different influenza vaccines was able to cause production of PR3-ANCA *in vitro*.<sup>57</sup>

Hundreds of millions of doses of COVID-19 vaccines have been administered worldwide, with rare autoimmune side effects reported to date. In this case, ANCA and ANCA-associated glomerulonephritis developed shortly after receiving the COVID-19 vaccine, in the absence of any recent infection or medication use known to trigger ANCA development (Table 1). Although causality can be difficult to establish, the development of ANCA and ANCA-associated vasculitis after both natural SARS-CoV-2 infection and following other vaccinations lends support to our hypothesis that

the ANCA-associated vasculitis in this case is related to the recent Pfizer-BioNTech COVID-19 vaccine.

## DISCLOSURE

All the authors declared no competing interests.

## PATIENT CONSENT

The authors declare that they have obtained consent from the patient discussed in the report.

## SUPPLEMENTARY MATERIAL

Supplementary File (PDF)

Supplementary References.

## REFERENCES

1. Robbins-Juarez SY, Qian L, King KL, et al. Outcomes for patients with COVID-19 and acute kidney injury: a systematic review and meta-analysis. *Kidney Int Rep.* 2020;5(8):1149–1160.
2. Hirsch JS, Ng JH, Ross DW, et al. Acute kidney injury in patients hospitalized with COVID-19. *Kidney Int.* 2020;98(1):209–218.
3. Ferlicot S, Jamme M, Gaillard F, et al. The spectrum of kidney biopsies in hospitalized patients with COVID-19, acute kidney injury, and/or proteinuria. *Nephrol Dial Transplant.* Published online February 12, 2021. <https://doi.org/10.1093/ndt/gfab042>.
4. Kudose S, Batal I, Santoriello D, et al. Kidney biopsy findings in patients with COVID-19. *J Am Soc Nephrol.* 2020;31(9):1959–1968.
5. Sethi S, D'Costa MR, Hermann SM, et al. Immune-complex glomerulonephritis after COVID-19 infection. *Kidney Int Rep.* 2021;6(4):1170–1173.
6. Uppal NN, Kello N, Shah HH, et al. De novo ANCA-associated vasculitis with glomerulonephritis in COVID-19. *Kidney Int Rep.* 2020;5(11):2079–2083.
7. Scully M, Singh D, Lown R, et al. Pathologic antibodies to platelet factor 4 after ChAdOx1 nCoV-19 vaccination. *N Engl J Med.* 2021;384(23):2202–2211.
8. Lebedev L, Sapojnikov M, Wechsler A, et al. Minimal change disease following the Pfizer-BioNTech COVID-19 vaccine. *Am J Kidney Dis.* 2021;78(1):142–145.
9. Duggal T, Segal P, Shah M, et al. Antineutrophil cytoplasmic antibody vasculitis associated with influenza vaccination. *Am J Nephrol.* 2013;38(2):174–178.