Consuming cholera toxin counteracts age-associated obesity

SUPPLEMENTARY MATERIALS



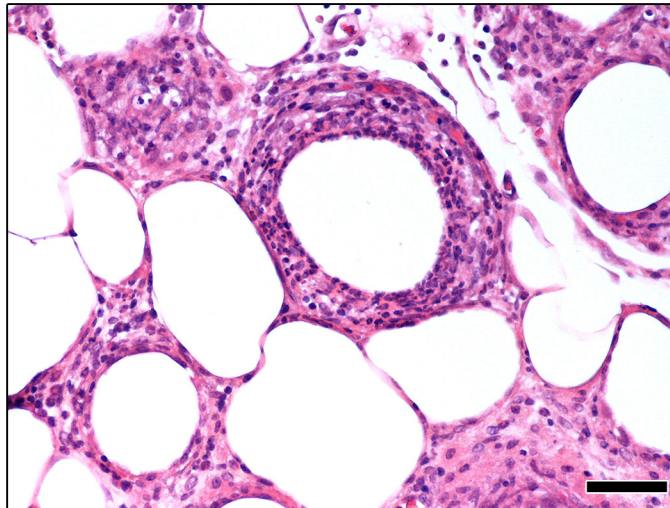

Supplementary Figure 1: Nine-months-old CD1 male mouse. Characteristic focal pyogranulomatous inflammation lesion in the epididymal adipose tissue of obese mouse. Hematoxylin and Eosin. Scale bars: 25 μ m.