
Fatal Strongyloidiasis after empiric corticosteroid therapy.

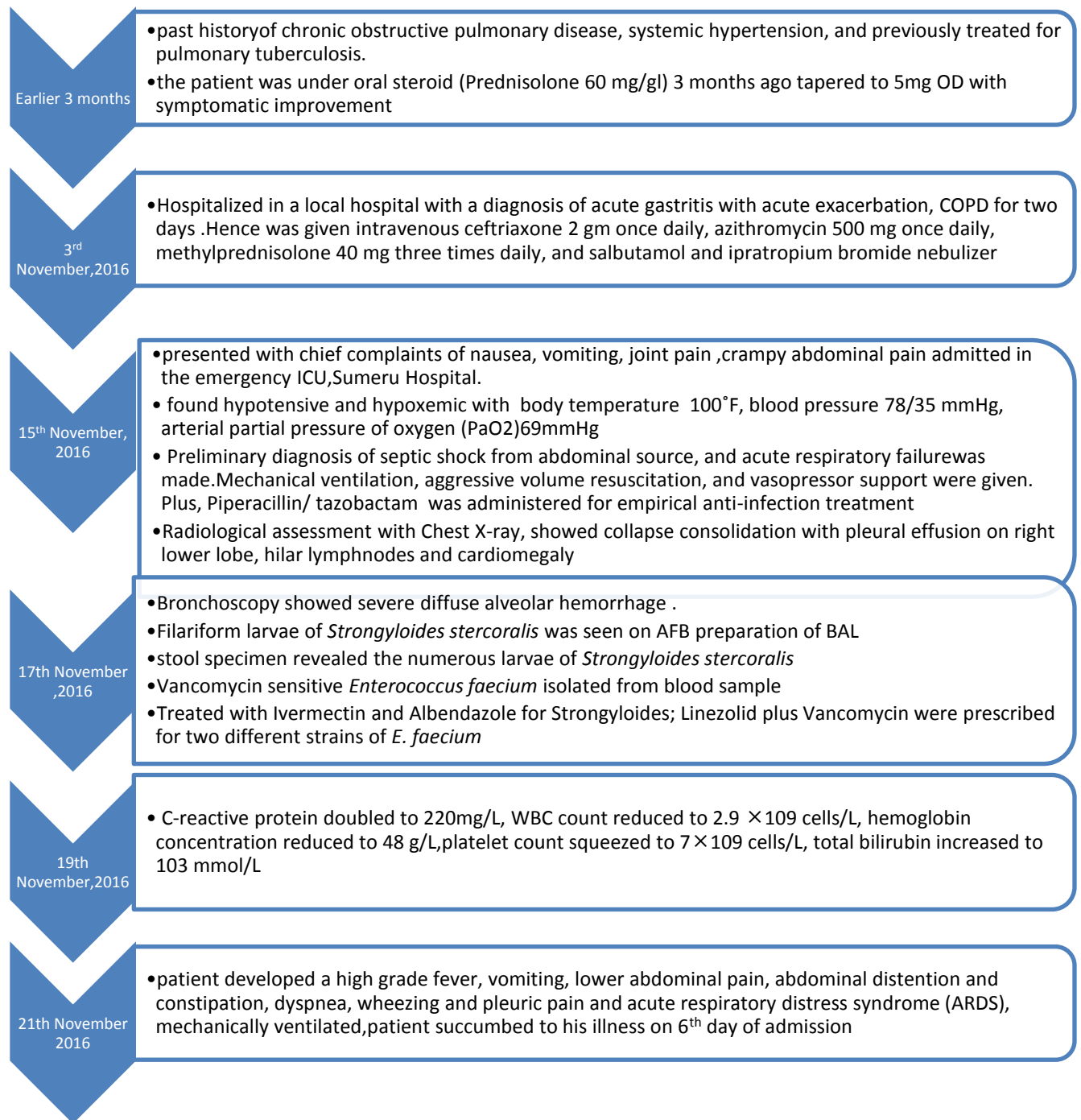

Fig.S1 – Timeline.



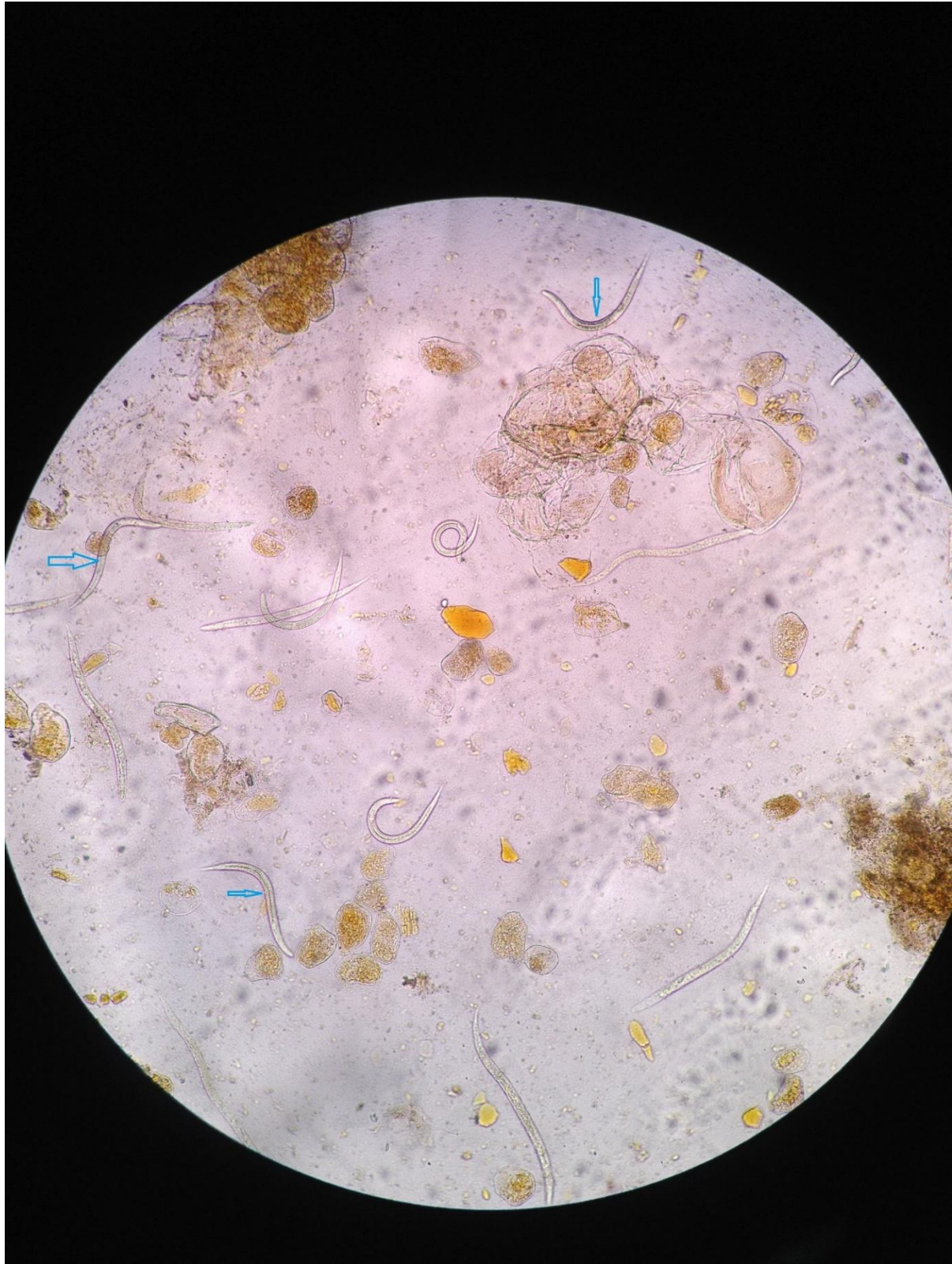

Fig. S2-Wet mount: Numerous rhabditiform larva of *Strongyloides stercoralis* in an unstained wet mount of stool.