

REVIEW

Open Access



# Inclusion body myositis and associated diseases: an argument for shared immune pathologies

Christopher Nelke<sup>1</sup>, Felix Kleefeld<sup>2,3</sup>, Corinna Preusse<sup>3,4</sup>, Tobias Ruck<sup>1</sup> and Werner Stenzel<sup>1,3\*</sup> 

## Abstract

Inclusion body myositis (IBM) is the most prevalent idiopathic inflammatory myopathy (IIM) affecting older adults. The pathogenic hallmark of IBM is chronic inflammation of skeletal muscle. At present, we do not classify IBM into different sub-entities, with the exception perhaps being the presence or absence of the anti-cN-1A-antibody. In contrast to other IIM, IBM is characterized by a chronic and progressive disease course. Here, we discuss the pathophysiological framework of IBM and highlight the seemingly prototypical situations where IBM occurs in the context of other diseases. In this context, understanding common immune pathways might provide insight into the pathogenesis of IBM. Indeed, IBM is associated with a distinct set of conditions, such as human immunodeficiency virus (HIV) or hepatitis C—two conditions associated with premature immune cell exhaustion. Further, the pathomorphology of IBM is reminiscent of other muscle diseases, notably HIV-associated myositis or granulomatous myositis. Distinct immune pathways are likely to drive these commonalities and senescence of the CD8<sup>+</sup> T cell compartment is discussed as a possible mechanism of pathogenesis. Future effort directed at understanding the co-occurrence of IBM and associated diseases could prove valuable to better understand the enigmatic IBM pathophysiology.

**Keywords:** Inclusion body myositis, Pathophysiology, CD8<sup>+</sup> T cells, Immune senescence, Cellular senescence

## Inclusion body myositis—current concepts

At present, IBM is classified among the idiopathic inflammatory myopathies (IIM), which includes dermatomyositis (DM), immune-mediated necrotizing myopathy (IMNM), myositis in antisynthetase syndrome, and a group of non-specific IIM [51]. However, these entities are unlikely to comprise all types of IIM that occur. Among IIM, IBM is unique as it does not occur in children, has a relatively ‘pure’ muscle phenotype, and shows only subtle therapeutic response to contemporary treatments, if at all, making IBM difficult to contextualize

immunologically [25]. The presumed presence of degenerative features, such as rimmed vacuoles and protein aggregations, has provoked a longstanding debate regarding the pathophysiology of IBM. The early description of cytotoxic CD8<sup>+</sup> T cell infiltrates in the endomysium by the late Kichii Arahata were consolidated by further studies of the clonal expansion of CD8<sup>+</sup> T cells and their T cell receptor (TCR) repertoire in IBM [2, 25]. This line of argumentation has very recently been fostered by the identification of effector memory T cells re-expressing CD45RA (TEMRA) and CD8<sup>+</sup> T cells with an exhausted phenotype as evidenced by expression of CD57 and KLRG1, among others [26, 27].

Conversely, in-depth analysis of rimmed vacuoles and their content identified a number of proteins, none of which are exclusive to IBM [29]. Nonetheless, there is uniform agreement that the presence of rimmed vacuoles, as

\*Correspondence: [werner.stenzel@charite.de](mailto:werner.stenzel@charite.de)

<sup>3</sup> Department of Neuropathology, Charité-Universitätsmedizin Berlin, corporate member of Freie Universität Berlin and Humboldt-Universität zu Berlin, Berlin, Germany  
Full list of author information is available at the end of the article



© The Author(s) 2022. **Open Access** This article is licensed under a Creative Commons Attribution 4.0 International License, which permits use, sharing, adaptation, distribution and reproduction in any medium or format, as long as you give appropriate credit to the original author(s) and the source, provide a link to the Creative Commons licence, and indicate if changes were made. The images or other third party material in this article are included in the article's Creative Commons licence, unless indicated otherwise in a credit line to the material. If material is not included in the article's Creative Commons licence and your intended use is not permitted by statutory regulation or exceeds the permitted use, you will need to obtain permission directly from the copyright holder. To view a copy of this licence, visit <http://creativecommons.org/licenses/by/4.0/>. The Creative Commons Public Domain Dedication waiver (<http://creativecommons.org/publicdomain/zero/1.0/>) applies to the data made available in this article, unless otherwise stated in a credit line to the data.

they occur in IBM, and their specific morphological features inform about defective macroautophagic pathways [6, 8, 52]. Recent advances in whole genome sequencing covered mitochondrial DNA (mtDNA) to a mean depth of  $46,000\times$  in skeletal muscle specimens obtained from 21 IBM patients [31]. Here, mtDNA deletions and duplication were identified both in IBM and aged controls but were more pronounced in IBM. Indeed, the level of heteroplasmy in IBM was 10% (range 1% to 35%) compared to 1% in controls (range 0.2% to 3%). The similarity to patterns observed in mtDNA polymerase gamma A catalytic subunit (Pol $\gamma$ A)-associated (*POLG-associated*) disease allows the hypothesis that there is a defective mtDNA replication machinery in IBM muscle resulting in accelerated aging driven by chronic inflammation. Mitophagy is a specific autophagy program eliminating dysfunctional mitochondria, thereby contributing to cellular homeostasis [13]. However, altered protein levels of receptors necessary for effective mitophagy were previously described in IBM [59]. Indeed, Nogalska et al. observed that the function and expression of Bnip3, a key receptor for effecting mitophagy, is preserved—and perhaps increased—in sporadic IBM. The authors suggest that impaired lysosomal function and mitochondrial enlargement contribute to ineffective mitophagy, contributing to the accumulation of damaged mitochondria seen in IBM [31, 59].

The prototypical pathomorphology of IBM comprises four major categories that were first explored in 1978 by a brilliant description from the late Stirling Carpenter [12] and were now complemented by modern molecular analysis (Fig. 1):

1. Highly specific inflammatory features consisting of endomysial T cell infiltrates showing a predominance of CD8<sup>+</sup> lymphocytes. These lymphocytes exhibit a characteristic pattern of terminal differentiation being positive for the markers KLRG1 and CD57 and losing CD28 expression [27, 40]. They are accompanied by highly differentiated Siglec 1<sup>+</sup> macrophages co-staining with STAT6 or STAT1 in active myophagocytosis. Further, interferon-signature proteins such as IRF8 and ISG15 are co-expressed on major histocompatibility complex (MHC) class II-positive macrophages in the endomysium as evidenced by proteomic and immunohistochemical analysis [64]. In this context, the sarcolemma of most myofibers are MHC class I and II positive, while complement depositions are likely unspecific [4].
2. Rimmed vacuoles and a range of misfolded proteins either associated with the vacuoles or lying beneath the myofibrils. Vacuoles may be scarce, but more often, they are identified on consecutive levels of

the muscle specimens. They are most easily identified with p62 or LC3 [8]. The pentameric form of formyl thiophene acetic acid (pFTAA) stains as coarse plaque-like deposits and highlights defective (macro)-autophagy [39, 52]. Of note, amyloidogenic deposits (misfolded proteins with a  $\beta$ -pleated structure) must not be mistaken for amyloid- $\beta$ , which is processed by secretases and shed to the extracellular (not intracellular) space.

3. Mitochondrial damage with ragged-red, -blue or -brown fibers as well as cytochrome c oxidase (COX)-negative (and SDH-positive) fibers. Further, unambiguous ultrastructural signs of abnormal mitochondrial fine structure (e.g. paracrystalline inclusions or circular cristae) constitute a hallmark of IBM but can present variably in quality and quantity [31, 46]. The absence of mitochondrial damage renders the diagnosis of IBM highly unlikely.
4. The extent of tissue damage increases over time as characterized by increased fibrous and fatty tissue in the endomysium. Together with marked variability of fiber size and the presence of necrotic fibers, a plethora of structural sarcoplasmic abnormalities such as targetoid defects and coarse sarcolemma appearance on NADH-tetrazolium reductase stains gives a severe ‘myopathic-dystrophic’ appearance [8]. This pattern occurs variably across the course of disease [70].

In short, a distinct histological pattern defines IBM, with mitochondrial dysfunction and muscle infiltrates of an expanded, cytotoxic CD8<sup>+</sup> T cell population as prominent features.

### Which types of immune association may characterize IBM?

The pathogenesis of IBM has given rise to much speculation and, despite recent advances, remains largely enigmatic. Thus, the immunopathological framework of IBM likely differs from other IIM presenting with an acute immune response. Still, understanding how IBM associates with other diseases might provide insight into shared immune mechanisms, potentially providing a new understanding of the pathogenesis of this unique disorder.

To discuss IBM and its association with other disorders, it must first be clarified how pathologies might co-occur with IIM. First, some IIM exhibit organ involvement other than skeletal muscle as a defining feature. Most notably, these include DM and antisynthetase syndrome myositis. Here, extramuscular involvement is a clinicopathological feature characteristic of the underlying disease. A second group of poorly defined myositis commonly includes patients



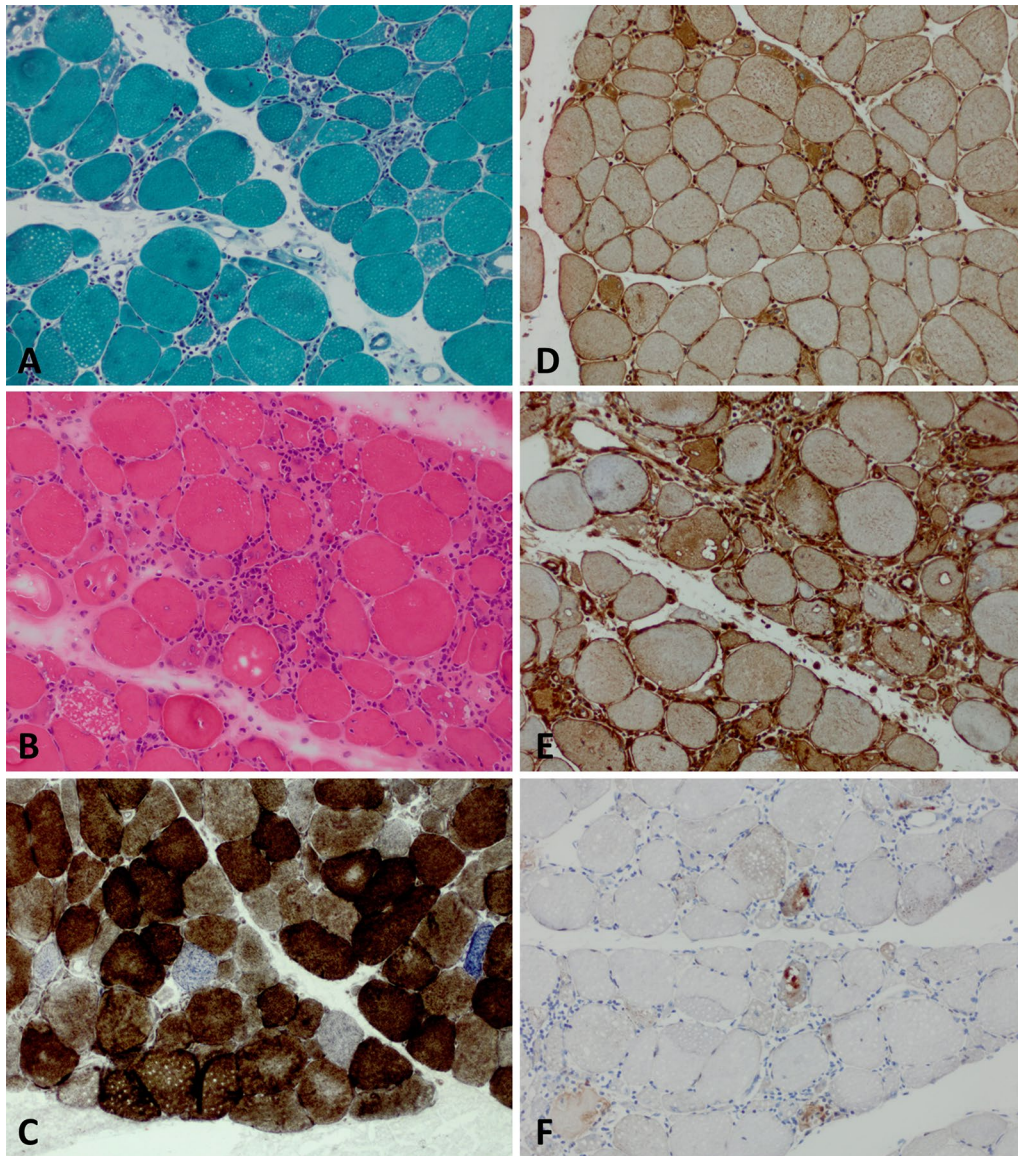

**Fig. 1** Characteristic pathomorphology of IBM. Pathomorphological characteristics of IBM patients as seen on muscle biopsy. **(a)** Pronounced fiber size variation with hypotrophic and hypertrophic fibers as well as internalized nuclei, myofiber necrosis and endomysial lymphocytic infiltrates and rimmed vacuoles. Gömöri trichrome staining ( $\times 200$ ). **(b)** Pronounced fiber size variation with hypotrophic and hypertrophic fibers as well as internalized nuclei, myofiber necrosis, endomysial lymphocytic infiltrates and rimmed vacuoles. H&E staining ( $\times 200$ ). **(c)** Presence of COX-negative, SDH-positive myofibers. COX-SDH staining ( $\times 200$ ). **(d)** Myofibers display sarcolemmal (and sarcoplasmic) positivity for MHC class I. MHC class I staining ( $\times 100$ ). **(e)** Myofibers display sarcolemmal (and sarcoplasmic) positivity for MHC class II. MHC class II staining ( $\times 100$ ). **(f)** Coarse p62<sup>+</sup> autophagic material mostly localized in vacuoles. p62 staining ( $\times 200$ ). COX cytochrome oxidase immunohistochemistry; H&E hematoxylin and eosin; IBM inclusion body myositis; MHC major histocompatibility complex; SDH succinate dehydrogenase

with overlap forms of IIM, in which muscle inflammation co-occurs with disorders from the spectrum of rheumatological disease [4, 5]. While this group is often summarized as ‘overlap myositis’ (OM), a definition met by international consensus is lacking at present.

Lastly, typically muscle-restricted IIM, such as IBM, might develop in association with other diseases. These disease phenotypes often resemble their idiopathic form both clinically and histopathologically. IBM and IMNM are notable examples for IIM with a predominant and most often ‘pure’ muscle phenotype.



### Polymyositis—an IIM entity at the crossroads

The discussion of IBM and associated pathologies is complicated by the IIM subgroup of polymyositis (PM). In contemporary approaches to classification of IIM, PM remains a poorly defined entity lacking distinct clinical and seropathological diagnostic criteria [50, 51]. A recent retrospective analysis applied the current diagnostic criteria to a cohort of 37 patients previously diagnosed with PM. The diagnosis could be maintained in 9 patients (24.3%), while others were classified as other IIM entities based on serological and histopathological data. These 9 PM patients accounted for 3.5% of the total cohort of 255 IIM patients included in the analysis, indicating that PM might constitute a separate, but rare, subgroup of IIM [48]. Currently, PM remains a point of discussion with some authors arguing for a strict clinicopathological definition, while others advocate for a broader interpretation of PM, allowing for the inclusion of otherwise unclassifiable cases [45]. Some authors also argue for PM belonging to the clinicopathological spectrum of IBM. This notion is exemplified by the concept of PM with mitochondrial pathology (PM-Mito) [4, 60]. The extent of rimmed vacuoles might vary among IBM specimens, with some authors defining patients, that might otherwise be classified as IBM, due to the absence of rimmed vacuoles as having PM-Mito [60, 77]. The available studies do not currently allow for a conclusive statement as to whether PM, PM-Mito and IBM are clearly distinct disease entities or whether they belong to a common spectrum of IIM.

### IBM and the human immunodeficiency virus

The skeletal muscles can be subject to damage during all stages of infection with human immunodeficiency virus (HIV). Broadly, damage to skeletal muscle in association with HIV can be attributed to inflammatory mechanisms or toxicity of anti-retroviral therapy [42]. With respect to the former, the virus itself may provoke ephemeral myalgia during seroconversion, while a pro-inflammatory state results from specific alterations of the immune architecture during the disease that may occur even despite clinically effective treatment. Toxic myopathies with the presence of characteristic mitochondrial damage may occur in response to nucleoside-analogue reverse transcriptase inhibitors (NRTI), such as azidothymidine [22, 43], which inhibits mitochondrial DNA polymerase gamma [15]—a regular component of the combined antiretroviral therapy (cART) of the past. Mitochondrial damage has become uncommon as an adverse effect of HIV treatment. Nevertheless, it is interesting to note that mitochondrial damage exemplified by ragged red fibers and COX-negative fibers are a pathogenic hallmark of tissue damage in IBM [15]. In contrast, muscle damage

in response to NRTIs is accompanied by subacute, painful myopathy and increased creatine kinase (CK) levels [22]. These clinical features are unusual for IBM. Similarly, NRTI-associated myopathy presents with neither substantial muscle inflammation, positivity of MHC class I or II for myofibers, nor prototypical features of autophagy. Although NRTI-induced myopathy shares mitochondrial damage as a feature with IBM, it appears that the immune pathology of IBM is more complex, resulting in a distinct clinical phenotype.

In addition to toxicity, HIV-positive patients may develop a distinct inflammatory myopathy reminiscent of IBM. In a retrospective trial, 11 out of 1562 patients with IIM were positive for HIV [47]. It is curious to note that initially, these patients presented with a PM phenotype featuring high CK level and both proximal and distal muscle weakness. Eventually, these patients progressed to an IBM-like phenotype with distinct weakness of the finger flexors, knee extensors and ankle dorsiflexors [47]. Muscle biopsies were characterized by rimmed vacuoles and endomysial inflammation but lacked perifascicular atrophy (Fig. 2). Clinico-pathological progression from HIV-PM to HIV-IBM was emphasized by a consecutive study [33]. The sporadic occurrence of PM-Mito in the context of HIV infection was similarly described to progress to an IBM-like phenotype in a number of studies [70, 77]. Of note, only the age at manifestation was different between HIV-IBM (51 years) and sporadic IBM (69 years), while clinical and histopathological features were reported to be similar [33]. It is tempting to speculate that the change of the clinical phenotype from PM-like to IBM-like is mirrored by chronic stimulation of the adaptive immune system, eventually resulting in an exhausted immune phenotype summarized as immune senescence [58]. The intriguing interplay between IBM and immune senescence will be discussed later in this review.

Early reports on muscle pathology in cohorts of HIV-infected patients described tubuloreticular inclusions in endothelial capillary cells similar to those in DM—perhaps reflecting early effects of interferon signaling on the endoplasmic reticulum—as a hallmark feature of HIV myopathy [43]. ‘HIV myopathy’ has been used as an umbrella term including both toxic (cART-related) and inflammatory myopathies in the context of HIV infection. In a follow up study on HIV myopathy, skeletal muscle biopsies from 46 HIV-positive patients were categorized into five subgroups according to European Neuromuscular Center (ENMC) criteria [42]. Here, IBM accounted for 3 patients, while 18 were classified as PM, 1 as IMNM and 12 as non-specific myositis. In addition, 12 patients displayed isolated mitochondrial abnormalities with COX-negative fibers and without rimmed vacuoles



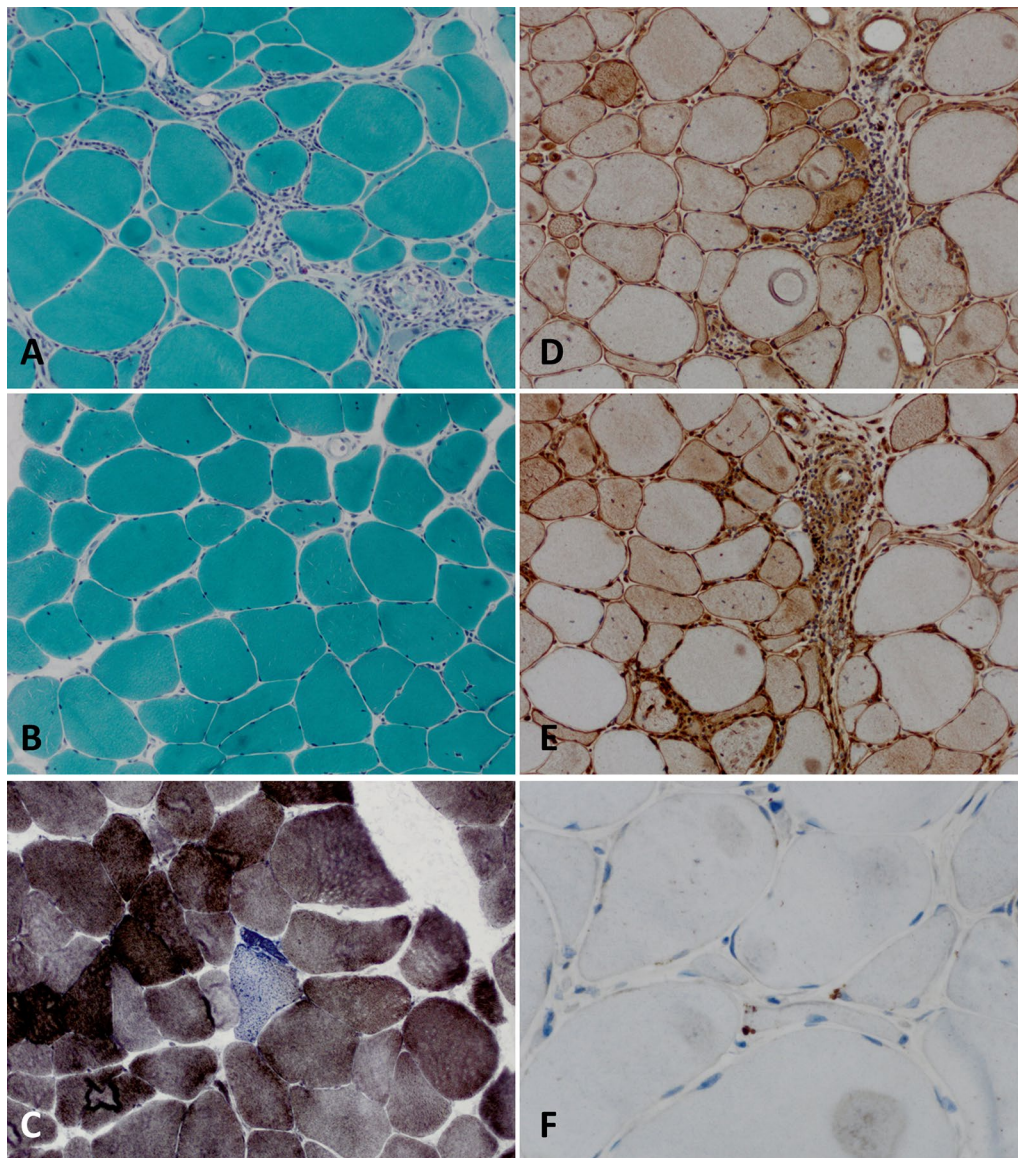

**Fig. 2** HIV-associated IBM. Pathomorphological characteristics of IBM associated with HIV as seen on muscle biopsy. **(a)** Myopathic picture with pronounced fiber size variation with hypotrophic and hypertrophic fibers and endomysial lymphocytic infiltrates. No overt rimmed vacuoles are seen. Gömöri trichrome staining ( $\times 200$ ). **(b)** In other areas of the same biopsy specimen, a milder myopathic picture is evident with only single lymphomonocytic cells in the endomysium. No overt rimmed vacuoles are seen. Gömöri trichrome staining ( $\times 200$ ). **(c)** Presence of COX-negative and SDH-positive myofibers. COX-SDH staining ( $\times 200$ ). **(d)** Myofibers display varying sarcolemmal (and sarcoplasmic) positivity for MHC class I. MHC class I staining ( $\times 200$ ). **(e)** Myofibers display varying sarcolemmal (and sarcoplasmic) positivity for MHC class II. MHC class II staining ( $\times 200$ ). **(f)** Single small fibers with initial coarse p62<sup>+</sup> autophagic material mostly localized subsarcolemmally and in perinuclear areas ( $\times 600$ ). COX cytochrome oxidase immunohistochemistry; HIV human immunodeficiency virus; IBM inclusion body myositis; MHC major histocompatibility complex; SDH succinate dehydrogenase

or inflammation [42]. Of note, virus-specific antigens were not detected and only a minor subset of T cells were found to be clonally expanded [16]. In addition to inflammatory features, detection of protein aggregates, such as p62, LC3 or TDP-43, is also more frequent in HIV-IBM. While the morphology of HIV-IBM closely mimics IBM without associated HIV infection, therapeutic responses

diverge between the two disorders, as HIV-IBM patients have been observed to sometimes benefit from immunosuppressant treatment [47]. Interestingly, a similar pattern of disease is seen in patients infected with human T-lymphotropic virus-type I (HTLV-I) [54]. Although rare, HTLV-1 primarily infects T cells and is linked to the development of leukemia. In a study of 11 patients from



Japan, HTLV-1 infection associated with IBM demonstrates a similar clinical phenotype and pathomorphology to HIV-IBM.

Taken together, HIV-associated myopathy displays an intricate association to IBM. A clinical progression to an IBM-like phenotype in HIV-associated myopathy argues for a shared immunopathology.

### Viral infections and IBM

IBM has not only been described in the context of HIV, although this is the most well-documented associated viral infection. IBM also occurs with other chronic viral diseases such as hepatitis C [30, 71, 72]. Again, it is unlikely to be the direct effect of the hepatitis virus resulting in the observed phenotype. Uruha et al. describe a large proportion of patients with antibodies against the hepatitis C virus (HCV) (28%) in IBM as compared to age-matched controls with IIM (4.5%) [72]. To contextualize these numbers, the prevalence is 3.4% in the general Japanese population aged 60 and older. The underlying immunological link between HCV and IBM has not yet been explored, with clinical progression and the extent of pathological features being similar between HCV-IBM and IBM [72]. The upregulation of interferon-stimulated genes (ISG), resulting in elevated levels of circulating interferons, may contribute to extrahepatic manifestations of HCV infection, such as myopathy and cognitive deficits [38, 66]. It is interesting to note that, to our knowledge, associations between IBM and the hepatitis B virus (HBV) have not been described [55]. Similar to HIV, viral chronicity in HCV results in persistent immune stimulation and exhaustion [24, 49, 56]. Consequently, the concept of immune senescence might be shared across conditions.

### Sjögren syndrome and IBM

Sjögren syndrome (SjS) is characterized by chronic autoimmunity directed against exocrine glands, mainly the salivary and lacrimal glands. The clinical phenotype ranges from isolated sicca syndrome to a systemic disease with musculoskeletal pain and fatigue [9]. Interestingly, associations between IBM and SjS have been reported in the past. In a study from Greece, three (0.6%) out of 518 patients with SjS were also diagnosed with IBM [37]. This data is contrasted by another study that observed only one IBM patient in a cohort of 1320 patients with SjS [14]. Interestingly, rheumatological comorbidities are frequent in IBM patients. In a study of 3160 patient with probable IBM in Norway, coexisting rheumatological disease was reported in 25% of cases with SjS accounting for 10% [19]. Moreover, anti-Sjögren-syndrome-related antigen A (SSA) autoantibodies were detected in 20% of IBM patients [19]. In a large retrospective study from the

United States, SjS was reported in 6% of IBM patients rendering this group of IIM to be 6.2 times more likely to have SjS than population-based controls [55]. In contrast, lupus erythematosus, systemic scleroderma and rheumatoid arthritis were more frequent in IIM than in IBM [55]. At the pathomorphological level, IBM associated with SjS closely resembles 'pure' IBM with endomysial infiltration, muscle fibre size variation and COX-negative myofibers (Fig. 3).

There are three immunological links between SjS and IBM warranting investigation. First, both IBM and SjS are associated with HLA-DR3, a component gene-allele of the AH8.1 ancestral haplotype [57, 63]. HLA-DR3 is known to predispose to autoimmune disease. Indeed, in a study of 57 IBM patients from Australia, HLA-DR3 carriers had lower quadriceps strength and a more rapid decline, suggesting that the HLA haplotype influences disease progression [57]. In a smaller study investigating the association of IBM and SjS, 6 patients with co-existing diseases were carriers of the HLA-DR3 haplotype [63]. Although limited to a small number of patients, these results argue for a common genetic predisposition linking IBM and SjS.

Further, both SjS [20, 21] and IBM [26, 28] are associated with T cell large granular lymphocytic leukaemia. Indeed, a recent study demonstrated that muscle invasion by large granular lymphocytes was present in 15/15 IBM patients but only in 1 out of 28 PM or DM patients, thus establishing clonal T cell expansion as a characteristic hallmark of IBM. Interestingly, clonal expansion of T cells was also recently described in SjS, although more prominently featuring the CD4<sup>+</sup> than the CD8<sup>+</sup> T cell compartment [34, 36, 79]. As such, clonal expansion of cytotoxic CD4<sup>+</sup> T cells correlated with glandular dysfunction in SjS patients [36]. It may therefore be suggested that the immune architecture of IBM and SjS facilitates T cell failure resulting in expansion of a cytotoxic population, providing a potential link between these disorders.

Lastly, although highly specific for IBM, anti-cN-1A-antibodies are also detected in ~12% of SjS (range: 7–19%) and ~10% of lupus erythematosus (range: 6–21%) [32, 62]. While the diagnostic usefulness of anti-cN-1A-antibodies has been well investigated, the pathogenic role of this antibody in IBM is yet to be elucidated. A recent study reported the first evidence that anti-cN-1A-antibodies influence IBM pathomorphology, as these antibodies were associated with p62 aggregation and more pronounced macrophage infiltration in an *in vivo* passive immunization model [69]. In contrast, it remains unknown if anti-cN-1A-antibodies contribute to the pathophysiology of SjS (or lupus erythematosus).



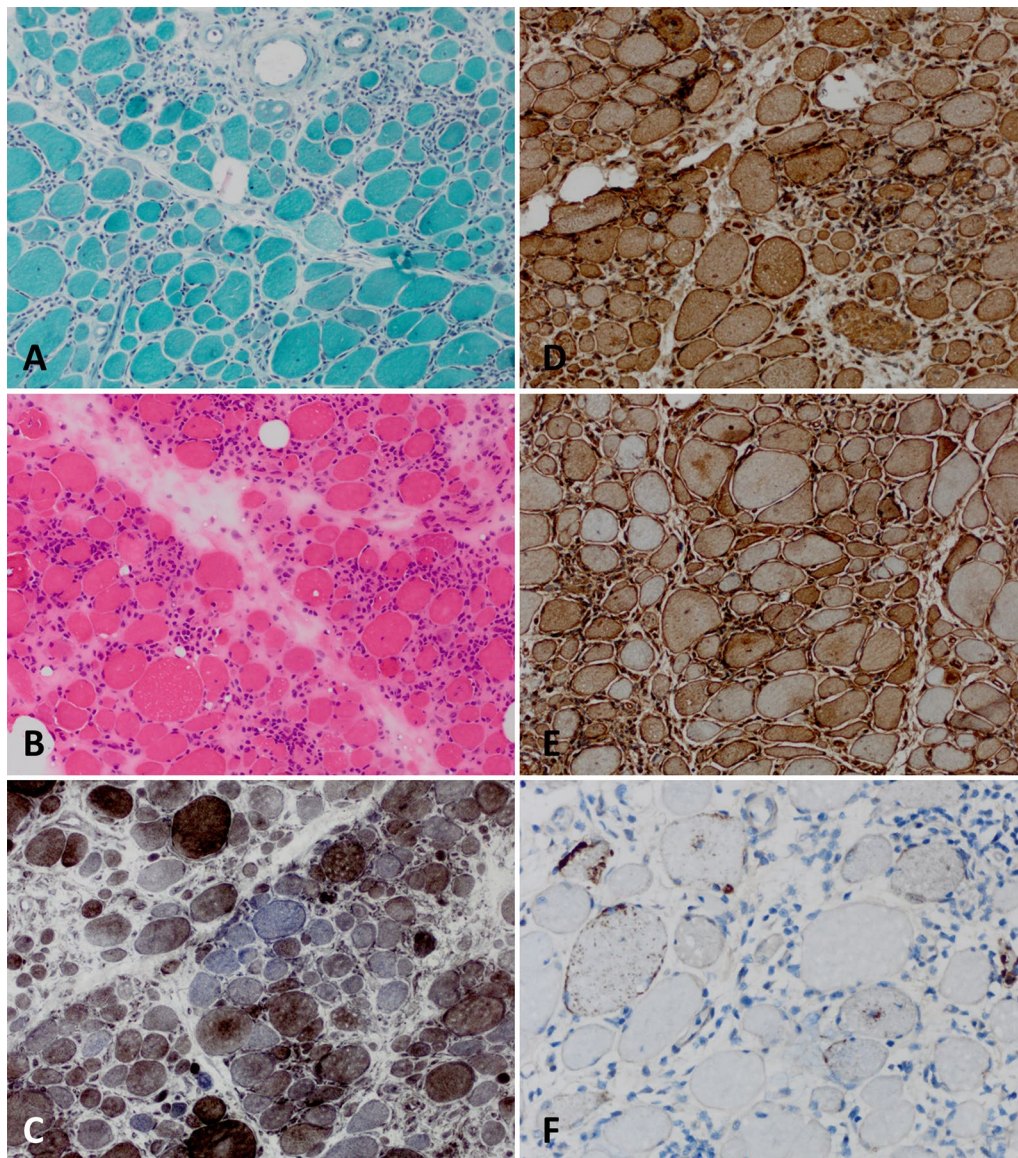

**Fig. 3** Sjögren syndrome-associated IBM. Pathomorphological characteristics of IBM associated with Sjögren syndrome as seen on muscle biopsy. **(a)** Myopathic picture with pronounced fiber size variation with hypotrophic and hypertrophic fibers and a diffuse, dense endomysial lymphocytic infiltrates. Gomori trichrome staining ( $\times 200$ ). **(b)** Pronounced fiber size variation with hypotrophic and hypertrophic fibers as well as internalized nuclei, myofiber necrosis and endomysial lymphocytic infiltrates and rimmed vacuoles. H&E staining ( $\times 200$ ). **(c)** Presence of COX-negative, SDH-positive myofibers. COX-SDH staining ( $\times 200$ ). **(d)** Myofibers display strong sarcolemmal (and sarcoplasmic) positivity for MHC class I. MHC class I staining ( $\times 200$ ). **(e)** Myofibers display sarcolemmal (and sarcoplasmic) positivity for MHC class II. MHC class II staining ( $\times 200$ ). **(f)** Coarse p62<sup>+</sup> autophagic material mostly localized in vacuoles and subsarcolemmally with some fibers showing more fine granular autophagic material ( $\times 400$ ). COX cytochrome oxidase immunohistochemistry; H&E hematoxylin and eosin; IBM inclusion body myositis; MHC major histocompatibility complex; SDH succinate dehydrogenase

Taken together, the association of IBM and SjS is characterized by distinct immune features, including the HLA-DR3 haplotype, an association with T cell large granular lymphocytic leukaemia and the

anti-cN-1A-antibody. The extent of these co-occurrences appears not to be shared by other rheumatological disorders and argues for a specific link between the immunopathology of IBM and SjS.



### Muscular sarcoidosis, granulomatous myositis and IBM

Sarcoidosis is characterized by noncaseating granulomas in affected organs [3]. Involvement of skeletal muscle is called muscular sarcoidosis or sarcoid myopathy [3, 11]. This manifestation infrequently accompanies sarcoidosis and presents with a highly variable clinical phenotype, ranging from acute myositis (in younger patients) to a pseudo-myopathic form (in older patients) [3]. The nomenclature of muscular sarcoidosis is complicated by granulomatous myositis, a disease entity characterized by granulomas in striated muscle that is most often associated with sarcoidosis, but not exclusively [61]. Here, we will use the latter term—granulomatous myositis—to describe muscle inflammation associated with the presence of noncaseating granulomas. The association between granulomatous myositis and IBM has been reported since 1986 [17] and was replicated in a panoply of studies, most recently in a cohort of 23 patients from France [18]. Regarding the muscle biopsies, there is a striking co-occurrence of typical, noncaseating granuloma formation in perimysial and, to a lesser extent, endomysial areas, with characteristic IBM features (Fig. 4) [18, 44]. Among 2952 consecutive muscle biopsies, Vattami et al. identified 27 patients with IBM and 6 with pulmonary sarcoidosis. Out of the 27 IBM patients, two had sarcoidosis and out of the 6 patients with pulmonary sarcoidosis, two had IBM [73]. The frequency of the association between granulomatous myositis and IBM was corroborated in a study from Japan describing granuloma formation in 4 out of 15 IBM patients [65]. Recently, a study group from France provided an interesting approach by comparing a cohort of patients with granulomatous myositis to a control group of IIM and a group of IBM [18]. Here, almost half of patients diagnosed with granulomatous myositis matched the diagnostic criteria of IBM [18]. These patients responded poorly to immunosuppressive treatment, similar to IBM [18]. The presence of congophilic inclusions and p62-positive deposits was associated with a treatment-refractory course of disease in granulomatous myositis [1]. Further, patients with granulomatous myositis that fulfilled diagnostic criteria for IBM had anti-cN-1A-antibodies in 43% of cases, a frequency comparable to ‘pure’ IBM patients [18]. One difference between granulomatous myositis and IBM is frequent extramuscular involvement in the former condition. All patients with granulomatous myositis demonstrated involvement of joints, lung, kidneys or skin in the previously mentioned study [18]. To date, potentially owing to the rarity of the two disorders, the immunological link between granulomatous myositis and IBM remains unclear. However, dissecting the immune overlap might be of value towards better understanding both conditions and their intricate interplay (Fig. 4).

### T cell exhaustion and immune senescence at center stage

Loss of physiological robustness is a hallmark of biological aging. Almost every organ and system in the body is affected, including the immune system. Although lacking a conclusive definition, the term immunosenescence is employed to summarize the age-dependent deterioration of the immune system [58, 80]. Immune senescence might serve as conceptual framework that explains the diminished responses to vaccines, frequent occurrence of cancer and chronic inflammatory disease, and vulnerability to infections that are observed in old age [58, 78, 80]. The specific immune phenotype of certain immune cells is also altered during aging. As such, terminally differentiated effector T cells may expand in aged individuals [41, 75, 80]. These cells are characterized by loss of CD27 (and CD28) and expression of CD57, low or absent proliferative capacities and secretion of proinflammatory cytokines such as IL-6 or TNF $\alpha$  [67].

Two independent datasets identified KLRG1 as a marker of highly differentiated cytotoxic T cells in skeletal muscle of IBM patients and demonstrated that these cells are absent in IIM, not including IBM [23, 27]. This cell population demonstrates a cytotoxic signature (expression of various granzymes and perforins) and a highly differentiated T cell phenotype (KLRG1<sup>+</sup>, CD244<sup>+</sup>, T-bet<sup>+</sup>, CD57<sup>+</sup>/CD28<sup>-</sup>, CD62L<sup>-</sup>) [23, 27]. KLRG1 is an inhibitory receptor of the C-type lectin-like family identified both on NK cells and T cells [68]. It is important to note that there are (at least) two different KLRG1<sup>+</sup> T cell populations: (i) TEMRA cells being KLRG1<sup>+</sup>CD57<sup>+</sup>CD27<sup>-</sup>CD28<sup>-</sup>CCR7<sup>-</sup>CD127<sup>dim</sup> [27] and (ii) central memory T cells that are KLRG1<sup>+</sup>CD57<sup>-</sup>CD27<sup>+</sup>CD28<sup>+</sup>CCR7<sup>+</sup>CD127<sup>+</sup> [35]. The presence of terminally differentiated CD8<sup>+</sup> T cells has been demonstrated both in blood and muscle of IBM patients and was replicated across studies [23, 27]. This observation is important as it might provide a suitable explanation for the treatment-refractory nature of IBM, given that these terminally differentiated CD8<sup>+</sup> T cells do not readily respond to contemporary immunosuppressants [25, 27]. Consequently, therapeutic approaches directed at these cells are currently being explored [53]. One aspect that might shape therapeutic strategies is the persistence of degenerative features even after the amelioration of inflammation. In one example, immunodeficient mice were xenotransplanted with human IBM muscle and human T cells were cleared using an anti-CD3-antibody [10]. In this model, degenerative patterns as exemplified by rimmed vacuoles persisted despite normalization of MHC-1 expression after T cell depletion [10].

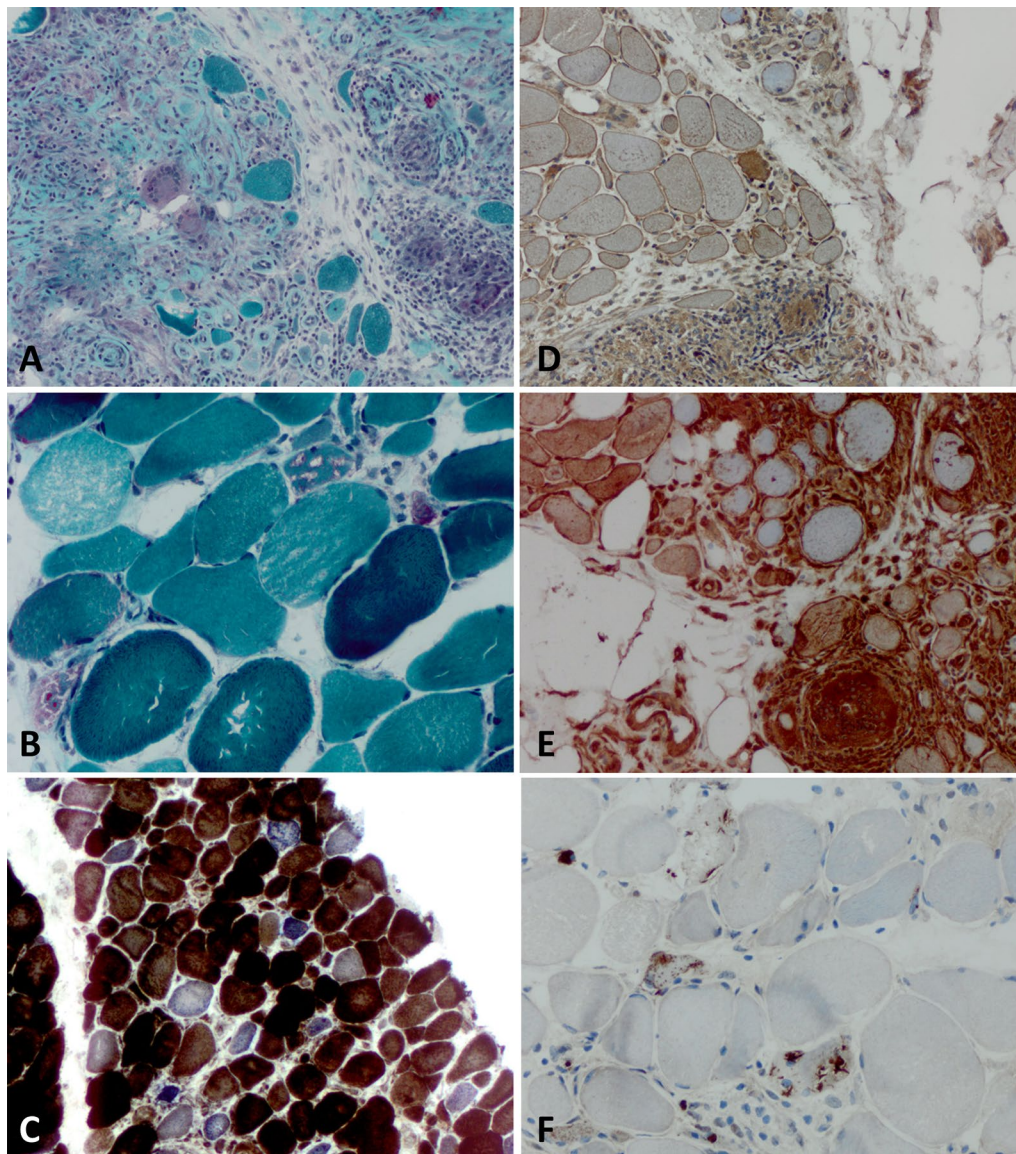

**Fig. 4** Granulomatous myositis overlapping with IBM. Pathomorphological characteristics of granulomatous myositis overlapping with IBM as seen on muscle biopsy. **(a)** Granulomatous inflammatory infiltrates with sparse giant cells and intermingled single myofibers. Gömöri trichrome staining ( $\times 200$ ). **(b)** Severe fiber size variation with hypotrophic and hypertrophic fibers as well as multiple rimmed vacuoles. Gömöri trichrome staining ( $\times 400$ ). **(c)** Presence of multiple COX-negative and SDH-positive myofibers. COX-SDH staining ( $\times 200$ ). **(d)** Myofibers display sarcolemmal (and sarcoplasmic) positivity for MHC class I. MHC class I staining ( $\times 200$ ). **(e)** Myofibers display sarcolemmal (and sarcoplasmic) positivity for MHC class II. MHC class II staining ( $\times 200$ ). **(f)** Coarse p62<sup>+</sup> autophagic material mostly localized in vacuoles and subsarcolemmally with some fibers showing more fine granular autophagic material ( $\times 400$ ). COX cytochrome oxidase immunohistochemistry; IBM inclusion body myositis; MHC major histocompatibility complex; SDH succinate dehydrogenase

T cells that are exposed to chronic stress (i.e. antigen exposure) might develop a specific, exhausted phenotype [76]. In this context, PD1 is of importance. PD1 is an inhibitory receptor regulating T cell response to chronic stimulation including persistent inflammation but also cancer [40]. We and others have previously demonstrated that the PD1 signaling pathway

might contribute to T cell exhaustion in IIM. T cells in IBM were PD1-positive and we observed a particular accumulation of senescent T cells in IBM muscle [40]. This effect was not unique to IBM, but also observed in IMNM and immune checkpoint inhibitor-related myositis.



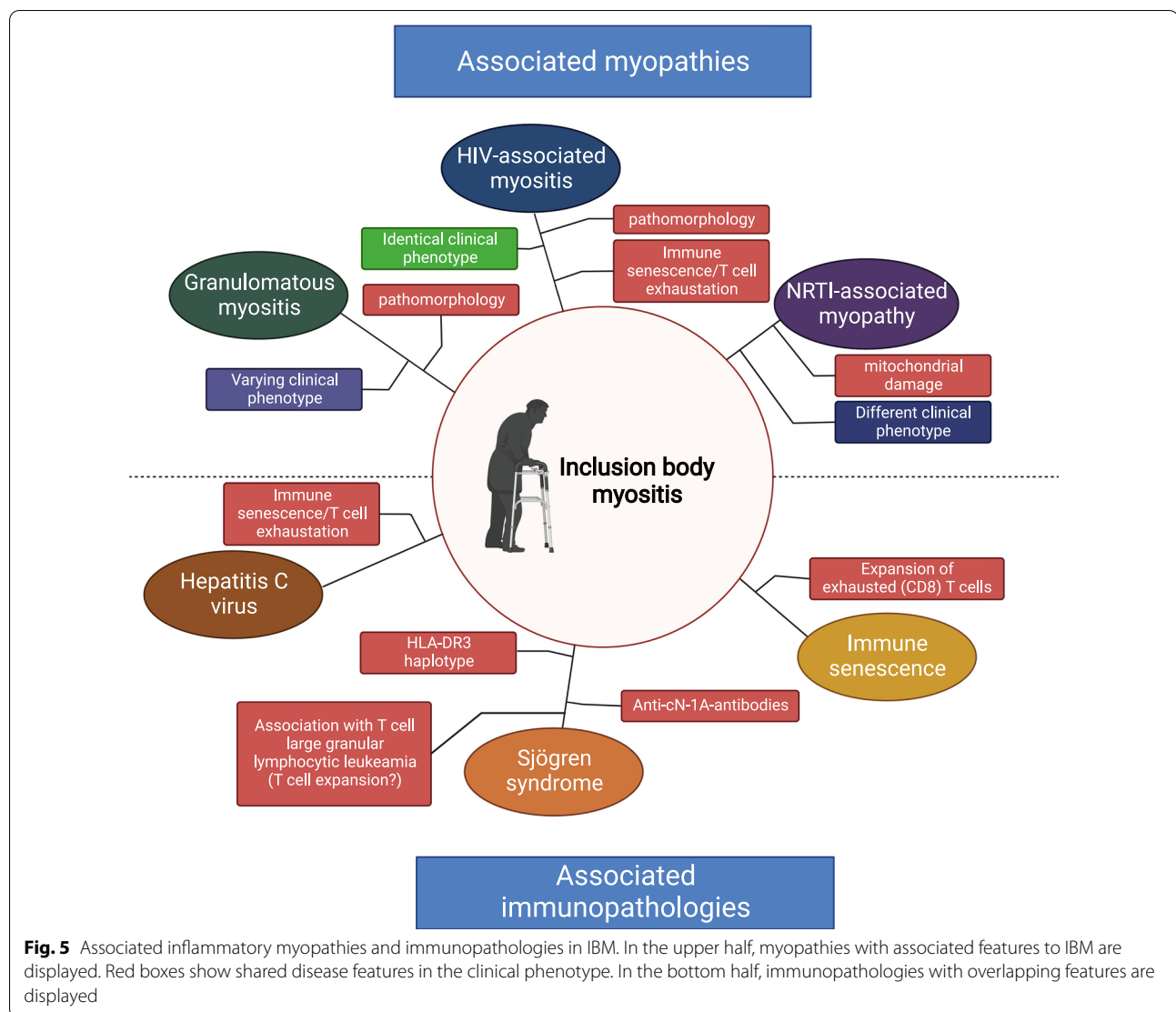

**Fig. 5** Associated inflammatory myopathies and immunopathologies in IBM. In the upper half, myopathies with associated features to IBM are displayed. Red boxes show shared disease features in the clinical phenotype. In the bottom half, immunopathologies with overlapping features are displayed

However, it is intriguing to note that cellular senescence contextualized by chronic inflammation has been a recurring theme across IBM and its associated disorders. More specifically, we observed that HIV promotes immune senescence and is intimately linked to IBM. HIV is known to induce chronic immune activation and hyperstimulation of T cells leading to premature immune senescence [7], thereby potentially shifting the age of onset to a younger age for IBM patients [49]. This feature, and its association to IBM is potentially shared by HCV, another chronic viral infection discussed to induce T cell exhaustion [49, 56]. This link has also been replicated in SjS, with salivary gland progenitor cells demonstrating features of senescence, as evidenced by p16 expression [74]. These features correlated with immune cell infiltration and disease severity. We speculate that IBM and associated pathologies develop in a permissive

environment that promotes early T cell exhaustion and senescence, which cumulates in the accrual of terminally differentiated cells mediating autoimmunity against skeletal muscle. T cell senescence is unable to explain the full extent of IBM pathophysiology, but it might provide a framework for the treatment-refractory course of disease and the characteristic expansion of terminally differentiated, cytotoxic CD8<sup>+</sup> T cells present in blood and muscle.

## Outlook

Similar histopathological patterns are seen across a range of conditions, such as SjS, HIV-associated myositis and granulomatous myositis (Fig. 5). This association is contextualized by interesting commonalities between IBM and immune senescence and the likely pathological expansion of terminally differentiated CD8<sup>+</sup> T cells.



Future studies aimed at understanding how IBM and associated conditions co-occur might shed light on the intricate pathophysiology of IBM. To dissect this interplay, research might focus on studying autoimmunity across IBM, HIV-IBM, SjS and granulomatous myositis to identify similarities and differences between these disorders.

#### Acknowledgements

None.

#### Author contributions

CN and WS conceptualized the review and wrote the first draft. WS provided images. FK, CP and TR revised the manuscript. All authors read and approved the final manuscript.

#### Funding

Open Access funding enabled and organized by Projekt DEAL. Study funding from the Deutsche Forschungsgemeinschaft (DFG) to CP (PR 1725/2-1) and TR (RU 2169/2-1). Additionally, TR was supported by the Else Kröner-Fresenius-Stiftung (2018\_A03), the Federal Ministry of Education and Research (BMBF, 01EC1901A) and the Deutsche Gesellschaft für Muskelkranke e.V. (DGM, Ru2/1 and Sc22/4). CN was supported by the Deutsche Gesellschaft für Muskelkranke e.V. (DGM, Ne4/1) and the Interne Forschungsförderung of the Medical Faculty of the Heinrich-Heine University Duesseldorf.

#### Declarations

##### Ethics approval and consent to participate

All procedures performed in studies involving human participants were in accordance with the ethical standards of the institutional and national research committee and with the 1964 Helsinki Declaration and its later amendments or comparable ethical standards.

##### Informed consent

Informed consent was obtained from all individual participants included in the study.

##### Competing interests

The authors report no competing interests.

##### Author details

<sup>1</sup>Department of Neurology, Medical Faculty, Heinrich Heine University Düsseldorf, 40225 Düsseldorf, Germany. <sup>2</sup>Department of Neurology, Charité-Universitätsmedizin Berlin, Berlin, Germany. <sup>3</sup>Department of Neuropathology, Charité-Universitätsmedizin Berlin, corporate member of Freie Universität Berlin and Humboldt-Universität zu Berlin, Berlin, Germany. <sup>4</sup>Department of Neurology With Institute for Translational Neurology, University Hospital Münster, 48149 Münster, Germany.

Received: 24 May 2022 Accepted: 25 May 2022

Published online: 03 June 2022

#### References

- Alhammad RM, Liewluck T (2019) Myopathies featuring non-caseating granulomas: sarcoidosis, inclusion body myositis and an unfolding overlap. *Neuromuscul Disord* 29:39–47. <https://doi.org/10.1016/j.nmd.2018.10.007>
- Arahata K, Engel AG (1988) Monoclonal antibody analysis of mononuclear cells in myopathies. IV: cell-mediated cytotoxicity and muscle fiber necrosis. *Ann Neurol* 23:168–173. <https://doi.org/10.1002/ana.410230210>
- Aubart FC, Abbasa S, Maisonnobe T, Cottin V, Papo T, Haroche J, Mathian A, Pha M, Gilardin L, Hervier B, Soussan M, Morlat P, Nunes H, Benveniste O, Amoura Z, Valeyre D (2018) Symptomatic muscular sarcoidosis: lessons from a nationwide multicenter study. *Neurol - Neuroimmunol Neuroinflamm*. <https://doi.org/10.1212/NXI.0000000000000452>
- Benveniste O, Goebel H-H, Stenzel W (2019) Biomarkers in inflammatory myopathies—an expanded definition. *Front Neurol* 10:554. <https://doi.org/10.3389/fneur.2019.00554>
- Benveniste O, Stenzel W, Allenbach Y (2016) Advances in serological diagnostics of inflammatory myopathies. *Curr Opin Neurol* 29:662–673. <https://doi.org/10.1097/WCO.0000000000000376>
- Benveniste O, Stenzel W, Hilton-Jones D, Sandri M, Boyer O, van Engelen BGM (2015) Amyloid deposits and inflammatory infiltrates in sporadic inclusion body myositis: the inflammatory egg comes before the degenerative chicken. *Acta Neuropathol (Berl)* 129:611–624. <https://doi.org/10.1007/s00401-015-1384-5>
- Boasso A, Shearer GM (2008) Chronic innate immune activation as a cause of HIV-1 immunopathogenesis. *Clin Immunol Orlando Fla* 126:235–242. <https://doi.org/10.1016/j.clim.2007.08.015>
- Brady S, Squier W, Sewry C, Hanna M, Hilton-Jones D, Holton JL (2014) A retrospective cohort study identifying the principal pathological features useful in the diagnosis of inclusion body myositis. *BMJ Open* 4:e004552. <https://doi.org/10.1136/bmjopen-2013-004552>
- Brito-Zerón P, Baldini C, Bootsma H, Bowman SJ, Jonsson R, Mariette X, Sivils K, Theander E, Tzioufas A, Ramos-Casals M (2016) Sjögren syndrome. *Nat Rev Dis Primer* 2:1–20. <https://doi.org/10.1038/nrdp.2016.47>
- Britton KA, Ling JP, Braunstein KE, Montagne JM, Kastenschmidt JM, Wilson A, Ikenaga C, Tsao W, Pinal-Fernandez I, Russell KA, Reed N, Mozaffar T, Wagner KR, Ostrow LW, Corse AM, Mammen AL, Villalta SA, Larman HB, Wong PC, Lloyd TE (2022) Loss of TDP-43 function and rimmed vacuoles persist after T cell depletion in a xenograft model of sporadic inclusion body myositis. *Sci Transl Med* 14:eabi196. <https://doi.org/10.1126/scitranslmed.abi196>
- Burr TVR, Kazan-Tannus JF (2021) Myositis and myopathy of sarcoidosis: a case report. *Radiol Case Rep* 16:433–437. <https://doi.org/10.1016/j.radcr.2020.12.014>
- Carpenter S, Karpati G, Heller I, Eisen A (1978) Inclusion body myositis: a distinct variety of idiopathic inflammatory myopathy. *Neurology* 28:8–8. <https://doi.org/10.1212/WNL.28.1.8>
- Chen G, Kroemer G, Kepp O (2020) Mitophagy: an emerging role in aging and age-associated diseases. *Front Cell Dev Biol* 8:200. <https://doi.org/10.3389/fcell.2020.00200>
- Colafrancesco S, Priori R, Gattamelata A, Picarelli G, Minniti A, Brancati-sano F, D'Amati G, Giordano C, Cerbelli B, Maset M, Quartuccio L, Bartoloni E, Carubbi F, Cipriani P, Baldini C, Luciano N, De Vita S, Gerli R, Giacomelli R, Bombardieri S, Valesini G (2015) Myositis in primary Sjögren's syndrome: data from a multicentre cohort. *Clin Exp Rheumatol* 33:457–464
- Dalakas MC, Illa I, Pezeshkpour GH, Laukaitis JP, Cohen B, Griffin JL (1990) Mitochondrial myopathy caused by long-term zidovudine therapy. *N Engl J Med* 322:1098–1105. <https://doi.org/10.1056/NEJM199004193221602>
- Dalakas MC, Rakocevic G, Shatunov A, Goldfarb L, Raju R, Salajegheh M (2007) Inclusion body myositis with human immunodeficiency virus infection: four cases with clonal expansion of viral-specific T cells. *Ann Neurol* 61:466–475. <https://doi.org/10.1002/ana.21103>
- Danon MJ, Perurena OH, Ronan S, Manaligod JR (1986) Inclusion body myositis associated with systemic sarcoidosis. *Can J Neurol Sci J Can Sci Neurol* 13:334–336. <https://doi.org/10.1017/s0317167100036684>
- Dieudonné Y, Allenbach Y, Benveniste O, Leonard-Louis S, Hervier B, Mariampillai K, Nespola B, Lannes B, Echaniz-Laguna A, Wendling D, Von Freyckell C, Poursac N, Mortier E, Lavigne C, Hirschberger O, Magnant J, Gottenberg J-E, Geny B, Sibilia J, Meyer A (2020) Granulomatosis-associated myositis: high prevalence of sporadic inclusion body myositis. *Neurology* 94:e910–e920. <https://doi.org/10.1212/WNL.0000000000000863>
- Dobloug GC, Antal EA, Sveberg L, Garen T, Bitter H, Stjärne J, Grølle L, Gran JT, Molberg Ø (2015) High prevalence of inclusion body myositis in Norway; a population-based clinical epidemiology study. *Eur J Neurol* 22:672–e41. <https://doi.org/10.1111/ene.12627>
- Franco G, Palazzolo R, Liardo E, Tripodo C, Mancuso S (2010) T cell large granular lymphocytic leukemia in association with Sjögren's syndrome. *Acta Haematol* 124:5–8. <https://doi.org/10.1159/000314900>
- Friedman J, Schattner A, Shvidel L, Berrebi A (2006) Characterization of T-cell large granular lymphocyte leukemia associated with Sjögren's syndrome—an important but under-recognized association. *Semin Arthritis Rheum* 35:306–311. <https://doi.org/10.1016/j.semarthrit.2005.07.001>

22. Gardner K, Hall PA, Chinnery PF, Payne BAI (2014) HIV treatment and associated mitochondrial pathology: review of 25 years of in vitro, animal, and human studies. *Toxicol Pathol* 42:811–822. <https://doi.org/10.1177/0192623313503519>
23. Goyal NA, Coulis G, Duarte J, Farahat PK, Mannaa AH, Cauchii J, Irani T, Araujo N, Wang L, Wencel M, Li V, Zhang L, Greenberg SA, Mozaffar T, Villalta SA (2022) Immunophenotyping of inclusion body myositis blood T and NK cells. *Neurology*. <https://doi.org/10.1212/WNL.000000000000200013>
24. Grady BPX, Nanlohy NM, van Baarle D (2016) HCV mono-infection and HIV/HCV coinfection enhance T-cell immune senescence in injecting drug users early during infection. *Immun Ageing A* 13:10. <https://doi.org/10.1186/s12979-016-0065-0>
25. Greenberg SA (2019) Inclusion body myositis: clinical features and pathogenesis. *Nat Rev Rheumatol* 15:257–272. <https://doi.org/10.1038/s41584-019-0186-x>
26. Greenberg SA, Pinkus JL, Amato AA, Kristensen T, Dorfman DM (2016) Association of inclusion body myositis with T cell large granular lymphocytic leukaemia. *Brain J Neurol* 139:1348–1360. <https://doi.org/10.1093/brain/aww024>
27. Greenberg SA, Pinkus JL, Kong SW, Baecher-Allan C, Amato AA, Dorfman DM (2019) Highly differentiated cytotoxic T cells in inclusion body myositis. *Brain* 142:2590–2604. <https://doi.org/10.1093/brain/awz207>
28. Gurnari C, Yeany GA, Kalinowski M, Cotta CV, Maciejewski JP (2022) T-cell large granular lymphocytic leukemia associated with inclusion body myositis. *Int J Lab Hematol* 44:27–28. <https://doi.org/10.1111/ijlh.13719>
29. Güttches A-K, Brady S, Krause K, Maerkens A, Uszkoreit J, Eisenacher M, Schreiner A, Galozzi S, Mertens-Rill J, Tegenthoff M, Holton JL, Harms MB, Lloyd TE, Vorgerd M, Weihe CC, Marcillu K, Kley RA (2017) Proteomics of rimmed vacuoles define new risk allele in inclusion body myositis. *Ann Neurol* 81:227–239. <https://doi.org/10.1002/ana.24847>
30. Harada M, Sata M, Yoshida H, Noguchi S, Yamakawa Y, Mimura Y, Ohishi M, Ayabe M, Tanikawa K (1995) Inflammatory myopathy associated with hepatitis C virus infection: a report of four cases. *Int Hepatol Commun* 4:195–200. [https://doi.org/10.1016/0928-4346\(95\)00245-6](https://doi.org/10.1016/0928-4346(95)00245-6)
31. Hedberg-Oldfors C, Lindgren U, Basu S, Visuttijai K, Lindberg C, Falkenberg M, Larsson Lekholm E, Oldfors A (2021) Mitochondrial DNA variants in inclusion body myositis characterized by deep sequencing. *Brain Pathol* 31:e12931. <https://doi.org/10.1111/bpa.12931>
32. Herbert MK, Stammen-Vogelzang J, Verbeek MM, Rietveld A, Lundberg IE, Chinoy H, Lamb JA, Cooper RG, Roberts M, Badrising UA, Bleecker JLD, Machado PM, Hanna MG, Plestilova L, Vencovsky J, van Engelen BG, Puijig GJM (2016) Disease specificity of autoantibodies to cytosolic 5'-nucleotidase 1A in sporadic inclusion body myositis versus known autoimmune diseases. *Ann Rheum Dis* 75:696–701. <https://doi.org/10.1136/annrheumdis-2014-206691>
33. Hiniker A, Daniels BH, Margeta M (2016) T-Cell-mediated inflammatory myopathies in HIV-positive individuals: a histologic study of 19 cases. *J Neuropathol Exp Neurol* 75:239–245. <https://doi.org/10.1093/jnen/nlv023>
34. Hong X, Meng S, Tang D et al (2021) Single-cell RNA sequencing reveals the expansion of cytotoxic CD4+ T lymphocytes and a landscape of immune cells in primary Sjögren's syndrome. *Front Immunol* 11:594658. <https://doi.org/10.3389/fimmu.2020.594658>
35. Ibegbu CC, Xu Y-X, Harris W, Maggio D, Miller JD (1950) Kourti AP (2005) Expression of killer cell lectin-like receptor G1 on antigen-specific human CD8+ T lymphocytes during active, latent, and resolved infection and its relation with CD57. *J Immunol Baltim Md* 174:6088–6094. <https://doi.org/10.4049/jimmunol.174.10.6088>
36. Joachims ML, Leehan KM, Lawrence C, Pelikan RC, Moore JS, Pan Z, Rasmussen A, Radfar L, Lewis DM, Grundahl KM, Kelly JA, Wiley GB, Shugay M, Chudakov DM, Lessard CJ, Stone DU, Scofield RH, Montgomery CG, Sivits KL, Thompson LF, Farris AD (2016) Single-cell analysis of glandular T cell receptors in Sjögren's syndrome. *JCI Insight* 1:e85609. <https://doi.org/10.1172/jci.insight.85609>
37. Kanellopoulos P, Baltoyiannis C, Tzioufas AG (2002) Primary Sjögren's syndrome associated with inclusion body myositis. *Rheumatology* 41:440–444. <https://doi.org/10.1093/rheumatology/41.4.440>
38. Kleefeld F, Heller S, Ingiliz P, Jessen H, Petersen A, Kopp U, Kraft A, Hahn K (2018) Interferon-free therapy in hepatitis C virus (HCV) mono-infected and HCV/HIV coinfected patients: effect on cognitive function, fatigue, and mental health. *J Neurovirol* 24:557–569. <https://doi.org/10.1007/s13365-018-0647-z>
39. Klingstedt T, Blechschmidt C, Nogalska A, Prokop S, Häggqvist B, Danielsson O, Engel WK, Askana V, Heppner FL, Nilsson KPR (2013) Luminescent conjugated oligothiophenes for sensitive fluorescent assignment of protein inclusion bodies. *ChemBioChem* 14:607–616. <https://doi.org/10.1002/cbic.201200731>
40. Knauss S, Preusse C, Allenbach Y, Leonard-Louis S, Touat M, Fischer N, Radbruch H, Mothes R, Matyash V, Böhmerle W, Endres M, Goebel H-H, Benveniste O, Stenzel W (2019) PD1 pathway in immune-mediated myopathies: pathogenesis of dysfunctional T cells revisited. *Neurol - Neuroimmunol Neuroinflamm*. <https://doi.org/10.1212/NXI.0000000000000558>
41. Koch S, Larbi A, Derhovanessian E, Özcelik D, Naumova E, Pawelec G (2008) Multiparameter flow cytometric analysis of CD4 and CD8 T cell subsets in young and old people. *Immun Ageing* 5:6. <https://doi.org/10.1186/1742-4933-5-6>
42. Landon-Cardinal O, Gallay L, Dubourg O, Maisonneuve T, Léonard-Louis S, Beniken D, Simon A, Behin A, Stojkovic T, Duyckaerts C, Breton G, Rigolet A, Fain O, Meyohas M-C, Lepout C, Valantin M-A, Vittecoq D, Bergmann J-F, Hanslik T, Chauveheid M-P, Amoura Z, de Broucker T, Eymard B, Beaud-equin N, Benveniste O, Allenbach Y (2019) Expanding the spectrum of HIV-associated myopathy. *J Neurol Neurosurg Psychiatry* 90:1296–1298. <https://doi.org/10.1136/jnnp-2018-319419>
43. Lane RJ, McLean KA, Moss J, Woodrow DF (1993) Myopathy in HIV infection: the role of zidovudine and the significance of tubuloreticular inclusions. *Neuropathol Appl Neurobiol* 19:406–413. <https://doi.org/10.1111/j.1365-2990.1993.tb00462.x>
44. Larue S, Maisonneuve T, Benveniste O, Chapelon-Abrie C, Lidove O, Papo T, Eymard B, Dubourg O (2011) Distal muscle involvement in granulomatous myositis can mimic inclusion body myositis. *J Neurol Neurosurg Psychiatry* 82:674–677. <https://doi.org/10.1136/jnnp.2009.190751>
45. Leclair V, Notarnicola A, Vencovsky J, Lundberg IE (2021) Polymyositis: Does it really exist as a distinct clinical subset? *Curr Opin Rheumatol* 33:537–543. <https://doi.org/10.1097/BOR.0000000000000837>
46. Lindgren U, Roos S, Hedberg Oldfors C, Moslemi A-R, Lindberg C, Oldfors A (2015) Mitochondrial pathology in inclusion body myositis. *Neuromuscul Disord* 25:281–288. <https://doi.org/10.1016/j.nmd.2014.12.010>
47. Lloyd TE, Pinal-Fernandez I, Michelle EH, Christopher-Stine L, Pak K, Sacktor N, Mammen AL (2017) Overlapping features of polymyositis and inclusion body myositis in HIV-infected patients. *Neurology* 88:1454–1460. <https://doi.org/10.1212/WNL.0000000000003821>
48. Loarce-Martos J, Lilleker JB, Parker M, McHugh N, Chinoy H (2021) Polymyositis: is there anything left? A retrospective diagnostic review from a tertiary myositis centre. *Rheumatology* 60:3398–3403. <https://doi.org/10.1093/rheumatology/keaa801>
49. Lopez Angel CJ, Pham EA, Du H, Vallania F, Fram BJ, Perez K, Nguyen T, Rosenberg-Hasson Y, Ahmed A, Dekker CL, Grant PM, Khatri P, Maecker HT, Glenn JS, Davis MM, Furman D (2021) Signatures of immune dysfunction in HIV and HCV infection share features with chronic inflammation in aging and persist after viral reduction or elimination. *Proc Natl Acad Sci U S A* 118:e2022928118. <https://doi.org/10.1073/pnas.2022928118>
50. Lundberg IE, Tjälmlund A, Bottai M, Werth VP, Pilkington C, de Visser M, Alfrédsson L, Amato AA, Barohn RJ, Liang MH, Singh JA, Aggarwal R, Arnardottir S, Chinoy H, Cooper RG, Dankó K, Dimachkie MM, Feldman BM, La Torre IG-D, Gordon P, Hayashi T, Katz JD, Kohsaka H, Lachenbruch PA, Lang BA, Li Y, Oddis CV, Olesinska M, Reed AM, Rutkowska-Sak L, Sanner H, Selva-O'Callaghan A, Song YW, Vencovsky J, Ytterberg SR, Miller FW, Rider LG (2017) EULAR/ACR classification criteria for adult and juvenile idiopathic inflammatory myopathies and their major subgroups. *Ann Rheum Dis* 76:1955–1964. <https://doi.org/10.1136/annrheumdis-2017-211468>
51. Lundberg IE, de Visser M, Werth VP (2018) Classification of myositis. *Nat Rev Rheumatol* 14:269–278. <https://doi.org/10.1038/nrrheum.2018.41>
52. Lünemann JD, Schmidt JC, Dalakas MC, Münz C (2007) Macroautophagy as a pathomechanism in sporadic inclusion body myositis. *Autophagy* 3:384–386. <https://doi.org/10.4161/auto.4245>
53. Mammen AL (2022) Inclusion body myositis: An autoimmune or myodegenerative disease? *Neurology*. <https://doi.org/10.1212/WNL.000000000000200188>
54. Matsuura E, Umehara F, Nose H, Higuchi I, Matsuoka E, Izumi K, Kubota R, Saito M, Izumo S, Arimura K, Osame M (2008) Inclusion body myositis



- associated with human T-lymphotropic virus-type I infection: eleven patients from an endemic area in Japan. *J Neuropathol Exp Neurol* 67:41–49. <https://doi.org/10.1097/nen.0b013e31815f38b7>
55. Naddaf E, Shelly S, Mandrekar J, Chamberlain AM, Hoffman EM, Ernste FC, Liewluck T (2021) Survival and associated comorbidities in inclusion body myositis. *Rheumatology*. <https://doi.org/10.1093/rheumatology/keab716>
  56. Naggie S (2017) Hepatitis C virus, inflammation, and cellular aging: turning back time. *Top Antivir Med* 25:3–6
  57. Needham M, James I, Corbett A, Day T, Christiansen F, Phillips B, Mastaglia FL (2008) Sporadic inclusion body myositis: phenotypic variability and influence of HLA-DR3 in a cohort of 57 Australian cases. *J Neurol Neurosurg Psychiatry* 79:1056–1060. <https://doi.org/10.1136/jnnp.2007.138891>
  58. Nelke C, Dziewas R, Minnerup J, Meuth SG, Ruck T (2019) Skeletal muscle as potential central link between sarcopenia and immune senescence. *EBioMedicine* 49:381–388. <https://doi.org/10.1016/j.ebiom.2019.10.034>
  59. Nogalska A, D'Agostino C, Cacciottolo M, Engel KW, Askanas V (2014) Abnormalities of mitophagy in sporadic inclusion-body myositis (s-IBM) muscle fibers. *Neurology* 82(10 Supplement):P3.288
  60. Papadimas GK, Kokkinis C, Xirou S, Chrysanthou M, Kararizou E, Papadopoulos C (2019) Polymyositis with mitochondrial pathology or atypical form of sporadic inclusion body myositis: case series and review of the literature. *Rheumatol Int* 39:1459–1466. <https://doi.org/10.1007/s00296-019-04314-8>
  61. Prieto-González S, Grau JM (2014) Diagnosis and classification of granulomatous myositis. *Autoimmun Rev* 13:372–374. <https://doi.org/10.1016/j.autrev.2014.01.017>
  62. Rietveld A, van den Hoogen LL, Bizzaro N, Blokland SLM, Dähnrich C, Gottenberg JE, Hoenen G, Johannsen N, Mandl T, Meyer A, Nielsen CT, Olsson P, van Roon J, Schlumberger W, van Engelen BGM, Saris CGJ, Pruijn GJM (2018) Autoantibodies to cytosolic 5'-nucleotidase 1A in primary Sjögren's syndrome and systemic lupus erythematosus. *Front Immunol* 9:1200. <https://doi.org/10.3389/fimmu.2018.01200>
  63. Rojana-udomsart A, Needham M, Luo YB, Fabian V, Walters S, Zilko PJ, Mastaglia FL (2011) The association of sporadic inclusion body myositis and Sjögren's syndrome in carriers of HLA-DR3 and the 8.1 MHC ancestral haplotype. *Clin Neurol Neurosurg* 113:559–563. <https://doi.org/10.1016/j.clineuro.2011.03.016>
  64. Roos A, Preusse C, Hathazi D, Goebel HH, Stenzel W (2019) Proteomic profiling unravels a key role of specific macrophage subtypes in sporadic inclusion body myositis. *Front Immunol* 10:1040. <https://doi.org/10.3389/fimmu.2019.01040>
  65. Sakai K, Ikeda Y, Ishida C, Matsumoto Y, Ono K, Iwasa K, Yamada M (2015) Inclusion body myositis with granuloma formation in muscle tissue. *Neuromuscul Disord* 25:706–712. <https://doi.org/10.1016/j.nmd.2015.06.460>
  66. Scagnolari C, Monteleone K, Cacciotti G, Antonelli G (2017) Role of interferons in chronic hepatitis C infection. *Curr Drug Targets* 18:844–850. <https://doi.org/10.2174/1389450117666160201112632>
  67. Strioga M, Pasukoniene V, Characiejus D (2011) CD8+ CD28- and CD8+ CD57+ T cells and their role in health and disease. *Immunology* 134:17–32. <https://doi.org/10.1111/j.1365-2567.2011.03470.x>
  68. Tata A, Brossay L (2018) Role of the KLRG1 pathway in the immune response. *J Immunol* 200:49.9–49.9
  69. Tawara N, Yamashita S, Zhang X, Korogi M, Zhang Z, Doki T, Matsuo Y, Nakane S, Maeda Y, Sugie K, Suzuki N, Aoki M, Ando Y (2017) Pathomechanisms of anti-cytosolic 5'-nucleotidase 1A autoantibodies in sporadic inclusion body myositis. *Ann Neurol* 81:512–525. <https://doi.org/10.1002/ana.24919>
  70. Temiz P, Wehl CC, Pestronk A (2009) Inflammatory myopathies with mitochondrial pathology and protein aggregates. *J Neurol Sci* 278:25–29. <https://doi.org/10.1016/j.jns.2008.11.010>
  71. Tsuruta Y, Yamada T, Yoshimura T, Satake M, Ogata K, Yamamoto T, Furuya H, Kira J (2001) Inclusion body myositis associated with hepatitis C virus infection. *Fukuoka Igaku Zasshi Hukuoka Acta Medica* 92:370–376
  72. Uruha A, Noguchi S, Hayashi YK, Tsuburaya RS, Yonekawa T, Nonaka I, Nishino I (2016) Hepatitis C virus infection in inclusion body myositis: a case-control study. *Neurology* 86:211–217. <https://doi.org/10.1212/WNL.0000000000002291>
  73. Vattermi G, Tonin P, Marini M, Guadagnin ML, Dal Pra B, Simonati A, Filosto M, Tomelleri G (2008) Sarcoidosis and inclusion body myositis. *Rheumatology* 47:1433–1435. <https://doi.org/10.1093/rheumatology/ken252>
  74. Wang X, Bootsma H, Terpstra J, Vissink A, van der Vegt B, Spijkervet FKL, Kroese FGM, Pringle S (2020) Progenitor cell niche senescence reflects pathology of the parotid salivary gland in primary Sjögren's syndrome. *Rheumatology* 59:3003–3013. <https://doi.org/10.1093/rheumatology/keaa012>
  75. Wertheimer AM, Bennett MS, Park B, Uhrlaub JL, Martinez C, Pulko V, Currier NL, Nikolich-Zugich D, Kaye J, Nikolich-Zugich J (2014) Aging and cytomegalovirus infection differentially and jointly affect distinct circulating T Cell subsets in humans. *J Immunol* 192:2143–2155. <https://doi.org/10.4049/jimmunol.1301721>
  76. Wherry EJ, Ha S-J, Kaech SM, Haining WN, Sarkar S, Kalia V, Subramaniam S, Blattman JN, Barber DL, Ahmed R (2007) Molecular signature of CD8+ T cell exhaustion during chronic viral infection. *Immunity* 27:670–684. <https://doi.org/10.1016/j.immuni.2007.09.006>
  77. Winkler M, von Landenberg C, Kappes-Horn K, Neudecker S, Kornblum C, Blattmann J (2021) Diagnosis and clinical development of sporadic inclusion body myositis and polymyositis with mitochondrial pathology: a single-center retrospective analysis. *J Neuropathol Exp Neurol* 80:1060–1067. <https://doi.org/10.1093/jnen/nlab101>
  78. Yousefzadeh MJ, Flores RR, Zhu Y, Schmiechen ZC, Brooks RW, Trussoni CE, Cui Y, Angelini L, Lee K-A, McGowan SJ, Burrack AL, Wang D, Dong Q, Lu A, Sano T, O'Kelly RD, McGuckian CA, Kato JI, Bank MP, Wade EA, Pillai SPS, Klug J, Ladiges WC, Burd CE, Lewis SE, LaRusso NF, Vo NV, Wang Y, Kelley EE, Huard J, Stromnes IM, Robbins PD, Niedernhofer LJ (2021) An aged immune system drives senescence and ageing of solid organs. *Nature* 594:100–105. <https://doi.org/10.1038/s41586-021-03547-7>
  79. Single Cell Analysis of TCRs from CD8+ T Cells in Sjogren's Syndrome. In: ACR Meet. Abstr. <https://acrabstracts.org/abstract/single-cell-analysis-of-tcrs-from-cd8-t-cells-in-sjogrens-syndrome/>. Accessed 27 Mar 2022
  80. Major features of immunesenescence, including reduced thymic output, are ameliorated by high levels of physical activity in adulthood - Duggal - 2018 - Aging Cell - Wiley Online Library. <https://onlinelibrary.wiley.com/doi/full/https://doi.org/10.1111/ace.12750>. Accessed 27 Mar 2022

## Publisher's Note

Springer Nature remains neutral with regard to jurisdictional claims in published maps and institutional affiliations.

**Ready to submit your research? Choose BMC and benefit from:**

- fast, convenient online submission
- thorough peer review by experienced researchers in your field
- rapid publication on acceptance
- support for research data, including large and complex data types
- gold Open Access which fosters wider collaboration and increased citations
- maximum visibility for your research: over 100M website views per year

**At BMC, research is always in progress.**

Learn more [biomedcentral.com/submissions](https://biomedcentral.com/submissions)

