

# Cavitary Pulmonary Infarction in a Case of Pulmonary Embolism After Successful Vascular Recanalization

Kiran Shivaraj<sup>1</sup>, Erum Zahid<sup>2</sup>

1. Internal Medicine, Brookdale University Hospital and Medical Center, Brooklyn, USA 2. Pulmonary and Sleep Medicine, Brookdale University Hospital and Medical Center, Brooklyn, USA

✉ **Corresponding author:** Kiran Shivaraj, kshivara@bhmcny.org

Disclosures can be found in Additional Information at the end of the article

---

## Abstract

Cavity formation after pulmonary embolism can be a result of infarction; however, the data available on the incidence rate were obtained from the cases of patients treated with anticoagulation without recanalization. It is yet unknown if interventions like catheter-directed alteplase or thrombectomy reduce the risk of cavity formation. We present an interesting case of a patient who developed pulmonary cavity and possible secondary infection after successful vascular recanalization with catheter-directed alteplase and thrombectomy.

---

**Categories:** Pulmonology, Cardiology, Internal Medicine

**Keywords:** pulmonary embolism, thrombectomy, thrombolysis, pulmonary cavity

## Introduction

Pulmonary embolism is one of the known etiologies of pulmonary cavity formation [1]. There are several case reports of a pulmonary cavity developing after a pulmonary embolism, but in all those cases, no intervention was done, and these cases were only treated with anticoagulation. There are no data available on the incidence of pulmonary cavity formation after catheter-directed thrombolysis or thrombectomy. This is a rare case of a patient who presented with cavitary pulmonary infarction in a case of pulmonary embolism, despite undergoing successful vascular recanalization. The premature stoppage of direct-acting oral anticoagulation (DOAC) might have added to the risk of rethrombosis, leading to pulmonary infarction and subsequent cavity formation.

## Case Presentation

A 61-year-old man with no premorbid illness presented to the emergency department with concerns of chest pain and shortness of breath. Upon review of an electrocardiogram (ECG) showing an S1Q3T3 pattern and elevated d-dimer levels, a computerized tomography (CT) angiogram of the chest was performed that showed a moderately sized pulmonary embolism in the pulmonary artery with the right greater than left (Figure 1). Anticoagulation therapy was initiated for the patient, but due to the high Pulmonary Embolism Severity Index score and evidence of right ventricular dilatation with a pulmonary artery systolic pressure (PASP) of 50 to 55 mmHg, the patient was taken to the catheterization laboratory [2]. A catheter-directed infusion of alteplase was performed [3]. After completion of the infusion, anticoagulation therapy with enoxaparin was continued, and there were no complications. Four days later, a repeat ECG was performed, and a persistent right ventricular strain with right ventricular dilation and an increase in PASP to 70 to 75 mmHg were shown. Based on this, a percutaneous

Received 10/03/2019

Review began 10/17/2019

Review ended 10/21/2019

Published 10/24/2019

© Copyright 2019

Shivaraj et al. This is an open access article distributed under the terms of the Creative Commons Attribution License CC-BY 3.0., which permits unrestricted use, distribution, and reproduction in any medium, provided the original author and source are credited.

### How to cite this article

Shivaraj K, Zahid E (October 24, 2019) Cavitary Pulmonary Infarction in a Case of Pulmonary Embolism After Successful Vascular Recanalization . Cureus 11(10): e5983. DOI 10.7759/cureus.5983

thrombectomy of the right pulmonary artery was performed. This has led to successful recanalization of the pulmonary artery and resulted in a significant reduction in pulmonary arterial pressure. The patient was discharged and given DOACs.

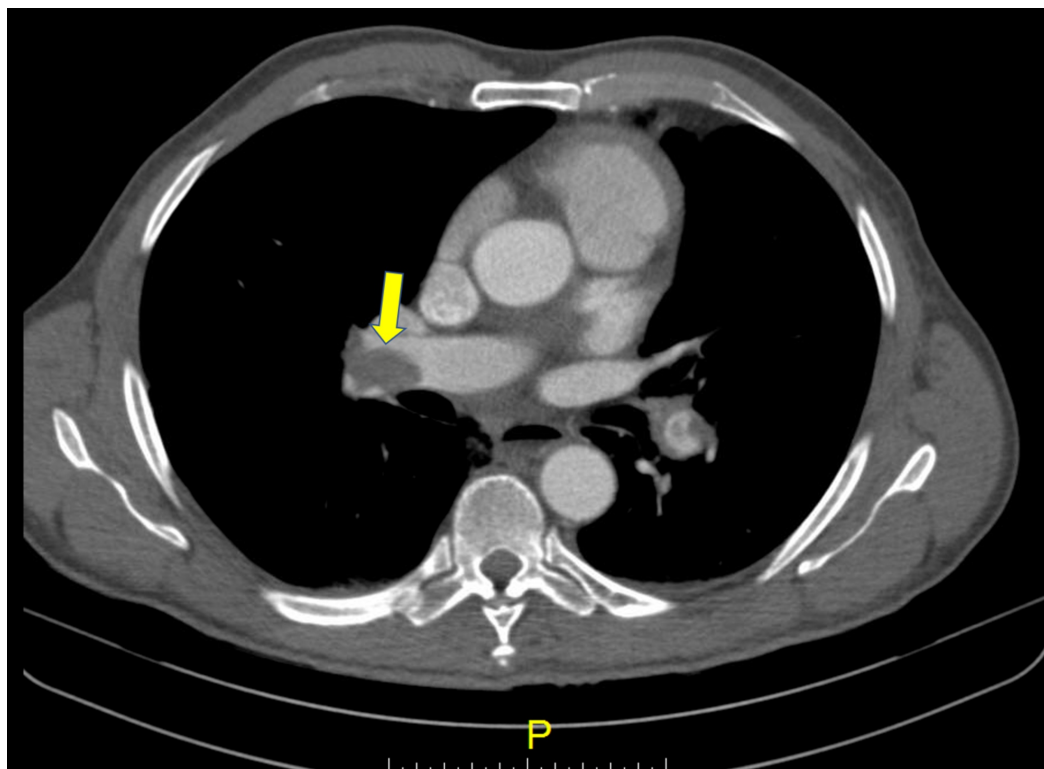

**FIGURE 1: CT angiogram of the chest showing thrombus in the right pulmonary artery (yellow arrow)**

He returned after five weeks with concerns of severe right-sided pleuritic chest pain. On further questioning, he revealed that he had stopped taking the DOAC for one week as his insurance did not cover the medication. A chest x-ray was performed and revealed evidence of an apparent cavity in the posterior right base of the lung measuring 3 cm x 4 cm x 3.6 cm with a thick irregular wall (Figure 2). This finding was not present in the chest x-ray done a few days earlier. A CT angiogram of the chest was repeated that showed resolving bilateral pulmonary emboli and an interval development of a 4.2 cm x 6 cm x 5 cm cavitary mass in the right lower lobe (Figure 3). The patient had no history of fever, recent travel, or loss of weight. To rule out tuberculosis, gamma interferon testing was done; the results were negative, and blood cultures were repeatedly negative for *Mycobacterium tuberculosis*. He was treated with ceftriaxone and metronidazole as a lung abscess could not be ruled out. A subsequent chest x-ray showed an air-fluid level in the cavity, but as the patient was clinically improved, he was discharged with DOAC and educated regarding compliance.

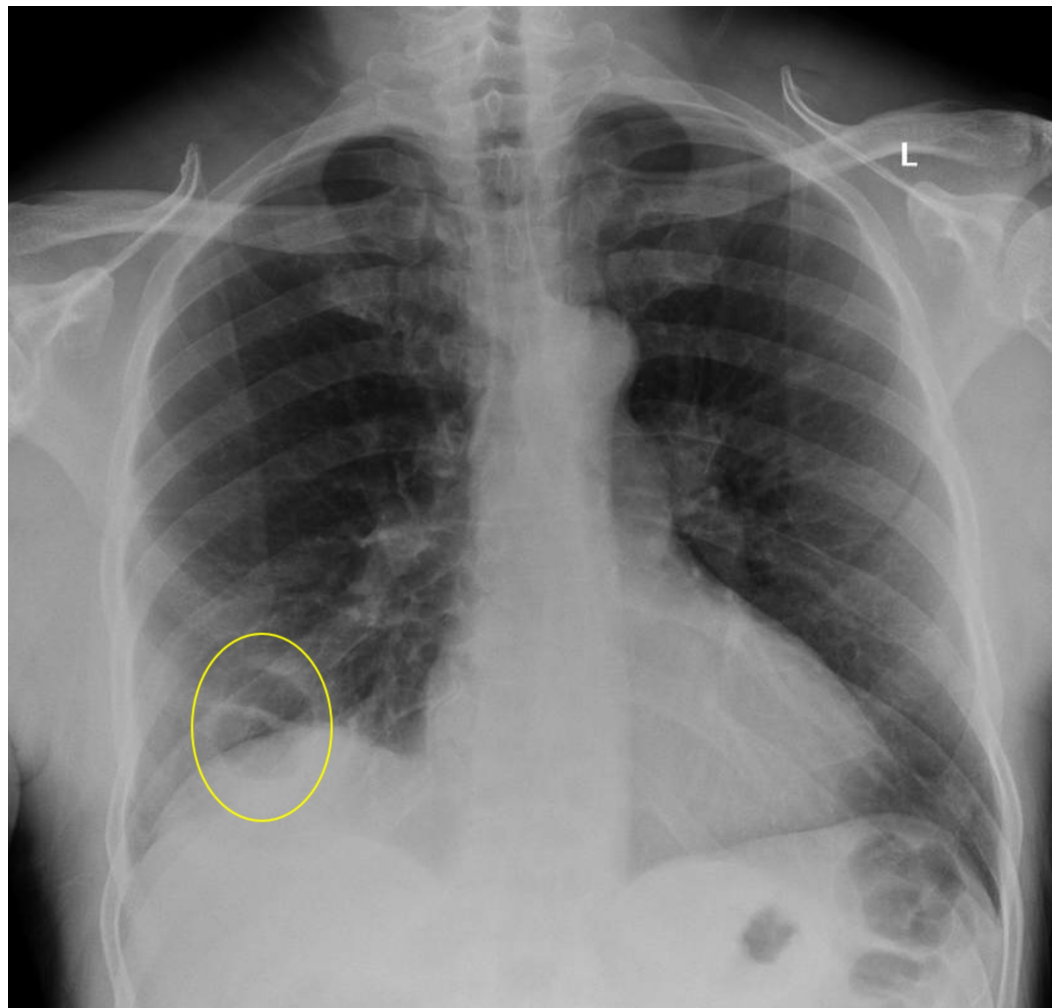

**FIGURE 2: Cavitary lesion visible in the right lower lobe (yellow circle)**



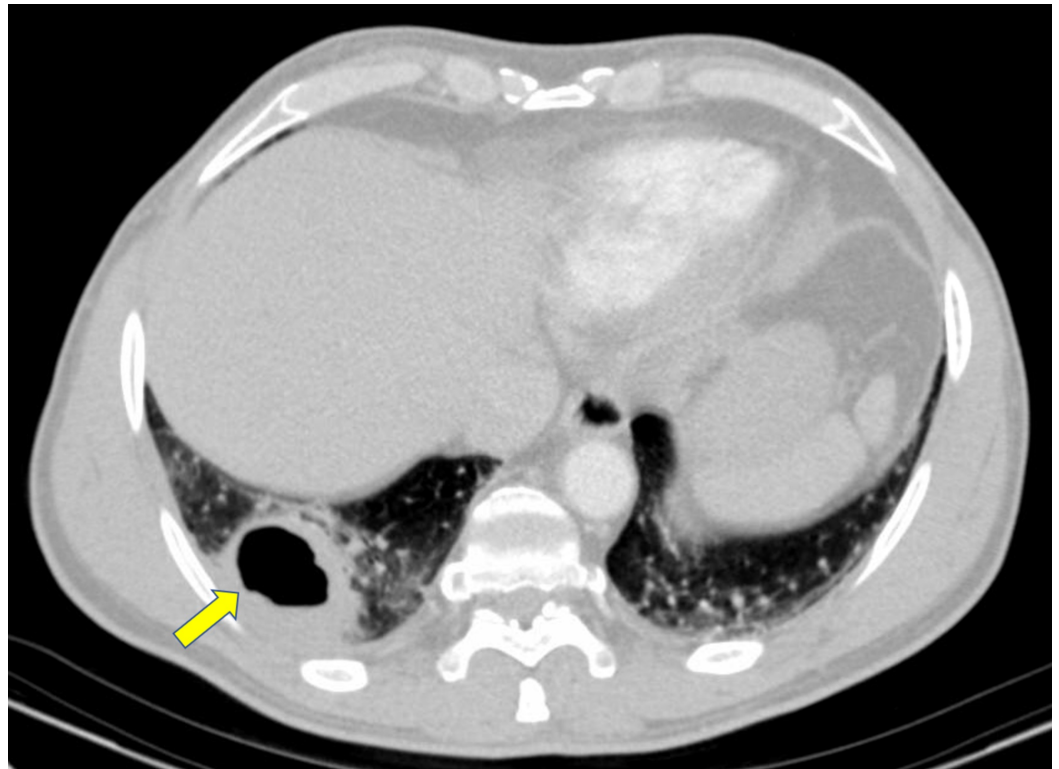

**FIGURE 3: Cavitory mass in the right lower lobe (yellow arrow)**

One month after discharge from the hospital, he presented to the emergency room with pain in the right lower chest but said the pain had significantly reduced in intensity. He claimed to be compliant with the DOAC, and a repeat CT angiogram was performed. The CT showed possible persistent stenosis or partial thrombosis of the right pulmonary artery branch vessel within the right mid-lung; a persistent 2-cm air space opacity within the posterior right lower lobe with a small cavitory component was significantly reduced from what had been seen in the previous CT (Figure 4).



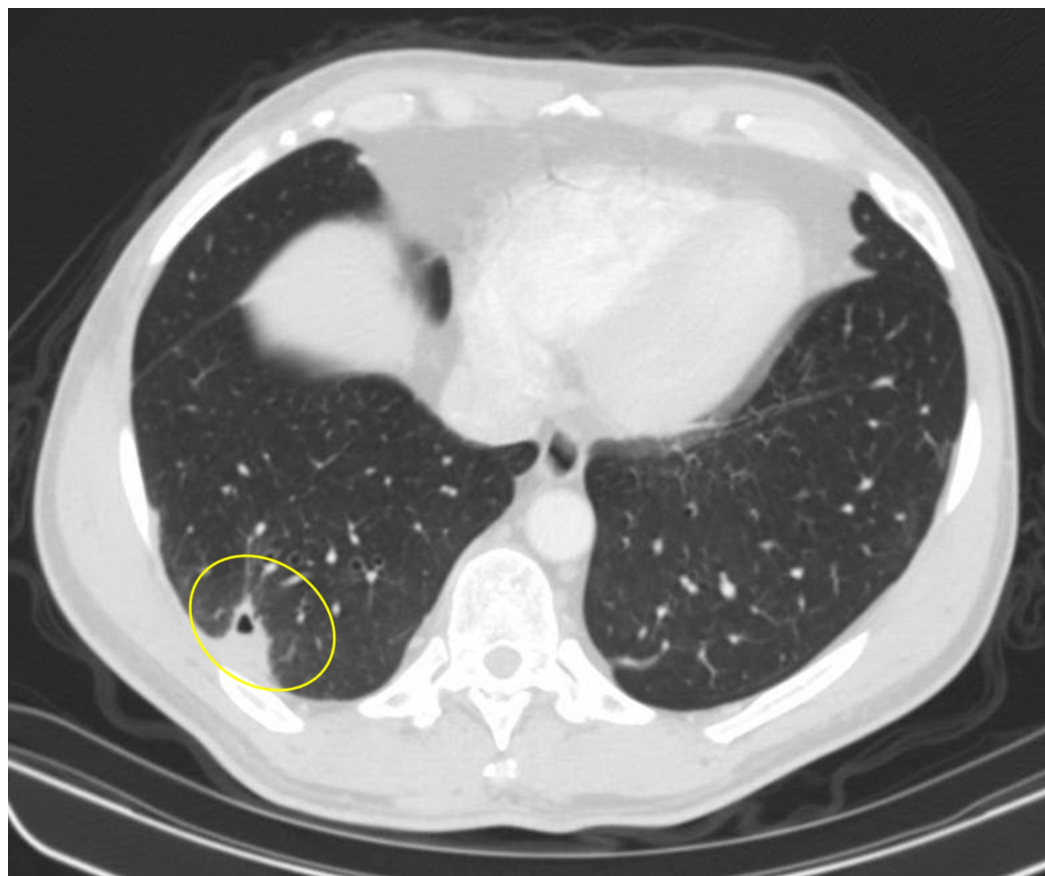

**FIGURE 4: Opacity in the right lower lobe with significantly reduced cavity size (yellow circle)**

## Discussion

This article presents a patient who presented with a pulmonary cavity after developing a pulmonary embolism. Pulmonary infarction is a known complication after a pulmonary embolism with the incidence being about 10% [4]. The low incidence of pulmonary infarction has been largely attributed to the dual blood supply of the lungs. Approximately 4% to 7% of the cases of pulmonary infarction subsequently lead to cavity formation [5]. There have been several case reports on cavitary pulmonary infarction after pulmonary embolism, but there are two important features unique to this case. First, this patient had undergone catheter-directed tissue plasminogen activator infusion and a thrombectomy with successful recanalization. Second, this patient prematurely stopped the DOAC. This might have contributed to the increased thrombogenicity leading to rethrombosis [6,7].

The average time for the formation of a cavity after a pulmonary embolism in an infected embolism is 18 days (range, 6 to 40 days) while that in a bland infarct is 28 days (range, 7 to 120 days) [3], making it more likely to be aseptic infarction. Note that the resolution of symptoms with antibiotics brings up the possibility of the cavity being infected. Even so, an infection is more likely to be the consequence rather than the etiology of cavity formation.

There has been no study that has determined the incidence of a pulmonary cavity after successful recanalization for pulmonary embolism. An important question arose through this case: Does recanalization increase the risk of thrombogenicity in the pulmonary vessel? This occurrence was compounded by the sudden withdrawal of DOAC that might have led to

thrombosis, pulmonary infarction, and cavity formation. How long the continued risk of thrombosis is and how long should the anticoagulation be continued after thrombectomy are the questions that need to be answered. Patients with idiopathic (unprovoked) thromboembolism have a substantially higher rate of recurrence, corresponding to an annualized event rate of 7.9% per patient-year [8], and hence will benefit from anticoagulation. However, whether anticoagulation also prevents pulmonary infarction has yet to be studied.

## Conclusions

Even though pulmonary cavity formation is known to occur with pulmonary embolism, the extent to which this complication is prevented by modern intervention like catheter-directed thrombolysis and thrombectomy has yet to be studied. Another topic that needs attention is the role of direct-acting anticoagulation in preventing infarction and cavity formation.

## Additional Information

### Disclosures

**Human subjects:** Consent was obtained by all participants in this study. **Conflicts of interest:** In compliance with the ICMJE uniform disclosure form, all authors declare the following:

**Payment/services info:** All authors have declared that no financial support was received from any organization for the submitted work. **Financial relationships:** All authors have declared that they have no financial relationships at present or within the previous three years with any organizations that might have an interest in the submitted work. **Other relationships:** All authors have declared that there are no other relationships or activities that could appear to have influenced the submitted work.

## References

1. Scharf J, Nahir AM, Munk J, Lichtig C: Aseptic cavitation in pulmonary infarction. *Chest*. 1971, 59:456-458. [10.1378/chest.59.4.456](https://doi.org/10.1378/chest.59.4.456)
2. Aujesky D, Obrosky DS, Stone RA, et al.: Derivation and validation of a prognostic model for pulmonary embolism. *Am J Respir Crit Care Med*. 2005, 172:1041-1046. [10.1164/rccm.200506-862OC](https://doi.org/10.1164/rccm.200506-862OC)
3. Piazza G, Hohlfelder B, Jaff MR, et al.: A prospective, single-arm, multicenter trial of ultrasound-facilitated, catheter-directed, low-dose fibrinolysis for acute massive and submassive pulmonary embolism. *JACC Cardiovasc Interv*. 2015, 8:1382-1392. [10.1016/j.jcin.2015.04.020](https://doi.org/10.1016/j.jcin.2015.04.020)
4. Rajagopala S, Devaraj U, D'Souza G: Infected cavitating pulmonary infarction. *Respir Care*. 2011, 56:707-709. [10.4187/respcare.00828](https://doi.org/10.4187/respcare.00828)
5. Libby LS, King TE, Laforce FM, Schwarz MI: Pulmonary cavitation following pulmonary infarction. *Medicine (Baltimore)*. 1985, 64:342-348. [10.1097/00005792-198509000-00006](https://doi.org/10.1097/00005792-198509000-00006)
6. Nagasayi S, Varman S, Ting YY, Ang W: Rivaroxaban withdrawal and rebound hypercoagulability leading to upper extremity deep vein thrombosis: a case report. *Age Ageing*. 2017, 46:870-871. [10.1093/ageing/afx073](https://doi.org/10.1093/ageing/afx073)
7. Bakhit A, Selim A, Fatima U, Dahhan A: Rebound thrombosis within 24 hours after interruption of therapy with rivaroxaban. *Int J Cardiol*. 2016, 212:235-236. [10.1016/j.ijcard.2016.03.148](https://doi.org/10.1016/j.ijcard.2016.03.148)
8. Iorio A, Kearon C, Filippucci E, et al.: Risk of recurrence after a first episode of symptomatic venous thromboembolism provoked by a transient risk factor. *Arch Intern Med*. 2010, 170:1710-1716. [10.1001/archinternmed.2010.367](https://doi.org/10.1001/archinternmed.2010.367)