

Case Report

Epithelioid Hemangioma of the Thoracic Spine: A Case Report and Review of the Literature

Eijiro Okada M.D.¹, Morio Matsumoto M.D.², Mitsuhiro Nishida¹, Takahito Iga¹, Midori Morishita¹, Masaki Tezuka¹, Kiyoshi Mukai ³, Eisuke Kobayashi⁴, Kota Watanabe²

¹Department of Orthopaedic Surgery, Saiseikai Central Hospital, Tokyo, Japan, ²Department of Orthopaedic surgery, Keio University, Tokyo, Japan., ³Department of Diagnostic Pathology, Saiseikai Central Hospital, Tokyo, Japan, ⁴Musculoskeletal Oncology, National Cancer Center Hospital, Tokyo, Japan

Context: Osseous epithelioid hemangioma is uncommon, and reports of epithelioid hemangiomas of the spine are especially rare.

Study Design: Case report.

Findings: A 43-year-old male was referred to our department with progressive gait disturbance. CT scans showed a lucent mass in the vertebral body at the T3 level. MRI of the thoracic spine showed a strongly enhanced mass compressing the spinal cord. The patient underwent laminectomy from T2 to T4, debulking of the tumor, and posterior fusion from T1 to T5. After the operation, the patient's neurological status improved significantly, and he was able walk without assistance. Histological examination determined that the tumor was an epithelioid hemangioma. The patient was treated with 40 Gy radiation for local control of the tumor. The patient could walk without difficulty 12 months after the surgery.

Conclusion: This is a rare example of an epithelioid hemangioma that developed in the thoracic spine and compressed the spinal cord, and was treated successfully.

Keywords: Epithelioid hemangioma, thoracic spine, spinal compression, spinal instrumentation, spinal tumor, benign tumor, surgical treatment, radiation

Introduction

Epithelioid hemangioma (EH), a rare mesenchymal tumor of vascular origin, is benign but locally aggressive.^{1,2} EH usually occurs as a reddish-brown mass forming in the skin of the head, neck, or extremities, and is mostly found in young and middle-aged adults. EH was first recognized as a distinct entity in 1983, and has been called angiolymphoid hyperplasia with eosinophilia, inflammatory angiomatous nodule, and histiocytoid hemangioma. The World Health Organization defines EH as a distinct tumor type³ that is sometimes difficult to distinguish from endothelioid hemangioendothelioma, a tumor of intermediate malignancy. When EH occurs in osseous tissues, it is found most frequently in the long tubular bones of the extremities,⁴ followed by the short tubular bones of the distal lower extremities and

flat bones.⁵ The reported prevalence of EH of the spine is 6–16% of osseous EH.^{4,6} Most EH presents without neurological symptoms, and primary EH of the spine with neurological deficits appears to be extremely rare.^{7,8} Here we present a very rare case of EH compressing the spinal cord.

Case presentation

A 43-year-old male was referred to our department with a 2-week history of back pain and progressive gait disturbance. The patient began to experience numbness starting below the epigastric fossa and radiating down both legs to the toes. He had no bladder or rectal disturbance. He had normal strength in his arms, but a weakness of MMT grade 4 in his legs. He had difficulty standing or walking without support, and could not ascend stairs without the assistance of a handrail. Hyperactive deep tendon reflexes and Babinski's sign were present on both sides.

A serial radiographic survey of the thoracic spine was unremarkable except for mild degenerative changes,

Correspondence to: Kota Watanabe, M.D., Ph.D., Dept. of Orthopaedic Surgery, Keio University, Shinanomachi 35, Shinjuku-ku, Tokyo #160-8582, Japan, E-mail: watakota@gmail.com

This article has been republished with minor changes. These changes do not impact the academic content of the article.

including vertebral osteophytes. A computed tomographic (CT) scan of the thoracic spine showed a multilocular and expanding lytic lesion at T3 in the vertebral body, pedicles, and lateral processes (Fig. 1). Magnetic resonance imaging (MRI) of the thoracic spine demonstrated a diffusely enhanced spinal tumor with low intensity on T1-weighted MRI and hyperintensity on T2-weighted MRI. The tumor extended into the spinal canal and was compressing the spinal cord at the T3 level (Fig. 2).

We treated the tumor by embolizing two tumor vessels intravascularly, followed by a laminectomy from T2 to T4, intralesional tumor debulking, and posterior fusion from T1 to T5 using a pedicle-screw system. Intraoperatively, we found that the tumor involved the

T3 vertebral body and the transverse processes on both sides. The tumor was brittle and bled massively during resection. We controlled the bleeding with bone wax and resected the tumor in a piecemeal fashion using an air drill with a diamond burr and a Cavitron Ultrasonic Surgical Aspirator (Valleylab, Boulder, CO, USA). The operation took 240 minutes, and the estimated blood loss was 1700 ml.

The specimen submitted for pathological examination consisted of fragmented pieces of bony tissue. Histologically, the bone marrow was occupied by loose fibrous tissue containing many capillary-sized vessels lined by epithelioid endothelial cells (Fig. 3). Some vessels had an open lumen; in others, the lumen was obliterated by the proliferation of epithelioid endothelial cells. Immunohistochemically, the epithelioid endothelial cells were positive for the endothelial markers CD31 and factor VIII-related antigen, confirming the endothelial nature of the cells. Another endothelial marker, CD34 was negative. There was no prominent nuclear atypia or abundance of mitoses. The Ki-67 labeling index was less than 1%, indicating very low proliferative activity. Hemangioepithelioid endothelioma was excluded because the tissue lacked the characteristics of poorly formed blood vessels or myxoid to hyalinized stroma.

The patient's neurological status improved significantly after the surgery. He was treated with 40 Gy radiation to prevent local recurrence. One year after surgery, the patient was able to walk without a cane or walker, and MRI of the thoracic spine showed no local tumor recurrence. There was no sign of systemic metastasis.

Discussion

The malignant potential of EH remains controversial. While EH is generally considered benign, Nielsen *et al.* recently demonstrated that osseous EH is an aggressive neoplasm with rates of local recurrence and distinct metastasis of 11% and 2.7%, respectively,⁴ and thus advocated classifying osseous EH as a neoplasm with low but definite malignant potential.

Previous reports indicate that EH in the spine arises mostly from within the vertebral body. However, transverse processes can also host EH. In the present case, the tumor located at the bilateral transverse processes and the vertebral body. Although the patient only noted back pain and difficulty walking for a period of two weeks, the tumor might have been gradually expanding for a longer period. In general, EH is lucent in plain radiographs and CT scans. Typical EH characteristics on MRI are hypo- to isointense on T1-weighted images, hyperintense on T2-weighted images, and

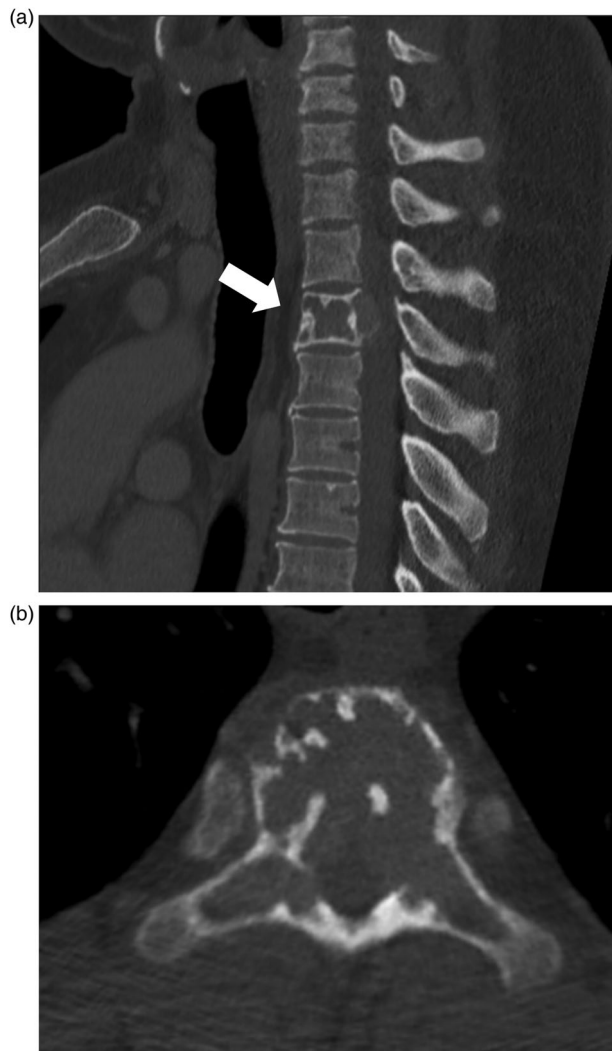

Figure 1. (A) CT sagittal view of the thoracic spine, showing a spinal tumor at the T3 vertebral body expanding into the spinal canal (arrow). (B) CT axial view of the thoracic spine, showing a multilocular and expanding lytic lesion in the vertebral body and bilateral transverse process.

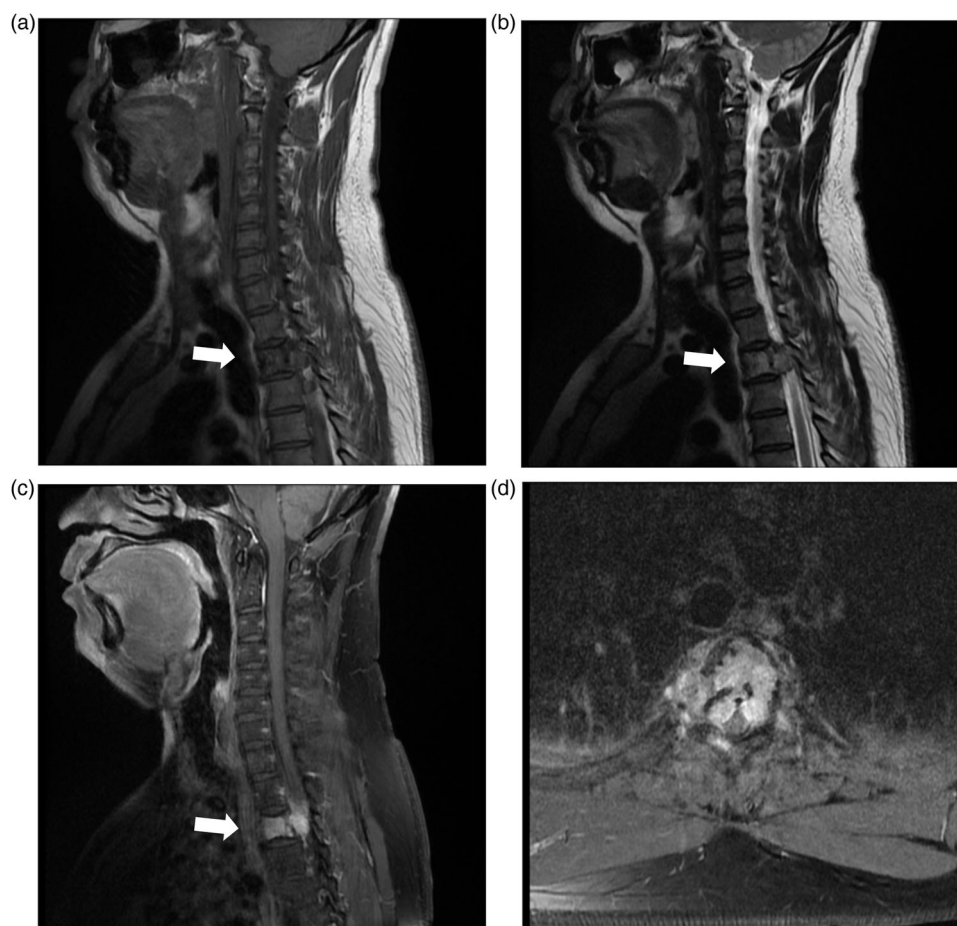

Figure 2. MRI of the thoracic spine shows a T1-weighted hypointense, T2-weighted hyperintense, and avid enhanced mass at the T3 level (arrow). (A) Sagittal T1-weighted image, (B) sagittal T2-weighted image, (C) sagittal enhanced image, and (D) axial enhanced image at the T3 level.

markedly enhanced by gadolinium.⁹ These were precisely the characteristics observed in our present case.

Only 21 cases of EH of the spine are reported in the English literature, including the present case.^{6–11} We excluded eight cases reported by Nielsen *et al.*⁴ because of insufficient detail, and reviewed the remaining 13 reported cases of EH of the spine (Table 1). Although EH typically occurs during early to mid-adult life (20–40 years of age),¹ patients with EH of the spine ranged from 20 to 65 years (mean 44 ± 13), and thus were older than patients with EH of the soft tissue or bones. Although EH is more frequent in females,¹ EH of the spine was more prevalent in males ($n=9$, 69%). Although most cases of EH of the spine involved the thoracic spine, one case arose in the cervical spine and another in the lumbar spine.^{8,11} Among the 13 cases, four patients (31%) developed EH in two adjacent levels of the spine. Although local pain was present in all cases (100%), neurological symptoms were present in only six cases (46%).

The differential diagnosis of EH in the spine was shown in table 2. Radiographically, osteolytic lesion is

observed in aneurysmal bone cyst, giant cell tumor, chondrosarcoma, hemangioma, and EH. These bone tumors usually occur in middle-age. Aneurysmal bone cyst and giant cell tumor appear commonly in relatively younger age than the other tumor. Thoracic spine is the frequent location in aneurysmal bone cyst, chondrosarcoma and EH. On MRI, hyperintense lesions were seen on T2WI in these tumors except for giant cell tumors.

Except for one patient who underwent biopsy only (8%) without further treatment, the patients were treated by surgery with total resection ($n=4$, 31%) or partial resection ($n=8$, 62%). Additional radiation therapy was given in eight cases (62%). In 2016, Zhou *et al.* reported that EH of the cervical spine recurred locally four years after partial resection.¹¹ However, no deaths related to EH have been reported (6). Whether en bloc or piecemeal resection is optimal for treating spinal EH is controversial. Although the malignant potential of EH of the spine makes total resection desirable, radical resection might result in massive bleeding or neurological deterioration. According to

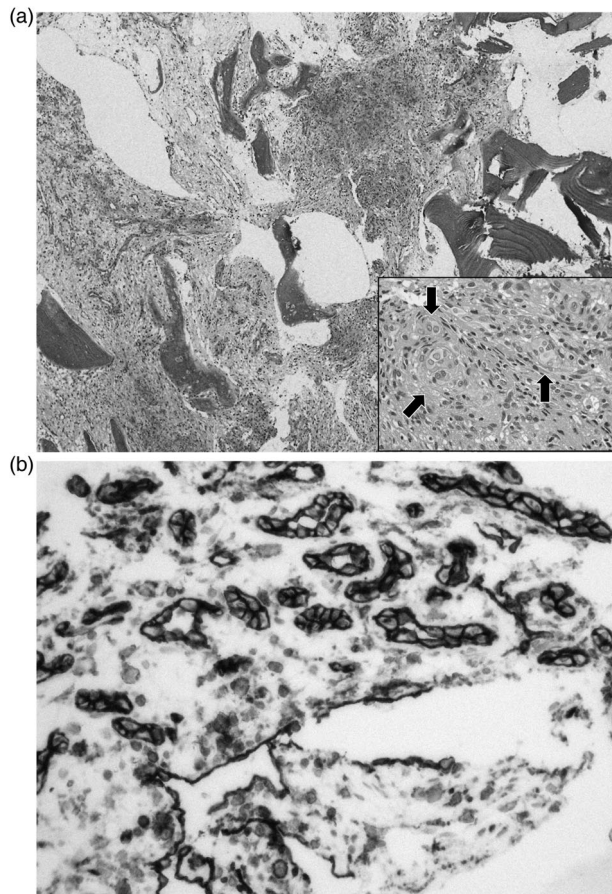

Figure 3. Histologic and immunohistochemical findings. (A) Bone tissue resected from the T3 vertebral body had fibrous tissue in the marrow spaces with many capillary-sized blood vessels. Inset: Magnified view of the blood vessels lined by epithelioid endothelial cells (arrows) (HE stain). (B) Immunohistochemistry showed epithelioid endothelial cells positive for CD31.

our literature review, no case with systemic metastasis of EH primarily occurred at the spine had been reported. As WHO classification 2, we considered EH in the spine have an intermediate malignancy. Our review of the literatures suggested that total resections were not always necessary for spinal EH, since most tumors follow a benign course except for one case (7.7%) with local recurrence. In the present case, in spite of preoperative intravascular embolization, we could not totally resect the tumor due to intraoperative massive bleeding. Therefore, an additional radiotherapy was applied to avoid local recurrence.

Our case illustrates the clinical and radiographic characteristics of spinal EH, and suggests that piecemeal resection of the tumor followed by radiotherapy can be an acceptable treatment choice, although more cases will need to be studied before drawing conclusions about the optimal treatment.

Table 1. Summary of Previously Reported Epithelioid Hemangiomas in the Spine

Author	Year	Sex	Age	Level	Neurological Symptoms	Treatment	Total resection	Radiation	Prognosis
Ling7	2001	F	32	T7	No	S	Yes	No	AW 48 months
Errani6	2012	M	50	T2, T3	ND	S	No	Yes	DOO 16 months
Boyaci8	2013	F	49	L3	Yes	S	Yes	No	AW 25 months
		M	49	T4	Yes	S	No	Yes	AW 26 months
		M	58	T6	No	S	No	Yes	AW 22 months
		M	20	T8	No	S	Yes	No	AW 6 months
		M	37	L1	No	None (biopsied) S	No	No	AW 87 months
		M	29	T4	Yes	S	Yes	Yes	AW 115 months
O'Shea9	2014	M	49	T6, T7	Yes	S	No	Yes	ND
		M	50	T3	No	S	No	Yes	ND
Weaver10	2015	F	65	T7, T8	Yes	S	No	No	ND
Zhou11	2016	F	43	C5, C6	ND	S	No	Yes	LR 24 months
Present case	2017	M	43	T5	Yes	S	No	Yes	AW 12 months

AW: alive and well; DOO: died of other causes; LR: local recurrence; ND: not described; S: surgery.

Table 2. Differential diagnosis of epithelioid hemangioma of spine.

	Age Sex	Location	CT images features	MRI features	Key facts
Aneurysmal bone cyst ^{12,13}	< 30 y F > M	Lumbar spine Posterior element or pedicle	Osteolytic lesion, cortical eggshell	Heterogeneous lesions Hypointense and hyperintense on T1 – and T2WI	Local curettage is the treatment option, Local recurrence may occur
Giant cell tumor ^{14–16}	20–40 y F>M	Sacrum Vertebral body	“Soap bubble” expansive osteolytic lesion	Hypointense on T2WI.	Aggressive resection is needed. Local recurrence and sometime metastasize
Chondrosarcoma ^{17,18}	50–60 y M > F	Thoracic spine	Expansive osteolytic lesions with diffuse, mottled “ring and arc” calcification	Hypointense and hyperintense on T1 – and T2WI	Complete en-bloc surgical resection is needed.
Hemangioma ^{19,20}	Incidence increases with age F > M	Vertebral body > posterior element	“Honeycomb” appearance and “polka dot” appearance on axial CT	Hyperintense signal on both T1- and T2WI	In aggressive type, tumor may extend epidurally and cause cord compression
Epithelioid hemangioma ^{4,6–11,21}	20–65 years M > F	Thoracic spine Transverse process	Multilocular and expanding lytic lesion	Isointense on T1WI, hyperintense on T2WI	Local recurrence and may occur.

Our patient consented to the publication of his data and images in this case report.

Acknowledgments

We thank Shigeru Yamagimoto, M.D., of the Department of Orthopaedic Surgery at Saiseikai Central Hospital, for assistance and useful comments during the preparation of this manuscript.

Disclaimer statements

Contributors None.

Funding None.

Conflict of interest The authors report no conflicts of interest.

Ethics approval None.

Disclosure statement: None.

ORCID

Kiyoshi Mukai  <http://orcid.org/0000-0001-7840-4898>

References

- Goldblum JR, Weiss SW, Folpe AL. Benign vascular tumors. In: Goldblum JR, Weiss SW, Folpe AL, (ed.) *Enzinger and Weiss's soft tissue tumors*, 6th ed. Philadelphia: Elsevier Saunders; 2014. p. 639–80.
- Fetsch JF. Epithelioid hemangioma. In: Fletcher CDM, Bridge JA, Hogendoorn PCW, Mertens F, (ed.) *WHO classification of tumours of soft tissue and bone*, 4th ed. Lyon: IARC; 2013. p 141–2.
- Fletcher CD. The evolving classification of soft tissue tumours - an update based on the new 2013 WHO classification. *Histopathology* 2014;64(1):2–11
- Nielsen GP, Srivastava A, Kattapuram S, Deshpande V, O'Connell JX, Mangham CD, *et al.* Epithelioid hemangioma of bone revisited: a study of 50 cases. *Am J Surg Pathol* 2009;33(2): 270–7
- Lamovec J, Bracko M. Epithelioid hemangioma of small tubular bones: a report of three cases, two of them associated with pregnancy. *Mod Pathol* 1996;9(8):821–7
- Errani C, Zhang L, Panicek DM, Healey JH, Antonescu CR. Epithelioid hemangioma of bone and soft tissue: a reappraisal of a controversial entity. *Clin Orthop Relat Res* 2012;470(5): 1498–506
- Ling S, Raffi M, Klein M. Epithelioid hemangioma of bone. *Skeletal Radiol* 2001;30(4):226–9
- Boyaci B, Hornicek FJ, Nielsen GP, DeLaney TF, Pedlow FX, Jr., Mansfield FL, *et al.* Epithelioid hemangioma of the spine: a case series of six patients and review of the literature. *Spine J* 2013;13 (12):e7–13
- O'Shea BM, Kim J. Epithelioid hemangioma of the spine: Two cases. *Radiol Case Rep* 2014;9(4):984
- Weaver SM, Kumar AB. Epithelioid hemangioma of the spine: an uncommon cause of spinal cord compression. *Acta Neurol Belg* 2015;115(4):843–5
- Zhou Q, Lu L, Fu Y, Xiang K, Xu L. Epithelioid hemangioma of bone: a report of two special cases and a literature review. *Skeletal Radiol* 2016;45(12):1723–7
- Liu JK, Brockmeyer DL, Dailey AT, Schmidt MH. Surgical management of aneurysmal bone cysts of the spine. *Neurosurg Focus* 2003;15(5):E4
- Zileli M, Isik HS, Ogut FE, Is M, Cagli S, Calli C. Aneurysmal bone cysts of the spine. *Eur Spine J* 2013;22(3):593–601
- Li YH, Kour AK, Pho RW. Giant cell tumor of lumbar vertebra. A case report with 13-year followup. *Clin Orthop Relat Res* 1998 (353):218–22
- Shimada Y, Hongo M, Miyakoshi N, Kasukawa Y, Ando S, Itoi E, *et al.* Giant cell tumor of fifth lumbar vertebrae: two case reports and review of the literature. *Spine J* 2007;7(4): 499–505
- Luksanaprukha P, Buchowski JM, Singhatanadgige W, Rose PC, Bumpass DB. Management of spinal giant cell tumors. *Spine J* 2016;16(2):259–69
- Arshi A, Sharim J, Park DY, Park HY, Bernthal NM, Yazdandshenas H, *et al.* Chondrosarcoma of the Osseous Spine: An Analysis of Epidemiology, Patient Outcomes, and Prognostic Factors Using the SEER Registry From 1973 to 2012. *Spine (Phila Pa 1976)* 2017;42(9):644–52

- 18 Schoenfeld AJ, Hornicek FJ, Pedlow FX, Kobayashi W, Raskin KA, Springfield D, *et al.* Chondrosarcoma of the mobile spine: a review of 21 cases treated at a single center. *Spine (Phila Pa 1976)* [2012](#);37(2):119–26
- 19 Xiang H, Shen N, Chen B, Ma X, Xin G, A rare invasive hemangioma in cauda equina. *Eur Spine J* [2017](#);26(Suppl 1):192–6
- 20 Vasudeva VS, Chi JH, Groff MW, Surgical treatment of aggressive vertebral hemangiomas. *Neurosurg Focus* [2016](#);41(2):E7
- 21 Kopniczky Z, Tsimpas A, Lawson DD, King A, Pohl U, Pollock JR, *et al.* Epithelioid hemangioendothelioma of the spine: report of two cases and review of the literature. *Br J Neurosurg* [2008](#);22(6):793–7