

## Supplementary Material

### Title: *De novo* variants in *PAK1* lead to intellectual disability with macrocephaly and seizures

Susanne Horn<sup>1\*</sup>, Margaret Au<sup>2</sup>, Lina Basel-Salmon<sup>3,4,5,6</sup>, Pinar Bayrak-Toydemir<sup>7</sup>, Alexander Chapin<sup>8</sup>, Lior Cohen<sup>3,4,5,6</sup>, Mariet W Elting<sup>9</sup>, John M Graham, Jr<sup>2</sup>, Claudia Gonzaga-Jauregui<sup>10</sup>, Osnat Konen<sup>11,5</sup>, Max Holzer<sup>12</sup>, Johannes Lemke<sup>1</sup>, Christine E Miller<sup>8</sup>, Linda K Rey<sup>13</sup>, Nicole I Wolf<sup>14</sup>, Marjan M Weiss<sup>9</sup>, Quinten Waisfisz<sup>9</sup>, Ghayda M Mirzaa<sup>15,16</sup>, Dagmar Wieczorek<sup>13</sup>, Heinrich Sticht<sup>17</sup>, Rami Abou Jamra<sup>1\*</sup>

<sup>1</sup> Institute of Human Genetics, University Medical Center Leipzig, 04103 Leipzig, Germany

<sup>2</sup> Department of Pediatrics, Cedars Sinai Medical Center, David Geffen School of Medicine at UCLA, Los Angeles, California

<sup>3</sup> Raphael Recanati Genetic Institute, Rabin Medical Center-Beilinson Hospital, Petach Tikva, Israel

<sup>4</sup> Pediatric Genetics Clinic, Schneider Children's Medical Center of Israel, Petach Tikva 4920235, Israel

<sup>5</sup> Sackler Faculty of Medicine, Tel Aviv University, Tel Aviv 6997801, Israel

<sup>6</sup> Felsenstein Medical Research Center, Rabin Medical Center, Petach Tikva 4941492, Israel

<sup>7</sup> Department of Pathology, University of Utah School of Medicine, Salt Lake City, UT, USA; ARUP Laboratories, Salt Lake City, UT, USA

<sup>8</sup> ARUP Laboratories, Salt Lake City, UT, USA

<sup>9</sup> Amsterdam UMC, Vrije Universiteit Amsterdam, Department of Clinical Genetics, De Boelelaan 1117, Amsterdam, The Netherlands

<sup>10</sup> Regeneron Genetics Center, Regeneron Pharmaceuticals Inc., Tarrytown, NY, USA

<sup>11</sup> Department of Pediatric Radiology, Schneider Children's Medical Center of Israel, Petach Tikva 4920235, Israel

<sup>12</sup> Department for Molecular and Cellular Mechanisms of Neurodegeneration, Paul Flechsig Institute for Brain Research, University of Leipzig, Leipzig, Germany

<sup>13</sup> Institute of Human Genetics, University Hospital Duesseldorf, Heinrich-Heine-University Duesseldorf, Duesseldorf, Germany

<sup>14</sup> Department of Child Neurology, Emma Children's Hospital, Amsterdam UMC, Vrije Universiteit Amsterdam, and Amsterdam Neuroscience, Amsterdam, The Netherlands

<sup>15</sup> Center for Integrative Brain Research, Seattle Children's Research Institute, Seattle, Washington, USA

<sup>16</sup> Department of Pediatrics, University of Washington, Seattle, Washington, USA

<sup>17</sup> Institute of Biochemistry, Friedrich-Alexander-Universität Erlangen-Nürnberg, 91054 Erlangen, Germany

31

32 \*Correspondence to

33 Dr. Susanne Horn, Institute of Human Genetics, University Medical Center Leipzig, 04103 Leipzig, Germany,

34 Susanne.Horn@medizin.uni-leipzig.de

35 Dr. Rami Abou Jamra, Institute of Human Genetics, University Medical Center Leipzig, 04103 Leipzig, Germany,

36 rami.aboujamra@medizin.uni-leipzig.de

37

38

## 39 Case Reports

### 40 **Proband 1 (c.1409T>G, p.(Leu470Arg), *de novo*)**

41 Proband 1 was born via Caesarian section at 29+6 weeks of gestation due to preeclampsia and maternal  
42 gestational diabetes. Measurements at birth were normal [weight 1120 g (P25, -0.7 SD), length 41 cm (P67, +0.5  
43 SD), OFC 27.5 cm (P43, -0.2 SD)]. She was in neonatal intensive care for 5 weeks due to respiratory problems  
44 and feeding difficulties. A patent ductus arteriosus closed under therapy with Ibuprofen. She had muscular  
45 hypotonia and developmental delay. At the corrected age of 5 months macrocephaly became apparent with an  
46 OFC of 44.5 cm (>P97, +2.1 SD). Cranial MRI revealed a thin corpus callosum, ventriculomegaly and mildly  
47 amorphous hippocampi. MRI FLAIR images are not available. Metabolic workup and genetic testing  
48 (chromosomal analysis, array analysis, panel for macrocephaly) were negative. At 21 months she had three  
49 febrile seizures. The first febrile seizure was at age 19 months (corrected 16,5 months), she had two more  
50 febrile seizures subsequently before the age of 21 months. Durations of the febrile seizures were less than 10  
51 minutes each, respectively and they were reported as independent events. This points towards simple febrile  
52 seizures, however, there is no detailed description of the seizures and post-ictal symptoms to classify them in  
53 more detail. At age 3 years, epilepsy was diagnosed. Seizures developed to comprise three times status  
54 epilepticus, myoclonus, deviation of the eyes and unresponsiveness. She started walking at the age of 3 years.  
55 Her neurodevelopmental phenotype was ascertained following published criteria (Zhang *et al.*, 2005). At the age  
56 of 3 10/12 years she has global developmental delay / ID with autistic features and is treated for epilepsy with  
57 oxcarbazepine and levetiracetam. She has no active speech and communicates non-verbally. She has  
58 progressive macrocephaly with a head circumference of 55.5 cm (>P97, +3.86 SD).

### 59 60 **Proband 2 (c.397T>C, p.(Ser133Pro), *de novo*)**

61 Proband 2 has been followed over a long period of time. He was born to non-consanguineous parents aged 36  
62 (mother) and 39 (father). He was born at 32 weeks weighing 2268 grams via uncomplicated vertex vaginal  
63 delivery after his mother had premature rupture of membranes followed by preterm labor. He remained in the  
64 NICU for 4 weeks due to feeding problems. He always had a very large head and at 13 months weight was 10.84  
65 kg, length 76 cm, and head 52 cm (+4 SD) with delayed milestones (sat alone at 11 months, not crawling or  
66 standing, no words, some babbling). Paternal OFC was 58.5 cm (+2 SD), maternal OFC was 55.5 cm (50<sup>th</sup>-75<sup>th</sup>  
67 centile). He walked at approximately 18 months and remained unsteady on his feet with progressive  
68 tightness/spasticity that resulted in toe-walking. His MRI scan at age 1 year showed no acute intracranial  
69 abnormality, structurally normal-appearing brain, slight ventricular and sulcal prominence without evidence of  
70 hydrocephaly. His metabolic PET at age 3 years was normal. He was walking at age 3 but unable to walk at age  
71 12. He developed seizures at age 6 which resulted in motor regression, and EEG (under sedation) revealed high-  
72 amplitude paroxysmal discharges at the vertex. His MRI scan at age 6 years showed prominent Virchow-Robin

spaces, small cystic areas of myelomalacia in deep white matter of both cerebral hemispheres. His MRI scan at age 12 years showed dysgenetic appearance of the lateral ventricles with squared off frontal horns, enlarged lateral and third ventricles with borderline to enlarged fourth ventricle and with stretching of the corpus callosum. MRI FLAIR images at age 14 years did not show any informative findings.

When examined at age 13 years his tone was increased in his lower extremities with increased deep tendon reflexes and contracted ankles in extensor posture and muscle wasting in his hands, legs and feet. At age 13 years he had macrocephaly (OFC +5 to +6 SD), hypotonia, moderate hearing loss bilaterally (improved after PE tube placement), bilateral 2-3 toe syndactyly and a history of atonic and tonic-clonic seizures. The seizures were 30-90 seconds in duration and involved upper extremity flexion, lower extremity extension with the eyes open and a tonic posture. Partially, during the seizures he had difficulty breathing and became cyanotic. The frequencies of these episodes were approximately 2 to 3 times a week, with a higher frequency during illness. His developmental delay was profound, remaining non-verbal, showing poor interaction and no walking. His MRI scan at 14 years showed clear megalencephaly, moderate ventriculomegaly with a stretched thin corpus callosum, perivascular white matter signal intensities and, most interestingly, mild cerebellar (and probably also cerebral) atrophy with a very small posterior fossa. In line with this he had shown cerebellar signs of intermittent ataxia. An echocardiogram at age 16 years showed trace mitral regurgitation. At age 17 years, he had just begun to show signs of puberty, and he had severe progressive spastic quadriplegia with markedly tapered distal musculature with hand contractures and equinovarus foot deformity. His OFC was 59.8 cm (mom 57 cm, dad 59.5 cm) and weight 22 kg. He was non-verbal and non-ambulatory, barely pulling himself to stand and showed autistic features like hand flapping. He was unable to cooperate with formal psychometrics testing, however his ID was determined to be profound as he was immobile, non-verbal and unresponsive to environmental stimuli. He was being treated for seizures with clobazam tid and Lacosamide tid, and could only move his head due to progressive spasticity.

**Proband 3 (c.361C>T, p.(Pro121Ser), *de novo*)**

Proband 3 was born at 34 weeks of gestation, however, the reason of preterm delivery is unknown. Weight at birth was normal. For 4 days he received artificial respiration (CPAP and IPPV) due to infant respiratory distress syndrome (IRDS) and phototherapy for 3 days due to neonatal jaundice. He had muscular hypotonia, attention deficit hyperactivity disorder (ADHD) and developmental delay. At the same time, he developed progressive tremor now comprising positional tremor and tremor of tongue, no intention tremor and no pyramidal signs, however. He is able to walk with mild ataxia. The criteria for classifying his ID were: he attended a school for individuals with pronounced learning disability. IQ was ascertained to be below 55. At age 10 years he spoke first sentences. At age 12 years he could not dress up himself. At 12 years he showed macrocephaly and MRI revealed a thick corpus callosum and non-specific white matter anomalies (see Table 1.). MRI FLAIR images did

107 not show different abnormalities. MRS showed strongly increased total NAA: N-acetyl aspartate (NAA) in white  
108 matter (not in cortex). He had one typical febrile seizure at an uncertain age, CSF analysis was normal and an  
109 EEG was not performed.

110  
111 **Proband 4 (c.328T>A, p.(Ser110Thr), *de novo*)**

112 Proband 4 was the first child of healthy unrelated parents. He was born with an undescended testicle. At Birth,  
113 head circumference was normal (35 cm). At age 1.5 years, he presented with episodes of seizure. Under  
114 examination, he presented macrocephaly (OFC: 58 cm), with global developmental delay since 6 months old.  
115 Metabolic work-up was negative. Molecular testing for Fragile-X Syndrome was negative as well as skewed X-  
116 inactivation, tested for his mother. Testing for chromosomal aberrations via microarray, *PTEN* sequencing and  
117 Multiplex ligation-dependent probe amplification (MLPA) were negative. The intellectual disability was  
118 determined to be severe as his DQ was below 49 (without access to the formal documentation) and he speaks  
119 only few words. He was being treated for seizures with Phenobarbital, Oxcarbazepine, Levetiracetam, Valproate  
120 and Clobazam. Because the seizures continued he was referred for a Vagus Nerve Stimulator (VNS) implant.  
121 Therafter, the seizures diminished. He is currently treated by three anti-epileptic drugs (AEDs) Valproate,  
122 Clobazam and Lacosamide.

123  
124

125 **Supplementary Methods**

126 DNA was subjected to exome capture using Agilent SureSelectXT library preparation and human all exon capture  
127 (V6, Agilent, Santa Clara, USA) for probands 1 and 2, as well as SeqCap EZ MedExome (Roche, Basel, Switzerland)  
128 for proband 3 and the IDT xGen reagent (Integrated DNA Technologies, Coralville, IA, USA) for proband 4.  
129 Sequencing was performed on an Illumina NovaSeq6000 (2 x 100 bp, Illumina, San Diego, CA, USA) for proband  
130 1, HiSeq 2500 (2 x 100 bp) for proband 2 and HiSeq 2500 (2 x 125 bp and 2 x 75 bp, respectively) for probands 3  
131 and 4. Sequencing reached a coverage of 20 reads or more by 97.4% (proband 1) and 85% (proband 4) as well as  
132 a coverage of 10 reads or more by 86.6% (proband 2) and 95.8% (proband 3) of the targeted bases. Exome  
133 sequencing was performed by commercial providers (CeGaT, Tübingen, Germany) for proband 1, ARUP  
134 Laboratories (Salt Lake City, Utah) for proband 2, as well as by an academic institution for proband 3 and in  
135 collaboration with the Regeneron Genetics Center as previously described for proband 4 (Strauss *et al.*, 2018).  
136 Bioinformatic processing and filtering was performed using the software Varfeed and Varvis (Limbus, Rostock,  
137 Germany) for proband 1, in-house developed software for proband 2 (Varviewer, Salt Lake City, Utah) and  
138 proband 3 (Agilent Technologies, Santa Clara, USA) and an RGC developed cloud-based informatics and analytics  
139 pipeline for proband 4.

140  
141



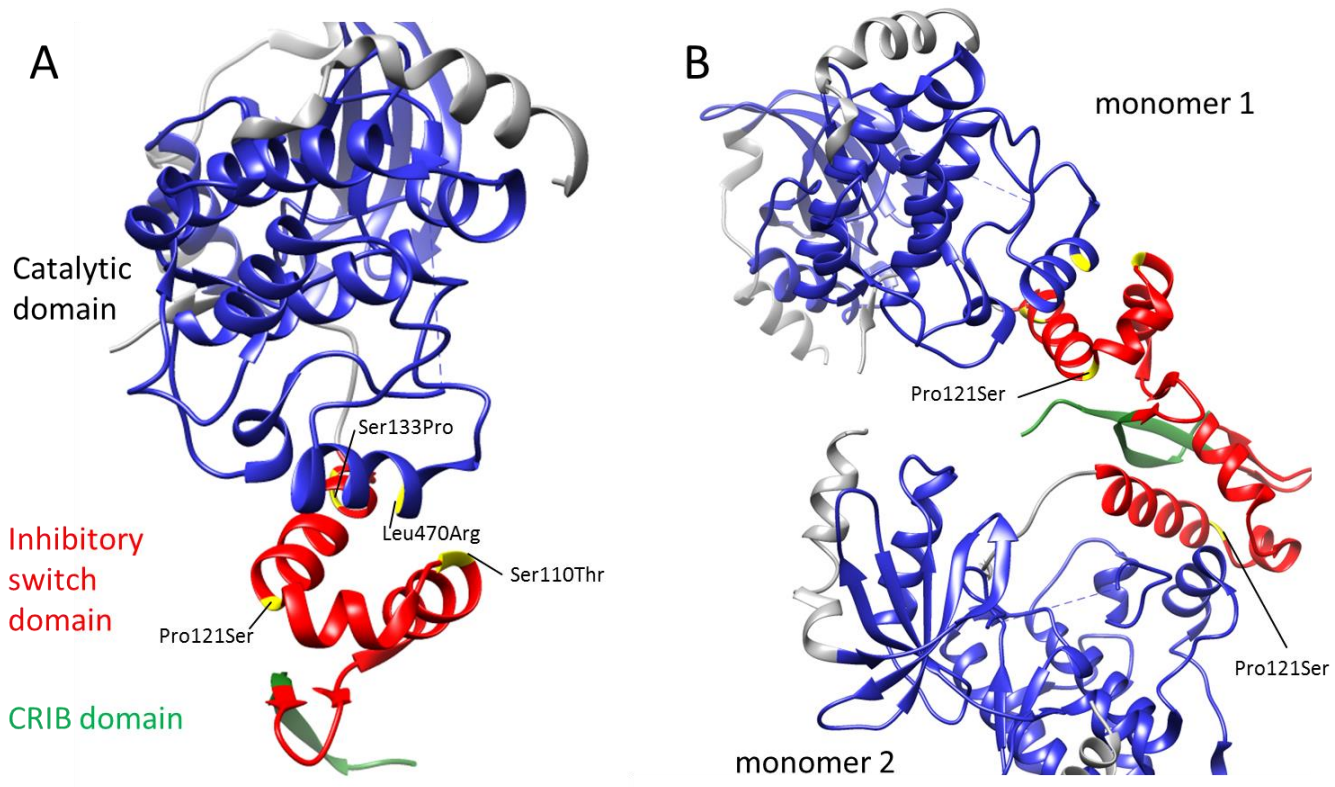

144

145 **Supplementary Figure 1. Structural analysis of protein changes in PAK1.** **A.** PAK1 monomer with variants  
146 Leu470Arg, Ser133Pro and Ser110Thr in the interface between the two major domains (red and blue). **B.** The  
147 homodimer of PAK1 builds an asymmetric interface where the Pro121 of only one of the monomers (grey, blue  
148 and red) is located in the contact zone of both PAK1 monomers, whereas Pro121 of the other monomer does  
149 not (grey, light blue and light red). The change Pro121Ser is also located at a kink between two helices of the  
150 auto-inhibitory domain. The structure suggests that this kink is expected to become more flexible in the Ser121  
151 variant.



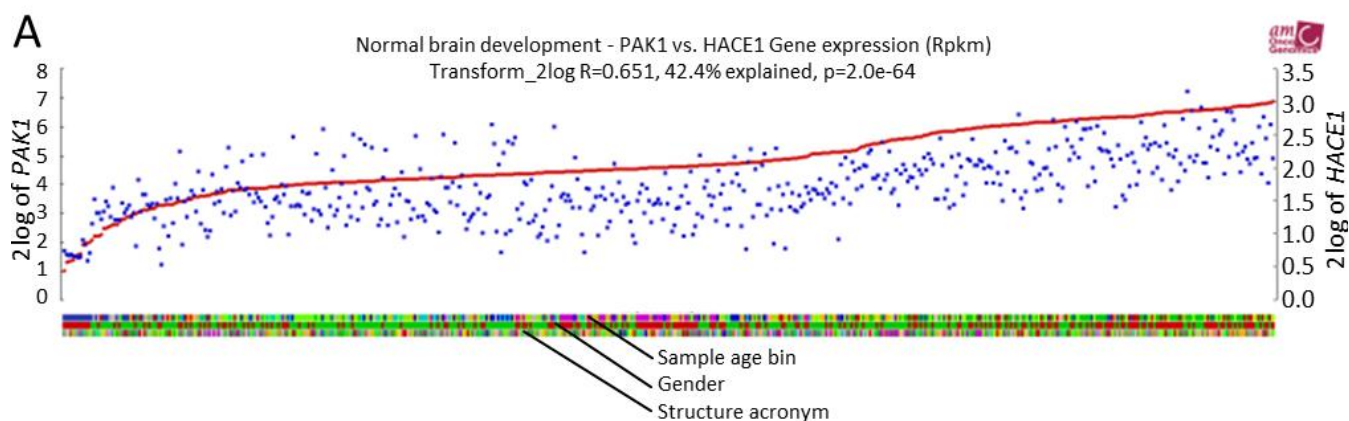

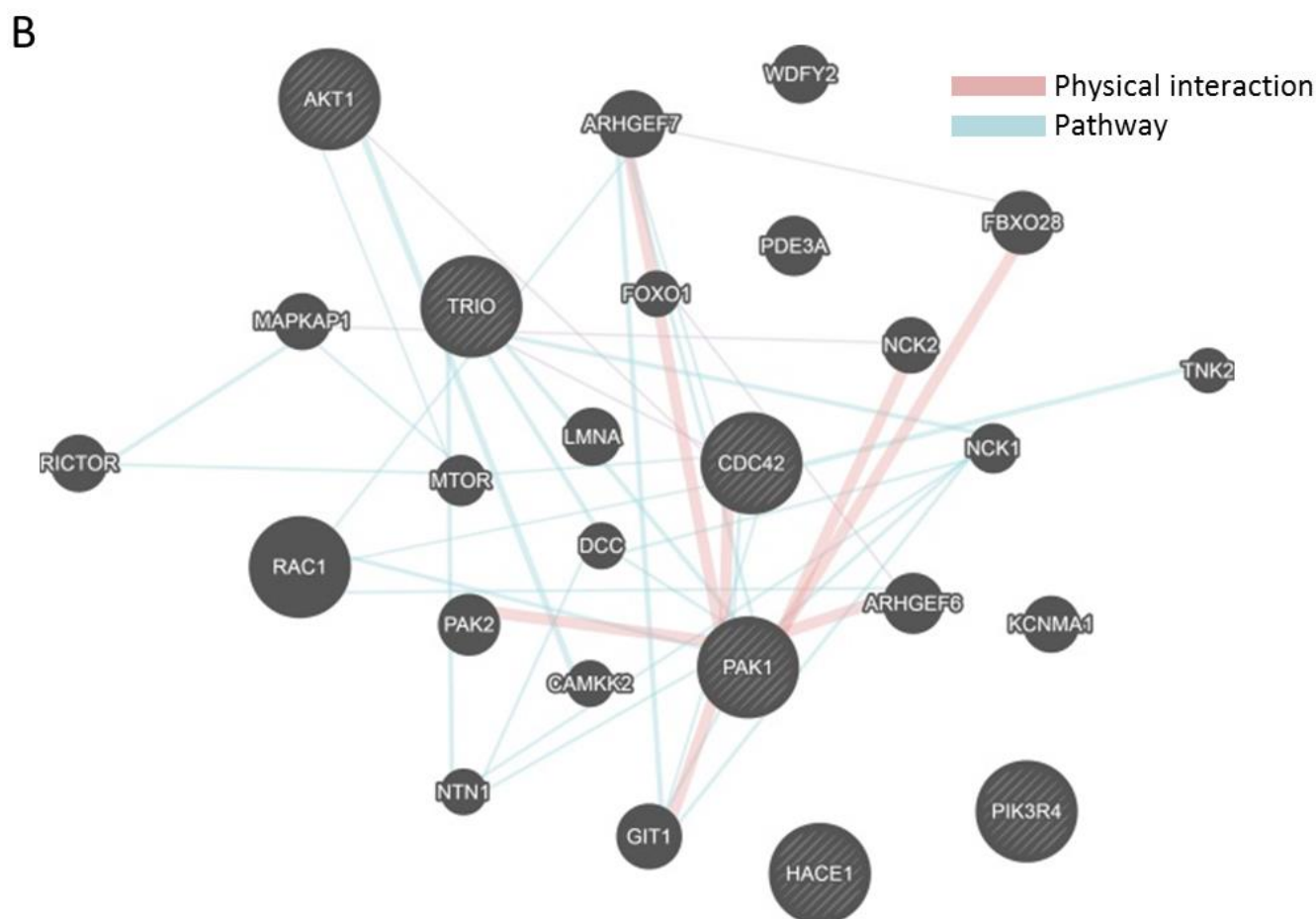

**Supplementary Figure 2. Identification of PAK1 interactors.** (A) Co-expression analysis. *HACE1* as an example of the set A of genes correlating with *PAK1* expression (dataset brspv10rs at <https://r2.amc.nl>), 42.4% explained,  $p=2.0e-64$ ,  $R=0.651$ , Log2 transformed rpkm. (B) Gene set B predicted from set A by network analysis; interacting genes predicted by GENEMANIA (<https://genemania.org>) based on physical interaction (light red lines), pathway overlap (light blue lines), co-expression, shared protein domains or genetic interactions (no lines shown here for the last two associations). Proteins physically interacting with PAK1 are only partially associated with a neurodevelopmental disorder to date: ARHGEF7, FOXO1, CDC42 (MIM: 616737), NCK2, FBXO28, ARHGEF6 (MIM: 300436), GIT1, RAC1 (MIM: 617751) and PAK2.



162 **Supplementary Tables**

163

164 **Supplementary Table 1: Table of the variants identified in *PAK1*.** Variant coding change and affected exons are the same for both *PAK1* transcripts

165 (NM\_001128620.1, 16 exons; NM\_002576, 15 exons).

	Proband 1	Proband 2	Proband 3	Proband 4
<b>Experiment type</b>	Trio exome sequencing	Trio exome sequencing	Trio exome sequencing	Family exome sequencing
<b>Reference genome</b>	hg19	hg19	hg19	hg19
<b>Variant in exon (of 16)</b>	13	4	4	4
<b>Genotype</b>	chr11:77047135 A>C	chr11:77090328 A>G	chr11:77090364 G>A	chr11:77090397 A>T
<b>cDNA change</b>	c.1409T>G	c.397T>C	c.361C>T	c.328T>A
<b>Amino acid change</b>	p.(Leu470Arg)	p.(Ser133Pro)	p.(Pro121Ser)	p.(Ser110Thr)
<b>Zygosity</b>	Heterozygous	Heterozygous	Heterozygous	Heterozygous
<b>Inheritance</b>	De novo	De novo	De novo	De novo
<b>SIFT</b>	Deleterious, score: 0	Deleterious, score: 0	Deleterious, score: 0	Deleterious, score: 0
<b>CADD</b>	4.75	6.10	5.95	3.60
<b>CADD-PHRED score</b>	26.50	28.70	27.70	25.5
<b>MutationTaster</b>	Disease causing (prob: 1)	Disease causing (prob: 1)	Disease causing (prob: 1)	Disease causing (prob: 1)
<b>Polyphen-2</b>	Probably damaging (score=0.963, sensitivity: 0.78; specificity: 0.95)	Possibly damaging (score=0.956, sensitivity: 0.79; specificity: 0.95)	Probably damaging (score=0.998, sensitivity: 0.27; specificity: 0.99)	Probably damaging (score=0.991, sensitivity: 0.71; specificity: 0.97)
<b>PhyloP (Source: Alamut, range:-14.1 to 6.4)</b>	5.21	3.11	5.69	3.03
<b>GERP score (Source: UCSC genome browser, range: -12.36 to 6.18)</b>	5.91	4.11	5.32	5.32

166

167

168 **Supplementary Table 2: Genes and diseases involved in the *PAK1* pathway.** PAK1-pathway activation is deduced assuming pathomechanisms depicted  
169 in Fig. 3. Decreased cofilin levels may mirror impaired synaptic plasticity. DD. Developmental delay. AR. Autosomal recessive. NA. Not available.

Gene	Role of gene	Associated disorder (MIM#, lead phenotype)	Additional symptoms	Inheritance, pathomechanism	PAK1-pathway presumably	Head phenotype
<i>PAK3</i>	Similar role to PAK1	Mental retardation 30 and 47 (#300558, DD)	moderate to severe intellectual disability, microcephaly, behavioural abnormalities, psychiatric disorder (Allen <i>et al.</i> , 1998; Gedeon <i>et al.</i> , 2003, 2003; Rejeb <i>et al.</i> , 2008)	XLR LOF of PAK3	Deactivated, Increased cofilin	Microcephaly
<i>RAC1</i>	Activates PAK1	Mental retardation 48 (#617751, DD)	brain malformations (Reijnders <i>et al.</i> , 2017)	AD LOF and GOF of RAC1	Activated and deactivated, both Increased and decreased cofilin	Macrocephaly (mutation effect unclear) Microcephaly (dominant negative mutation) Normal (activating mutation)
<i>CDC42</i>	Activates PAK1	Takenouchi-Kosaki syndrome (#616737, DD)	growth dysregulation, facial dysmorphism, and neurodevelopmental anomalies (Martinelli <i>et al.</i> , 2018; Motokawa <i>et al.</i> , 2018; Takenouchi <i>et al.</i> , 2015)	AD LOF and GOF of CDC42	Activated and deactivated, both Increased and decreased cofilin	Broad forehead
<i>ARHGEF6</i>	Binds PAK1	Mental retardation 46 (#300436, DD)	X-linked ID with sensorineural hearing loss (Kutsche <i>et al.</i> , 2000)	XLR LOF	Deactivated, Increased cofilin	NA
<i>TRIO</i>	Activates RAC1	Mental retardation 44 (#617061, DD)	distinctive facial features, abnormalities of the fingers and microcephaly (Briançon-Marjollet <i>et al.</i> , 2008; Ba <i>et al.</i> , 2015)	AD LOF of TRIO	Deactivated, Increased cofilin	Microcephaly
<i>HACE1</i>	Aids degradation of RAC1	Spastic paraplegia and psychomotor retardation with or without seizures (#616756, DD)	paraplegia with psychomotor retardation with or without seizures, hypotonia (Hollstein <i>et al.</i> , 2015)	AR LOF of HACE1	Activated, Decreased cofilin	Microcephaly, some with large head circumference at birth
<i>LIMK1</i>	Effector of PAK1, inhibits cofilin	Williams-Beuren syndrome (#194050, DD)	deficits in visuospatial cognition (Meng <i>et al.</i> , 2002)	AD LOF of LIMK1	Deactivated, Increased cofilin	Macrocephaly and microcephaly
<i>CFL2</i>	Cofilin, Effector of PAK1, enables synaptic plasticity	Nemaline myopathy 7 (#610687, muscular hypotonia)	Kyphoscoliosis (Ockeloen <i>et al.</i> , 2012)	AR LOF of CFL2	Downstream of PAK1 Decreased cofilin (Agrawal <i>et al.</i> , 2012; Ockeloen <i>et al.</i> , 2012)	Normal

## Supplementary References

- Agrawal PB, Joshi M, Savic T, Chen Z, Beggs AH. Normal myofibrillar development followed by progressive sarcomeric disruption with actin accumulations in a mouse Cfl2 knockout demonstrates requirement of cofilin-2 for muscle maintenance. *Human molecular genetics* 2012; 21: 2341–2356.
- Allen KM, Gleeson JG, Bagrodia S, Partington MW, MacMillan JC, Cerione RA, et al. PAK3 mutation in nonsyndromic X-linked mental retardation. *Nature genetics* 1998; 20: 25.
- Ba W, Yan Y, Reijnders MRF, Schuurs-Hoeijmakers JHM, Feenstra I, Bongers EM, et al. TRIO loss of function is associated with mild intellectual disability and affects dendritic branching and synapse function. *Human molecular genetics* 2015; 25: 892–902.
- Briançon-Marjollet A, Ghogha A, Nawabi H, Triki I, Auziol C, Fromont S, et al. Trio mediates netrin-1-induced Rac1 activation in axon outgrowth and guidance. *Molecular and cellular biology* 2008; 28: 2314–2323.
- Gedeon AK, Nelson J, Gécz J, Mulley JC. X-linked mild non-syndromic mental retardation with neuropsychiatric problems and the missense mutation A365E in PAK3. *American journal of medical genetics Part A* 2003; 120: 509–517.
- Hollstein R, Parry DA, Nalbach L, Logan CV, Strom TM, Hartill VL, et al. HACE1 deficiency causes an autosomal recessive neurodevelopmental syndrome. *Journal of medical genetics* 2015: jmedgenet-2015.
- Kutsche K, Yntema H, Brandt A, Jantke I, Nothwang HG, Orth U, et al. Mutations in ARHGEF6, encoding a guanine nucleotide exchange factor for Rho GTPases, in patients with X-linked mental retardation. *Nature genetics* 2000; 26: 247.
- Martinelli S, Krumbach OHF, Pantaleoni F, Coppola S, Amin E, Pannone L, et al. Functional dysregulation of CDC42 causes diverse developmental phenotypes. *The American Journal of Human Genetics* 2018; 102: 309–320.
- Meng Y, Zhang Y, Tregoubov V, Janus C, Cruz L, Jackson M, et al. Abnormal spine morphology and enhanced LTP in LIMK-1 knockout mice. *neuron* 2002; 35: 121–133.
- Motokawa M, Watanabe S, Nakatomi A, Kondoh T, Matsumoto T, Morifuji K, et al. A hot-spot mutation in CDC42 (p. Tyr64Cys) and novel phenotypes in the third patient with Takenouchi-Kosaki syndrome. *Journal of human genetics* 2018: 1.
- Ockeloen CW, Gilhuis HJ, Pfundt R, Kamsteeg EJ, Agrawal PB, Beggs AH, et al. Congenital myopathy caused by a novel missense mutation in the CFL2 gene. *Neuromuscular Disorders* 2012; 22: 632–639.
- Reijnders MRF, Ansor NM, Kousi M, Yue WW, Tan PL, Clarkson K, et al. RAC1 missense mutations in developmental disorders with diverse phenotypes. *The American Journal of Human Genetics* 2017; 101: 466–477.
- Rejeb I, Saillour Y, Castelnau L, Julien C, Bienvenu T, Taga P, et al. A novel splice mutation in PAK3 gene underlying mental retardation with neuropsychiatric features. *European Journal of Human Genetics* 2008; 16: 1358.
- Strauss KA, Gonzaga-Jauregui C, Brigatti KW, Williams KB, King AK, van Hout C, et al. Genomic diagnostics within a medically underserved population. *Efficacy and implications. Genetics in Medicine* 2018; 20: 31.
- Takenouchi T, Kosaki R, Niizuma T, Hata K, Kosaki K. Macrothrombocytopenia and developmental delay with a de novo CDC42 mutation. Yet another locus for thrombocytopenia and developmental delay. *American journal of medical genetics Part A* 2015; 167: 2822–2825.

210 Zhang X, Snijders A, Segraves R, Zhang X, Niebuhr A, Albertson D, et al. High-resolution mapping of genotype-  
211 phenotype relationships in cri du chat syndrome using array comparative genomic hybridization. The  
212 American Journal of Human Genetics 2005; 76: 312–326.  
213