

# Erratum: Microstructure of the Distal Radius and Its Relevance to Distal Radius Fractures

Gregory Ian Bain, MBBS, FRACS, FA, PhD<sup>1</sup> Simon Bruce Murdoch MacLean, MBChB, FRCSEd, PGDipCE<sup>1</sup>  
Tom McNaughton, MBChB, BSc<sup>2</sup> Ruth Williams<sup>3</sup>

<sup>1</sup> The Department of Orthopaedic Surgery, Flinders University, Adelaide, South Australia, Australia

<sup>2</sup> School of Medicine, Faculty of Medicine and Health, University of Leeds, Leeds, United Kingdom

<sup>3</sup> Adelaide Microscopy, Medical School, The University of Adelaide, Adelaide, South Australia, Australia

**Address for correspondence** Simon Bruce Murdoch MacLean, MBChB, FRCSEd, PGDipCE, Department of Orthopaedic Surgery, Flinders Medical Centre, Bedford Park, SA 5042, Adelaide, Australia (e-mail: simonmaclean81@gmail.com).

J Wrist Surg 2017;6:e1–e2.

## ERRATUM

It has been brought to the publisher's attention that ▶**Figs. 7, 9, and 12** were published incorrectly, in the above article in the *Journal of Wrist Surgery*, published online on May 10, 2017 (DOI: 10.1055/s-0037-1602849). The correct figures and their legends along with the source line appear as follows:



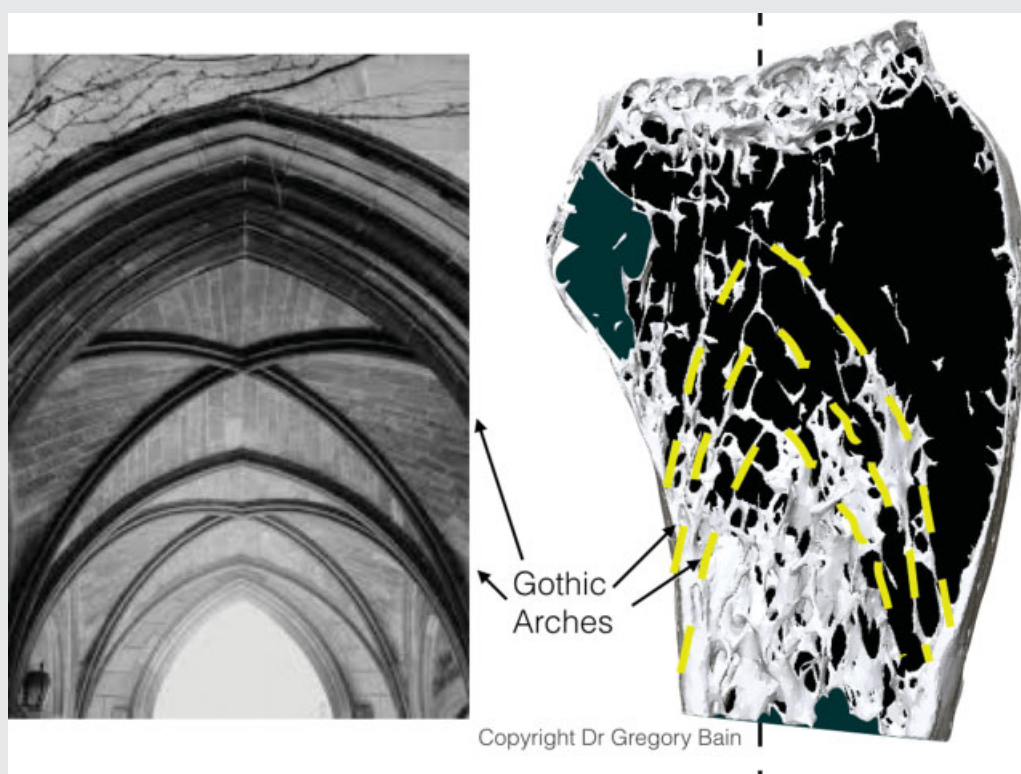

**Fig. 7** An illustration of a Gothic arch merging to form a Gothic vault. Source: Image received with permission from Dr. Gregory Ian Bain.



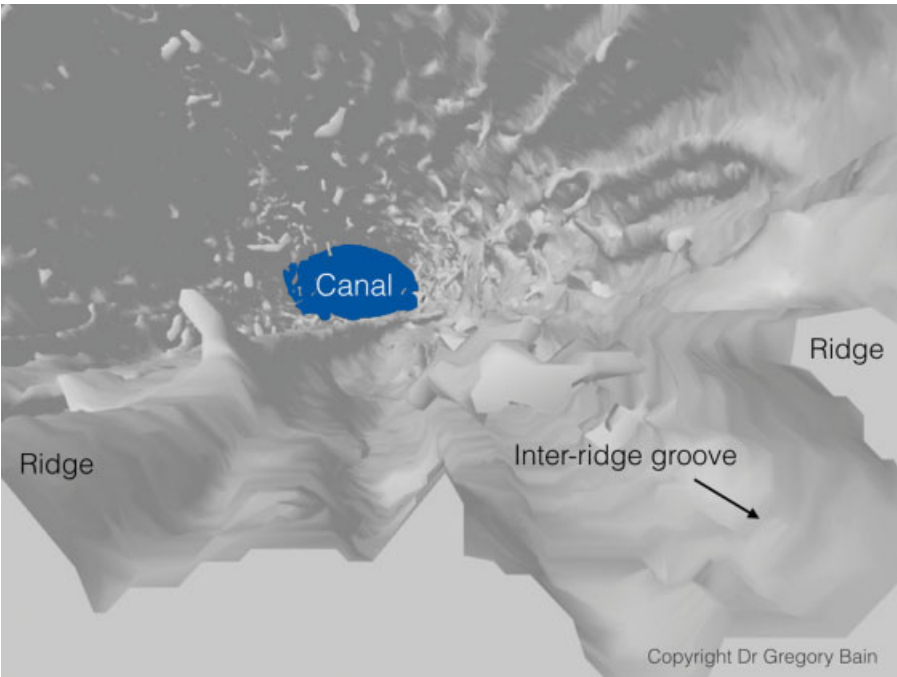

**Fig. 9** An axial section through the distal radius illustrating grooves and ridges in the cortical bone. Source: Image received with permission from Dr. Gregory Ian Bain.



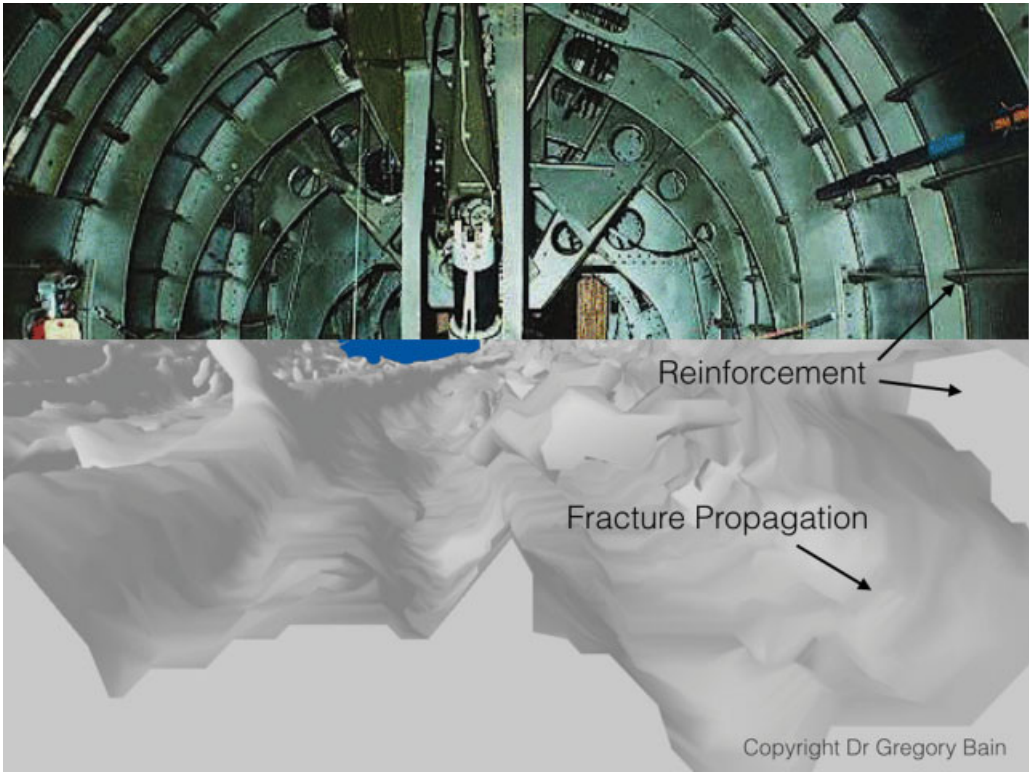

**Fig. 12** Illustration of an aircraft's fuselage demonstrating longerons and comparison with the microarchitecture of the distal radius. Source: Image received with permission from Dr. Gregory Ian Bain.