

## Case Report

# Successful Mechanical Thrombectomy of a Middle Cerebral Artery Occlusion 14 Hours after Stroke Onset

Anelia Dietmann,<sup>1</sup> Kety Wha-Vei Hsieh,<sup>2</sup> Andrea M. Humm,<sup>1,3</sup> Claudio L. Bassetti,<sup>1</sup> Urs Fischer,<sup>1</sup> and Jan Gralla<sup>2</sup>

<sup>1</sup>Department of Neurology, Inselspital, University Hospital Bern, University of Bern, Bern, Switzerland

<sup>2</sup>Department of Neuroradiology, Inselspital, University Hospital Bern, University of Bern, Bern, Switzerland

<sup>3</sup>Division of Neurology, Department of Internal Medicine, HFR Fribourg-Cantonal Hospital, Fribourg, Switzerland

Correspondence should be addressed to Anelia Dietmann; [anelia.dietmann@gmail.com](mailto:anelia.dietmann@gmail.com)

Received 22 May 2017; Revised 22 August 2017; Accepted 30 August 2017; Published 4 October 2017

Academic Editor: Mathias Toft

Copyright © 2017 Anelia Dietmann et al. This is an open access article distributed under the Creative Commons Attribution License, which permits unrestricted use, distribution, and reproduction in any medium, provided the original work is properly cited.

A 54-year-old patient presented with mild right-sided weakness of hand and face with a National Institutes of Health Stroke Scale (NIHSS) of 2 and occlusion of the left middle cerebral artery (MCA) in the M1 segment with a large perfusion deficit on computed tomography (CT). Due to mild neurological deficits no IVT was performed. Nine hours after symptom onset the patient gradually deteriorated with a NIHSS fluctuating between 9 and 15. MRI showed a persistent occlusion of the MCA with a large diffusion-perfusion mismatch. Immediate endovascular thrombectomy was performed 14 hours after symptom onset with complete recanalization and complete clinical recovery. Although mechanical thrombectomy is generally considered an effective alternative strategy up to 8 hours after stroke onset, selected patients with a large diffusion/perfusion mismatch and small infarct cores may benefit from an expanded therapeutic window.

## 1. Background

For two decades intravenous thrombolysis (IVT) has been the most important therapy for patients with an acute ischemic stroke [1]. However, eligibility of IVT is limited due to a narrow time window of 4.5 hours after symptom onset with a rapidly decreasing efficacy and various contraindications such as comorbidities, oral anticoagulation, or recent surgery. Furthermore, recanalization rates and outcome in patients with large clots and proximal vessel occlusion are poor after IVT [2].

Recently, data from several randomized clinical trials demonstrated a clear benefit of endovascular treatment in patients with acute ischemic stroke caused by a proximal vessel occlusion in the anterior circulation [3]. Selection of patients based on imaging—especially targeting for diffusion/perfusion mismatch and excluding patients with a large infarct core—has been shown to successfully avoid futile interventions in all these trials [4].

Currently the time window for favorable outcome after endovascular treatment is not well defined. Endovascular treatment with stent retriever thrombectomy is recommended up to 8 hours after symptom onset [5].

## 2. Case Presentation

A 54-year old, right-handed previously healthy male patient presented with an acute right sided weakness and facial palsy to a peripheral hospital (NIHSS on admission: 2). Computed tomography (CT) angiography 4 hours and 20 minutes after symptom onset showed an occlusion of the left MCA in the M1 segment with a large perfusion deficit in the complete MCA territory. Since clinical symptoms were very mild the treating physicians decided against IVT and the patient received best medical treatment, that is, 250 mg acetylsalicylic acid intravenously, Atorvastatin 40 mg per os, and enoxaparin 40 mg s.c. He was transferred to the local stroke unit for further monitoring. Within nine

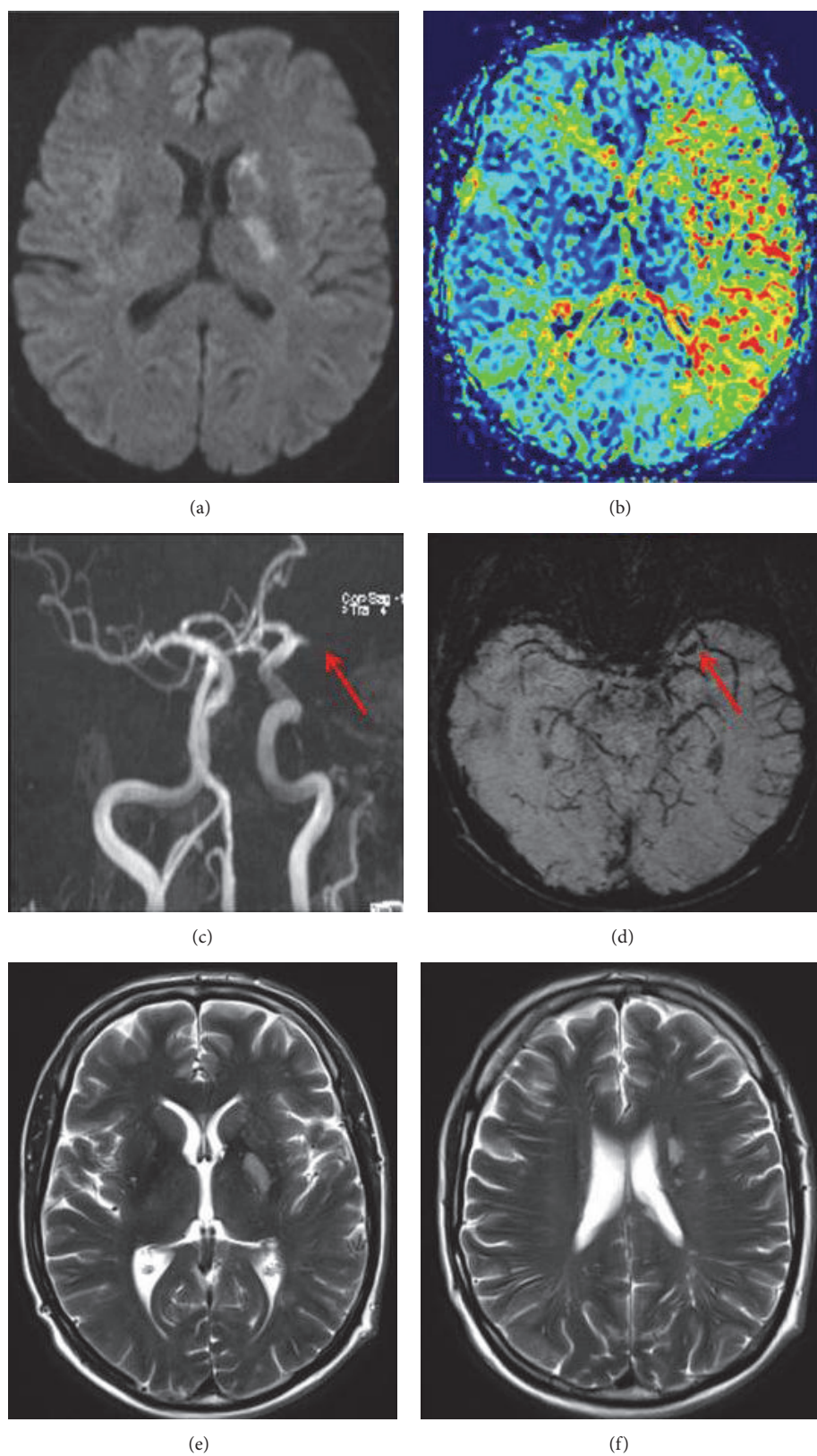

FIGURE 1: Cerebral magnetic resonance imaging 13 hours after stroke onset with a small diffusion lesion in the left basal ganglia and corona radiata with a complete perfusion deficit of the left MCA territory (a, b). Persistent occlusion of the MCA on magnetic resonance angiography ((c), red arrow) and susceptibility weighted imaging ((d), red arrow). T2 weighted imaging 24 hours after the intervention showing a small left sided basal ganglia infarction (e, f).

hours after symptom onset the patient gradually deteriorated, without any obvious cause (e.g., seizure, hypotension, and fever). After transferal to our stroke center he presented with severe aphasia and sensorimotor right-sided hemiparesis with an NIHSS fluctuating between 9 and 15. Immediately after admission to our hospital (i.e., 13 hours after stroke onset), the patient underwent a cerebral magnetic resonance imaging (MRI) (Figure 1) showing a small diffusion lesion in the left basal ganglia and corona radiata with a complete perfusion deficit of the left MCA territory and a persistent occlusion of the MCA on magnetic resonance angiography (MRA). The subsequent cerebral distraction angiography (DSA) confirmed the complete occlusion of left MCA in the M1 segment. After consent of the family the interventional neuroradiologists performed mechanical thrombectomy in conscious sedation. Complete recanalization was achieved with the Solitaire retriever in one attempt 14 hours after stroke onset. Angiography at the end of the intervention showed a complete reperfusion of the former occluded left MCA territory (TICI classification 3).

NIHSS immediately after the intervention was 4, and on the following day 2 with a mild weakness of the right arm. MRI 24 hours after intervention showed small left sided basal ganglia infarction (Figure 1). The patient was retransferred to the regional hospital 36 hours after intervention. One week after symptom onset the patient reported to have completely recovered.

### 3. Discussion

Endovascular treatment in acute stroke patients with occlusion of large vessels in the anterior circulation improves functional outcome [6]. Recanalization is associated with better outcome and recanalization rates with mechanical techniques have been shown to be superior to pharmacological treatment only [6]. Patients with mild or rapidly improving symptoms, but proximal vessel occlusions have a poor outcome when left untreated [6]. In an earlier study especially proximal vessel occlusion and NIHSS  $\geq 10$  were predictors of poor outcome patients with stroke with mild or rapidly improving symptoms [7]. Therefore, rapid identification and treatment of these patients are of major importance. In cases of large vessel occlusion and low NIHSS with decision against treatment in the acute phase, transferal to a stroke center with endovascular treatment facilities for further monitoring is highly recommended.

However, the time window for favorable outcome after endovascular treatment is not well defined. Only very recently first results of the DAWN study—presented on the 3rd European Stroke Organisation Conference in Prague and not yet fully published—showed that removal of a clot by endovascular thrombectomy within up to 24 hours after onset of signs and symptoms reduced the disability in selected stroke patients, such as wake-up strokes [8]. As demonstrated by Flint et al. and confirmed by Jovin et al. earlier, endovascular treatment with stent retriever thrombectomy within 8 hours after symptom onset is safe and reduces the severity of poststroke disability [5, 9]. Whether mechanical thrombectomy is beneficial in selected patients after 8 hours

remains unclear. Multimodal MRI imaging techniques have been shown to better identify patients that are likely to benefit from endovascular reperfusion therapy. Particularly patients with a significant perfusion/diffusion mismatch on MRI have substantial salvageable brain tissue that can be recovered from ischemia after reperfusion by endovascular treatment, showing better long-term clinical outcome [4]. Although mechanical thrombus extraction is generally an alternative strategy for acute revascularization up to 8 hours after stroke onset [5, 9], selected patients may benefit from an expanded therapeutic window. Therefore, further studies—and final results from the DAWN trial—are needed to better define time windows and multimodal imaging protocols for safe and efficient endovascular treatment in patients with acute ischemic stroke.

### Conflicts of Interest

Andrea M. Humm received during the past 2 years travel grants from Novartis and Teva and served as principal investigator in a study sponsored by Biogen and as coinvestigator in studies supported by Bayer and AstraZeneca. The submitted work is not related to these agreements. Claudio L. Bassetti has received over the last 2 years honoraria for consultancy, lectures, and board memberships from the following institutions/companies: Jazz, Servier, UCB, and Zambon. His research is currently supported by grants of the following institutions/companies: Swiss National Science Foundation (SNF), ResMed, Respirationics, Vifor Pharma, UCB Pharma, Schweizerische Herzstiftung, Tropos Stiftung, and Parkinson Schweiz. The submitted work is not related to these agreements. Urs Fischer was former consultant for Covidien and Co-PI Swift Direct. The submitted work is not related to these agreements. Jan Gralla is Global PI of STAR and Swift Direct (Medtronic), consultancy, and CEC member of the Promise Study (Penumbra), consultancy. The submitted work is not related to these agreements.

### Authors' Contributions

Anelia Dietmann, treating physician, contributed to idea, manuscript preparation, and interpretation of data. Kety Wha-Vei Hsieh, treating physician, contributed to critical revision of manuscript and figure. Andrea M. Humm, treating physician, contributed to critical revision of manuscript. Claudio L. Bassetti, supervising physician, contributed to critical revision of manuscript. Urs Fischer, treating and supervising physician, contributed to critical revision of manuscript and interpretation of data. Jan Gralla, treating physician, contributed to critical revision of manuscript, interpretation of data, and figure.

### References

- [1] W. Hacke, M. Kaste, E. Bluhmki et al., "Thrombolysis with alteplase 3 to 4.5 hours after acute ischemic stroke," *The New England Journal of Medicine*, vol. 359, no. 13, pp. 1317–1329, 2008.
- [2] C. H. Riedel, P. Zimmermann, U. Jensen-Kondering, R. Stingele, G. Deuschl, and O. Jansen, "The importance of size: successful recanalization by intravenous thrombolysis in acute

anterior stroke depends on thrombus length,” *Stroke*, vol. 42, no. 6, pp. 1775–1777, 2011.

- [3] M. Goyal, B. K. Menon, W. H. van Zwam et al., “Endovascular thrombectomy after large-vessel ischaemic stroke: a meta-analysis of individual patient data from five randomised trials,” *The Lancet (London, England)*, vol. 387, no. 10029, pp. 1723–1731, 2016.
- [4] M. G. Lansberg, M. Straka, S. Kemp et al., “MRI profile and response to endovascular reperfusion after stroke (DEFUSE 2): a prospective cohort study,” *The Lancet Neurology*, vol. 11, no. 10, pp. 860–867, 2012.
- [5] T. G. Jovin, A. Chamorro, E. Cobo et al., “Thrombectomy within 8 hours after symptom onset in ischemic stroke,” *The New England Journal of Medicine*, vol. 372, no. 24, pp. 2296–2306, 2015.
- [6] N. Wahlgren, T. Moreira, P. Michel et al., “Mechanical thrombectomy in acute ischemic stroke: consensus statement by ESO-karolinska stroke update 2014/2015, supported by ESO, ESMINT, ESNR and EAN,” *International Journal of Stroke*, vol. 11, no. 1, pp. 134–147, 2016.
- [7] K. Nedeltchev, B. Schwegler, T. Haefeli et al., “Outcome of stroke with mild or rapidly improving symptoms,” *Stroke*, vol. 38, no. 9, pp. 2531–2535, 2007.
- [8] T. G. Jovin and R. G. Nogueira for the DAWN investigators, “Dawn in full daylight (DWI or CTP Assessment with clinical mismatch in the triage of wake up and late presenting strokes undergoing neurointervention),” 2017.
- [9] A. C. Flint, G. R. Duckwiler, R. F. Budzik, D. S. Liebeskind, and W. S. Smith, “Mechanical thrombectomy of intracranial internal carotid occlusion: pooled results of the MERCI and multi MERCI part I trials,” *Stroke*, vol. 38, no. 4, pp. 1274–1280, 2007.