

A Rare Case of Simultaneous Acute Bilateral Quadriceps Tendon Rupture and Unilateral Achilles Tendon Rupture

Wei Yee Leong¹, Daniel Gheorghiu¹, Janardhan Rao¹

What to Learn from this Article?

Rare presentation of simultaneous multiple tendon rupture in a healthy adult; approach to diagnosis and management.

Abstract

Introduction: There have been multiple reported cases of bilateral quadriceps tendon ruptures (QTR) in the literature. These injuries frequently associated with delayed diagnosis, which results in delayed surgical treatment. In very unusual cases, bilateral QTRs can be associated with other simultaneous tendon ruptures.

Case Report: We present a rare case of bilateral QTR with a simultaneous Achilles Tendon Rupture involving a 31 years old Caucasian man who is a semi-professional body builder taking anabolic steroids. To date bilateral QTR with additional TA rupture has only been reported once in the literature and to our knowledge this is the first reported case of bilateral QTR and simultaneous TA rupture in a young, fit and healthy individual.

Conclusion: The diagnosis of bilateral QTR alone can sometimes be challenging and the possibility of even further tendon injuries should be carefully assessed. A delay in diagnosis could result in delay in treatment and potentially worse outcome for the patient.

Keywords: Quadriceps tendon rupture; Achilles tendon rupture; Bilateral

Author's Photo Gallery



Dr. Wei Yee Leong



Dr. Janardhan Rao

Introduction

There have been multiple reported cases of bilateral quadriceps tendon ruptures (QTR) in the literature. The diagnosis of bilateral QTR can sometimes be challenging and the possibility of any further tendon injuries should be carefully assessed [1,2]. To date bilateral QTR with additional TA rupture has only been reported once in the literature and to our knowledge this is the first reported case of bilateral QTR and simultaneous TA rupture in a young, fit and healthy individual.[3]

Case Report

A 31 years old male patient attended the Accident and Emergency department after he had fallen directly onto both knees the day before. He was allegedly assaulted and tripped when he was running to safety. The patient had no past medical history. He was a keen bodybuilder who competed at a semi-professional level. His drug history included current use of anabolic steroids. He complained of pain in both knees and examination revealed effusion and pain over bilateral quadriceps tendons. There was a tender palpable suprapatellar gap on the left and to a lesser extent on the right side. There were bilateral lack of active extension and the patient was not able to straight leg raise bilaterally. Plain radiographs of both knees did not show any bony injury. (Figure 1 and 2)

¹Countess of Chester NHS Foundation Trust
United Kingdom

Address of Correspondence

32, Gilbert House, 2, Elmira Way, Salford Quays
United Kingdom - M5 3DE
E-mail- justinleong@doctors.org.uk

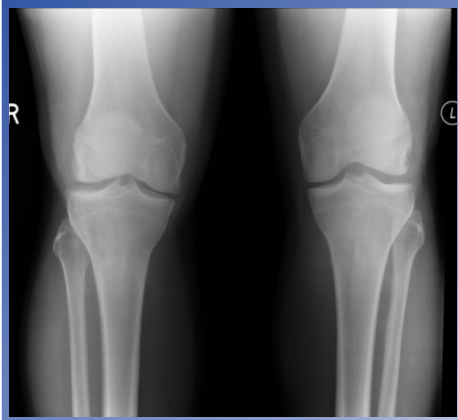

Fig 1: AP radiographs of the knees



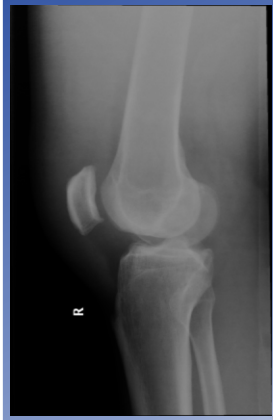

Fig 2: Lateral radiographs of both knees

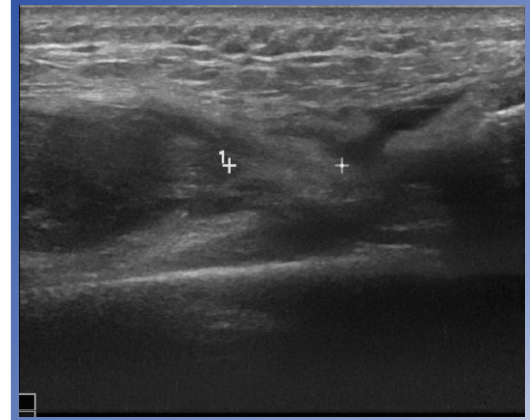

Fig 3 : Ultrasound scan confirming left quadriceps tendon rupture

The clinical diagnosis of bilateral quadriceps tendon rupture was confirmed by urgent ultrasonography and the patient was admitted for surgical repair the next day. (Fig 3 and 4) The patient did not complain of any other symptoms at the time. Intraoperative findings consisted of a musculo-tendinous junction tear on the right and an insertional tear of the quadriceps tendon on the left which were surgically repaired with sutures and suture anchors respectively. The patient was discharged the following day after an uneventful postoperative recovery. Both knees were immobilised in extension splints and the patient was allowed to fully weight bear with the support of crutches.

At the first follow up appointment the patient admitted to non compliance to the post operative plan of strict immobilisation and he had taken the splints off to see whether he could move his knees on numerous occasions over the last two weeks. Furthermore he mentioned pain in his left calf, which he apparently recognised on the day of discharge from Hospital. He left this unreported to any member of the medical staff for two weeks. Calf squeeze test as described by Simmonds revealed no plantar flexion

of the foot on compressing the calf muscles.[4]

An urgent Ultrasound scan of the left TA was organised and confirmed a TA rupture. (Fig 5) The patient declined admission to the Hospital and the left leg was immobilised in an extended above knee equinus cast. The bilateral quadriceps tendon repairs were found to be intact. The patient did not attend the urgent follow up appointment after the ultrasound scan confirming a TA rupture, but only re-presented six weeks later. Direct surgical tendon repair was not attempted due to tendon retraction. The patient therefore underwent reconstructive surgery of his left TA as a delayed procedure.

Discussion

There have been more than a hundred cases of bilateral simultaneous quadriceps tendon ruptures reported in the literature. [1] This condition is often misdiagnosed as other pathology. QTR commonly occurs as a result of rapid, eccentric contraction of the muscle with a planted foot and knee partially flexed. Patients with bilateral QTR are more likely to present with some predisposing risk factors.[1,6-8] Younger patients are more likely to have

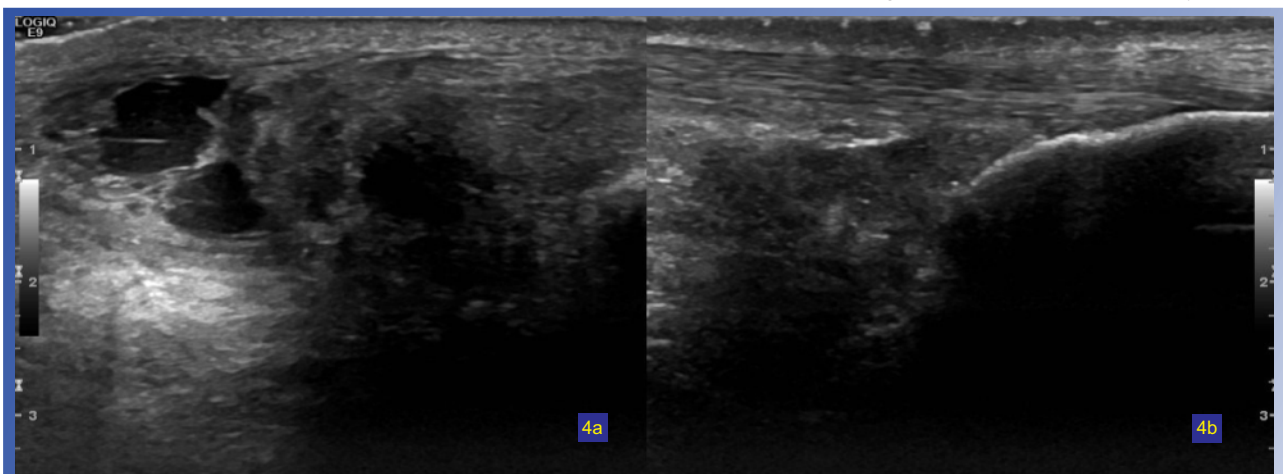

Fig 4 : : Ultrasound Scan confirming right quadriceps tendon rupture

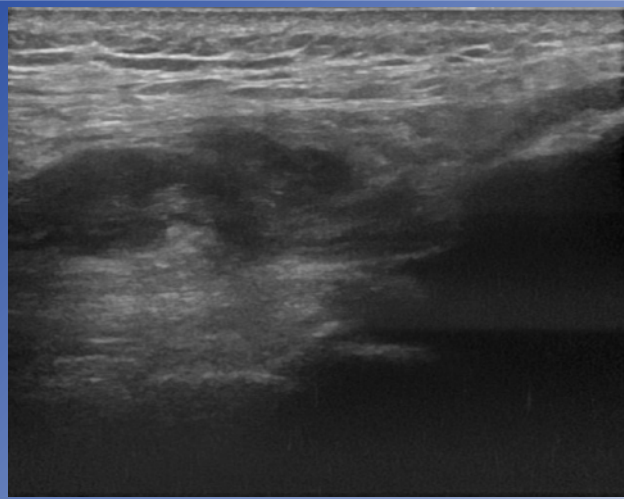

Fig 5: Ultrasound scan confirming left achilles tendon rupture

one or more risk factors, whereas older patients are more likely to be obese or hypertensive.[5]

Clinical examination reveals classically the triads of symptoms of acute painful knee swelling, functional loss and a palpable suprapatellar gap.[1] Plain radiographs, ultrasound and magnetic resonance imaging are further diagnostic tools which can help the clinician to establish the diagnosis.[9] Despite this bilateral QTR is commonly missed and delay in establishing the diagnosis is not uncommon.[10]

Neubauer et al [1] showed a delay in diagnosis in 96.4% of the patients. There was delay of more than 2 weeks in 51.9% of these patients and delay of more than 3 months in 33.3% of patients. Delay in diagnosis or misdiagnosis can be due to inconsistent clinical signs and symptoms. Patients have been investigated for various different possible pathologies and an initial misdiagnosis was made. This included Guillain-Barre syndrome, stroke, neurologic condition, disc prolapsed and psychiatric disease.[11-13]

Acute Achilles tendon ruptures are also associated with a high incidence of misdiagnosis and values between 20 – 30 % are mentioned in the literature.[13,14] Although the diagnosis of TA rupture is not difficult and almost solely based on the history and clinical findings, misdiagnosis can be the result of inconsistency of clinical findings and the insignificance of presenting symptoms, but also due to failure of the patient to seek medical care following injury.[15]

A literature search on the OVID database including the keywords: “Quadriceps tendon”, “Achilles tendon”, “Rupture”, “simultaneous”, and “bilateral” identified only one report of simultaneous bilateral avulsion of the quadriceps and Achilles tendons in 1 limb and of the

patellar tendon in the other. This patient had previous bilateral nephrectomies performed, was on chronic haemodialysis and underwent a parathyroidectomy six days after sustaining the tendon ruptures.[2]

To our knowledge this is the first reported case of bilateral QTR and simultaneous TA rupture in a young, fit and healthy individual with the only risk factor being the use of oral anabolic steroids. Tendon ruptures commonly occur amongst the athletes as a result of overuse inflammation and partial tears within the tendons, which predispose to failure. However, pathogenesis of tendon ruptures in patients on anabolic steroids differs from regular failures. Anabolic steroid usage results in reduction of collagen cross-linkage in musculo-tendinous units thereby reducing the ultimate threshold for failure of the tendon. [16-17]

Overall, early surgical treatment does result in satisfactory functional outcome for patients. Neubauer et al in their meta-analysis of bilateral QTR identified that any patients who were operated on after 2 weeks following injuries has a lower percentage of success rate in achieving full recovery. [1] Scuderi et al in their series of 20 patients with quadriceps tendon rupture also identified the benefits of early repair. [18] Hence, it is advisable that these patients be operated on within 2 weeks of onset of injuries. This made prompt diagnosis of the condition crucial in determining final outcome of these patients.

Conclusion

The rarity of bilateral quadriceps or Achilles tendon ruptures makes the diagnosis difficult. The combination of both makes it even more challenging. The diagnosis of bilateral quadriceps tendon injuries should therefore lead to a high clinical suspicion of further tendon injuries, even if the patient do not report any symptoms.

Clinical Message

The diagnosis of multiple tendon injuries could be challenging. Although rare, patients should be assessed thoroughly with good complete history taking and clinical examination. This will ensure prompt diagnosis and treatment in these patients.

References

1. Neubauer T, Wagner M, Potschka T. Bilateral, simultaneous rupture of the quadriceps tendon: a diagnostic pitfall? Report of three cases and meta-analysis of the literature. *Knee Sur Sports Traumatol Arthrosc* 2007;15(1):43-53.

2. Li PLS (1994) Acute bilateral rupture of the quadriceps tendon—an obvious diagnosis? *Injury* 25:191–192.
3. Fery A, Sommelet J, Schmitt D, Lipp B. Simultaneous bilateral avulsion of the quadriceps and Achilles tendons in 1 limb and of the patellar tendon in the other in a hyperparathyroid patient on chronic hemodialysis. *Revue de Chirurgie Orthopedique et Reparatrice de l Appareil Moteur*. 64(2):175–81, 1978 Mar.
4. SIMMONDS FA. The diagnosis of the ruptured Achilles tendon. *Practitioner*. 1957 Jul;179(1069):56–8.
5. Ganesan SK, Jeer C. Bilateral Quadriceps tendon rupture. Not always traumatic? A case report. *The internet Journal of orthopaedic surgery*. 2006 Volume 3 Number 1.
6. Chua SY, Chang HC. Bilateral spontaneous rupture of the quadriceps tendon as an initial presentation of alkaptonuria—a case report. *Knee*. 2006; 13(5):408–410.
7. Kapoor S, Agrawal M, Jain V, Jain B. Spontaneous, simultaneous, bilateral quadriceps tendon rupture in a 16-year-old girl with severe osteomalacia. *Injury Extra*. 2006; 37(7):267–271.
8. M Shah, N Jooma. Simultaneous bilateral quadriceps tendon rupture while playing basketball. *Br J Sports Med* 2002;36:152–153.
9. Geisl H (1983) Bilateral, simultaneous, spontaneous and subcutaneous rupture of the quadriceps tendon. *Aktuelle Traumatologie* 13:201–204.
10. MacEachern AG, Plewis JL (1984) Bilateral simultaneous spontaneous rupture of the quadriceps tendons. *J Bone Joint Surg Br* 66-B:81–83.
11. Sagiv P, Gepstein R, Amdur B, Hallel T (1989) Bilateral spontaneous rupture of the quadriceps tendon misdiagnosed as a "neurological condition" *J Am Geriatr Soc* 37:750–752.
12. Wick M, Muller EJ, Ekkernkamp A, Muhr G (1997) Misdiagnosis of a late simultaneous and bilateral rupture of the quadriceps tendon. *Unfallchirurg* 100:320–323.
13. Copeland S Rupture of the Achilles tendon: a new clinical test. *Annals of the Royal College of Surgeons of England* 72: 270–271, 1990.
14. Scheller AD, Kasser JR, Quigley TB. Tendon injuries about the ankle. *Orthop Clin North Am* 1980;11:801–11.
15. Popovic N, Lemaire R. Diagnosis and treatment of acute ruptures of the Achilles tendon. *Current concepts review*. *Acta Orthop Belg*. 1999 Dec; 65(4):458–71.
16. Lewis AC, Purushotham B, Power DM. Bilateral Simultaneous Quadriceps Tendon Rupture in a Bodybuilder. *Orthopedics*. 2005 July; Vol28:7.
17. Kannus P, Natri A. Etiology and pathophysiology of tendon ruptures in sports. *Scand J Med Sci Sports* 1997 Apr;7(2):107–12.
18. Scuderi C. Rupture of the quadriceps tendon: study of twenty tendon ruptures. *Am J Surg*. 1958;95:626–634.

Conflict of Interest: Nil
Source of Support: None

How to Cite this Article:

Leong WY, Gheorghiu D, Rao J - A Rare Case of Simultaneous Acute Bilateral Quadriceps Tendon Rupture and Unilateral Achilles Tendon Rupture. *Journal of Orthopaedic Case Reports* 2013 July-Sep;3(3):22-25