

Case Report

Onset of Celiac Disease after Treatment of Chronic Hepatitis C with Interferon Based Triple Therapy

Amandeep Singh,^{1,2} Nayere Zaeri,¹ and Immanuel K. Ho^{1,3}

¹Crozer Chester Medical Center, One Medical Center Boulevard, Upland, PA 19018, USA

²Cleveland Clinic Foundation, 9500 Euclid Avenue, Cleveland, OH 44195, USA

³Division of Gastroenterology, Pennsylvania Hospital, 230 W. Washington Square, 4th Floor, Philadelphia, PA 19106, USA

Correspondence should be addressed to Amandeep Singh; bansraoaman@yahoo.com

Received 23 July 2015; Revised 27 October 2015; Accepted 3 November 2015

Academic Editor: Ivan Gentile

Copyright © 2015 Amandeep Singh et al. This is an open access article distributed under the Creative Commons Attribution License, which permits unrestricted use, distribution, and reproduction in any medium, provided the original work is properly cited.

Background. Patients treated with interferon (IFN) based therapies may develop exacerbation of autoimmune disease. We herein present the case of a 53-year-old female patient who developed celiac disease (CD) as a result of triple therapy (interferon, ribavirin, and boceprevir) for chronic HCV. **Case.** 53-year-old Caucasian female with past medical history of IV drug abuse was referred for abnormal LFTs. Laboratory data showed HCV RNA of 4,515,392 IU/mL, HCV genotype 1a, with normal LFTs. She was treated with 4 weeks of pegylated interferon alfa-2a plus ribavirin, followed by triple therapy using boceprevir for a total of 28 weeks. Approximately 4 weeks after initiation of triple therapy patient developed loose nonbloody bowel movements and was also found to have anemia. Biopsies from first and second portions of the duodenum were consistent with CD. The patient was treated with a gluten-free diet. Her intestinal symptoms improved and the hemoglobin returned to normal. **Conclusion.** Chronic HCV patients being treated with interferon alfa can develop celiac disease during or after therapy. For patients with positive autoantibodies, all-oral-IFN-free regimens should be considered. Celiac disease should be considered in patients who develop CD-like symptoms while on and shortly after cessation of interferon alfa therapy.

1. Introduction

Chronic hepatitis C (HCV) is one of the most common causes for liver transplantation. There are at least 5.2 million persons living with chronic HCV in the United States today [1]. The standard of care for treatment of chronic HCV genotype 1 infection before the approval of newer interferon-free regimens was a triple combination regimen therapy involving pegylated interferon alfa, ribavirin, and a NS3/4A protease inhibitor (boceprevir, telaprevir, and simeprevir) or a nucleotide analogue NS5B polymerase inhibitor (sofosbuvir) or peginterferon and ribavirin alone. Some patients may develop autoimmune side effects related to underlying disorders while on interferon treatment [2]. We herein present a case of a 53-year-old female who was started on triple therapy (interferon, ribavirin, and boceprevir) for HCV and subsequently developed celiac disease (CD) as a result of therapy.

2. Case Description

C. K., a 53-year-old Caucasian female, was referred by her primary care physician for abnormal liver function tests. She was first diagnosed with HCV exposure in 2005 with genotype 3a and had undergone pegylated interferon monotherapy weekly for six months. She achieved end of treatment response. Subsequently, she continued to use intravenous drugs. On presentation to our clinic on 05/04/2011, patient was found to have reinfection with genotype 1a with an HCV viral load of 29,000 IU/mL. She had no nausea, vomiting, heartburn, abdominal pain, or dysphagia. She had lost some weight but she was dieting. She denied any intravenous drug and alcohol use in last 3 years.

Her past medical history was notable for methicillin resistant staphylococcus aureus (MRSA) endocarditis, vertebral osteomyelitis, hyperlipidemia, diverticulosis, and *Helicobacter pylori* gastritis. There was no family history of celiac

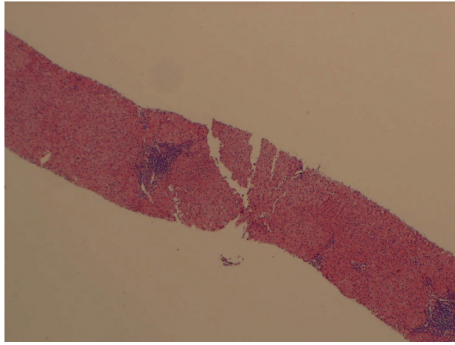

FIGURE 1: Liver biopsy showing grade 2 inflammation activity and stage 1 fibrosis.

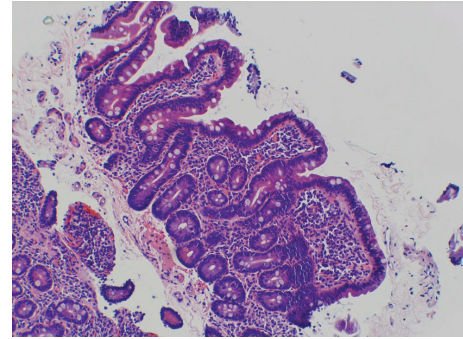

FIGURE 2: Duodenal biopsy showing mild villous blunting, crypt hyperplasia, and intraepithelial lymphocytes characteristic of celiac disease.

disease, type 1 diabetes or any other autoimmune diseases. She is a former smoker. Her medications included butalbital/acetaminophen/caffeine, simvastatin, and esomeprazole.

Initial physical examination showed temperature of 98.2°F, pulse of 72 beats/minute, BP of 116/70 mm/Hg, and weight of 146 pounds. Physical examination was normal “without stigmata of liver disease or malnutrition and so forth.”

Laboratory data on initial visit showed normal complete blood count (CBC), complete metabolic profile (CMP), and iron studies. Pt was found to have HCV viral load of 4,515,392 IU/ml and genotype 1a. Other causes of liver disease including hepatitis B, autoimmune hepatitis, Wilson disease, and HIV were ruled out. The patient underwent a liver biopsy which showed Metavir grade 2 inflammatory activity and stage 1 fibrosis (Figure 1).

Colonoscopy was also done on 6/25/2008 at different facility, which did not show any polyps but showed diverticular disease of descending colon and sigmoid colon. The patient underwent upper gastrointestinal endoscopy (EGD) done on 10/7/2009 which was unremarkable.

Treatment was initiated on dual therapy with pegylated interferon alfa-2a at 180 μ g subcutaneous weekly plus ribavirin 600 mg orally twice per day for a 4-week lead-in phase, followed by triple therapy using boceprevir (BOC) 800 mg orally three times per day for total of 28 weeks. HCV viral loads which were collected at weeks 4, 8, 12, 21, and 24 were undetectable by polymerase chain reaction. During treatment, the patient developed neutropenia and anemia, which were treated with pegfilgrastim and darbepoetin alfa.

Approximately 4 weeks after initiation of triple therapy the patient developed loose nonbloody bowel movements, which was not reported at the time. She experienced nausea and decreased appetite but no vomiting or abdominal pain. Occasionally she felt bloated. There was no fever, chills, or skin rash.

Three months following cessation of treatment the patient complained of ongoing weakness and dyspnea on exertion which had begun after the initiation of therapy but which had not resolved completely. She had ten-pound weight loss during treatment which persisted, but she also now

admitted to having 5-6 watery loose bowel movements for the preceding five months. Repeat CBC showed low hemoglobin of 10.7 g/dL (baseline 14 g/dL). The patient failed to give stool samples for analysis. She underwent an EGD and colonoscopy. During EGD, mucosa in the stomach and second and third part of duodenum appeared normal but biopsies from second portion of the duodenum revealed mild villous blunting, mild crypt hyperplasia, and minimal intraepithelial lymphocytes consistent with CD (Figure 2). The tissue transglutaminase IgA was 85 U/mL. The patient was started on gluten-free diet. Her intestinal symptoms improved and the hemoglobin returned to normal.

3. Discussion

Development of CD has been reported in patients with chronic hepatitis C [3, 4] and CD activation after the initiation of interferon alfa has also been described [5–8]. There are studies which deny any clear association or increased prevalence of CD in patients with HCV [9–11] but, on the contrary there are studies to support the increased prevalence of celiac autoantibodies in patients with chronic hepatitis C and risk of activation of silent CD during interferon treatment [7, 8].

Autoimmune side effects including hyperthyroidism, hypothyroidism, diabetes mellitus, interstitial pneumonitis, autoimmune thrombocytopenic purpura, hemolytic anemia, rheumatoid arthritis, and systemic lupus erythematosus have all been reported to exacerbate or develop during interferon therapy [2].

CD is an autoimmune disease prevalent in Caucasians of European descent (1:200–300) and is mediated by CD4 lymphocytes in response to ingested gluten in genetically predisposed individuals. Gamma interferon production, stimulated by gluten, activates CD4 lymphocytes in lamina propria of small intestine mucosa resulting in intestinal mucosa damage with villous atrophy, crypts hyperplasia; with mucosa infiltration with CD3⁺ lymphocytes [6]. CD may present in various clinical modes such as potential, latent, silent, atypical, and classical modes.

Interferon alfa and ribavirin treatment for chronic HCV may unmask the symptoms of celiac disease [5–8]. However,

diarrhea, the hallmark symptom of celiac disease, may also occur as a result of IFN- α therapy [12]. Interferon use has the potential to exacerbate autoimmune disease either by direct effects on tissues or through its effect on the immune system by altering lymphocyte population and the profile of cytokine production. While interferon α acts in differentiation of T helper (Th) 2 cells to Th1 cells and improve T-cell and natural killer cell cytotoxicity [6], ribavirin promotes a Th1 cytokine-mediated immune response, suppressing Th2 response [13]. Similarly, gluten induced activation of lamina propria Th1 cells followed by secretion of IFN γ is an important pathogenic mechanism in CD [14]. Thus one might speculate that Th1/Th2 imbalance may play a role in the activation of CD in some patients. Our patient was on boceprevir (BOC), along with IFN and ribavirin.

This is a case of patient manifesting celiac disease on and after treatment with interferon based triple regimen. Whether BOC has additive effects on IFN-ribavirin is unknown. Our experience with this case raises again the important question of whether CD screening should be performed prior to initiation of interferon based therapy for chronic hepatitis C [15]. Although screening for celiac disease before initiation of interferon therapy has been suggested [16, 17], current screening recommendations for celiac disease are targeted towards pediatric and adult patients already diagnosed with certain autoimmune diseases (including autoimmune thyroid disease, autoimmune liver disease, primary biliary cirrhosis, and type 1 diabetes mellitus) [18, 19]. Screening for CD in the setting of HCV treatment with interferon has not yet been recommended. Patients with positive autoantibodies require careful consideration of IFN-free regimens. If IFN-free regimens are not available there should be a low threshold for obtaining tissue transglutaminase IgA from patients if diarrhea, weight loss, or anemia developed while on or after the use the interferon therapy and if the suspicion of CD is high, intestinal biopsy should be pursued even if serologies are negative and a gluten-free diet must be started preemptively.

4. Conclusion

Chronic HCV patients being treated with interferon α can develop celiac disease during or after therapy. For patients with positive autoantibodies, all-oral-IFN-free regimens should be considered. Celiac disease should be considered in patients who develop CD-like symptoms while on and shortly after cessation of interferon α therapy.

Consent

No informed consent was required for case report. All identifying patient information is removed to protect patient privacy.

Conflict of Interests

The authors certify that the information provided in the case report is accurate and references are taken from published literature. There is no financial support of any kind from

any source. The authors declare that there is no conflict of interests regarding the publication of this paper.

Authors' Contribution

Amandeep Singh, primary author/guarantor, was responsible for data collection, literature search, and writing of case report.

References

- [1] E. Chak, A. H. Talal, K. E. Sherman, E. R. Schiff, and S. Saab, "Hepatitis C virus infection in USA: an estimate of true prevalence," *Liver International*, vol. 31, no. 8, pp. 1090–1101, 2011.
- [2] F. L. Dumoulin, L. Leifeld, T. Sauerbruch, and U. Spengler, "Autoimmunity induced by interferon- α therapy for chronic viral hepatitis," *Biomedicine and Pharmacotherapy*, vol. 53, no. 5-6, pp. 242–254, 1999.
- [3] K. D. Fine, F. Ogunji, Y. Saloum, S. Beharry, J. Crippin, and J. Weinstein, "Celiac sprue: another autoimmune syndrome associated with hepatitis C," *The American Journal of Gastroenterology*, vol. 96, no. 1, pp. 138–145, 2001.
- [4] A. Teml and H. Vogelsang, "Re: celiac sprue: another autoimmune syndrome associated with hepatitis C," *American Journal of Gastroenterology*, vol. 96, no. 8, pp. 2522–2523, 2001.
- [5] E. V. Martins Jr. and A. K. Gaburri, "Celiac disease onset after pegylated interferon and ribavirin treatment of chronic hepatitis C," *Arquivos de Gastroenterologia*, vol. 41, no. 2, pp. 132–133, 2004.
- [6] L. E. Adinolfi, E. D. Mangoni, and A. Andreana, "Interferon and ribavirin treatment for chronic hepatitis C may activate celiac disease," *American Journal of Gastroenterology*, vol. 96, no. 2, pp. 607–608, 2001.
- [7] E. Durante-Mangoni, P. Iardino, M. Resse et al., "Silent celiac disease in chronic hepatitis C: impact of interferon treatment on the disease onset and clinical outcome," *Journal of Clinical Gastroenterology*, vol. 38, no. 10, pp. 901–905, 2004.
- [8] J. L. Narciso-Schiavon and L. D. L. Schiavon, "Autoantibodies in chronic hepatitis C: a clinical perspective," *World Journal of Hepatology*, vol. 7, no. 8, pp. 1074–1085, 2015.
- [9] L. Hernandez, T. C. Johnson, A. J. Naiyer et al., "Chronic hepatitis C virus and celiac disease, is there an association?" *Digestive Diseases and Sciences*, vol. 53, no. 1, pp. 256–261, 2008.
- [10] T. Thevenot, J. Denis, V. Jouannaud et al., "Coeliac disease in chronic hepatitis C: a French multicentre prospective study," *Alimentary Pharmacology and Therapeutics*, vol. 26, no. 9, pp. 1209–1216, 2007.
- [11] T. Thevenot, A. Boruchowicz, J. Henrion, B. Nalet, and H. Moin-drot, "Celiac disease is not associated with chronic hepatitis C," *Digestive Diseases and Sciences*, vol. 52, no. 5, pp. 1310–1312, 2007.
- [12] G. Dusheiko, "Side effects of alpha interferon in chronic hepatitis C," *Hepatology*, vol. 26, no. 3, pp. 112S–121S, 1997.
- [13] R. C. Tam, B. Pai, J. Bard et al., "Ribavirin polarizes human T cell responses towards a Type 1 cytokine profile," *Journal of Hepatology*, vol. 30, no. 3, pp. 376–382, 1999.
- [14] D. Schuppan, "Current concepts of celiac disease pathogenesis," *Gastroenterology*, vol. 119, no. 1, pp. 234–242, 2000.
- [15] M. P. Manns, J. McCone, M. N. Davis et al., "Overall safety profile of boceprevir plus peginterferon α -2b and ribavirin

- in patients with chronic hepatitis C genotype 1: a combined analysis of 3 phase 2/3 clinical trials,” *Liver International*, vol. 34, no. 5, pp. 707–719, 2014.
- [16] M. R. Nejad and S. M. Alavian, “Should routine screening for celiac disease be considered before starting interferon/ribavirin treatment in patients affected by chronic hepatitis C or not?” *Bratislavské lekárske listy*, vol. 113, no. 4, article 251, 2012.
- [17] G. Casella, M. T. Bardella, D. Perego, and V. Baldini, “Should routine screening for coeliac disease be considered before starting interferon/ribavirin treatment in patients affected by chronic hepatitis C?” *European Journal of Gastroenterology & Hepatology*, vol. 16, no. 4, p. 429, 2004.
- [18] S. Aggarwal, B. Lebwohl, and P. H. R. Green, “Screening for celiac disease in average-risk and high-risk populations,” *Therapeutic Advances in Gastroenterology*, vol. 5, no. 1, pp. 37–47, 2012.
- [19] A. Rubio-Tapia, I. D. Hill, C. P. Kelly, A. H. Calderwood, and J. A. Murray, “ACG clinical guidelines: diagnosis and management of celiac disease,” *The American Journal of Gastroenterology*, vol. 108, no. 5, pp. 656–676, 2013.