

Case Report

Subconjunctival and Orbital Silicone Oil Granuloma (Siliconoma) Complicating Intravitreal Silicone Oil Tamponade

Jung Hye Lee,¹ Yoon-Duck Kim,² Kyung In Woo,² and Mingui Kong²

¹ Department of Ophthalmology, Kim's Eye Hospital, Myung-Gok Eye Research Institute, College of Medicine, Konyang University, Seoul 150-034, Republic of Korea

² Department of Ophthalmology, Samsung Medical Center, Sungkyunkwan University School of Medicine, 50 Irwon-dong, Gangnam-gu, Seoul 135-710, Republic of Korea

Correspondence should be addressed to Yoon-Duck Kim; ydkimoph@skku.edu

Received 19 November 2013; Accepted 6 February 2014; Published 24 April 2014

Academic Editors: J. F. Arevalo, M. S. Chen, M. Kamei, and C.-H. Yang

Copyright © 2014 Jung Hye Lee et al. This is an open access article distributed under the Creative Commons Attribution License, which permits unrestricted use, distribution, and reproduction in any medium, provided the original work is properly cited.

A 30-year-old male, who underwent previous pars plana vitrectomy and silicone oil tamponade due to endogenous endophthalmitis originated from Klebsiella liver abscess, was referred for evisceration. At 2 months after vitrectomy with silicon oil tamponade, conjunctival chemosis and ocular pain were aggravated. Diffuse eyelid swelling and large subconjunctival mass with lipid droplets were noted. On MRI examination, subconjunctival mass and intra- and extraconal orbital mass around superior rectus muscle were observed. Excision of subconjunctival and orbital mass was performed. Histopathologic examination showed multiple silicone oil vacuoles surrounded by foreign body giant cells and fibrosis, which confirmed silicone oil granuloma. In a patient with suspicious melting sclera in diseases such as endophthalmitis, large silicone oil granuloma may be complicated in a rapid fashion after intravitreal silicone oil tamponade due to silicone oil leakage.

1. Introduction

Silicone oil has been widely used for decades in complex vitreoretinal surgeries. Although it has been known to be inert material, a number of complications such as cataract, glaucoma, and retinal toxicity have been reported [1]. However, there are few extraocular complications associated with silicone oil leakage following retinal surgery with silicone oil tamponade [2–4].

To our knowledge, there have been no previous reports of early onset of large granuloma caused by extraocular migration of intravitreal silicone oil. We report subconjunctival and orbital silicone oil granuloma that resulted from the leakage of intravitreal silicone oil in a patient with endogenous endophthalmitis.

2. Case Report

A 30-year-old male suddenly developed left eyeball pain and visual loss with fever and chilling sensation. He was diagnosed as endogenous Klebsiella endophthalmitis that

originated from liver abscess. He underwent pars plana vitrectomy and silicone oil tamponade (Oxane 5700, Bausch & Lomb, Waterford, Ireland, UK) in the left eye for severe endogenous endophthalmitis. The infection had been calmed down after the surgery until the eyelid swelling and chemosis were aggravated at 2 months postoperatively. He was referred to oculoplastic clinic for evisceration under the impression of uncontrolled endophthalmitis.

On ophthalmologic examination, he had no light perception in the left eye. The intraocular pressure was 14 mmHg in the right eye and 9 mmHg in the left eye. And left upper eyelid showed diffuse swelling and redness with complete ptosis (Figure 1(a)). Large upper subconjunctival mass was covering the cornea, in which underlying multiple small transparent lipid droplets were observed under slit lamp examination (Figure 1(b)). Cornea was clear and dense fibrotic membranous tissues were noted in anterior chamber.

Orbital magnetic resonance image (MRI) examination showed shrinkage of the eyeball and large subconjunctival and orbital mass. The mass was located in superior part of

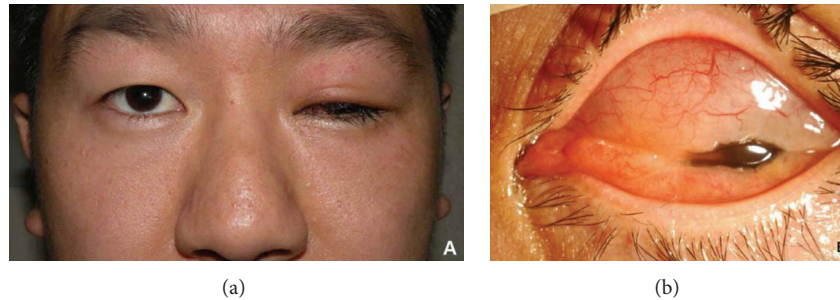

FIGURE 1: Clinical photographs at presentation. (a) Left upper eyelid shows diffuse erythematous swelling with complete ptosis. (b) Upper bulbar subconjunctival mass with underlying multiple small transparent lipid droplets of silicone oil.

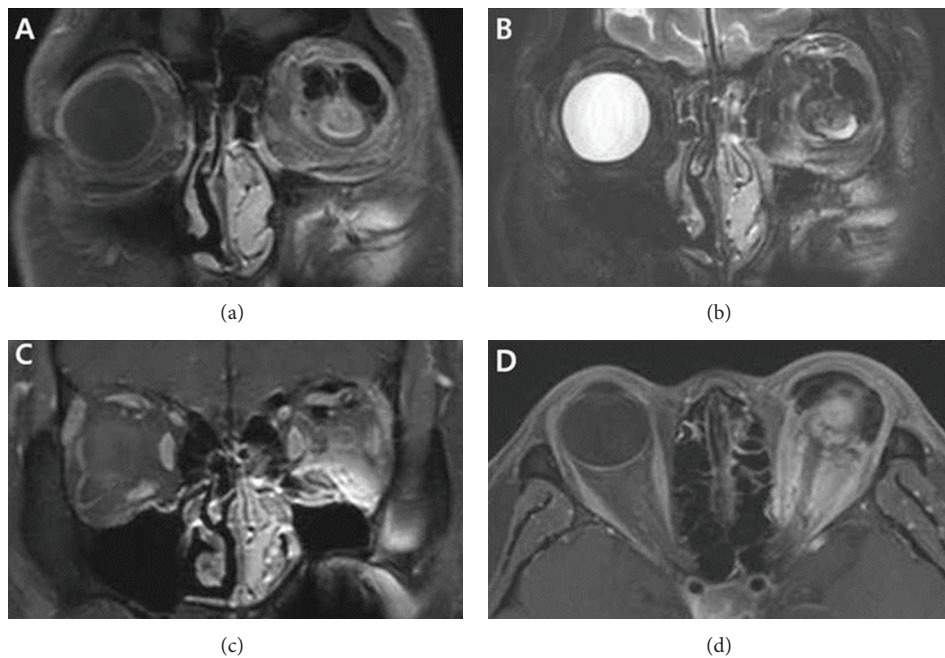

FIGURE 2: Magnetic resonance image (MRI). (a), (b) T1- and T2-weighted images reveal a large septate cystic mass in subconjunctival and orbital space with low signal intensity. (c), (d) The mass is located in the superior orbit accompanied by inflammatory reaction showing heterogenous enhancement in Gd-enhanced T1-weighted images.

the orbit between levator muscle and eyeball, surrounding superior rectus muscle. It demonstrated septate cystic form with low signal intensity in T1- and T2-weighted image and heterogenous enhancement in Gd-enhanced image (Figure 2).

The authors performed excision of subconjunctival and orbital mass. Large subconjunctival mass was observed under the entire upper bulbar conjunctiva. The conjunctiva was separated from the underlying mass by blunt dissection. Granulomatous mass was removed (Figure 3(a)) and the remaining silicone oil surrounding superior rectus muscle was squeezed with cotton tips. Silicone oil itself was visible around the eyeball. The melted sclera was noted at 1 o'clock around the equator of eyeball which was already healed and underlying brownish uveal tissue was visible (Figure 3(b)).

Histopathology revealed silicone oil globules with inflammatory cellular infiltration. Multiple small and large lipid

droplets (silicone oil) surrounded by foreign body giant cells were noted (Figures 3(c) and 3(d)). The fibrosis was less prominent compared with previous siliconomas formed in breast or other parts of body.

At 6 months after the surgery, the patient showed no evidence of recurrence. The patient was comfortable with no pain and showed good cosmesis wearing the prosthesis.

3. Discussion

Silicone oil is an established tamponade in treating complex vitreoretinal diseases such as retinal detachments, proliferative diabetic retinopathy associated with tractional retinal detachment [5]. It is also primarily used in eyes with severe trauma or acute endophthalmitis to stabilize the retina and inhibit the proliferative activity [6]. Intravitreal silicone oil is intended to be removed after several weeks to months

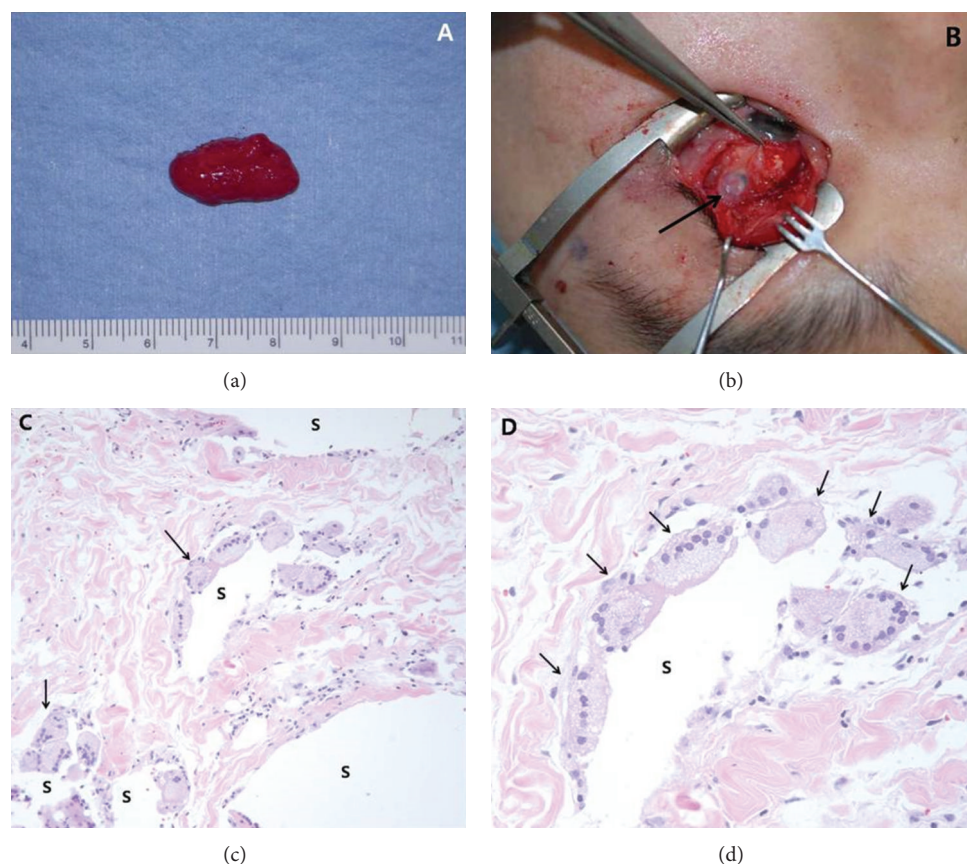

FIGURE 3: Excision of silicone oil granuloma and histopathology of excised mass. (a) Removed mass which was caused by silicone oil leakage. (b) Melting focus located at 1 o'clock around equator of eyeball which was already healed. Brownish uveal tissue (arrow). (c), (d) Multiple small and large lipid droplets which are silicone oil material (s) surrounded by foreign body giant cells (arrows) with less prominent fibrosis (Hematoxylin and Eosin stain, $\times 200$ and $\times 400$, resp.).

due to its anterior or posterior segment complications and possible extraocular problems such as cataract, glaucoma, corneal decompensation, optic neuropathy, retinal toxicity, or extraocular migration. The presence of extraocular silicone oil is a rare complication of intravitreal silicone oil tamponade. Few reports demonstrated silicone oil migration into the subconjunctival space, eyelid, optic nerve, or brain [2–4, 7, 8]. There have been 3 cases of silicone oil intrusion in the upper eyelid 1, 8, and 19 years after vitreoretinal surgery [2, 8], and Nazemi et al. [4] reported 1 case of subconjunctival silicone oil granuloma leaked through Ahmed glaucoma valve. Srinivasan et al. [9] described 2 cases of episcleral granulomas adjacent to vitrectomy entry sites after silicone oil tamponade. These previous studies usually showed delayed manifestation of extraocular silicone oil from 1 to 19 years. And silicone oil leakage occurred through the sclerotomy sites or transscleral implant.

In the present study, silicone oil granuloma developed rapidly within 2 months through the melted sclera in a patient who underwent silicone oil tamponade for endogenous *Klebsiella* endophthalmitis originated from liver abscess. Endogenous *Klebsiella* endophthalmitis has generally poor prognosis in which most patients result in either no light perception or

evisceration or enucleation [10]. Although it is known that early intervention of vitrectomy with silicone oil tamponade is of much benefit to the vision and the stabilization of retina, sclera could be weakened by rapidly progressing intraocular infection and silicone oil may be leaked to extraocular space. In this patient, the fibrotic response was not severe which implies that the lesion progressed rapidly with the acute inflammatory reaction according to the histopathologic results.

To our knowledge, there have been no previous reports of early onset of silicone oil granuloma which was caused by large amount of silicone oil leakage through the melted sclera. Granulomatous inflammation associated with silicone oil leakage can develop rapidly progressing subconjunctival and orbital mass in patients with weakened sclera. In view of this case, surgeon should be prudent to perform silicone oil tamponade in a patient with suspicious melting sclera such as severe or uncontrolled endophthalmitis.

Disclosure

All authors took part in the work and agreed to the contents of manuscript. This study was conducted in accordance with the tenets of the Declaration of Helsinki.

Conflict of Interests

None of the authors has conflict of interests with the submission.

References

- [1] J. L. Federman and H. D. Schubert, "Complications associated with the use of silicone oil in 150 eyes after retina-vitreous surgery," *Ophthalmology*, vol. 95, no. 7, pp. 870–876, 1988.
- [2] D. L. T. Donker, D. Paridaens, C. M. Mooy, and W. A. van den Bosch, "Blepharoptosis and upper eyelid swelling due to lipogranulomatous inflammation caused by silicone oil," *The American Journal of Ophthalmology*, vol. 140, no. 5, pp. 934–936, 2005.
- [3] J. F. Kiilgaard, D. Milea, V. Løgager, and M. La Cour, "Cerebral migration of intraocular silicone oil: an MRI study," *Acta Ophthalmologica*, vol. 89, no. 6, pp. 522–525, 2011.
- [4] P. P. Nazemi, L. P. Chong, R. Varma, and M. A. Burnstine, "Migration of intraocular silicone oil into the subconjunctival space and orbit through an Ahmed glaucoma valve," *The American Journal of Ophthalmology*, vol. 132, no. 6, pp. 929–931, 2001.
- [5] G. Morphis, C. Irigoyen, A. Eleuteri, T. Stappeler, I. Pearce, and H. Heimann, "Retrospective review of 50 eyes with long-term silicone oil tamponade for more than 12 months," *Graefes Archive for Clinical and Experimental Ophthalmology*, vol. 250, pp. 645–652, 2012.
- [6] E. Bali, P. Huyghe, L. Caspers, and J. Libert, "Vitreotomy and silicone oil in the treatment of acute endophthalmitis. Preliminary results," *Bulletin de la Societe Belge d'Ophtalmologie*, no. 288, pp. 9–14, 2003.
- [7] J. Biswas, P. S. Bhende, L. Gopal, S. Parikh, and S. S. Badrinath, "Subconjunctival cysts following silicone oil injection: a clinicopathological study of five cases," *Indian Journal of Ophthalmology*, vol. 47, no. 3, pp. 177–180, 1999.
- [8] J. C. Quintyn, O. Genevois, M. L. Ranty, and A. Retout, "Silicone oil migration in the eyelid after vitrectomy for retinal detachment," *The American Journal of Ophthalmology*, vol. 136, no. 3, pp. 540–542, 2003.
- [9] S. Srinivasan, A. K. Singh, S. P. Desai, J. F. Talbot, and M. A. Parsons, "Foreign body episcleral granulomas complicating intravitreal silicone oil tamponade: a clinicopathological study," *Ophthalmology*, vol. 110, no. 9, pp. 1837–1840, 2003.
- [10] A. R. Dehghani, A. Masjedi, F. Fazel, H. Ghanbari, M. Akhlaghi, and N. Karbasi, "Endogenous Klebsiella endophthalmitis associated with liver abscess: first case report from Iran," *Case Reports in Ophthalmology*, vol. 2, no. 1, pp. 10–14, 2011.