

Case Report

Case Report of Transverse Myelitis in a Patient Receiving Etanercept for Rheumatoid Arthritis

Helen Defty, Edward Sames, Teresa Doherty, and Rodney Hughes

Rheumatology Department, St. Peters Hospital, Guilford Road, Chertsey, Surrey KT16 0PZ, UK

Correspondence should be addressed to Edward Sames; ha04389@doctors.net.uk

Received 5 January 2013; Accepted 12 February 2013

Academic Editors: G. S. Alarcon, S. S. Koca, and A. Zoli

Copyright © 2013 Helen Defty et al. This is an open access article distributed under the Creative Commons Attribution License, which permits unrestricted use, distribution, and reproduction in any medium, provided the original work is properly cited.

Etanercept is a monoclonal antibody targeted against Tumour Necrosis Factor- α (TNF- α) which is an effective treatment for rheumatoid arthritis and is in cases where conventional disease modifying agents such as methotrexate have failed. Neurological complications of treatment have been documented. We describe a case of transverse myelitis occurring in a 48 year-old lady with RA since 1994 who had been receiving etanercept for four years.

1. Case Presentation

Mrs. S, a 48-year-old lady with RA of 11 years duration responded well to treatment with etanercept, with an improvement in her Disease Activity Score (DAS) from a pretreatment value of 6.98 in June 2005 to 2.69 within five months.

In December 2008, she began to develop bilateral numbness and tingling in her lower limbs and the ulnar border of her left hand. She also experienced numbness in the perineum and associated bowel urgency. On examination, tone, power, reflexes, and coordination were normal throughout; however she had reduced vibration sense to the waist, joint position sense to the feet, and temperature to the knees bilaterally. Temperature sensation was also reduced in the ulnar fingers of her left hand.

Investigations for neuropathy showed a folate level slightly reduced at 2.2 ng/mL and a normal Vitamin B12. She was seronegative for rheumatoid factor and negative for aquaporin-4 antibody (to exclude Devic's disease). Antinuclear antibody (Hep-2) was positive at 1:160 with a speckled pattern but anti-dsDNA antibody was negative making lupus less likely. Lumbar puncture biochemistry and microbiology were normal, with no oligoclonal band, and MRI head was also normal. MRI demonstrated abnormal signal return from the cervical spine from the level of C3 to the upper border of T1 (Figure 1). A diagnosis of cervical myelitis was made.

Etanercept was discontinued four months after the development of neuropathy, with no noticeable improvement in her condition over the next six months. Despite the addition of folate supplements, a short course of methylprednisolone and amitriptyline, she continues to have significant neurological symptoms with impaired mobility and walking stamina.

2. Discussion

Inhibition of TNF, a cytokine critically involved in the acute inflammatory response in RA, is an established treatment for autoimmune arthropathy. Etanercept is a soluble (TNF- α) receptor-Fc fusion protein which specifically targets and inhibits the effects of TNF. Systematic review has shown it to be an effective treatment of RA with better disease control for treatment of inflammatory arthritides which are resistant to disease-modifying treatment and to provide an improved functional outcome [1]. Etanercept is recommended as a treatment option for patients who fail to respond adequately to at least two other disease-modifying drugs, in accordance with the British Society of Rheumatology (BSR) Guidelines [2].

Numerous studies have suggested a possible association between anti-TNF medications and demyelination. A double-blind placebo-controlled phase II study of 168 patients with



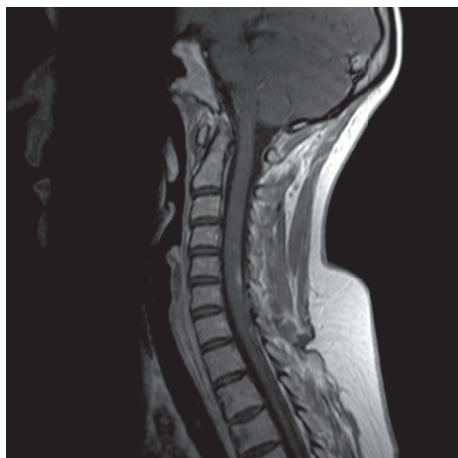

FIGURE 1: MRI spine showed a long intramedullary inflammatory lesion in the cord from C3 to the upper boarder of T1 on T1-weighted MRI imaging.

relapsing-remitting multiple sclerosis (MS) showed that anti-TNF-treated patients experienced a significant number of exacerbations in comparison to controls [3]. Another study of 202 patients with inflammatory bowel disease receiving infliximab therapy showed 6 cases of suspected demyelination (three with confirmed neurological disease) [4]. A large case-control study of patients with RA showed that when controlling for differential prescription patterns, more demyelinating events occurred in patients after exposure to anti-TNF agents than RA patient controls [5]. Case reports suggest neurological side effects with anti-TNF therapy. Two patients have been described who developed a chronic inflammatory demyelinating polyneuropathy during their course of therapy with TNF-alpha antagonists [6]. Case series and reports show varying timing from initiation of treatment to onset of neurological symptoms from 6 to 21 months [7]. The proposed pathogenesis of TNF-alpha-associated neuropathies include both a T cell and humoral immune attack against peripheral nerve myelin, vasculitis-induced nerve ischemia, or inhibition of signalling support for axons [8].

A recent review article stresses that patients with RA are more at risk of developing neurological events in the future than non-RA patients, regardless of treatment with anti-TNF [7]. However, the authors did recommend that patients with a history of MS or MS-like illness are not good candidates for anti-TNF and that any patients who develop new or unusual neurological symptoms should stop anti-TNF treatment and have formal neurological assessment.

Although cervical myelitis appears to be a rare adverse effect of anti-TNF therapy, it is important that physicians are alert to the possible association of demyelination with treatment and adverse reactions are appropriately reported [8].

Consent

Consent for the writeup of this paper has been granted by the patient.

Conflict of Interests

There were no conflict of interests in the writing of this paper.

References

- [1] J. A. Singh, R. Christensen, G. A. Wells et al., "Biologics for rheumatoid arthritis: an overview of Cochrane reviews," *Cochrane database of systematic reviews (Online)*, vol. 7, no. 4, p. CD007848, 2009.
- [2] National Institute of Clinical Excellence (NICE), "Guidance on the use of Etanercept and infliximab for the treatment of rheumatoid arthritis," Technology Appraisal Guidance 36, National Institute of Clinical Excellence (NICE), London, UK, 2002.
- [3] The Lenercept Multiple Sclerosis Study Group and The University of British Columbia MS/MRI Analysis Group, "TNF neutralization in MS: results of a randomized, placebo-controlled multicentre study," *Neurology*, vol. 53, no. 3, pp. 457–465, 1999.
- [4] C. W. Lees, A. I. Ali, A. I. Thompson et al., "The safety profile of anti-tumour necrosis factor therapy in inflammatory bowel disease in clinical practice: analysis of 620 patient-years follow-up," *Alimentary Pharmacology and Therapeutics*, vol. 29, no. 3, pp. 286–297, 2009.
- [5] S. Bernatsky, C. Renoux, and S. Suissa, "Demyelinating events in rheumatoid arthritis after drug exposures," *Annals of the Rheumatic Diseases*, vol. 69, no. 9, pp. 1691–1693, 2010.
- [6] A. Alshekhlee, K. Basiri, J. D. Miles, S. A. Ahmad, and B. Katirji, "Chronic inflammatory demyelinating polyneuropathy associated with tumor necrosis factor-alpha antagonists," *Muscle and Nerve*, vol. 41, no. 5, pp. 723–727, 2010.
- [7] A. Tristano, "Neurological adverse events associated with anti-tumor necrosis factor alpha treatment," *Journal of Neurology*, vol. 257, no. 9, pp. 1421–1431, 2010.
- [8] J. P. Stubgen, "Tumor necrosis factor-alpha antagonists and neuropathy," *Muscle and Nerve*, vol. 37, no. 3, pp. 281–292, 2008.