

Roberto Gazzeri
Marcelo Galarza
Leonardo Gorgoglione
Michele Bisceglia
Vincenzo D'Angelo

Cervical cyst of the ligamentum flavum and C7-T1 subluxation: case report

Received: 9 November 2004
Revised: 14 January 2005
Accepted: 11 February 2005
Published online: 25 June 2005
© Springer-Verlag 2005

R. Gazzeri (✉)
Department of Neurosurgery,
San Giovanni-Addolorata Hospital,
Rome, Italy
E-mail: r.gazzeri@tiscali.it
Tel.: +39-06-86322137
Fax: +39-06-7705-5356

M. Galarza · L. Gorgoglione
V. D'Angelo
Department of Neurosurgery,
Casa Sollievo della Sofferenza,
San Giovanni Rotondo, Italy

M. Bisceglia
Department of Neuropathology,
Casa Sollievo della Sofferenza,
San Giovanni Rotondo, Italy

Abstract A patient with progressive gait disturbance resulting from a cyst of the cervical ligamentum flavum associated with C7-T1 listhesis is reported. Surgical removal of the cyst improved the patient's myelopathy. Intraspinous degenerative cysts are preferentially located in the lumbar region; unusual is the cervical localization. Differential diagnosis includes ligamentum flavum cyst, synovial and ganglion cysts. Associ-

ation between degenerative intraspinal cysts and listhesis is discussed. To our knowledge, this is the first case of cyst of the ligamentum flavum associated with cervical subluxation.

Keywords Cyst · Ligamentum flavum · Cervical spine · Subluxation

Introduction

Cysts of the ligamentum flavum are rare lesions that are most frequently located in the lumbar spine [1–4, 21, 23], the cervical localization is unusual [11]. Most of the intraspinal degenerative cysts are juxta-articular (synovial and ganglion) cysts, and have a similar radiologic appearance [8, 12, 15, 16, 20]. We report the unique neuroimaging and pathological findings obtained in a patient with a cyst of the ligamentum flavum in the cervical region associated with a C7-T1 subluxation. This report, to our information, is the first of its kind.

Case report

This 66-year-old woman presented with a 1-year history of progressive gait disturbance with lower extremity

fatigue. Clinical examination revealed marked spastic paraparesis and difficulty in performing fine motor tasks with the left hand as well as loss of penmanship of the right hand. MRI revealed a T2-hyperintense cystic lesion with a hypointense tail in the anterolateral part of the left lamina of C7 (Fig. 1a), associated with a C7-T1 anterolisthesis (Fig. 1b). The patient underwent a C7-T1 hemilaminectomy and a hypertrophied, partially calcified ligamentum was resected. A round, yellowish cyst of about 1 cm in diameter filled with gelatinous fluid was found in the internal aspect of the ligamentum flavum; it was adherent to the duramater but dissection was achieved easily. There was no communication between the lumen of the cyst and the joint capsule. Pathological examination of the cyst revealed myxoid and pseudocystic degeneration of the ligamentum flavum without a synovial layer (Fig. 2). A postoperative dynamic X-ray revealed no spinal instability with resolution of the cervicothoracic subluxation. The patient's myelopathy

Fig. 1 Coronal (a) and Sagittal (b) T2-weighted MR preoperative images revealing an intraspinal cystic lesion in the anterior aspect of the C7 lamina, associated with a C7-T1 subluxation



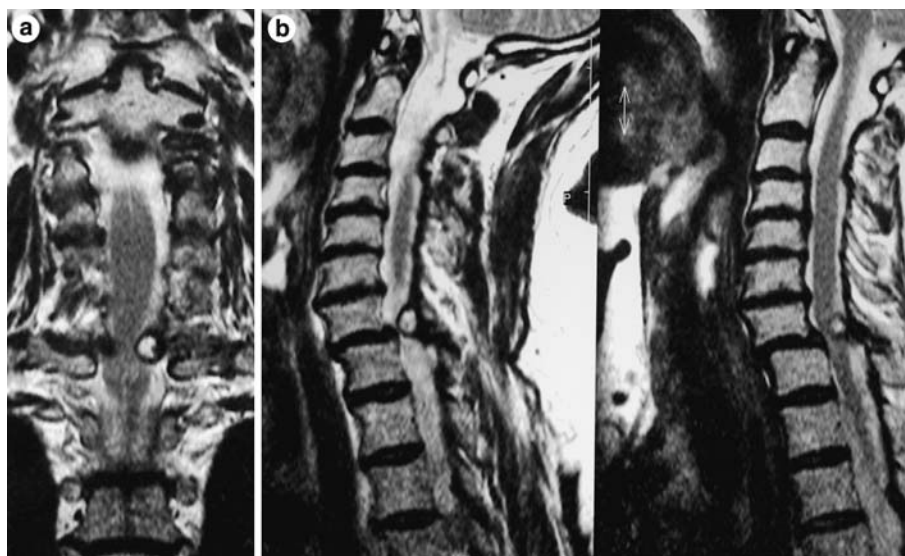

improved partially after the second month of physiotherapy. A clinical follow-up after 1 year confirmed a marked improvement of the neurological deficits.

Discussion

Intraspinal degenerative cysts are rare, they occur preferentially in the lower lumbar region. In previously reported cases, cysts of the ligamentum flavum were at L4-L5 and L5-S1 level [1, 3, 4, 10, 18, 23]; cervical localization has seldom been described [11]. Neuroimaging is helpful in diagnosing cervical cyst of the ligamentum flavum. On myelography, these lesions are recognized as intraspinal extradural masses and on

postmyelogram CT as a faint cyst adjacent to the ligamentum flavum [23]. MRI provides the best images: on T1-weighted images, the cysts have a variable signal and on T2-weighted images, the cysts have a high intensity signal [7, 13, 17, 21]. Differential diagnosis of imaging studies between ligamentum flavum cysts and synovial cysts is useful to the surgeon, as the latter are more difficult to resect, requiring exploration of the facet joint. MRI, in some cases of synovial cysts, reveals a demonstrable communication with the facet joint with enhancement of the synovial cyst wall and of the adjacent facet joint [24]; juxta-articular cysts often have a calcified rim while ligamentum flavum cysts don't. Differential diagnosis of intraspinal extradural mass lesions includes ligamentum flavum cyst, juxta-articular cysts (ganglion and synovial cysts), arachnoid cyst, perineural cyst and dermoid cyst [8, 9, 12, 15, 17, 19]. The nomenclature of cysts in the spinal canal is somewhat unclear in the literature. Most of the intraspinal cyst reported are juxtraarticular cysts. Ligamentum flavum and juxta-articular cysts can be distinguished only by their pathological findings [20]. Indeed, we could diagnose the type of the resected cyst only after pathological diagnosis.

Synovial and ganglion cysts are in relation with the facet joints [5, 14]: synovial cysts are in communication with the joint cavity and have a synovial lining with pseudostratified columnar cells and contain a clear and serous fluid while the spinal ganglion cysts are adjacent to the facet joint and the synovial lining is absent. They have a fibrous connective tissue wall and contain a gelatinous, highly viscous fluid. Cysts of the ligamentum flavum have a myxoid degeneration and arise from or are partially embedded in the inner surface of this ligament, and in contrary to juxta-articular cysts,

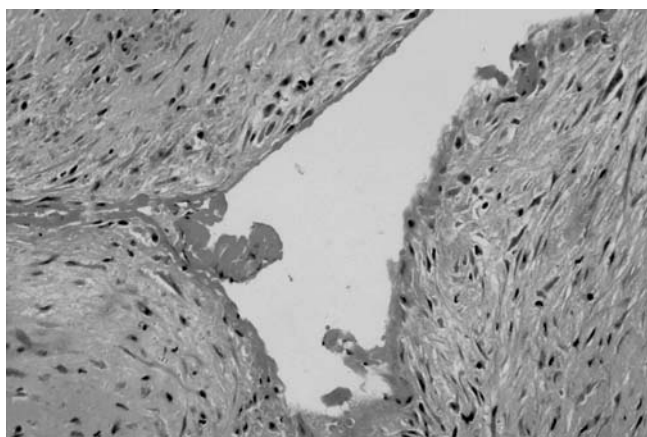

Fig. 2 Photomicrographs of operative specimen, showing a pseudocystic and myxoid degeneration of the ligamentum flavum and a cystic cavity without an evident synovial layer (hematoxylin and eosin stain, original magnification $\times 350$)

are not related to the facet joint cavity. Pathogenesis of the cyst formation is secondary to ligamentous and fibrocollagenous tissue degeneration and hypermobility of the spinal segment, mainly at the transitional zones between the mobile and the fixed segments of the spine. In our case, minor chronic trauma due to the microinstability of listhesis may explain the formation of the cyst. In most of the cases, intraspinal degenerative cysts in the lumbar spine occur at L4-L5, the most mobile segment within the lumbar spine and are frequently associated with lumbar degenerative spondylolisthesis [20]. Cervical degenerative cysts are preferentially located in the cervicothoracic junction. Krauss et al. [16] speculated that C7-T1 segment is the

most mobile segment immediately superior to the immobile thoracic spine. Continuous stress to the ligamentum flavum due to minor chronic trauma such as listhesis may predispose to the formation of the cyst [6]. Only in a few cases is the localization of cysts C6-C7, C3-C4 and C5-C6 levels [22]. However, in our case, the subluxation resolved after resection of the cyst, which may imply that the cyst, in contrary to what is reported, could be the primary event that caused the subluxation later.

Note To the best of our knowledge, our case represents the first report of a ligamentum flavum cyst in association with a cervicothoracic subluxation.

References

1. Abdullah AF, Chambers RW, Daut DP (1984) Lumbar nerve root compression by synovial cysts of the ligamentum flavum. Report of four cases. *J Neurosurg* 60:617–620
2. Baker J, Hanson G (1994) Cyst of the ligamentum flavum. *Spine* 19(9): 1092–1094
3. Barlocher C, Seiler R. Vertebral erosion and ligamentum flavum cyst (2000) Case illustration. *J Neurosurg (spine)* 93:335
4. Bloch J, Hawelski S, Benini A (1997) Kyste du ligament jaune lombaire: description de 6 cas. *Schweiz Med Wochenschr* 127:728–732
5. Burton MO, Alexander DM (1988) Synovial cysts of the spine. *Neurosurgery* 22:642–647
6. Chan LF, Lui CC, Cheng MH, Lin JW (1996) Ganglion cyst in the ligamentum flavum of the cervicothoracic junction. *J Formos Med Assoc* 95:490–492
7. Davis R, Iliya A, Roque C, Pampati M (1990) The advantage of magnetic resonance imaging in diagnosis of a lumbar synovial cyst. *Spine* 15:244–246
8. Gerardine Q, Martin J (1992) Synovial cyst of the high cervical spine causing myelopathy. *AJNR* 13:981–982
9. Gortavi P (1963) Extradural cysts of the spinal canal. *J Neurol Neurosurg Psych* 26:223–230
10. Haase J (1972) Extradural cyst of the ligamentum flavum L4 : a case. *Acta Orthop Scand* 43:32–438
11. Hatem O, Bedou G, Negre C, Bertrand JL, Camo J (2001) Intraspinal degenerative cyst. *J Neurosurg (spine)* 95:139–142
12. Hsu K, Zucherman J, Shea W, Jeffrey R (1995) Lumbar intraspinal synovial and ganglion cysts (facet cysts). Ten year experience in evaluation and treatment. *Spine* 20(1):80–89
13. Jackson DE, Atlas SW, Mani JR, Norman D (1989) Intraspinal synovial cysts: MR imaging. *Radiology* 170:527–530
14. Kao CC, Winkler SS, Turner JH (1974) Synovial cyst of the spinal facet. Case report. *J Neurosurg* 41:372–374
15. Kjerulf T, Terry D, Boubelik R (1985) Lumbar synovial or ganglion cysts. *Neurosurgery* 19:415–420
16. Krauss WE, Atkinson JLD, Miller GM (1998) Juxtafacet cyst of the cervical spine. *Neurosurgery* 43:1363–1368
17. Mahallati H, Wallace K, Hunter M, Bilbao J, Clark A (1999) MR imaging of a hemorrhagic and granulomatous cyst of the ligamentum flavum with pathologic correlation. *AJNR* 20:1166–1168
18. Moile RH, Ehni G, Anderson MS (1968) Nodule of the ligamentum flavum as a cause of nerve root compression. *J Neurosurg* 27:456–458
19. Olivier V, Heinz F, Pierre S, Jean Pierre D (1991) Cyst of the ligamentum flavum: report of six cases. *Neurosurgery* 29:277–283
20. Sabo AR, Tracy TP, Weinger JM (1996) A series of 60 juxtafacet cysts: clinical presentation, the role of spinal instability, and treatment. *J Neurosurg* 85:560–565
21. Terada H, Yokoyama Y, Kamata N, Hozumi T, Kondo T (2001) Cyst of the ligamentum flavum. *Neuroradiology* 43:49–51
22. Vernet O, Frankhauser H, Schnyder P, Deruaz JP (1991) Cyst of the ligamentum flavum: Report of six cases. *Neurosurgery* 29:277–283
23. Yamamoto A, Nishiura I, Handa H, Kondo A (2001) Ganglion cyst in the ligamentum flavum of the cervical spine causing myelopathy: report of two cases. *Surg Neurol* 56:390–395
24. Yuh WT, Drew JM, Weinstein JN (1991) Intraspinal synovial cysts: magnetic resonance evaluation. *Spine* 16:740–745