

Case Report

Hemifacial Spasm due to Compression of the Posterior Inferior Cerebellar Artery Aneurysm Treated with Botulinum Toxin Type-A: A Case Report

Azize Esra Gürsoy,¹ Gülsen Babacan Yildiz,¹ Adam Mehmet Gülhan,² and Mehmet Kolukisa¹

¹ Department of Neurology, Medical Faculty, Bezmialem Vakif University, Istanbul, Vatan Caddesi 34093 Fatih, Turkey

² Neurology Department, Sentara Health System, Norfolk, VA 23502, USA

Correspondence should be addressed to Azize Esra Gürsoy, aesragursoy@gmail.com

Received 23 March 2012; Accepted 16 May 2012

Academic Editors: D. B. Fee, J. C. Kattah, J. Lazareff, N. S. Litofsky, and M. Toft

Copyright © 2012 Azize Esra Gürsoy et al. This is an open access article distributed under the Creative Commons Attribution License, which permits unrestricted use, distribution, and reproduction in any medium, provided the original work is properly cited.

A 79-year-old female presented with five months history of progressive involuntary twitching movement on left face. Brain MR imaging revealed a heterogeneous T2 hyperintense lesion at left cerebellopontine angle. CT angiography showed a partially thrombosed saccular aneurysm of left PICA (posterior inferior cerebellar artery). The patient was treated with Botulinum toxin type A and almost total relief of symptoms was noticed during one month followup. Botulinum toxin injection is an effective symptomatic treatment option in nonsurgical secondary hemifacial spasm (HFS) cases.

1. Introduction

Hemifacial spasm (HFS) is a peripherally induced movement disorder characterized by involuntary tonic and clonic contractions of facial muscles innervated by ipsilateral facial nerve [1]. Most cases of primary HFS are attributed to an aberrant artery (anterior inferior cerebellar, posterior cerebellar, or vertebral) compressing CN VII at the root exit zone (REZ) [2]. The facial nerve compression is thought to lead to ephaptic transmission and to hyperactivity of the facial nucleus, resulting in the involuntary facial movements [3, 4]. Secondary causes of HFS are rare and composed of 0.3–5.1% of all cases [1, 5]. Cerebellopontine angle tumors, arteriovenous malformations, and less commonly aneurysms are mentioned among causes of secondary HFS [5, 6], which are generally treated with surgical interventions. Here, we presented a patient admitted to our clinic with involuntary contractions on left face and diagnosed as HFS secondary to saccular aneurysm of PICA. The patient was not a surgical candidate, and treated with Botulinum toxin type-A with successful symptomatic relief.

2. A Case Report

A 79-year-old female patient presented with involuntary muscular contractions of left face. Symptoms started five months ago, initially affecting left eyelids then involved ipsilateral lower facial muscles with gradually increased intensity and frequency of spasms during last three months. Past medical history was negative except hypertension. Physical examination did not reveal abnormality other than HFS which was severe at level 4 according to Jankovic rating scale (0 = no spasm, 4 = severe, incapacitating spasm) [7]. The patient had no complaints of hearing loss. Cranial MRI imaging showed a lesion with heterogeneous intensity at left cerebellopontine angle on flair sequence which enhanced contrast (Figures 1(a) and 1(b)). Additionally, flair and T2-weighted magnetic resonance images showed nonspecific hyperintense lesions of bilateral white matter, basal ganglia and thalamus and increased prominence of cerebral sulci. Following, CT angiography showed partially thrombosed saccular aneurysm in size of 22 × 18 mm with calcified walls, emerging from left PICA, just distal to its origin from vertebral artery (Figures 2(a) and 2(b)). Based on consultation



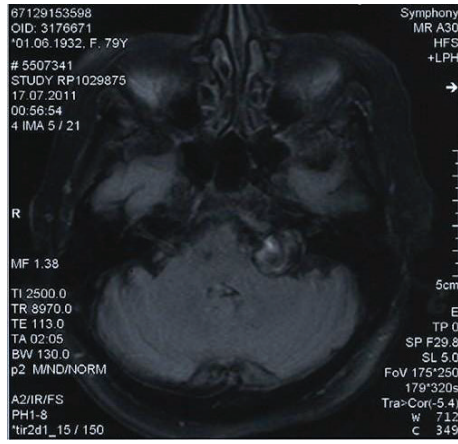

(a)



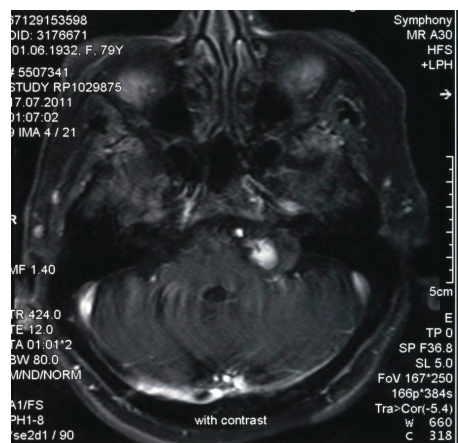

(b)

FIGURE 1: (a) and (b) Axial flair and axial postcontrast T1 sequences of cranial magnetic resonance imaging show a lesion with heterogeneous intensity with contrast enhancement.

with neurosurgery, surgical intervention was not considered due to the patient's old age and thrombosed feature of aneurysm. We decided to treat HFS with Botulinum toxin type-A. A total of 22.5 units of Botulinum toxin type-A (Botox) is injected into left orbicularis oculi, zygomaticus minus, zygomaticus majus, and mentalis muscles. The patient was reevaluated one month after the Botulinum Toxin application and almost complete improvement of HFS was noticed. There was no adverse reaction or complication.

3. Discussion

HFS is generally seen in population between age of 40–79. It occurs more commonly in women (2:1) with an overall prevalence of about 10/100 000. Primary HFS is mostly attributed to vascular loops compressing the seventh cranial nerve at its exit zone from brainstem [1, 8, 9]. Secondary HFS may arise from facial nerve damage produced by tumors, demyelinating disorders, arteriovenous malformations, trauma, and aneurysms. Han et al. reviewed 1642 cases of HFS and found nine of them (0.5%) were secondary



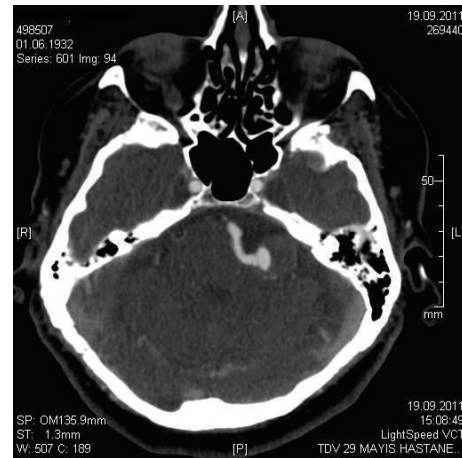

(a)



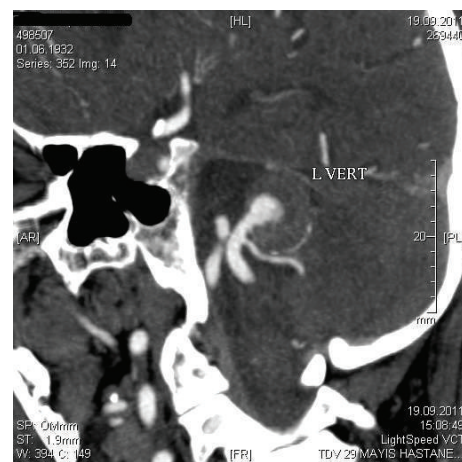

(b)

FIGURE 2: (a) and (b) CT angiography shows partially thrombosed saccular aneurysm with calcified walls, emerging from left PICA, just distal to its origin from vertebral artery on axial and saggital plane.

to causative structural lesions, including seven cerebello-pontine angle tumors, one arteriovenous malformation, and one developmental venous anomaly [6]. Colosimo et al. compared differences in the demographic and clinical features between primary and secondary HFS. They found that in most patients (65%) with primary HFS involuntary contractions started in the periocular muscles and then spread somatotopically to the neighboring facial muscles. Conversely, in most patients (72%) with secondary HFS, contractions simultaneously involved the upper and lower facial muscles [10]. Anatomical data suggest that the facial nerve motor fibers are topographically organized along their courses into pons and, probably, at the root exit zone [11]. The fibers become more diffusely arranged at distal levels of the facial nerve. In Colosimo's report, secondary HFS group included high percentage of patients with prior peripheral facial palsy [10]. We think that this might be a reason of high rate of simultaneous involvement of upper and lower facial muscles in their secondary HFS group. In our patient, HFS

was secondary to PICA aneurysm, nevertheless, facial spasms started in upper face first then spread to lower facial muscles, as typically seen in primary HFS. This was likely because of the location of thrombosed PICA aneurysm and its similar effect on facial nerve REZ as typically seen in primary HFS. Reported cases of HFS caused by PICA aneurysm are rare in literature [12–15]. Indeed posterior inferior cerebellar artery (PICA) aneurysms are rare conditions, accounting for 0.5–3.0% of all intracranial aneurysms [16, 17]. Surgical clipping or endovascular coiling is the choices of treatment when the risk of rupture is considered to exceed the therapeutic risks. The indications for surgical treatment of PICA aneurysms in the presence of a hemifacial spasm remain controversial. Reported cases in the literature were commonly treated with microvascular decompression or endovascular embolisation. International Study of Unruptured Intracranial Aneurysms Investigators reported that age is an important factor in overall surgical outcome, with a substantial increase in risk for those about 50 years and older, which rises substantially after age 60–70 years. Other predictors of poor surgical outcome were reported in the same study as large aneurysmal size, location in the posterior circulation, history of ischaemic cerebrovascular disease, and presence of aneurysmal symptoms other than rupture [18]. Our patient was not a good candidate for open surgery and endovascular embolisation because of patient's age, location of the aneurysm, and symptomatic mass effect of the partially thrombosed aneurysm. Symptomatic treatment of HFS with Botulinum toxin is a safe and effective option [19–22]. We used Botulinum toxin type-A in our case to treat HFS caused by thrombosed PICA aneurysm and symptoms were relieved almost completely with Botulinum Toxin treatment.

Because secondary HFS may present clinically similar to primary HFS, radiological investigation is important even in patients present with typical HFS symptoms without additional neurological symptoms and signs. Botulinum toxin type-A is an effective symptomatic treatment option of secondary HFS.

Disclosure

The authors have no financial or personal relationships with other people or organization that could pose a conflict of interests in connection with the present paper.

References

- [1] A. Wang and J. Jankovic, "Hemifacial spasm: clinical findings and treatment," *Muscle and Nerve*, vol. 21, no. 12, pp. 1740–1747, 1998.
- [2] C. Kenney and J. Jankovic, "Botulinum toxin in the treatment of blepharospasm and hemifacial spasm," *Journal of Neural Transmission*, vol. 115, no. 4, pp. 585–591, 2008.
- [3] W. J. Gardner, "Concerning the mechanism of trigeminal neuralgia and hemifacial spasm," *Journal of Neurosurgery*, vol. 19, pp. 947–958, 1962.
- [4] V. K. Nielsen, "Pathophysiology of hemifacial spasm: i. Ephaptic transmission and ectopic excitation," *Neurology*, vol. 34, no. 4, pp. 418–426, 1984.
- [5] S. Nagata, T. Matsushima, K. Fujii, M. Fukui, and C. Kuromatsu, "Hemifacial spasm due to tumor, aneurysm, or arteriovenous malformation," *Surgical Neurology*, vol. 38, no. 3, pp. 204–209, 1992.
- [6] I. B. Han, J. H. Chang, J. W. Chang, R. Huh, and S. S. Chung, "Unusual causes and presentations of hemifacial spasm," *Neurosurgery*, vol. 65, no. 1, pp. 130–137, 2009.
- [7] J. Jankovic and J. Orman, "Botulinum A toxin for cranial-cervical dystonia: a double-blind, placebo-controlled study," *Neurology*, vol. 37, no. 4, pp. 616–623, 1987.
- [8] V. Gerald, H. Evidente, and C. H. Adler, "Hemifacial spasm and other craniofacial movement disorders," *Mayo Clinic Proceedings*, vol. 73, no. 1, pp. 67–71, 1998.
- [9] R. G. Auger and J. P. Whisnant, "Hemifacial spasm in Rochester and Olmsted County, Minnesota, 1960 to 1984," *Archives of Neurology*, vol. 47, no. 11, pp. 1233–1234, 1990.
- [10] C. Colosimo, M. Bologna, S. Lamberti et al., "A comparative study of primary and secondary hemifacial spasm," *Archives of Neurology*, vol. 63, no. 3, pp. 441–444, 2006.
- [11] R. L. Crumley, "Spatial anatomy of facial nerve fibers—a preliminary report," *Laryngoscope*, vol. 90, no. 2, pp. 274–280, 1980.
- [12] S. Moriuchi, H. Nakagawa, M. Yamada, and T. Kadota, "Hemifacial spasm due to compression of the facial nerve by vertebral artery-posterior inferior cerebellar artery aneurysm and elongated vertebral artery—case report," *Neurologia Medico-Chirurgica*, vol. 36, no. 12, pp. 884–887, 1996.
- [13] M. Uchino, J. Nomoto, T. Ohtsuka, and T. Kuramitsu, "Fusiform aneurysm of the vertebral artery presenting with hemifacial spasm treated by microvascular decompression," *Acta Neurochirurgica*, vol. 147, no. 8, pp. 901–903, 2005.
- [14] K. Matsumoto, S. Kimura, and K. Kakita, "Endovascular treatment of vertebral artery aneurysm manifesting as progressive hemifacial spasm: case report," *Neurologia Medico-Chirurgica*, vol. 45, no. 7, pp. 360–362, 2005.
- [15] S. K. Choi, B. A. Rhee, B. J. Park, and Y. J. Lim, "Hemifacial spasm caused by fusiform aneurysm at vertebral artery-posterior inferior cerebellar artery junction," *Journal of Korean Neurosurgical Society*, vol. 44, no. 6, pp. 399–400, 2008.
- [16] R. J. Hudgins, A. L. Day, and R. G. Quisling, "Aneurysms of the posterior inferior cerebellar artery: a clinical and anatomical analysis," *Journal of Neurosurgery*, vol. 58, no. 3, pp. 381–387, 1983.
- [17] M. Salzman, D. Rigamonti, Y. Numaguchi, and N. Sadato, "Aneurysms of the posterior inferior cerebellar artery-vertebral artery complex: variations on a theme," *Neurosurgery*, vol. 27, no. 1, pp. 12–21, 1990.
- [18] D. O. Wiebers, "Unruptured intracranial aneurysms: natural history, clinical outcome, and risks of surgical and endovascular treatment," *The Lancet*, vol. 362, no. 9378, pp. 103–110, 2003.
- [19] D. M. Yoshimura, M. J. Aminoff, T. A. Tami, and A. B. Scott, "Treatment of hemifacial spasm with botulinum toxin," *Muscle and Nerve*, vol. 15, no. 9, pp. 1045–1049, 1992.
- [20] S. Jitpimolmard, S. Tiamkao, and M. Laopaiboon, "Long term results of botulinum toxin type A (Dysport) in the treatment of hemifacial spasm: a report of 175 cases," *Journal of Neurology Neurosurgery and Psychiatry*, vol. 64, no. 6, pp. 751–757, 1998.
- [21] W. H. Jost and A. Kohl, "Botulinum toxin: evidence-based medicine criteria in blepharospasm and hemifacial spasm,"

Journal of Neurology, Supplement, vol. 248, no. 1, pp. I21–I24, 2001.

- [22] B. Wabbels and P. Roggenkämper, “Botulinum toxin in hemifacial spasm: the challenge to assess the effect of treatment,” *Journal of Neural Transmission*. In press.