

# Pathological Result of Basilar Artery Stenosis Rapidly Progressed and Ruptured with Stent-assisted Angioplasty

H. NAGASHIMA, K. NAITO, F. OYA\*, J. KOYAMA\*

Interventional Neuroradiology Center, Aizawa Hospital

\*Department of Neurosurgery, Shinshu University School of Medicine; Japan

**Key words:** basilar artery, stenosis, stent

## Summary

*Intracranial artery angioplasty utilizing coronary stent is now widely tried as an effective alternative for treating intracranial artery stenosis, and several successful result of stent-assisted angioplasty for intracranial artery were reported.*

*Authors experienced a case of the basilar artery stenosis, in which re-stenosis progressed rapidly after simple balloon angioplasty and resulted in vessel rupture during stent-assisted angioplasty. Pathological result achieved by autopsy showed vessel wall disruption at the stent and multiple interruptions and defect of elastic lamina.*

## Introduction

Recent technical progress of the balloons and stents for coronary arteries enabled their insertion into tortuous arteries, and several successful result of their application for intracranial artery has been reported<sup>1-11</sup>. The stent-assisted angioplasty for intracranial vessels, especially for the lesions at vertebral artery (VA) or the basilar artery (BA) will be one of effective treatment options at present.

In this paper, we report the pathological findings of a case of BA stenosis that showed rapid progress of re-stenosis after initial balloon angioplasty and ruptured during re-treatment with coronary stent.

## Case Report

A 75-year-old man with the histories of diabetes mellitus and hyperlipidemia received a medical check up and abnormal finding of the intracranial arteries were not pointed out on magnetic resonance angiogram (MRA). Four month after the initial MRA, the patient presented dysarthria and ataxia, and visited a local hospital. A magnetic resonance image (MRI) showed small pontine infarction and MRA and angiogram showed severe stenosis at the middle portion of the BA (figure 1,2). The symptoms were improved with conservative treatments; however, double vision and ataxia relapsed after alteration of treatments to oral administration of anti-platelets (aspirin 200 mg, ticlopidine 200 mg). The patient was referred to us for angioplasty of the refractory to the medical therapy lesion.

One month after initial episode, angioplasty with 3.0 mm balloon (Gateway; Boston Scientific, Fremont, USA) was made under local anesthesia and the stenosis was improved with small dissection (figure 3). After the angioplasty, his symptoms disappeared and the patient was free from symptoms for two months with oral anti-platelets administration (aspirin 200 mg, ticlopidine 200 mg). Two months after the initial treatment, the patient noticed ataxia again and the follow-up MRA showed severe re-stenosis.

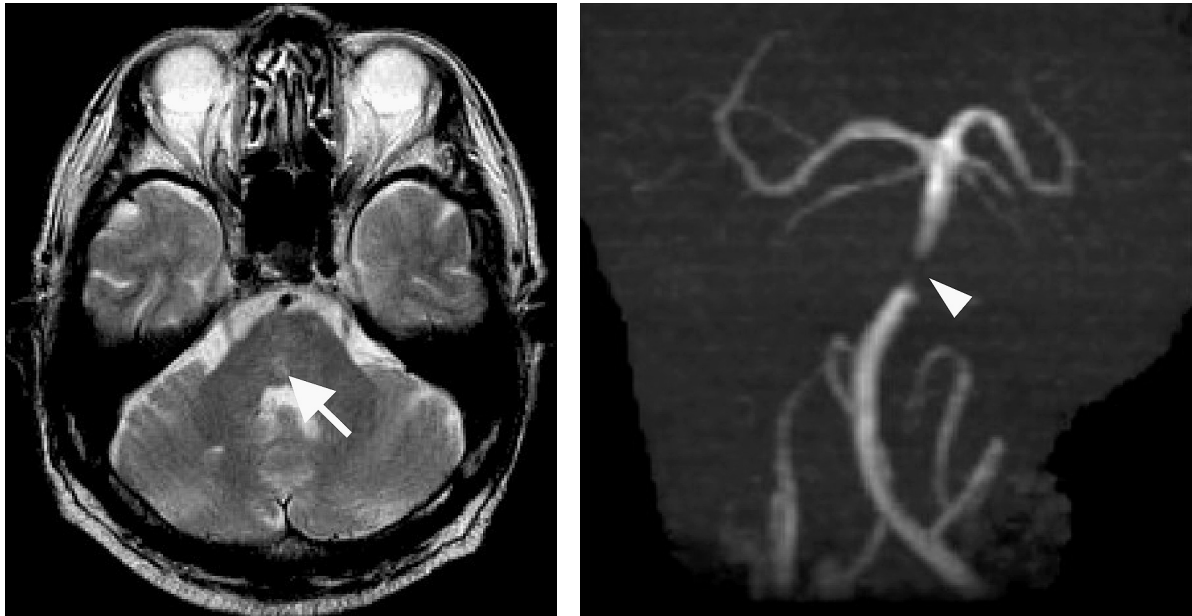

*Figure 1* MRI (Left) and MRA (Right) obtained the day of the initial episode. MRI shows small brainstem infarction (arrow) and MRA suggests severe basilar artery trunk stenosis. (arrowhead).

The stent-assisted angioplasty was made three months after initial episode. The lesion was pre-dilated with 2.5 mm balloon (Gateway; Boston Scientific, Fremont, USA) and then dilated with 3.5- x 12-mm stent (S670; AVE, Minneapolis, USA) up to 3.5 mm with nominal pressure (8 atm.). The angiogram just after the

stent placement showed massive extravasation (figure 4).

Pathological findings at autopsy disclosed that the muscular layer of the arterial wall was completely disconnected and covered only with fibrin at the margin of the plaque; the elastic lamina had multiple small disruptions and was



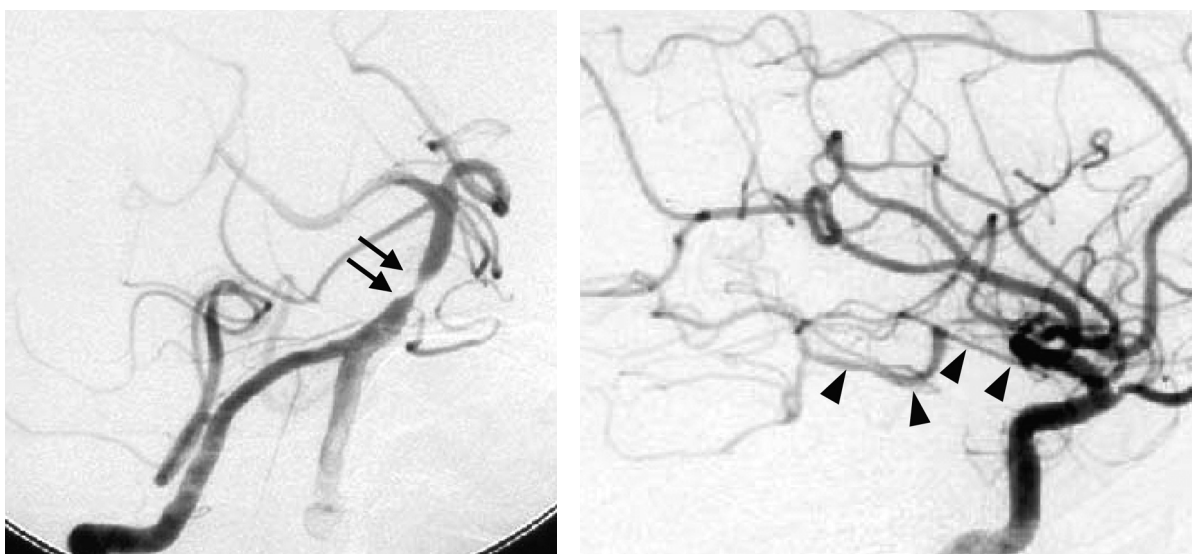

*Figure 2* Angiogram obtained two weeks after the initial episode. Right vertebral angiogram (left) showing severe stenosis at the basilar artery (arrows). Right carotid angiogram (right) shows poor collateral circulation to PCA via posterior communicating artery (arrowheads).

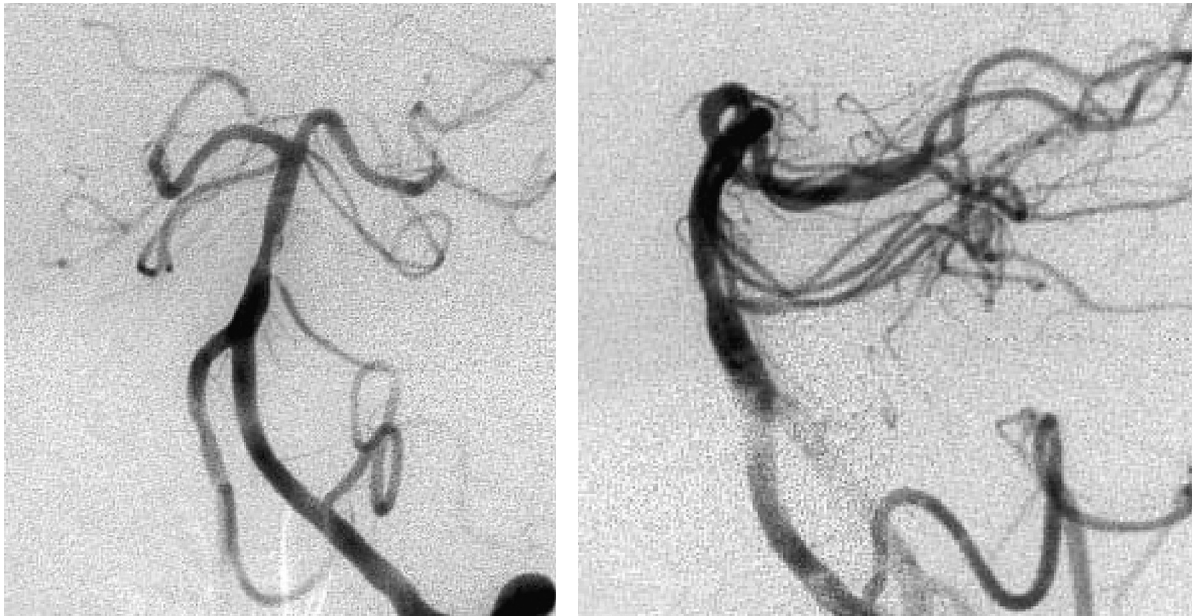

Figure 3 Left vertebral angiogram after angioplasty shows that the stenotic basilar artery is successfully dilated.

discontinued widely at the plaque (figure 5). The arterial wall out of the lesion, the elastic lamina was hypertrophic and partially duplicated (figure 6).

Thicken arterial wall was considered as the fibrous hyperplasia due to hypertension but not as the atheromatous plaque.

## Discussion

Since the outcome of the symptomatic basilar artery stenosis is poor, angioplasty of the basilar artery stenosis has been introduced since early 1990's<sup>12-15</sup>. The initial results of balloon angioplasty were not satisfactory for the

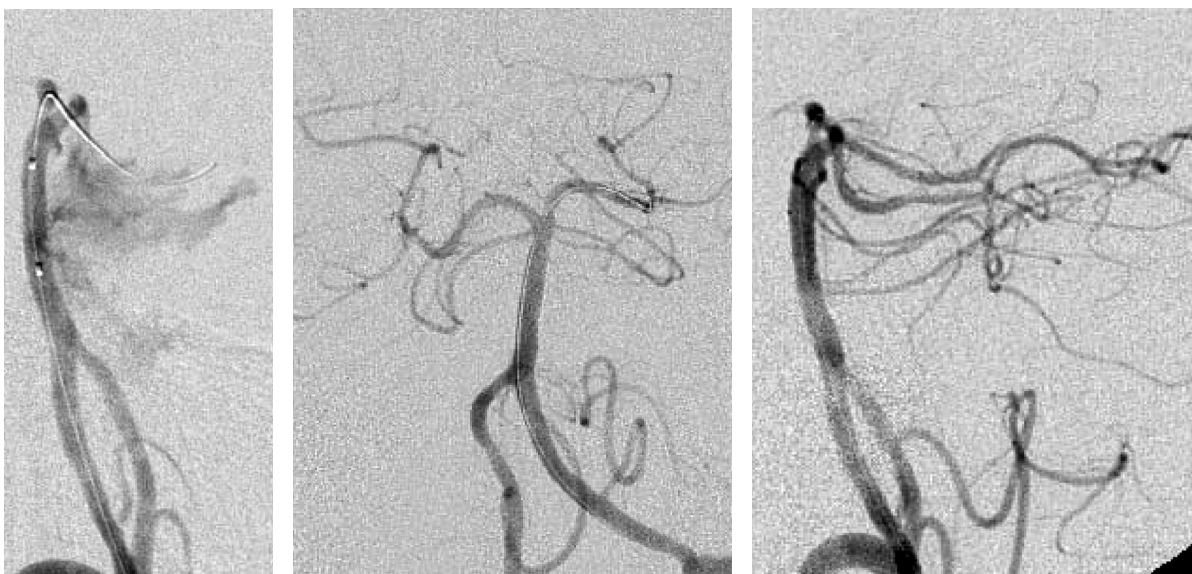

Figure 4 Angiograms obtained after stent placement. Angiogram just after angioplasty shows massive extravasation from lower part of the lesion (left) and left vertebral angiogram after haemostasis shows good dilation of the lesion (middle, right).





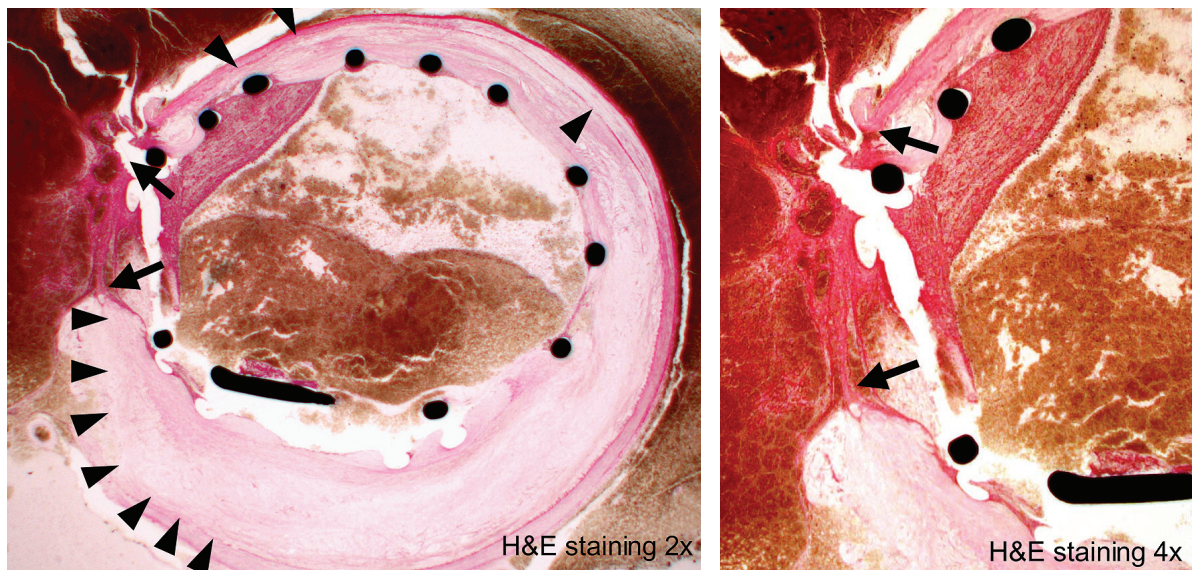

**Figure 5** Cross sectional specimen of the ruptured part shows complete disconnection of the muscular layer (arrows) and disrupted part is covered only with fibrin. Multiple disruptions (arrowheads) of the elastic lamina are observed especially at the margin of the intimal hypertrophy.

high risk of intraplaque dissection, plaque dislodgement and high rate of re-stenosis<sup>16-19</sup>.

Recent technical evolution for coronary stents improved the rigidity and trackability of the devices, and made them available to navigate into intracranial arteries. Since late 1990's, clinical applications of coronary stent are started for treating intracranial arterial stenosis. In the previously reported 56 cases, morbidity due

to brainstem infarction was 7% (four cases) and mortality was 9% (five cases)<sup>1-11</sup>.

In our case, thickened arterial wall was fibrous but not the atheromatous plaque and the elastic lamina was multiply disrupted. The arterial wall ruptured at the margin of the plaque where the elastic lamina was absent. This pathological result suggests that the arterial wall had multiple fragile parts due to disrup-



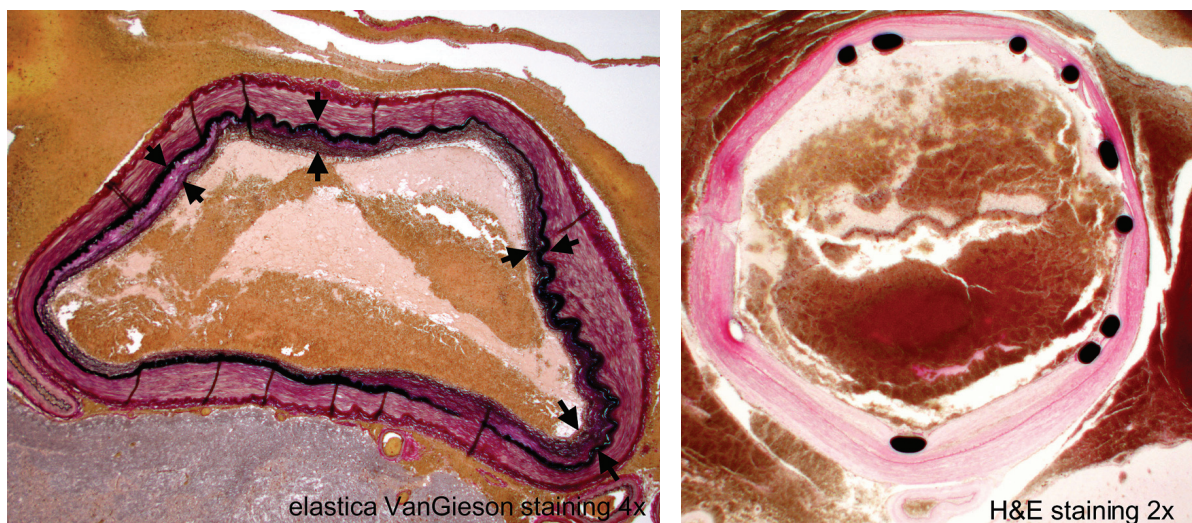

**Figure 6** Cross sectional image of basilar artery proximally to the stent (left) and distal end of the stent (right) obtained from autopsied specimen shows hypertrophic elastic lamina with duplication (arrows).

tion of elastic laminar. In the simple balloon angioplasty for intracranial arteries, 50% residual stenosis after angioplasty was considered as a safety result<sup>15</sup>.

In the stent-assisted angioplasty, placing the stent to fit the surrounding arterial wall is necessary and has the risk of arterial wall disruption at the lesion. Discreet decision is important to indicate the stent-assisted angioplasty for intracranial arteries.

## Conclusions

Stent-assisted angioplasty is a fascinating alternative for treating intracranial artery. But the detailed structure of the lesion cannot be investigated with the examinations at present. The arterial wall with sclerosis has multiple disruption of the elastic lamina and is fragile. Discreet indication is necessary for the stent-assisted angioplasty for intracranial arteries.

## References

- 1 Lanzino G, Fessler RD et Al: Angioplasty and stenting of basilar artery stenosis: Technical case report. *Neurosurgery* 45: 404-407, 1999.
- 2 Horowitz MB, Pride GL et Al: Percutaneous transluminal angioplasty and stenting of midbasilar stenosis: Three technical case reports and literature review. *Neurosurgery* 45: 925-930, 1999.
- 3 Gornitz CR, Misra VK et Al: Elective stenting of symptomatic basilar artery stenosis. *Stroke* 31: 95-99, 2000.
- 4 Joseph GJ, Goldstein J et Al: Endovascular stenting of atherosclerotic stenosis in a basilar artery after unsuccessful angioplasty. *Am J Radiol* 174: 383-385, 1999.
- 5 Phatouros CC, Lefler JE et Al: Primary stenting for high-grade basilar artery stenosis. *Am J Neuroradiol* 21: 1744-1749, 2000.
- 6 Piotin M, Blank R et Al: Primary basilar artery stenting: Immediate and long-term results in one patient. *Am J Radiol* 175: 1367-1369, 2000.
- 7 Rasmussen PA, Perl II J et Al: Stent-assisted angioplasty of intracranial vertebrobasilar atherosclerosis: An initial experience. *J Neurosurg* 92: 771-778, 2000.
- 8 Levy EI, Horowitz MB et Al: Transluminal stent-assisted angioplasty of the Intracranial vertebrobasilar system for medically refractory, posterior circulation ischemia: Early results. *Neurosurgery* 48: 1215-1223, 2001.
- 9 Barakate MS, Snook KL et Al: Angioplasty and stenting in the posterior cerebral circulation. *J Endovasc Ther* 8: 558-565, 2001.
- 10 Gondim FAA, Cruz-Flores et Al: Angioplasty and stenting for symptomatic basilar artery stenosis. *J Neuroimaging* 12: 55-58, 2002.
- 11 Levy EI, Hanel RA et Al: Comparison of periprocedure complications resulting from direct stent placement compared with those due to conventional and staged stent placement in the basilar artery. *J Neurosurg* 99: 653-660, 2003.
- 12 Ausman JI, Shrontz CE et Al: Vertebrobasilar insufficiency: A review. *Arch Neurol* 42: 803-808, 1985.
- 13 Ahuja A, Guterman LR et Al: Angioplasty for basilar artery atherosclerosis. *J Neurosurg* 77: 941-944, 1992.
- 14 Higashida RT, Tsai FY et Al: Transluminal angioplasty for atherosclerotic disease of the vertebral and basilar arteries. *J Neurosurg* 78: 192-198, 1993.
- 15 Nakatsuka H, Veda T et Al: Successful percutaneous transluminal angioplasty for basilar artery stenosis: Technical case report. *Neurosurgery* 39: 161-164, 1996.
- 16 Clark WM, Barnwell SL et Al: Safety and efficacy of percutaneous transluminal angioplasty for intracranial atherosclerotic stenosis. *Stroke* 26: 1200-1204, 1995.
- 17 Higashida RT, Tsai FY et Al: Cerebral percutaneous transluminal angioplasty. *Hart Dis Stroke* 2: 497-502, 1993.
- 18 Kellogg JX, Nesbit GM et Al: The role of angioplasty in the treatment of cerebrovascular disease. *Neurosurgery* 43: 549-556, 1998.
- 19 Yokote H, Terada T et Al: Percutaneous transluminal angioplasty for intracranial arteriosclerotic lesions. *Neuroradiology* 40: 590-596, 1998.

Hisashi Nagashima, M.D.  
Interventional Neuroradiology  
Center, Aizawa Hospital  
2-5-1 Honjo  
Matsumoto 390-8510, Japan