

“Mirror-Image” Bilateral Giants: Intracavernous Carotid Artery Aneurysms

M.B. DÍAZ, F.C. MERCADO, L.A. LEMME PLAGHOS

Health Sciences University, Barcelò Foundation, La Rioja, Argentina

Key words: intracavernous aneurysm, internal carotid artery, renal artery stenosis, giant symmetrical aneurysm

Summary

The literature on the incidence of “mirror image” bilateral giant intracavernous aneurysms, their symptoms and their association with other entities is reviewed, with a brief comment on their evolution and treatment.

A case of “mirror image” bilateral giant intracavernous aneurysms in a 76-year-old man who presented a sudden diplopia with pupillary sparing is reported. A CT scan showed parasellar images and dolichomega circle of Willis arteries that enhanced with endovenous contrast. MRI and angiography disclose bilateral aneurysms in detail, associated with an anomalous origin of the left common carotid artery and bilateral renal artery stenosis.

Introduction

One to five percent of intracranial aneurysms are located in the intracavernous segment of the internal carotid artery where giant aneurysms are also frequently found^{1,2,3}.

Bilateral aneurysm of both intracavernous carotid arteries has been regarded as a rare finding^{4,5,6}. Eguchi et Al. reported 28 cases in their paper in 1982⁷, Linskey et Al.¹ observed it in 21% of their cases of intracavernous carotid aneurysms which would suggest that their bilateralism is not so rare as had been thought.

The incidence of “mirror-image” bilateral giant intracavernous carotid artery aneurysms

has not been defined to date. In many reported cases, they were not symmetrical in location or size. An association of such aneurysms with bilateral stenosis of renal arteries^{8,9} and anatomical variants in the origin of the aortic vessels has been even less frequent.

We also report a case of “mirror-image” bilateral giant intracavernous carotid artery aneurysms associated with an anatomical variation consisting in the common origin of the left internal carotid with the brachiocephalic arterial trunk, and stenosis of both renal arteries.

Case Report

A 76-year-old man presented permanent vertical diplopia without associated headache five days prior to consultation. He had suffered an acute myocardial infarct nine years earlier.

On ophthalmoscopic examination there was grade II angiosclerosis, anisocoria due to left mild pupillary dilation with bilaterally preserved photomotor reflexes, paresia in left eye downward movements, and mild ipsilateral palpebral ptosis.

A contrast enhanced CT scan revealed an aneurysmatic enlargement of both carotid syphons (figures 1 and 2). A magnetic resonance scan showed their patency, with the hypophysis laterally displaced and reduced to a strip that homogeneously reinforced after administration of gadolinium (figure 3). The basilar artery was elongated, with a mild increase in

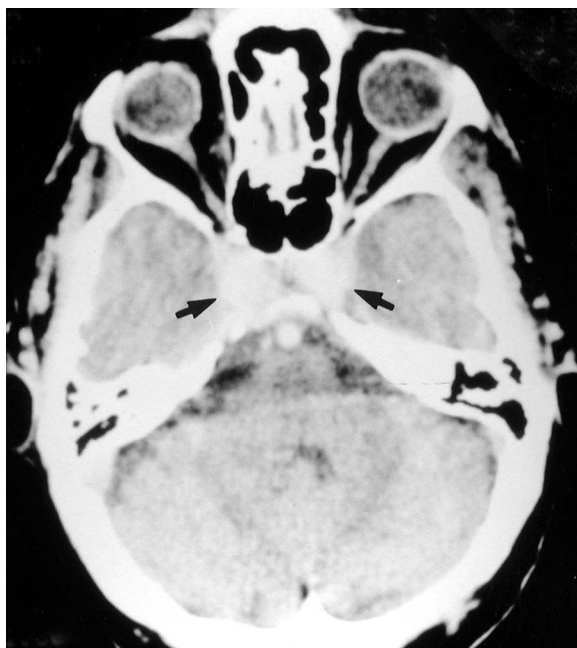

Figure 1 Axial contrast enhanced CT scan shows bilateral parasellar hyperdense lesions (arrows).



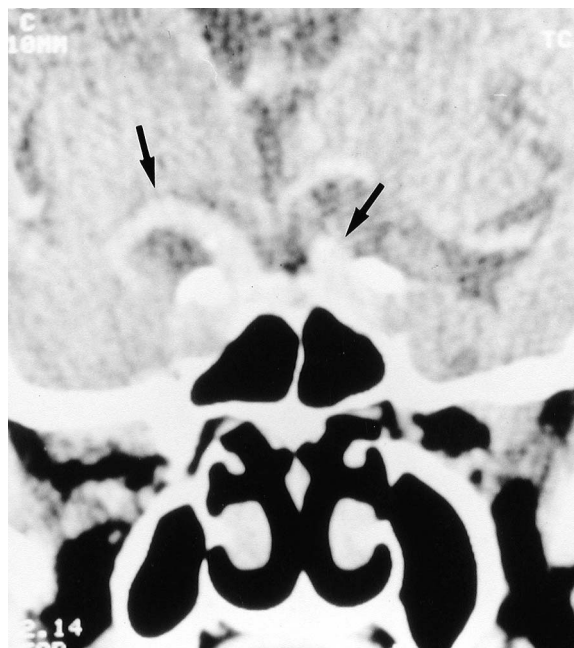

Figure 2 Coronal contrast enhanced CT scan through the sellar region shows bilateral intracavernous aneurysms and ectatic carotid arteries (arrows).

caliber that caused elevation and forward shifting of the mamillopontine region, distorting the third ventricle (figure 4).

In proton density and T2 images, there were hypertensive focal areas in the white matter of both brain hemispheres and the left cerebellar hemisphere. A MRI scan angiography showed mirror-image bilateral giant intracavernous aneurysms, with tumor-like growth at the sella turcica (figure 5).

Seven days after the first examination, the patient presented left retroocular headache and increased diplopia. An aortography showed a marked flexuosity of the aortic arc and primitive carotid arteries, the left one arising from a common trunk with the right one (figure 6). The bifurcations of both carotids did not present stenosis and giant fusiform aneurysmal dilations lay on the intracavernous carotid segments (figure 7).

Supraclinoid segments of both carotids, and their branches, as well as the basilar and its branches were elongated but they did not present stenosis or aneurysms.

Further study with thoracic and abdominal aortic angiography was performed to detect peripheral associations. The aorta and iliac arteries were dilated and elongated, with abundance

of calcified atheromas. The right renal artery showed a mild stenosis (less than 50 percent) at the point of origin, while the left renal artery presented a moderate stenosis (60 to 70 percent) about one centimetre away from the ostium, associated with a mild reduction in size of the ipsilateral renal parenchyma (figure 8). The superior mesenteric artery was appropriately opaque and the celiac trunk showed a flexuous course.

Prolactin and serum somatotropin values were 5.8 ng/ml and 0.46 ng/ml respectively (normal values: 3-13 ng/ml and up to 5.0 respectively in men).

After ten days of hospitalization, the patient's condition improved; he was free from diplopia and headaches. Later on he suffered two transient episodes of diplopia and paresthesia of the first and second branches of the left fifth nerve, which lasted between seven and 20 days, and spontaneously subsided.

The case was assessed jointly with the Service of Neurosurgery. It was agreed that no surgical or endovascular treatment was required because the symptoms had spontaneously subsided; the patient's age and clinical condition were also taken into account.



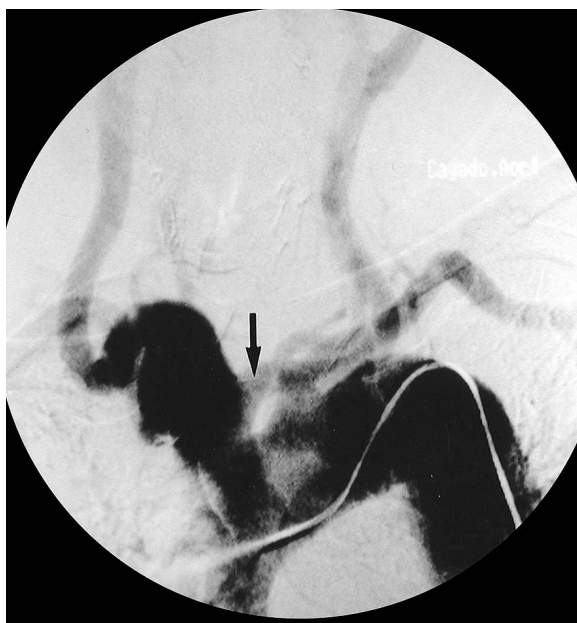

Figure 6 Aortic angiogram shows common origin of the innominate artery and left common carotid artery (arrow).



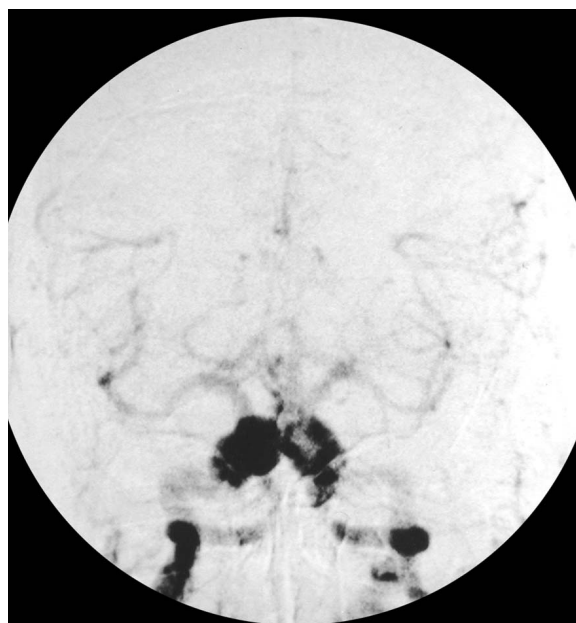

Figure 7 Intracranial angiogram AP view with both “mirror-image” intracavernous aneurysms.

internal carotid artery) in 80 patients, Day¹⁷ found that 45% of those patients had at least one other intracranial aneurysm. In six out of 80 patients, there were bilateral aneurysms.

Aneurysms may be classified according to

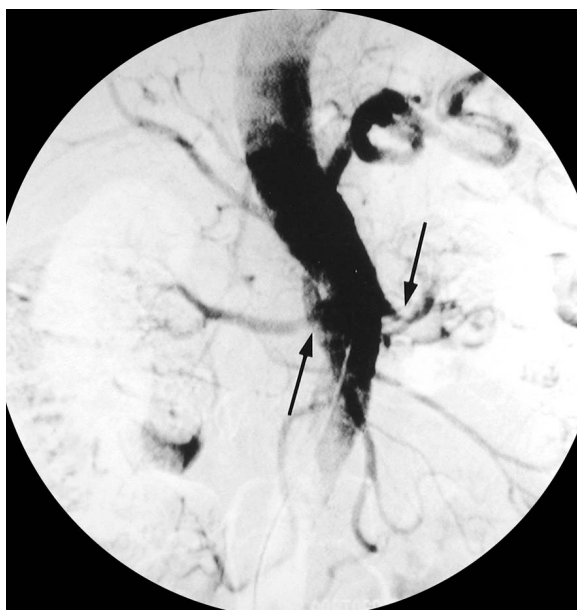

Figure 8 Abdominal aorta angiogram shows bilateral renal artery stenosis (arrows).

their size into: small aneurysms (<1 cm in diameter), large (1 to 2.5 cm), or giant (>2.5 cm). The majority of intracavernous carotid artery aneurysms are less than 2.5 cm (34% are small; 48% are large), while giant aneurysms (>2.5 cm in diameter) only represent 16% in Linksky's series, and vary between three and 39% in the literature^{1,12,18,19}. Most giant aneurysms have been reported to arise from the anterior genu, others in the horizontal segment, and finally, from the posterior genu of the carotid artery¹.

Intracavernous symptomatic aneurysms produce symptoms and signs of vascular or compressive origin. Vascular manifestations consist in subarachnoid hemorrhage, spontaneous cavernous carotid fistula, or generalised epistaxis due to rupture into the sphenoid sinus³. Subdural haematomas, embolic and distal ischemic phenomena, and thrombosis of the internal carotid artery are less frequent events²⁰. Compressive phenomena are subject to the direction of the expansion of the aneurysmal sac. Anterior growth can produce superior orbital fissure syndrome²¹; posterolateral growth may erode into the petrous bone and cause hypacusia or hemorrhagic otitis; medial growth, by compressing the pituitary stalk, can result in disinhibition of prolactin secretion; finally, lat-

eral growth may lead to a cavernous sinus syndrome¹.

Pupillary behaviour is variable. Mydriasis due to lesions of parasympathetic fibres of the third nerve; myosis due to sympathetic alteration at the level of the pericarotid plexus, and medium sized, areflexic pupils have also been reported. Pupillary indemnity is frequently mentioned in this pathology in spite of third nerve participation^{9,22-31}. A differential diagnosis is imperative in cases of myasthenia gravis with symmetrical or asymmetrical bilateral ophthalmoplegia, and neuropathy of the third nerve of diabetic origin in unilateral cases²⁸.

Among endocrine alterations, increase in prolactin has been reported which, added to ophthalmoplegia and headaches, demands a differential diagnosis with prolactinoma^{28,32,33}, although some associations of intracavernous aneurysms with somatotrophic adenomas have also been reported³³⁻³⁸.

No association of intracavernous aneurysms with bilateral renal obstruction has been found in the literature, except for one patient with fibromuscular dysplasia reported by Hirsch et Al. in 1975^{8,29}. In this case, aortic angiographic imaging compatible with atherosclerosis, added to the cardiac precedent and the absence of characteristic arterial lesions, does not allow for a diagnosis of fibromuscular dysplasia, generally associated with non-giant saccular aneurysms^{29,39}, or pseudoaneurysms due to dissection of the arterial wall.

Prognosis of giant aneurysms in general is that they are tolerable, as the aneurysmal sac growth is slow, and possibilities of rupture - in cases of strictly intracavernous aneurysms - are scarce. Only 1.4% develops subarachnoid haemorrhage¹, a percentage that increases in cases of intracavernous aneurysms on the border with the ophthalmic segment⁷.

Treatment of intracavernous aneurysms is indicated in cases of symptomatic aneurysm¹⁹. They can be surgically approached from the base of the skull⁴⁰, or through the transarterial route by selective embolization with preservation of the parent vessel, or by balloon trapping, depending on the aneurysm's characteristics and circle of Willis circulation⁴¹. In cases of asymptomatic aneurysms, invasive treatment should be avoided due to the benign nature of these aneurysms^{19,42}.

In our case, a conservative approach was adopted in view of the remission of symptoms. Should treatment have been indicated, it would have been applied to the symptomatic side only, avoiding surgical or endovascular trapping to prevent haemodynamic overcharge of the opposite carotid artery where an increase in blood flow might have induced an increase in the size of the corresponding aneurysmal sac, and risk of making it also symptomatic.

References

- 1 Linskey MB, Sekhar Let Al: Aneurysms of the intracavernous carotid artery: Clinical presentation, radiographic features, and pathogenesis. *Neurosurgery* 26: 71-79, 1990.
- 2 Spaziante R, De Chiara A et Al: Intracavernous giant fusiform aneurysms of the carotid artery treated with Gianturco coils. *Eurochirurgia* 29: 34-41, 1986.
- 3 Crow, WN, Scott B et Al: Massive epistaxis due to pseudoaneurysm. *Arch. Otoralyngol Head Neck Surg* 118: 321-324, 1992.
- 4 Bar.ker WF: Mycotic aneurysms. *Ann Surg* 139: 84-89, 1954.
- 5 Deeb ZL, Schimel S et Al: Diagnosis of bilateral intracavernous carotid artery aneurysms by computed tomography. *J. Comput Assist Tomogr* 10: 121-127, 1986.
- 6 Winter RK, Hourihan MD et Al: Bilateral giant intracavernous carotid aneurysms in a 16-year-old boy. *Neuroradiology* 31: 284-286, 1989.
- 7 Eguchi T, Nakagomi T, Teraoka A: Treatment of bilateral mycotic intracavernous carotid aneurysms. *J Neurosurg* 56: 443-447, 1982.
- 8 Hirsch CS, Roessmann V: Arterial dysplasia with ruptured basilar artery aneurysms: Report of a case. *Hum Pathol* 6: 749-758, 1975.
- 9 Kasoff I, Kelly DL Jr: Pupillary sparing palsy from internal carotid aneurysms. Case report. *J. Neurosurg* 42: 713-717, 1975.
- 10 Sahs AL, Perret GE et Al: Intracranial aneurysms and subarachnoid hemorrhage: A Cooperative Study. JB Lippincott, Philadelphia, 1969.
- 11 Fox AJ, Viñuela F et Al: Use of detachable balloon for proximal artery occlusion in the treatment of unclippable cerebral aneurysms. *J Neurosurg* 66: 40-46, 1987.
- 12 Keraver Y, Sindou M, Gaston A: Surgical occlusions of the carotid artery for treatment of giant aneurysms in the cavernous sinus. In *Proceedings of the International Symposium of Cavernous Sinus*. Ljubljana, Yugoslavia, June-July: 235-253, 1986.
- 13 Krayenbuhl H: Klassifikation und Klinische Symptomatologie der Zerebralen aneurysmen. *Ophthalmologica* (Basel) 167: 122-164, 1973.
- 14 Locksley HB: Natural history of subarachnoid hemorrhage, intracranial aneurysms, and arteriovenous malformation. *J Neurosurg* 25: 219-239, 1966.
- 15 Scialfa G, Vaghi A et Al: Neuroradiological treatment of carotid and vertebral fistulas and intracavernous aneurysms. *Neuroradiology* 24: 13-25, 1982.
- 16 Suzuki J: Multiple aneurysms: Treatment, in Pia HW, Langmaid C, Zierski J (eds): *Cerebral Aneurysms: Advances in Diagnosis and Therapy*. Springer Verlag New York, 352-363, 1979.
- 17 Day AL: Aneurysms of the ophthalmic segment J *Neurosurg* 72: 677-691, 1990.
- 18 Berenstein A, Ransohof J et Al: Intravascular treatment of giant aneurysms of the cavernous carotid and vertebral arteries: Functional investigation and embolization. *Surg Neurol* 21: 3-12, 1984.
- 19 Morley TP, Barr HW K: Giant intracranial aneurysms, Diagnosis, course and management. *Clin Neurosurg* 15: 73-94, 1968.
- 20 Truffert A, Jouvenot M et Al: Thrombose de la terminaison de l'artère carotide interne compliquant anévrisme géant. *Rev Neurol* (Paris) 149: 418-421 1993.
- 21 Postma MP, Seldomridge GW, Vines FS: Superior orbital fissure syndrome and bilateral internal carotid pseudoaneurysms. *J Oral Maxillofac* 48: 503-508, 1990.
- 22 Barr HW, Blackwood W, Meadows SP: Intracavernous aneurysms. A clinical pathological report *Brain* 94: 607-622, 1971.
- 23 Bartleson JD, Trautman LC, Sundt T: Minimal oculomotor nerve paresis secondary to unruptured intracranial aneurysms. *Arch Neurol* 43: 1015-1020, 1986.
- 24 Cogan DG, Mount HT: Intracranial aneurysms causing ophthalmoplegia. *Arch Ophthalmol* 70: 757-771, 1963.
- 25 Hausser CO, Ouaknine GB et Al: Aneurysmes Intracraniens Multiples Associes a un Hyperaldostérisme Primaire. *Rev Neurol* (Paris) 141. 1: 46-48, 1985.
- 26 Jaeger R: Aneurysms of intracranial carotid artery: Syndrome of frontal headache with oculomotor nerve paralysis. *JAMA* 142: 304-310, 1950.
- 27 Kupersmith MI, Berenstein A et Al: Percutaneous transvascular treatment of giant carotid aneurysms: Neuro-ophthalmologic findings. *Neurology* 34: 328-335, 1984.
- 28 Mindel JS, Charney 1Z: Bilateral intracavernous carotid aneurysms presented as pseudo-ocular myasthenia gravis. *Tr. Am. Ophth. Soc* vol LXXXVII: 445-462 1989.
- 29 Rebollo M, Quintana F, Combarros O: Giant aneurysms of the intracavernous carotid artery and bilateral carotid fibromuscular dysplasia. *J Neurol Neurosurg Psychiatry* Letter 284-285, 1983.
- 30 Terry 1 E, Strout T: A pupil-sparing oculomotor palsy from a contralateral giant intracavernous carotid aneurysms. *J Am Optom Assoc* 61: 640-645, 1990.
- 31 Green WR, Hachett E R, Schleizinger NS: Neuro-ophthalmologic evaluation of oculomotor nerve paralysis. *Arch Ophthalmol* Aug 72: 154-167, 1964.
- 32 Mindel 1S, Sachdev VP et Al: Bilateral intracavernous carotid aneurysms mimicking a prolactin-secreting pituitary tumor. *Surg Neurol* 19: 163-167, 1983.
- 33 Weir B: Pituitary Tumors and Aneurysms: Case Report and Review of the Literature. *Neurosurgery* 30: 585-591, 1992.
- 34 Gouaze A, Salles M et Al: Aneurysmes geants des siphons carotidiens et acromegalie. *Rev Oto-Neuro Ophthalmol* 29: 200-201, 1967.
- 35 Jakubowsky L, Kendall B: Coincidental aneurysms with tumours of pituitary origin. *J Neurol Neurosurg Psychiatry* 41: 972-979, 1978.
- 36 Schenk VWD, Solleveld H: Multiple aneurysms in a case of acromegaly. *Psychiatr Neurol Neurochir* 71: 309-317, 1968.
- 37 Wakai S, Fukushima T et Al: Association of cerebral aneurysm with pituitary adenoma. *Surg Neurol* 12: 503-507, 1979.
- 38 Muraoka K, Hokama Y et Al: No Shinkei-Geka. *Jul* 10(7): 747-751, 1982.
- 39 Bolander H, Hassler O et Al: Cerebral aneurysms in an infant with fibromuscular hyperplasia of the renal arteries. Case report. *J Neurosurg* 49: 756-759, 1978.
- 40 Dolenc V, CerK M et Al: Treatment of the intracavernous aneurysms of the internal carotid artery and carotid cavernous fistulas by direct approach. In *Proceedings of the International Symposium of the Cavernous Sinus*. Ljubljana, Yugoslavia, June-July 190-200, 1986.
- 41 Polin SR, Shaffiey ME et Al: Medical management in the endovascular treatment of carotid-cavernous aneurysms. *J Neurosurg* 84: 755-761, 1996.
- 42 Kupersmith M, Hurst R et Al: The benign course of cavernous carotid artery aneurysms *J Neurosurg* 77: 690-693, 1992.

Manuel B. Díaz, M.D.
Ruta 5 and 38
5300 La Rioja
Argentina