

Fenestrated Anterior Cerebral Artery with Associated Arterial Anomalies

Case Reports and Literature Review

S.J. DIMMICK, K.C. FAULDER

Department of Radiology, Royal North Shore Hospital; Sydney, Australia

Key words: fenestration, aneurysm, angiography, computed tomography

Summary

Fenestration of the A2 segment is extremely rare. Cerebrovascular fenestration may be associated with an increased incidence of cerebral aneurysm and other vascular anomalies. Two case reports are presented which identify a fenestration of the A2 segment and other normal variations of the intra-cerebral circulation.

A review of the literature has been undertaken to determine the prevalence and embryology of anterior cerebral artery fenestrations, their clinical significance and the association with aneurysm formation and other intracranial vascular anomalies.

Case Reports

Case 1: A fenestrated A2 segment was demonstrated on both CT angiogram and angiography in a 62-year-old woman, who initially presented after a syncopal episode while driving resulting in a high speed motor vehicle accident. A small subarachnoid haemorrhage was noted on a non contrast CT scan of the brain with blood within the sulci in the right frontoparietal region. At the time of presentation, this was deemed to be a traumatic subarachnoid haemorrhage and was not further investigated during the initial admission. The patient was reviewed by a neurologist three months later who ordered a CT angiogram.

Multi-detector CT (MDCT) angiogram and

subsequent formal digital subtraction angiography demonstrated a 3 mm aneurysm of the anterior communicating artery (ACoMA). In addition to the fenestrated A2 segment, several vascular developmental anomalies were also demonstrated including a fenestrated ACoMA, a hypoplastic left A1 segment and a right hypoglossal artery (Figures 1-3). The aneurysm of the ACoMA was treated by balloon assisted coil embolization one month later due to the possibility that it was the source of the subarachnoid haemorrhage. The patient was discharged without neurological compromise.

Case 2: A 42-year-old woman presented to the emergency department with a sudden onset of a severe headache. The patient's father had died aged 34 of an atraumatic intra-cerebral haemorrhage. The cause for this haemorrhage had not been identified. MDCT angiography of the neck and Circle of Willis identified a fenestrated right A2 segment. Other normal variations that were identified included the left A2 segment arising from the proximal A1 segment and a hypoplastic right A1 (Figure 4). No intracerebral aneurysm was identified. The patient did not undergo formal angiography.

Discussion

A fenestration has previously been described as the division of the arterial lumen, with resulting separate channels, each with its own en-

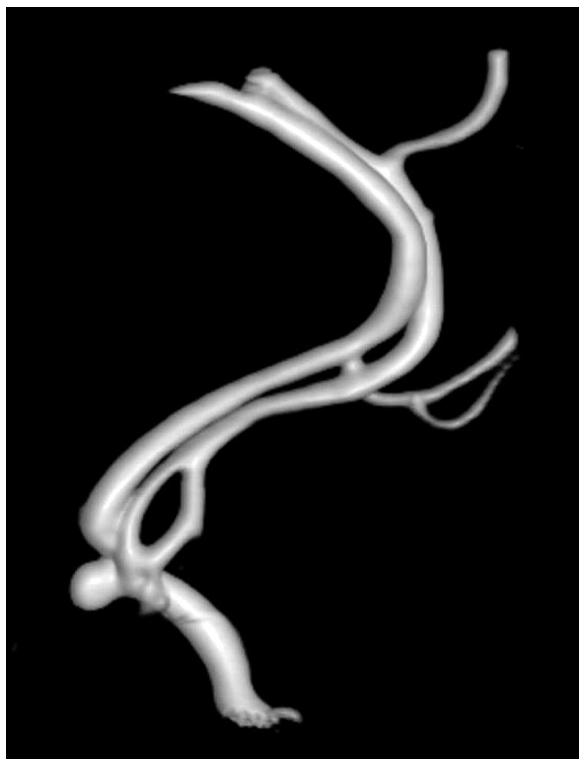

Figure 1 3D reconstruction of the right ICA angiogram (case 1) demonstrating the A2 segment fenestration and an aneurysm arising from the anterior communicating artery.

dothelial and muscularis layer, however, these separate arterial channels may or may not share the adventitia¹. Fenestrations are more common in the vertebrobasilar arteries².

Fenestrations of the anterior cerebral artery (ACA) are predominantly observed within the distal A1 segment³ or the anterior communicating artery. The incidence of fenestration of the A1 segment is between 0-4%⁴ on anatomical studies and 0.058% on angiographic studies². The reported incidence of fenestration of the AComA is 5.3% on angiography⁵ and 7.5-40% in autopsies⁶.

Fenestration of the A2 segment has been described anatomically by Vucetic⁷ during dissection of 200 fetuses at 20-40 weeks gestation. Four cases were demonstrated in this study. Uchino et al⁸ provided a brief description of one case of fenestrated A2 on MRI angiography. Unfortunately, no imaging of this finding was provided and little detail is offered by the authors to allow comparison with our reported cases. They describe the fenestration as small and slit-like. The subject in case 1 of this paper

had an ovoid shaped fenestration. A single case of a slit-like fenestration in an azygous A2 was also described by Uchino et al⁸.

The aetiology of fenestrations of the A1 and A2 segments is not well understood^{3,9}. In embryos of 4-5.7 mm (28-30 days), the cranial and caudal divisions of the internal carotid artery (ICA) are formed¹⁰. The cranial division of the ICA constitutes the primitive olfactory artery, which in turn, gives off the anterior choroidal and middle cerebral arteries¹¹. In embryos of 11.5-18 mm (41-48 days) the primitive olfactory artery has two branches, the main (original) vessel to the nasal fossa, and a secondary, more medial vessel which represents the future continuation of the ACA¹¹. At the end of this stage, the more medial artery is joined by its counterpart on the opposite side by a plexiform anastomosis. The networking vessels in this anastomosis gradually coalesce to form a single AComA. Padget¹² demonstrated fenestrations in this region in a 14-mm embryo, with persistence of the fenestrations in 18- and 24-mm embryos. The fenestrations, however, were not present in the 43-mm embryo.

The primitive olfactory artery also participates in the plexiform anastomosis but gradually disappears. It is postulated that the fenestrations in this region are remnants of the plexiform anastomosis, especially between the primitive olfactory artery and the ACA^{12,13}.

Unfortunately, this hypothesis may possibly only be applied to fenestrations of the A1 segment and AComA. Consideration of other normal variants of the A2 segment may also assist in determining an embryological cause for fenestrations of this artery. These variants include an azygos A2 and trifurcation of the A2 segment.

An azygos ACA is a more common normal variant of the A2 segment which represents a single trunk that supplies both hemispheres. The incidence of azygos ACA ranges from 0 to 5%¹⁴. Padget described a vessel sited at the midline at the 24-mm stage that she called the median artery of the corpus callosum which arises from the AComA, courses parallel to, and behind the normal pericallosal artery and supplies the corpus callosum, septal nuclei, septum pellucidum, rostral portions of the fornix, and a portion of the frontal lobes^{10,12}. This vessel normally involutes as the ACA segments distal to the AComA develop. The formation of an azygos A2 segment is thought to result from

abnormal fusion of the paired A2 from the medial branch of the primitive olfactory artery at the 16-mm stage of embryonic development, or because of persistence of the median artery of the corpus callosum at the 20- to 24-mm stage and regression or lack of development of the ACAs^{12,15,16}. The definitive aetiology of an azygos A2, however, remains uncertain¹⁰.

Trifurcation of the A2 segment is another common normal variant which is defined as three A2 segments. The reported incidence of a trifurcation of the A2 segments arising from the AComA varies from 2 to 13%¹⁷. This normal variant most likely represents two normal A2 segments and an additional vessel which is a persisting embryonic median artery of the corpus callosum.

It may be postulated that anastomosis of the proximal portion of the median artery of the corpus callosum and regression of the remainder of the artery with the proximal A2 segment may result in an A2 fenestration.

Krigg et Al (2007) recently proposed a revised nomenclature which defines fenestrations, segmentally unfused arteries and duplications. A fenestration is defined as a single artery with two luminal channels and may be due to a nerve or other anatomical structures "piercing" the artery. These are typically encountered in the vertebral artery or the ICAs in the neck¹⁸.

Segmentally unfused arteries constitute a lack of fusion of embryologically paired vessels. Duplications can occur where the "double lumen" is due to two embryologically different vessels that fuse during development and an additional vessel persists. This is distinct from a fenestration where the two lumina correspond to a single artery¹⁸.

Duplications are reported to occur in the ICA (segmental agenesis of the first ICA segment with reconstitution of the distal ICA via different arteries from the ascending pharyngeal artery system), the ACAs with duplicated vessels and persistent infraorbital origin of the ACAs or at the vertebrobasilar junction¹⁸.

Using this nomenclature, Krings et Al reported a case of a segmental unfused basilar artery which would previously have been described as a fenestration. Embryologically, this anomaly fits the definition as there is failure of fusion of the longitudinal arteries which form the basilar artery¹². However, due to the uncertainty of the embryological aetiology of the



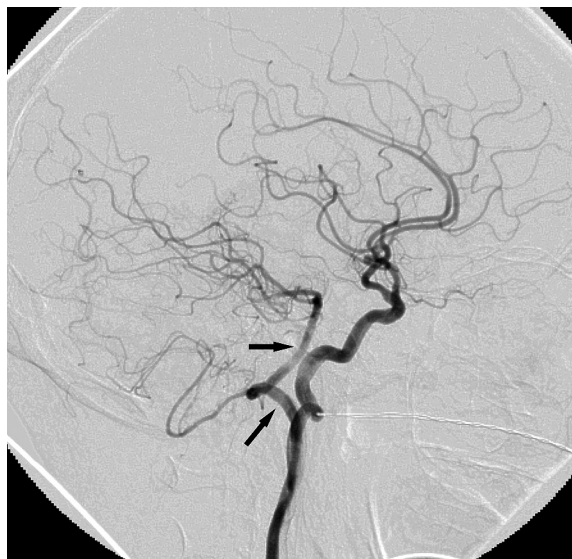

Figure 2 Frontal projection of right ICA angiogram (case 1) demonstrates the persistent hypoglossal artery (black arrows).

same anomaly within the anterior cerebral arteries an exact label is difficult. If, for example, A2 fenestration is due to remnants of the plexiform anastomosis, especially between the primitive olfactory artery and the anterior cerebral artery then this anomaly would more appropriately be described as an unfused A2 segment. However, if this anomaly arises due to

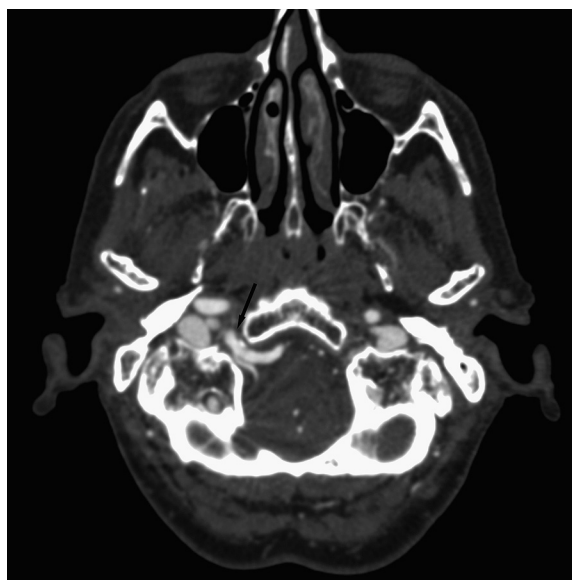

Figure 3 Axial image obtained from MDCT angiogram (case 1) shows the right hypoglossal artery entering the intra-cranial cavity via the hypoglossal canal (black arrow).

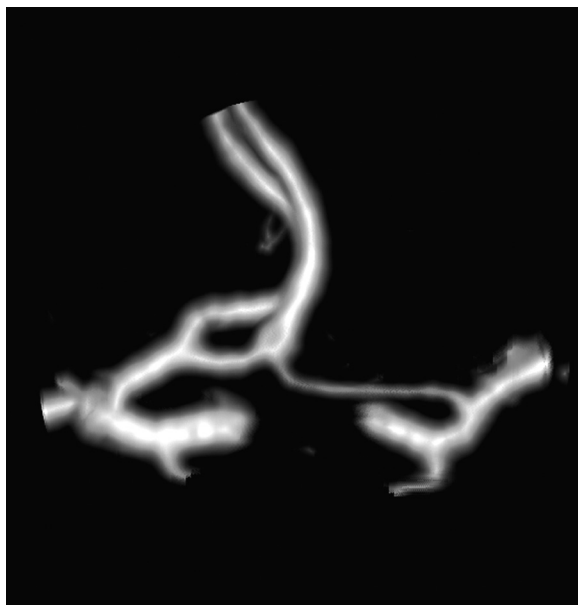

Figure 4 PA projection of 3D image from MDCT angiogram (case 2) shows a fenestrated right A2 segment, hypoplastic right A1 segment and the proximal left A2 arising proximally from the A1 segment.

an attachment to a median artery of the corpus callosum, then the term duplication is best applied. The nomenclature proposed by Krings et al therefore may not be as easily applied to a “fenestration” of the A2 segment.

Case one of this report demonstrated a 3 mm aneurysm associated with a fenestration of the AComA. One third of all cerebral aneurysms arise in the region of the AComA complex¹¹. Most fenestrations, however, occur in the posterior circulation and are not associated with aneurysm formation. Some authors therefore postulate that intracranial fenestrations do not have a higher risk of aneurysm formation^{2,11}. Other authors report that ACA fenestration is frequently associated with an aneurysm at the proximal end of the fenestrated segment and therefore hypothesize there is a definite link²².

The lateral walls of a fenestrated artery have a normal intrinsic architecture. However, the media layer is absent at the base of the medial wall and in addition, the subendothelium is thin and there is discontinuity of the elastin layer^{23,24}. Cerebral artery bifurcations have been demonstrated to have a similar structural anatomy^{24,25}. It has been postulated that sites of fenestrations may represent an incomplete maturation process of the arterial wall and contain “weaker”, less mature endothelial cells, which

may later develop arterial aneurysms²⁶. A further hypothesis for the formation of aneurysms at sites of fenestration is the defect of the tunica media at the proximal end of the duplication may create turbulent flow at the site of bifurcation¹. Uchino et al⁸ reported that 14% of AComA aneurysms are associated with a hypoplastic A1. They postulated that AComA aneurysms frequently occur in patients with an asymmetric A1 segment due to haemodynamic stress⁸.

Multiple further aetiologies have been suggested for the development of intracranial aneurysms. These include haemodynamic stresses, genetic and environmental factors. Genetic predisposition has been linked to both a locus on chromosome 17¹⁹, a linkage site on chromosome 3¹⁹ and polymorphisms within the kallikrein gene cluster²⁰. Certain disorders may also predispose an individual to develop intracranial aneurysms. These include autosomal dominant polycystic kidney disease (chromosome 16) and fibromuscular dysplasia²¹.

Case one of this report also demonstrated a persistent hypoglossal artery. The persistent hypoglossal artery is the second most common carotid-basilar anastomosis⁶. The incidence of this anomaly is estimated as 0.027-0.26%¹. A persistent hypoglossal artery may be associated with an increased incidence of aneurysm. Persistent primitive anastomoses are postulated to be associated with a higher risk of cerebral aneurysm formation, both involving the persistent embryological vessel as well as occurring elsewhere in the cerebral vasculature. It may be hypothesized that a cluster of vascular abnormalities and aneurysms may be secondary to halting of the normal cerebrovascular development at a primitive stage indicating an underlying genetic vascular abnormality. The aetiology of intracranial aneurysm formation may therefore be more complex than simple flow dynamics alone.

Conclusions

This paper presents the radiological findings of two cases of a rare fenestration of the A2 segment of the anterior cerebral artery. On review of the literature, the aetiology of fenestrations of the anterior cerebral artery remain unclear and there is no consensus whether fenestrations of intracranial arteries predispose individuals to aneurysm formation.

References

- 1 Parmar H, Sitoh YY, Hui F: Normal variants of the intracranial circulation demonstrated by MR angiography at 3T. *Eur J Radiol* 56: 220-228, 2005.
- 2 Sanders WP, Sorek PA, Mehta BA: Fenestration of intracranial arteries with special attention to associated aneurysms and associated anomalies. *Am J Neuroradiol* 14: 675-680, 1993.
- 3 Friedlander RM, Ogilvy CS: Aneurysmal subarachnoid hemorrhage in a patient with bilateral A1 fenestrations associated with an azygos anterior cerebral artery. Case report and literature review. *J Neurosurg* 84: 681-684, 1996.
- 4 Ito J, Washiyama K et Al: Fenestration of the anterior cerebral artery. *Neuroradiol* 21: 277-280, 1981.
- 5 de Gast AN, van Rooij WJ, Sluzewski M: Fenestrations of the anterior communicating Artery: Incidence on 3D angiography and relationship to aneurysms. *Am J Neuroradiol* 29: 296-298, 2008.
- 6 Caldemeyer KS, Carrico JB, Matthews VP: The radiology and embryology of anomalous arteries of the head and neck. *Am J Radiol* 170: 197-203, 1998.
- 7 Vucetic RR: Segmental duplication of the fetal anterior cerebral artery. *J Anat* 192: 431-434, 1998.
- 8 Uchino A, Nomiya K et Al: Anterior cerebral artery variations detected by MR angiography. *Neuroradiol* 48: 647-652, 2006.
- 9 Evans AL, Corkill RA, Wenderoth JD: Ruptured fusiform aneurysm of fenestrated A1 segment of the anterior cerebral artery: case report and review of the literature. *Neuroradiol* 48: 196-199, 2006.
- 10 Okahara M, Kiyosue H et Al: Anatomic variations of the cerebral arteries and their embryology: a pictorial review. *Eur Radiol* 12: 2548-2561, 2002.
- 11 Choudhary KA: Fenestrated anterior cerebral artery. *Br J Neurosurg* 16: 525-529, 2002.
- 12 Padget DH: The development of the cranial arteries in the human embryo. *Contrib Embryol* 32: 205-262, 1948.
- 13 Minakawa T, Kawamata M et Al: Aneurysms associated with fenestrated anterior cerebral arteries. Report of four cases and review of the literature. *Surg Neurol* 24: 284-288, 1985.
- 14 Calzolari F, Ceruti S et Al: Aneurysm of the azygos pericallosal artery. *J Neurosurg* 18: 277-285, 1991.
- 15 Kobayashi S, Yuge T et Al: Azygos anterior cerebral artery aneurysm associated with fenestration of the anterior cerebral artery. *Kurume Med J* 33: 149-153, 1986.
- 16 Lightfoote JB, Grusd RS, Nalls GA: Azygos anterior cerebral artery mimicking an anterior communicating artery aneurysm. *Am J Neuroradiol* 10: S74, 1989.
- 17 Osborn AG: Diagnostic cerebral angiography. 2nd ed. Philadelphia: Lippincott Williams and Wilkins, 1999.
- 18 Krings T, Baccin CE, et Al: Segmental unfused basilar artery with kissing aneurysms: report of three cases and literature review. *Acta Neurochir (Wien)* 149: 567-574, 2007.
- 19 Biros E, Golledge J: Meta-analysis of whole-genome linkage scans for intracranial aneurysm. *Neurosci Lett* 431: 31-35, 2008.
- 20 Weinsheimer S, Goddard KA et Al: Association of kallikrein gene polymorphisms with intracranial aneurysms. *Stroke* 38: 2670-2676, 2007.
- 21 Woo D, Broderick J: Genetics of Intracranial Aneurysm. *J Stroke Cerebrovasc Dis* 11: 230-240, 2002.
- 22 Taylor R, Connolly ES Jr, Duong H: Radiographic evidence and surgical conformation of a saccular aneurysm on a hypoplastic duplicated A1 segment of the anterior cerebral artery. Case report. *Neurosurg* 46: 482-484, 2000.
- 23 Tohru Y, Tetsuji I, Tetsuji T: Ruptured aneurysm at the anterior cerebral artery fenestration. *J Neurosurg* 57: 826-828, 1982.
- 24 Finlay HM, Canham PB: The layered fabric of cerebral artery fenestrations. *Stroke* 25: 1799-1806, 1994.
- 25 De Caro R, Serafini MT et Al: Anatomy of segmental duplication in the human basilar artery: possible site of aneurysm formation. *Clin Neuropathol* 13: 303-309, 1995.
- 26 Lasjaunias P, Berenstein A, ter Brugge K: Surgical neuroangiography. Clinical vascular anatomy and variations, vol 1, 2nd ed Springer, Berlin Heidelberg New York, 479-629, 2001.

Simon Dimmick
Radiology Department
Royal North Shore Hospital
Pacific Highway
St Leonards NSW 2065 Australia
E-mail: sdimmick@mp.usyd.edu.au